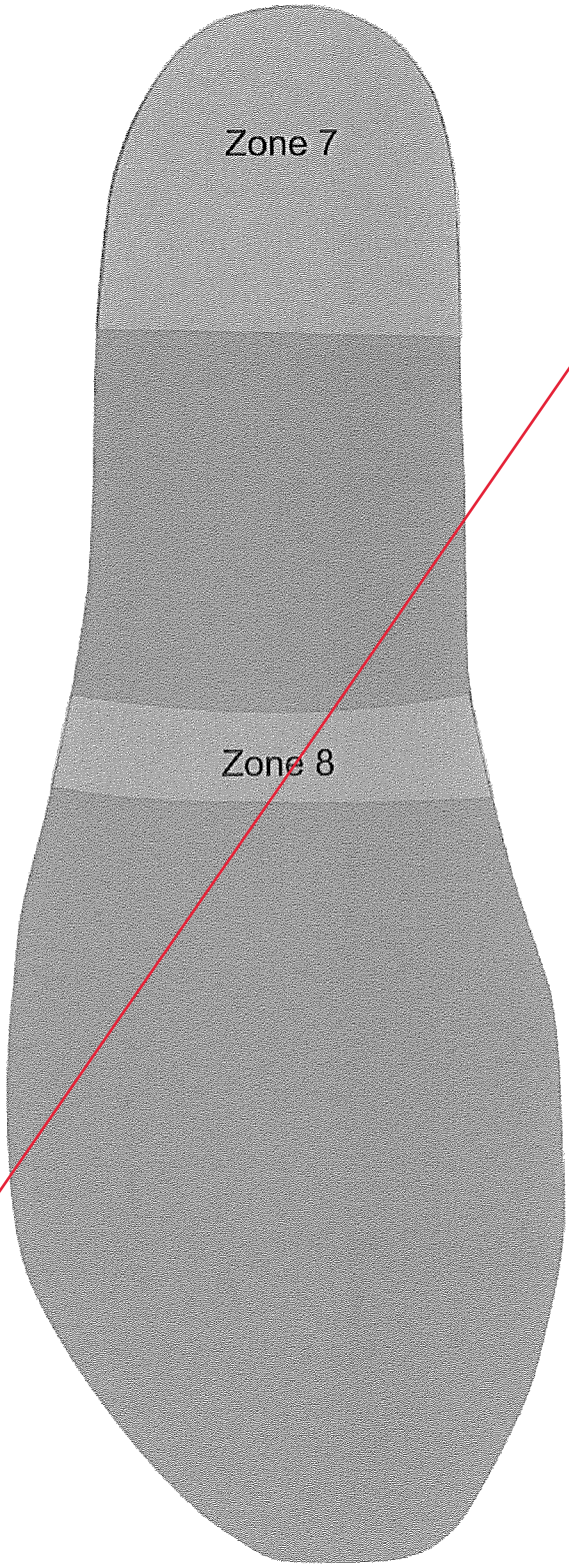


FIGURE 1

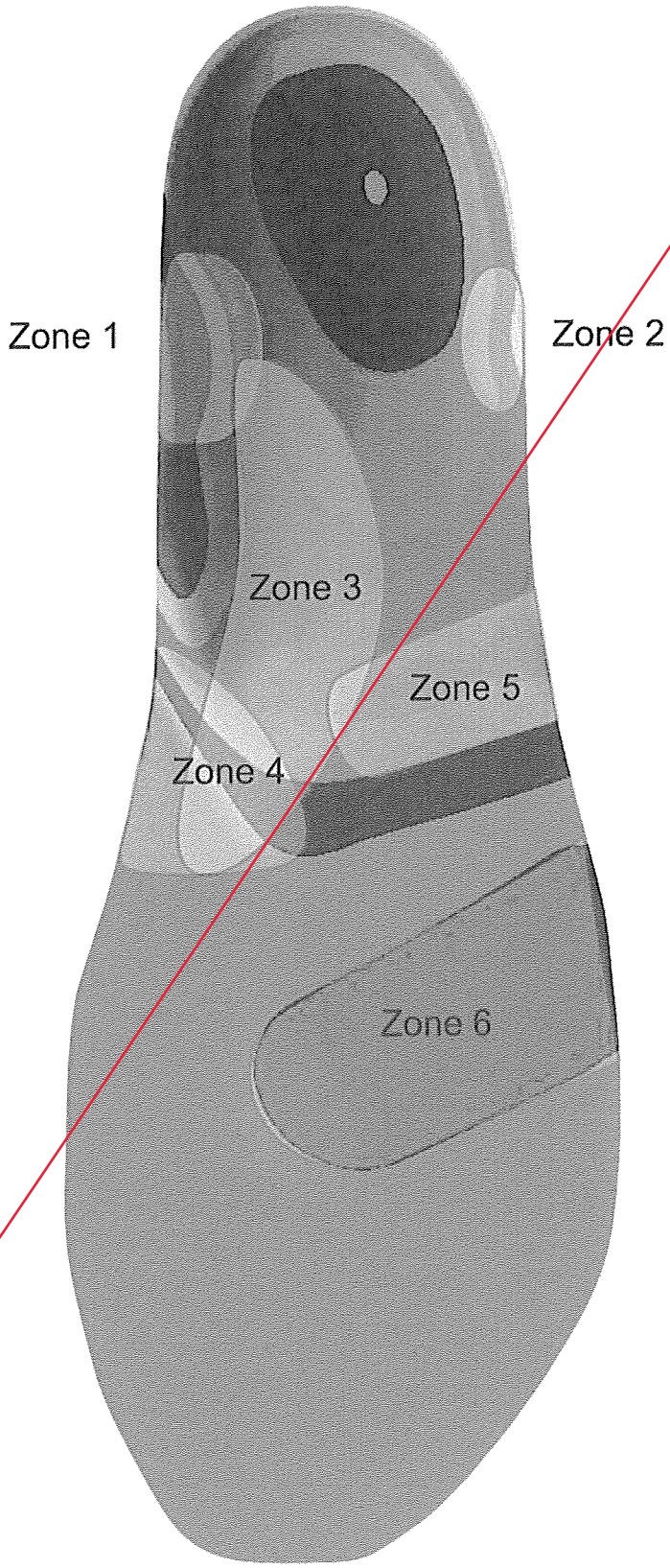


FIGURE 2

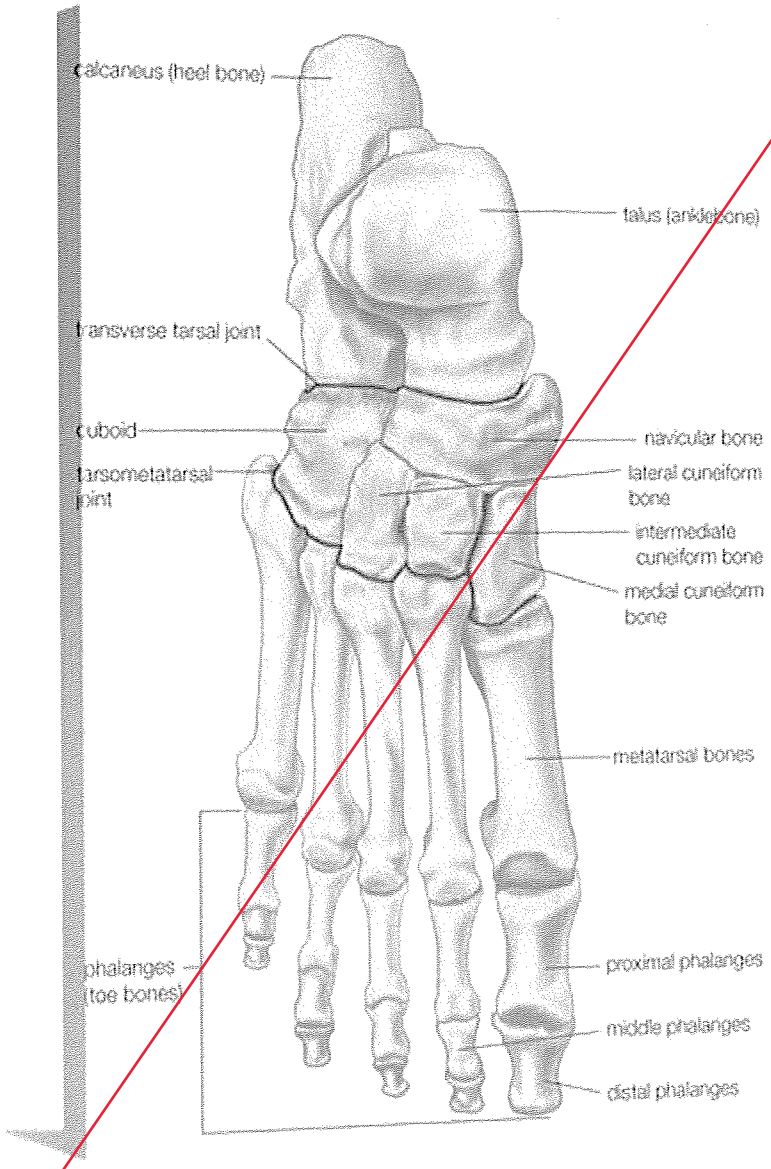

calcaneus (heel bone)
talus (ankle bone)
transverse tarsal joint
cuboid
navicular bone
tarsometatarsal joint
lateral cuneiform bone
intermediate cuneiform bone
medial cuneiform bone
metatarsal bones
phalanges (toe bones)
proximal phalanges
middle phalanges
distal phalanges

FIGURE 3

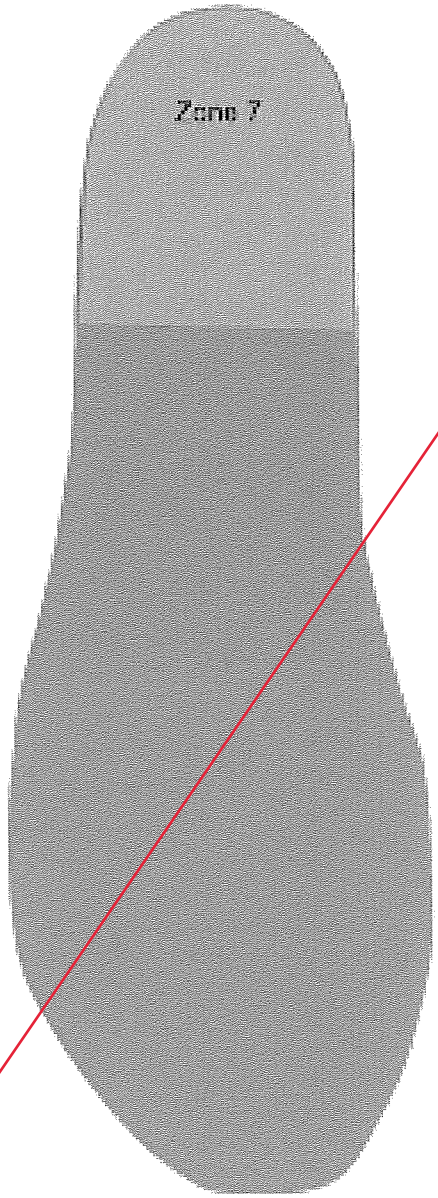


FIGURE 4

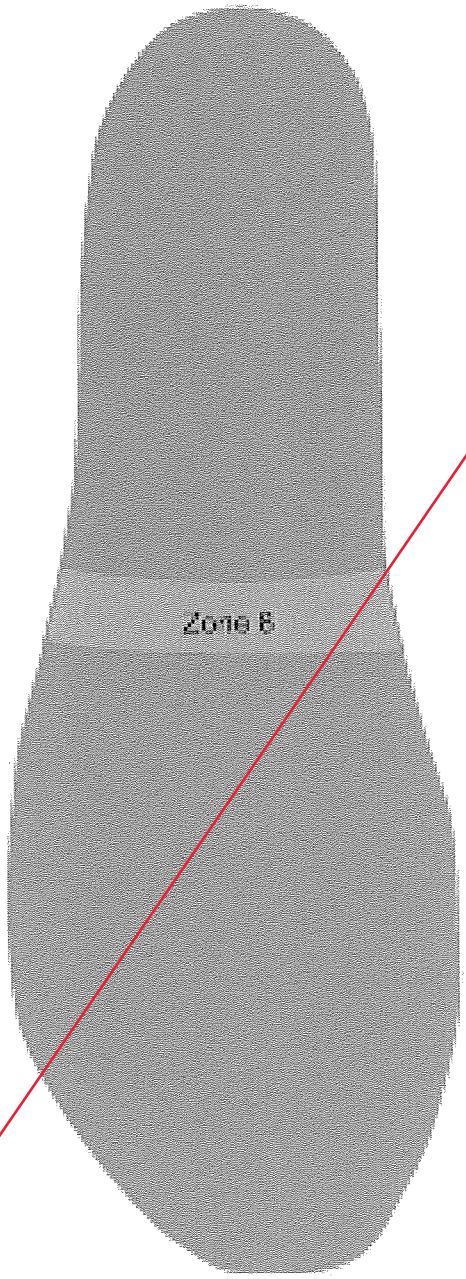


FIGURE 5

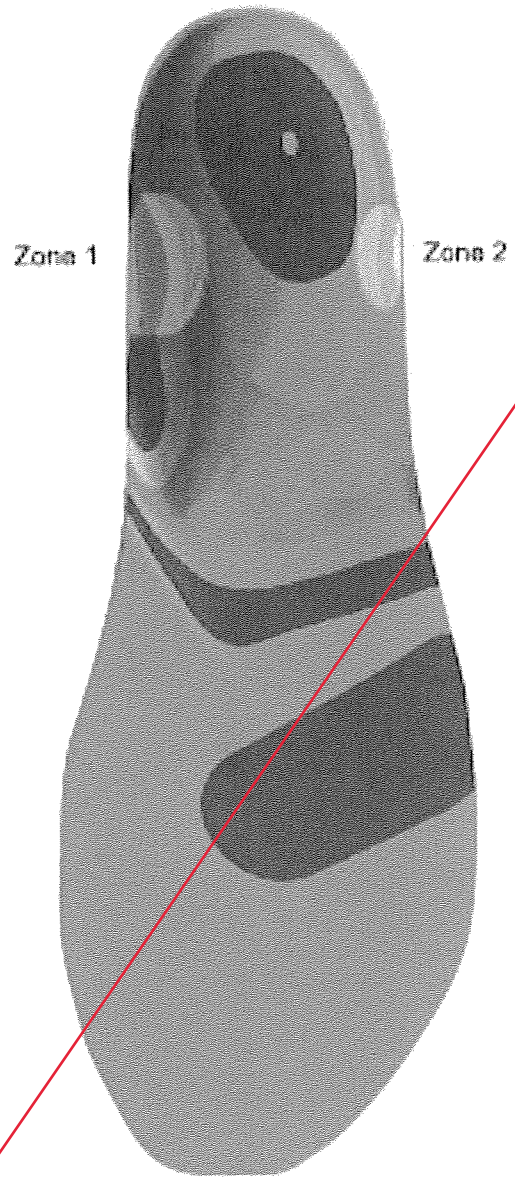


FIGURE 6

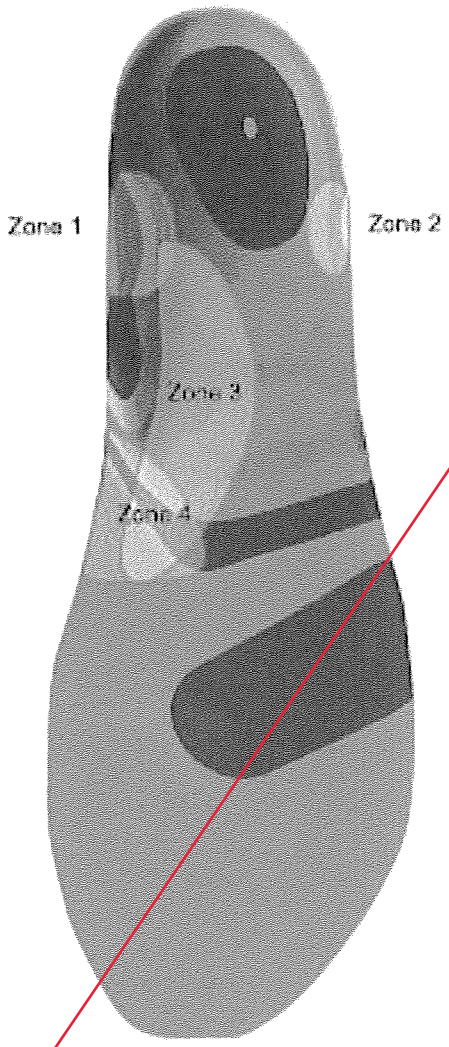


FIGURE 7

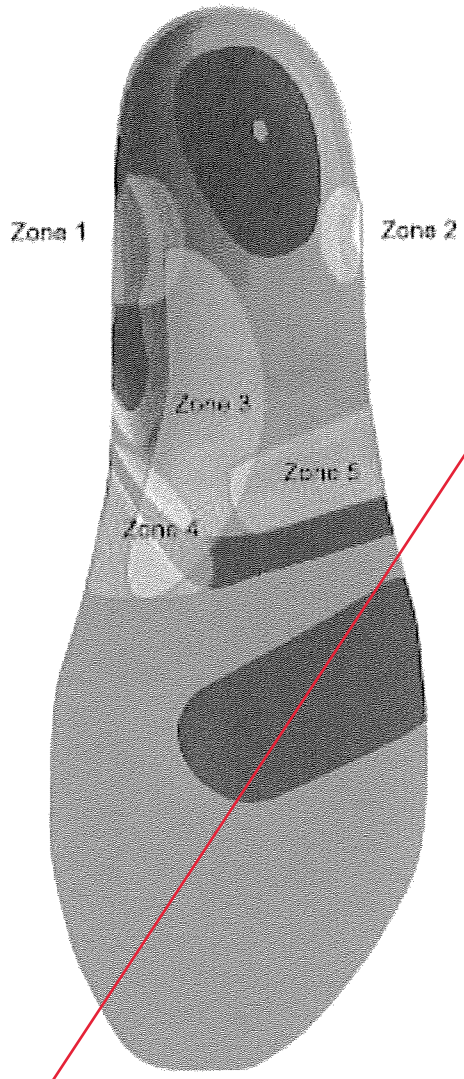


FIGURE 8

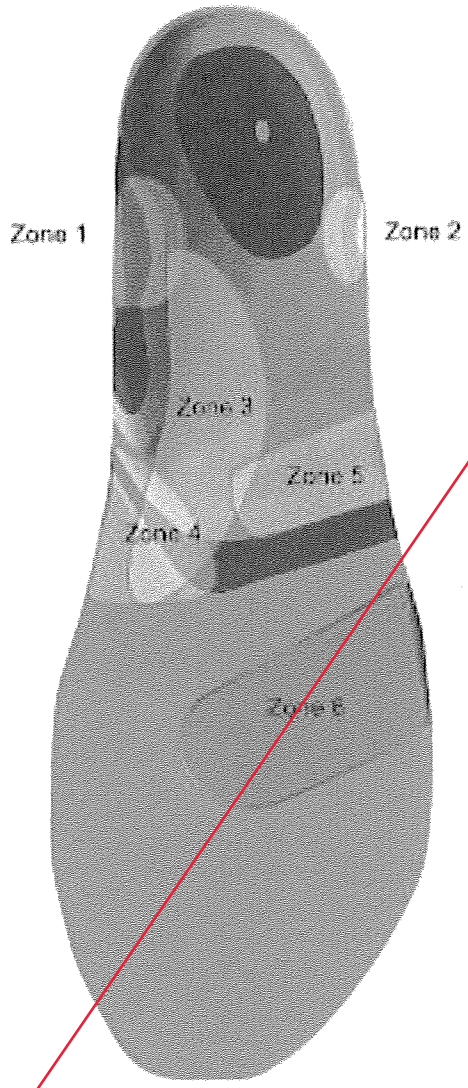


FIGURE 9

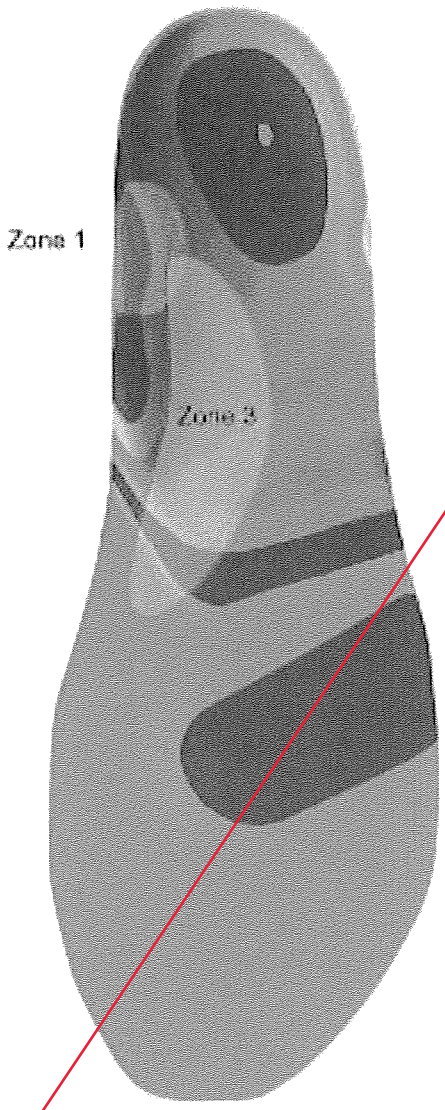


FIGURE 10

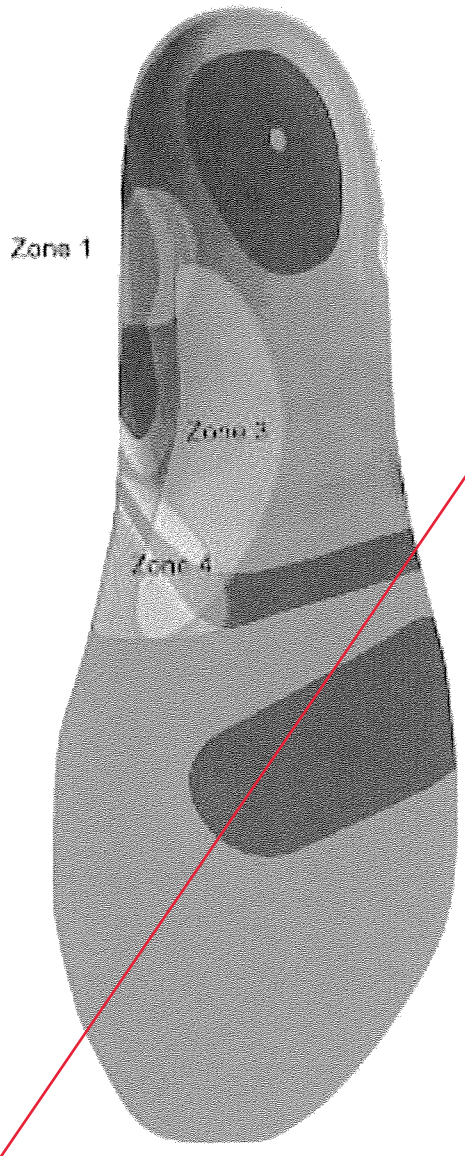


FIGURE 11

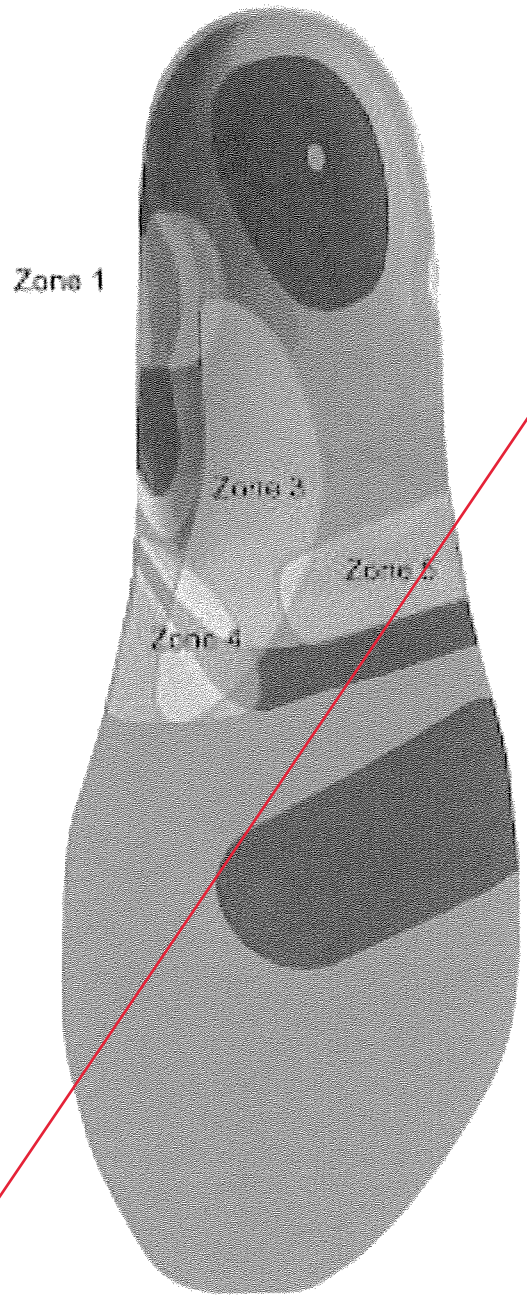


FIGURE 12

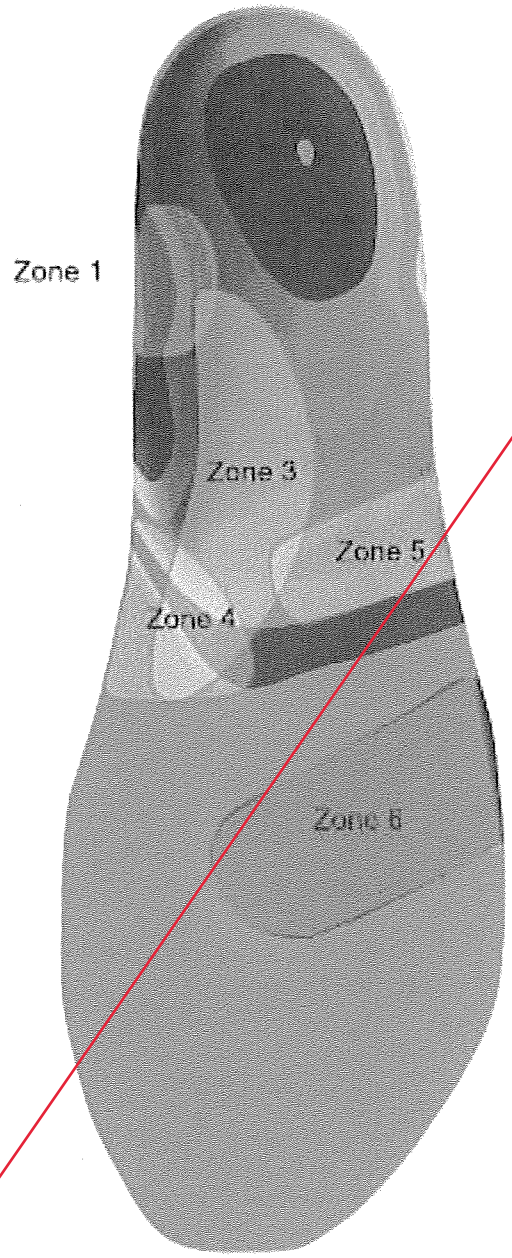


FIGURE 13

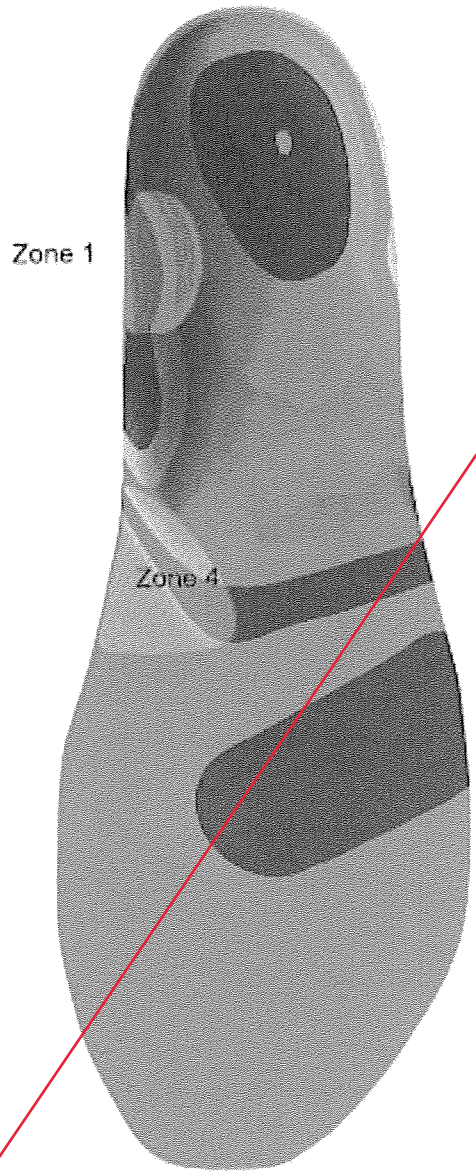


FIGURE 14

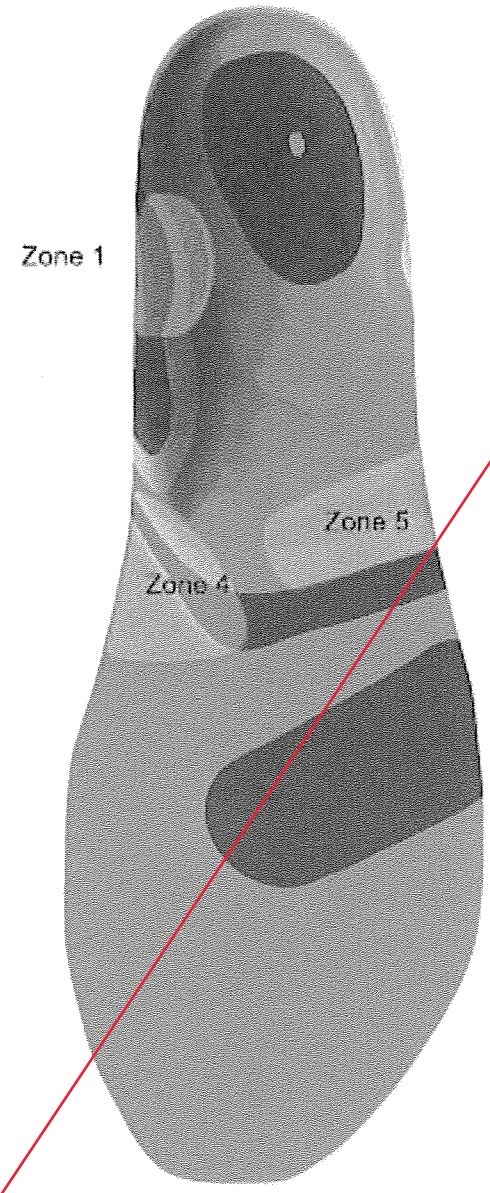


FIGURE 15

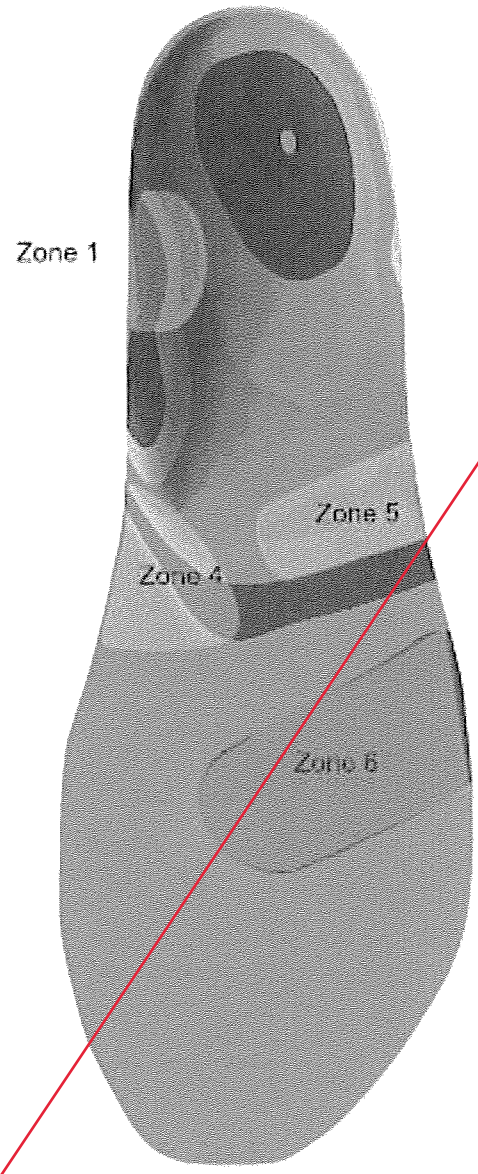


FIGURE 16

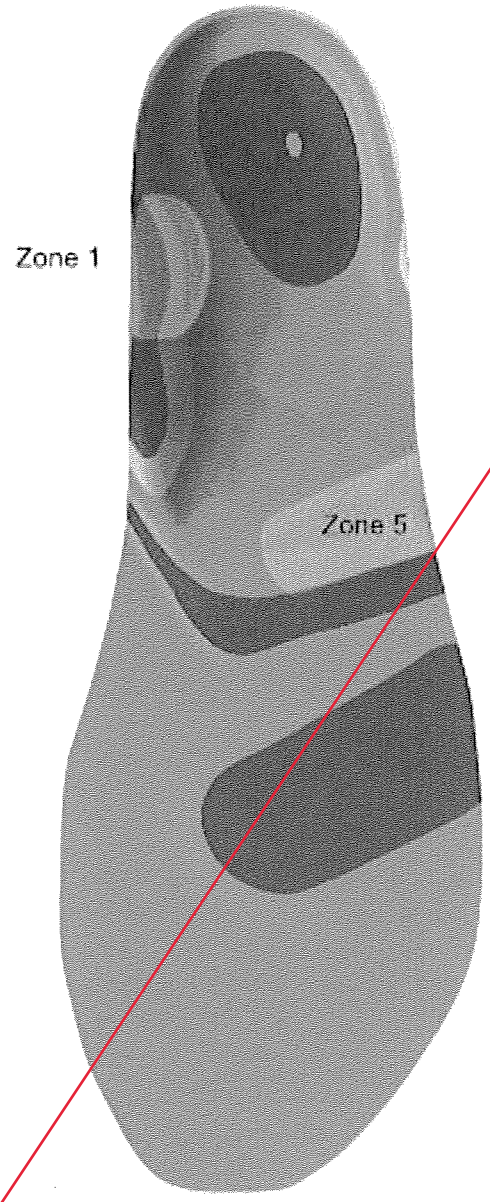


FIGURE 17

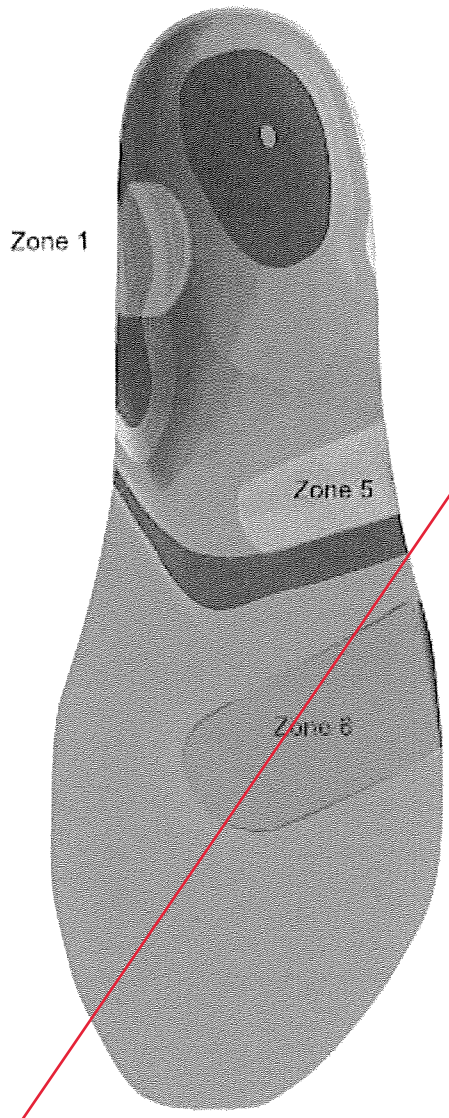


FIGURE 18

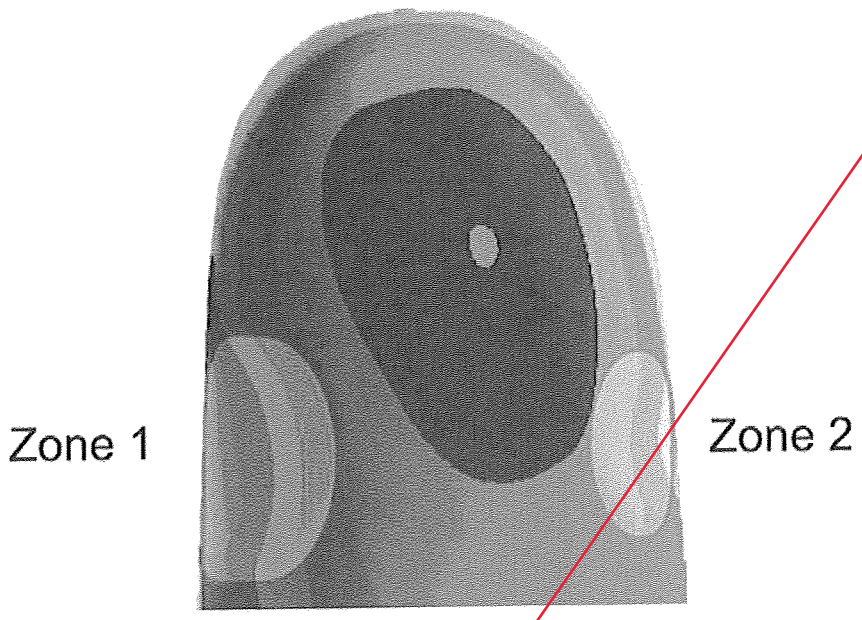


FIGURE 19

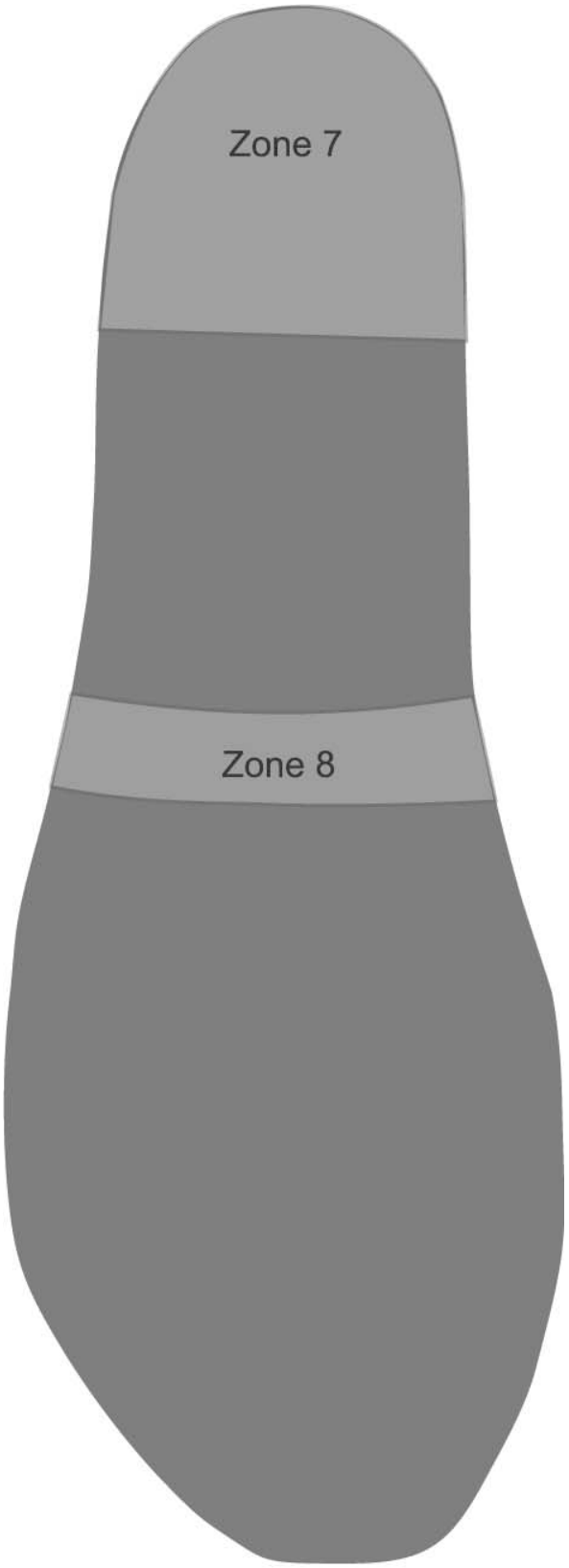


FIGURE 1

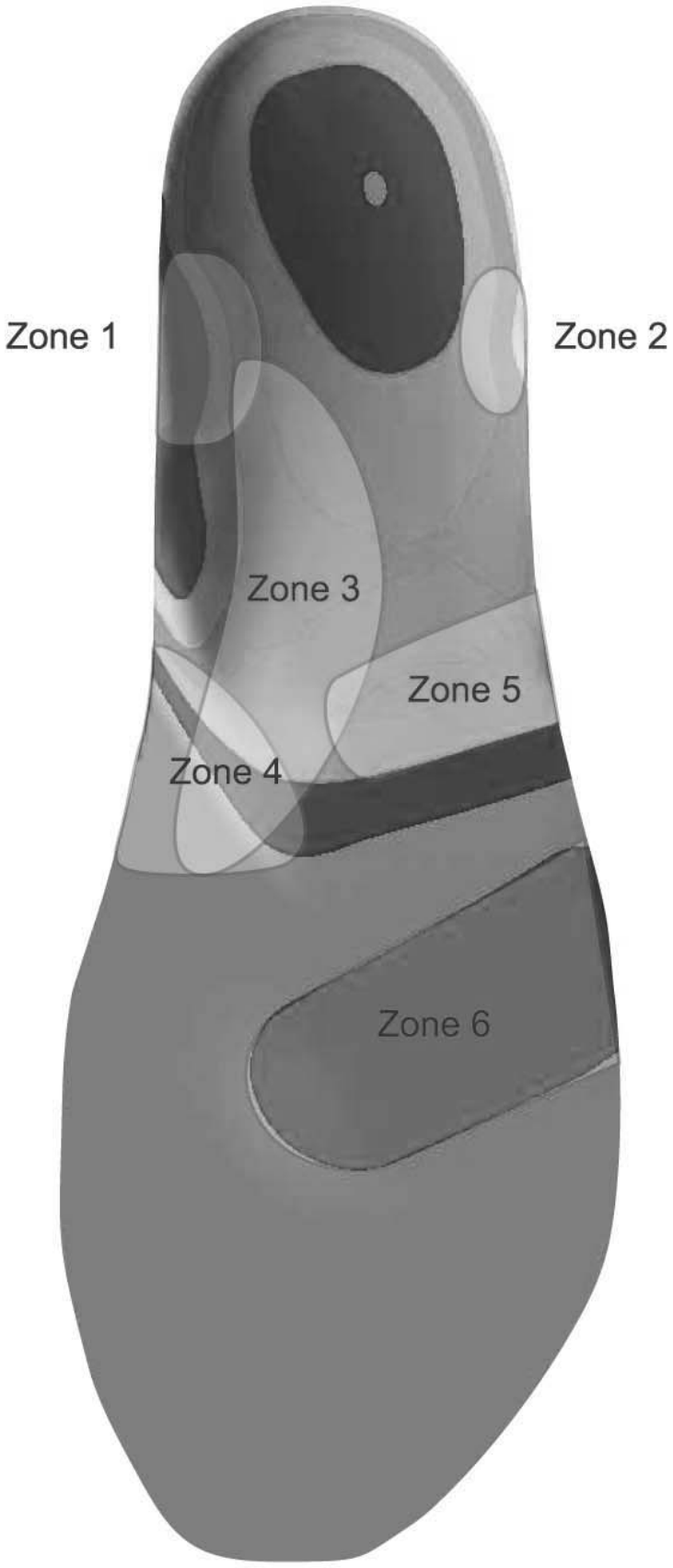


FIGURE 2

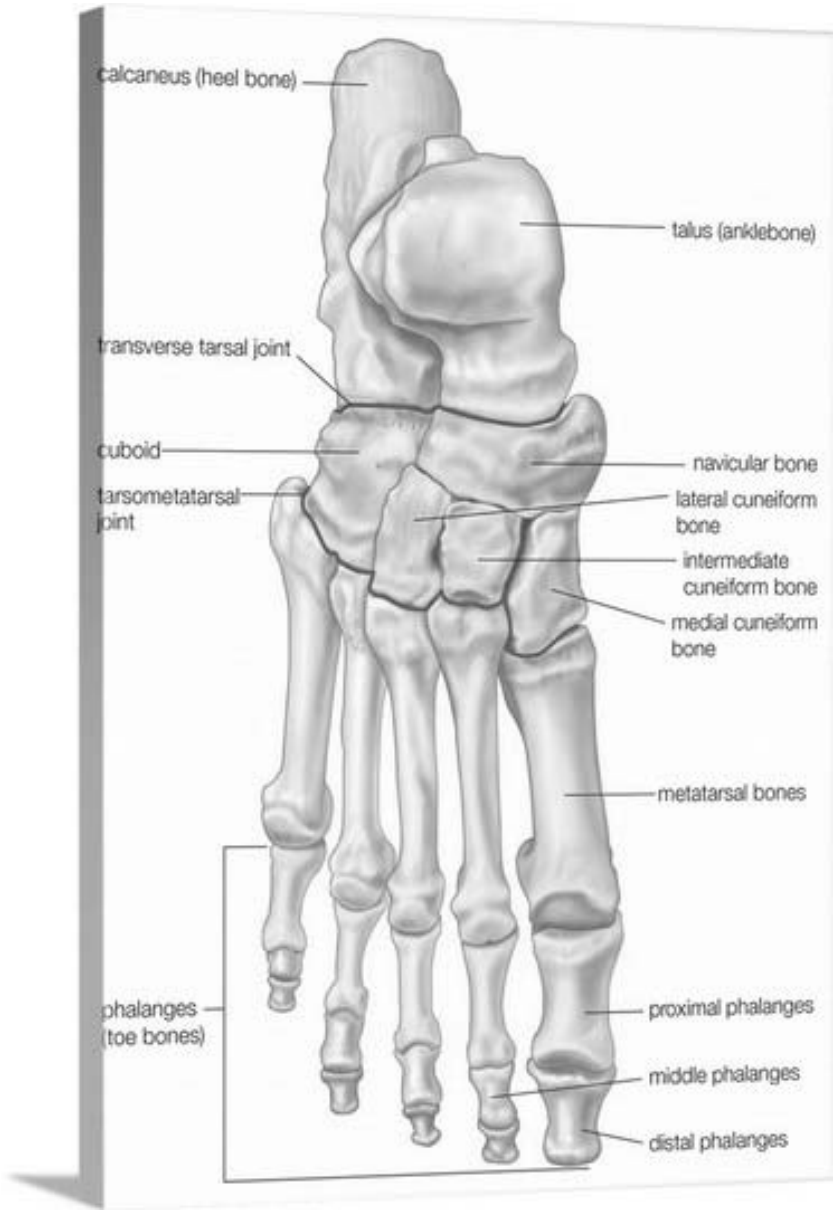

calcaneus (heel bone)
talus (anklebone)
transverse tarsal joint
cuboid
navicular bone
tarsometatarsal joint
lateral cuneiform bone
intermediate cuneiform bone
medial cuneiform bone
metatarsal bones
phalanges (toe bones)
proximal phalanges
middle phalanges
distal phalanges

FIGURE 3


FIGURE 4



FIGURE 5



FIGURE 6

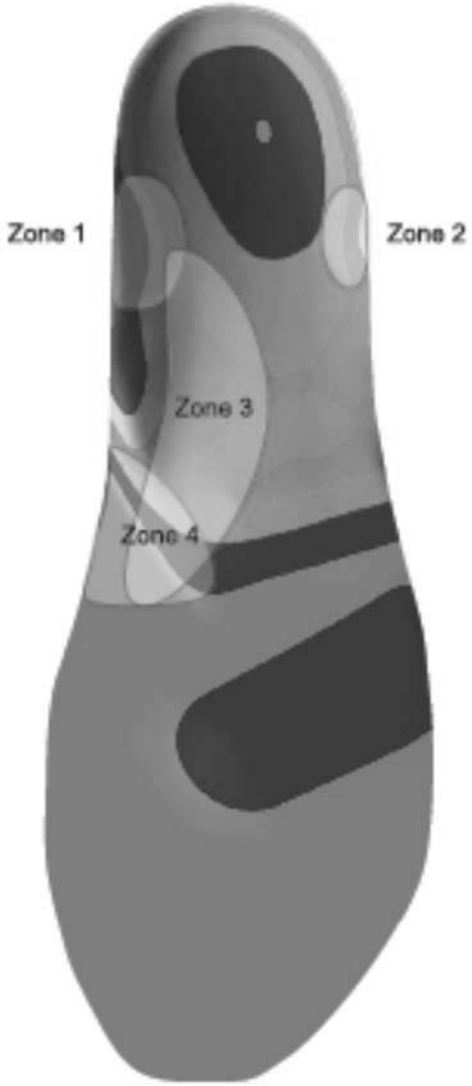


FIGURE 7

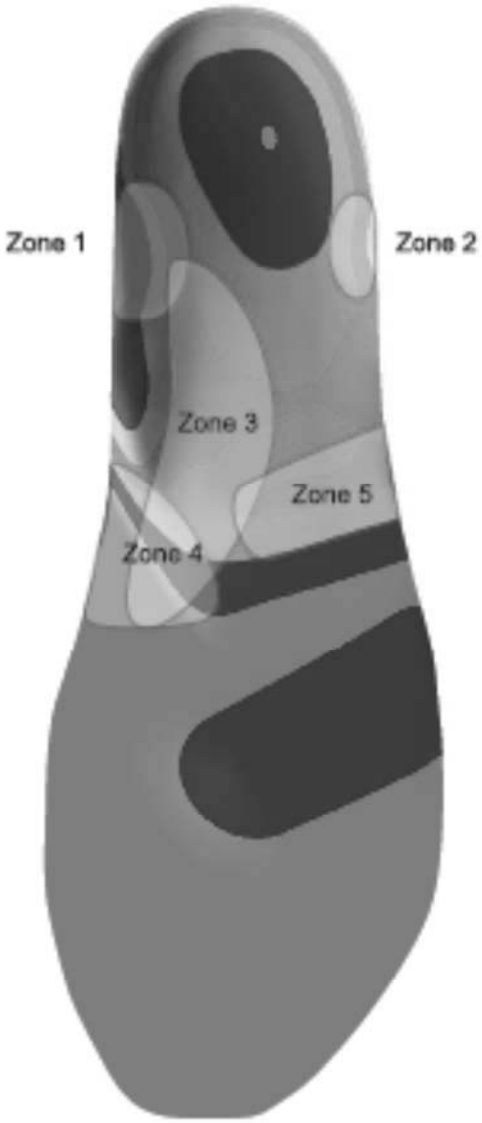


FIGURE 8

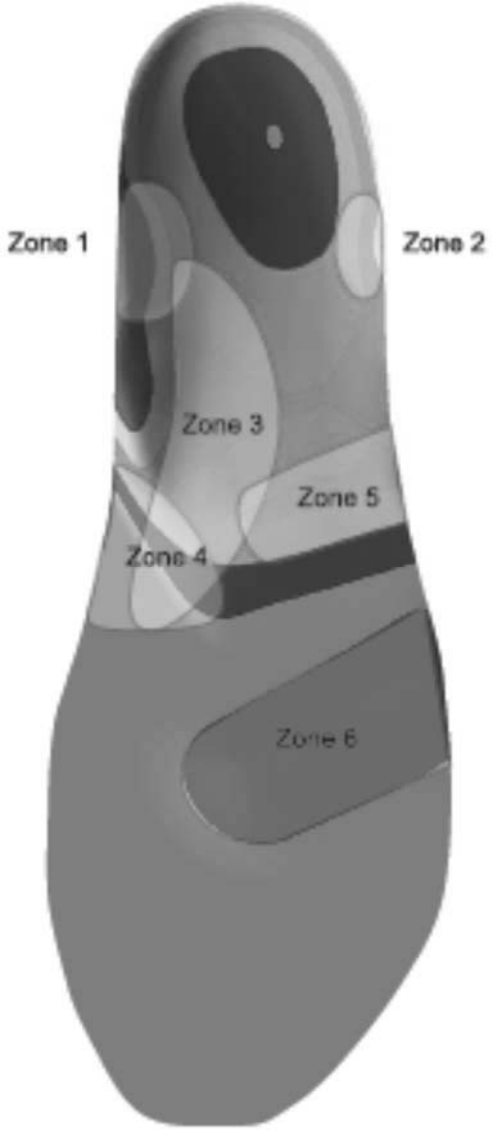


FIGURE 9



FIGURE 10

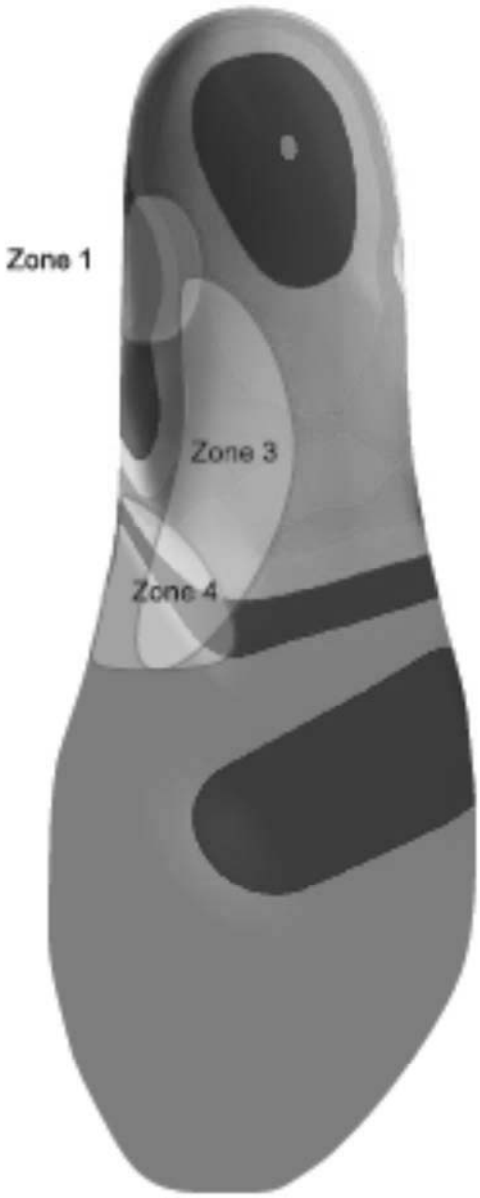


FIGURE 11

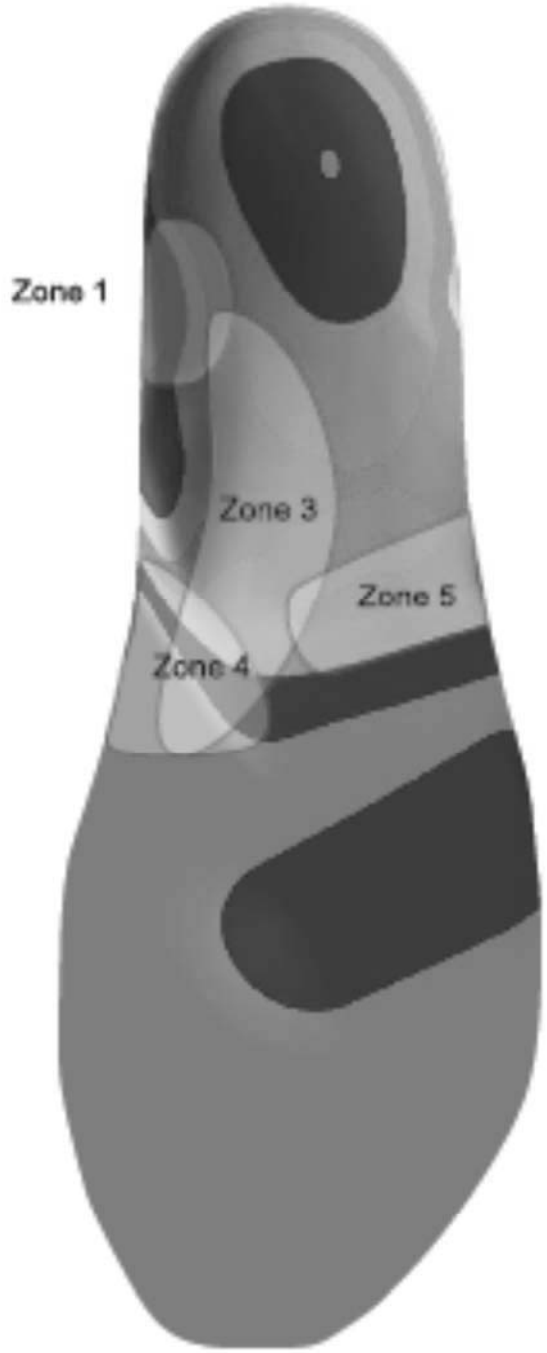


FIGURE 12

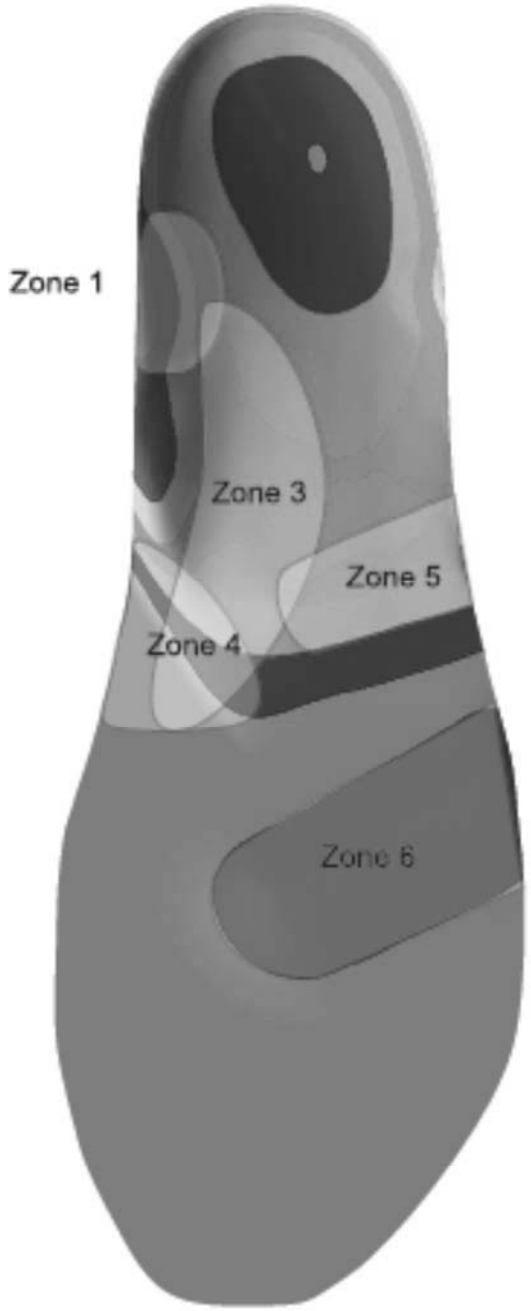


FIGURE 13

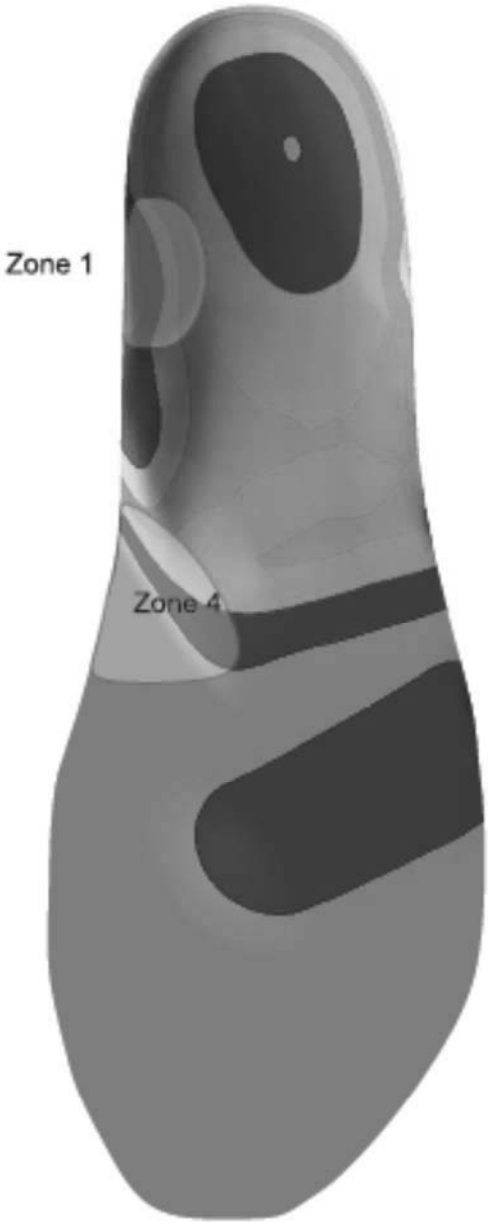


FIGURE 14

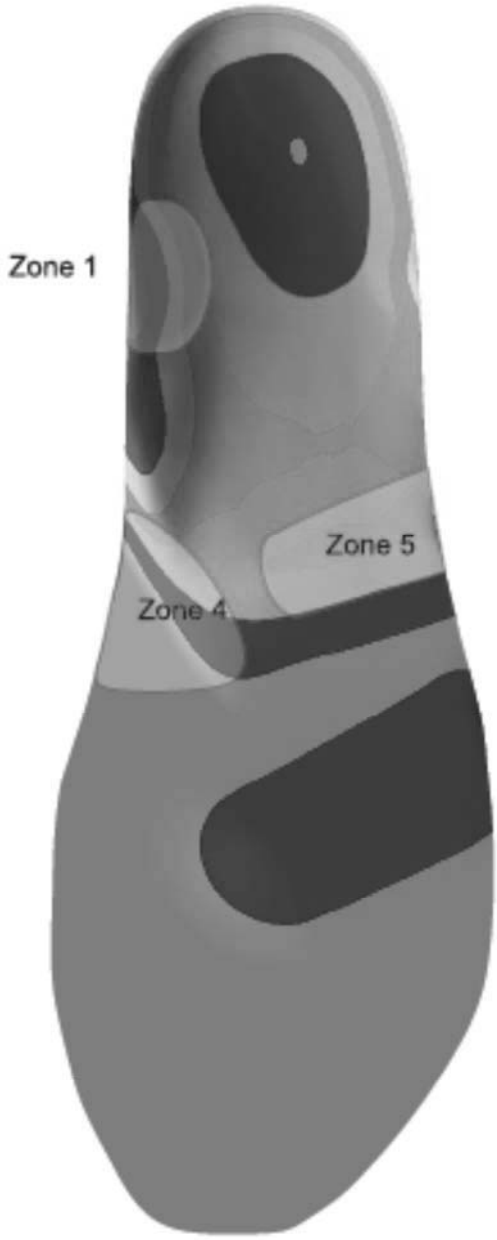


FIGURE 15

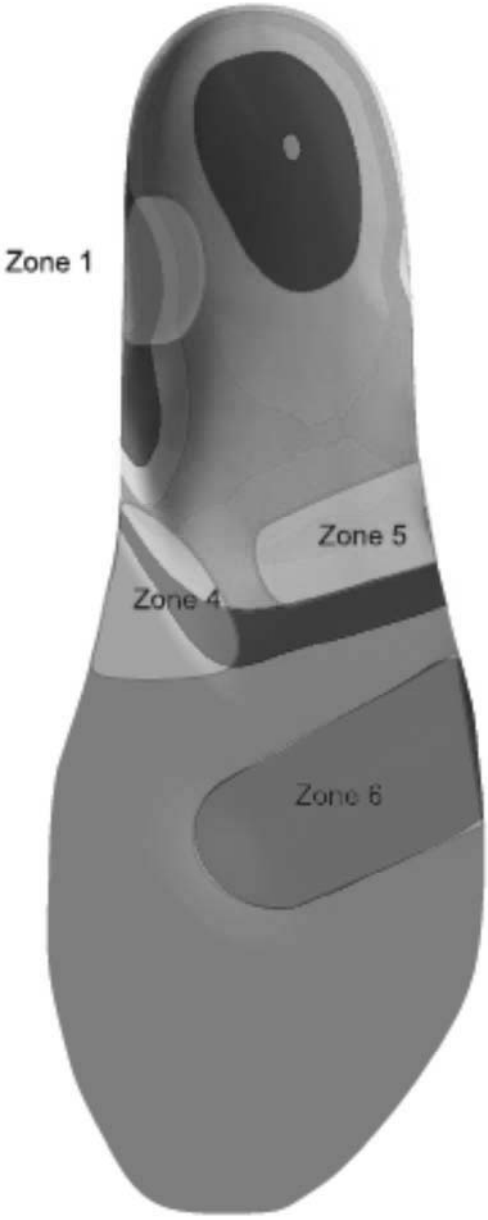


FIGURE 16



FIGURE 17

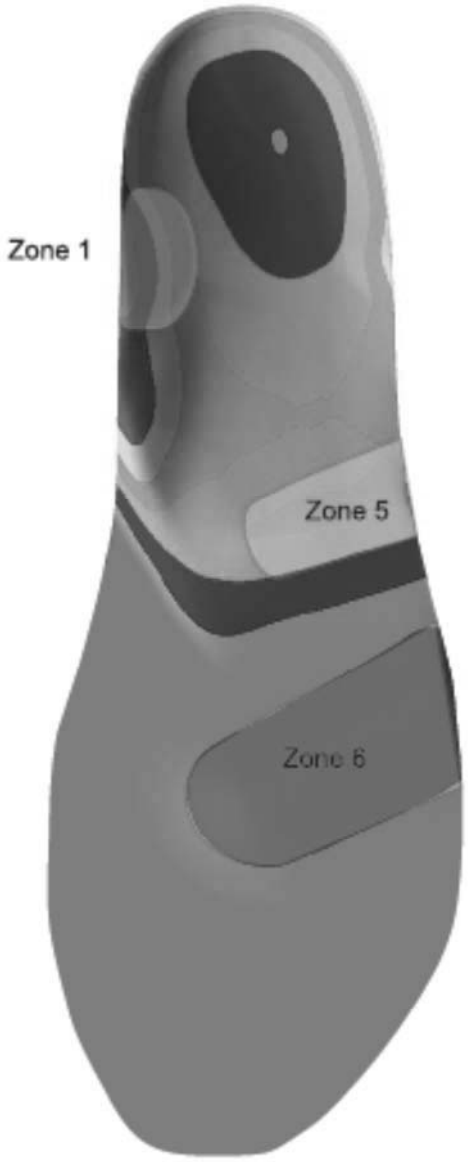


FIGURE 18


FIGURE 19