Patient 1:



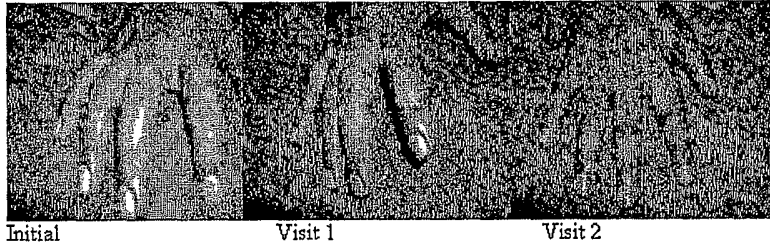

Patient 2:



Patient 3

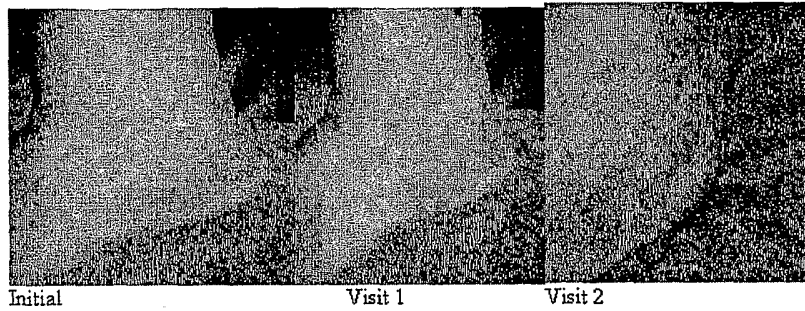

Figure 1: Improvement in psoriasis lesions –Patient 1, Patient 2, Patient 3.
Photographs show initial lesion and lesion appearance at 4 week intervals

Fig. 1

Patient 4



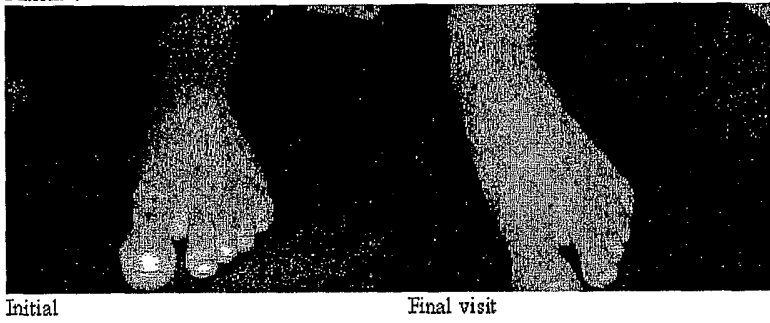

Patient 5



Patient 6

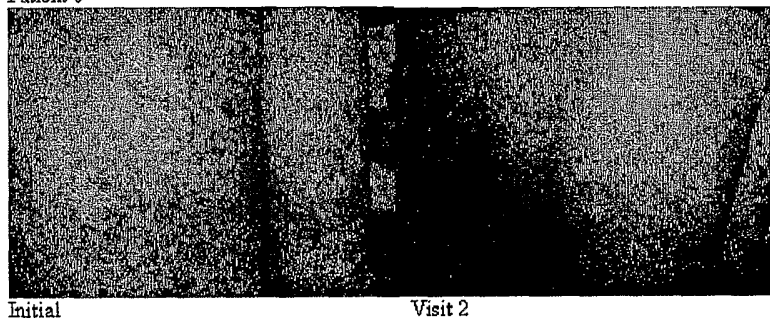

Figure 2: Improvement in psoriasis lesions—Patient 4, Patient 5, Patient 6. Photographs show initial lesion and lesion appearance at 4 week intervals

Fig. 2

Patient 7



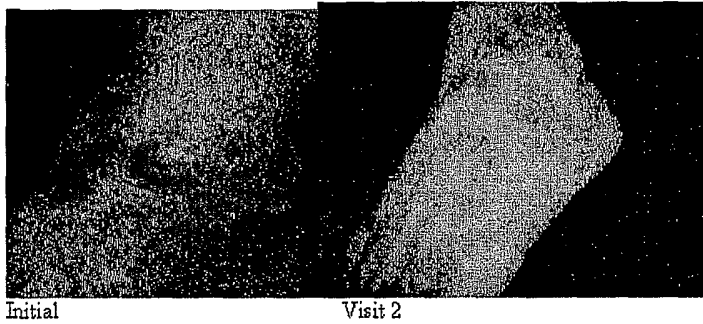

Patient 8



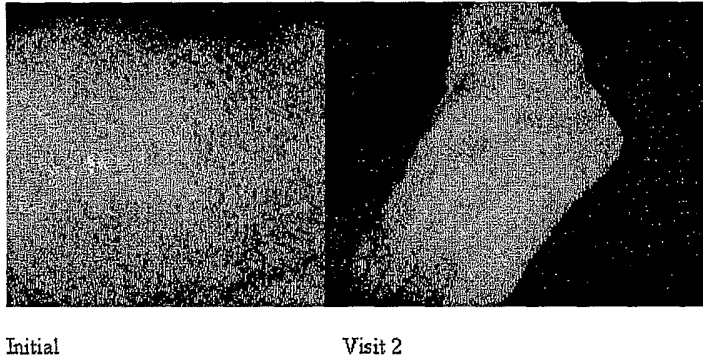

Patient 9

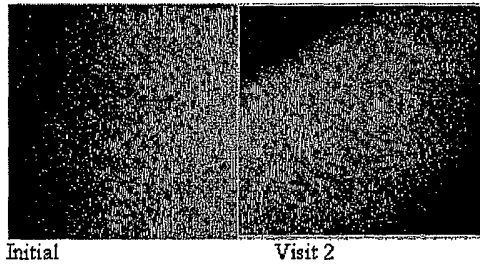

Figure 3: Improvement in psoriasis lesions –Patient 7, Patient 8, Patient 9. Photographs show initial lesion and lesion appearance at 4 week intervals

Fig. 3

Patient 10



Patient 11

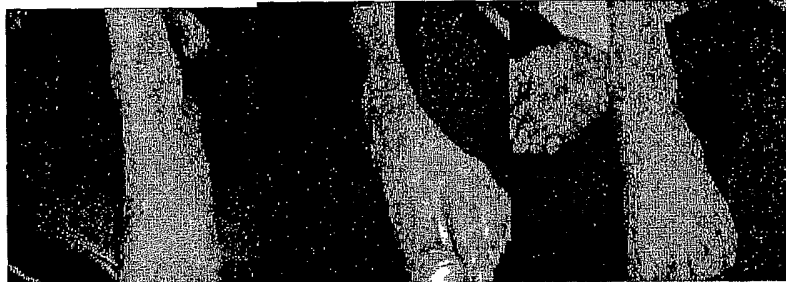

Initial

Visit 1

Visit 2

Patient 12



Initial

Visit 1

Visit 2

Figure 4: Improvement in psoriasis lesions—Patient 10, Patient 11, Patient 12. Photographs show initial lesion and lesion appearance at 4 week intervals

Fig. 4