

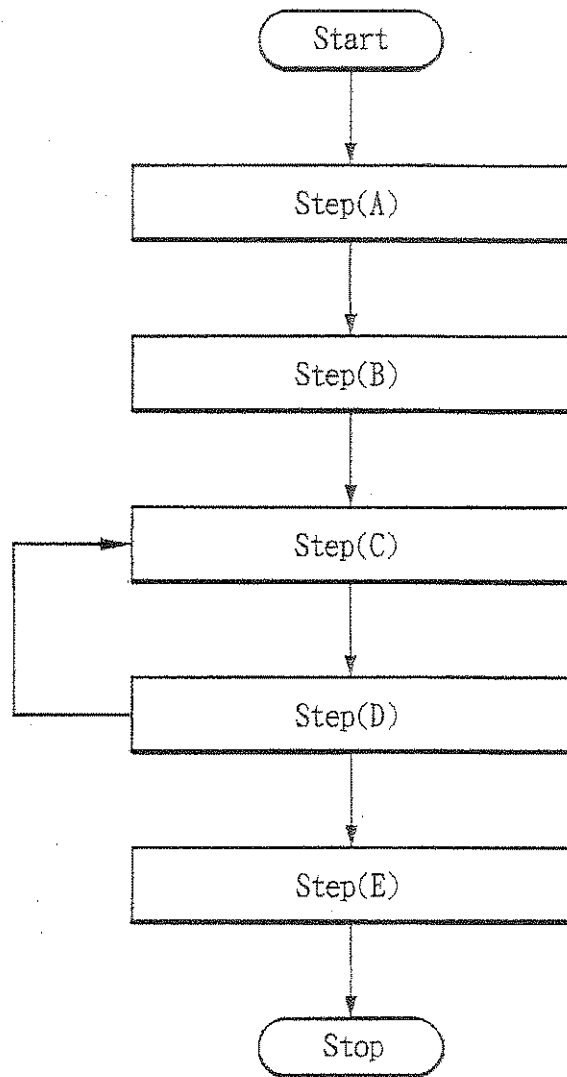


FIG. 1a

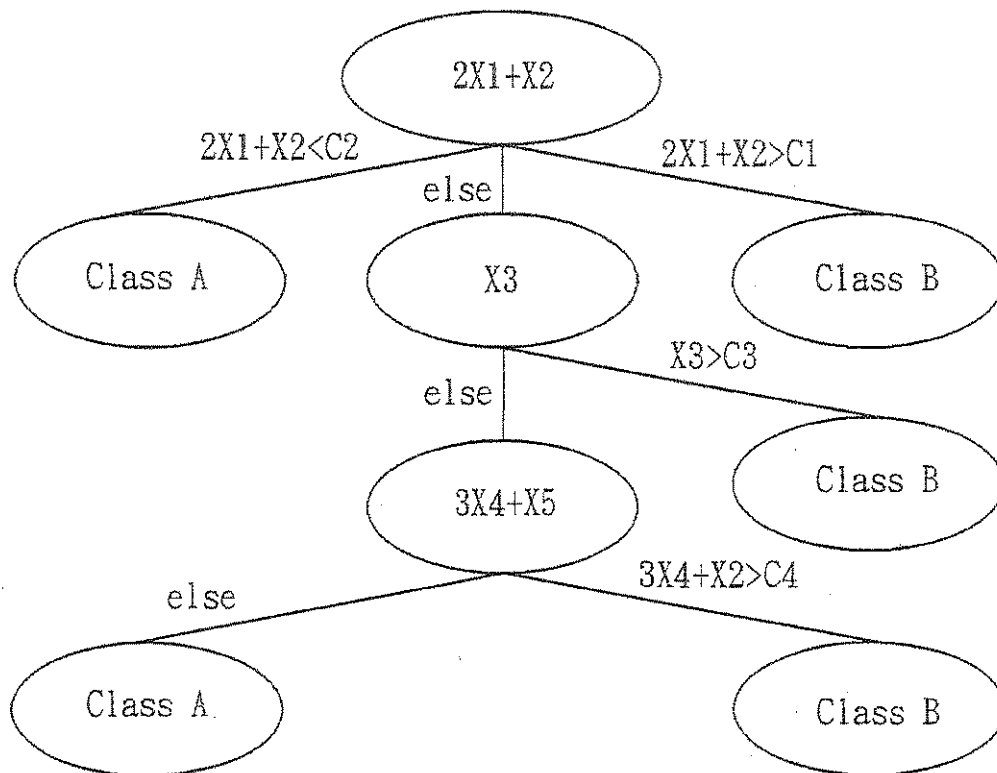

FIG. 1b

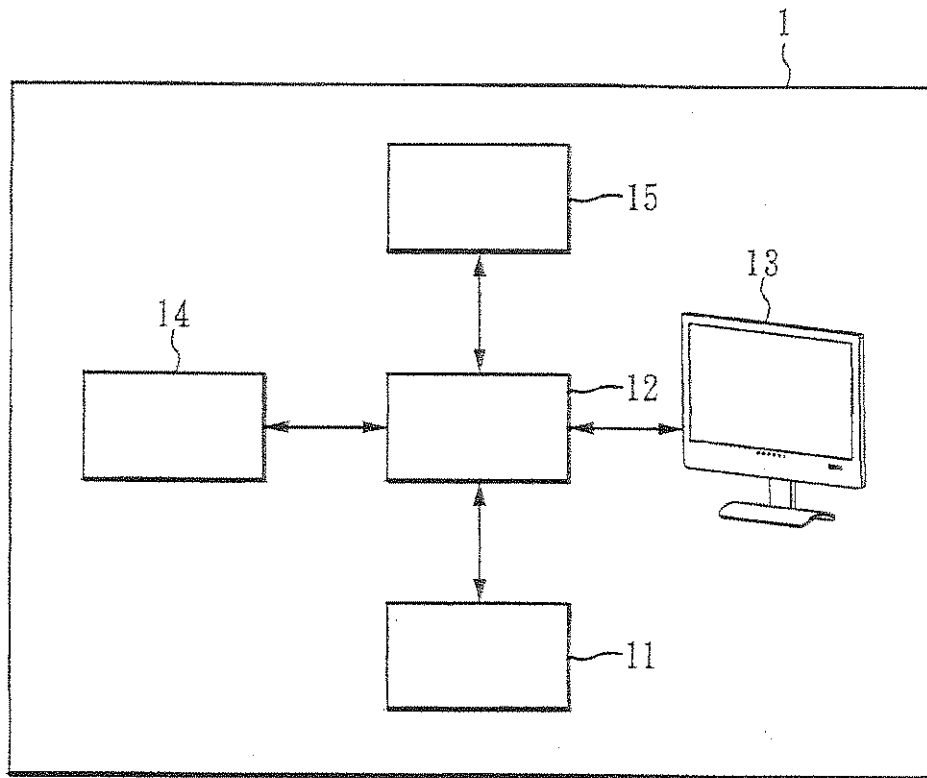

FIG. 2

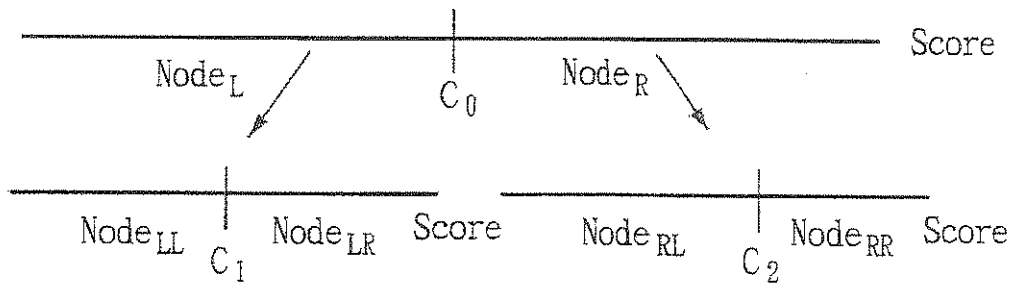

FIG. 3

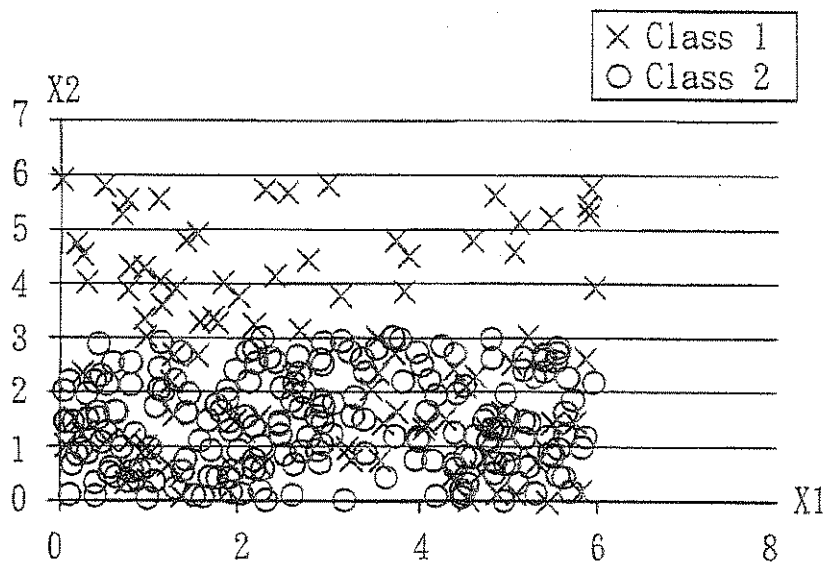

FIG. 4a

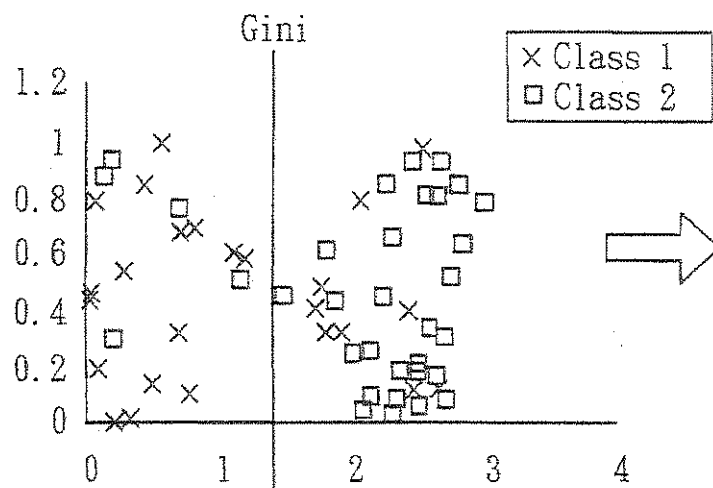

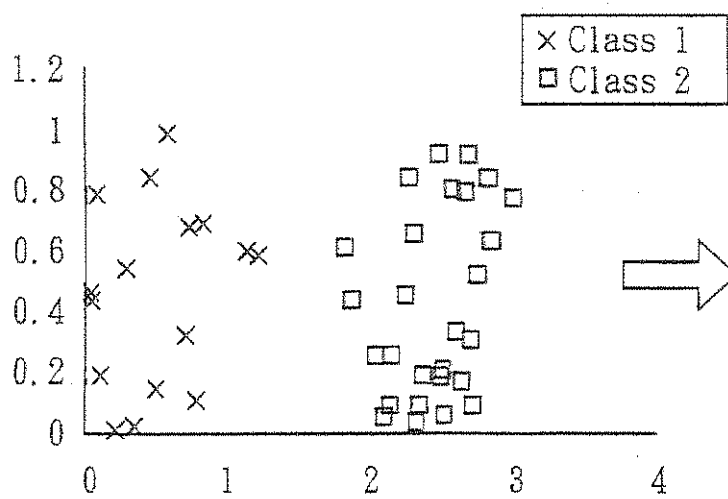

FIG. 4b

Case 1



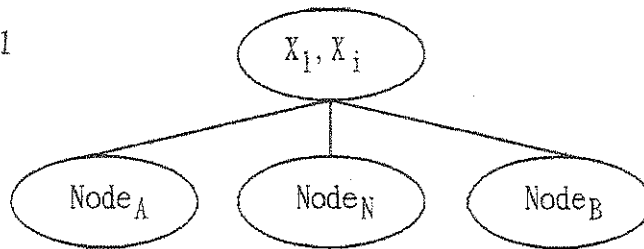

Case 2



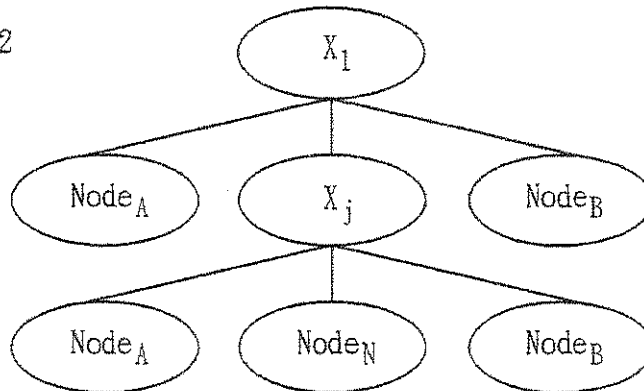

Case 3



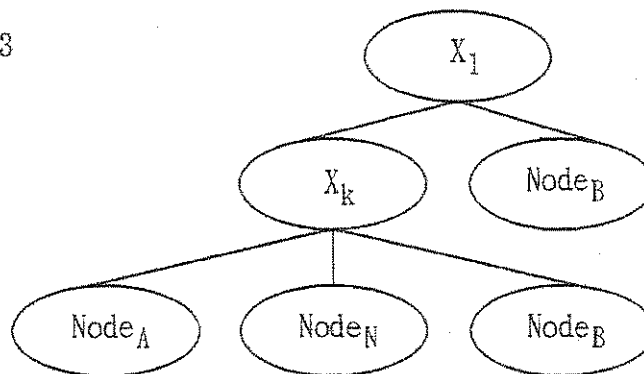

Case 4

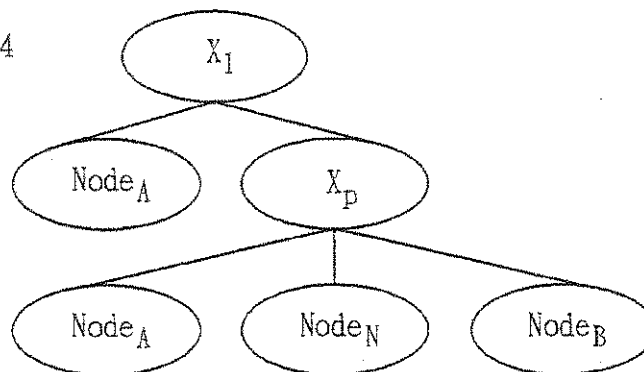

FIG. 5

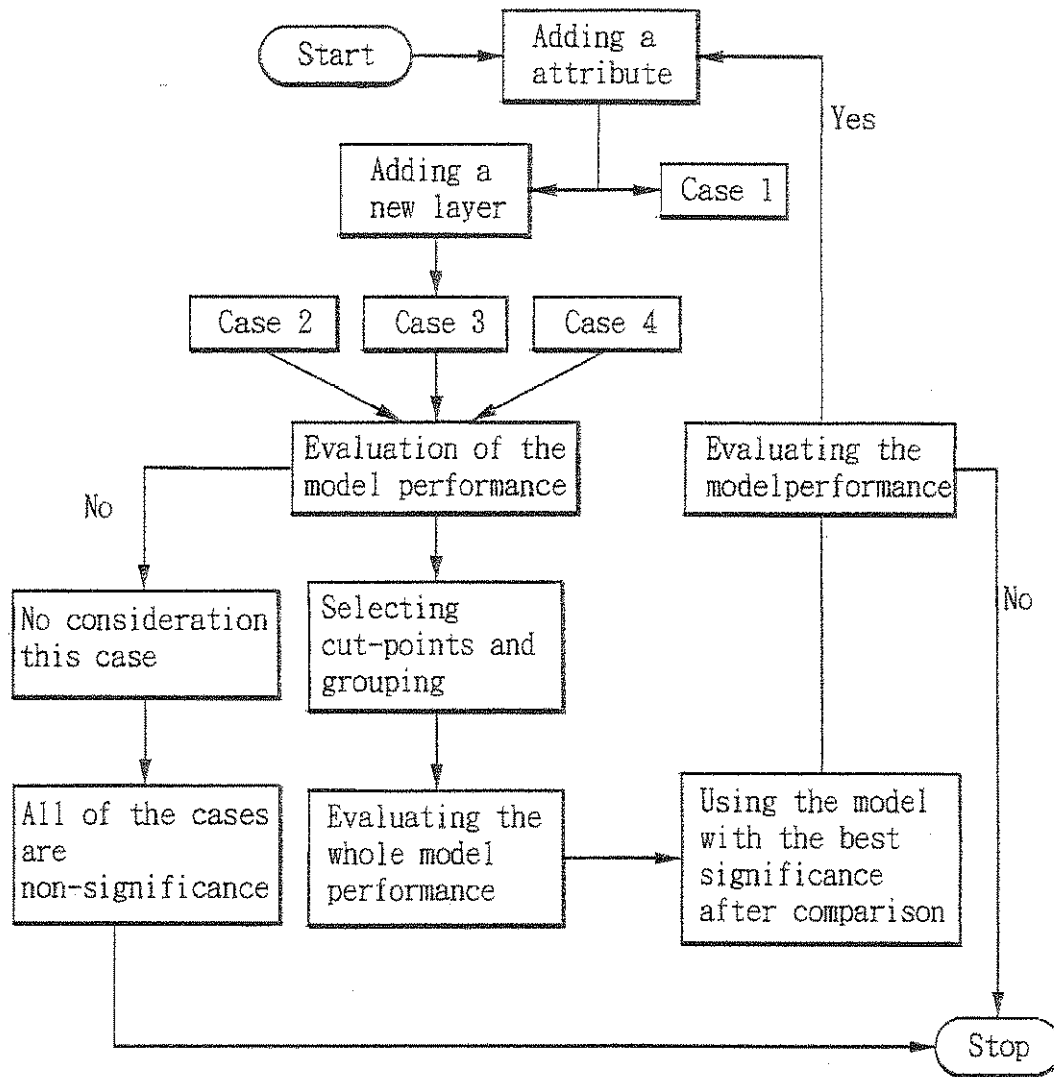

FIG. 6

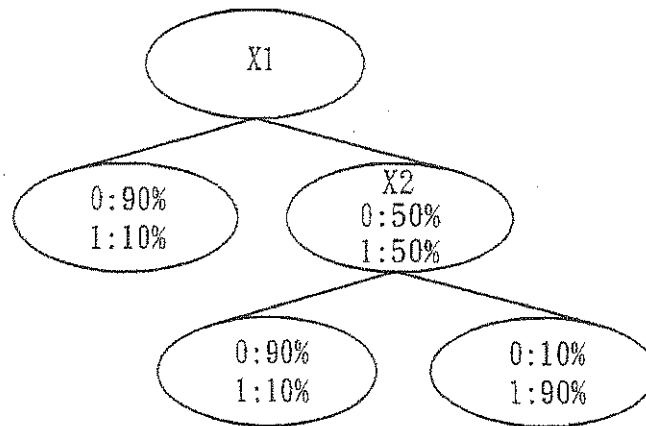

FIG. 7a

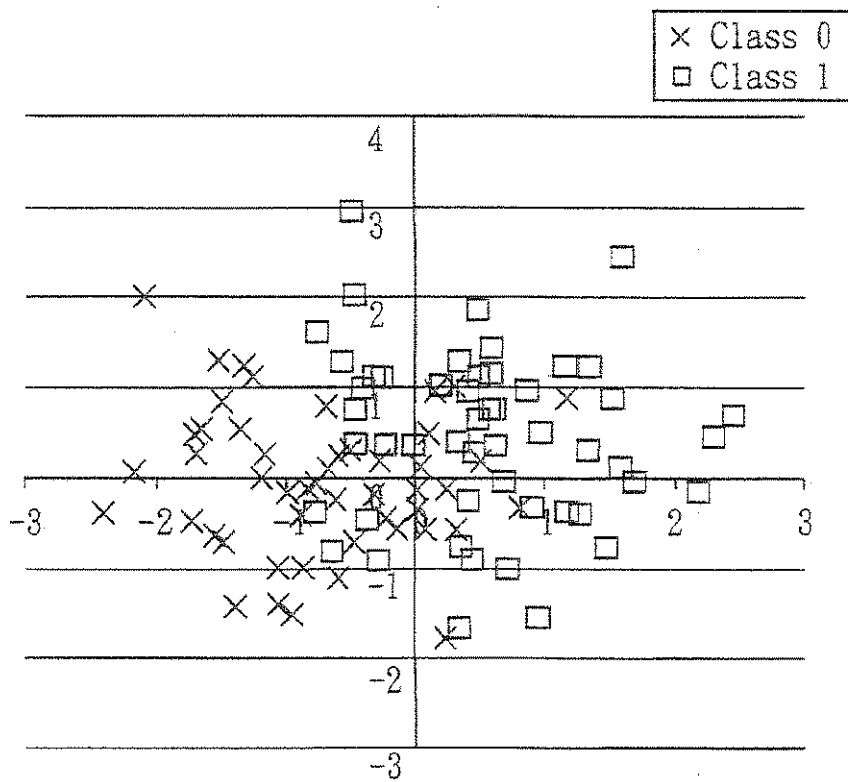

FIG. 7b

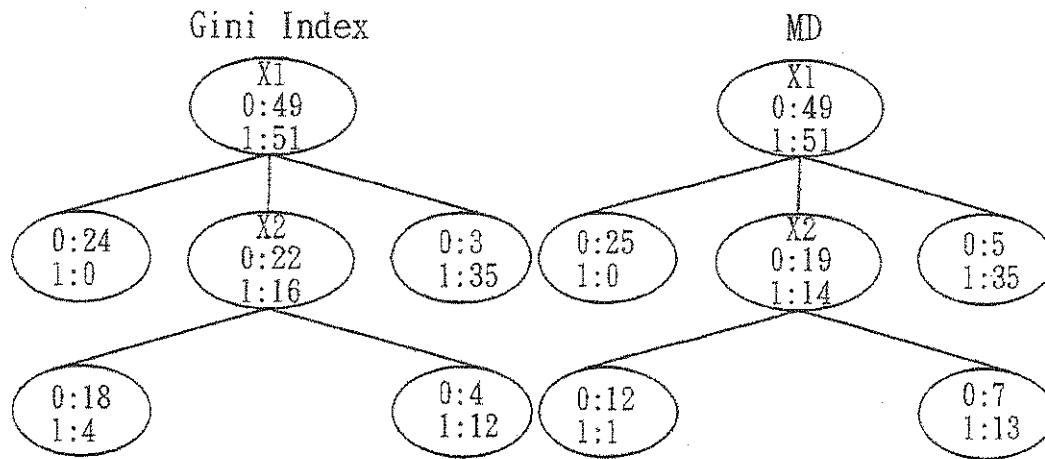

FIG. 7c

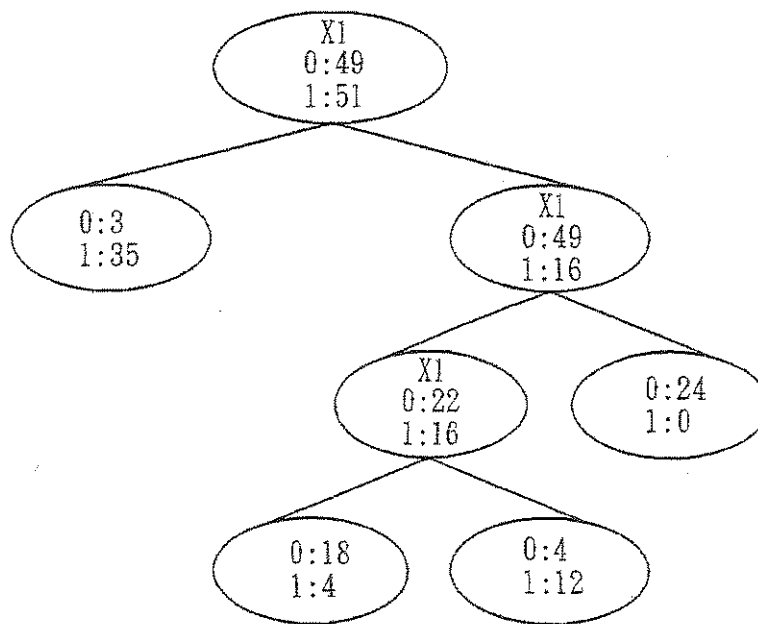

FIG. 7d

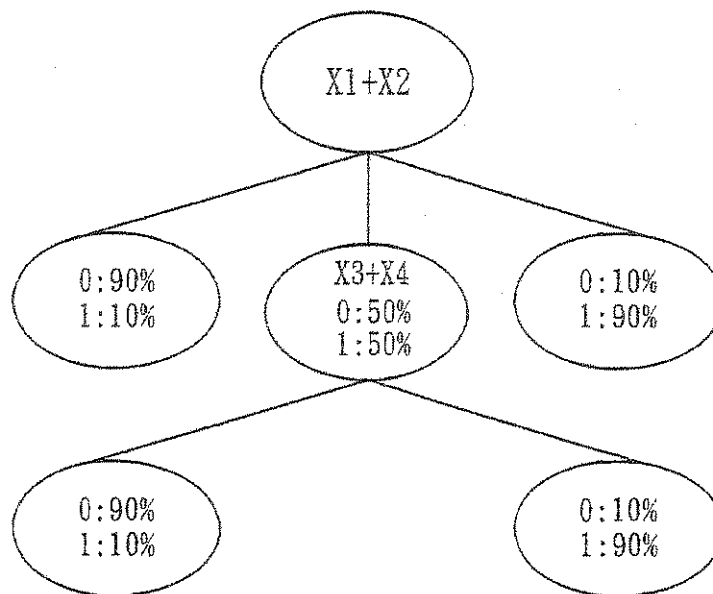

FIG. 8a

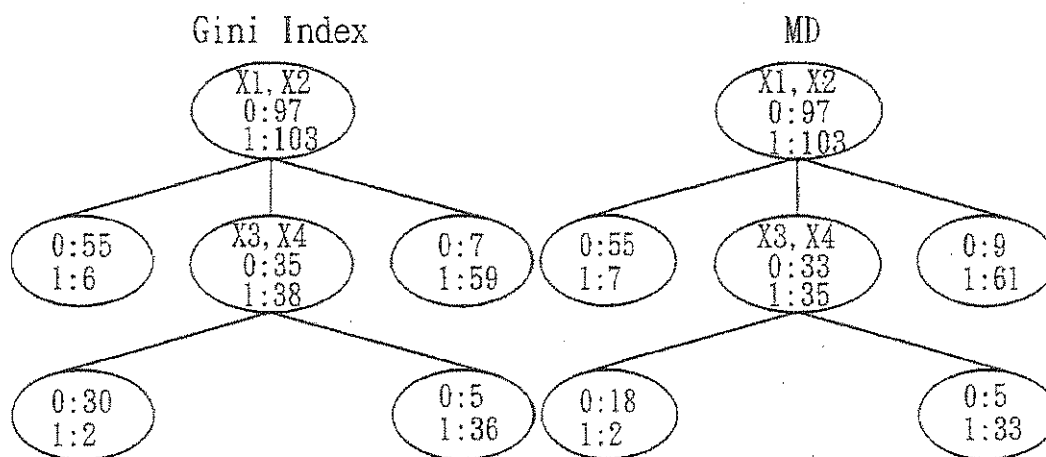

FIG. 8b

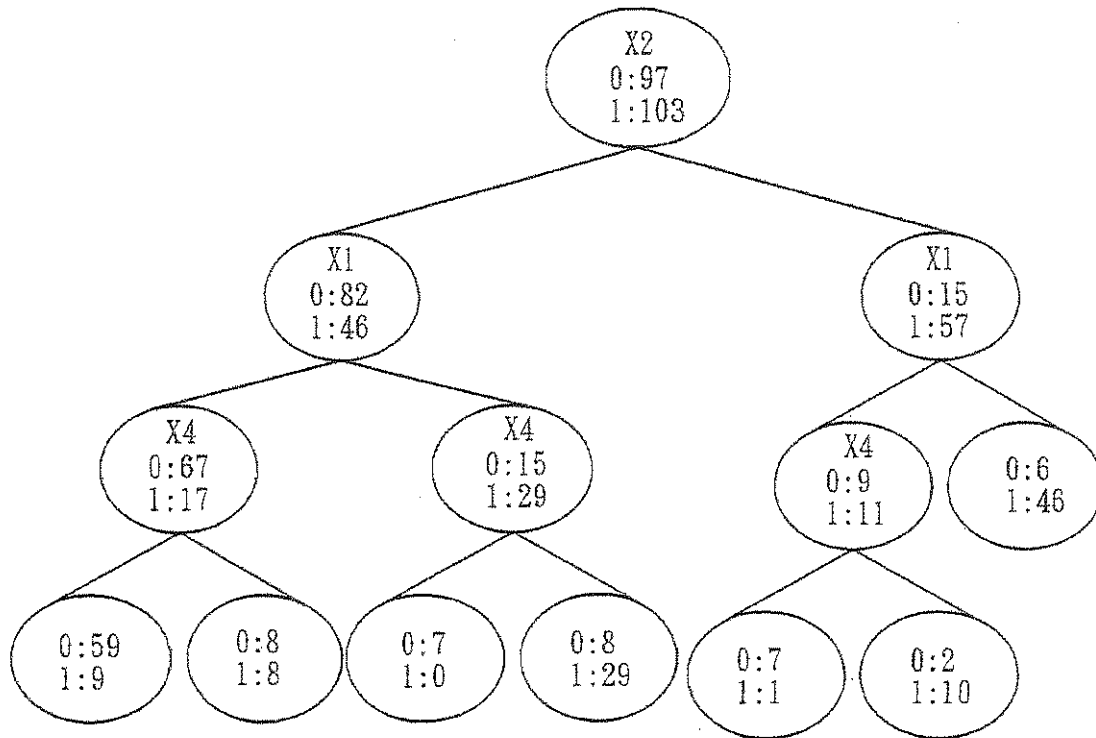

FIG. 8c

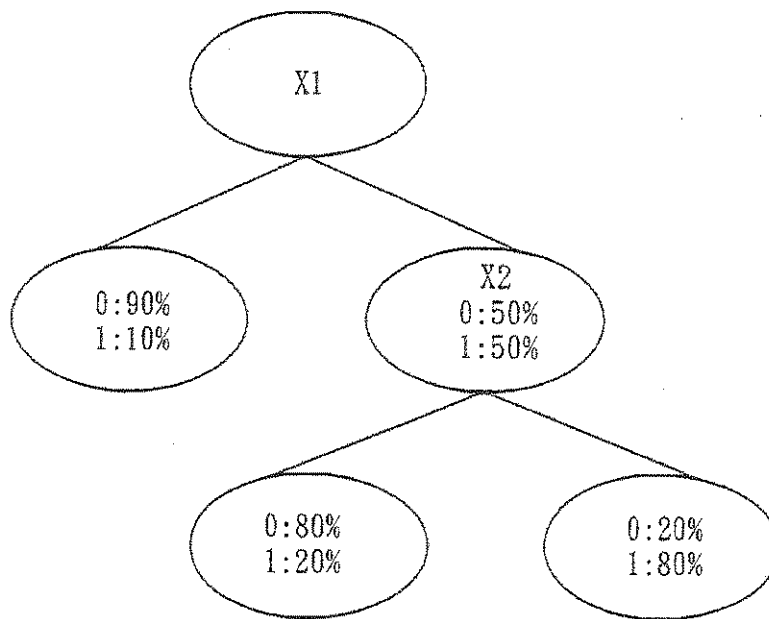

FIG. 9a

FIG. 9b

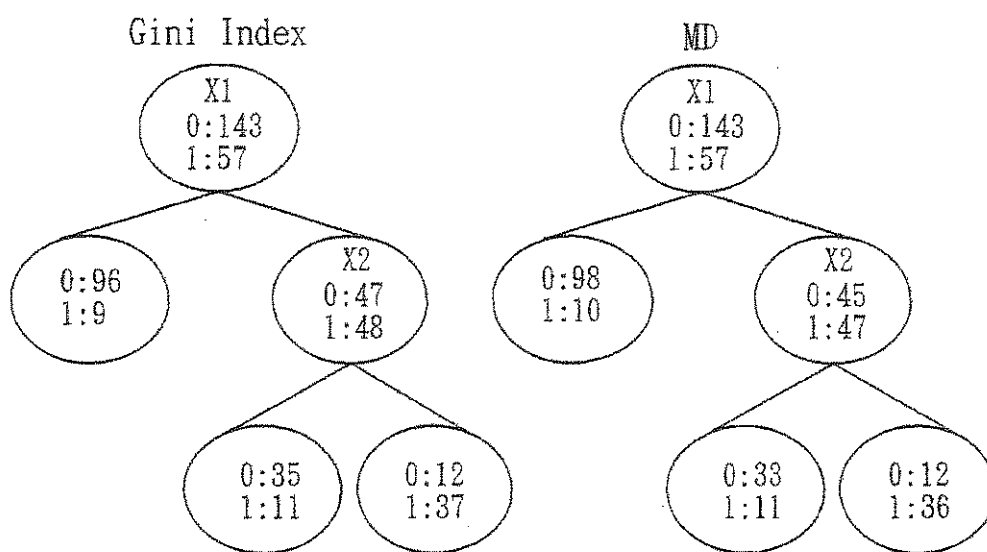

FIG. 9c

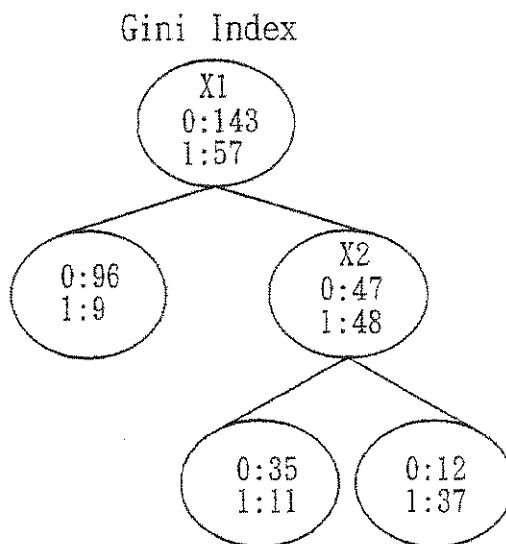

FIG. 9d

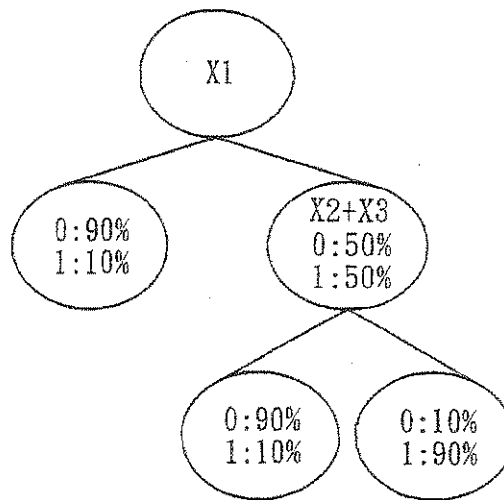

FIG. 10a

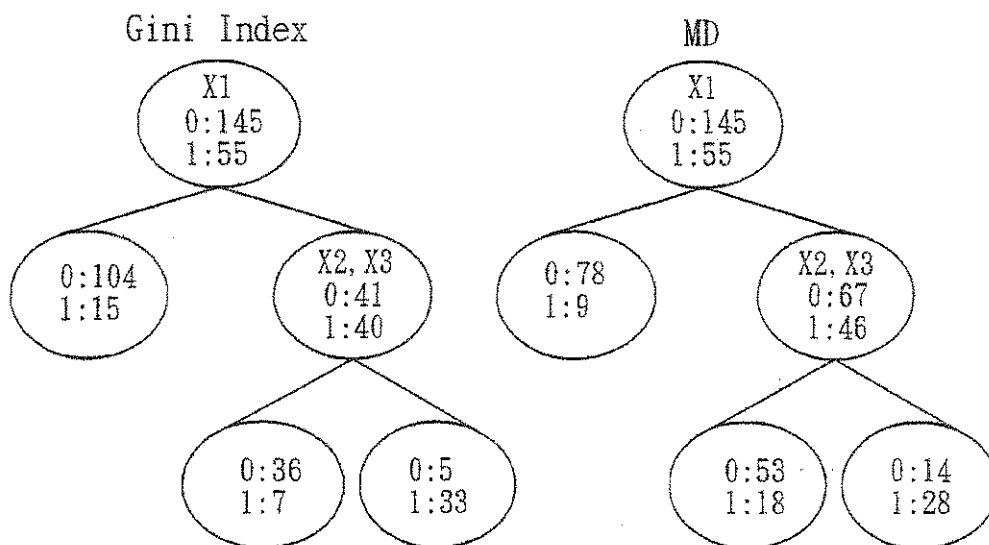

FIG. 10b

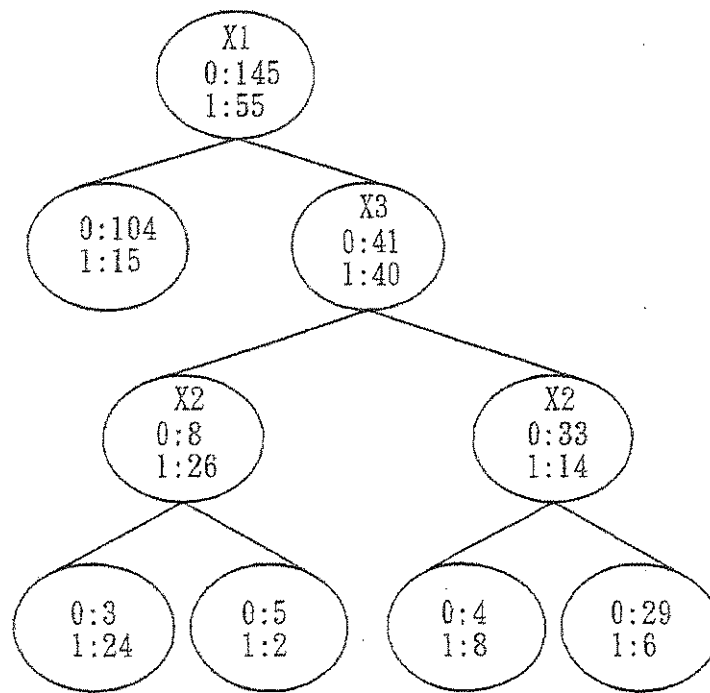

FIG. 10c

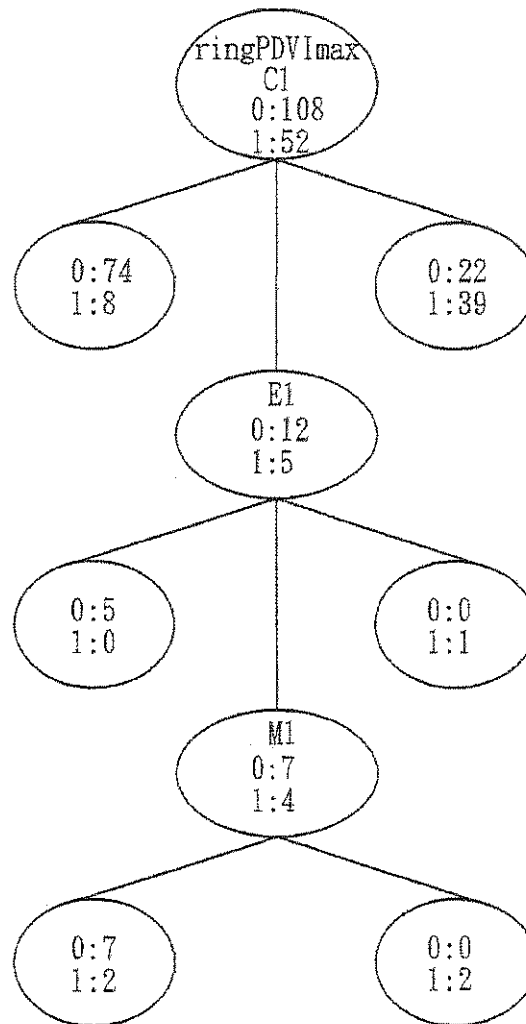

FIG. 11a

Layer 1: ringPDVImax, CI, RMV

Layer 2: VeinPDVImax

Layer 3: Correlation Y, VeinCentralVImax

Layer 4: CI3

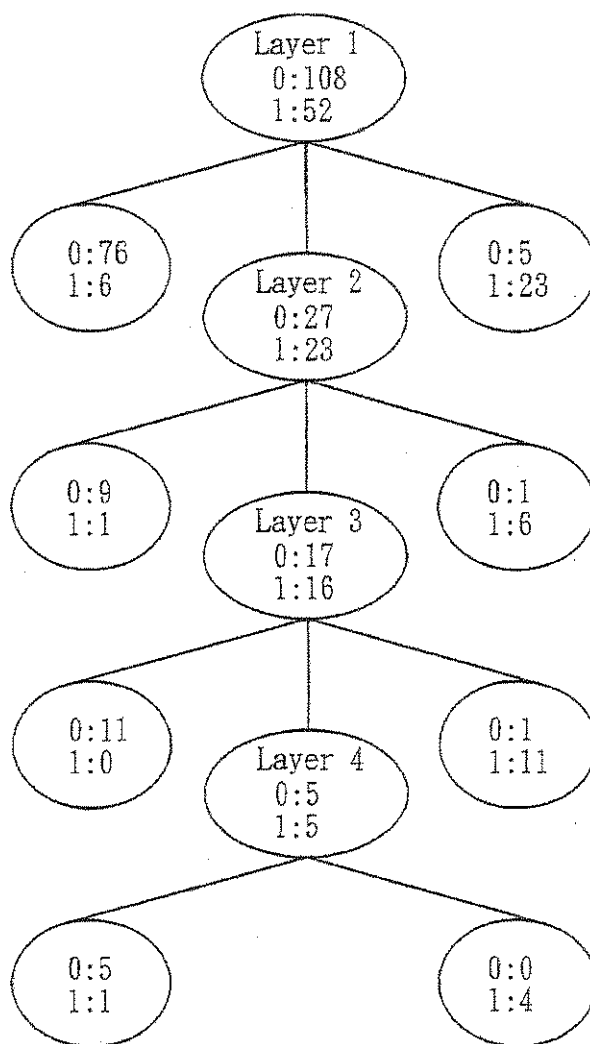

FIG. 11b

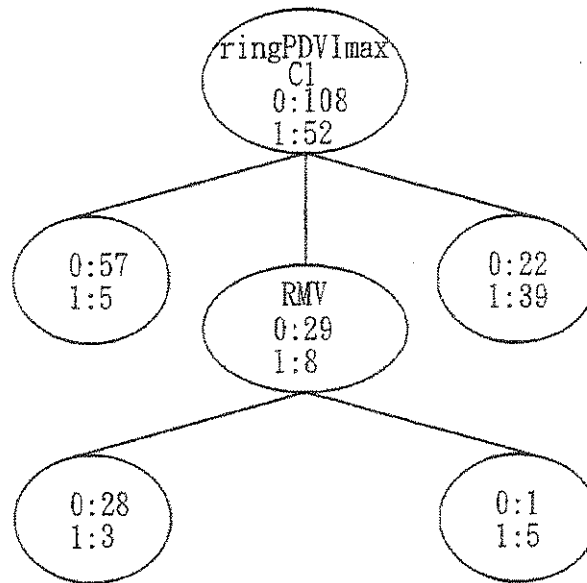

FIG. 11c

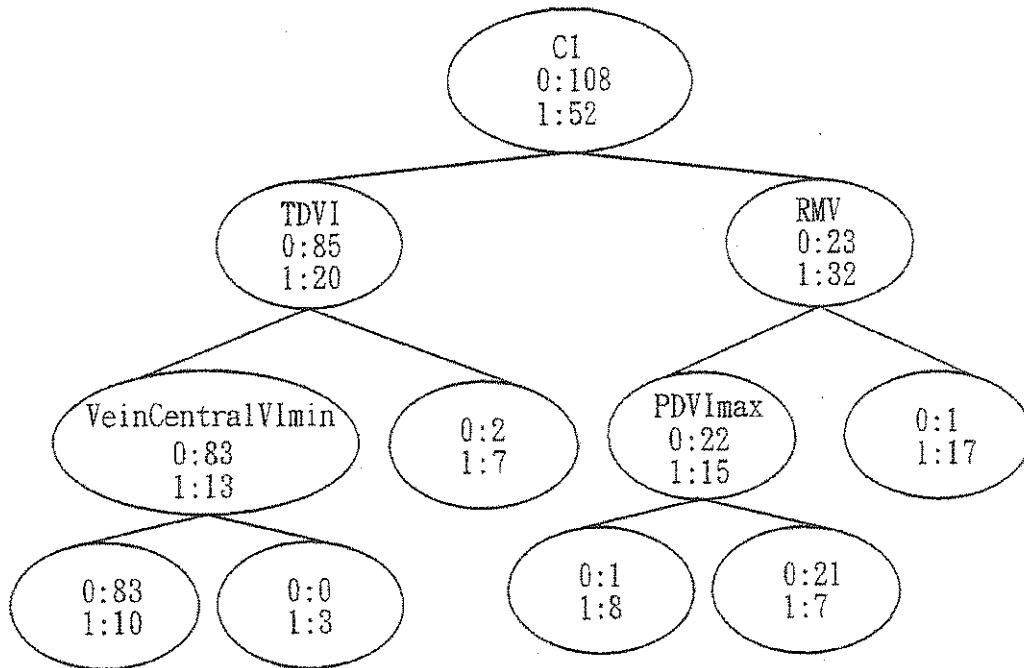

FIG. 11d