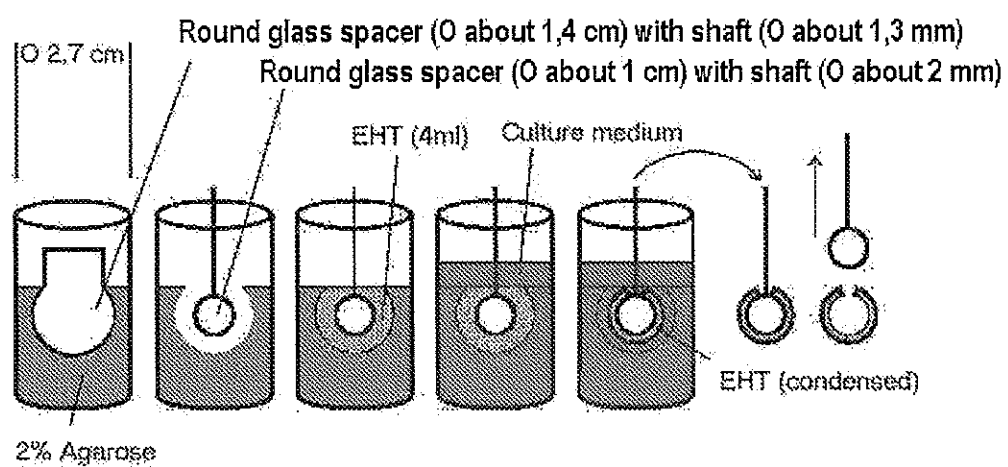


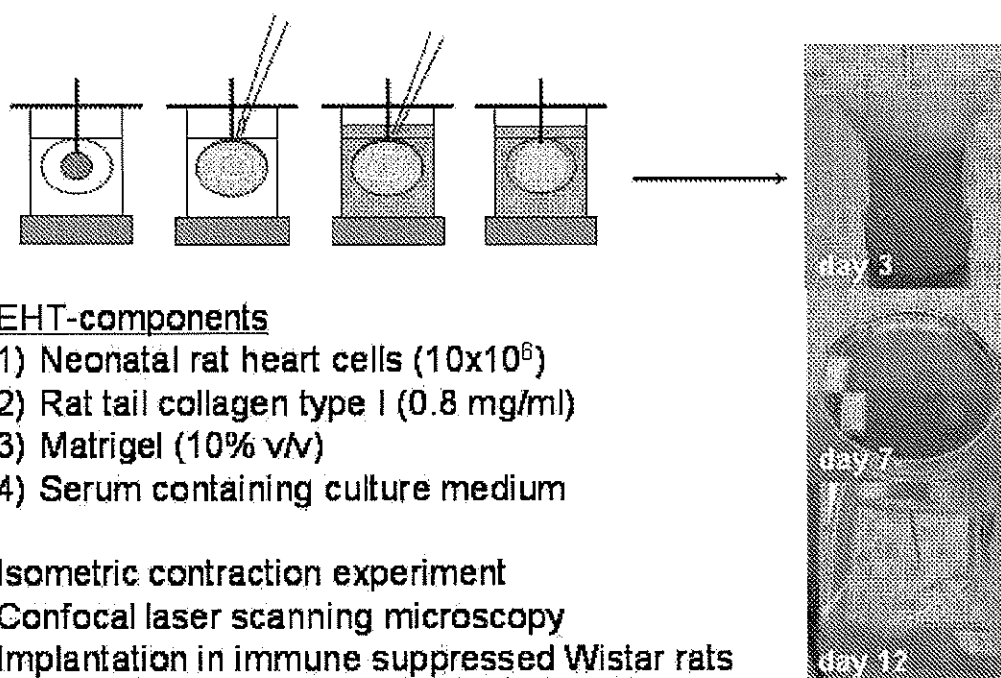
1/6

Fig. 1



2/6

Fig. 2



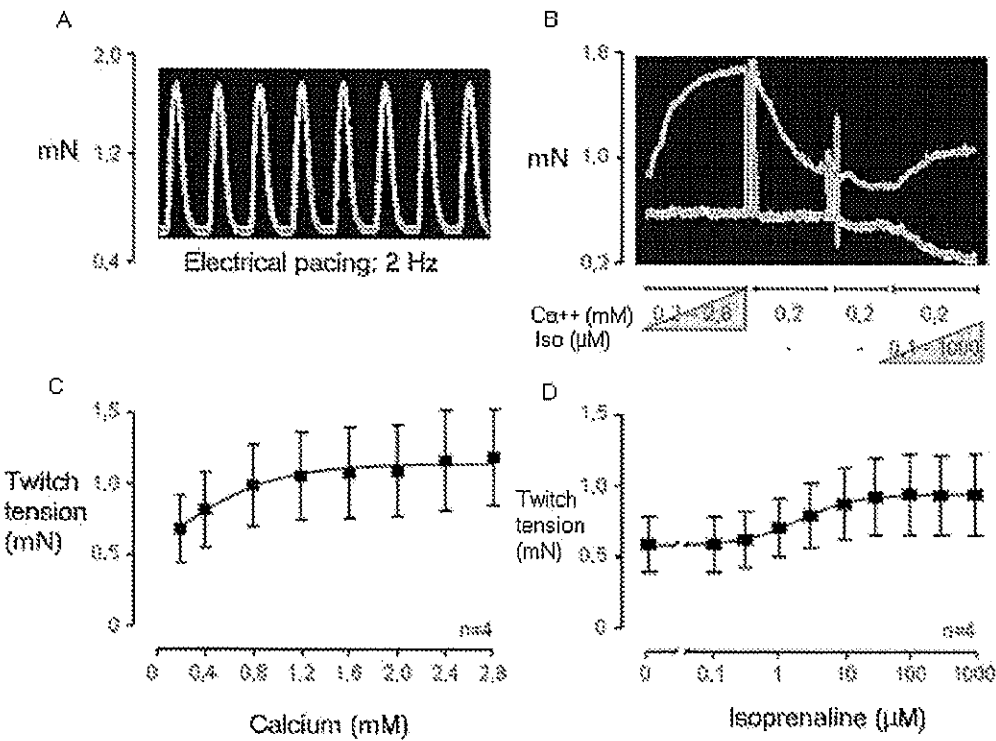
3/6

Fig. 3



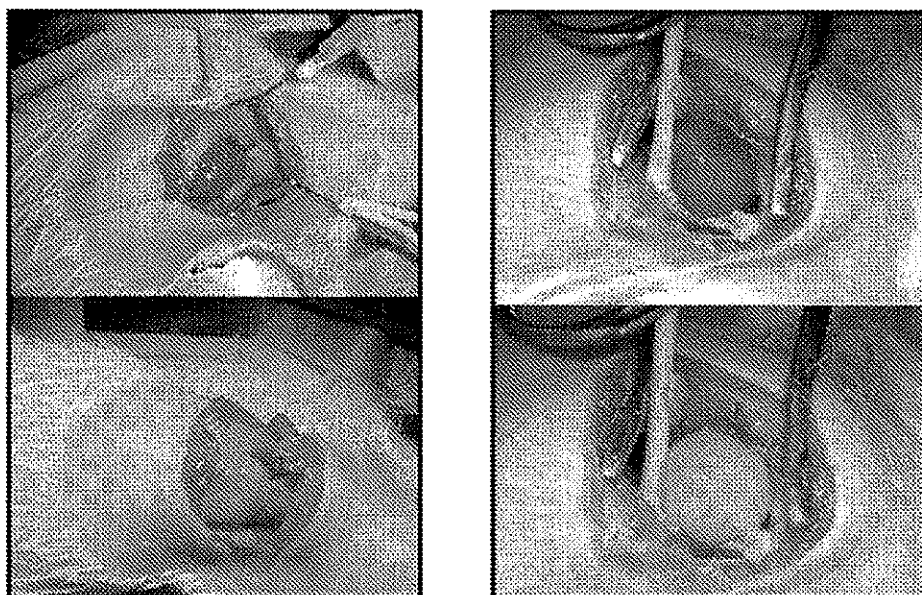
A) Heart of a neonatal rat C) Spheroidal EHT
B) EHT D) Heart of an adult rat

Fig. 4



5/6

Fig. 5



6/6

Fig. 6

