

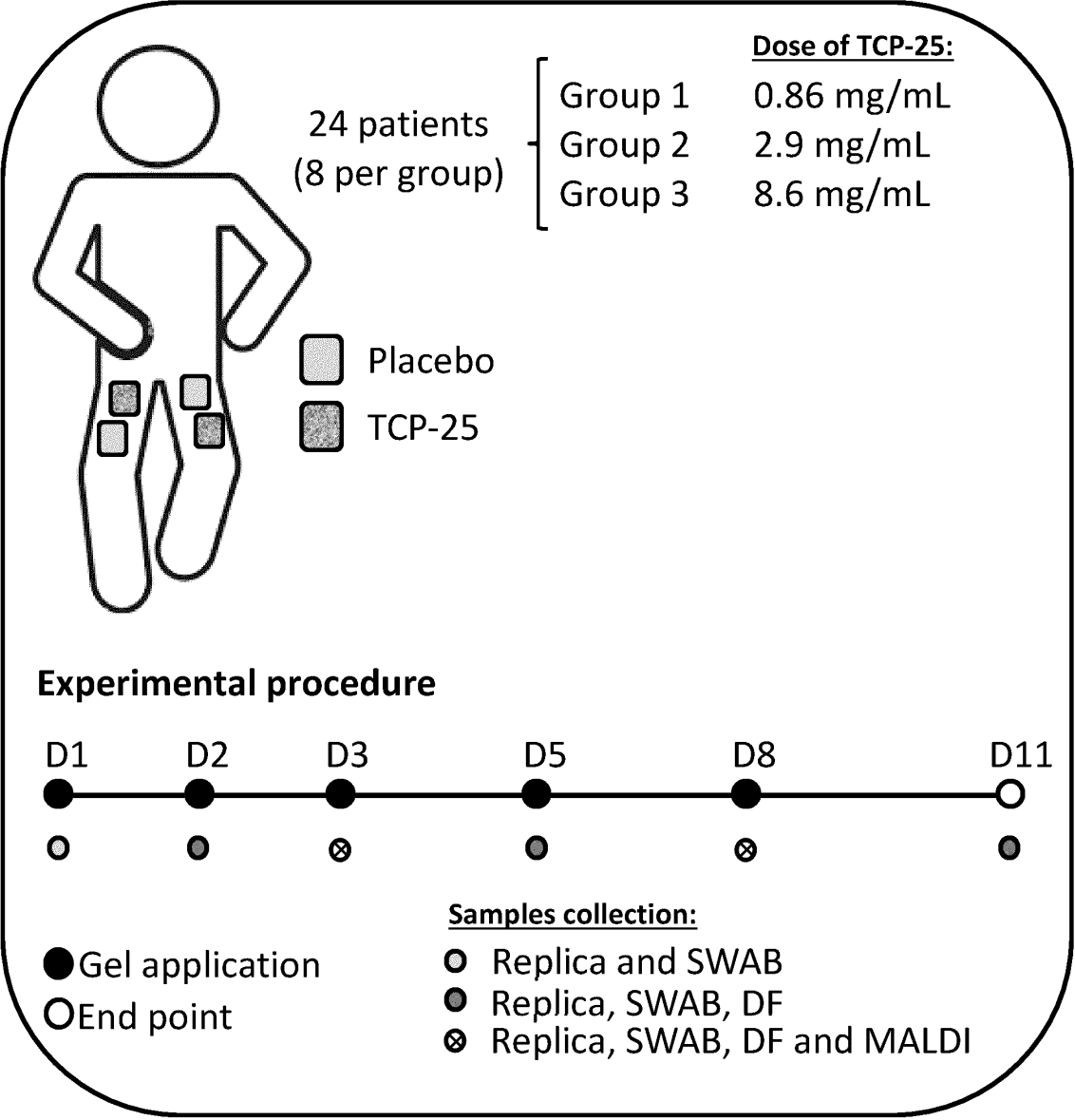
FIG. 1



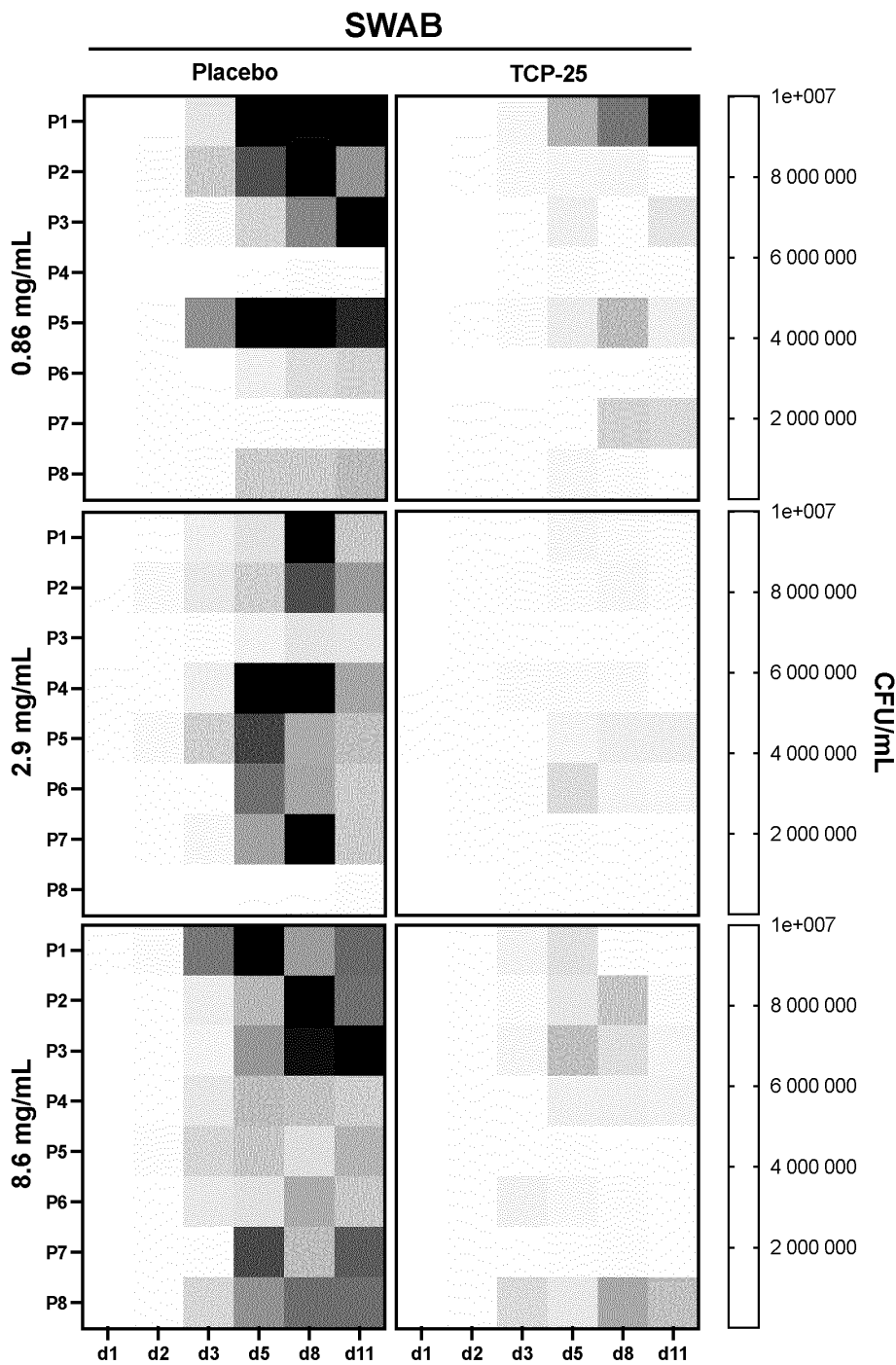

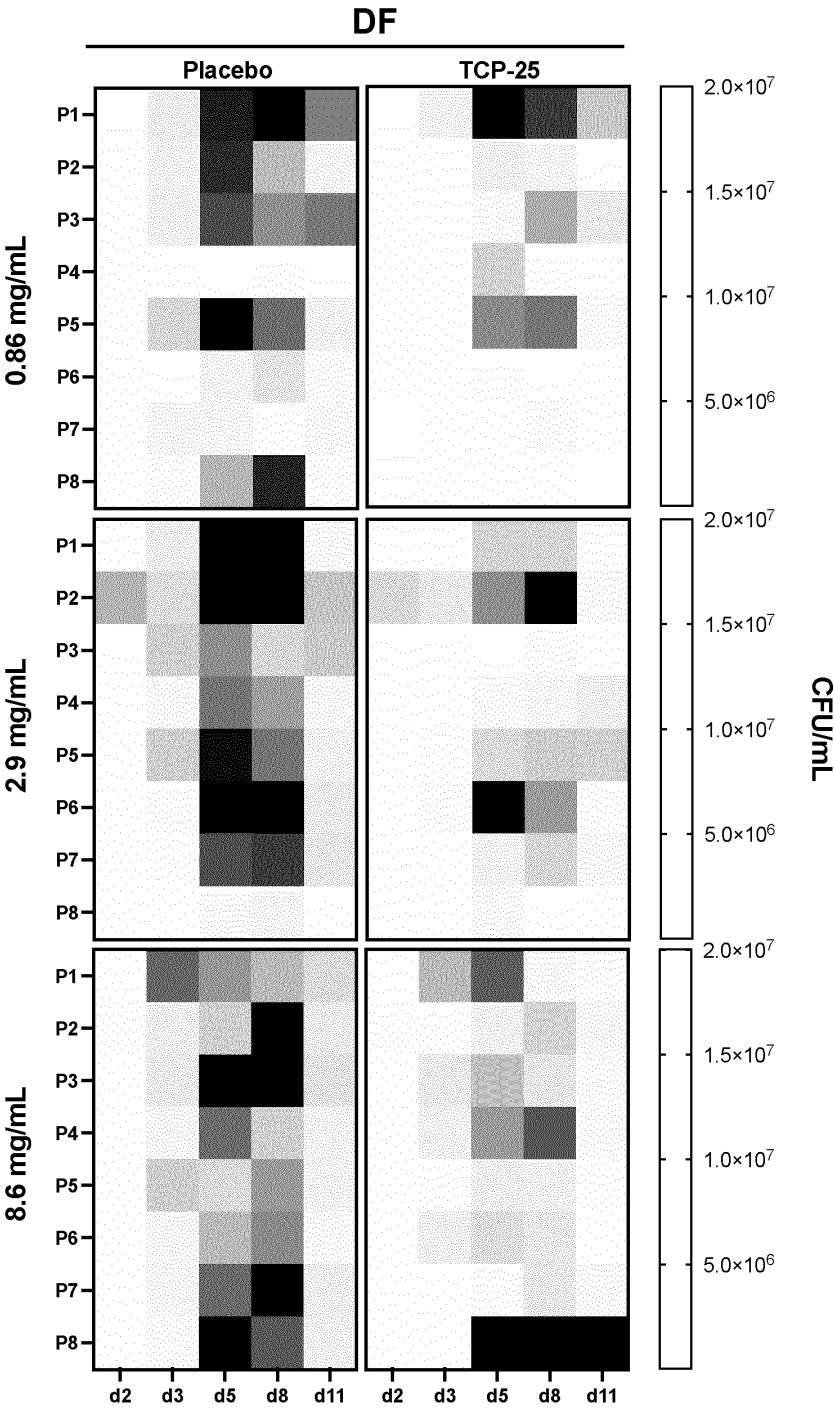

FIG. 2, continued

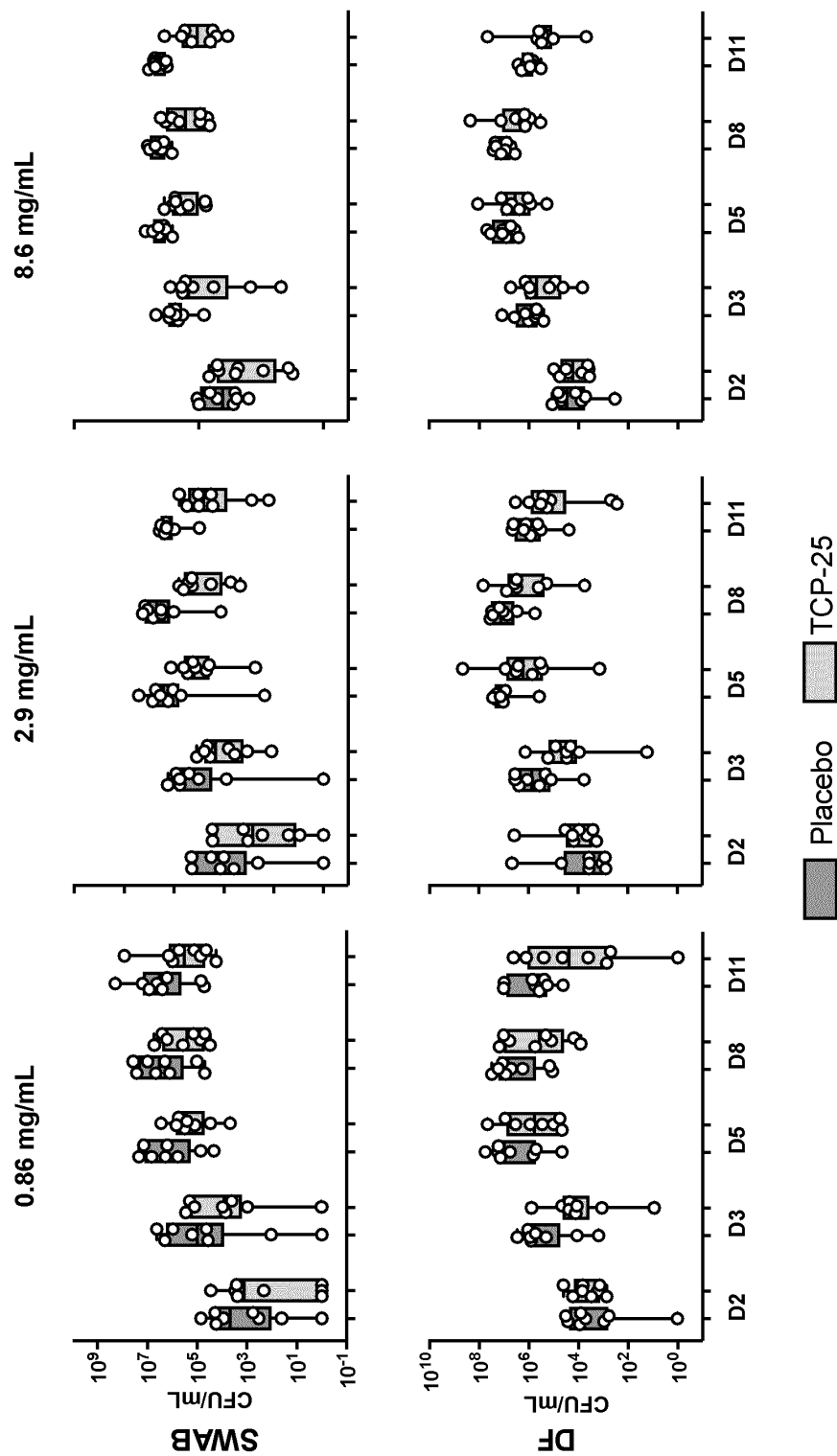

FIG. 3

FIG. 4

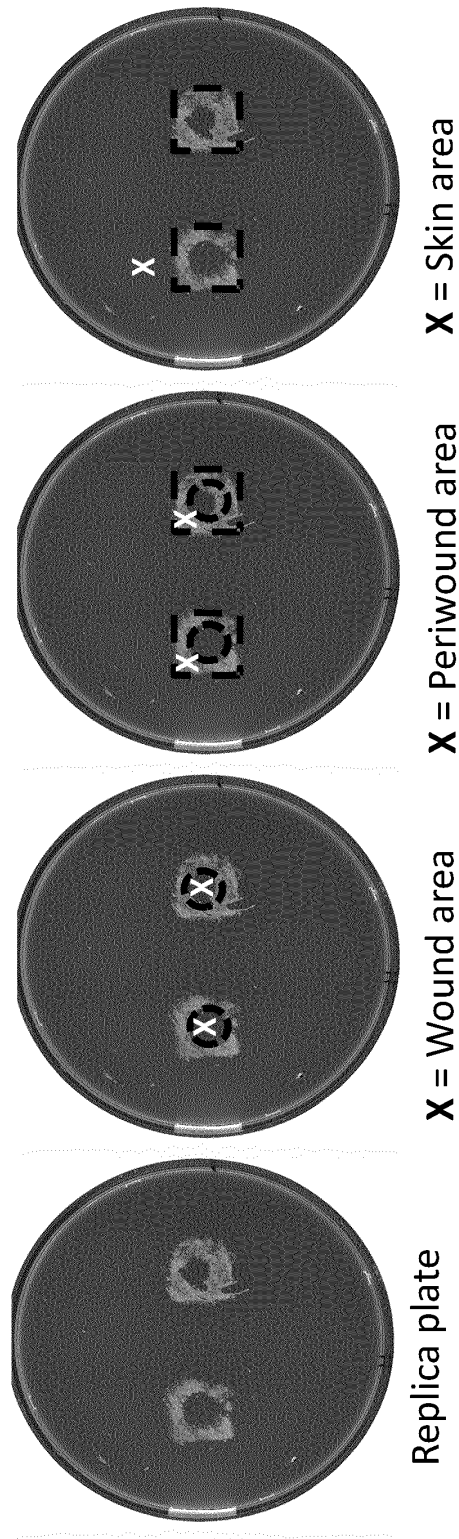

FIG. 5

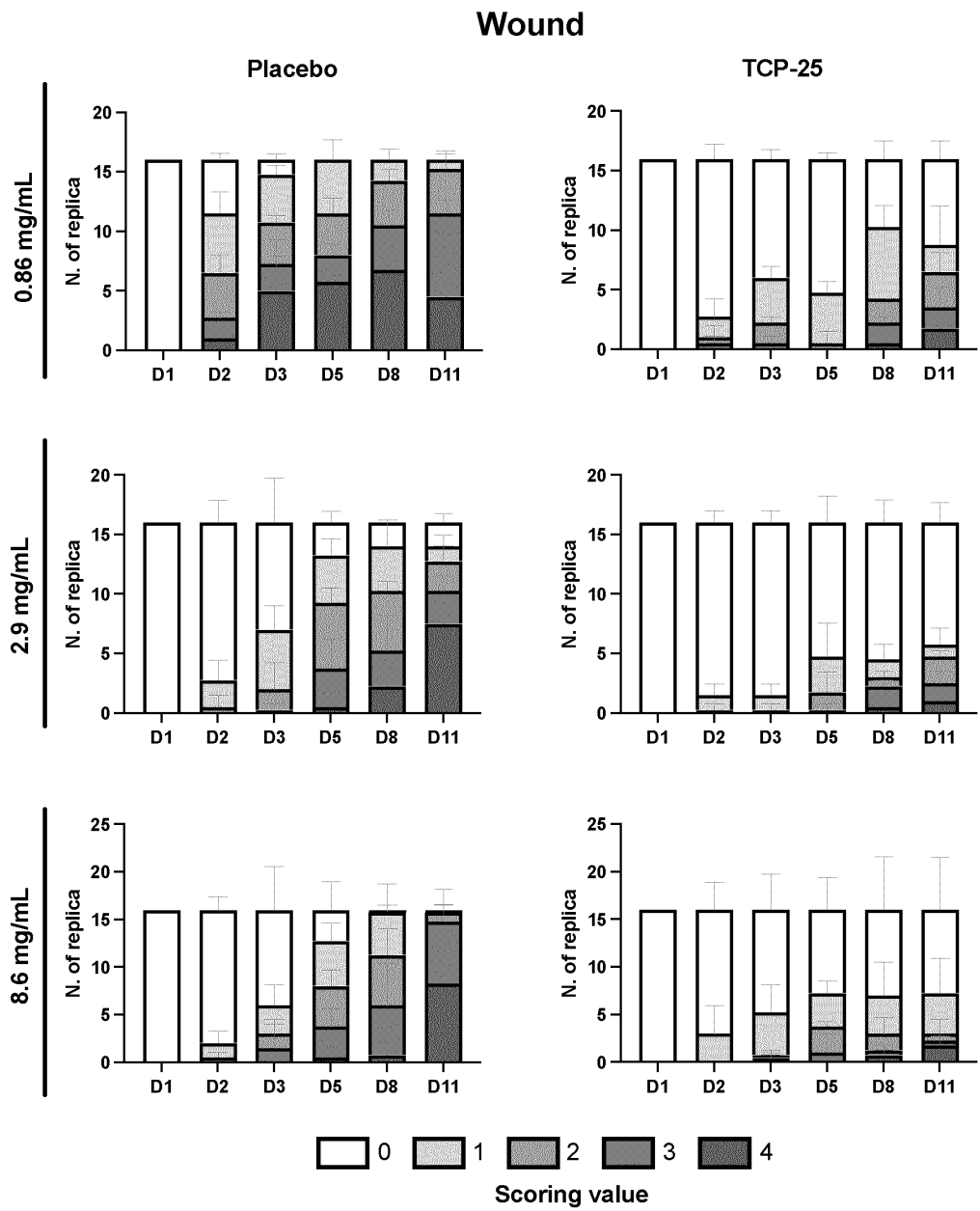

FIG. 6A

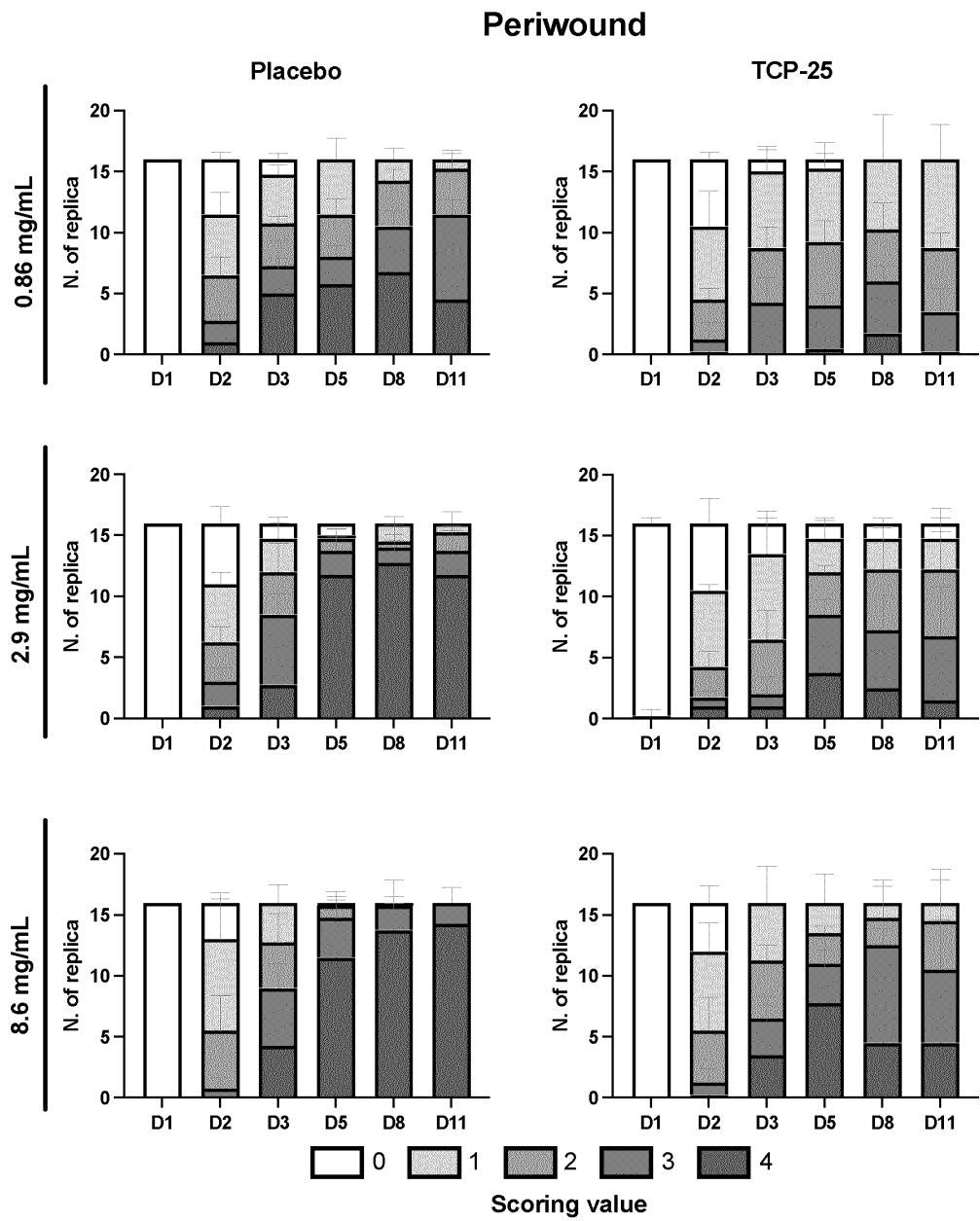

FIG. 6B

Skin

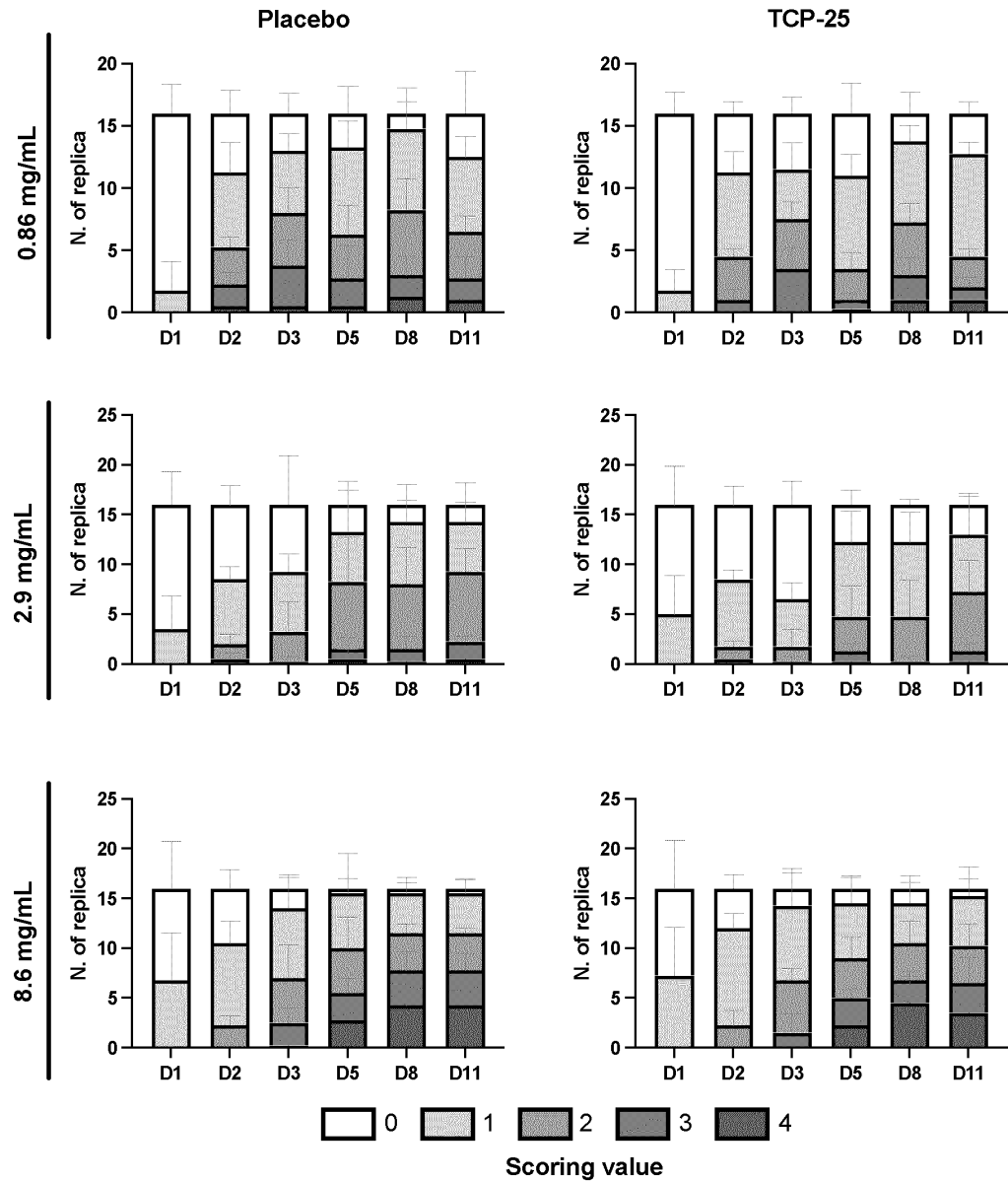

FIG. 6C

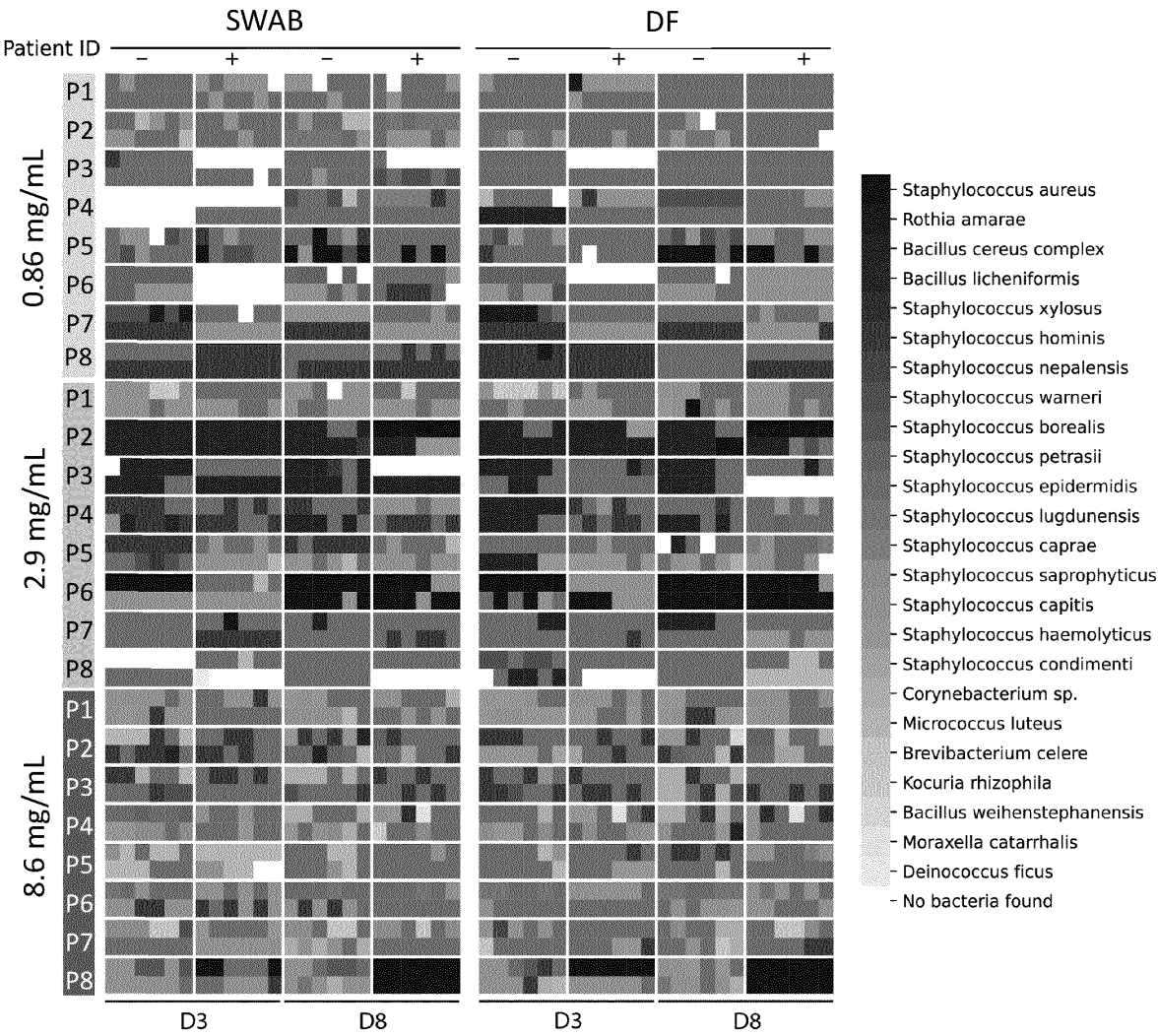

FIG. 7

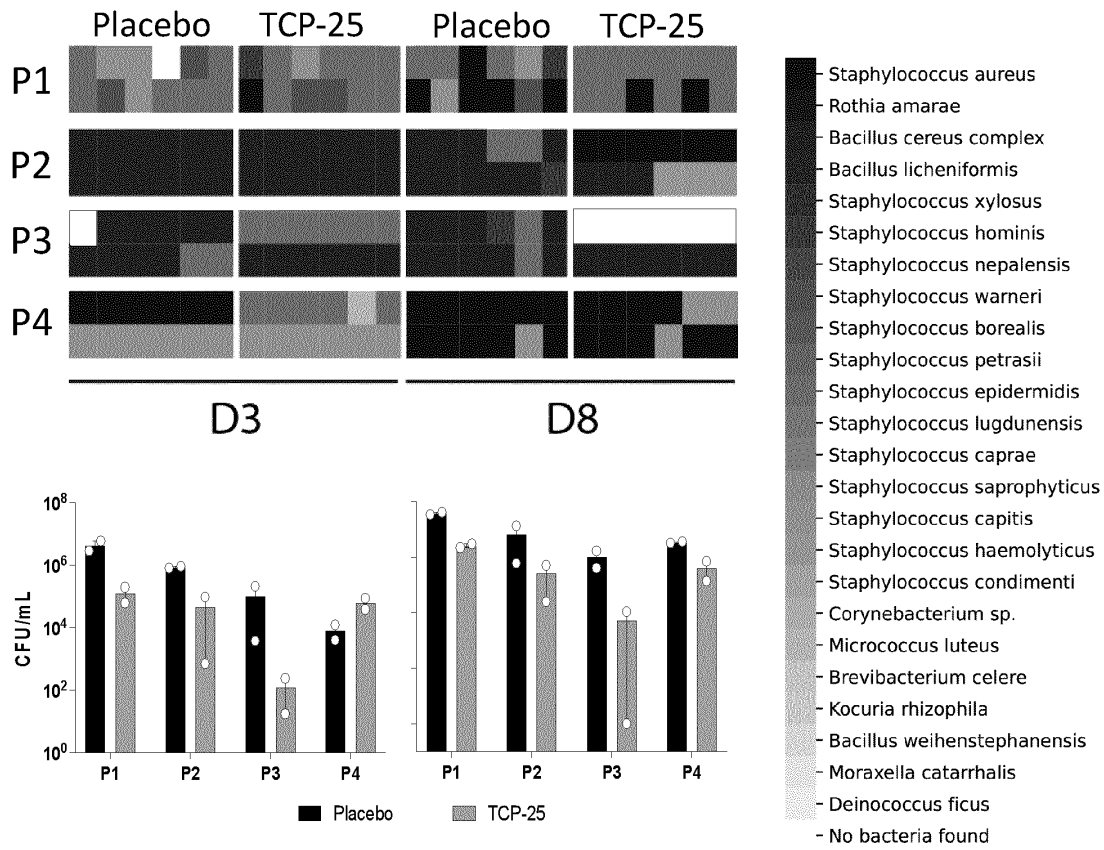

FIG. 8

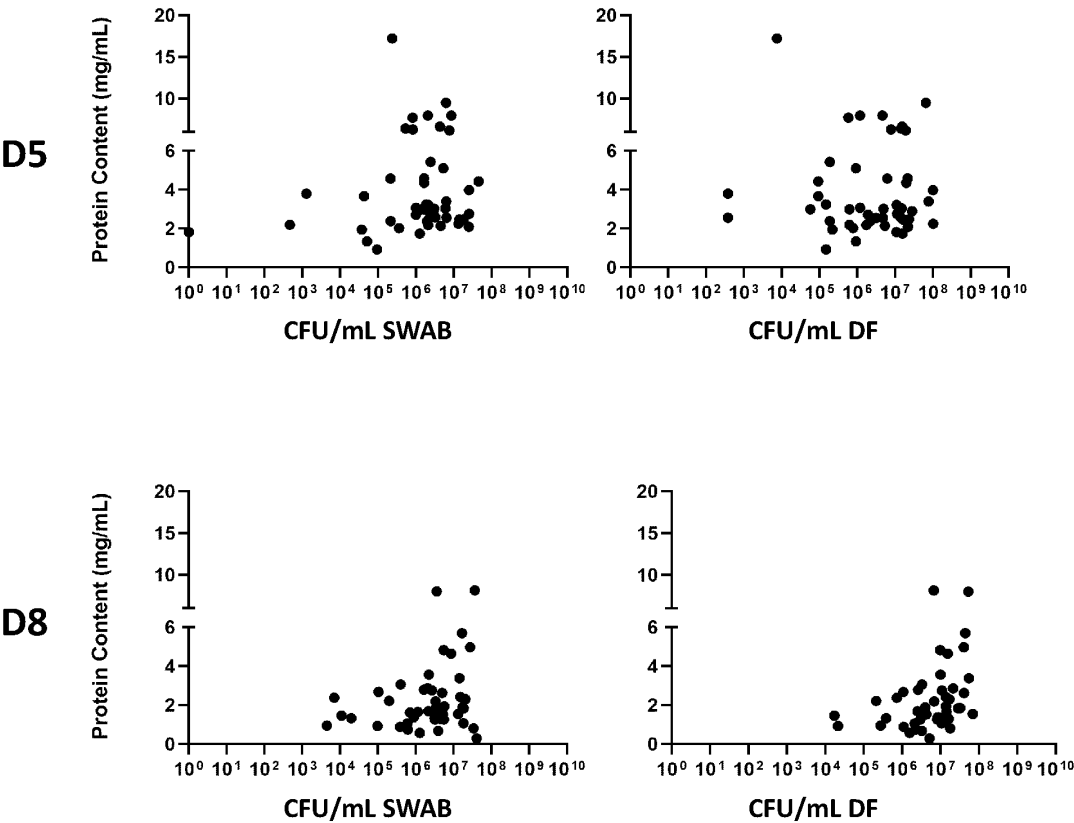

FIG. 9

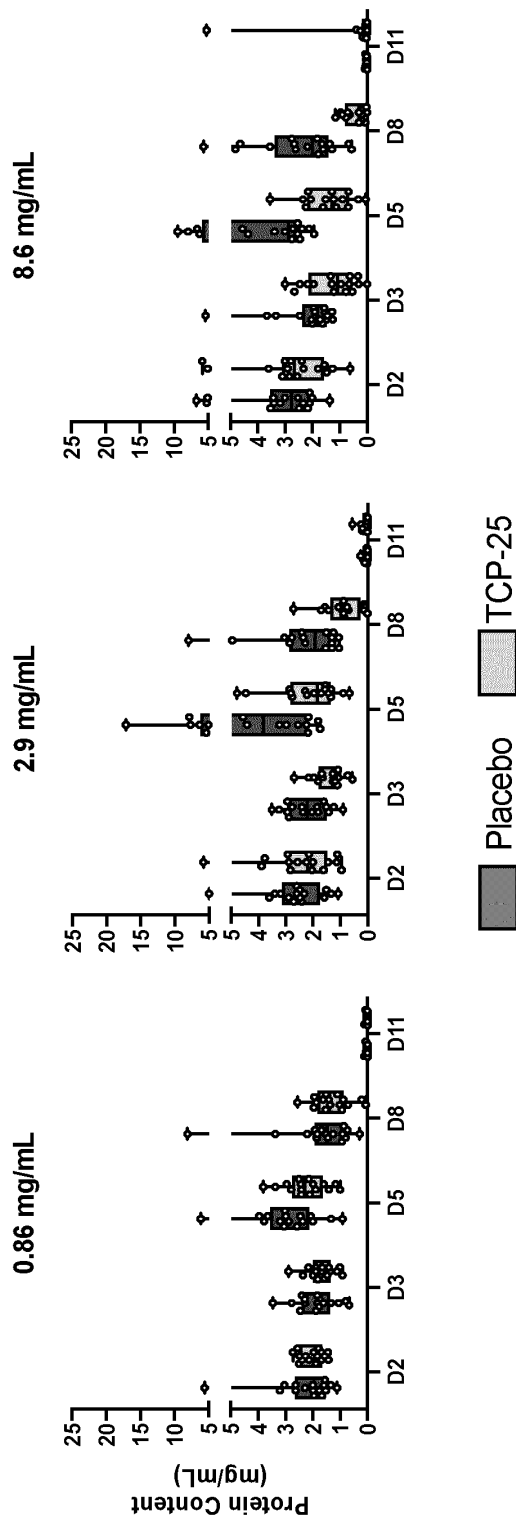

FIG. 10

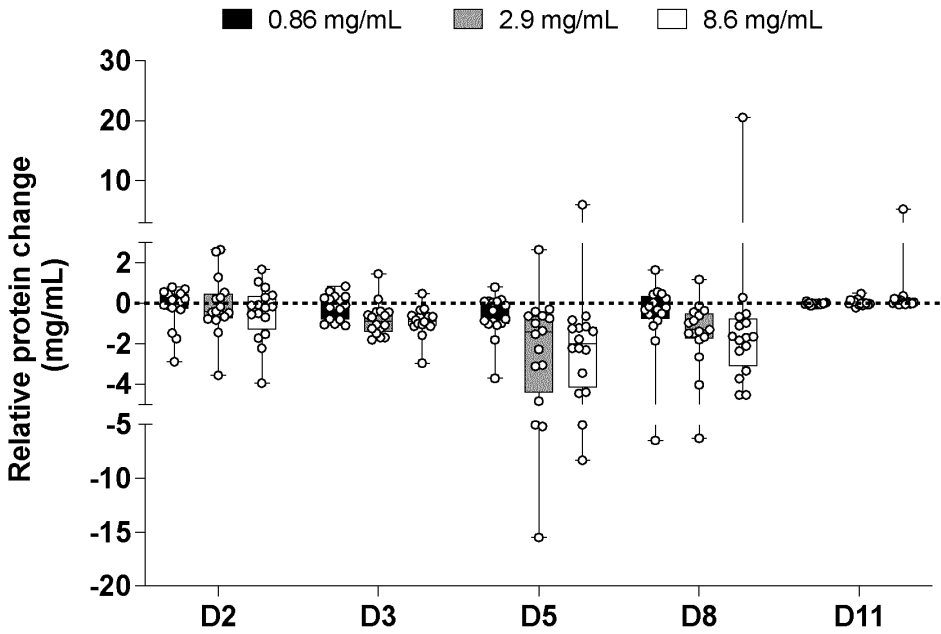

FIG. 11

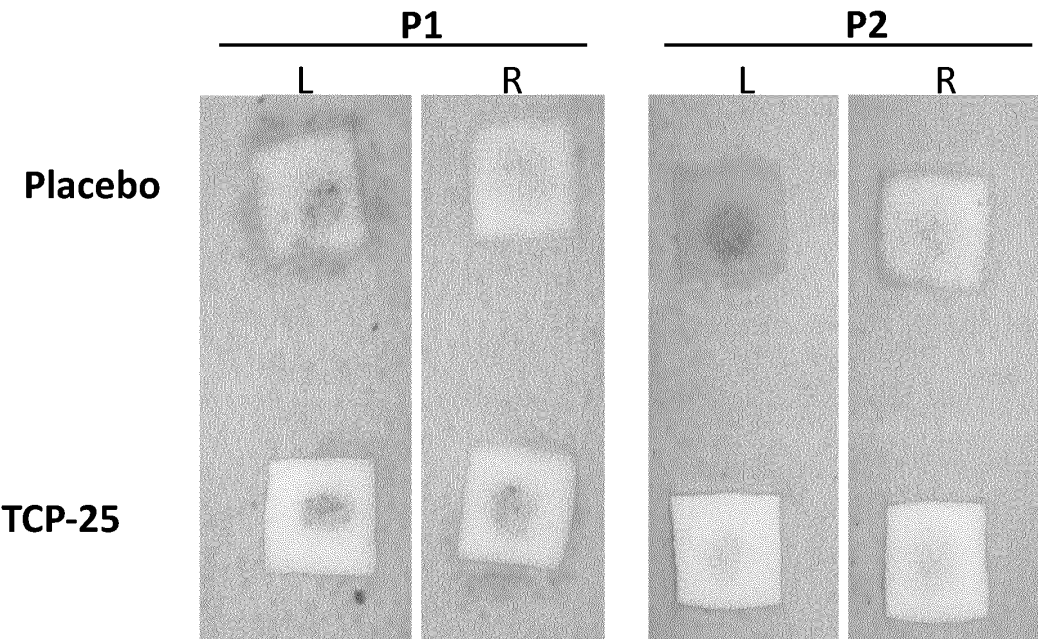

FIG. 12

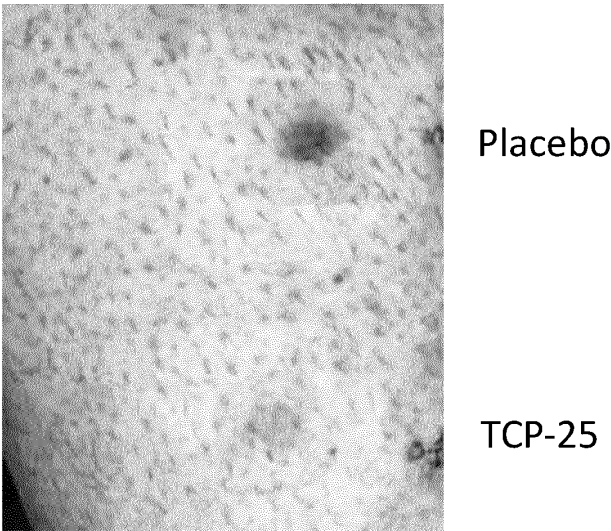

FIG. 13

Scarring after 3 weeks



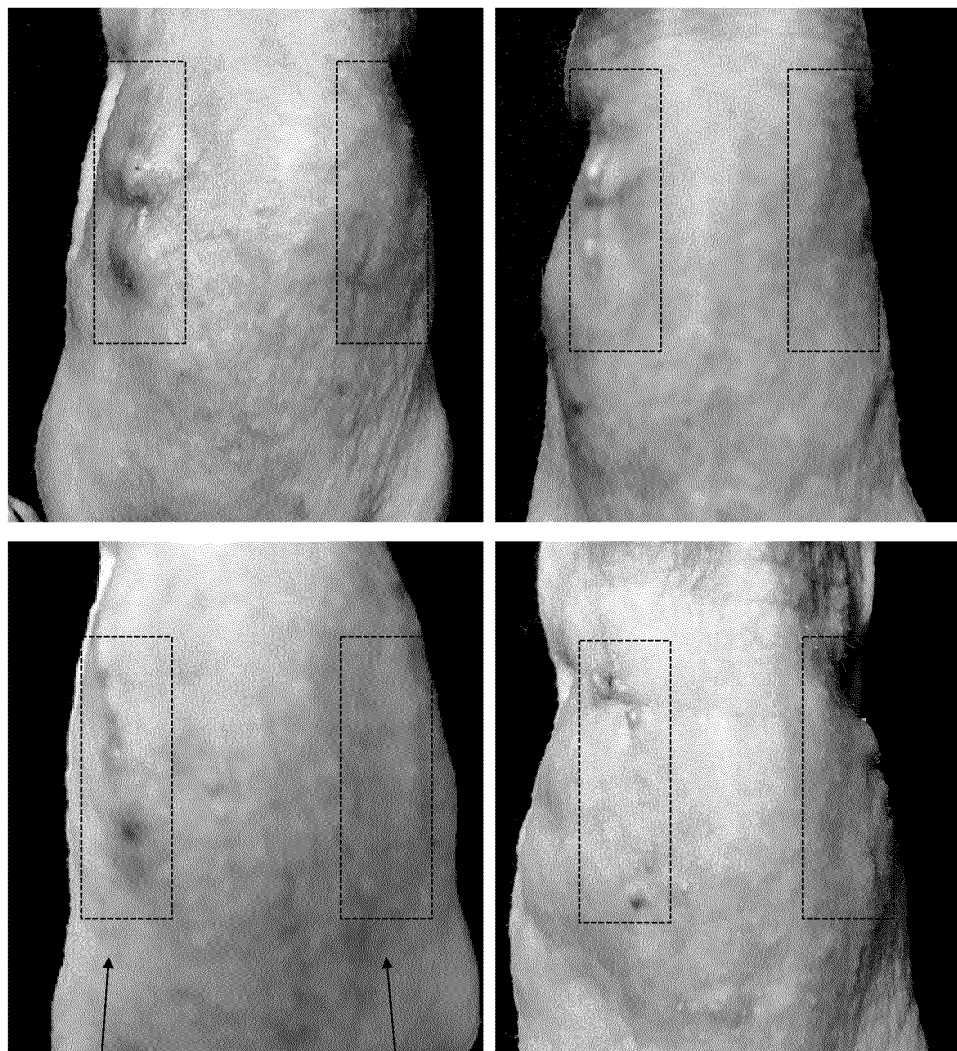

Suture infected
with *S. aureus*

TCP-25 coated suture
+ *S. aureus*

FIG. 14

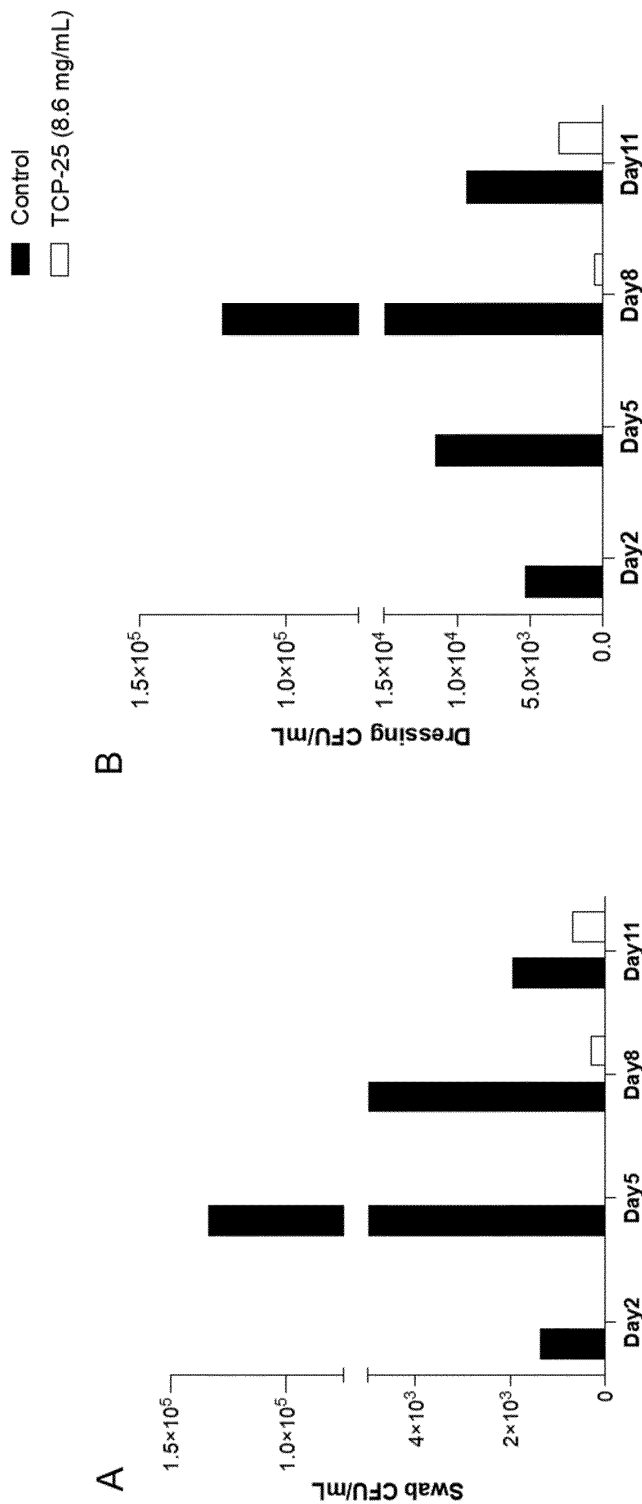

FIG. 15

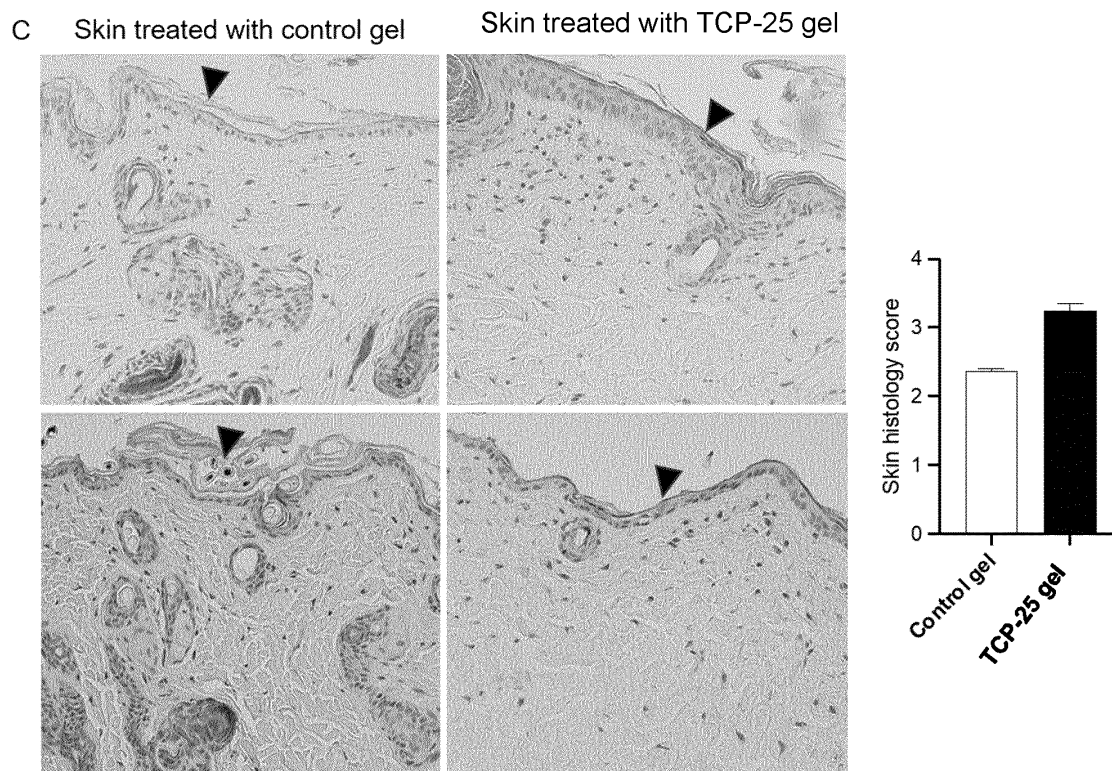

FIG. 15, continued



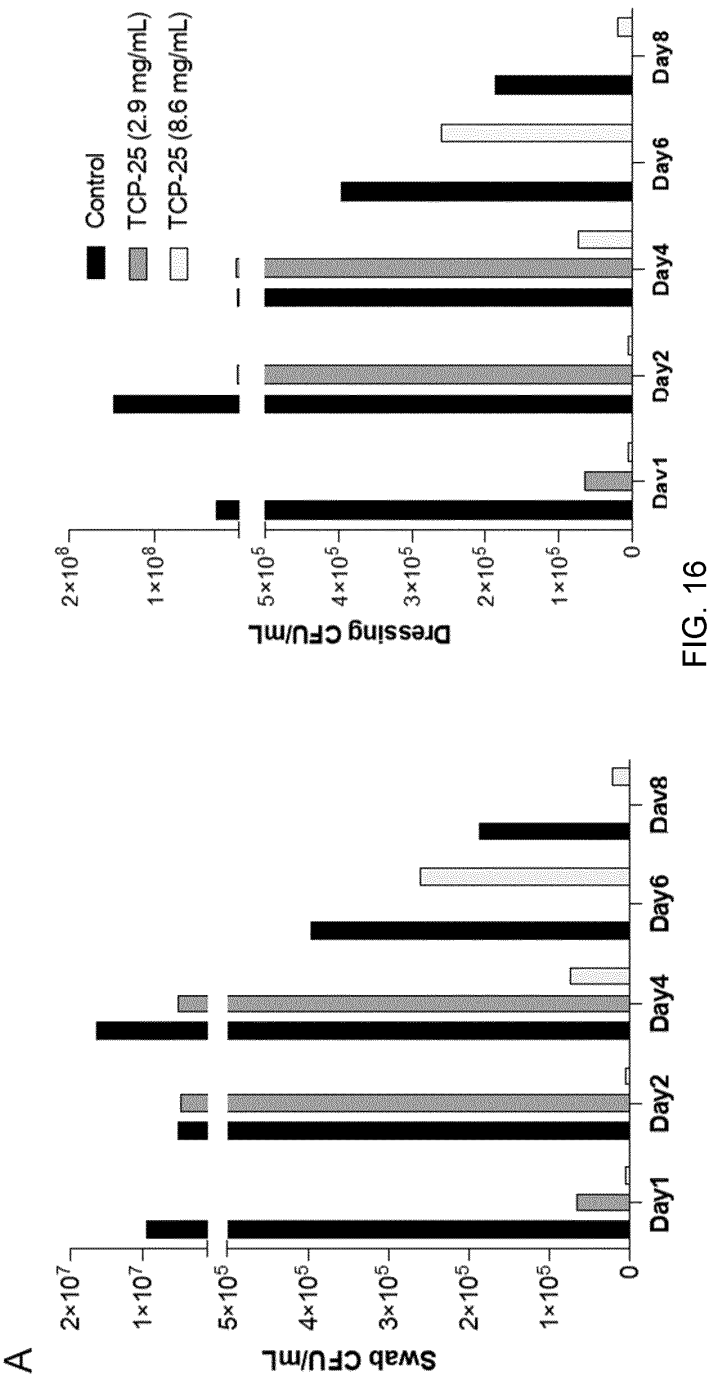

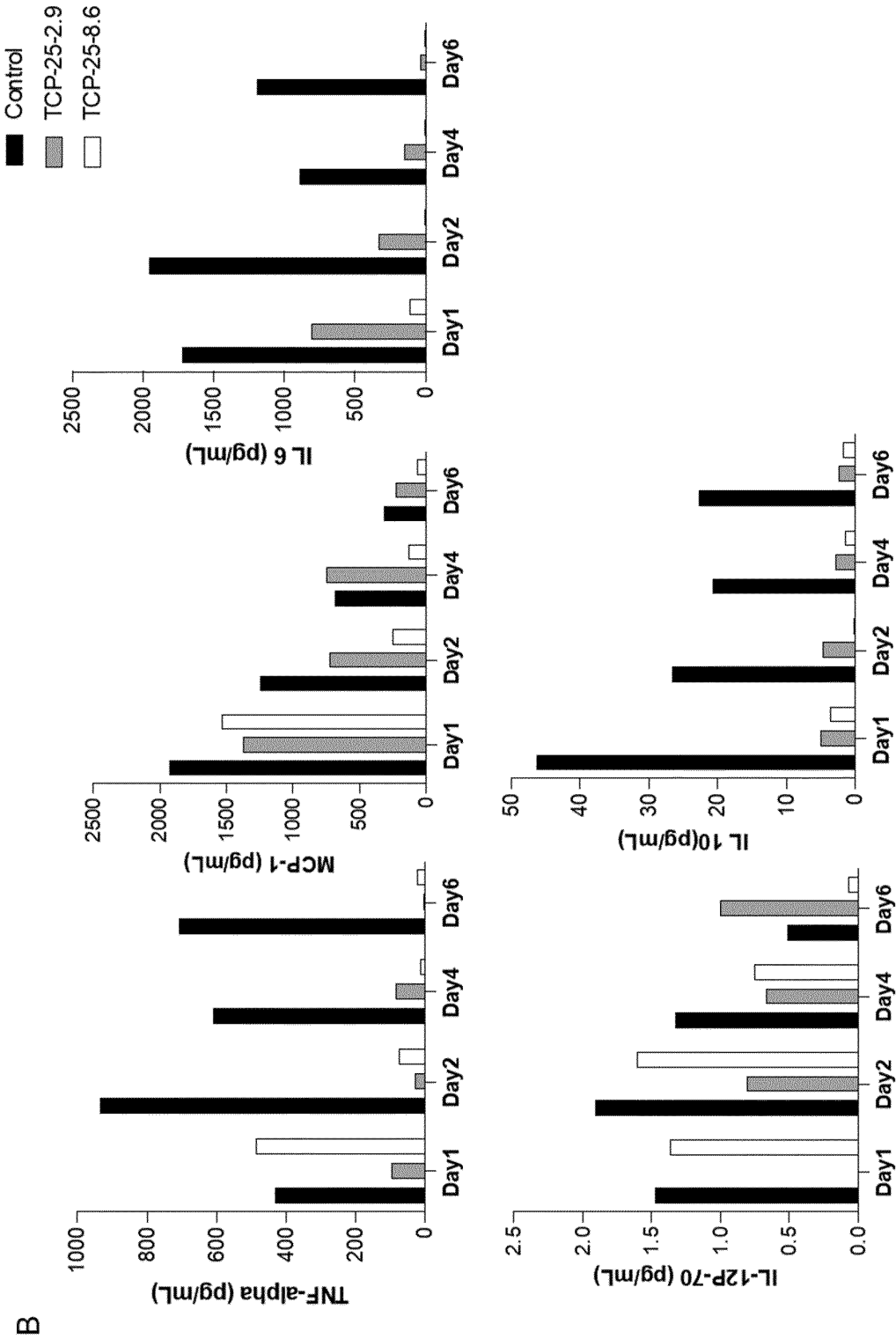

FIG. 16, continued

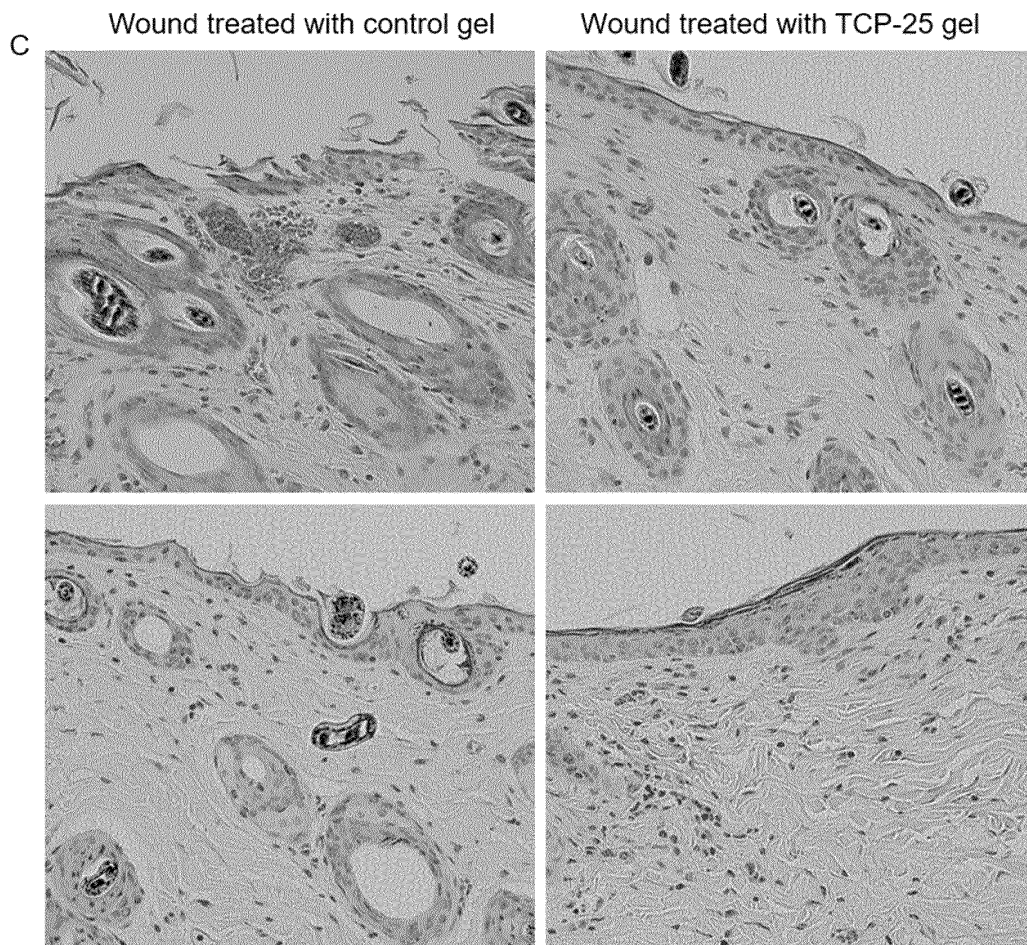

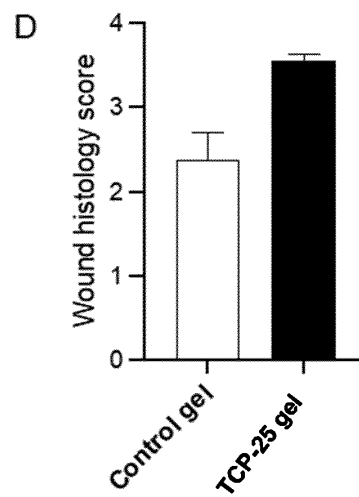

FIG. 16, continued

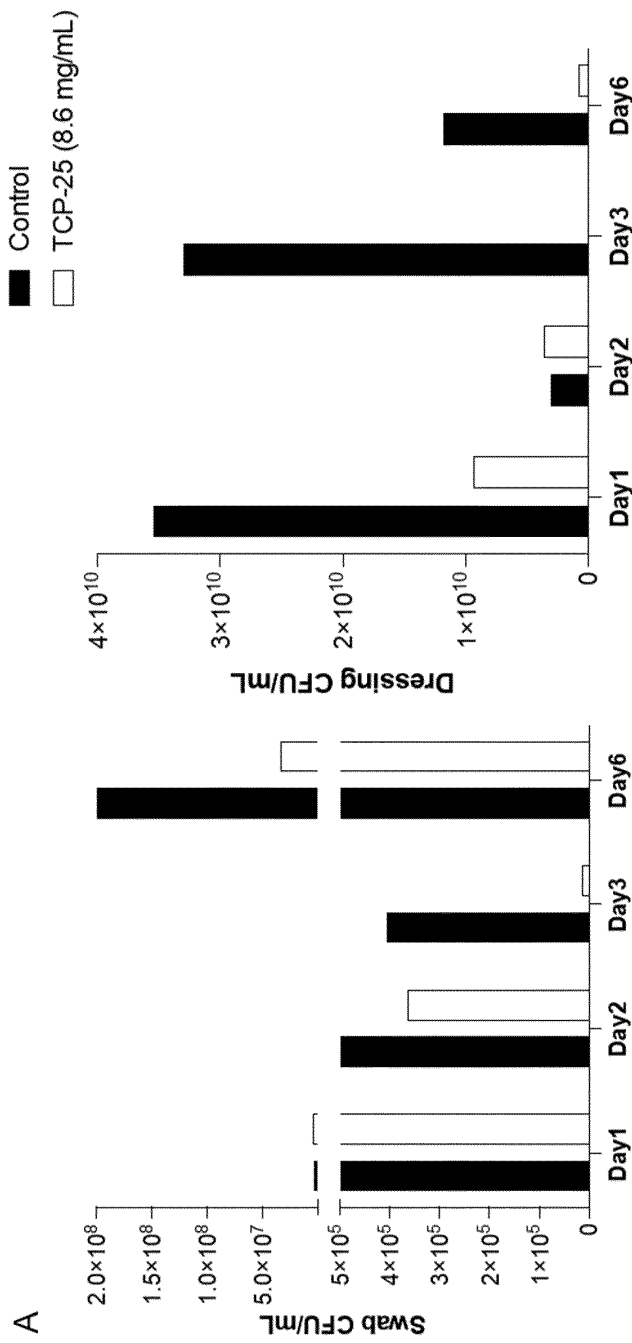

FIG. 17

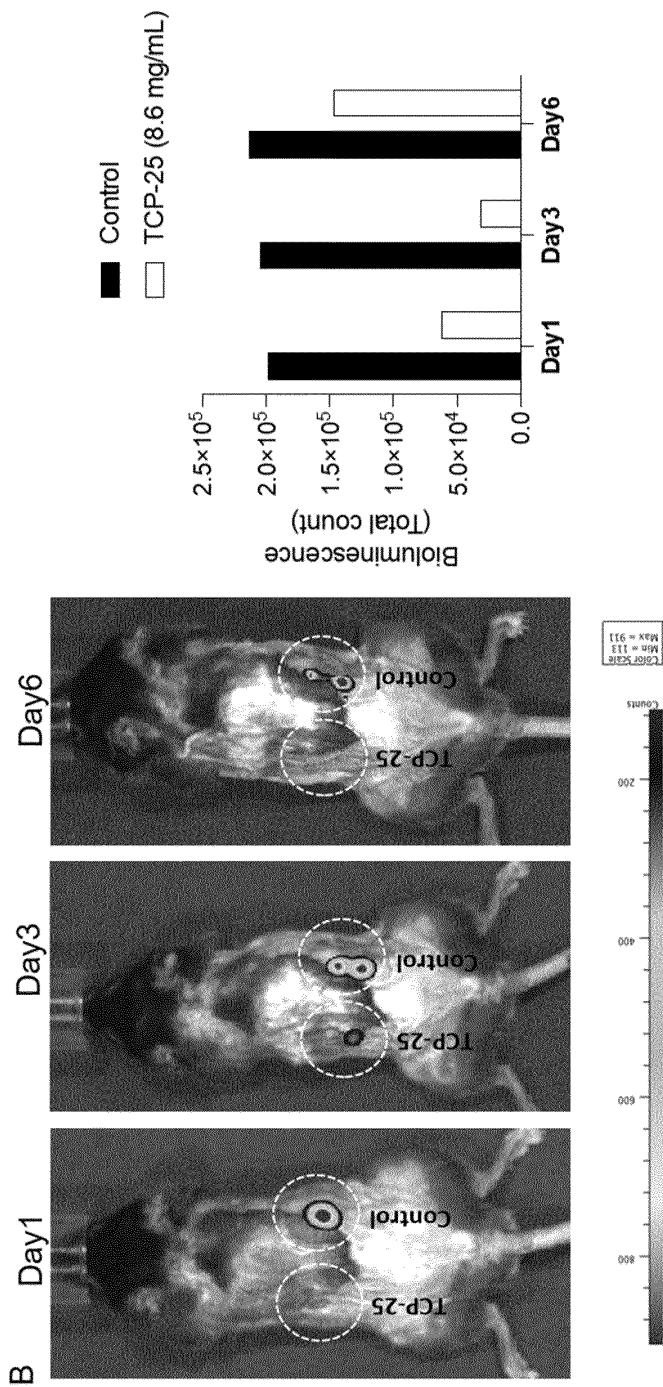

FIG. 17, continued

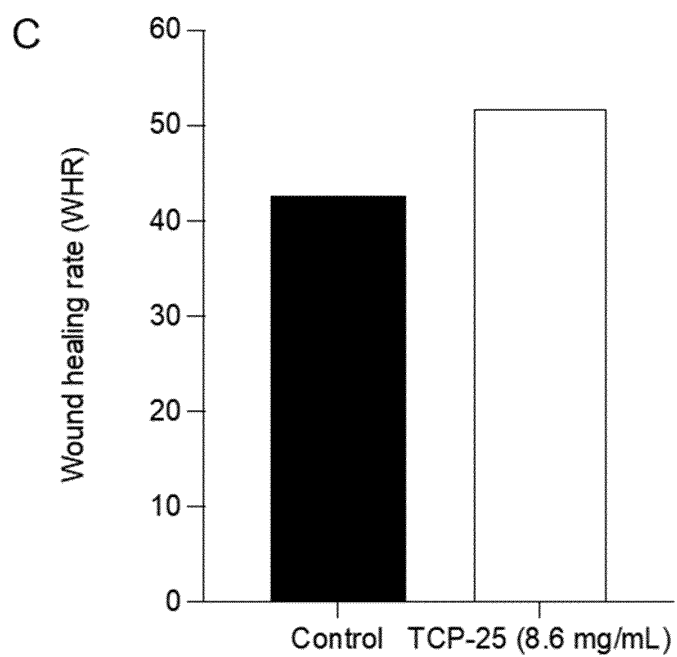

FIG. 17, continued

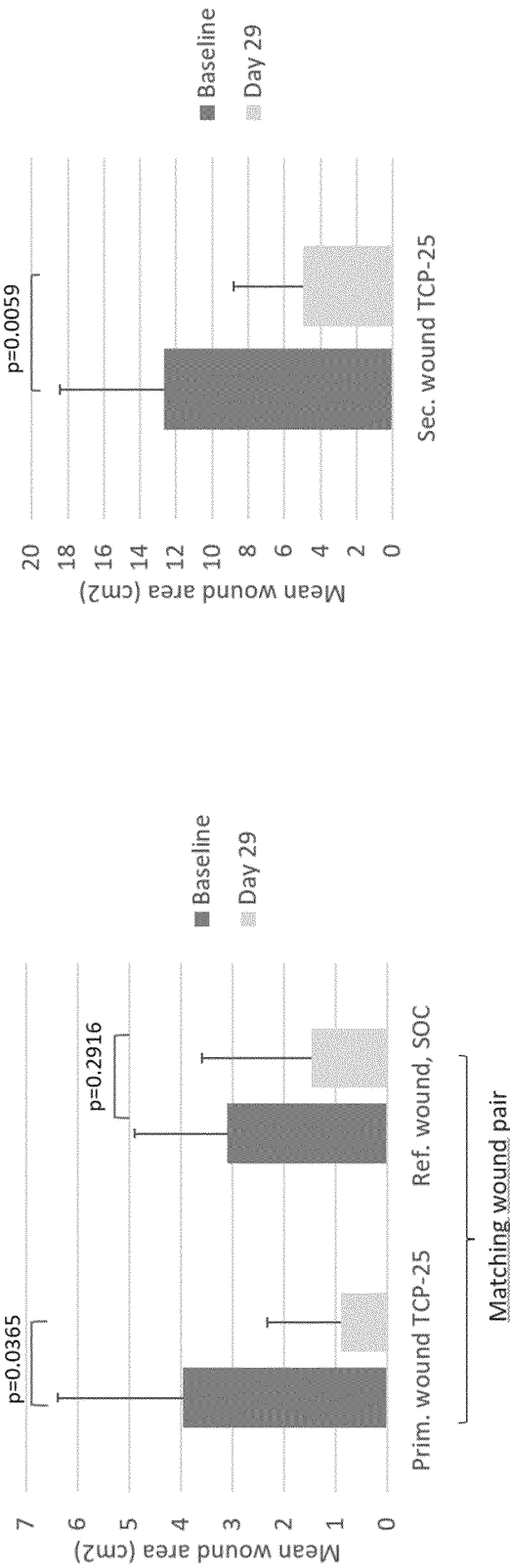

FIG. 18

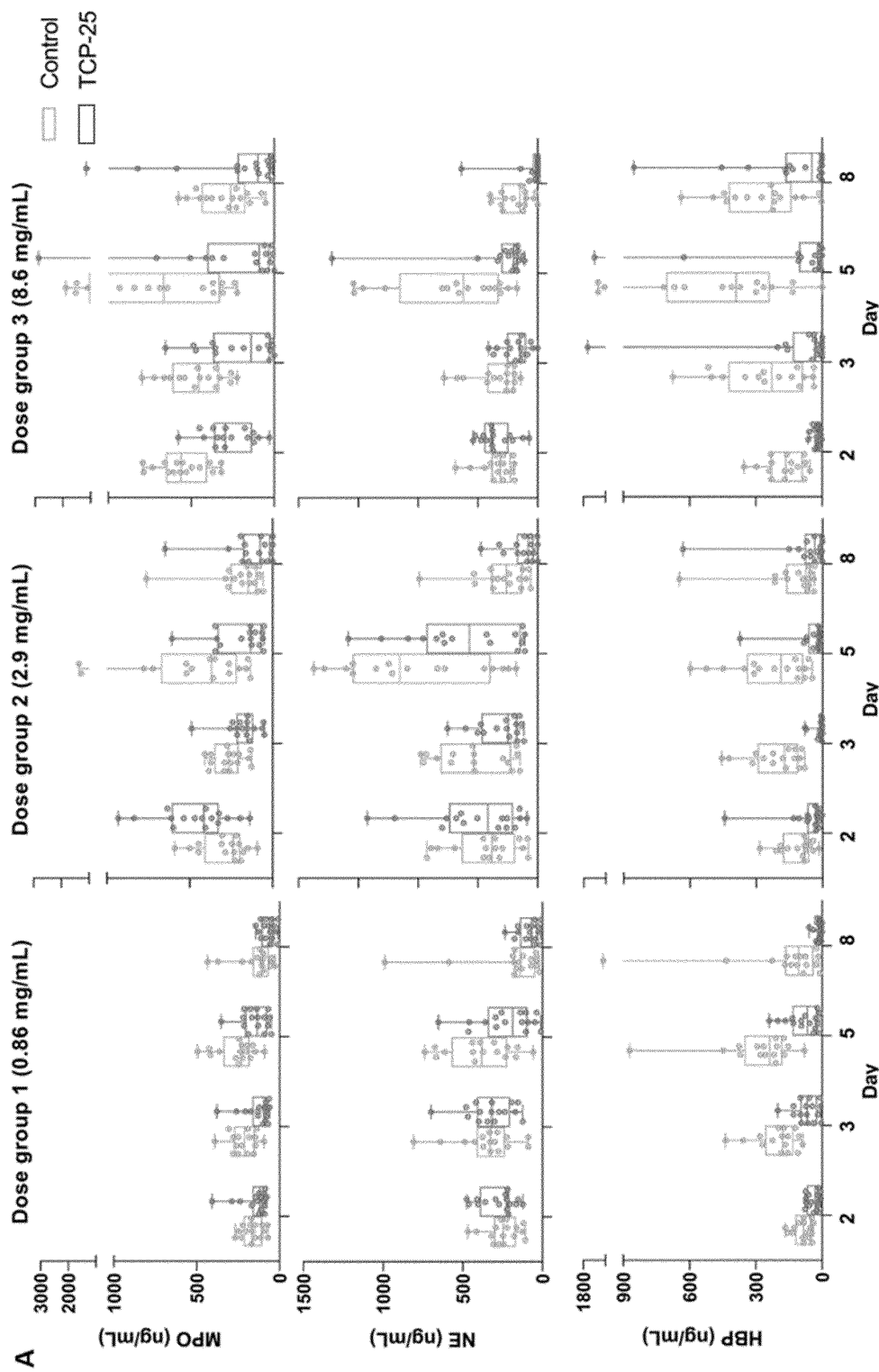

FIG. 19A

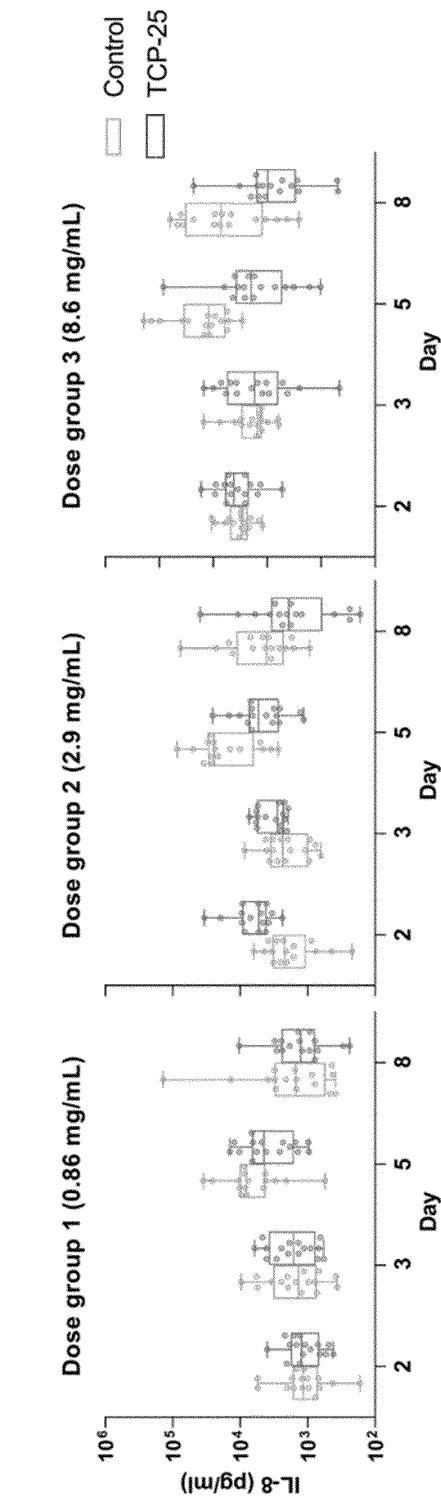

FIG. 19B

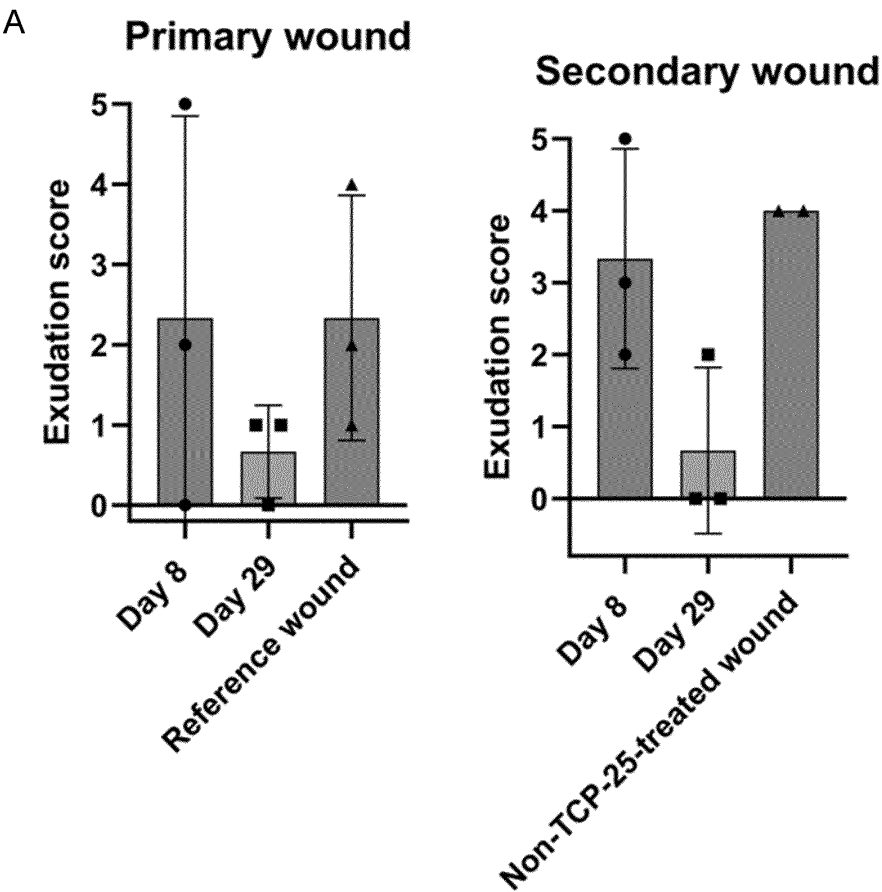

FIG. 20A

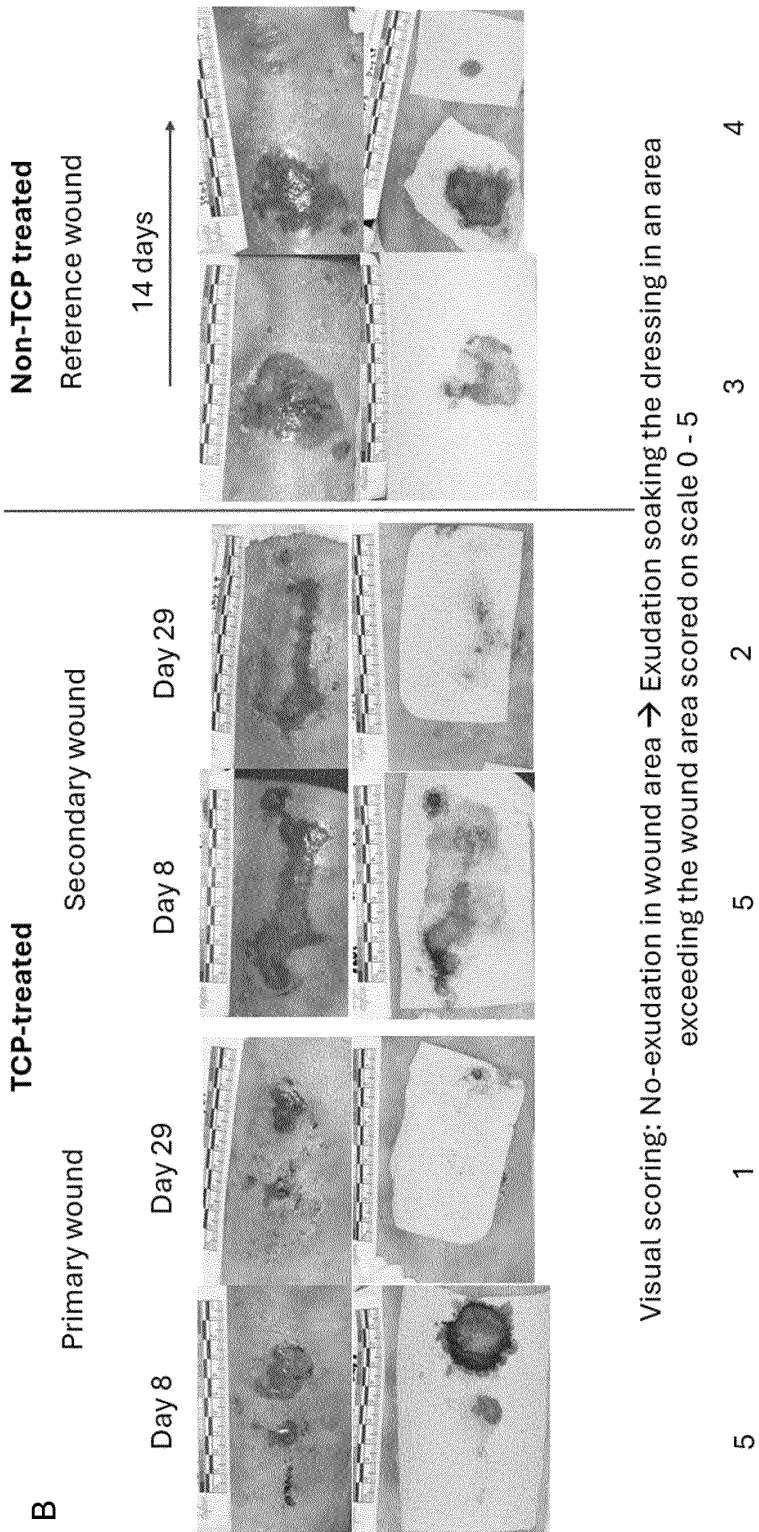

FIG. 20B

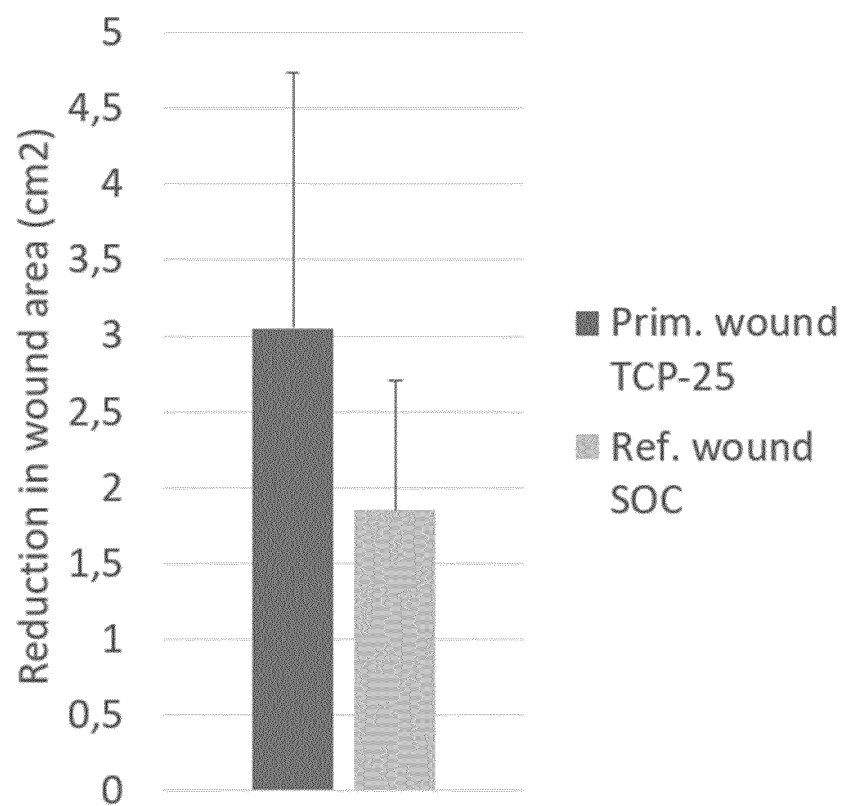

FIG. 21

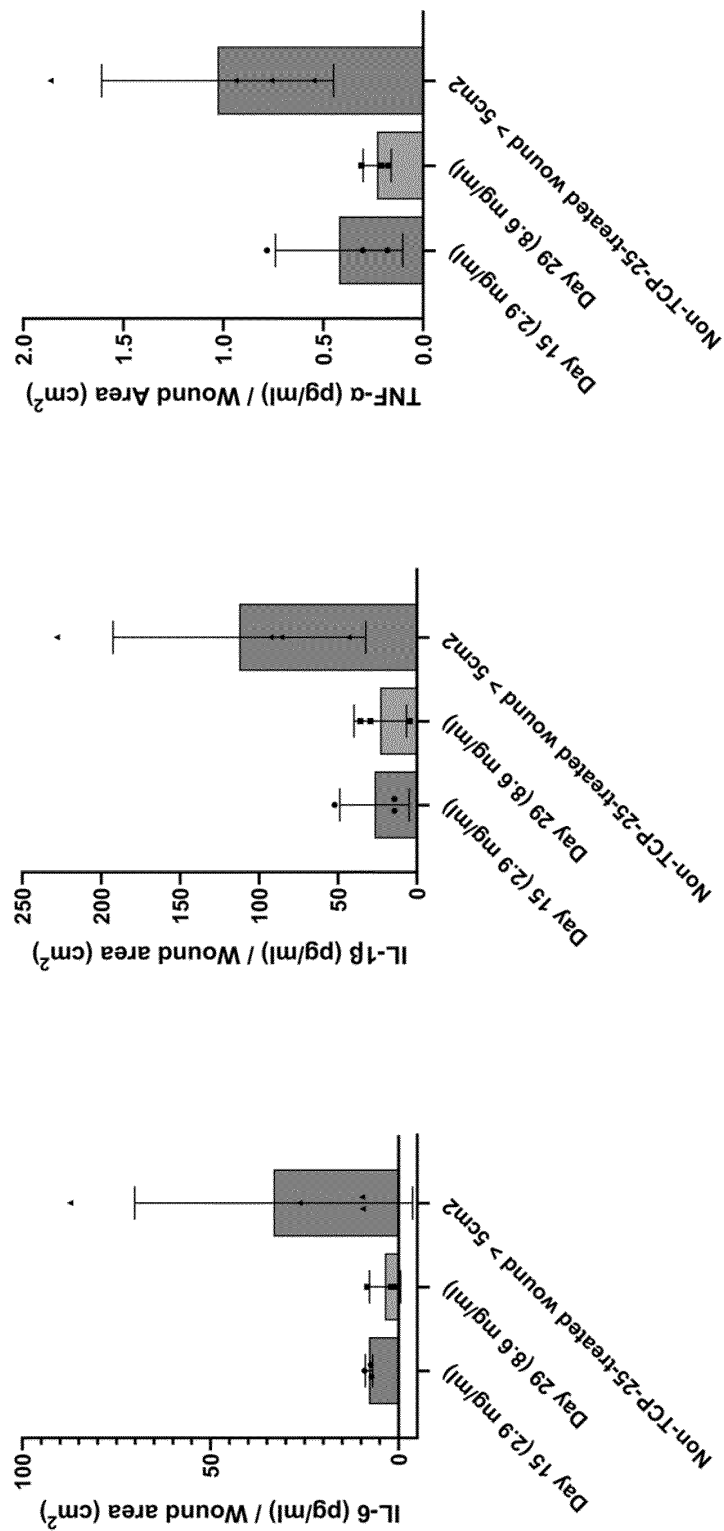

FIG. 22