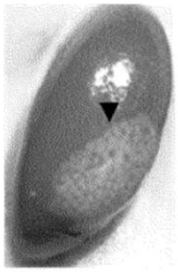
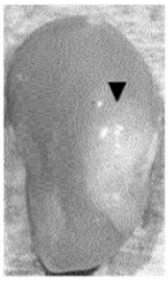
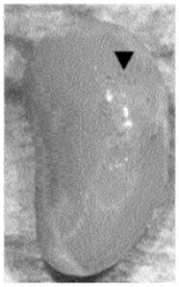
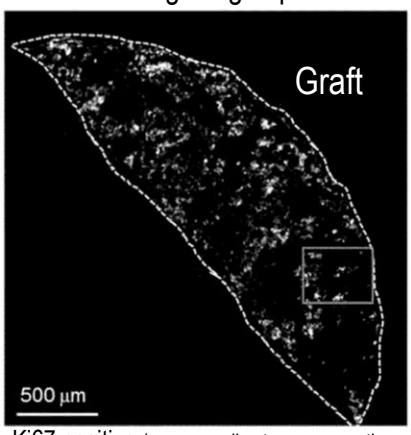
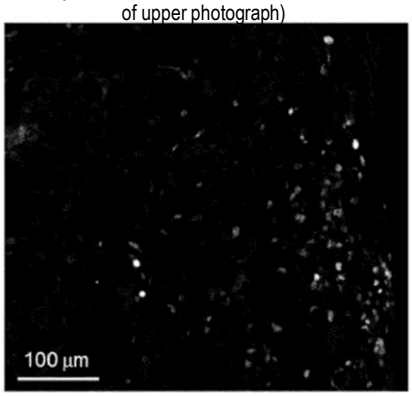
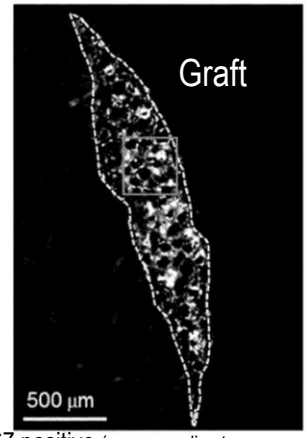
FIG. 1

<table>
<tr><th>FGF receptor inhibitor treatment</th><th>Absent</th><th>Present</th></tr>
<tr><td>Autopsy findings</td><td>At time of transplantation

5 weeks later
</td><td>At time of transplantation

5 weeks later
</td></tr>
<tr><td>Immunohistological staining of graft (5 weeks later)</td><td>Insulin or glucagon positive

Ki67 positive (corresponding to square portion of upper photograph)
</td><td>Insulin or glucagon positive

Ki67 positive (corresponding to square portion of upper photograph)
</td></tr>
</table>