

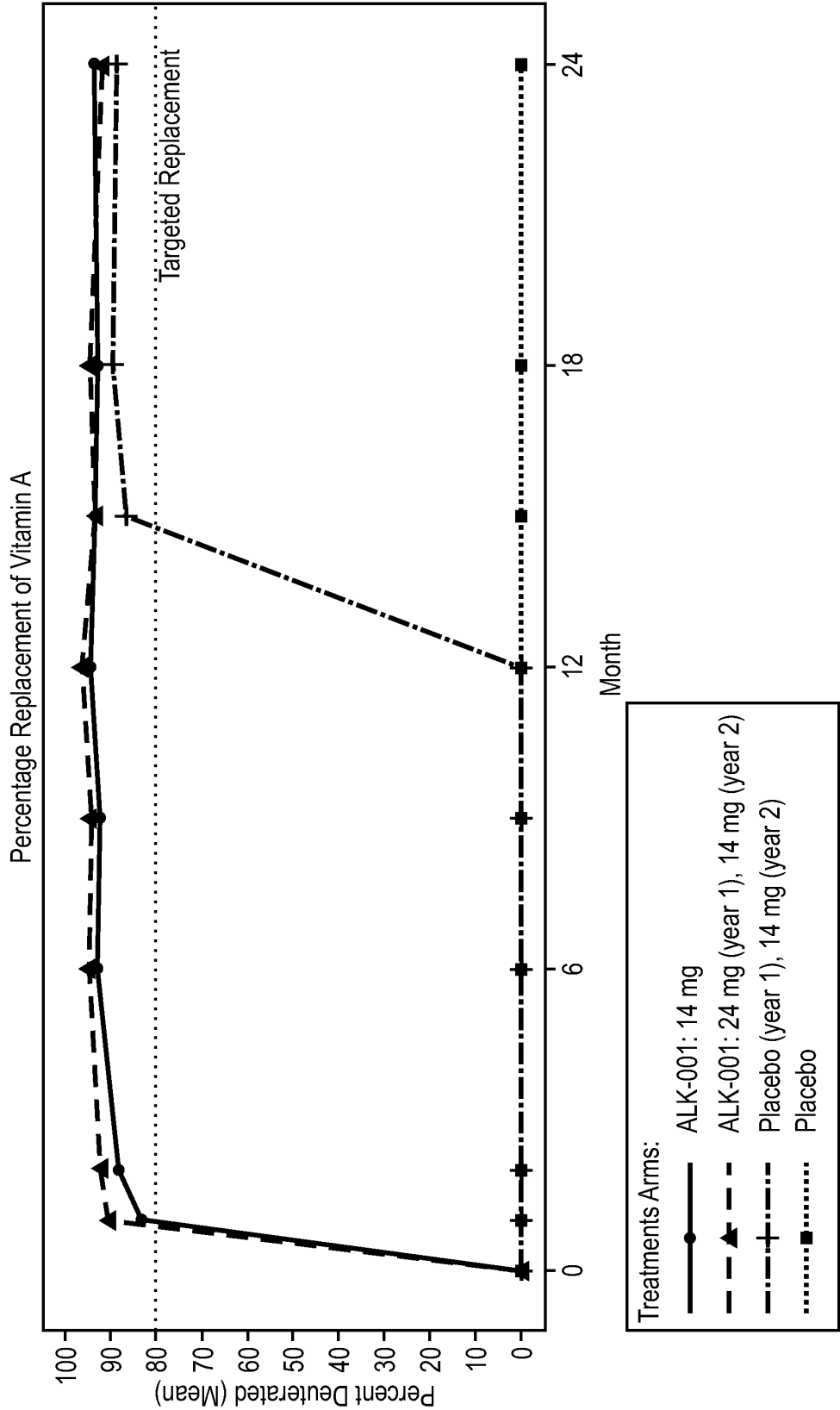


FIG. 1

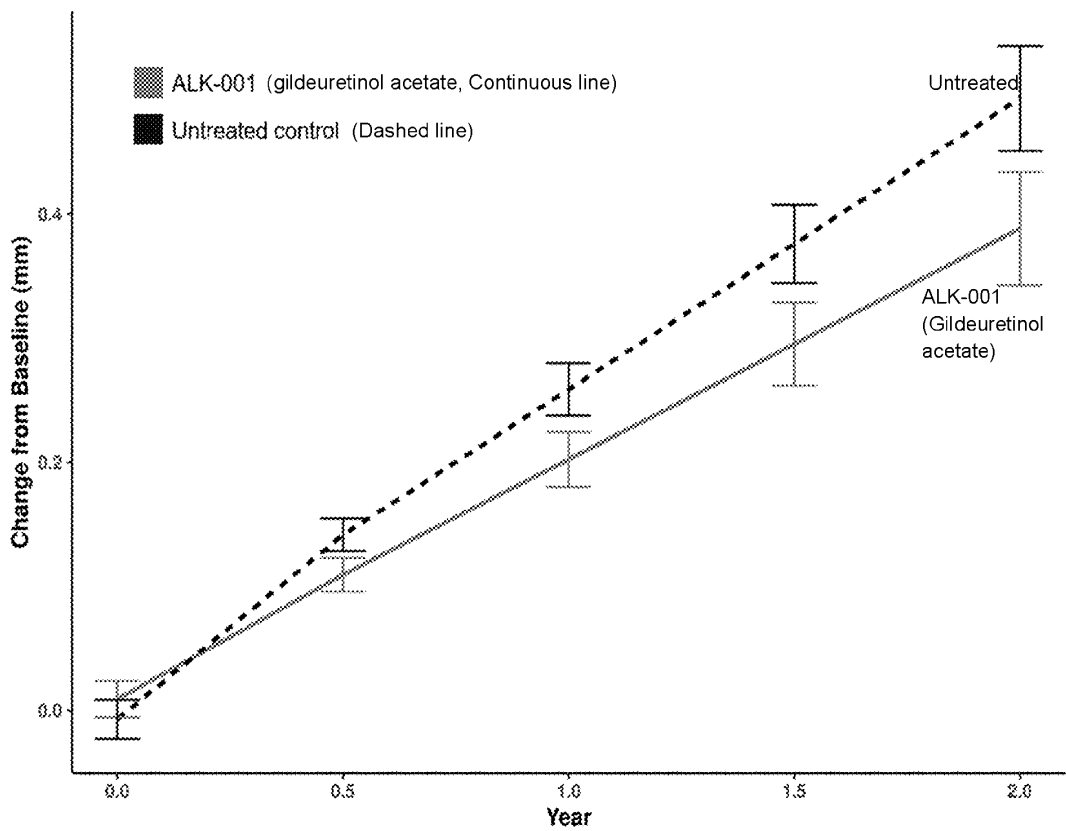

Fig. 2

Growth of Atrophic Retinal Lesions, Primary Endpoint Analysis.

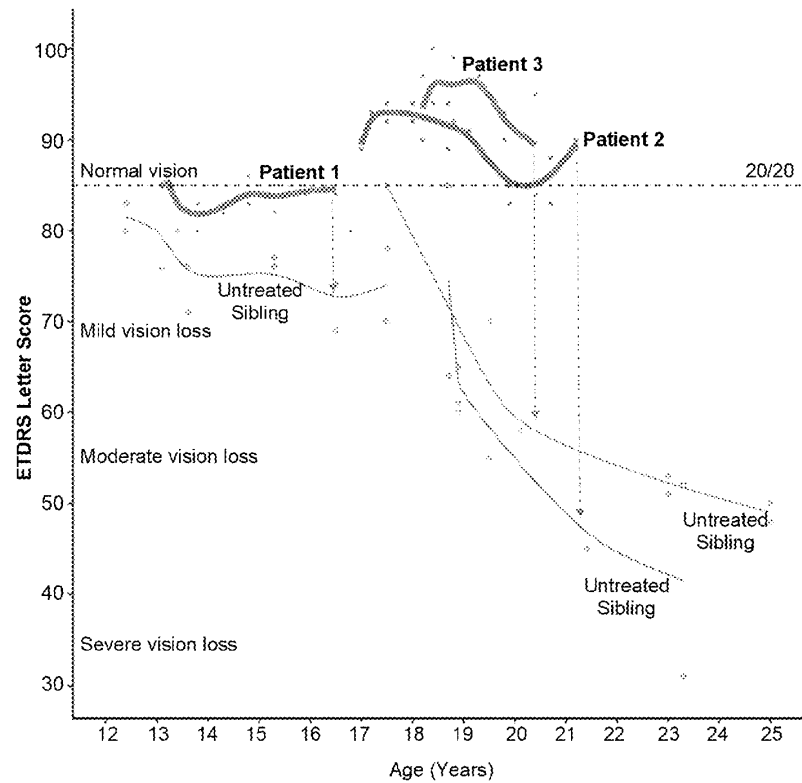

Fig. 3

Age-matched visual acuity of three asymptomatic patients taking gildeuretinol acetate 14 mg capsules daily (bold curves) alongside their untreated Stargardt disease siblings

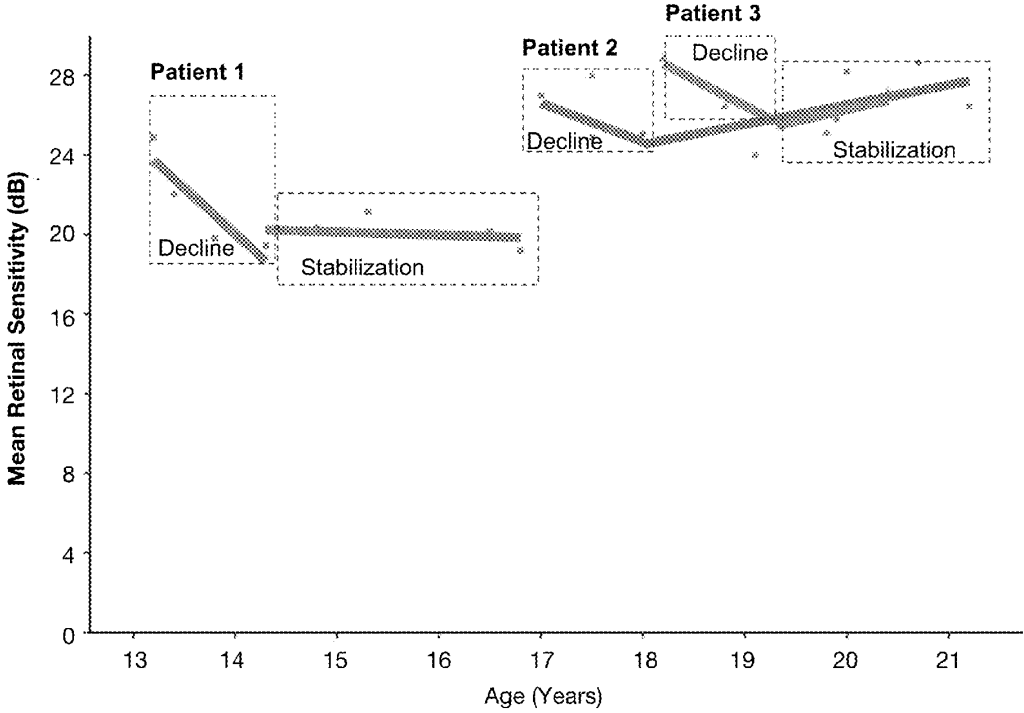

Fig. 4

Retinal sensitivity, three asymptomatic Stargardt disease patients taking
gildeuretinol acetate 14 mg capsules daily.

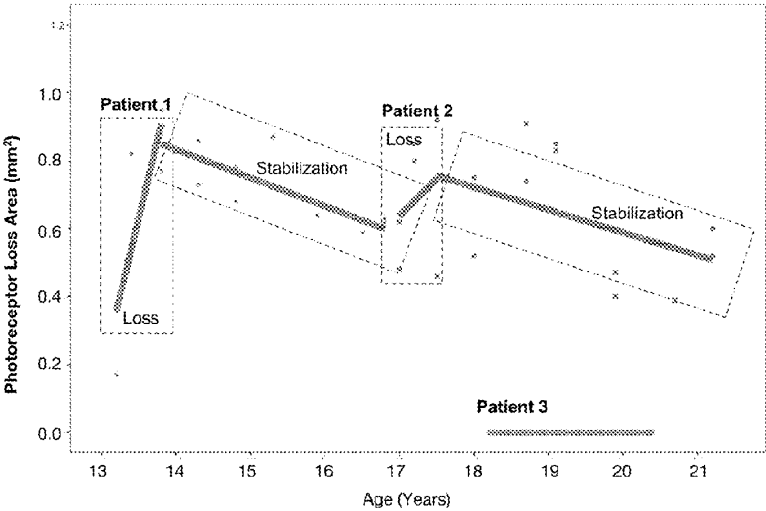

Fig. 5

Photoreceptor loss in three asymptomatic Stargardt disease patients taking gildeuretinol acetate 14 mg capsules daily.