

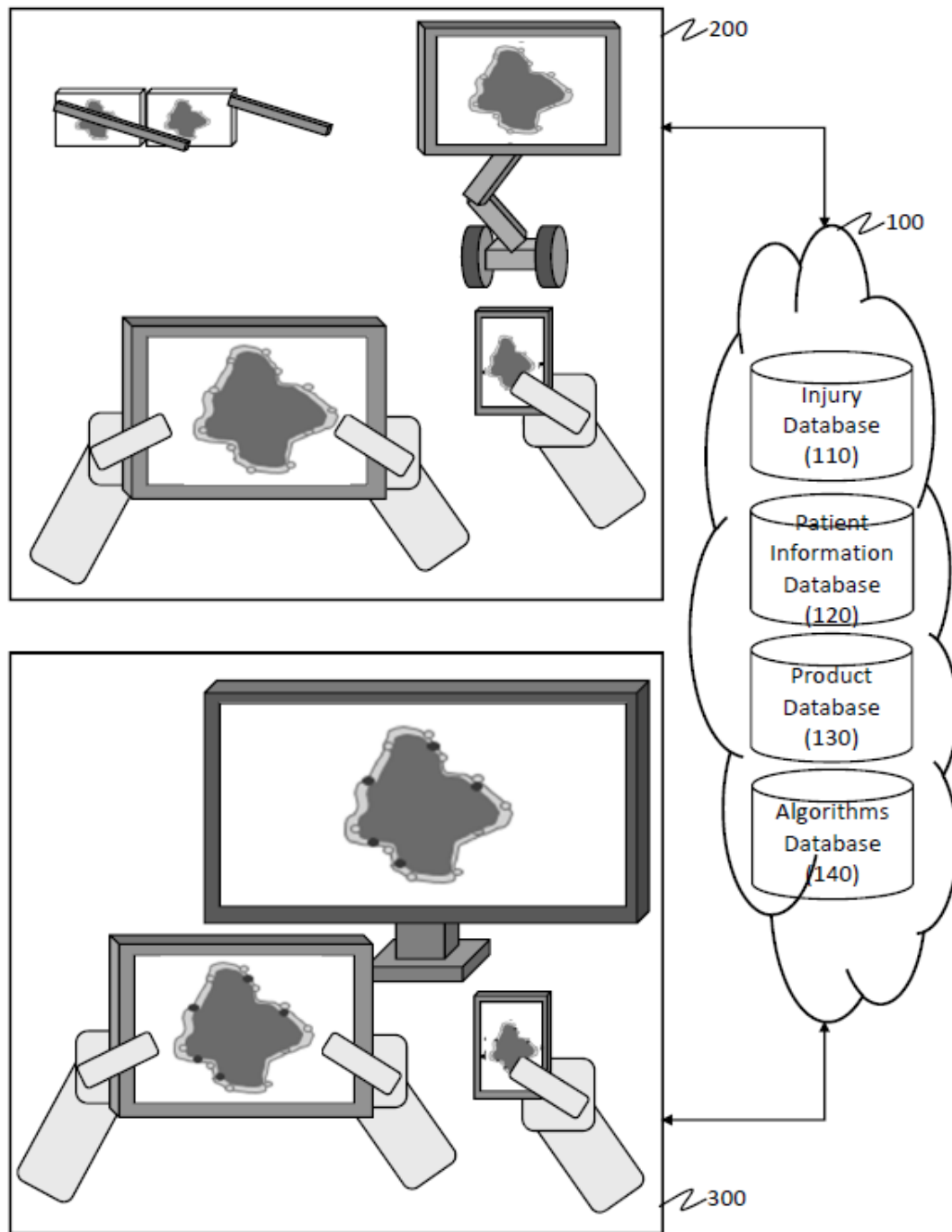


Fig. 1

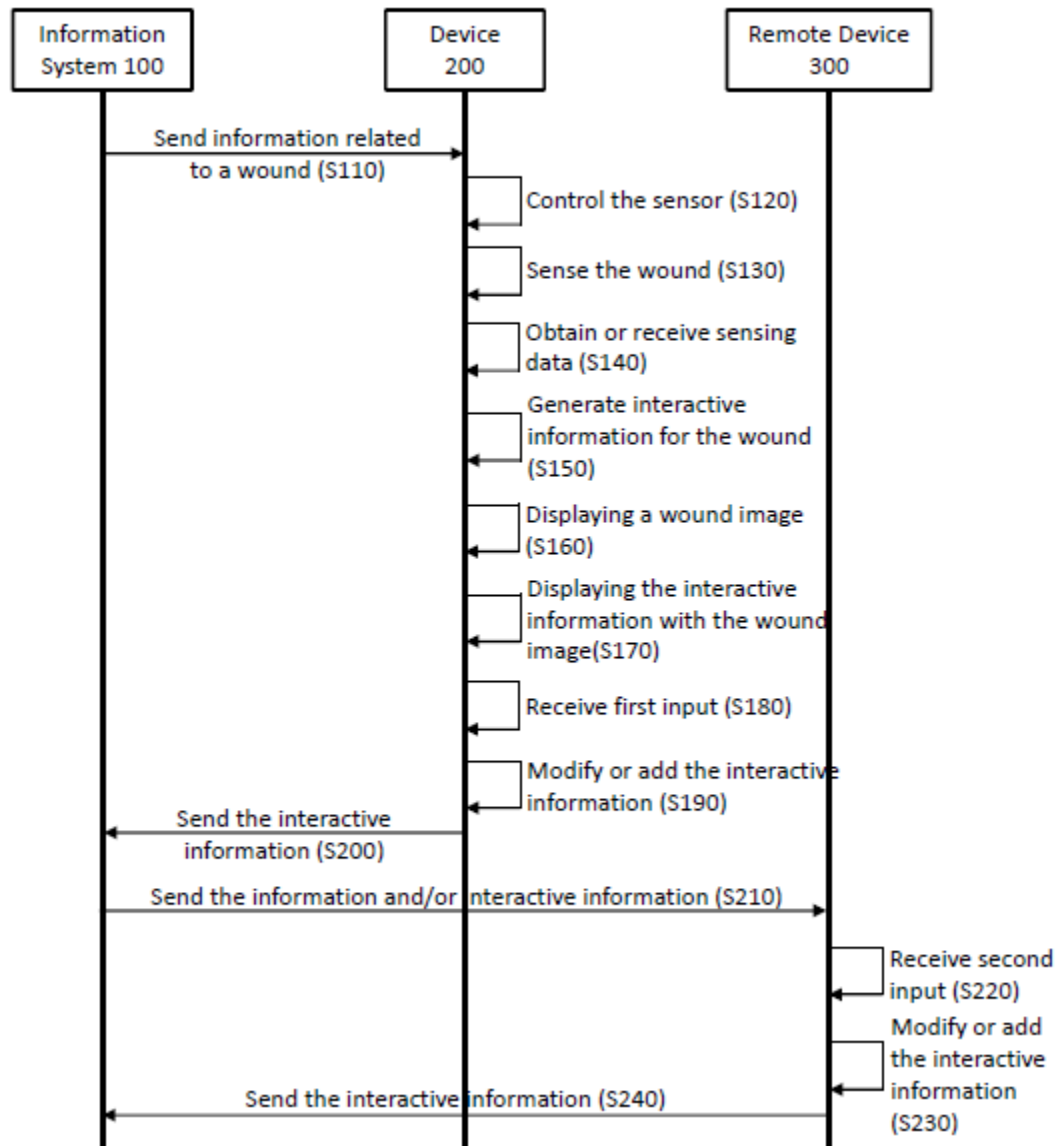

Fig. 2

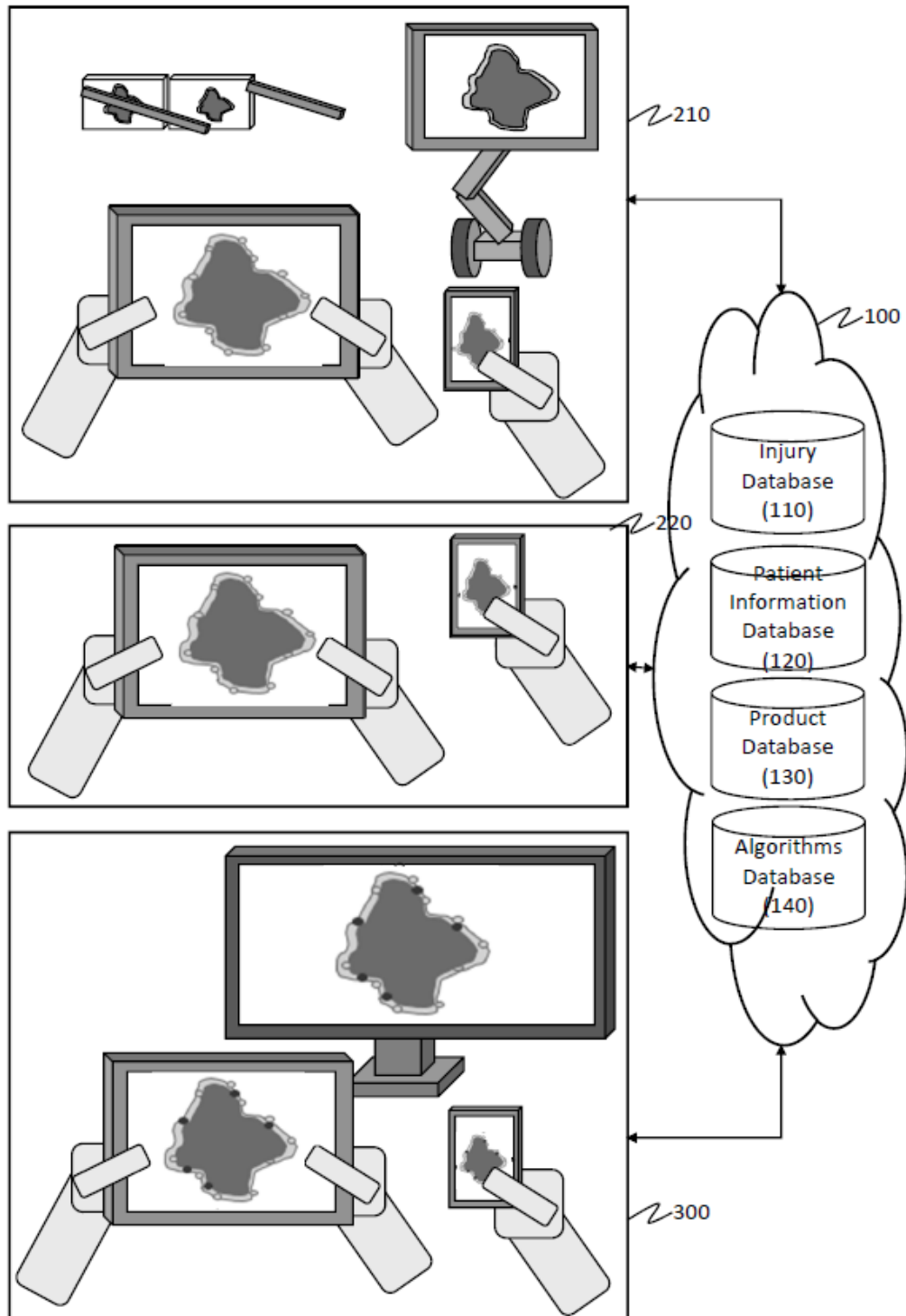

Fig. 3

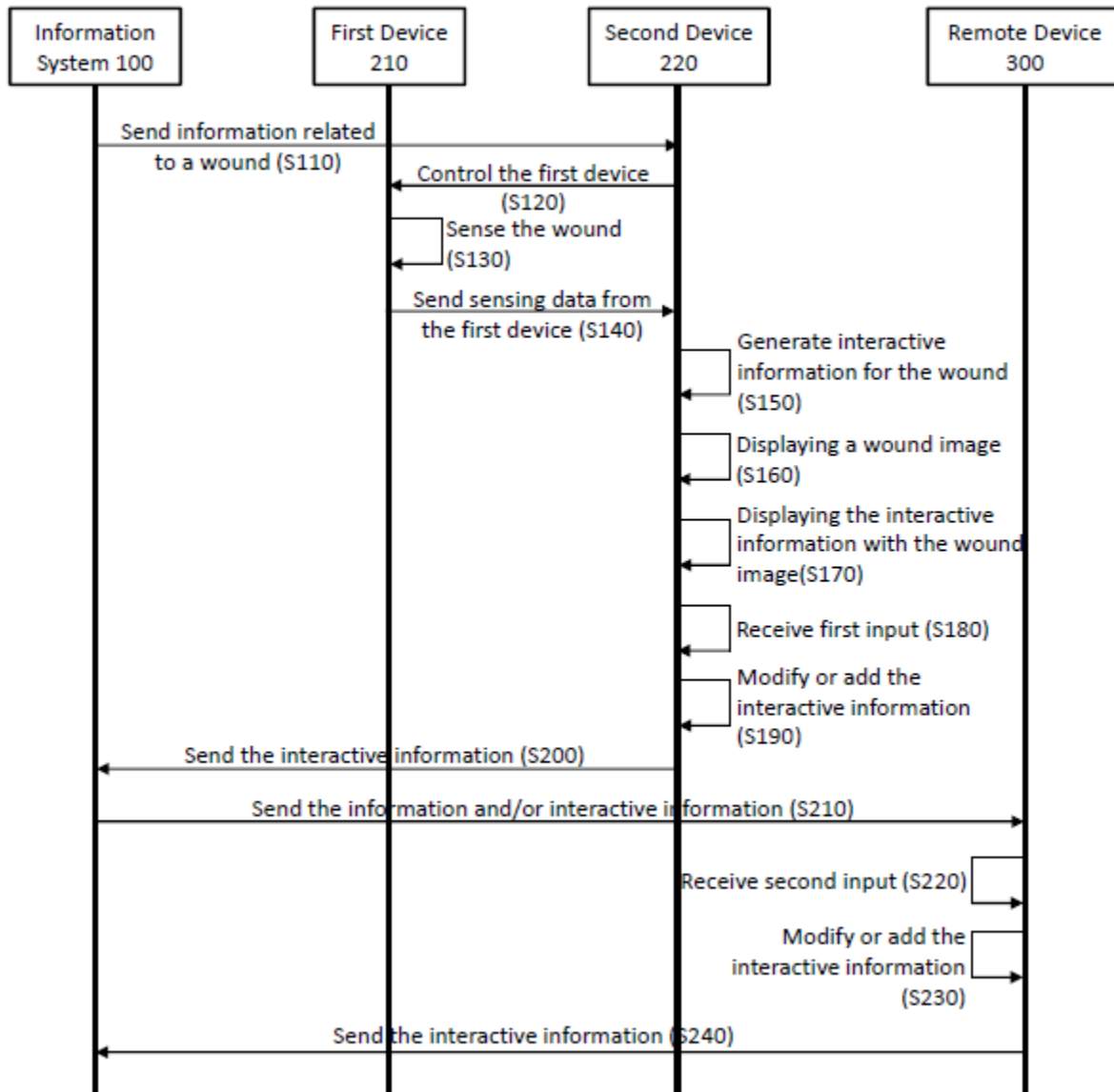

Fig. 4

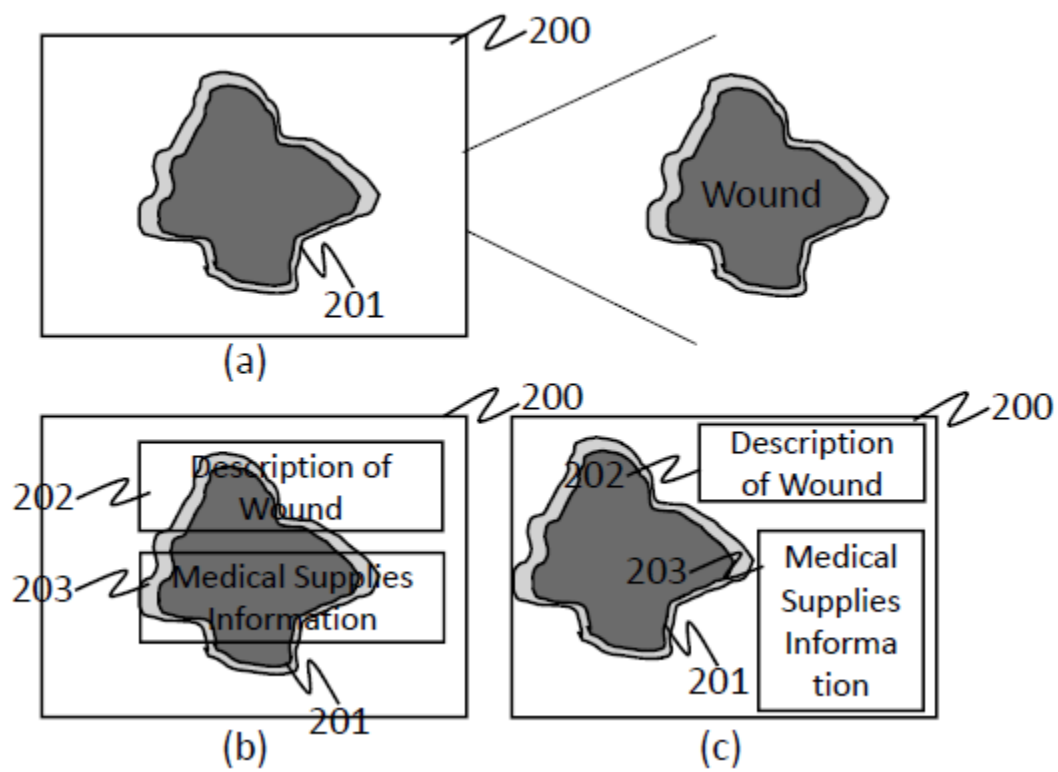

Fig. 5

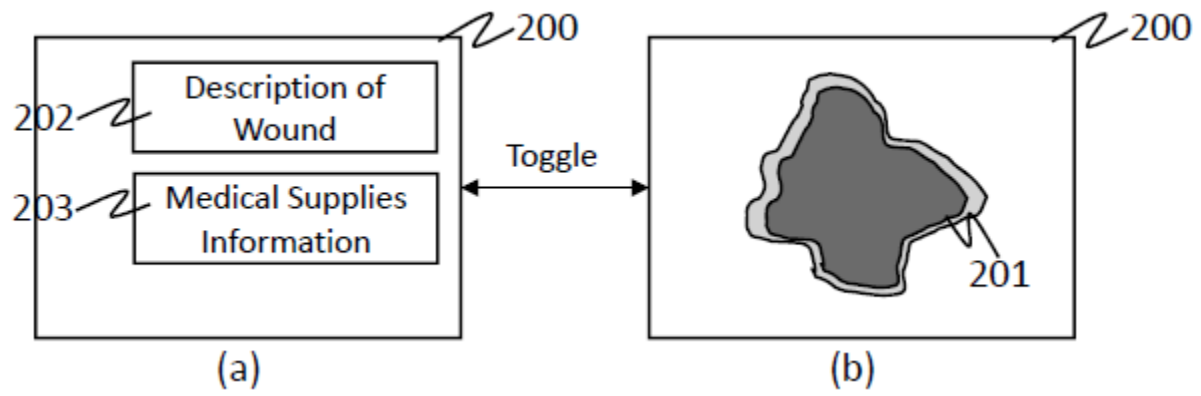

Fig. 6

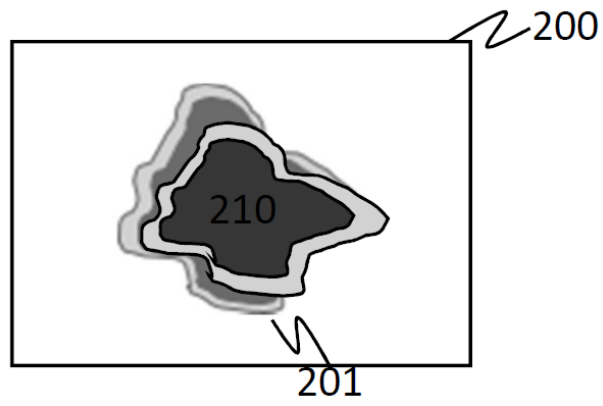

Fig. 7

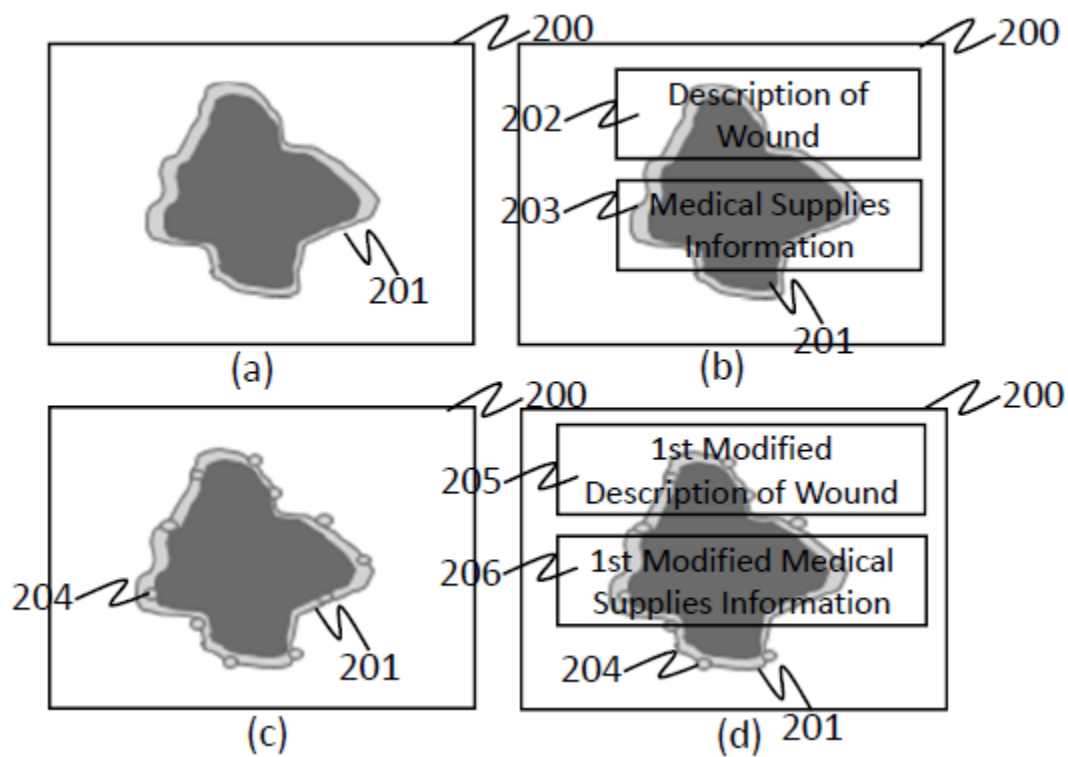

Fig. 8

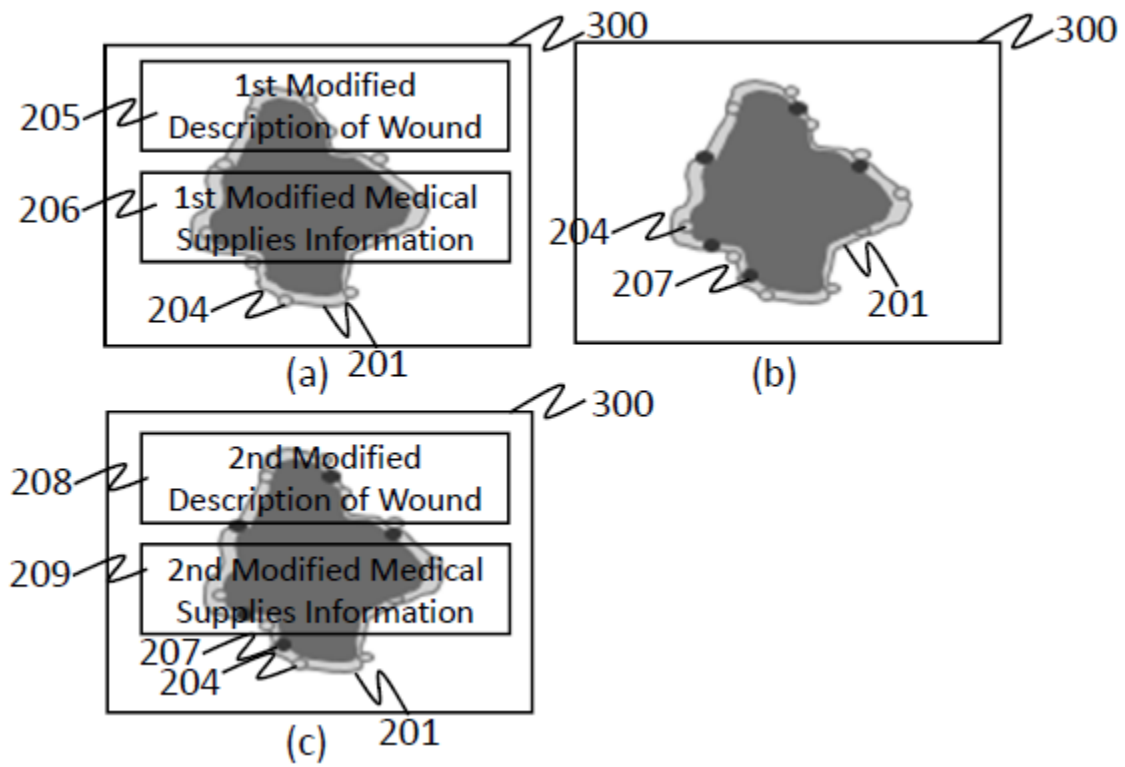

Fig. 9

10/19

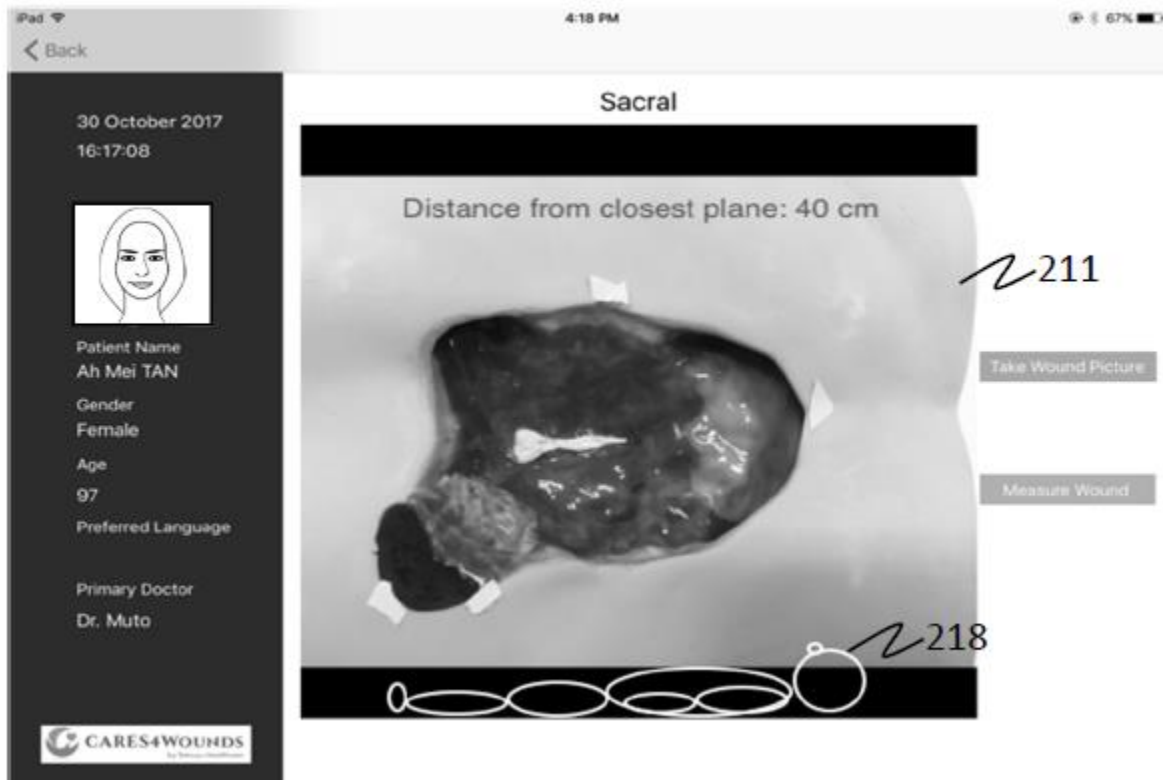

Fig. 10



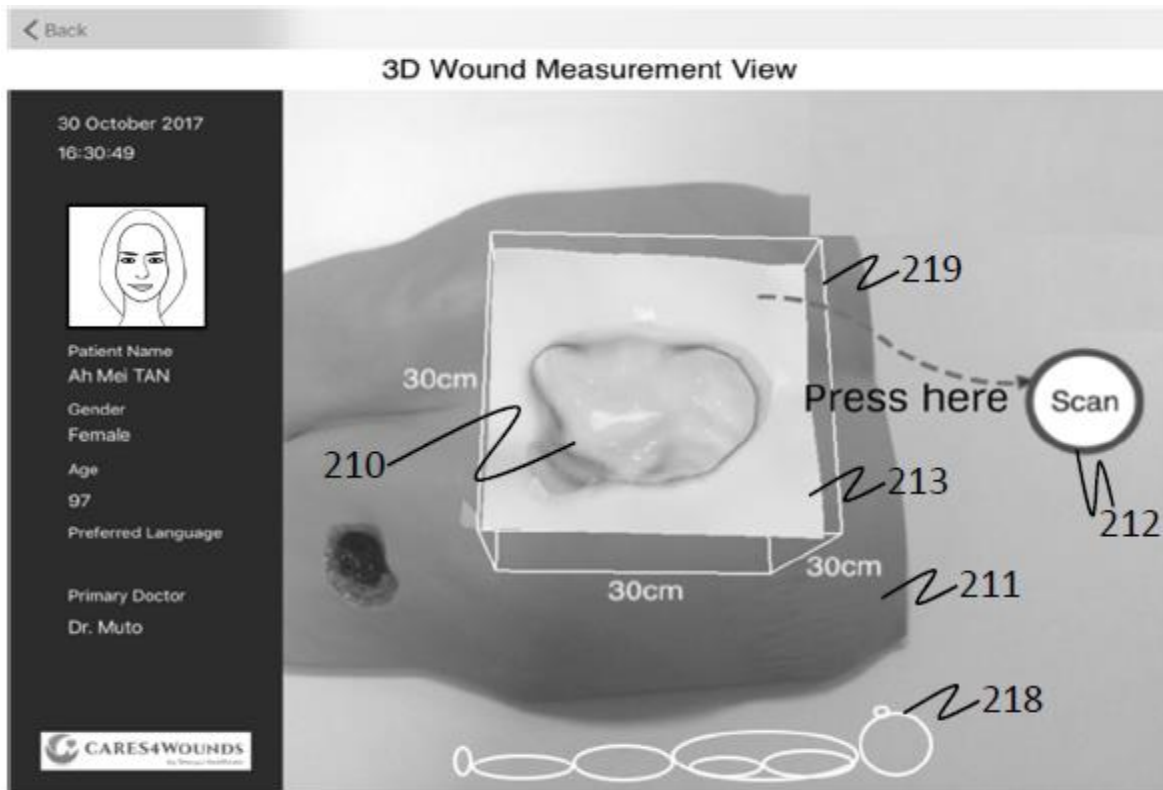

Fig. 11

12/19

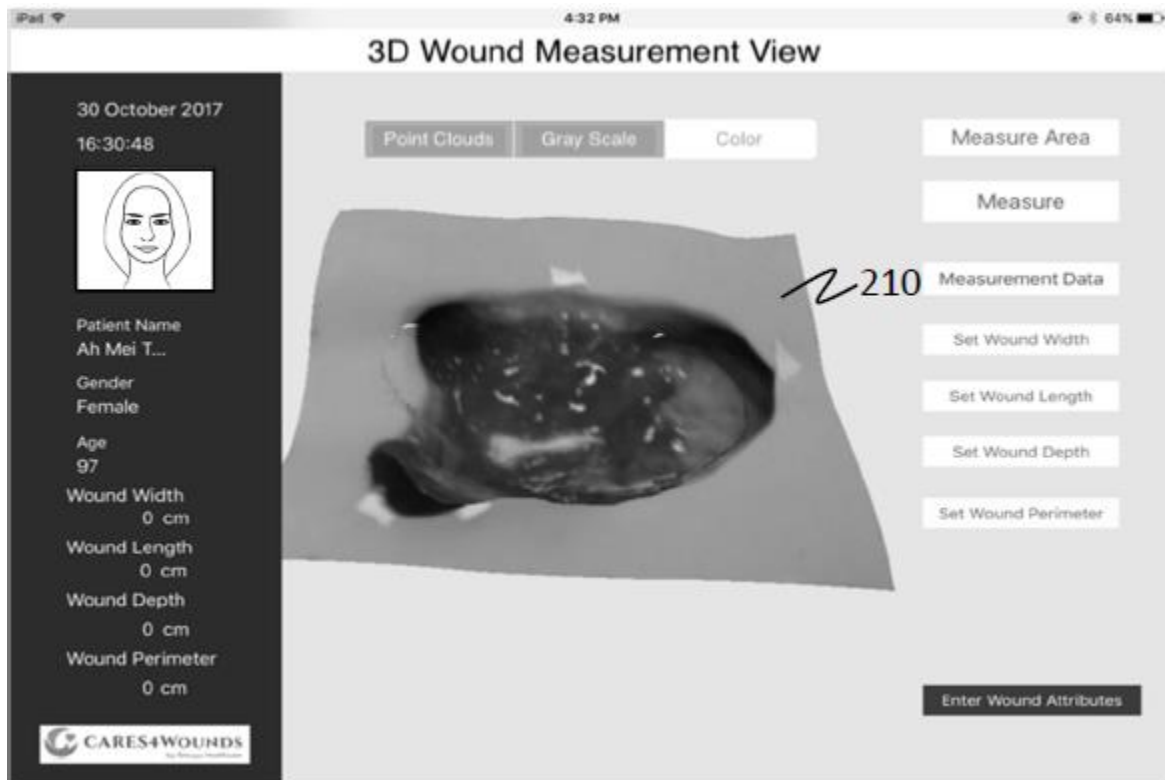

Fig. 12

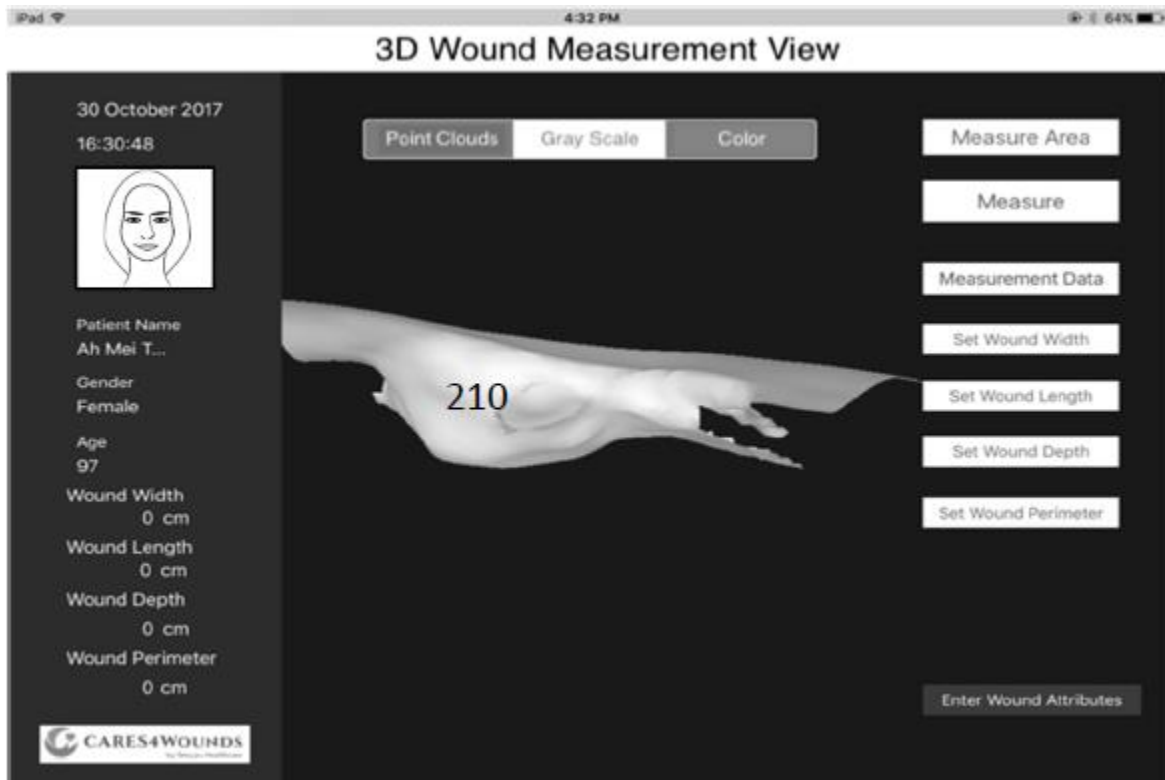

Fig. 13



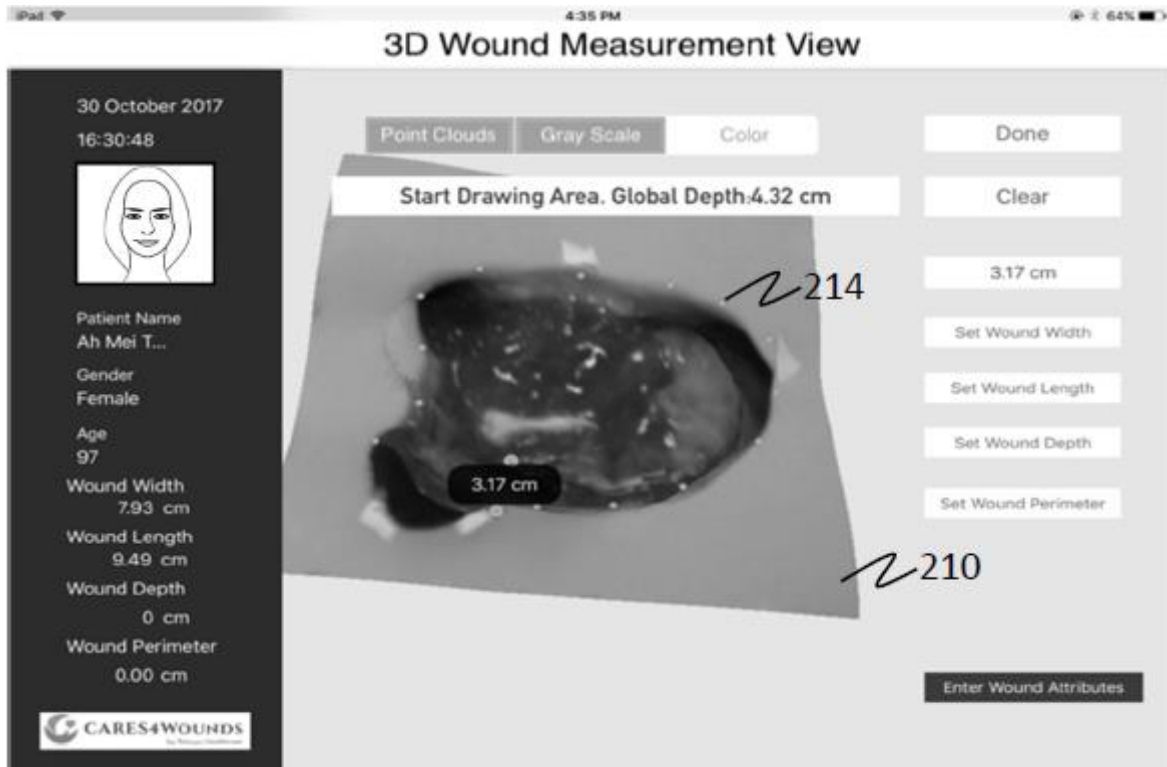

Fig. 14

No SIM 11:29 AM 79%

Wound Attributes

21 December 20...
11:19:32



Patient Name
Ah Mei TAN

Gender
Female

Age
97

Preferred Language

Primary Doctor
Dr. Muto

CARES4WOUNDS
by WoundcareWorship



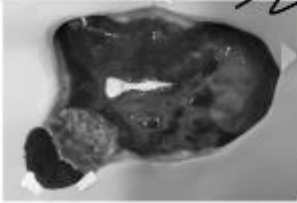

Location of Wound	Sacral
Category of Wound	Pressure Ulcers Stage 3
Edges	Inflamed
Appearance	Epithelising
Smell	Moderate
Exudate	Sanguinous (bright red)
Pain Score	2
Undermining Depth (in cm)	undermining depth in cm
Wound Width (in cm)	7.75
Wound Length (in cm)	9.92
Wound Depth (in cm)	3.38

Confirm Wound Attributes

Fig. 15

No SIM 11:29 AM 79%

Wound Attributes




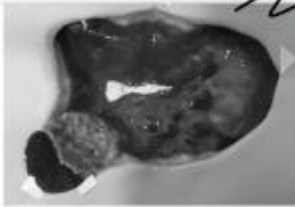

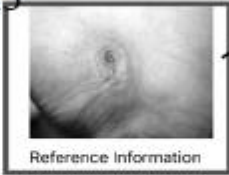

21 December 20...
11:19:32



Patient Name
Ah Mei TAN

Gender
Female

Age
97

Preferred Language

Primary Doctor
Dr. Muto

CARES4WOUNDS
by Tekuconnectpvtltd

Location of Wound Sacral

Category of Wound Pressure Ulcers Stage 3

Edges Inflamed

Appearance Epithelising

Smell Moderate

Exudate Sanguinous (bright red)

Pain Score 2

Undermining Depth (in cm) undermining depth in cm

Wound Width (in cm) 7.75

Wound Length (in cm) 9.92

Wound Depth (in cm) 3.38

Confirm Wound Attributes

Fig. 16

No SIM 11:29 AM 79%

Wound Attributes




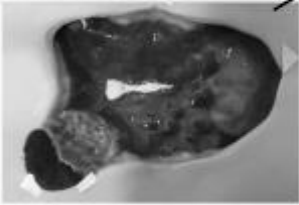

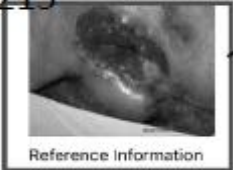

21 December 20...
11:19:32



Patient Name
Ah Mei TAN

Gender
Female

Age
97

Preferred Language

Primary Doctor
Dr. Muto

CARES4WOUNDS
by Woundcare Associates

Location of Wound	Sacral
Category of Wound	Pressure Ulcers Stage 3
Edges	Inflamed
Appearance	Granulating (red)
Smell	Moderate
Exudate	Sanguinous (bright red)
Pain Score	2
Undermining Depth (in cm)	undermining depth in cm
Wound Width (in cm)	7.75
Wound Length (in cm)	9.92
Wound Depth (in cm)	3.38

Confirm Wound Attributes

Fig. 17

No SIM 11:29 AM 79%

Wound Attributes

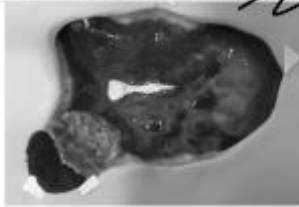

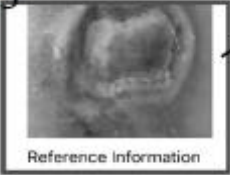

21 December 20...
11:19:32



Patient Name
Ah Mei TAN

Gender
Female

Age
97

Preferred Language

Primary Doctor
Dr. Muto

CARES4WOUNDS

Location of Wound Sacral

Category of Wound Pressure Ulcers Stage 3

Edges Inflamed

Appearance Slough (yellow)

Smell Moderate

Exudate Sanguinous (bright red)

Pain Score 2

Undermining Depth (in cm) undermining depth in cm

Wound Width (in cm) 7.75

Wound Length (in cm) 9.92

Wound Depth (in cm) 3.38

Confirm Wound Attributes

Fig. 18

No SIM 11:29 AM 79%

Wound Attributes




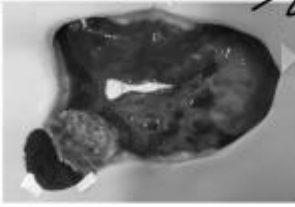

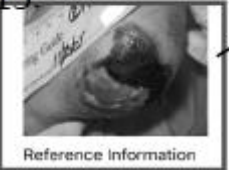

21 December 20...
11:19:32



Patient Name
Ah Mei TAN

Gender
Female

Age
97

Preferred Language

Primary Doctor
Dr. Muto

CARES4WOUNDS
by Tethys HealthCare

Location of Wound	Sacral
Category of Wound	Pressure Ulcers Stage 3
Edges	Inflamed
Appearance	Eschar/Necrotic (black)
Smell	Moderate
Exudate	Sanguinous (bright red)
Pain Score	2
Undermining Depth (in cm)	undermining depth in cm
Wound Width (in cm)	7.75
Wound Length (in cm)	9.92
Wound Depth (in cm)	3.38

Confirm Wound Attributes

Fig. 19