

1/10

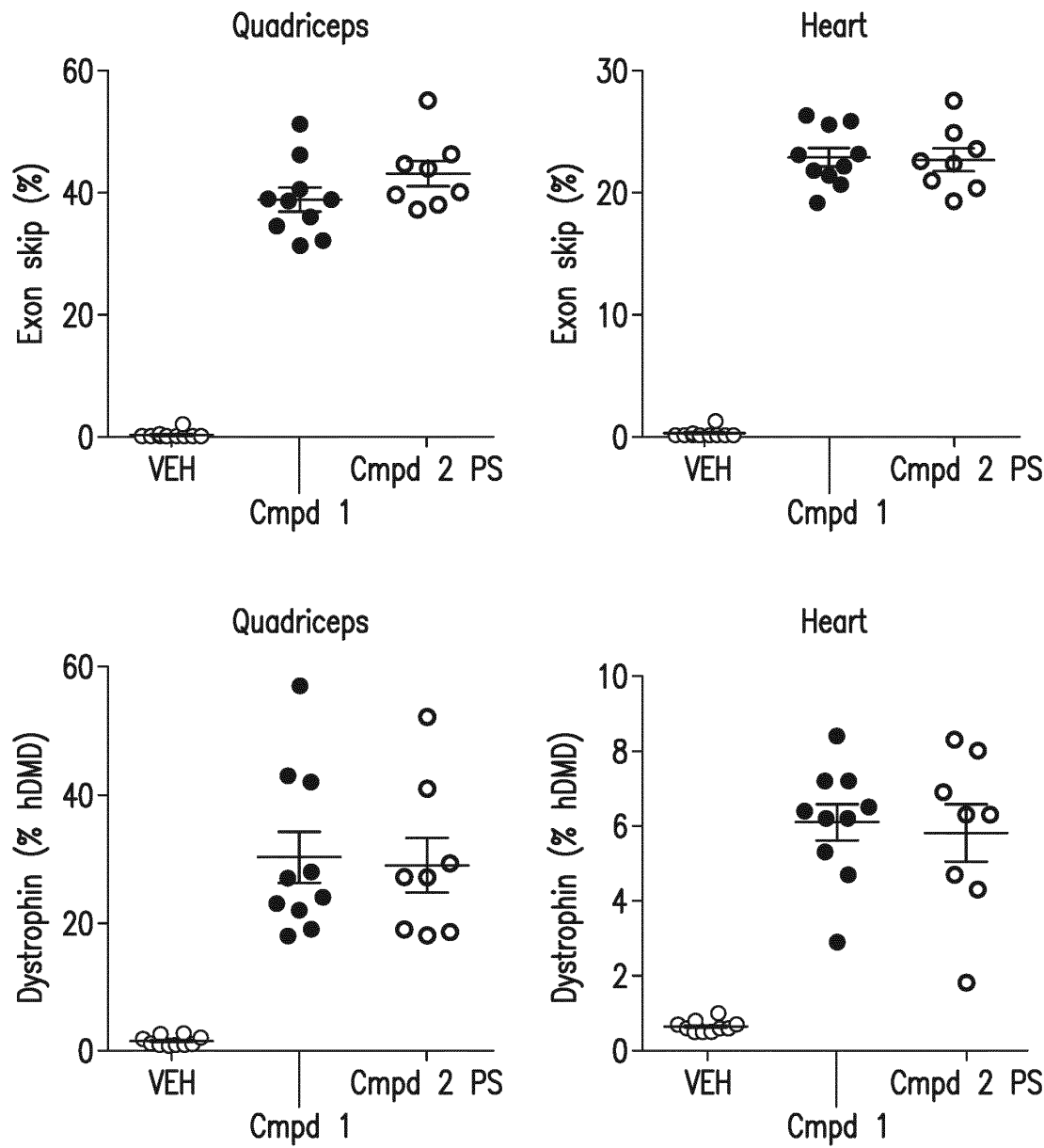


FIG. 1

2/10

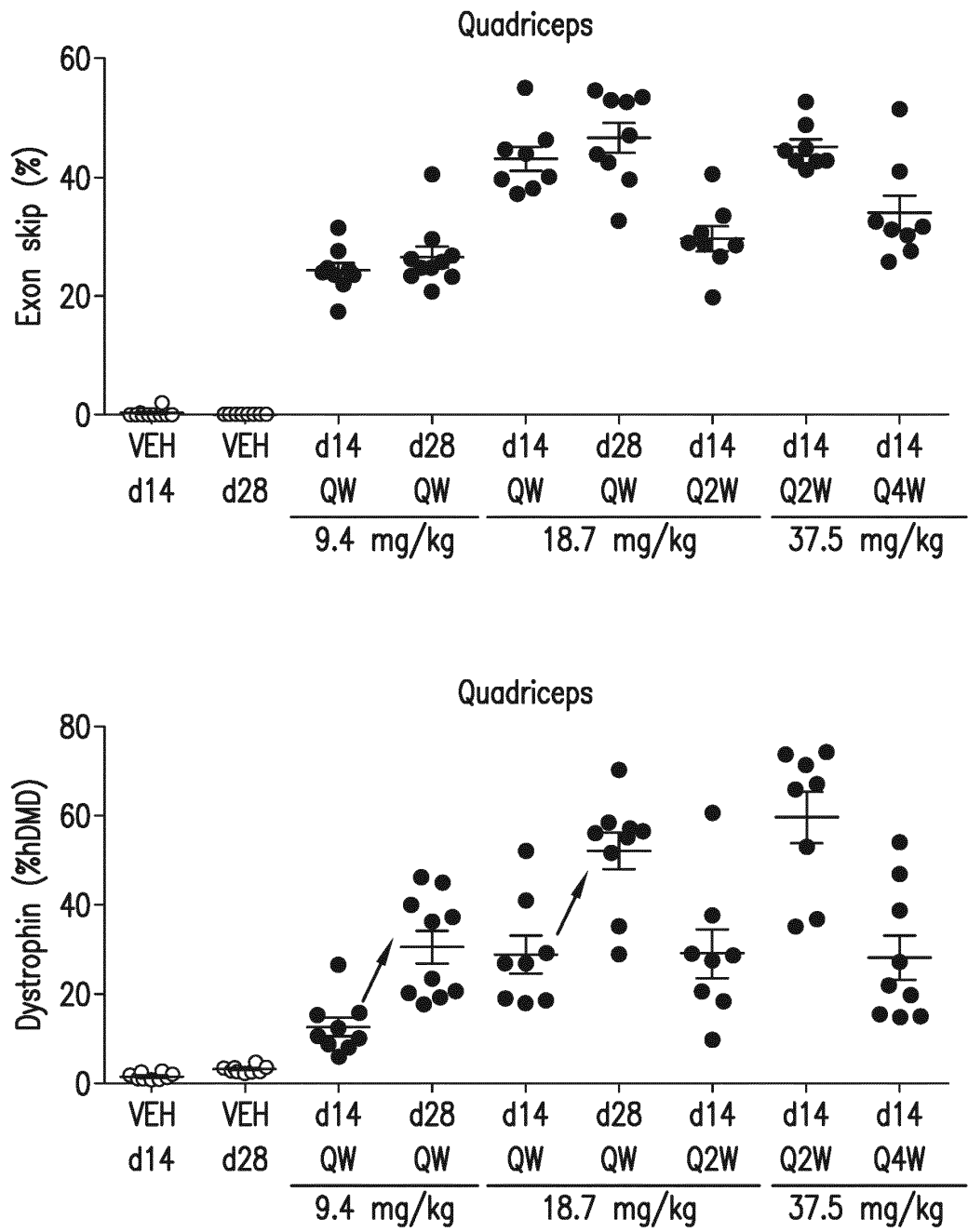


FIG.2

3/10

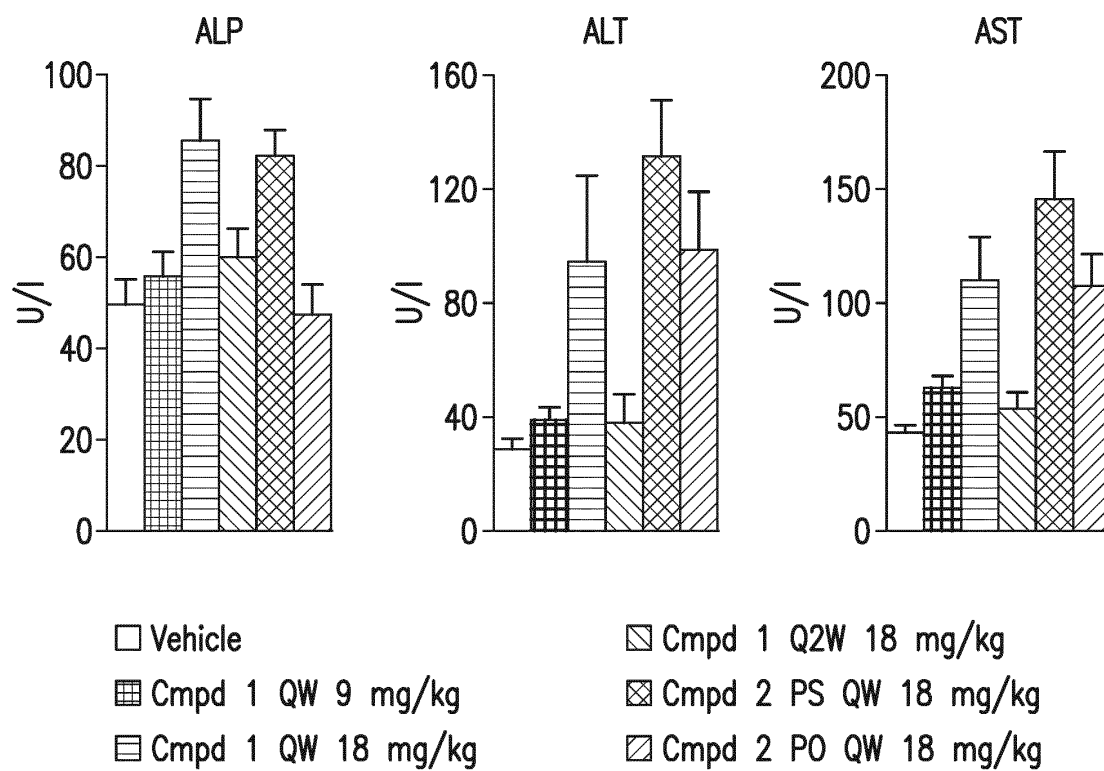


FIG.3A

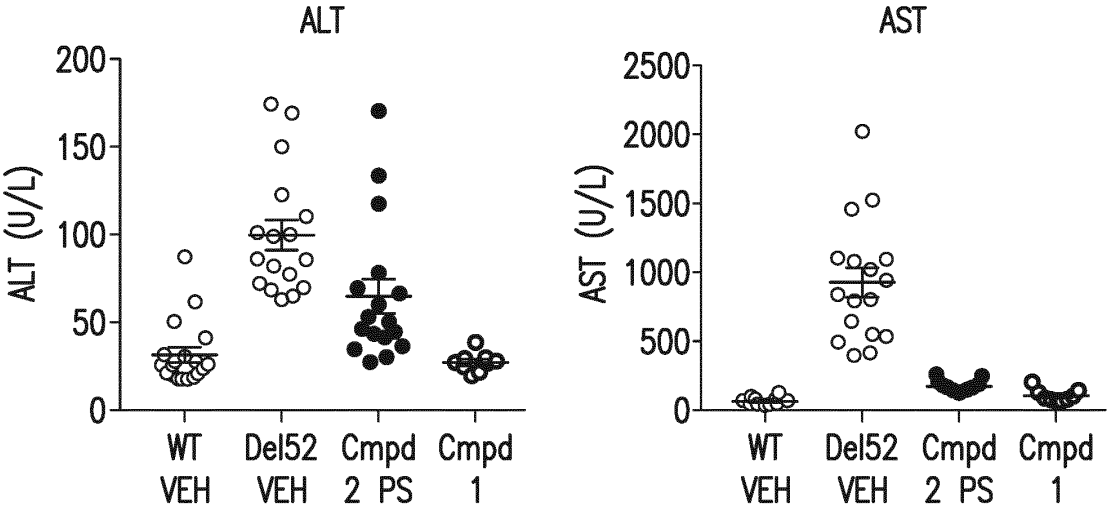


FIG.3B

		VEH	Cmpd 2 PS	
Observation		6m/4f	9.4 mg/kg 5m/5f	18.7 mg/kg 7m/4f
Kidney	Basophilic granules tubular epithelium			
	Vacuolation, cortical tubular epithelium	2/-	2/-	1/-
	mild		1/-	
	mod	2/-		

FIG.3C

6/10

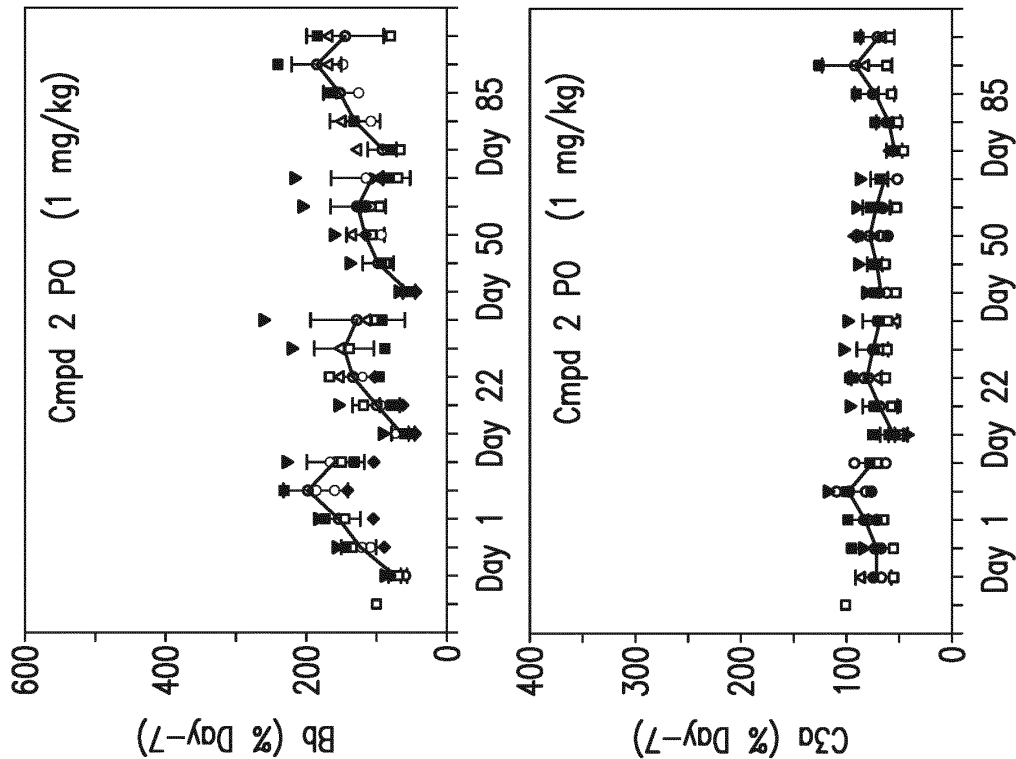
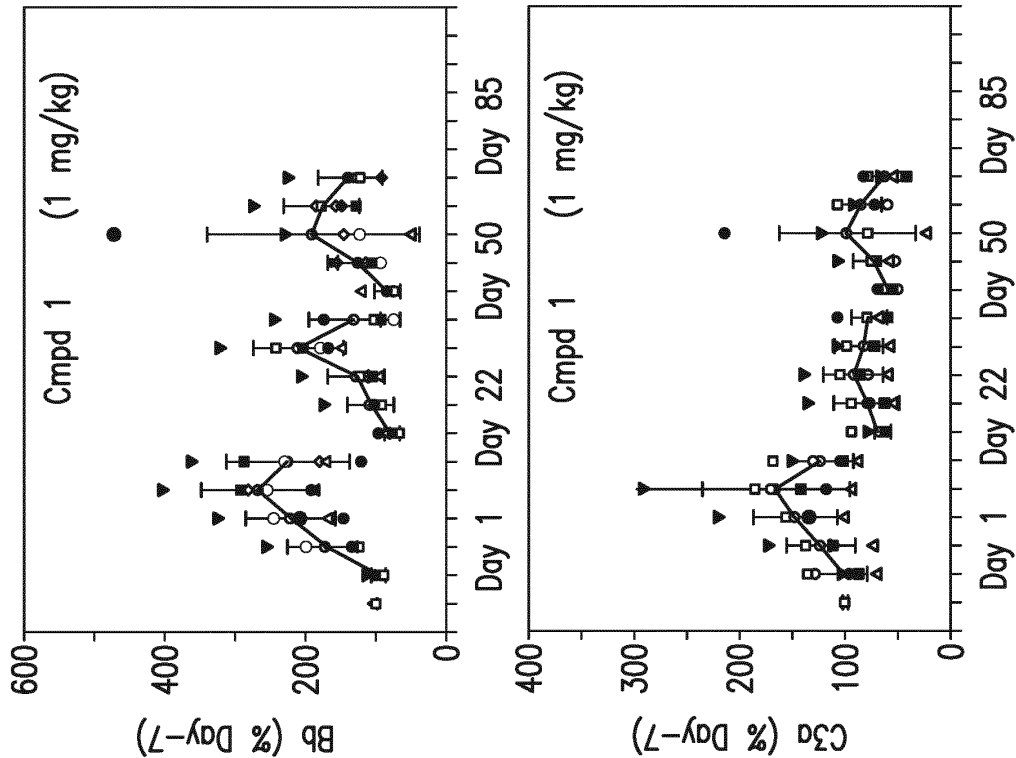


FIG.4



7/10

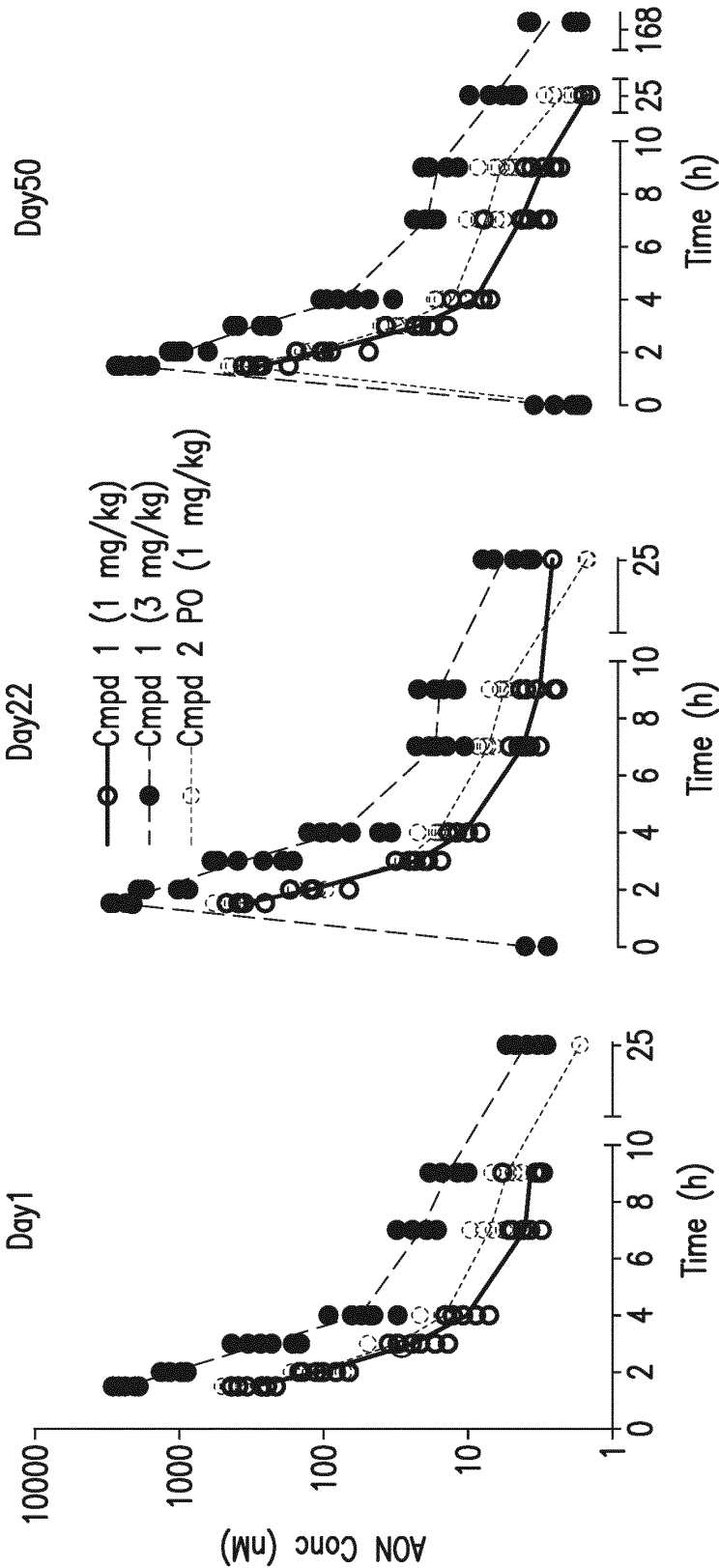


FIG.5

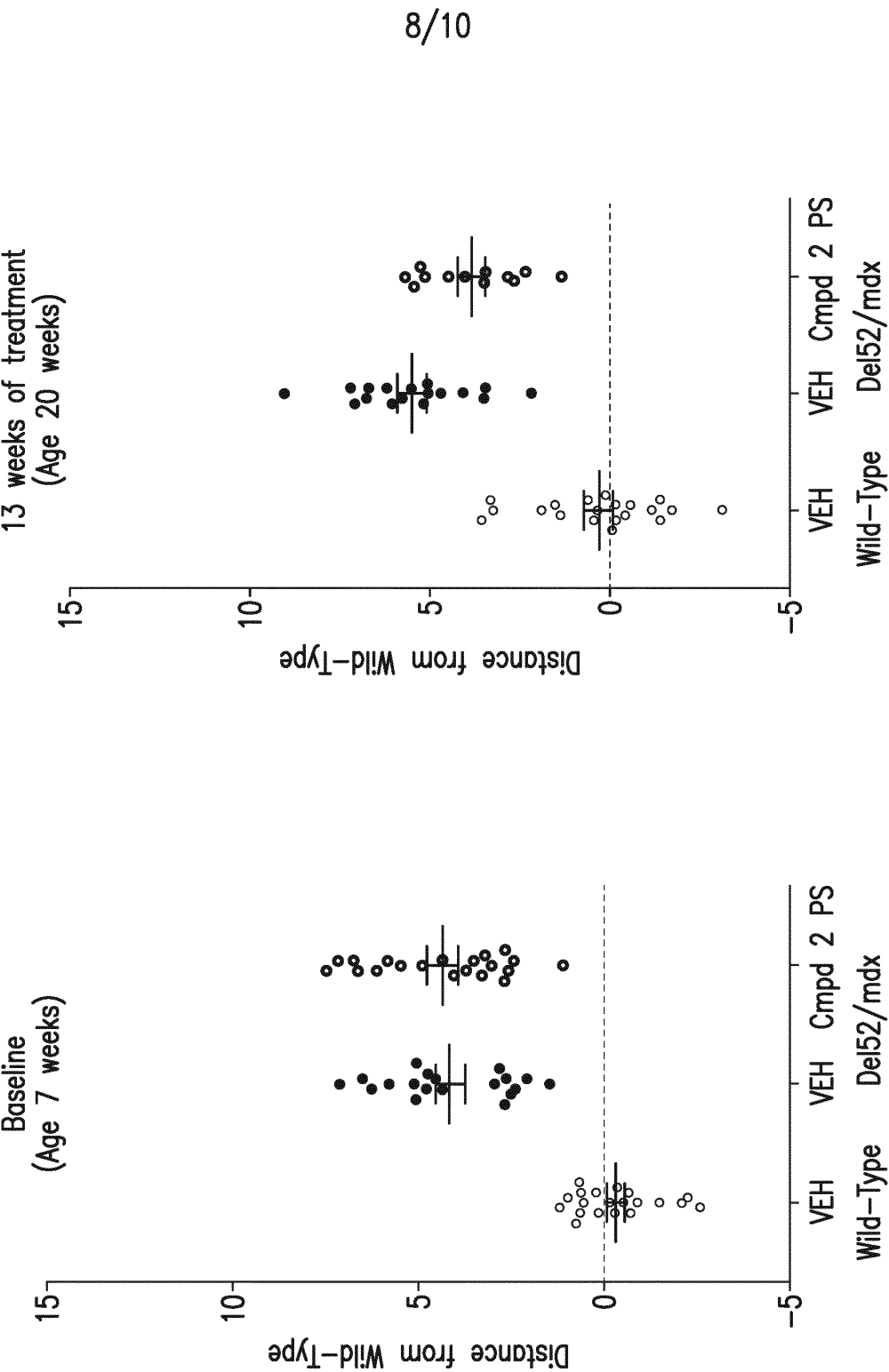


FIG.6

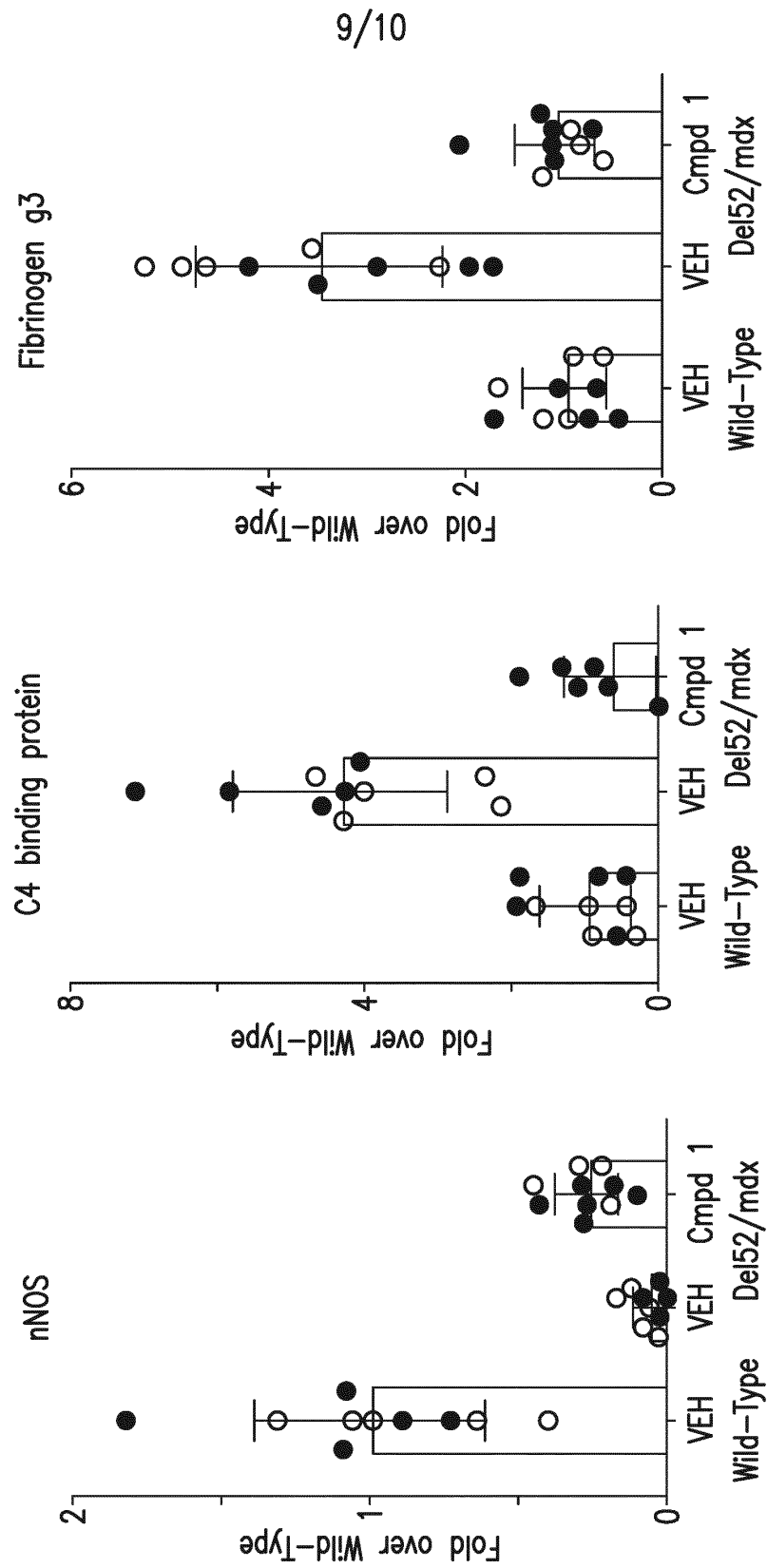


FIG.7

10/10

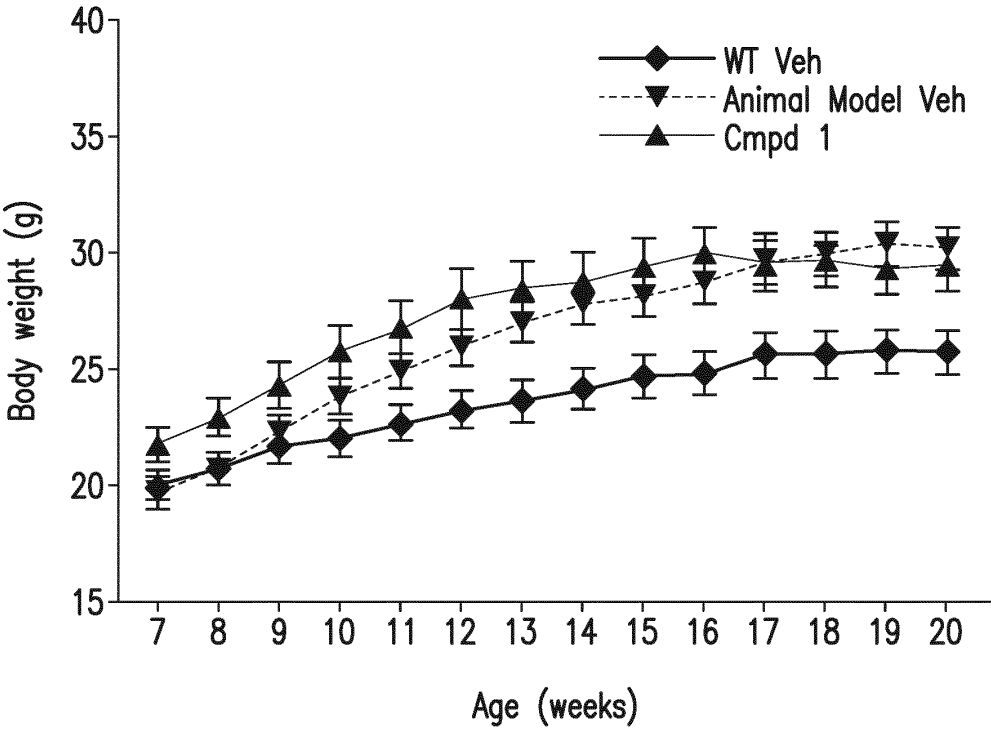


FIG.8