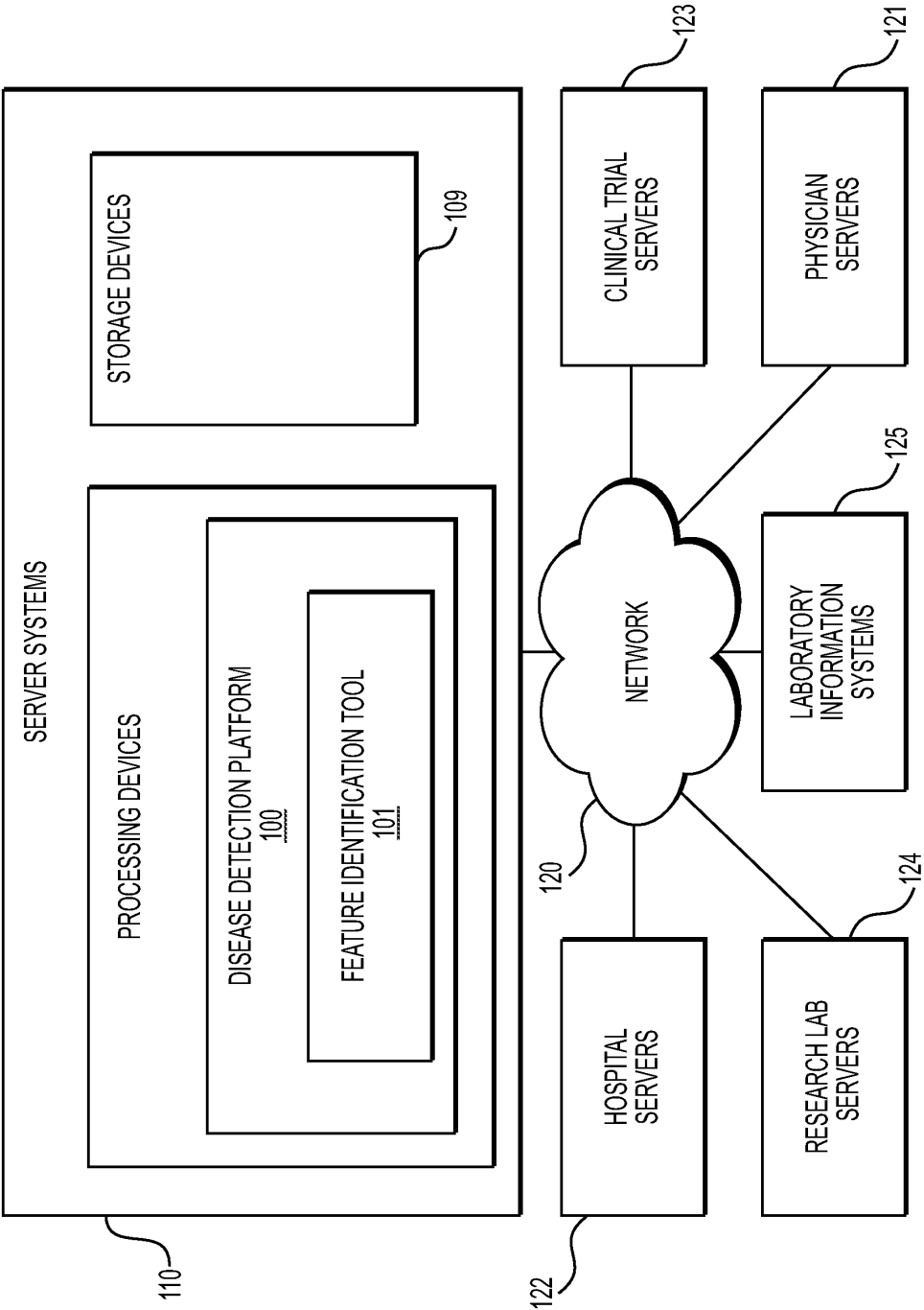




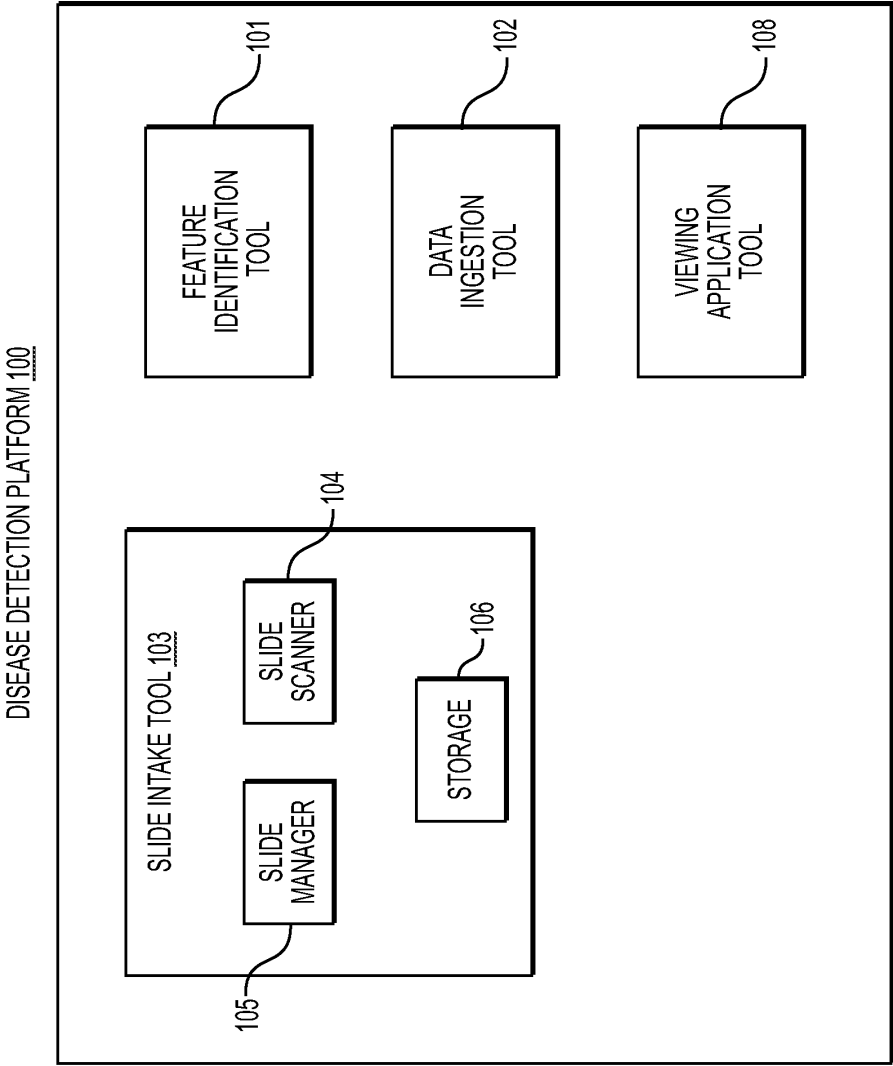


FIG. 1B

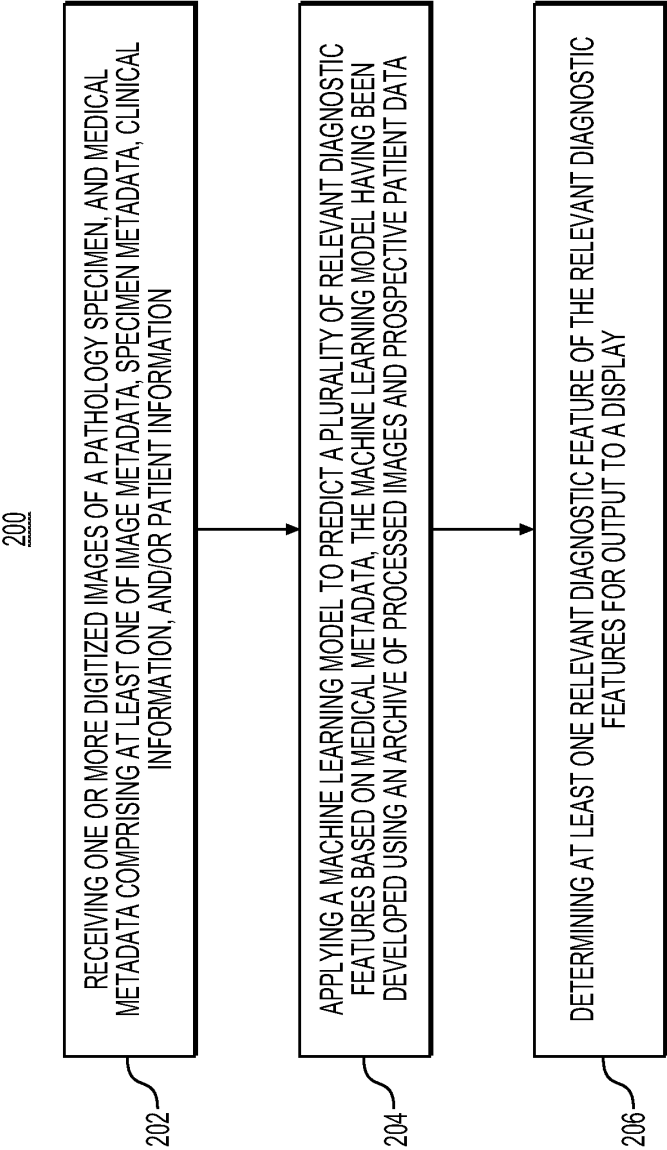

FIG. 2

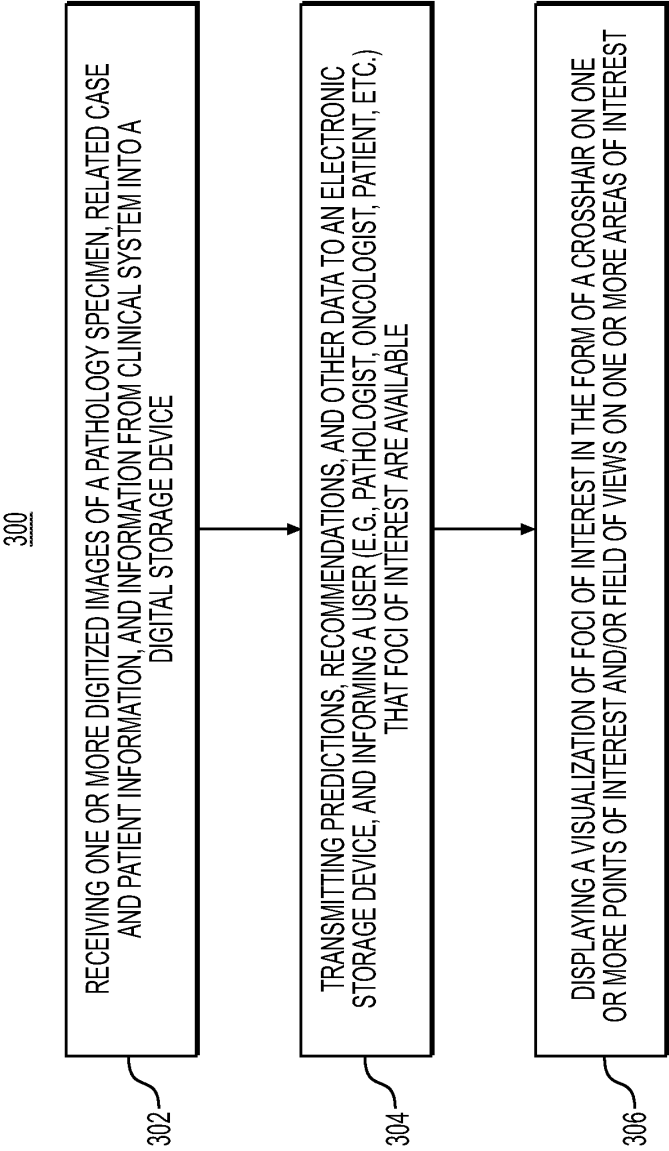

FIG. 3

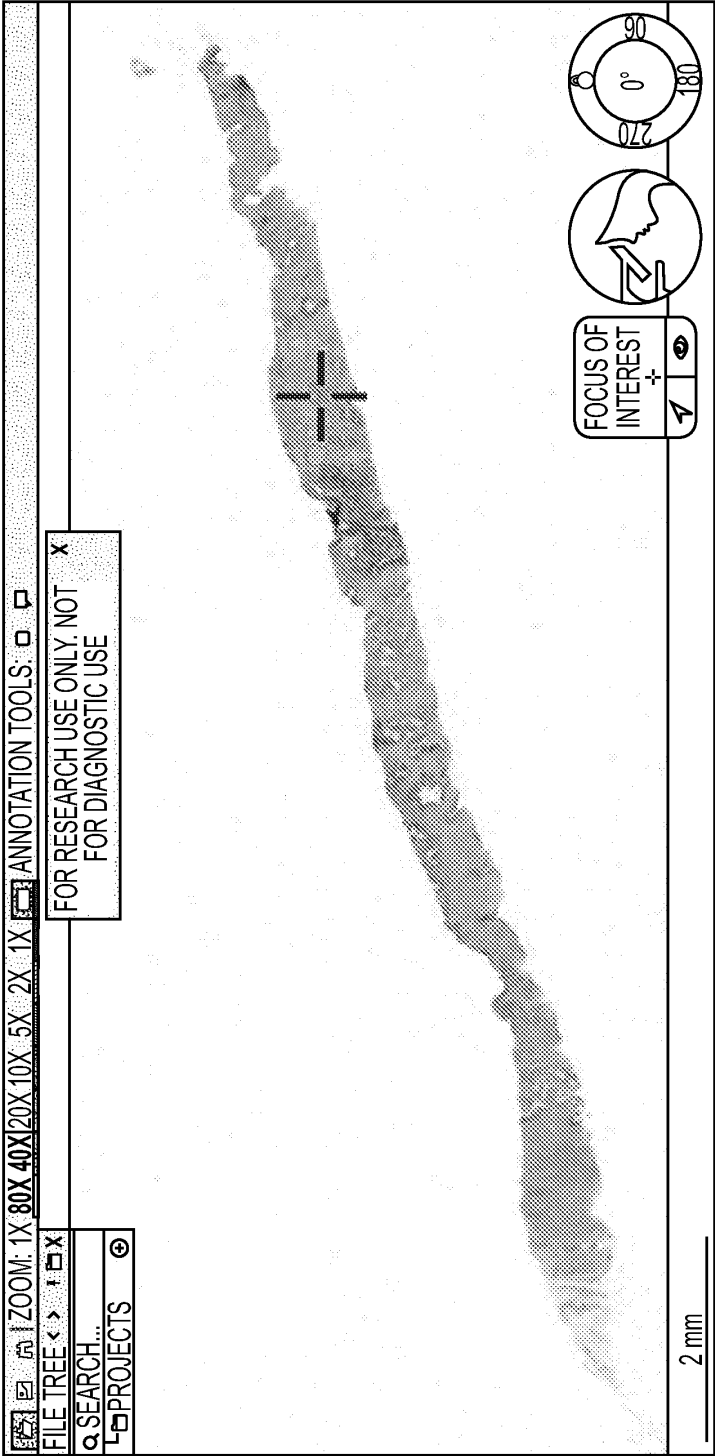

FIG. 4

PAIGE REPORT

INVASIVE DUCTAL CARCINOMA
POORLY DIFFERENTIATED

NOTTINGHAM SCORE: 8
MITOTIC COUNT:

NUCLEAR SCORE: 3
TUBULECOUNT: 3

AGREE MODIFY

PATIENT QUEUE ☒

P20-49

P20-51

P20-60

P20-63

P20-68

P20-78

P20-79

P20-85

P20-89

P20-92

P20-93

NEW STAINS / LEVELS

FIG. 5

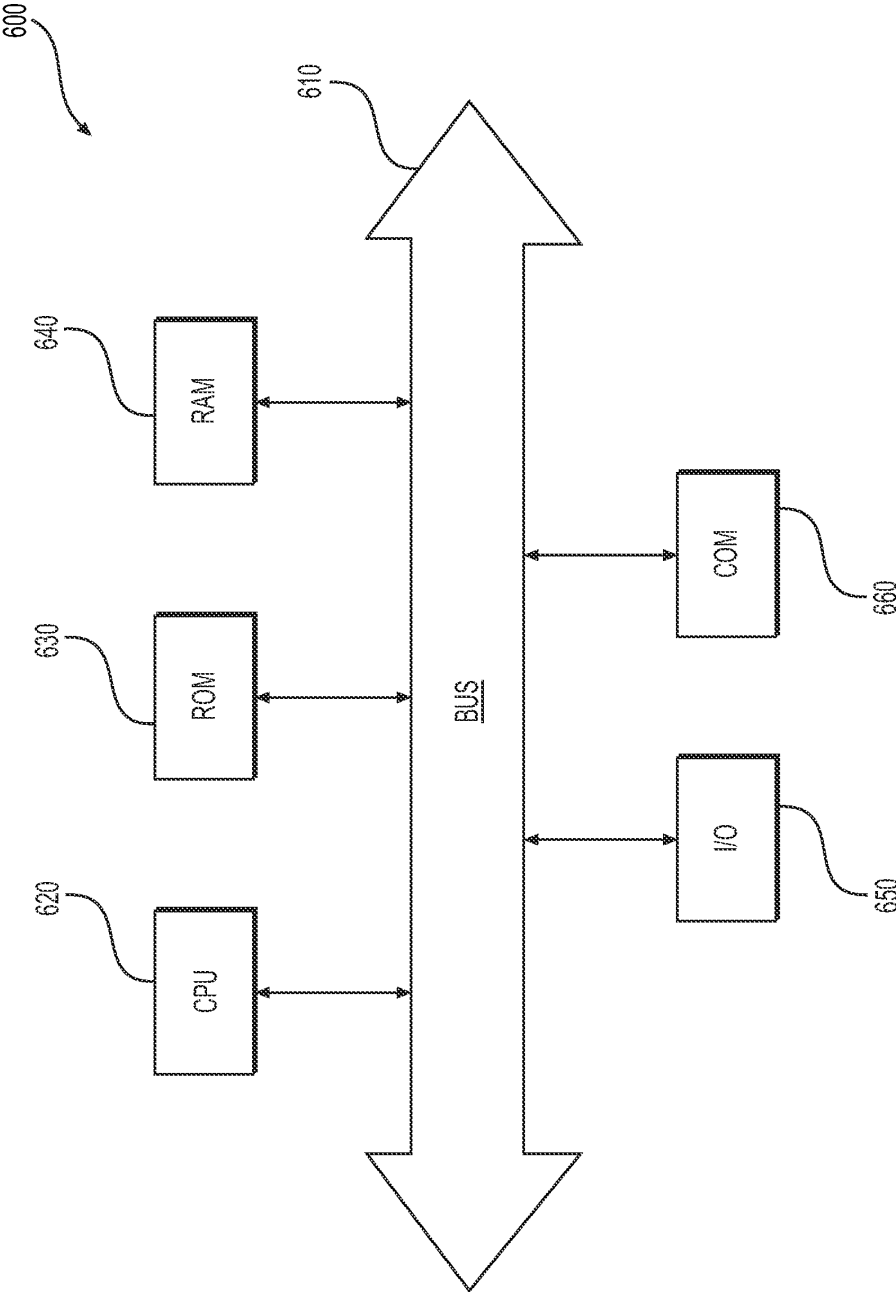

FIG. 6