[図1]



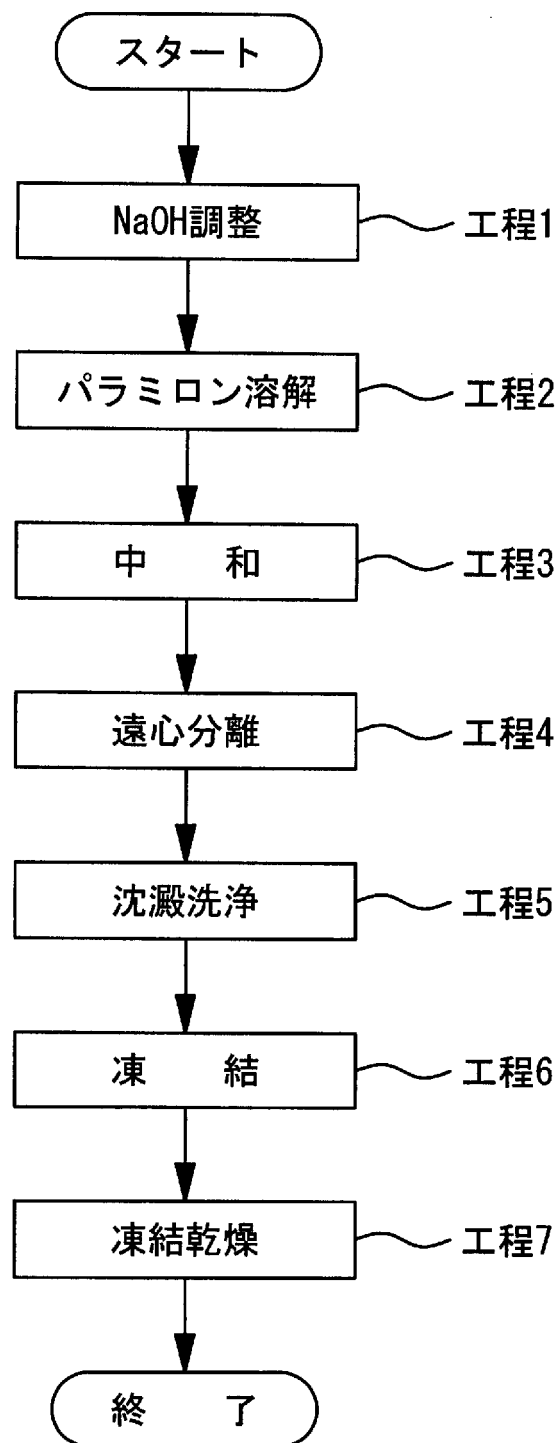

[図2]



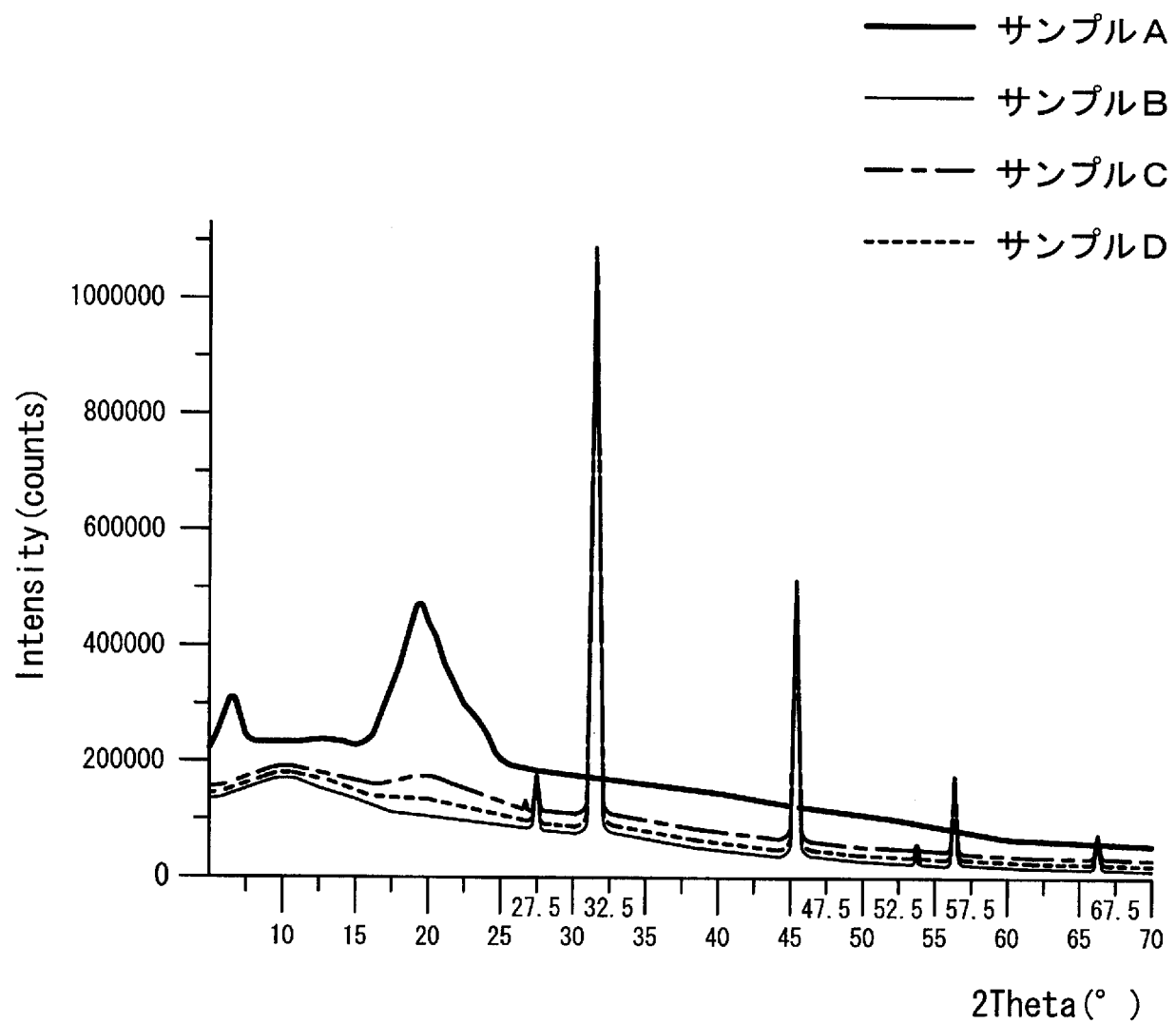

[図3]



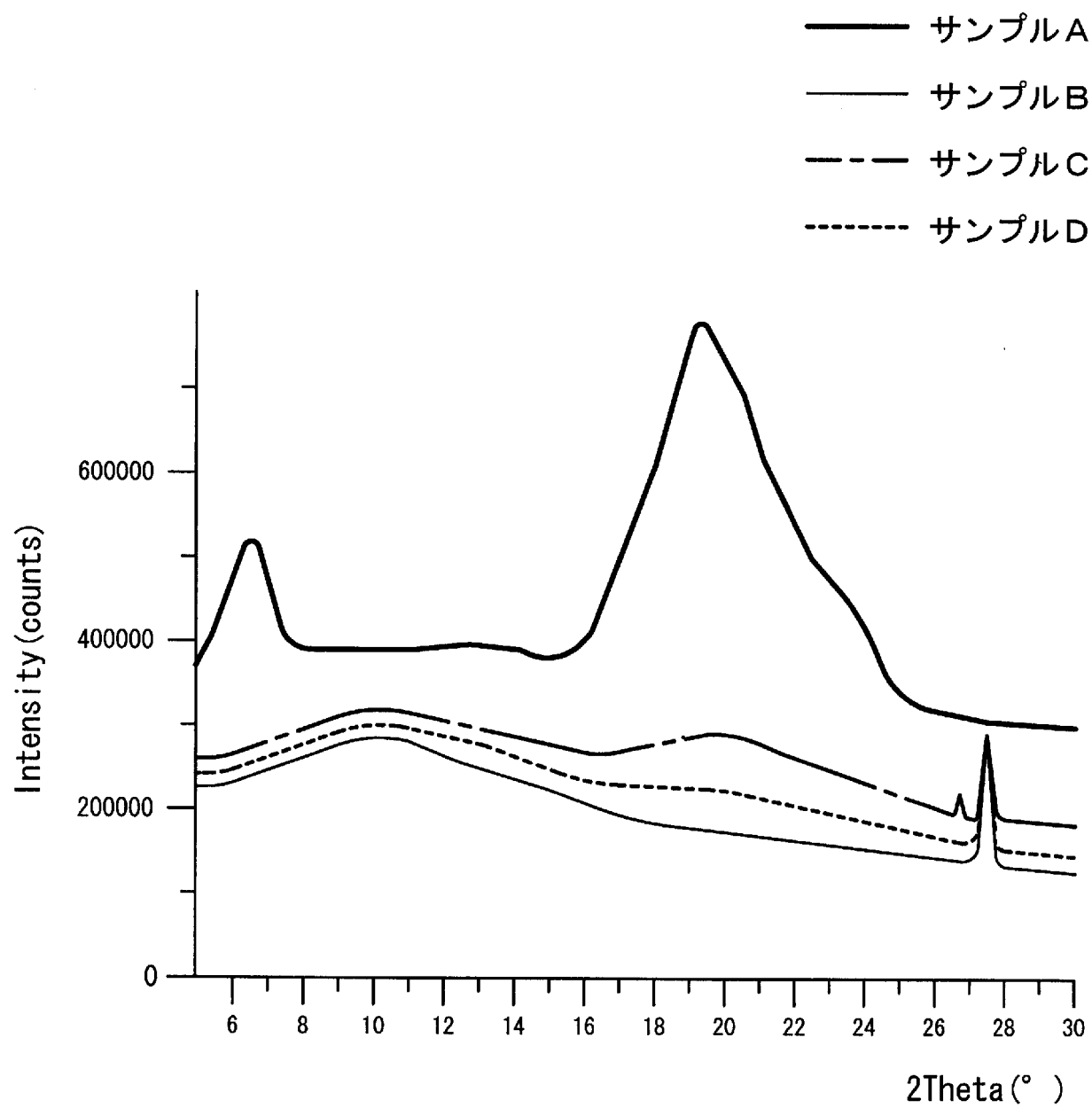

[図4]

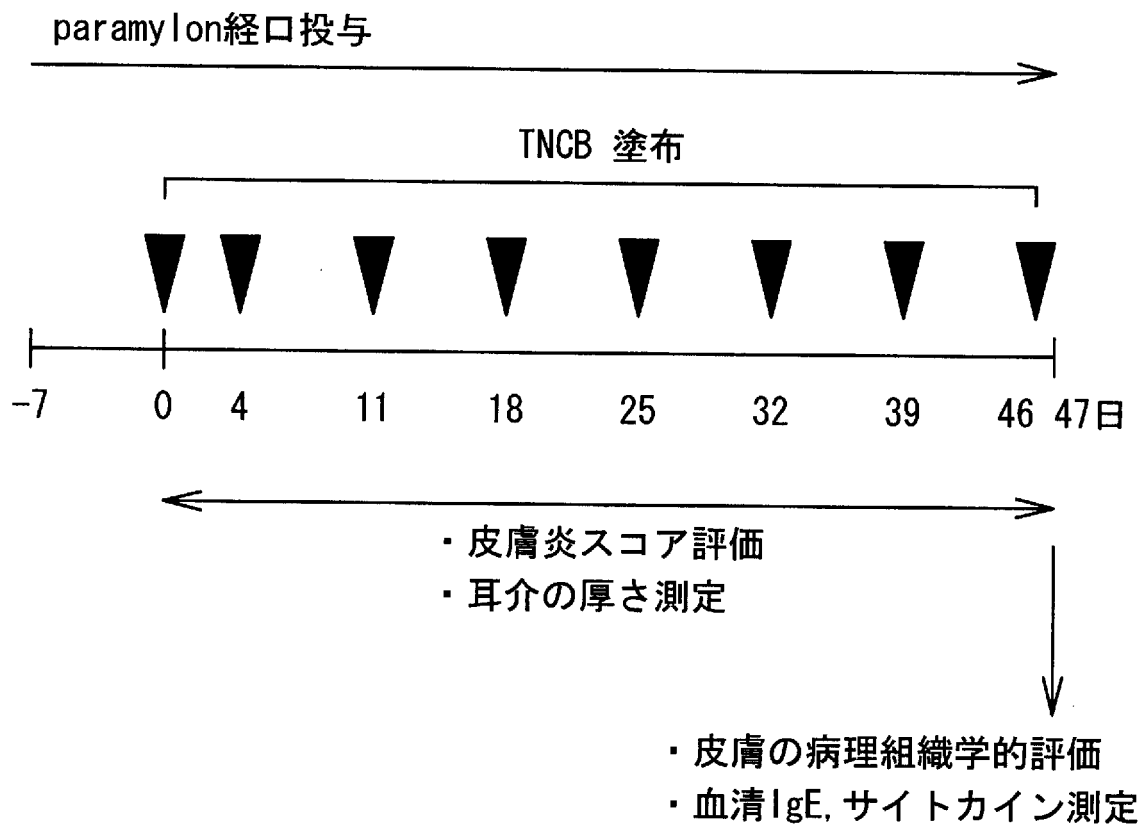

[図5]

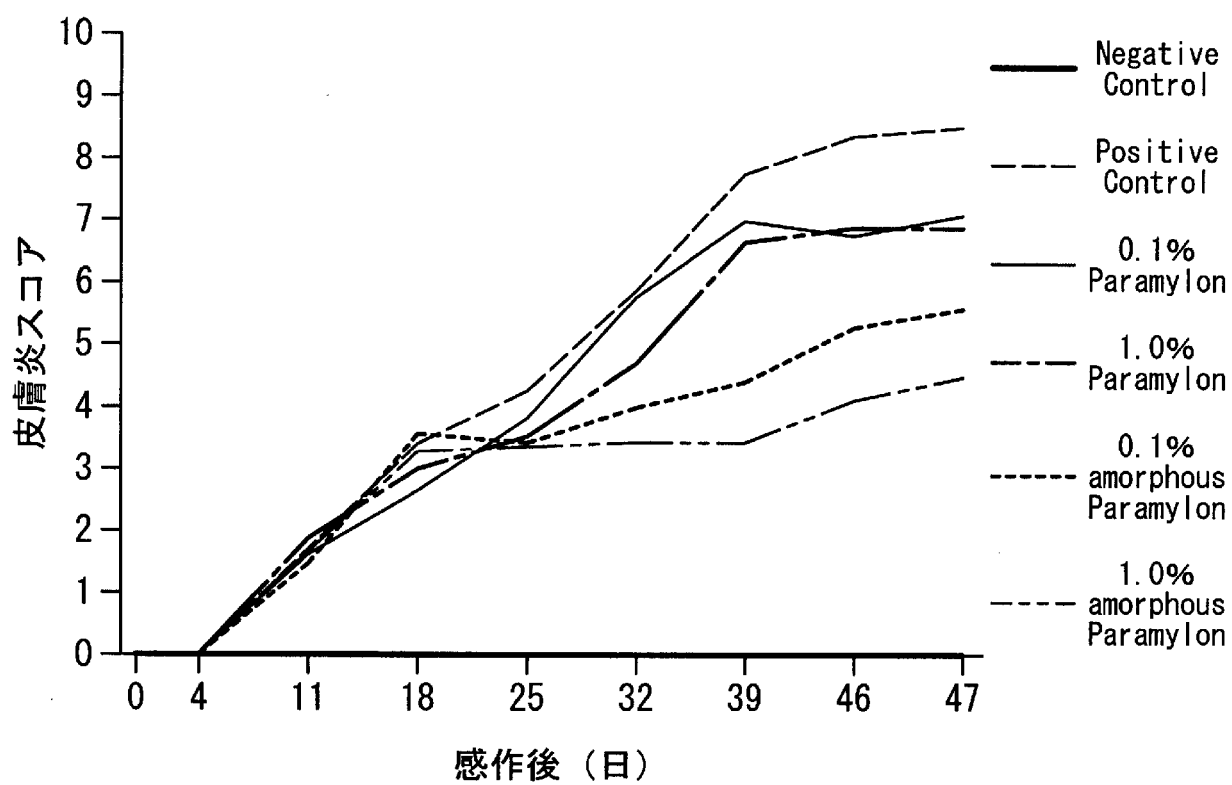

[図6]

ParamylonのTNCB誘発皮膚炎への影響

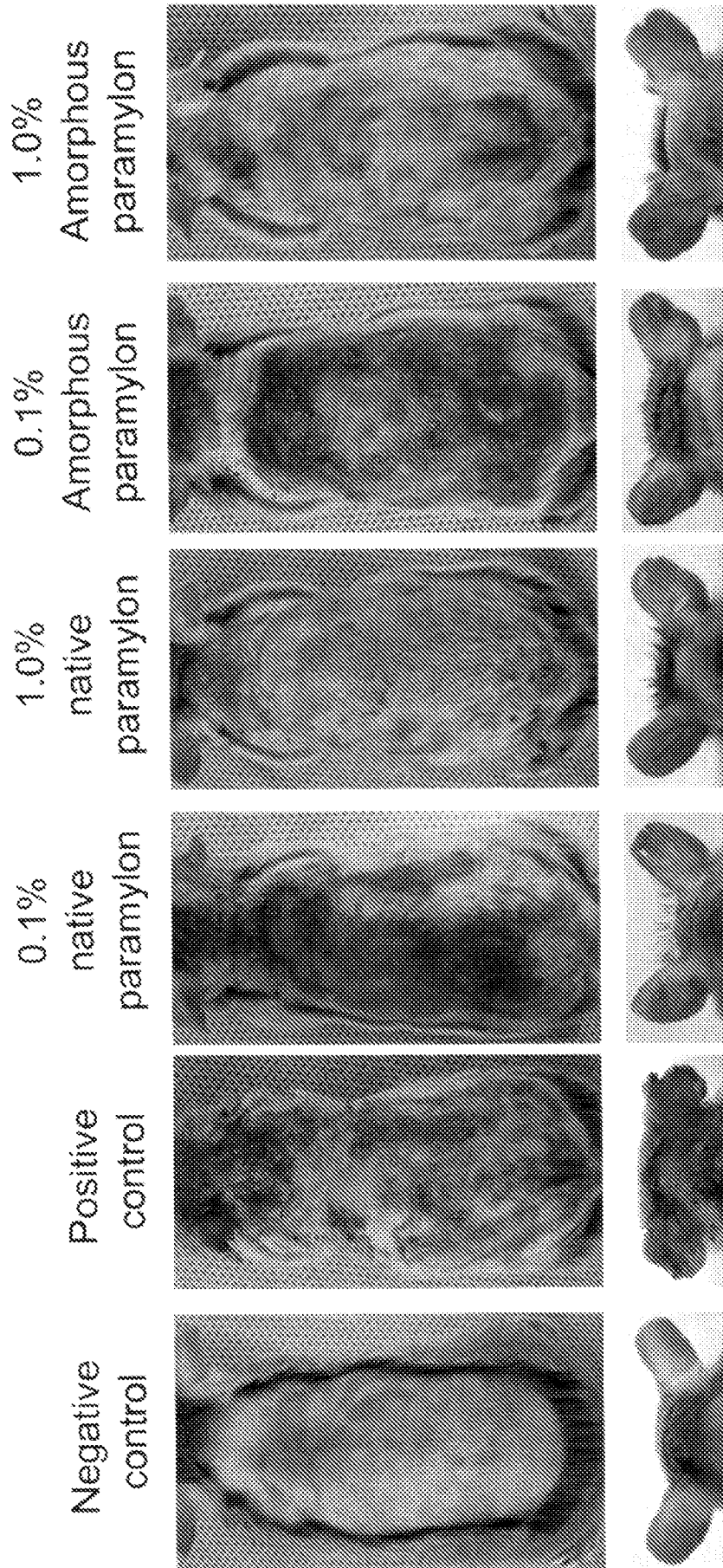

[図7]

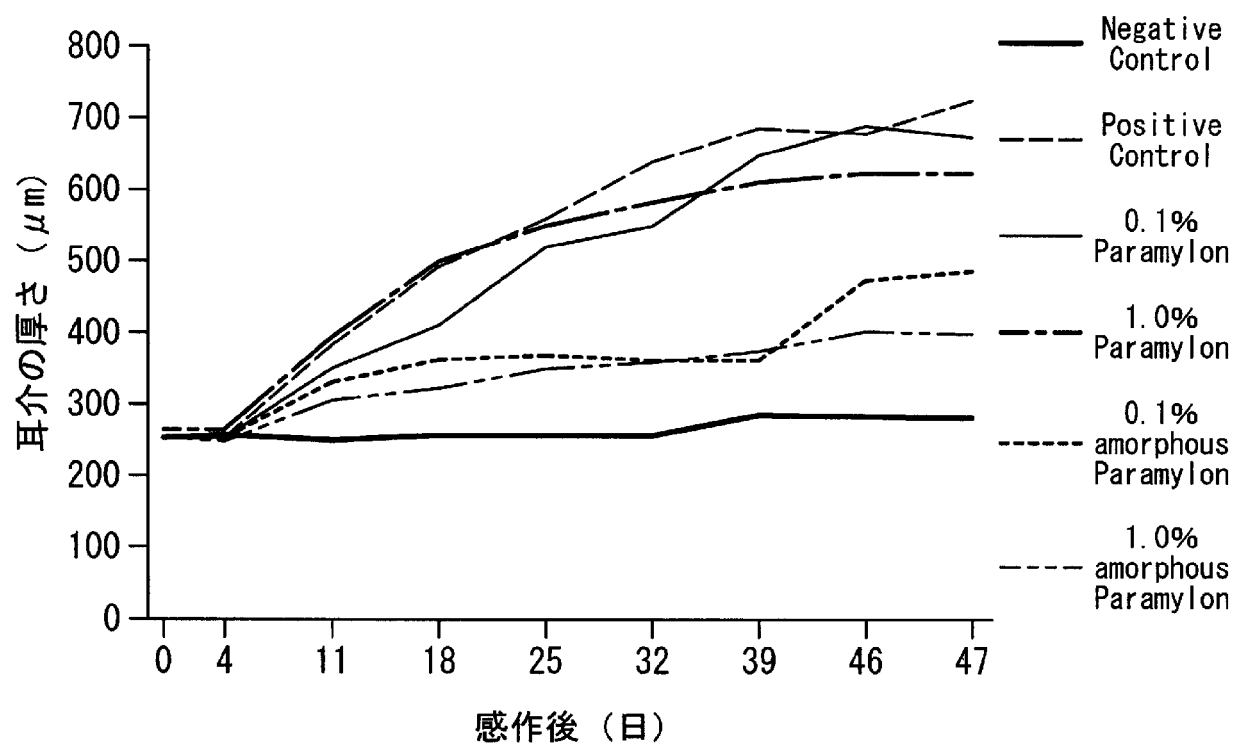

[図8]

耳介皮膚の病理組織学的特徴



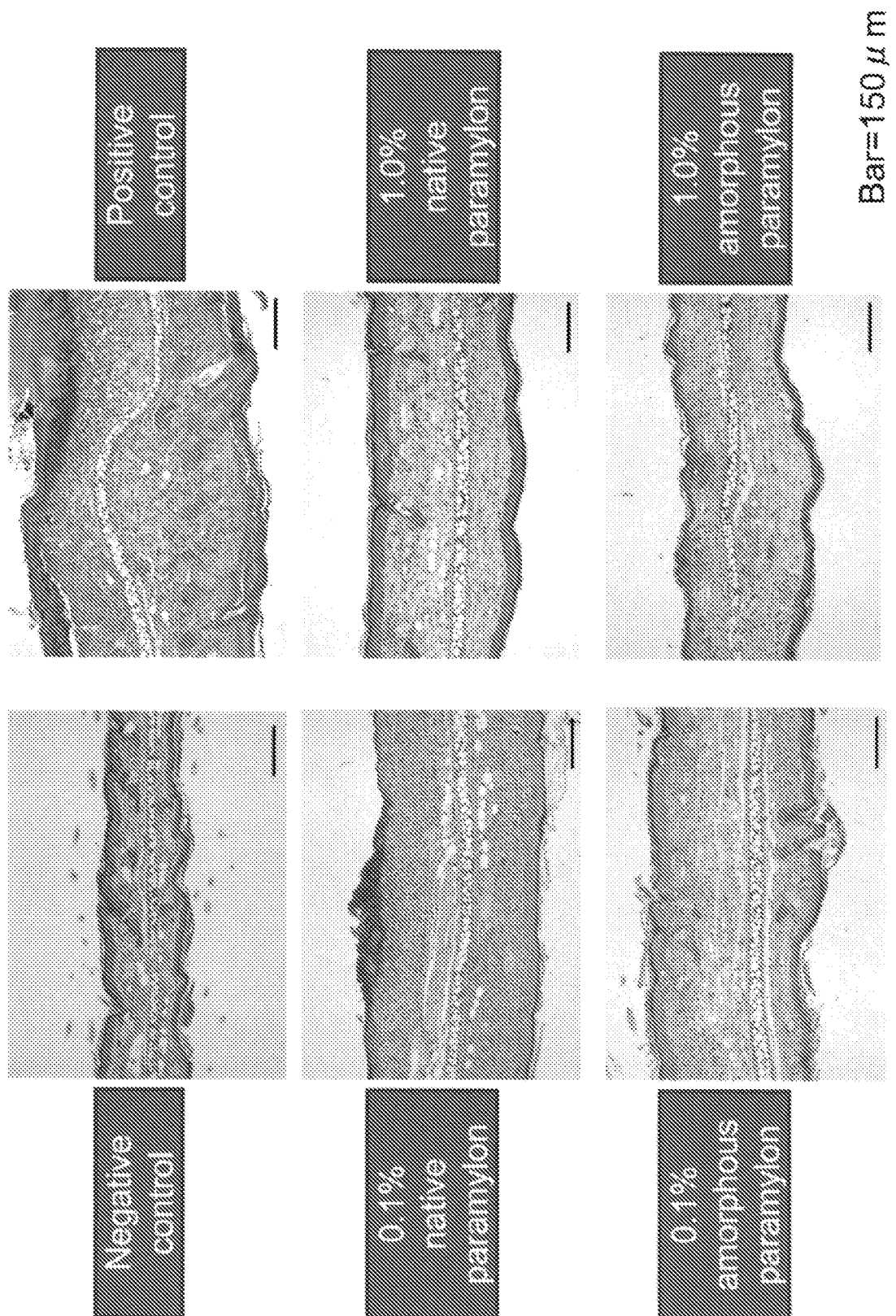

[図9]

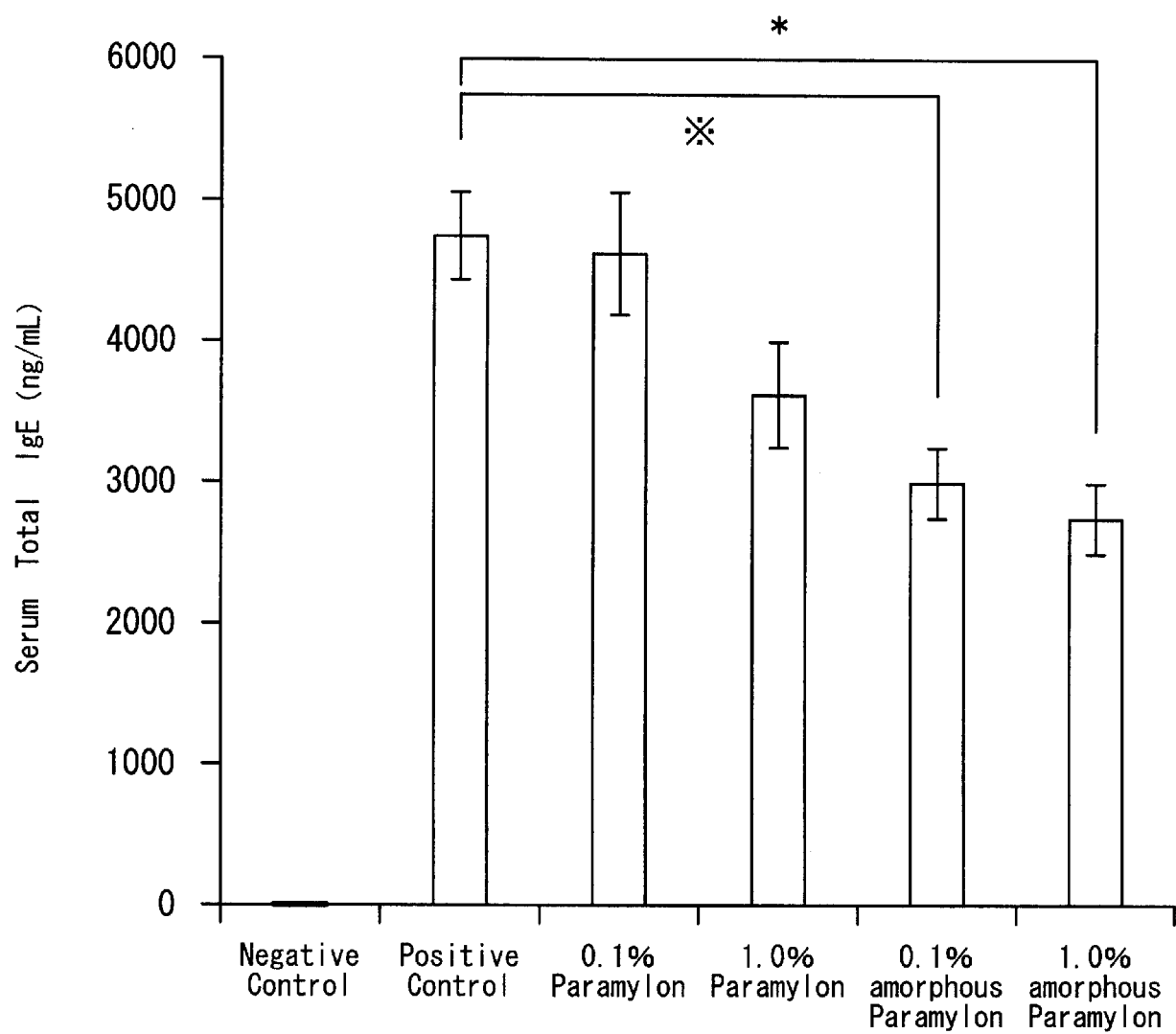

* $p < 0.05$ X $p < 0.05$

[図10]



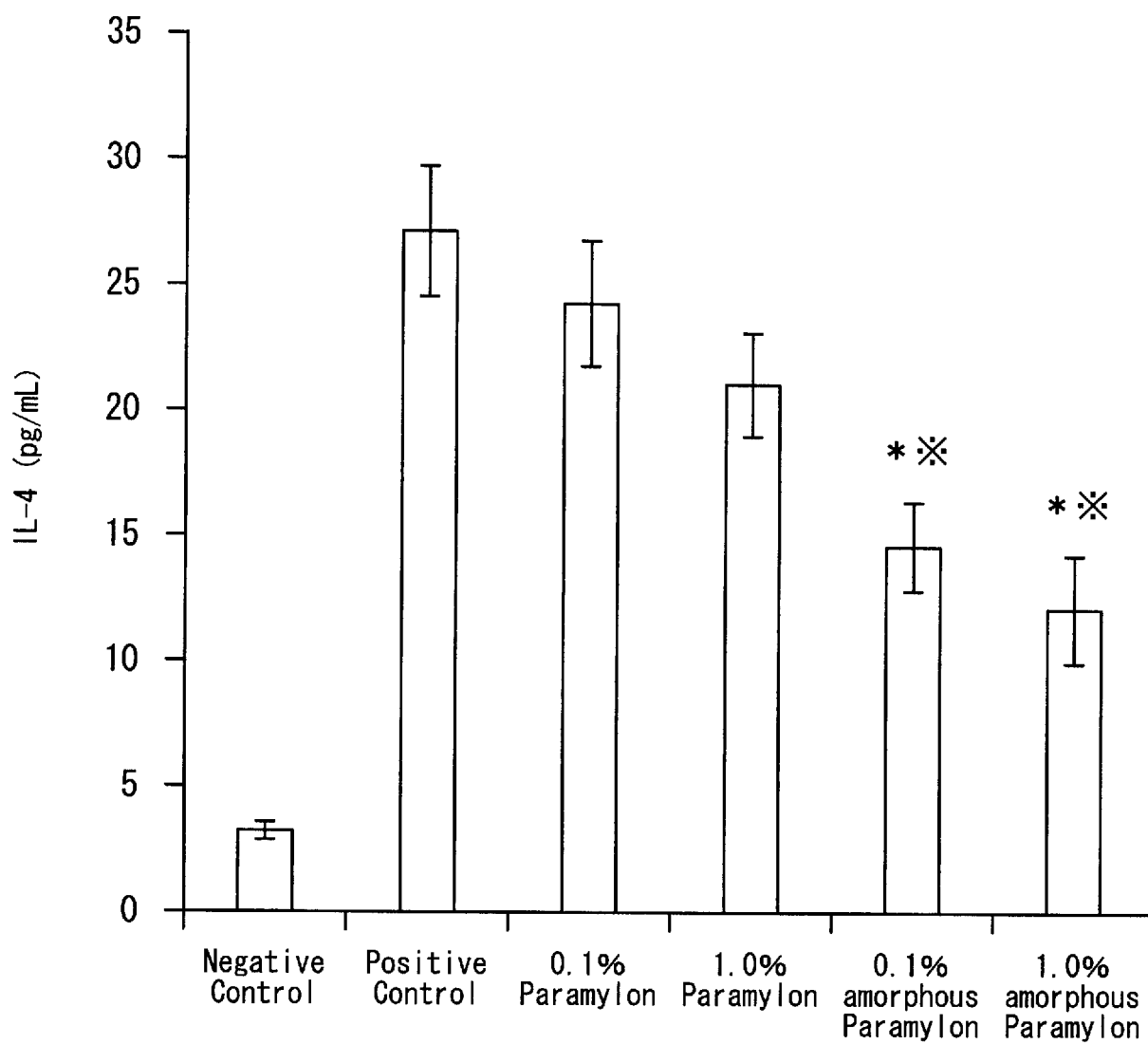

* Significantly different from positive control group ($p < 0.05$)

※ Significantly different from 0.1% control group ($p < 0.05$)

[図11]

