

Fig. 1:

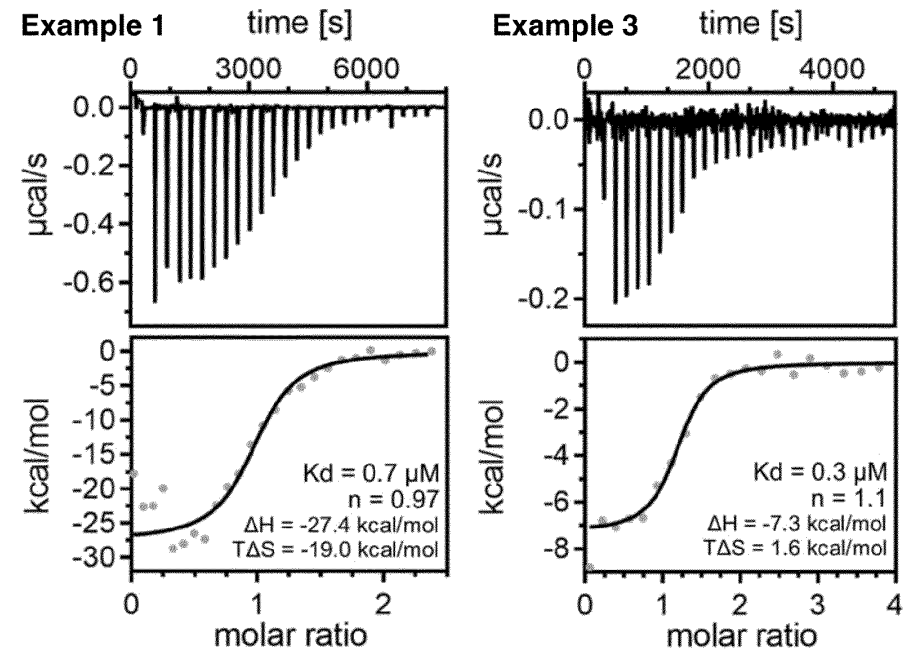

Fig. 2:

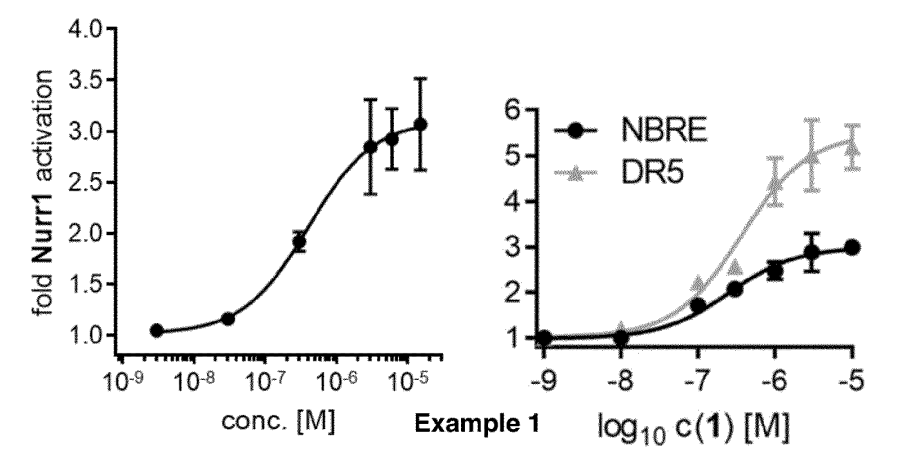

Fig. 3:

Example 1 (Calcium salt)

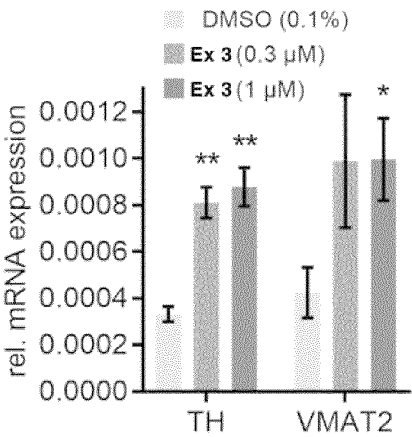

Fig. 4:

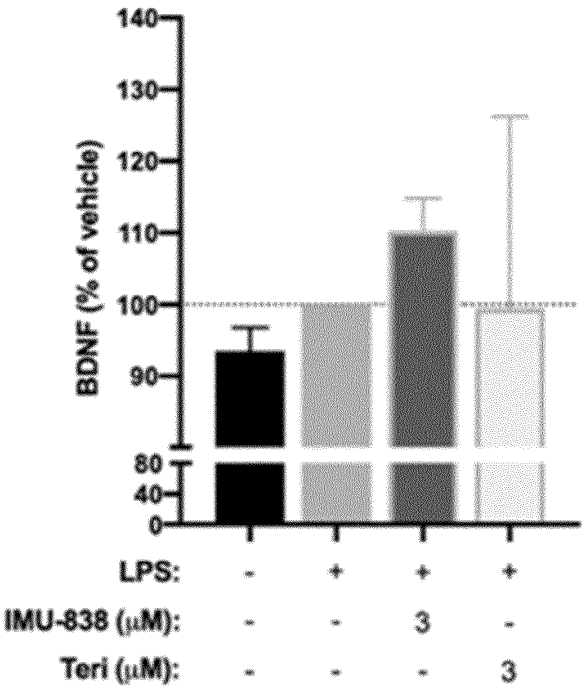

Fig. 5:

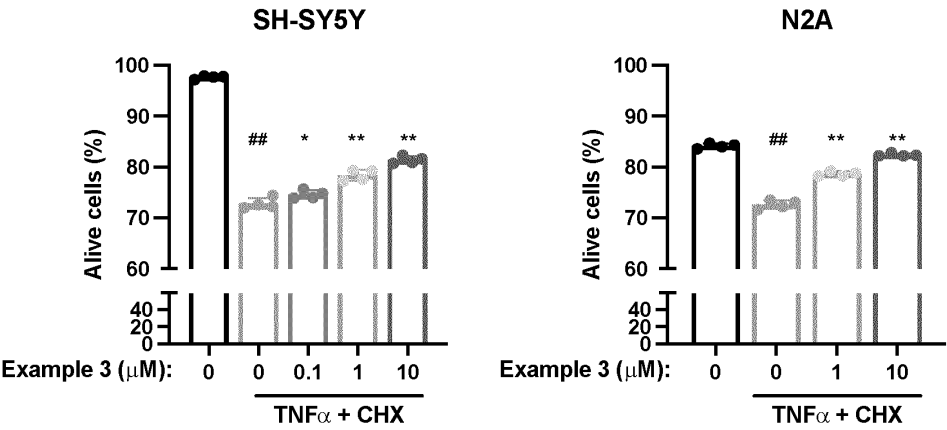

Fig. 6:

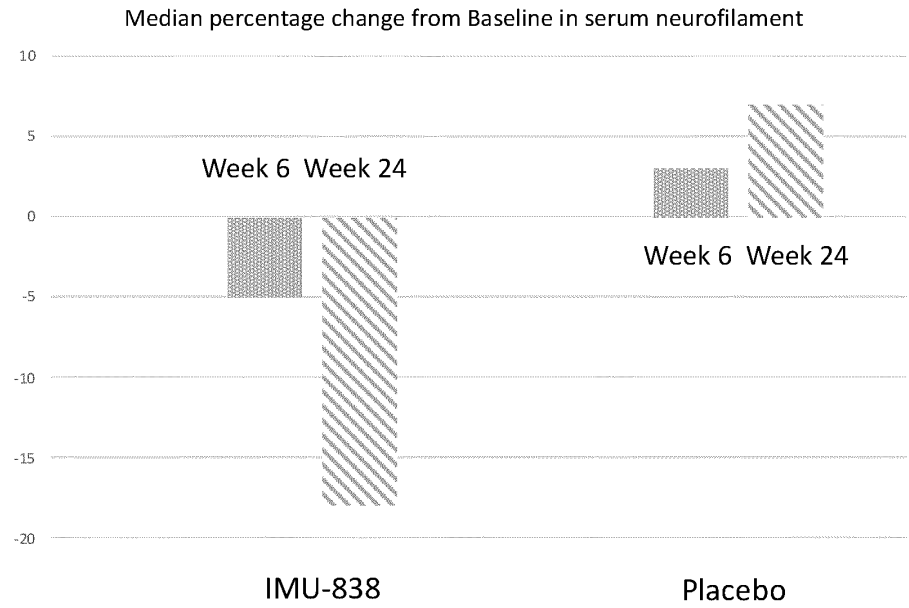

Fig. 7:

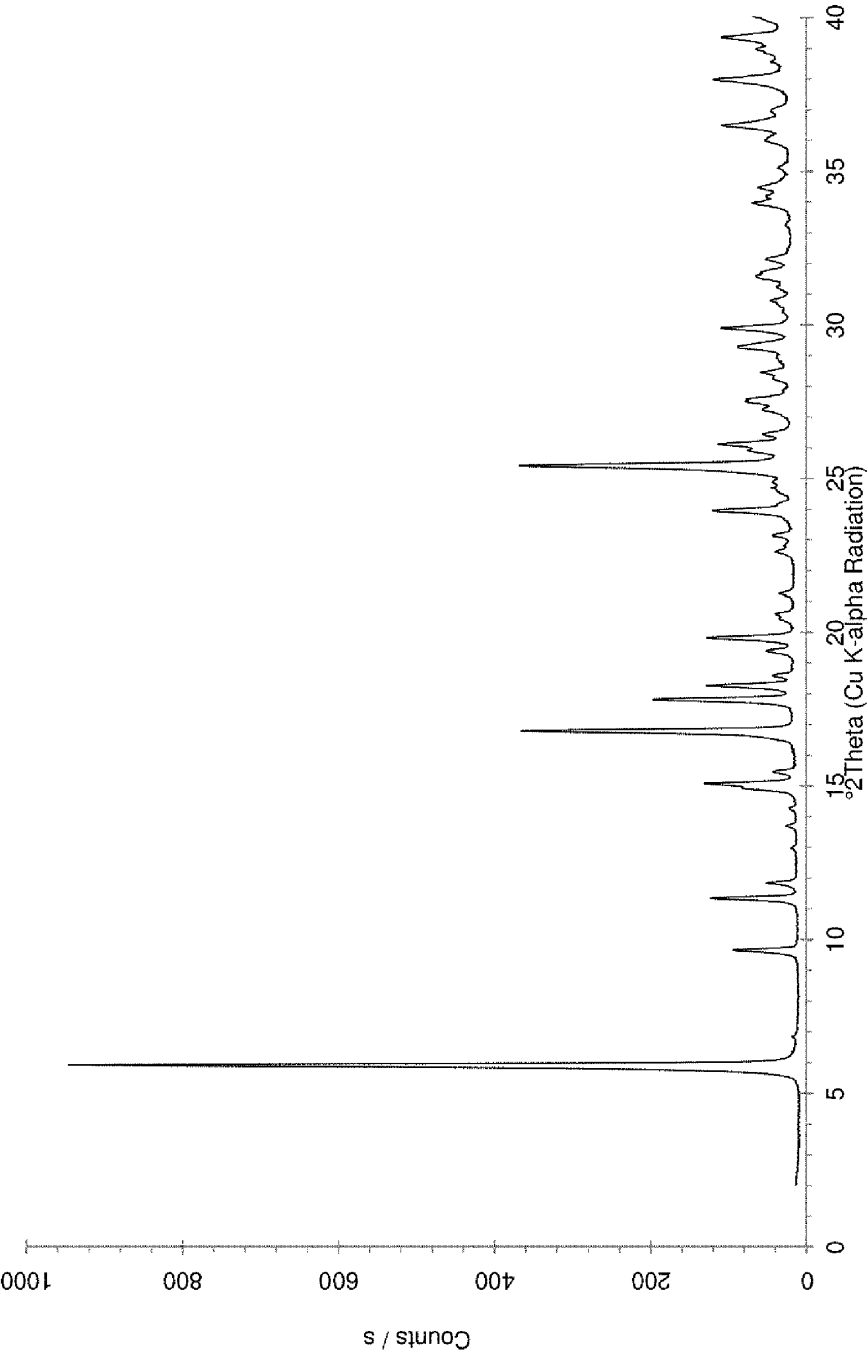

Fig. 8:**RRMS**

Relapses and MRI lesions dominate clinical course

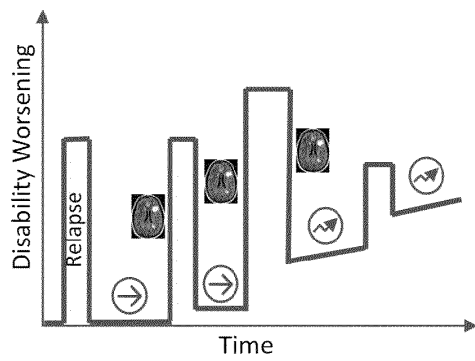

**Active SPMS**

Fewer relapses and lesions with continuous disability progression

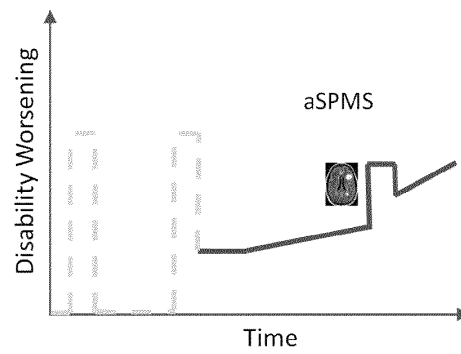

**Non-active SPMS**

Relapses have stopped, but disability progression continues

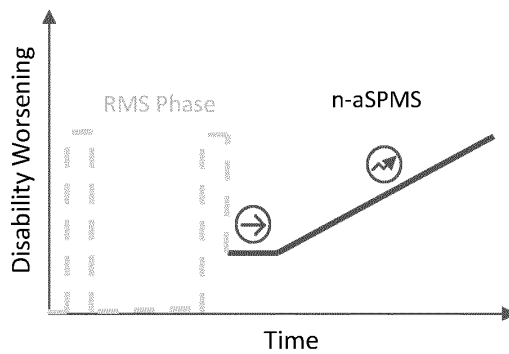

**PPMS**

Disability worsening without relapses from the start

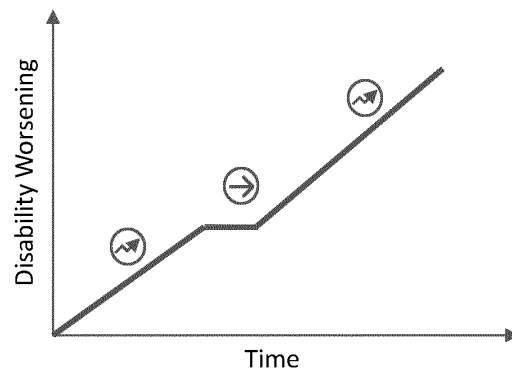

Fig. 9:

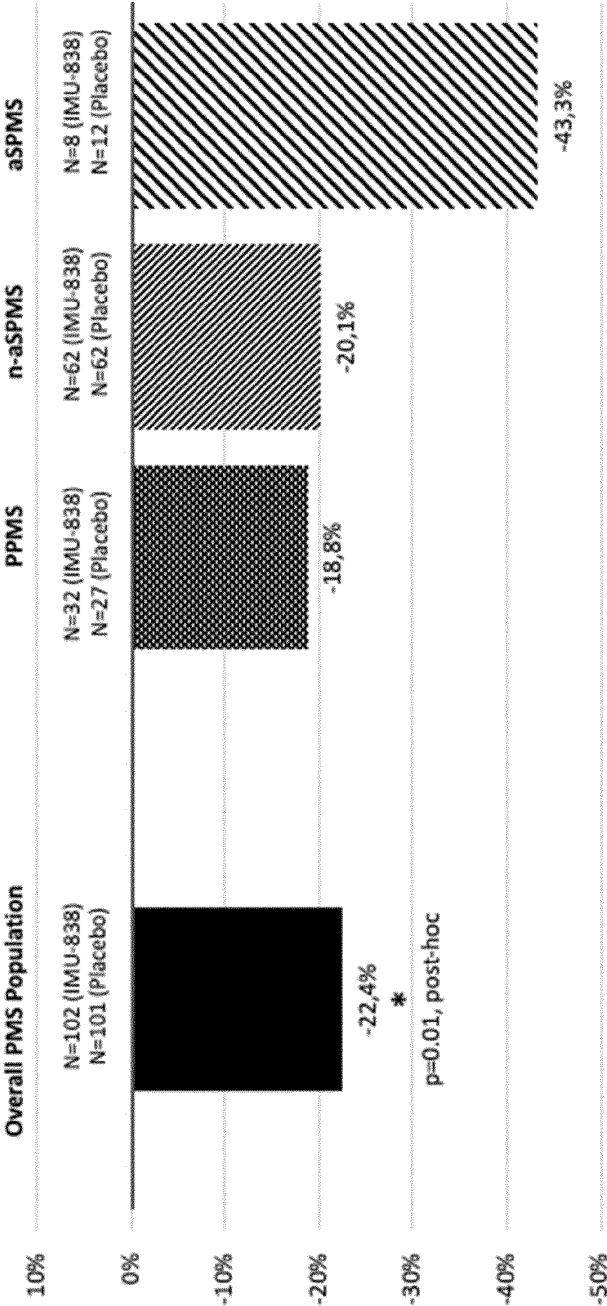

Fig. 10:

