

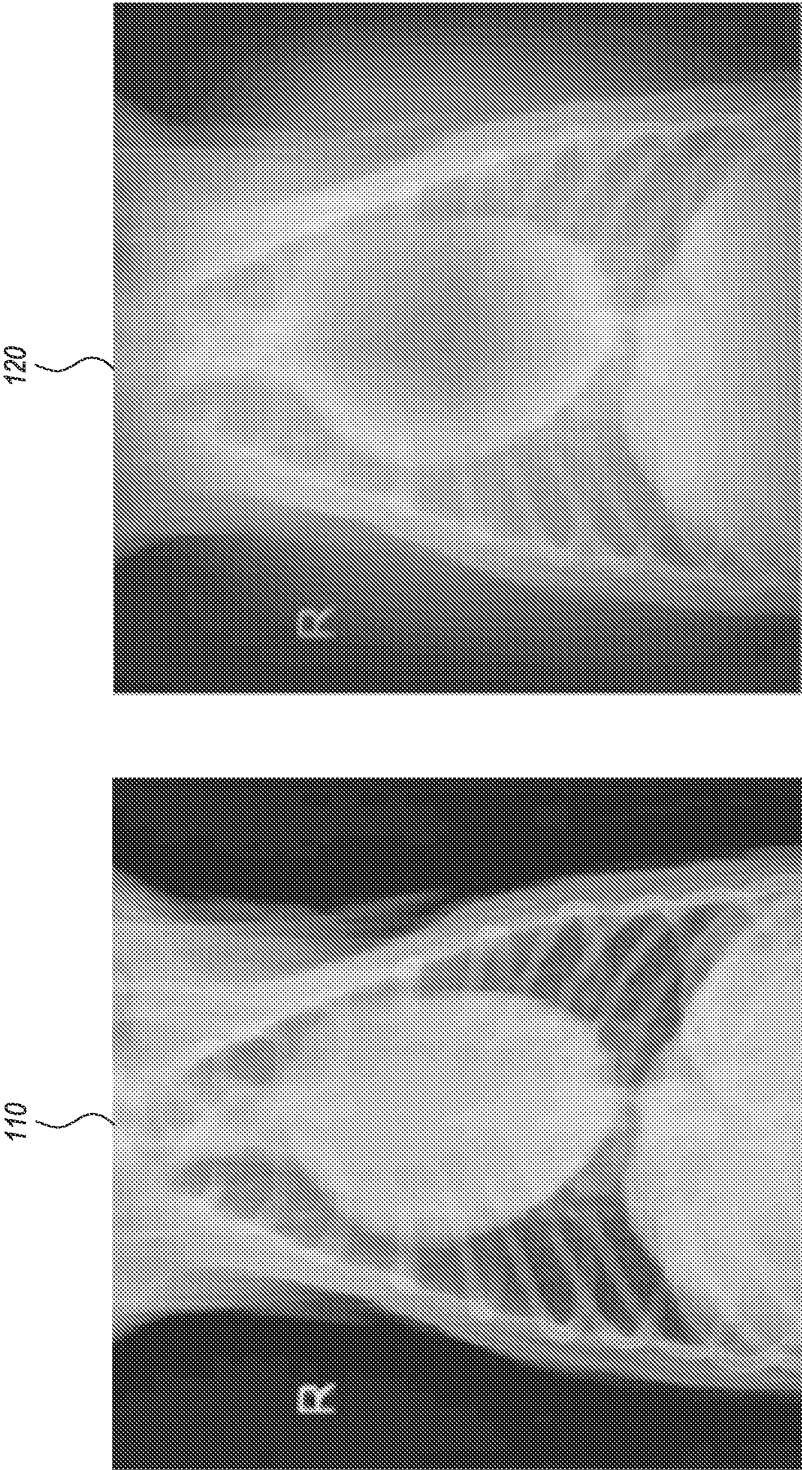
FIG. 1



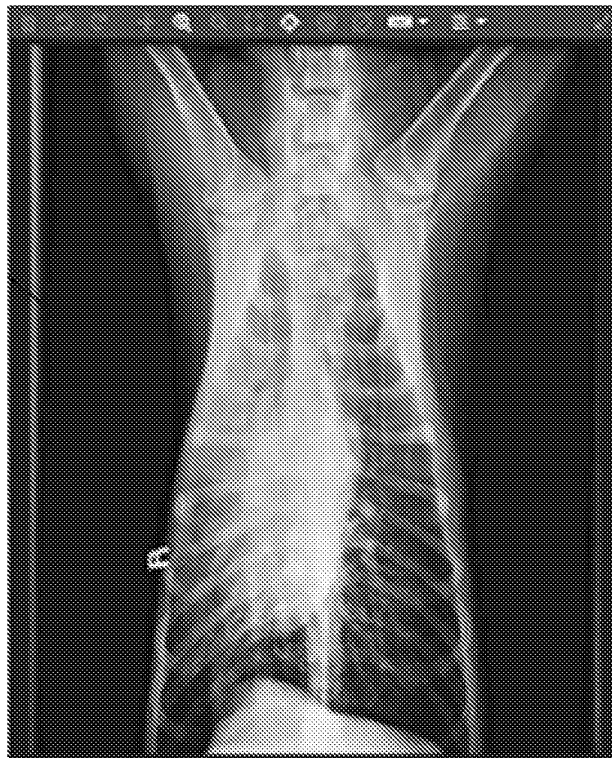

210

220

Pleural Space
☐ Pleural Effusion
☐ Pneumothorax
☐ Pleural Mass

Extra Thoracic
☐ Spondylosis
☐ Cervical trachea collapse/trachealis laxity
☐ Degenerative joint disease
☐ Gastric distention
☐ Abdominal effusion/loss of detail
☐ Intervertebral disc disease
☐ Luxation/Sub Luxation
☐ Aggressive lesion
☐ Hepatomegaly
☐ Foreign Material In Stomach
☐ Mass/nodule/lipoma

Other - Please identify

Select The species (required)

- ☐ Dog
☐ Cat

Select The Category

- ☐ Normal
☐ Abdomen
☐ Whole body image
☐ Not Suitable for Diagnosis
☒ Abnormal

Cardiovascular

- ☐ Cardiomegaly
☐ Right Ventricular Enlargement
☐ Left Ventricular Enlargement
☐ Right Atrial Enlargement
☐ Left Atrial Enlargement
☐ Aortic Abnormality
☐ Main Pulmonary Artery Enlargement
☐ Mass

Pulmonary Structures

- ☐ Interstitial - Unstructured
☐ Interstitial - Nodule
☐ Alveolar
☐ Interstitial
☐ Vascular
☐ Pulmonary Mass

Mediastinal Structures

- ☐ Oesophageal Dilation
☐ Tracheal Collapse
☐ Tracheal Deviation
☐ Lymphnode enlargement
☐ Mass

FIG. 2

300

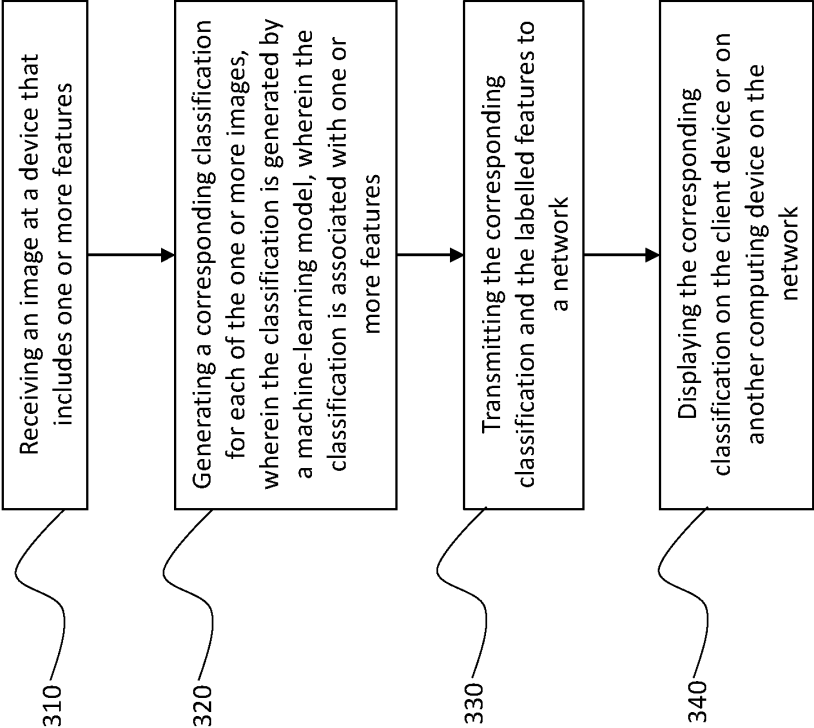

FIG. 3

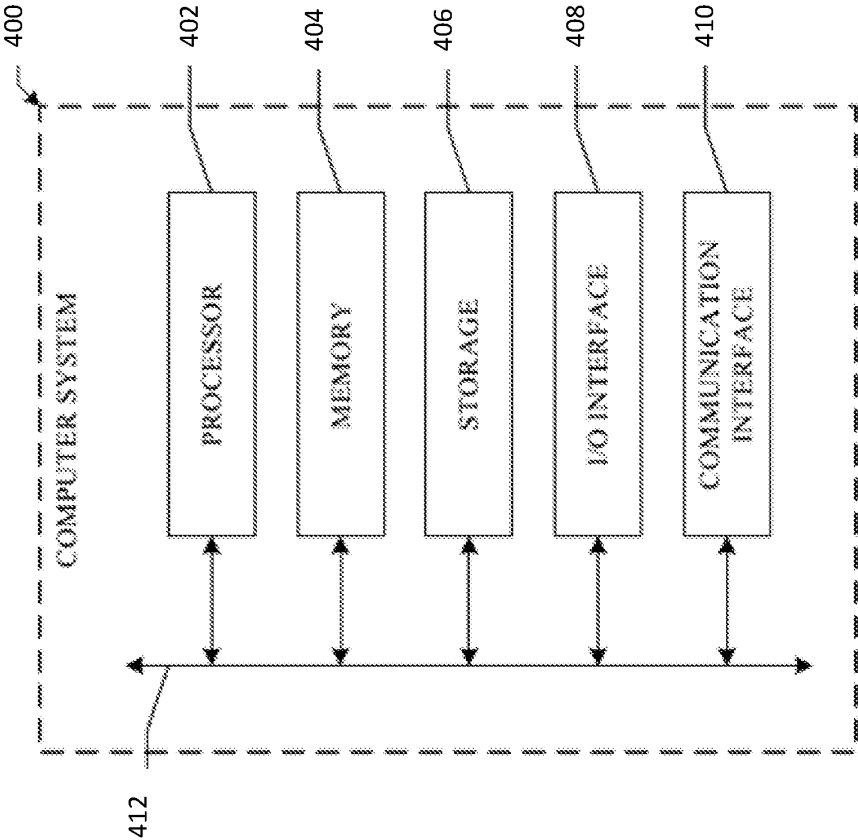

FIG. 4

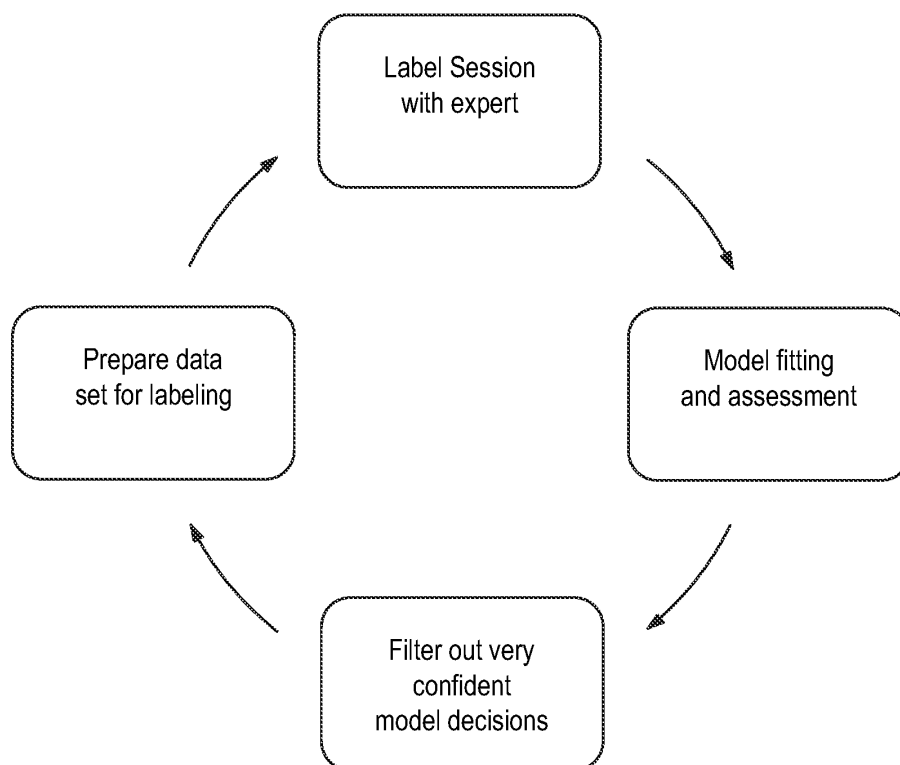

**FIG. 5**

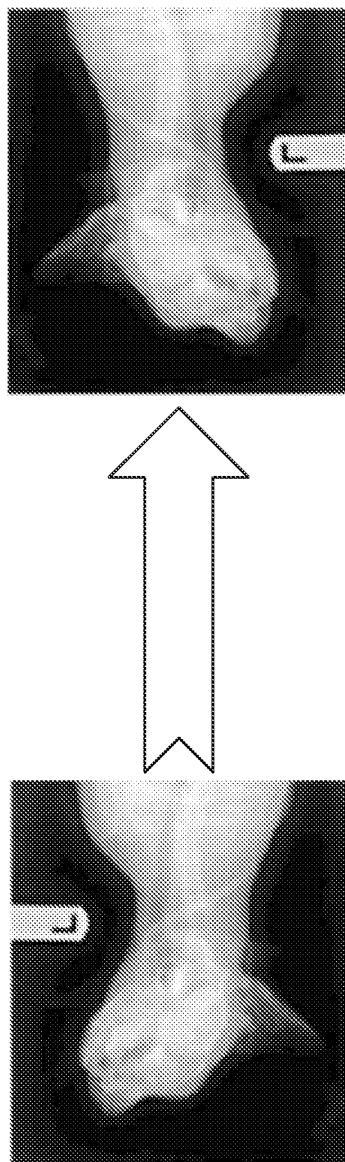

FIG. 6

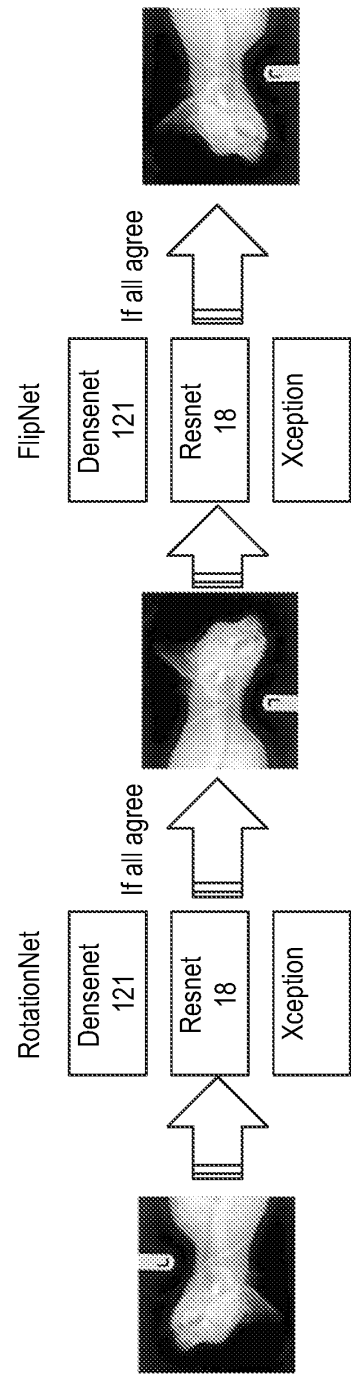

FIG. 7

FIG. 8

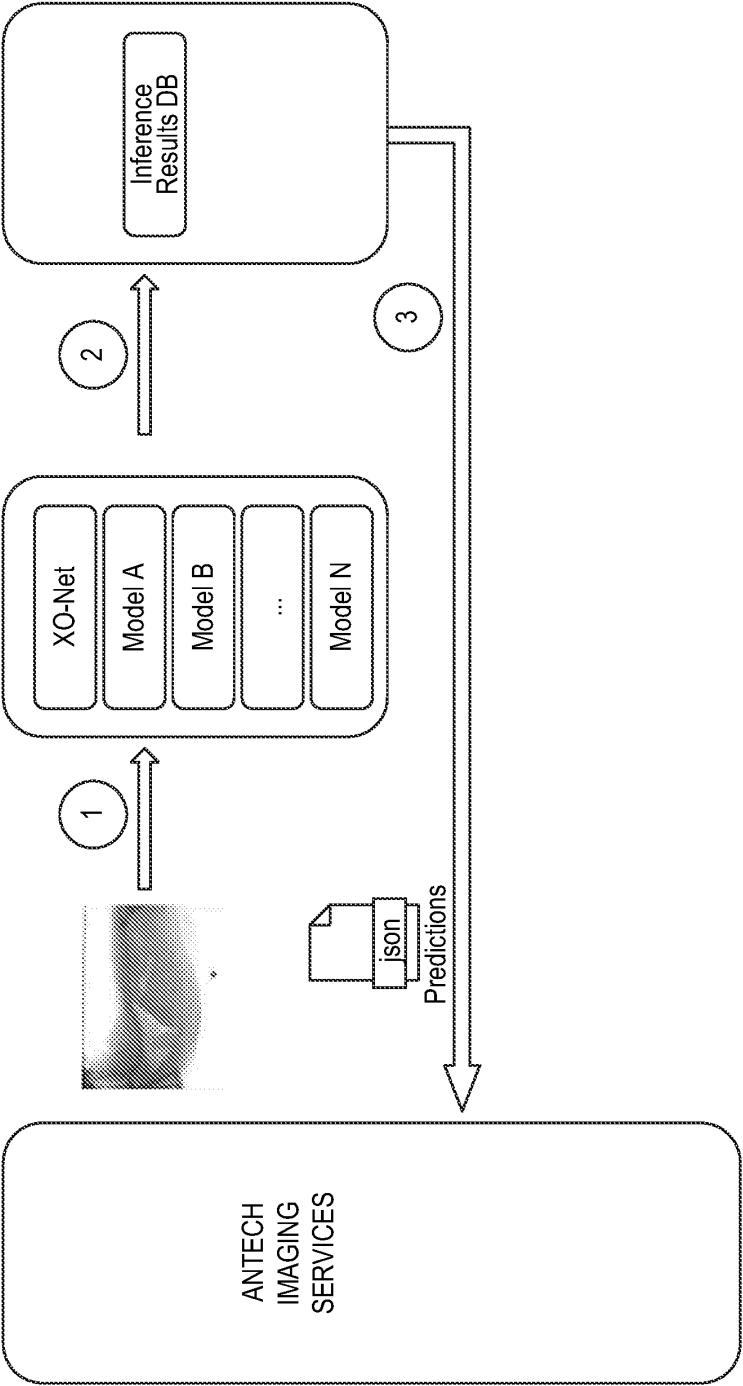

FIG. 9

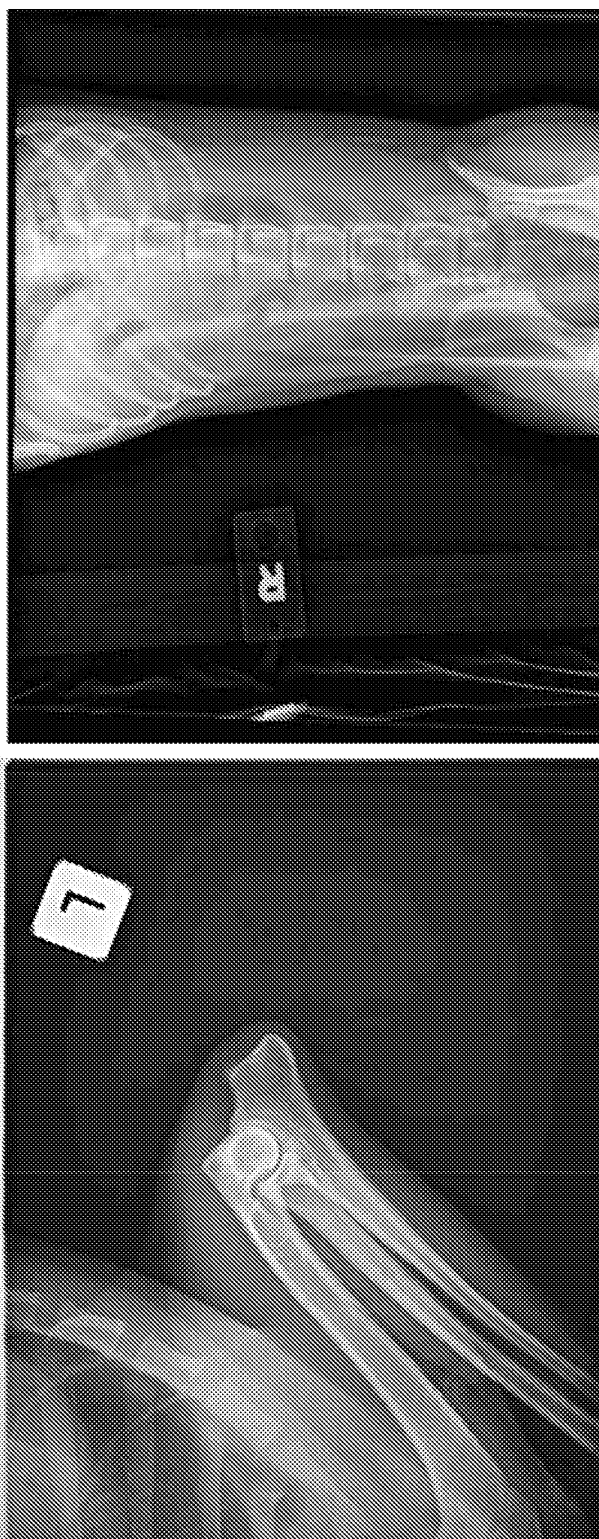

FIG. 10

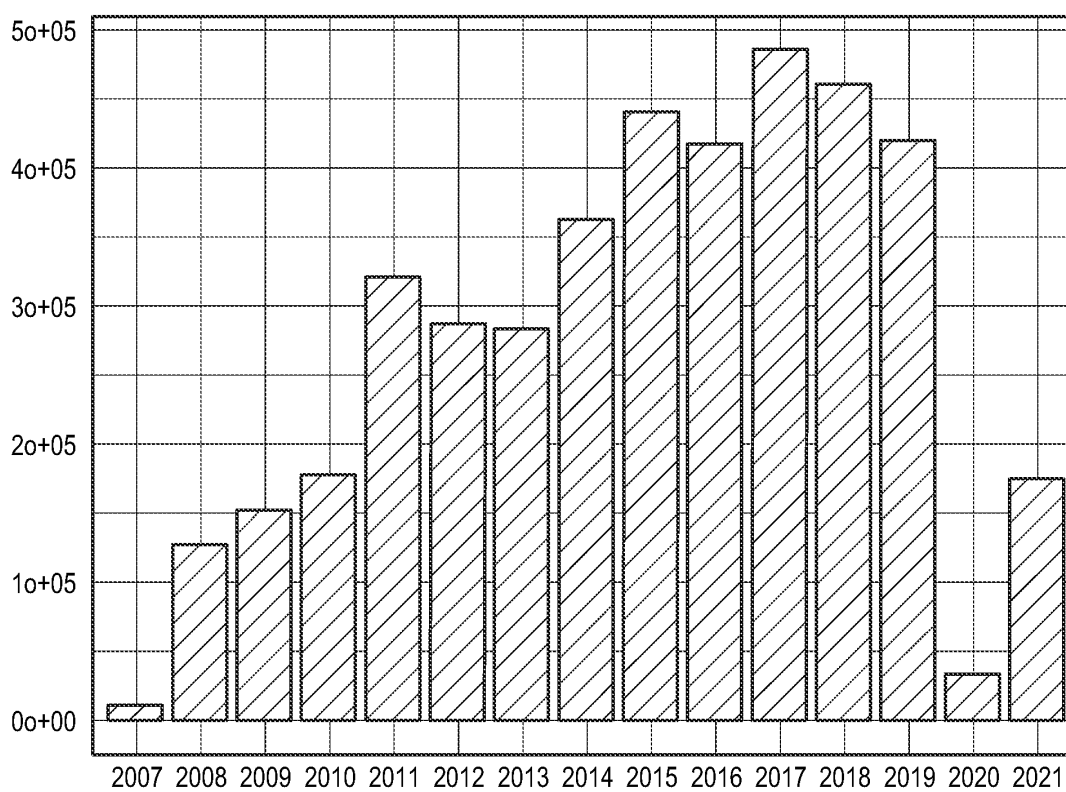

**FIG. 11**

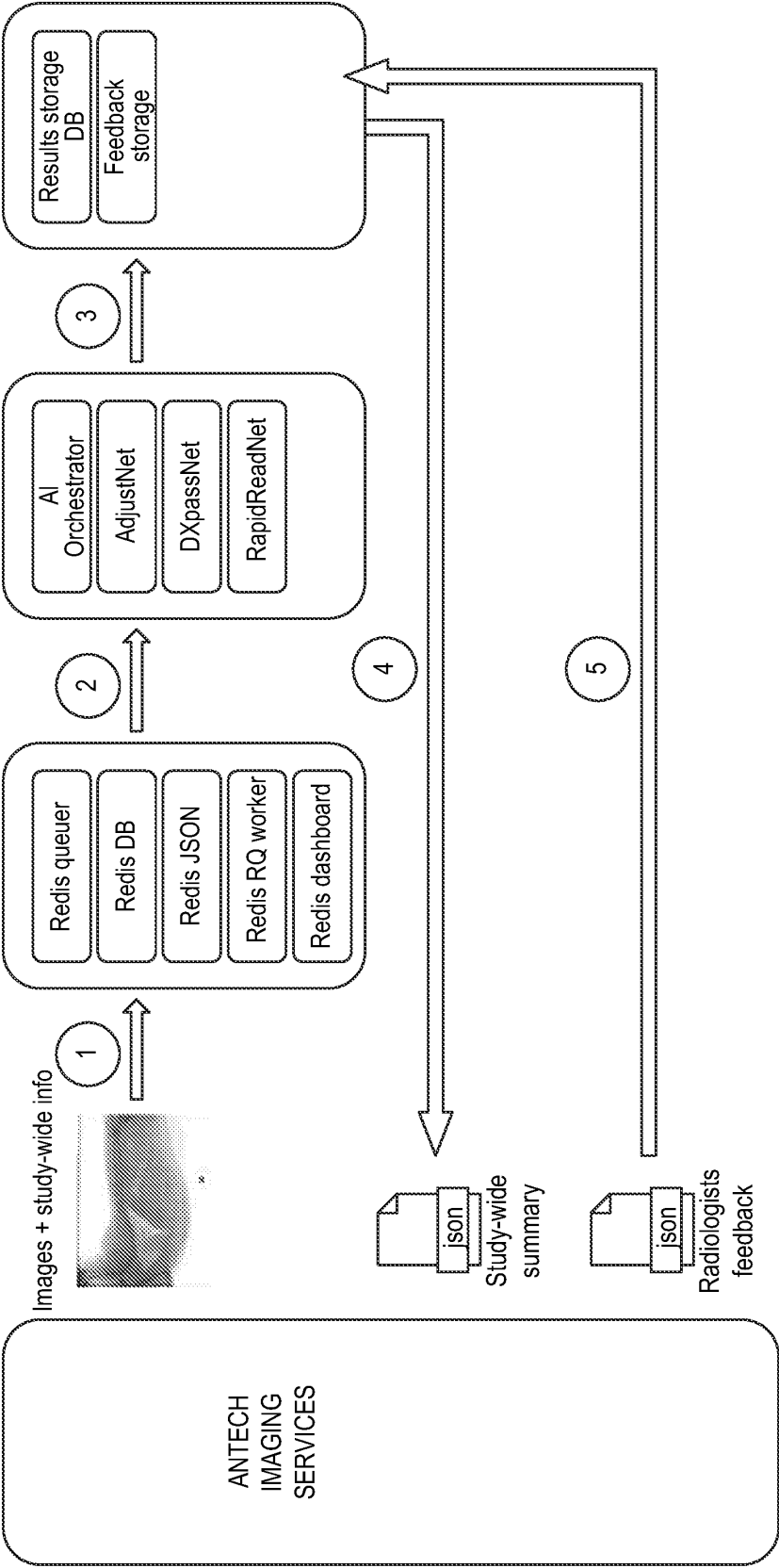

FIG. 12

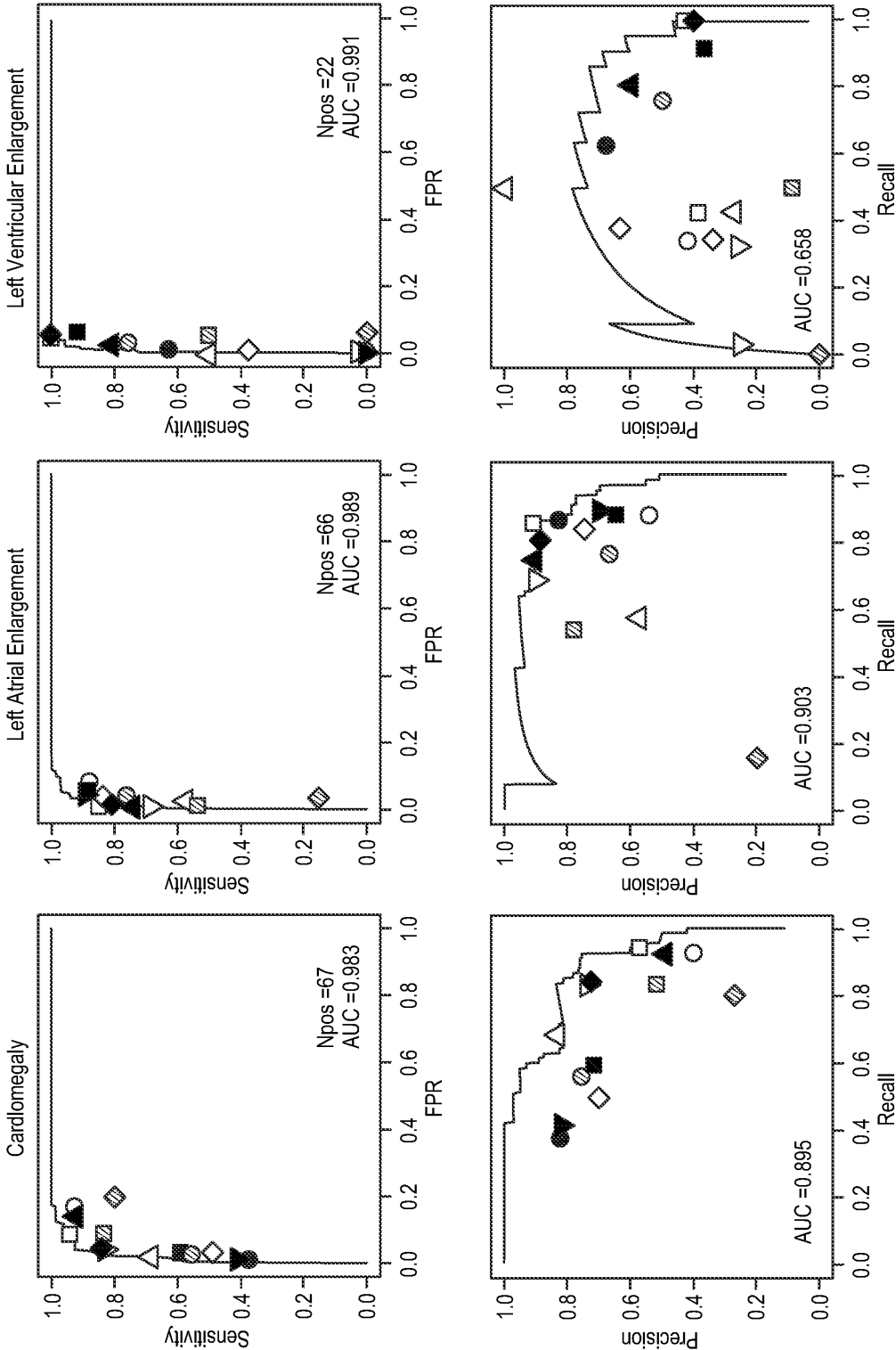

FIG. 13A

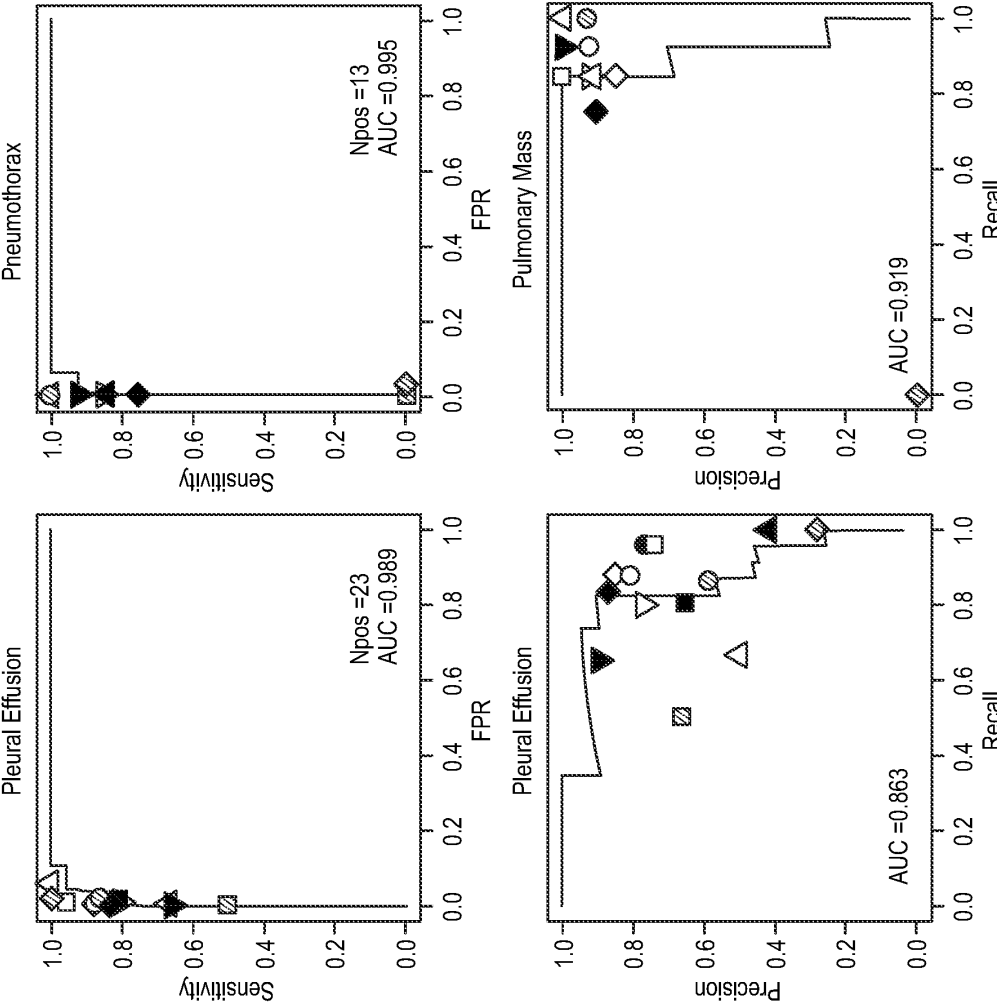

FIG. 13B

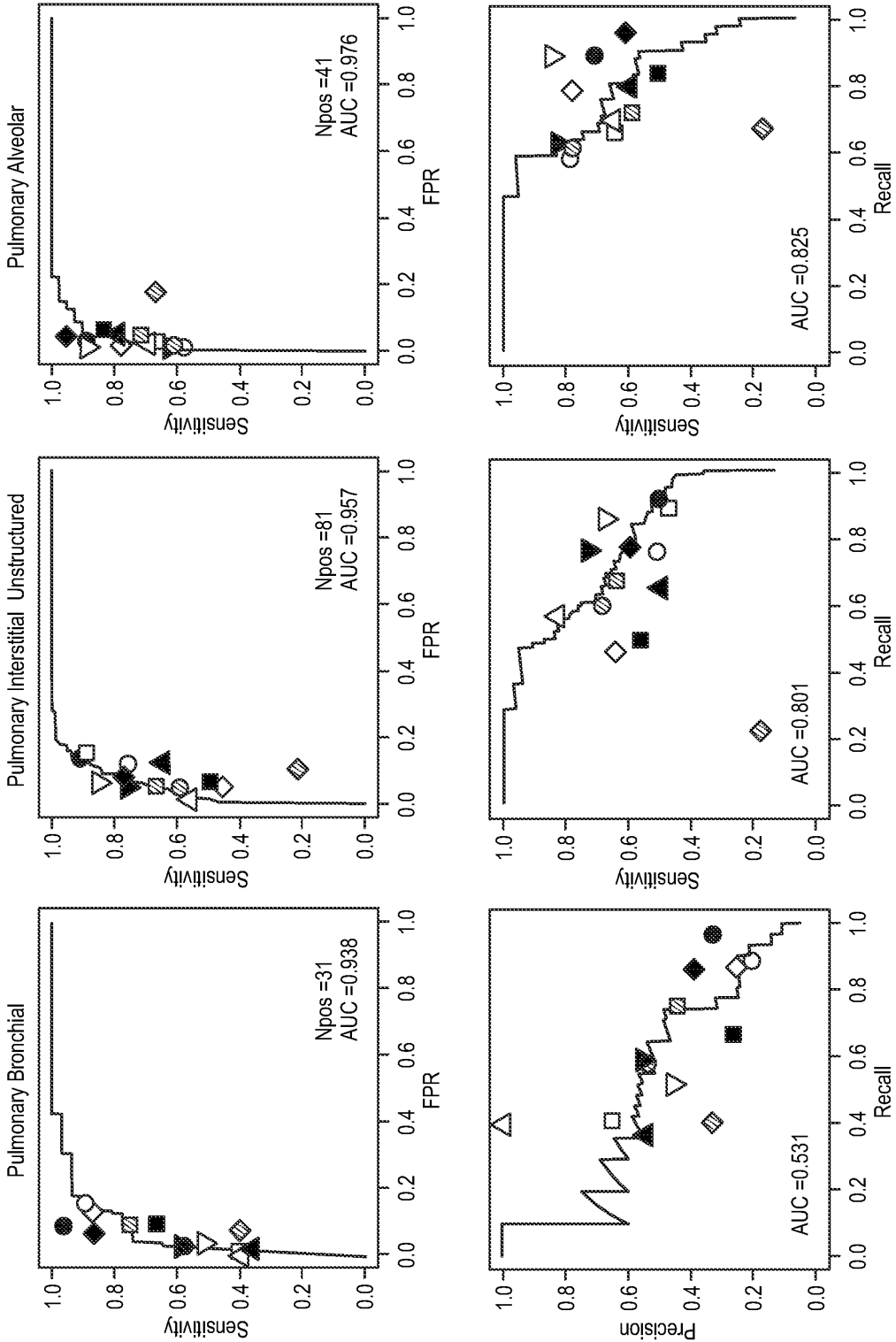

FIG. 14A

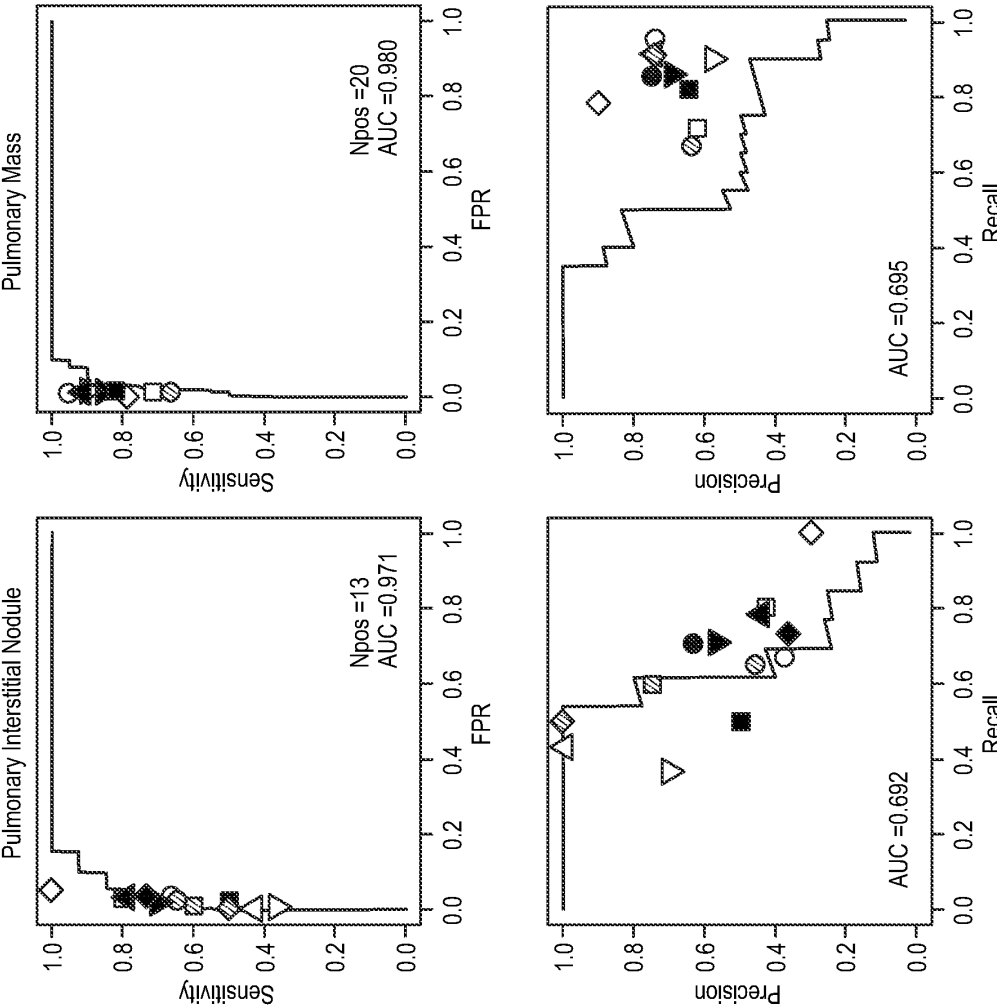

FIG. 14B

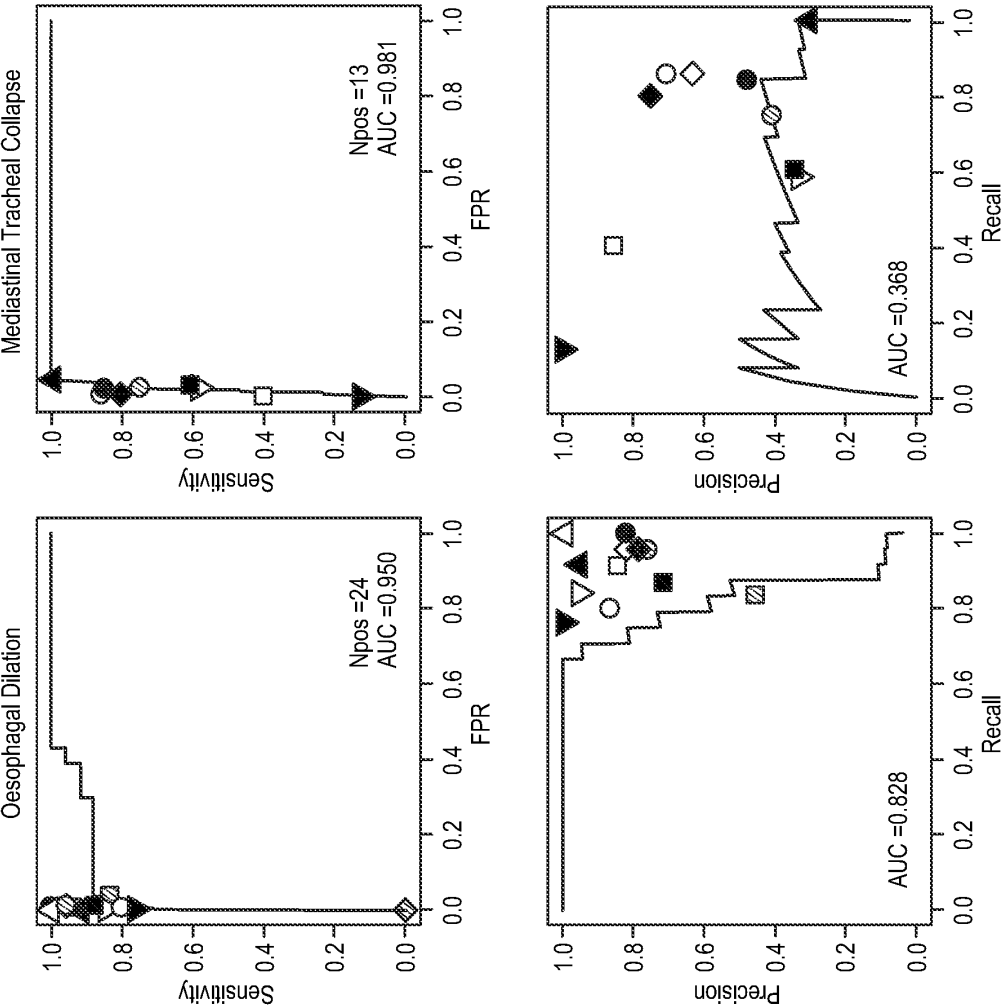

FIG. 15A

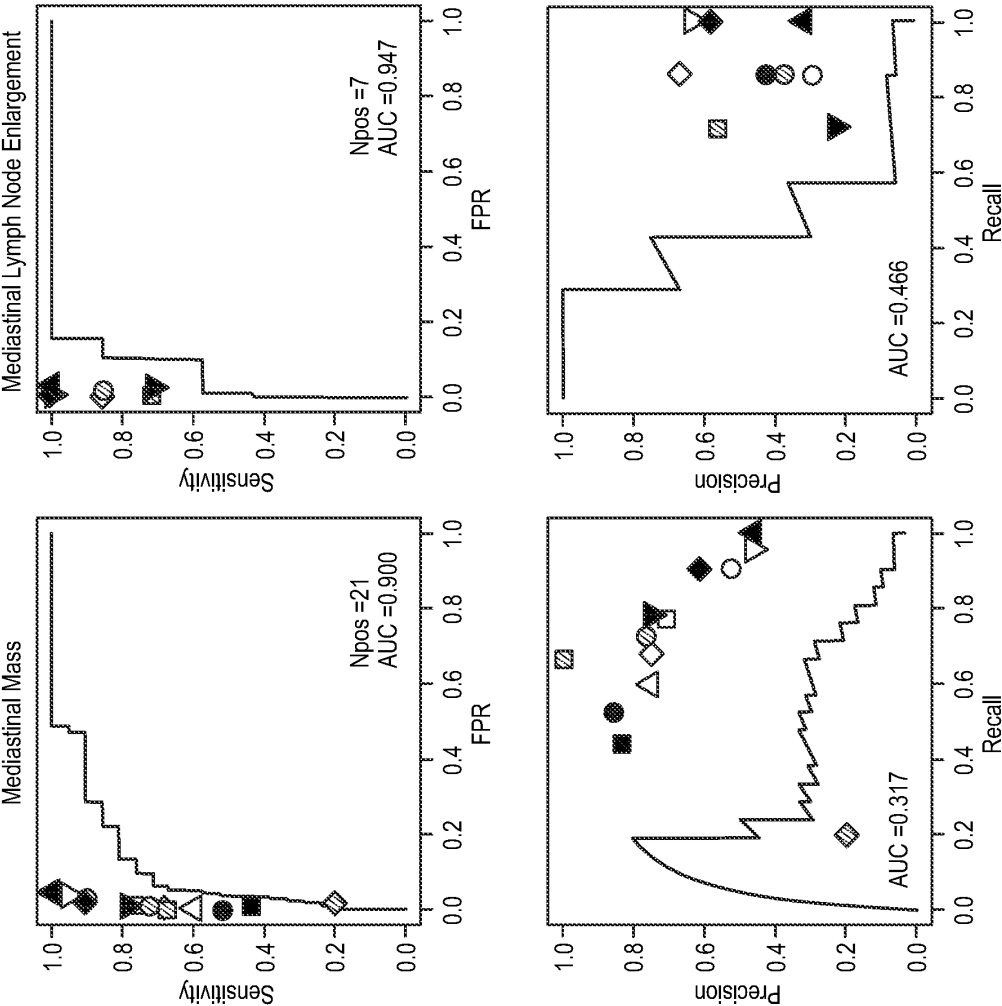

FIG. 15B

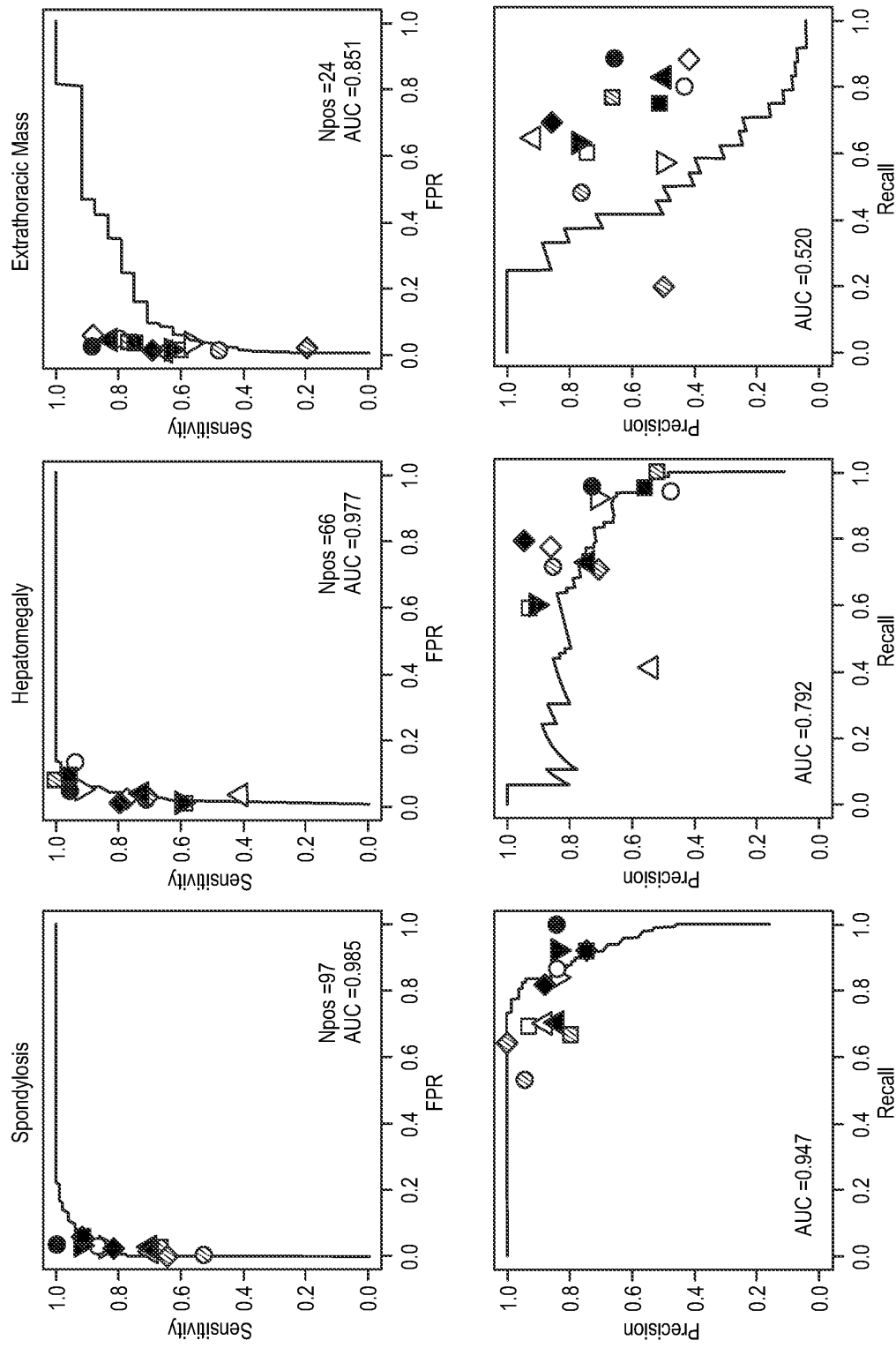

FIG. 16A

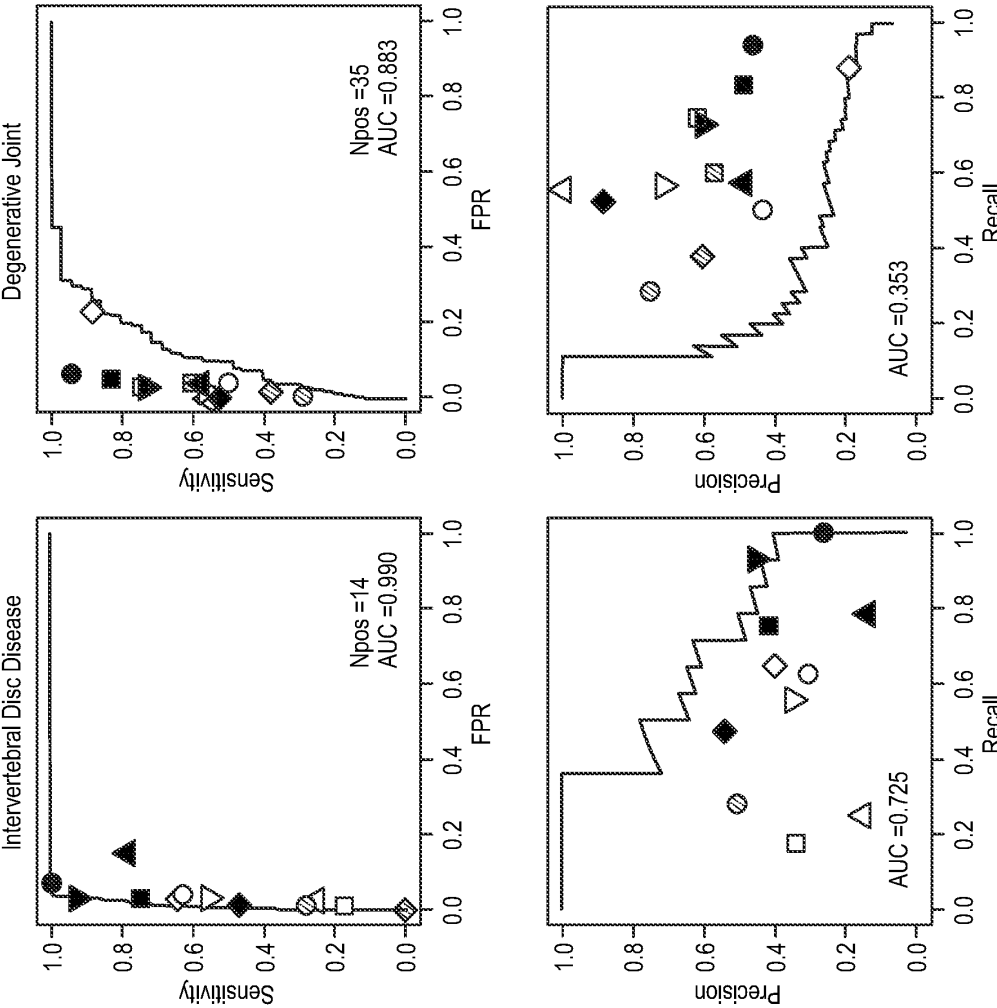

FIG. 16B

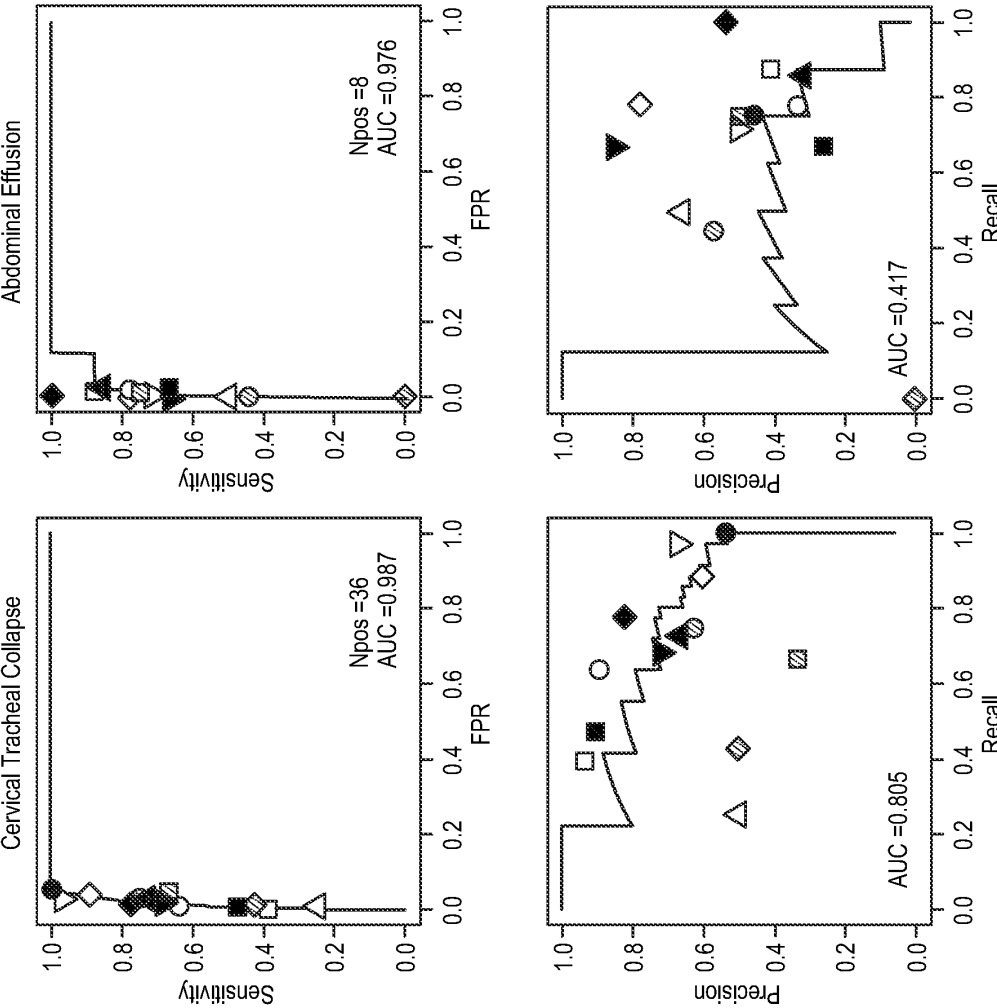

FIG. 17A

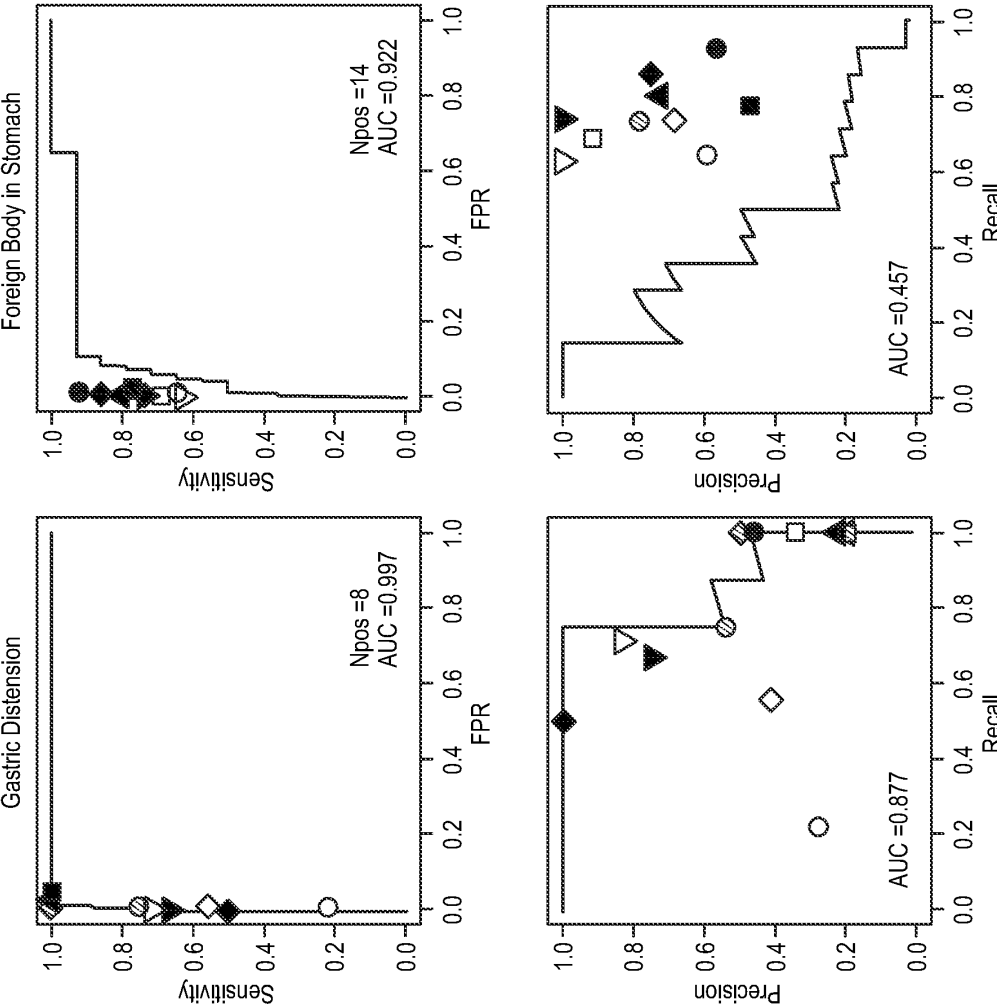

FIG. 17B

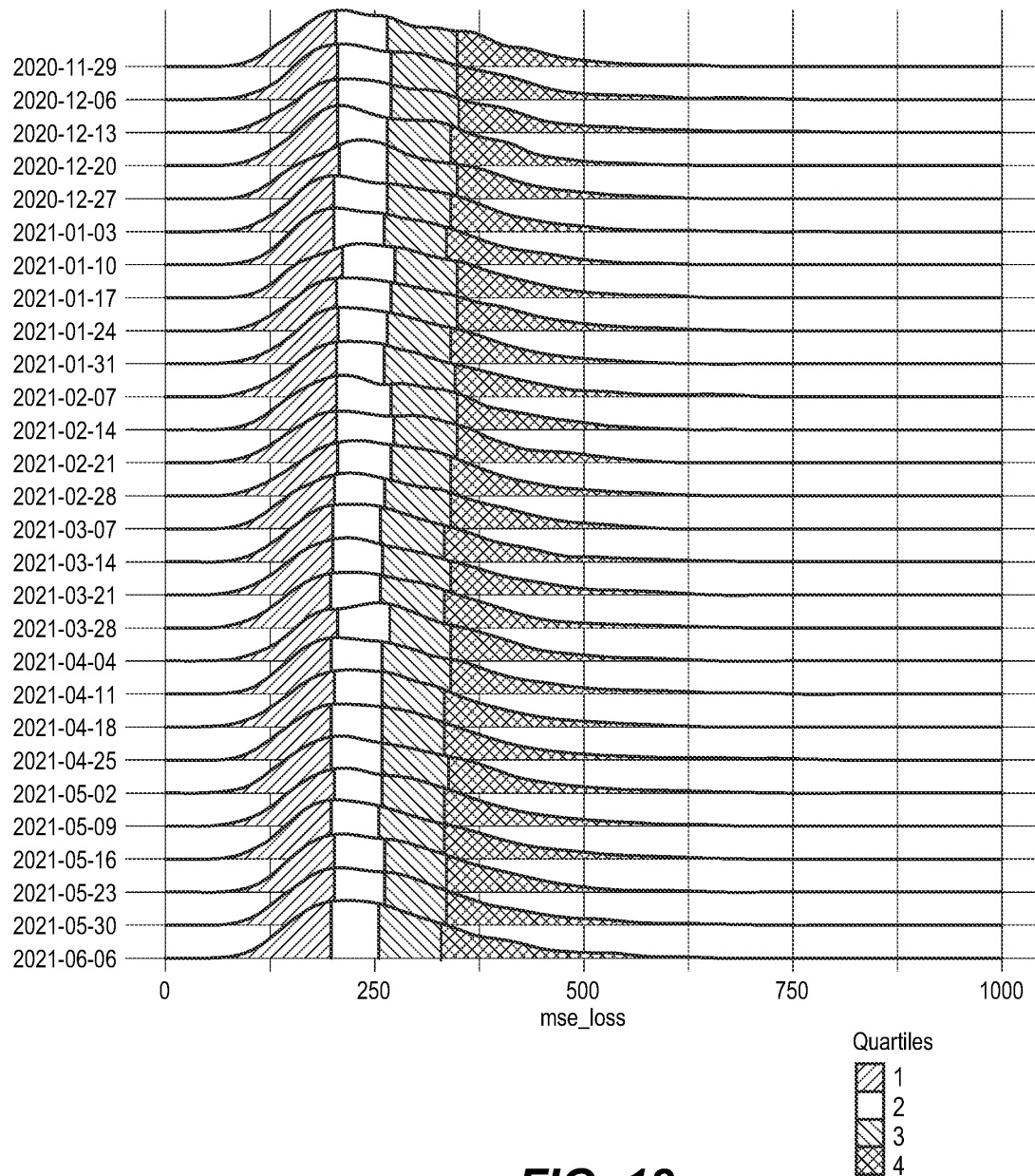

**FIG. 18**



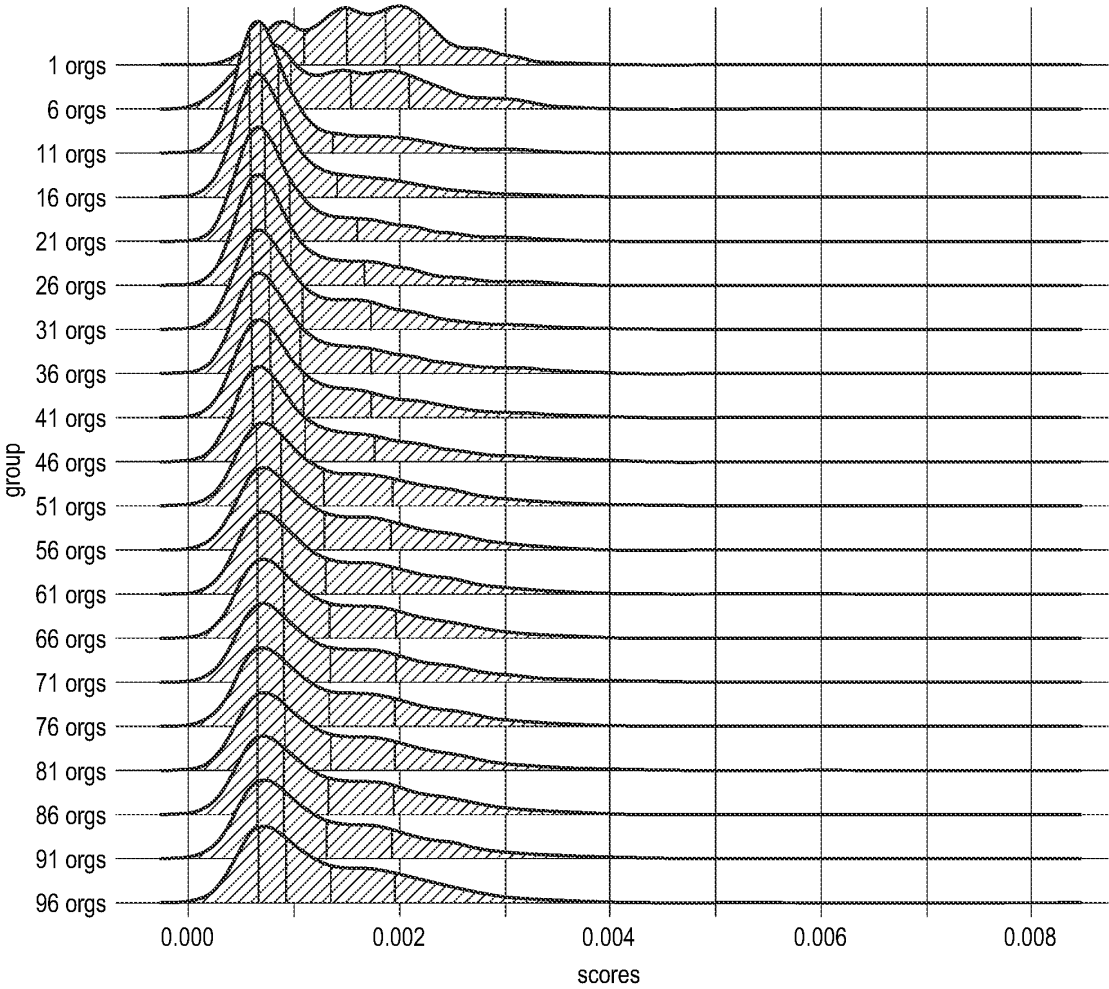

Loss distribution vs. number of organizations

FIG. 19

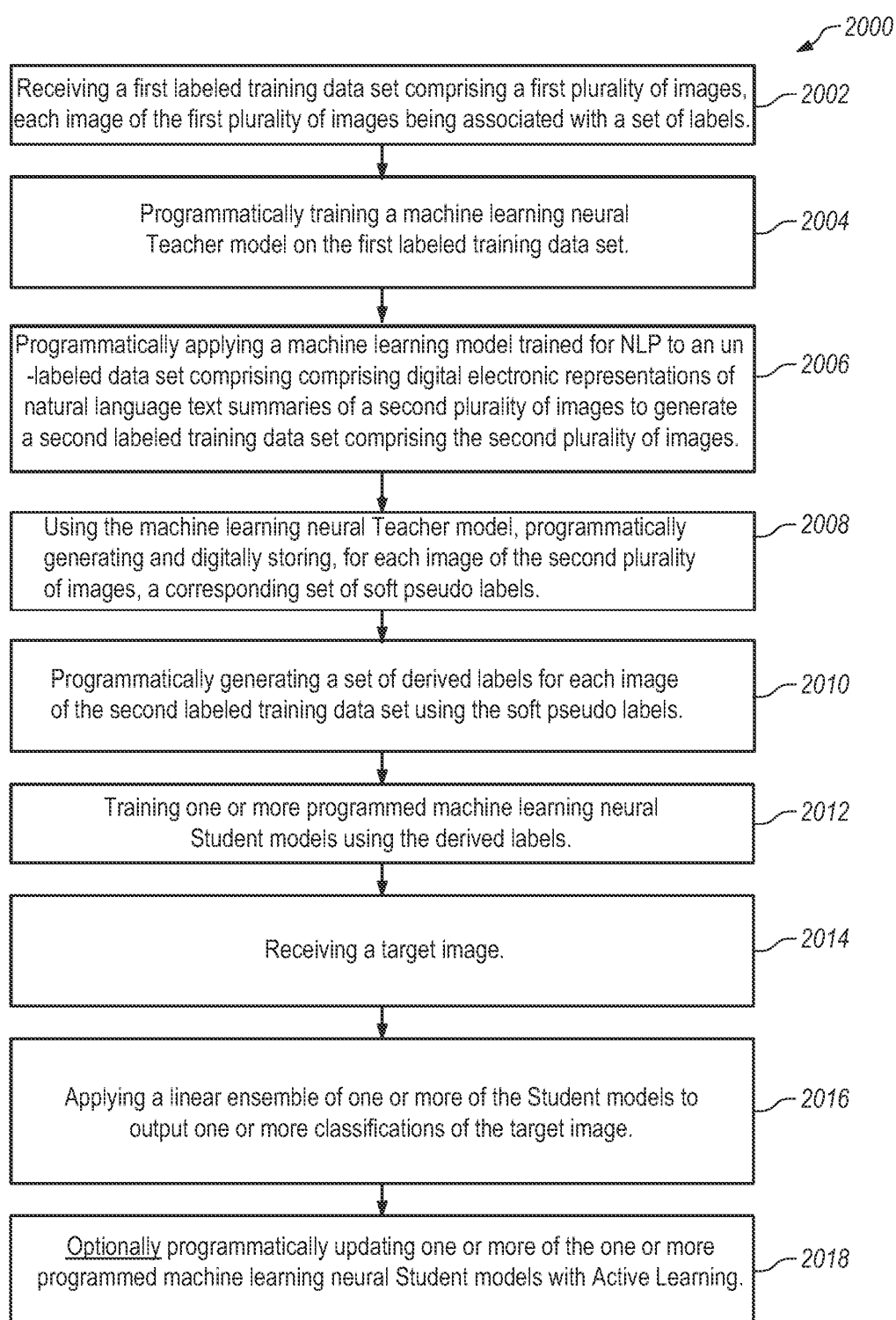

FIG. 20