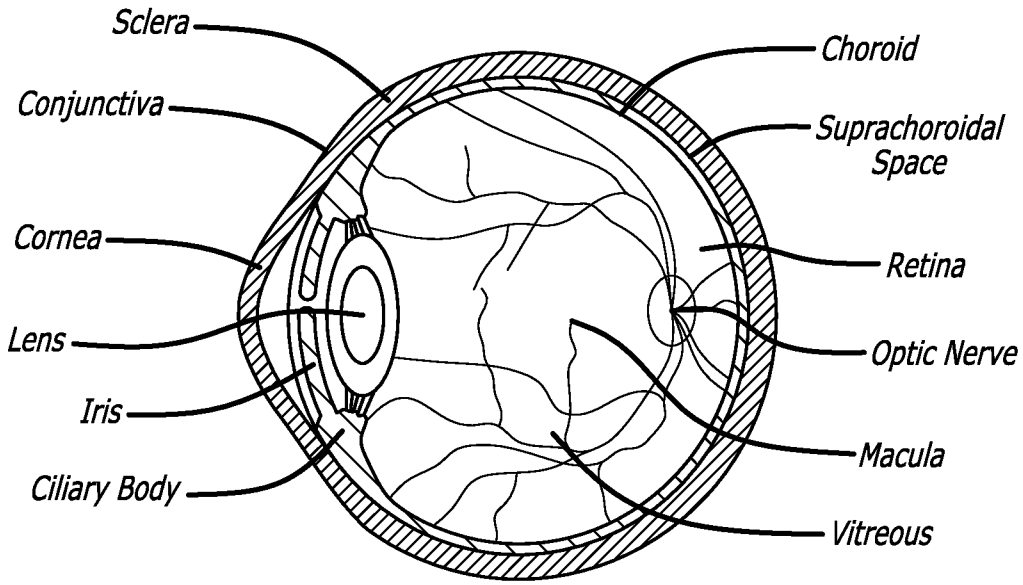

Sclera
Conjunctiva
Cornea
Lens
Iris
Ciliary Body
Choroid
Suprachoroidal Space
Retina
Optic Nerve
Macula
Vitreous

FIG. 1

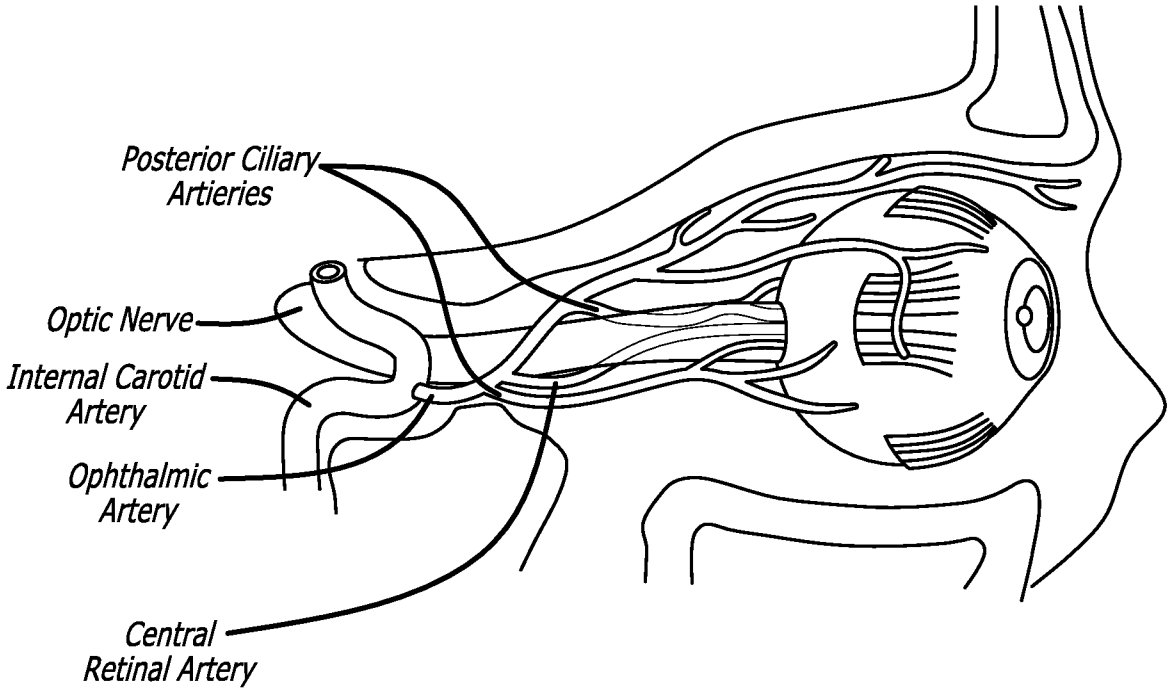

Posterior Ciliary Artieries
Optic Nerve
Internal Carotid Artery
Ophthalmic Artery
Central Retinal Artery

FIG. 2

Central Retinal Artery Occlustion

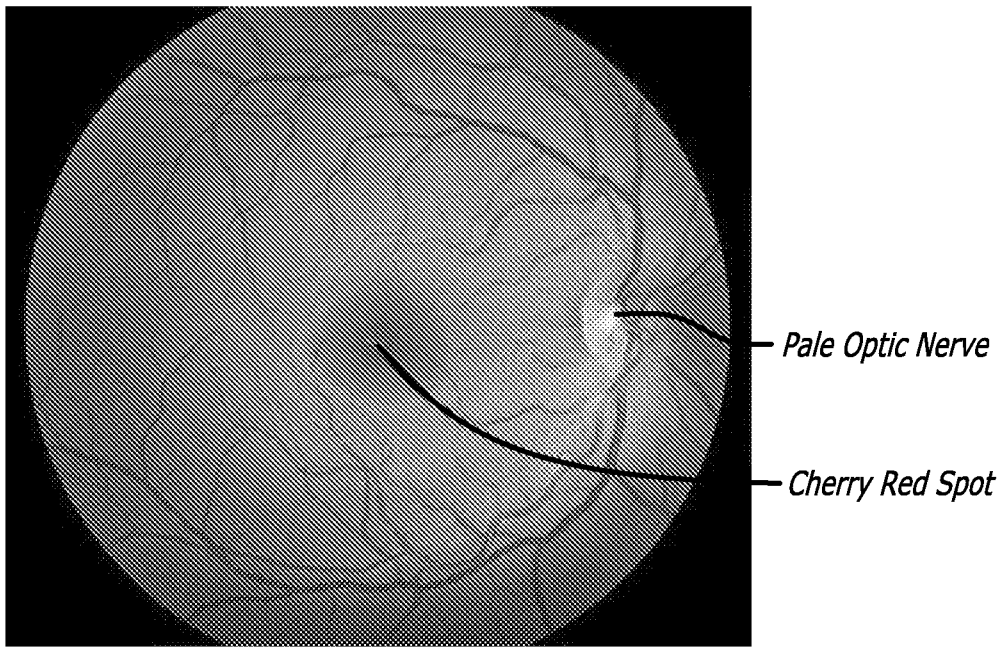
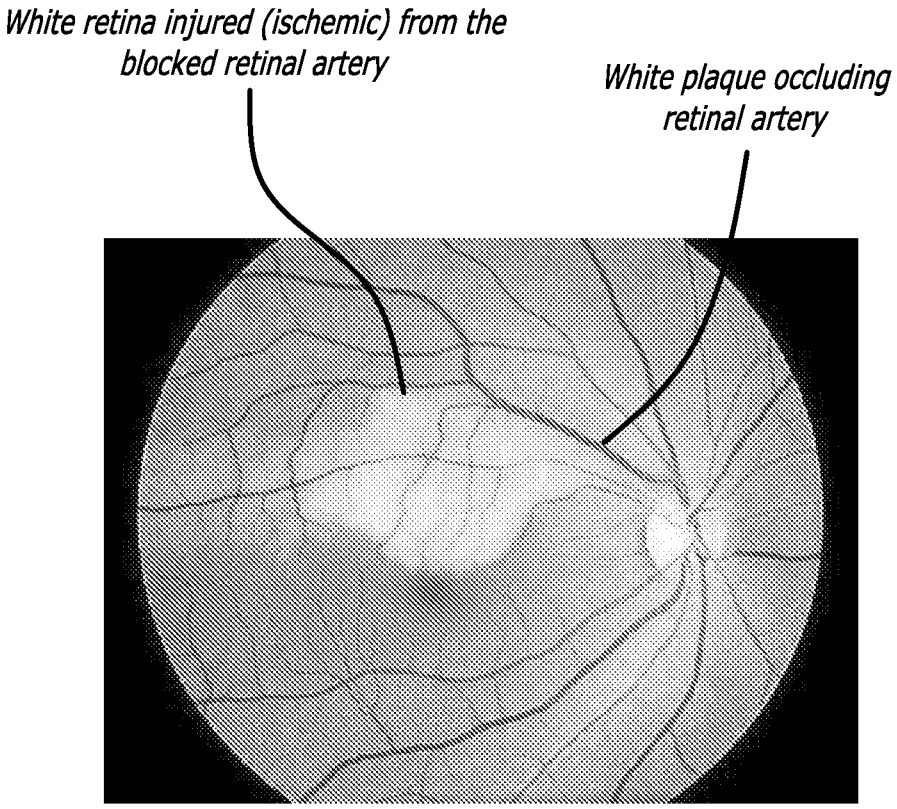


FIG. 3



Branch Retinal Artery Occlusion (Acute)

FIG. 4

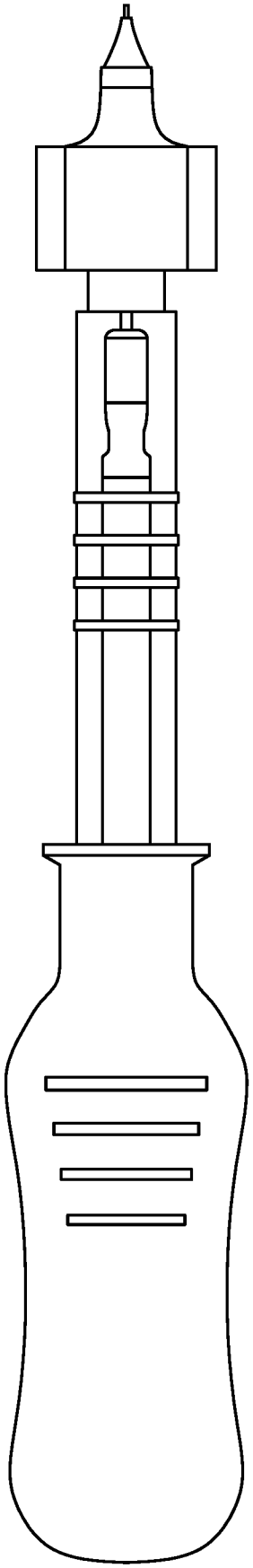


FIG. 5

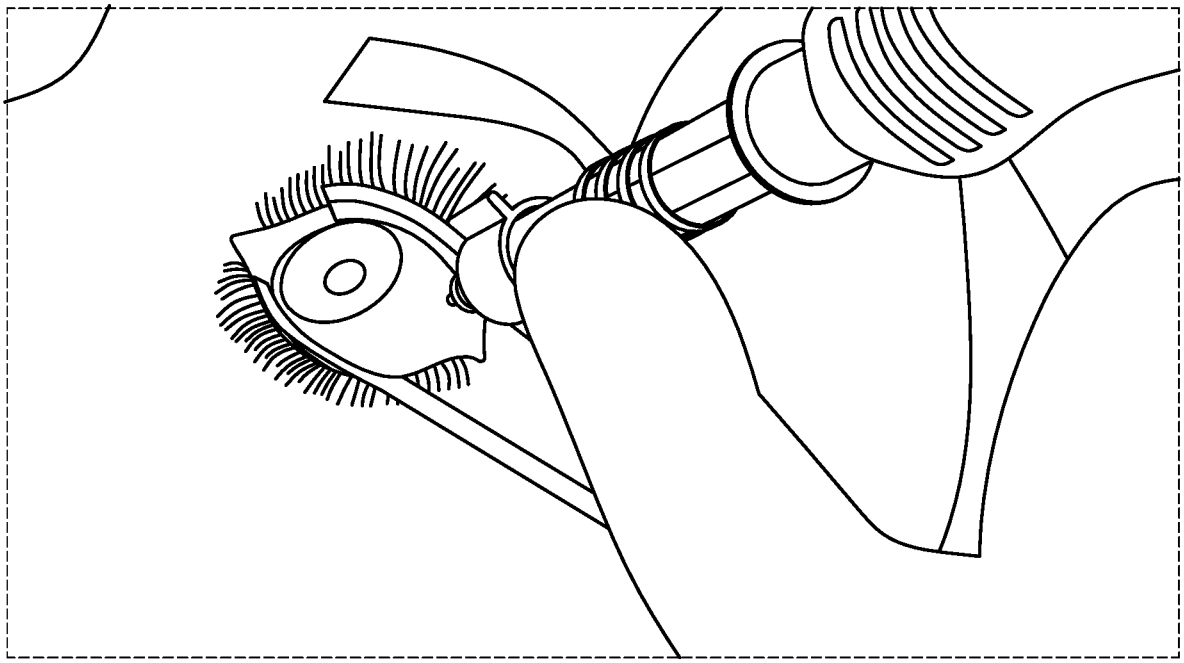


FIG. 6A

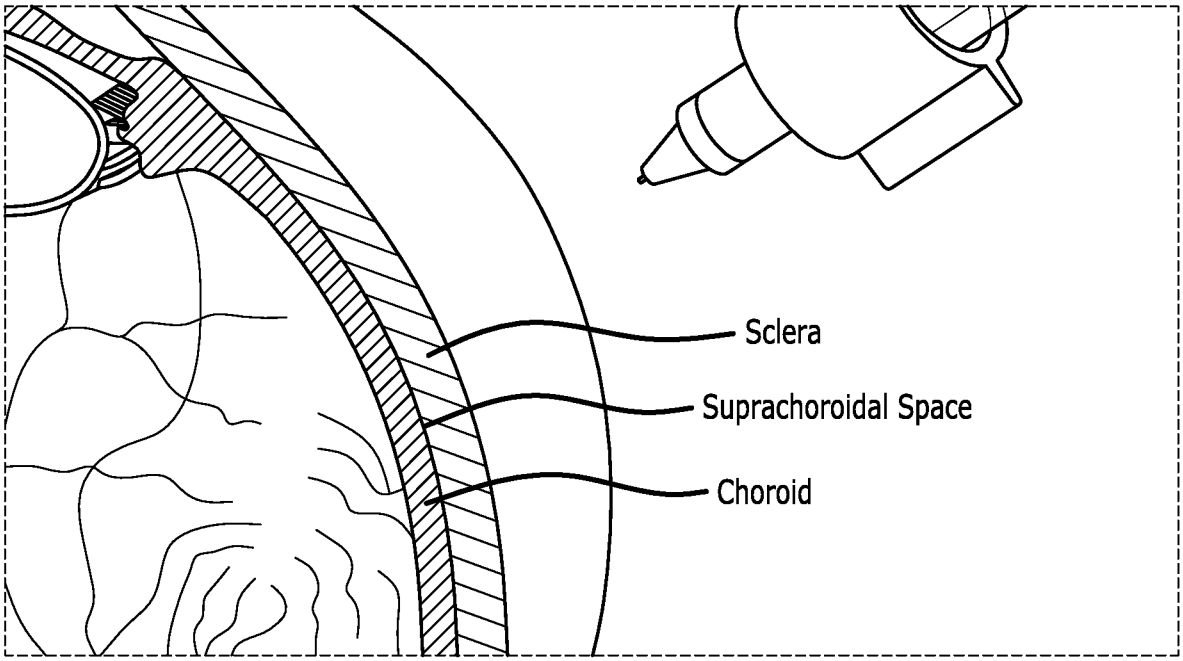


FIG. 6B

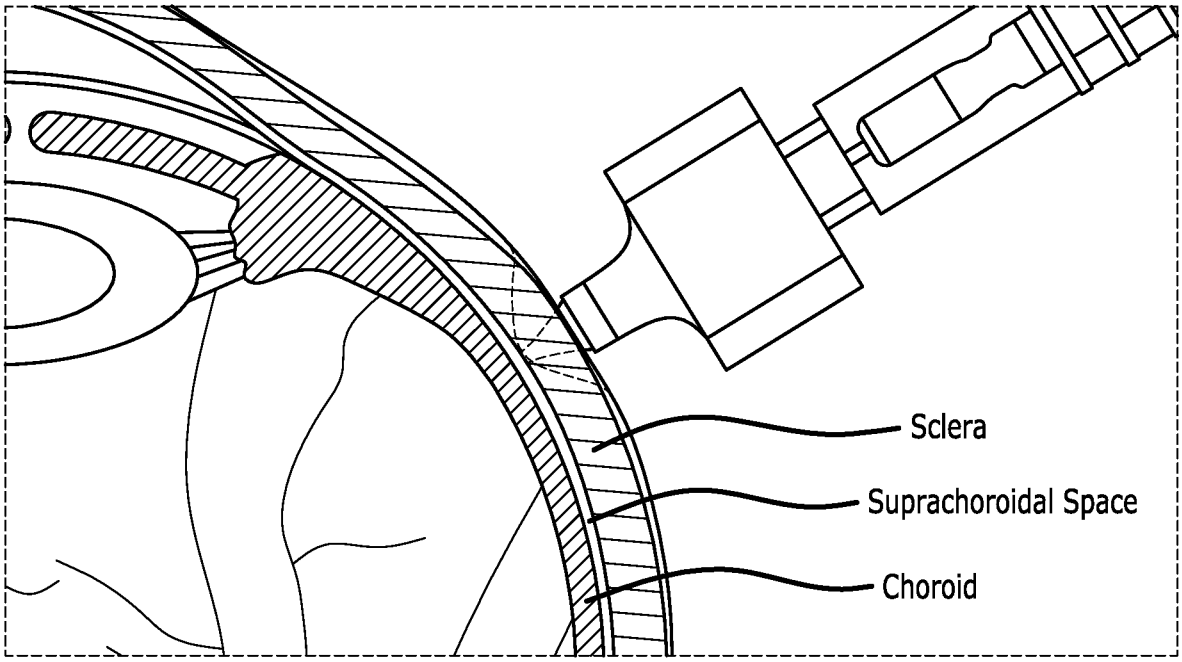

Sclera
Suprachoroidal Space
Choroid

FIG. 6C

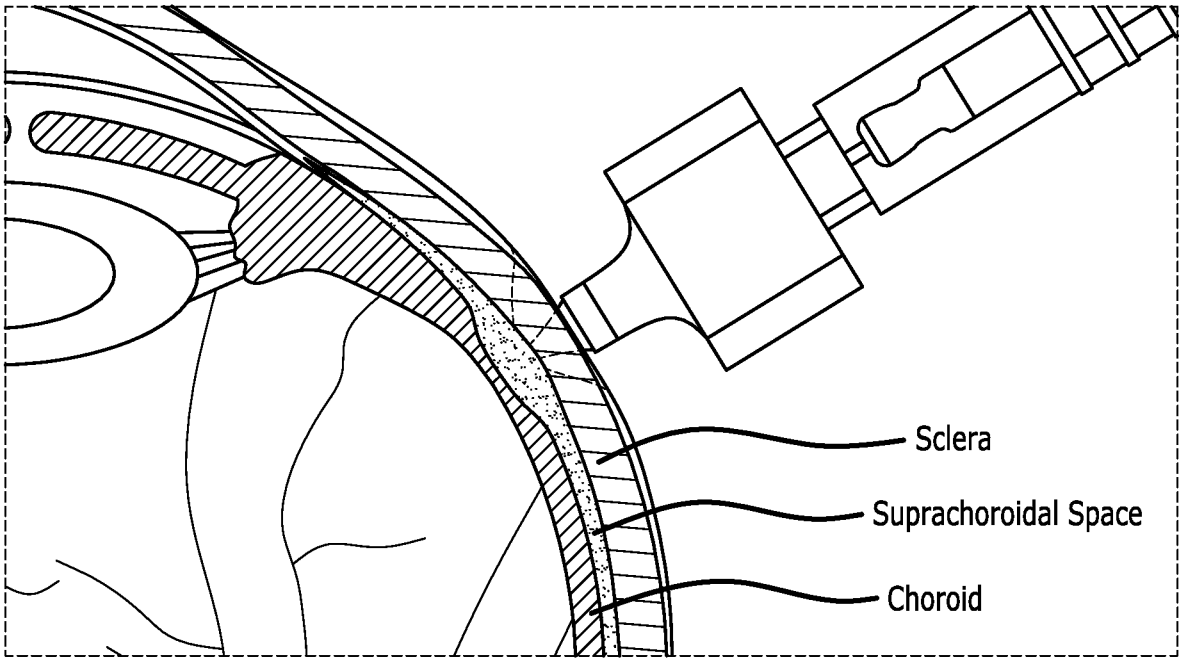

Sclera
Suprachoroidal Space
Choroid

FIG. 6D