

FIG. 1A

Body weight

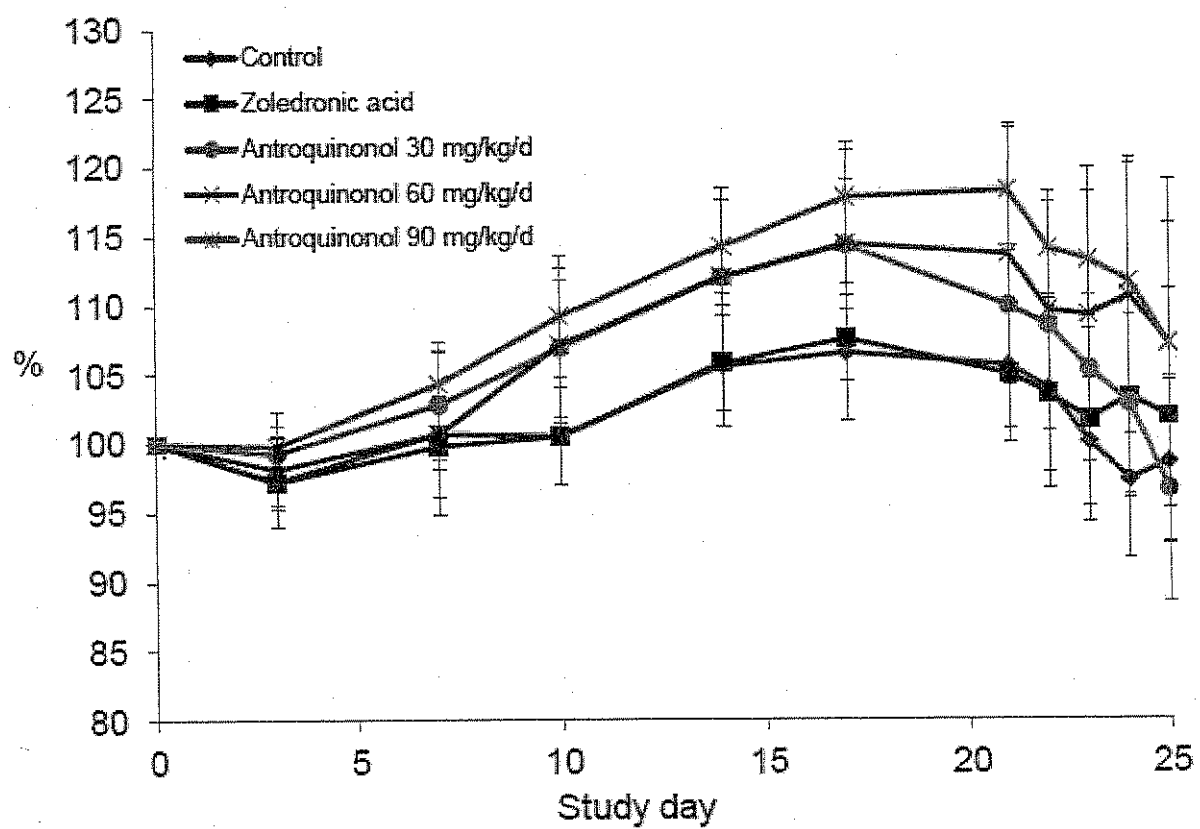

FIG. 1B

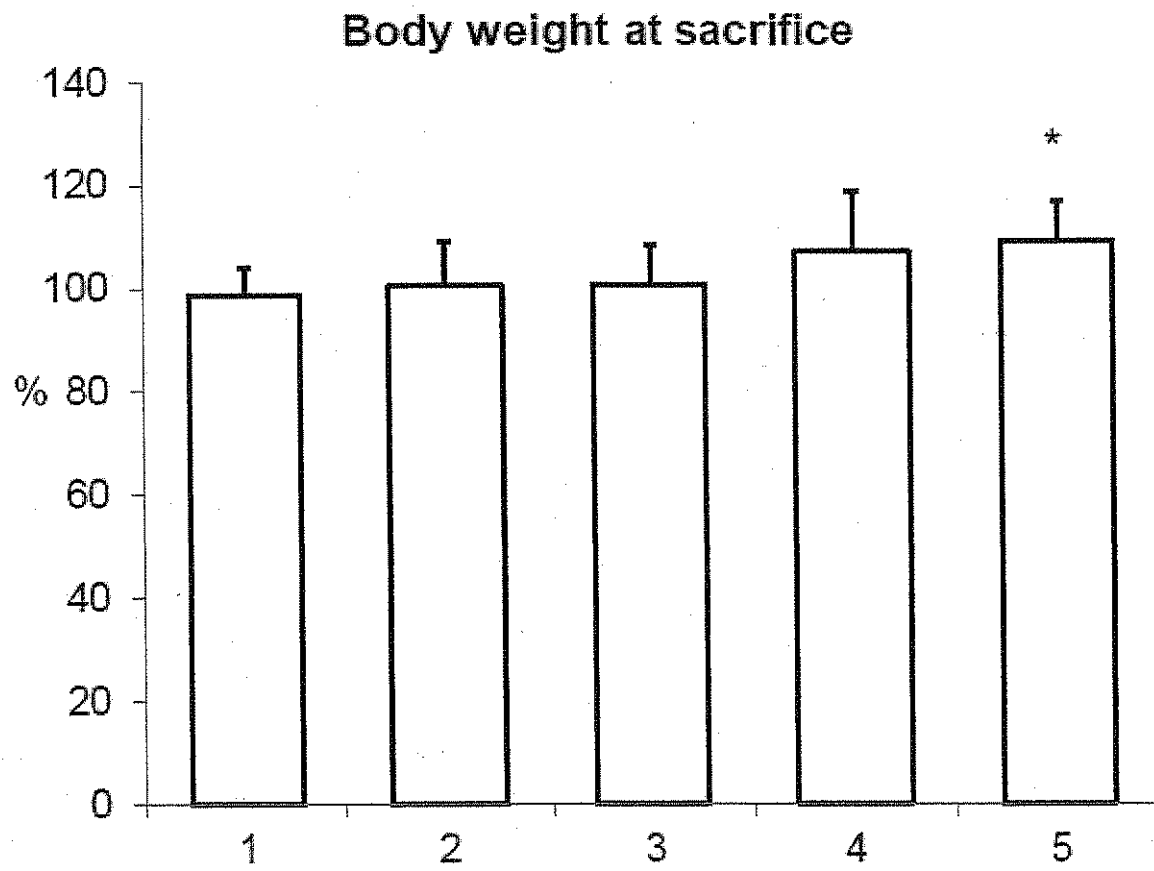

FIG. 2

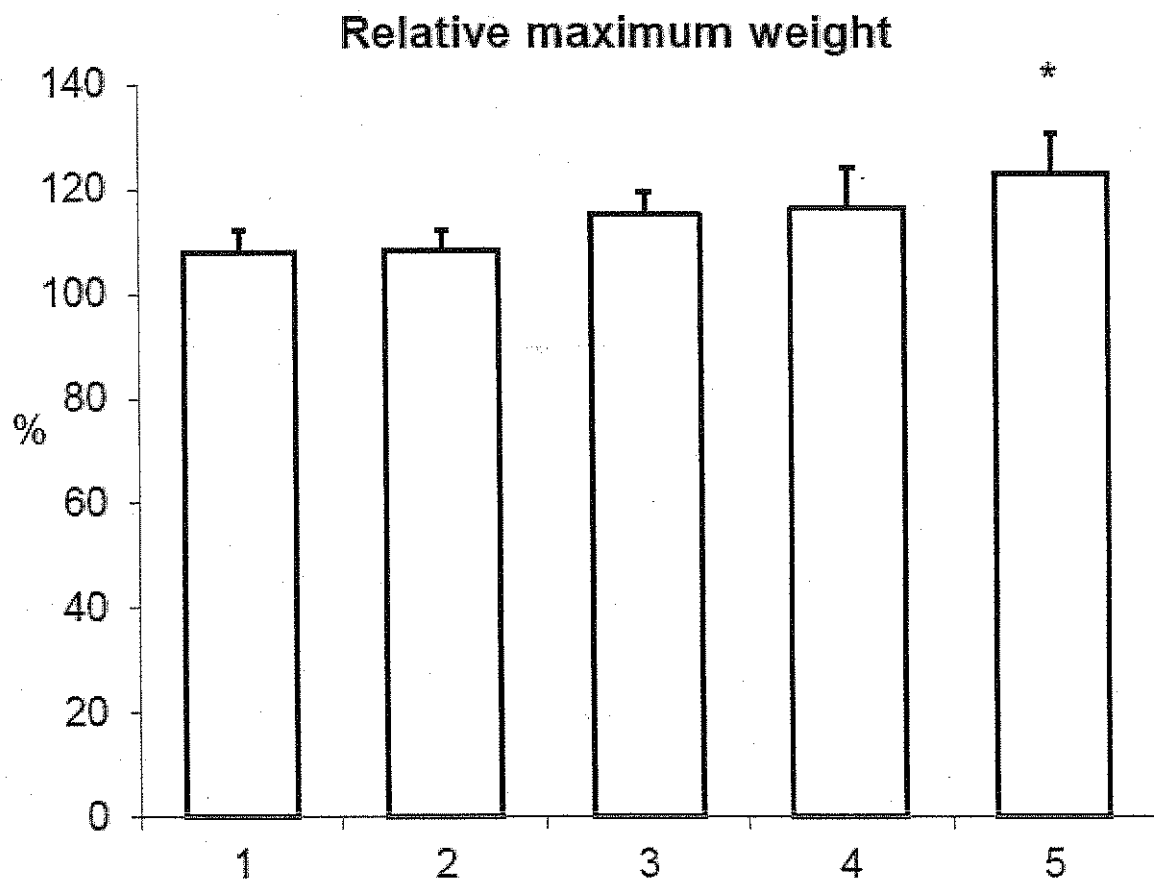

FIG. 3A

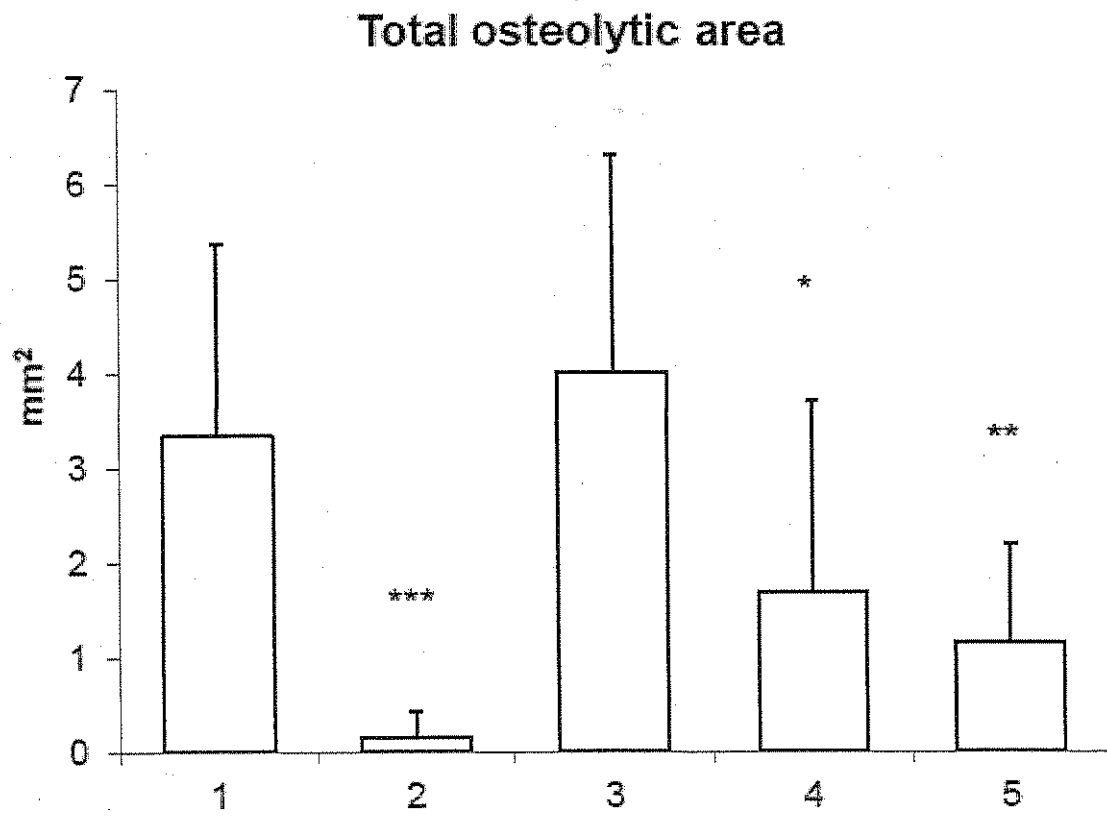

FIG. 3B

Mean osteolytic lesion area

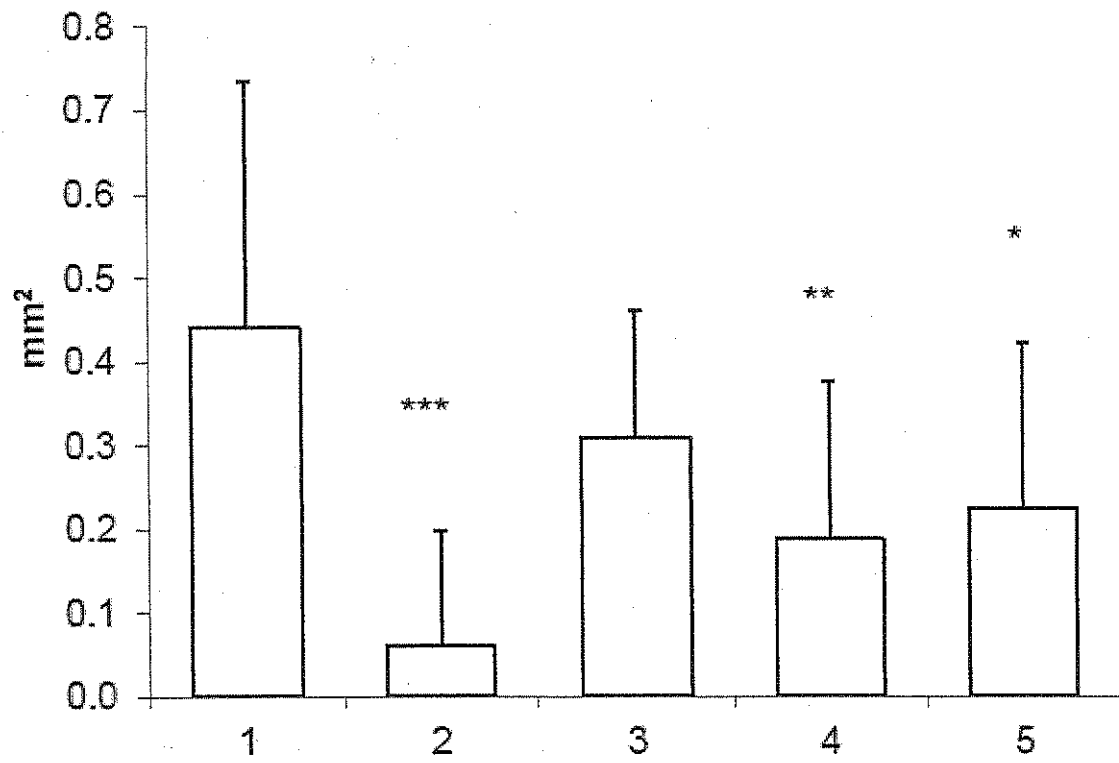

FIG. 3C

Osteolytic lesion count

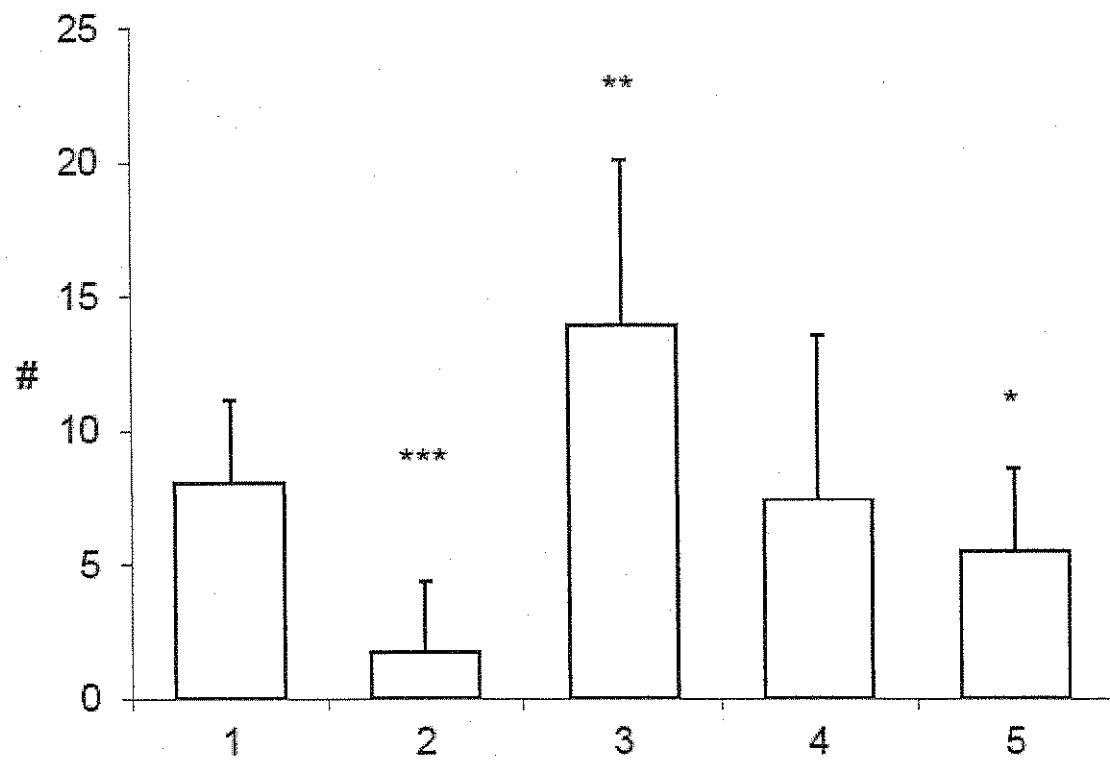

FIG. 4

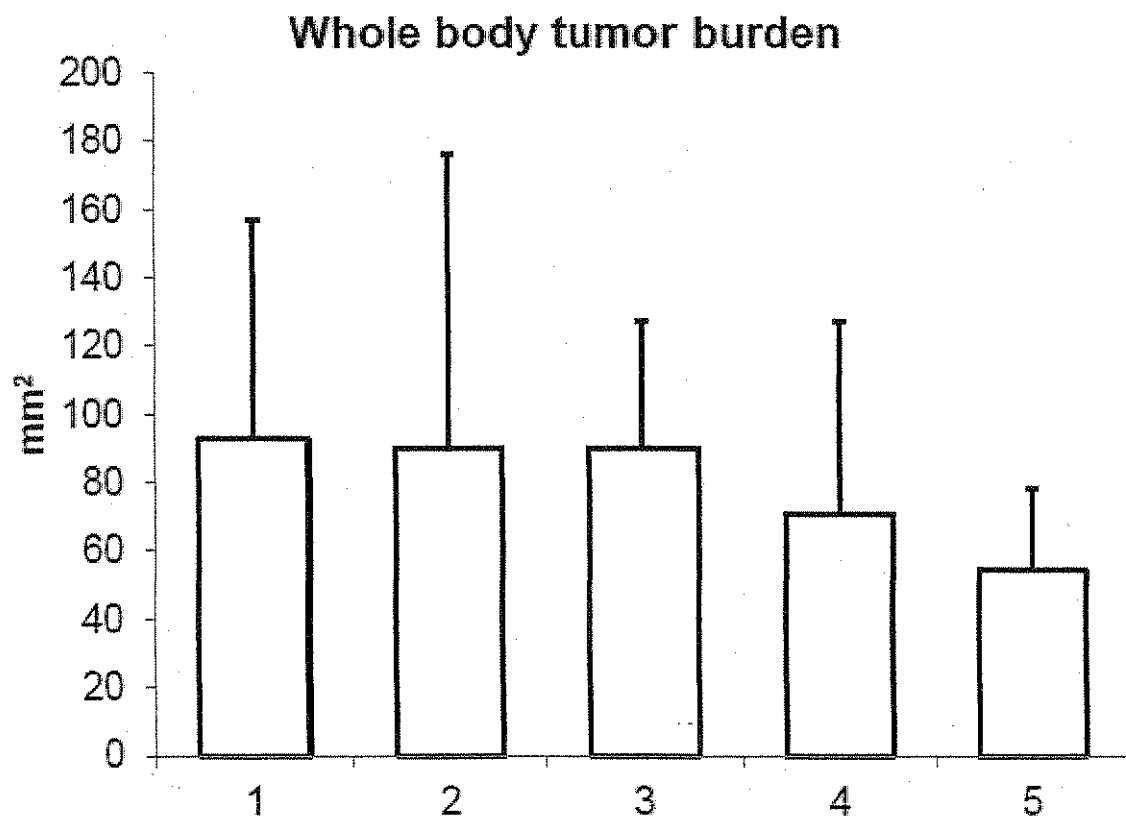

FIG. 5

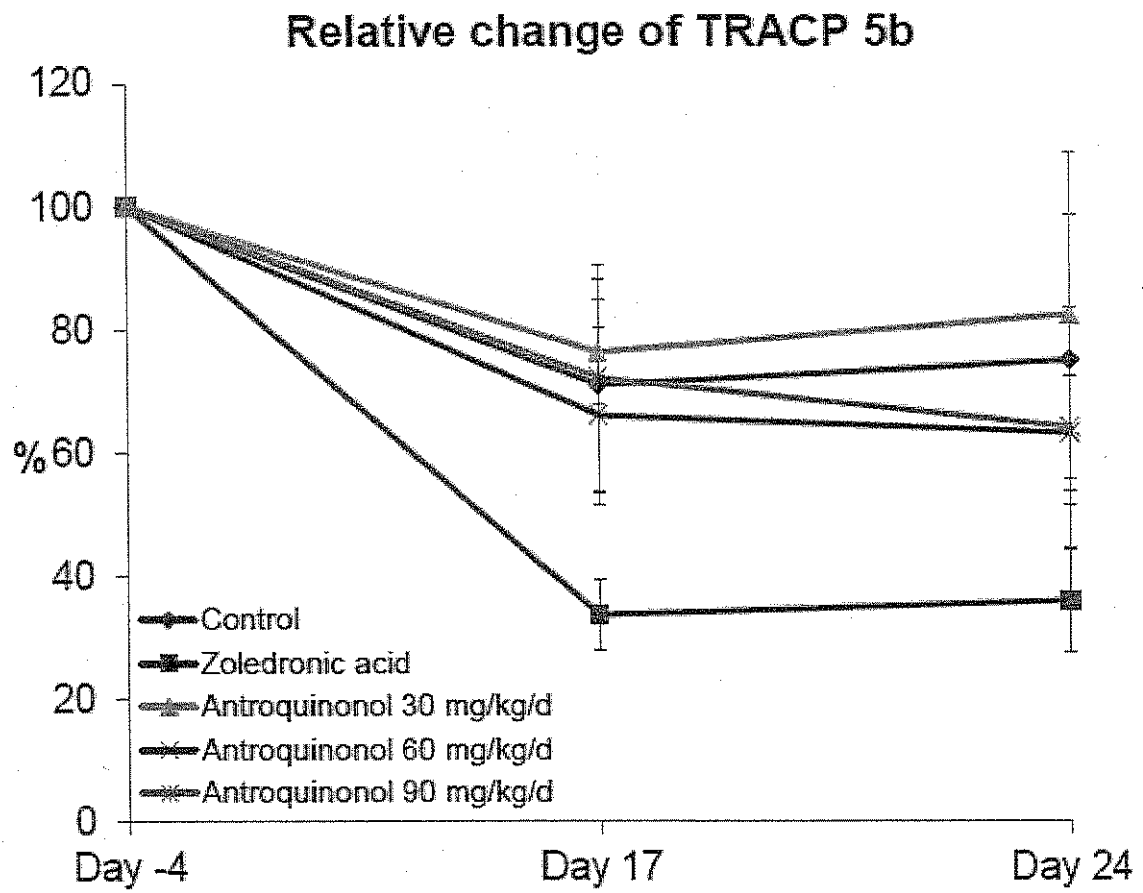

FIG. 6A

TRACP 5b at day 17

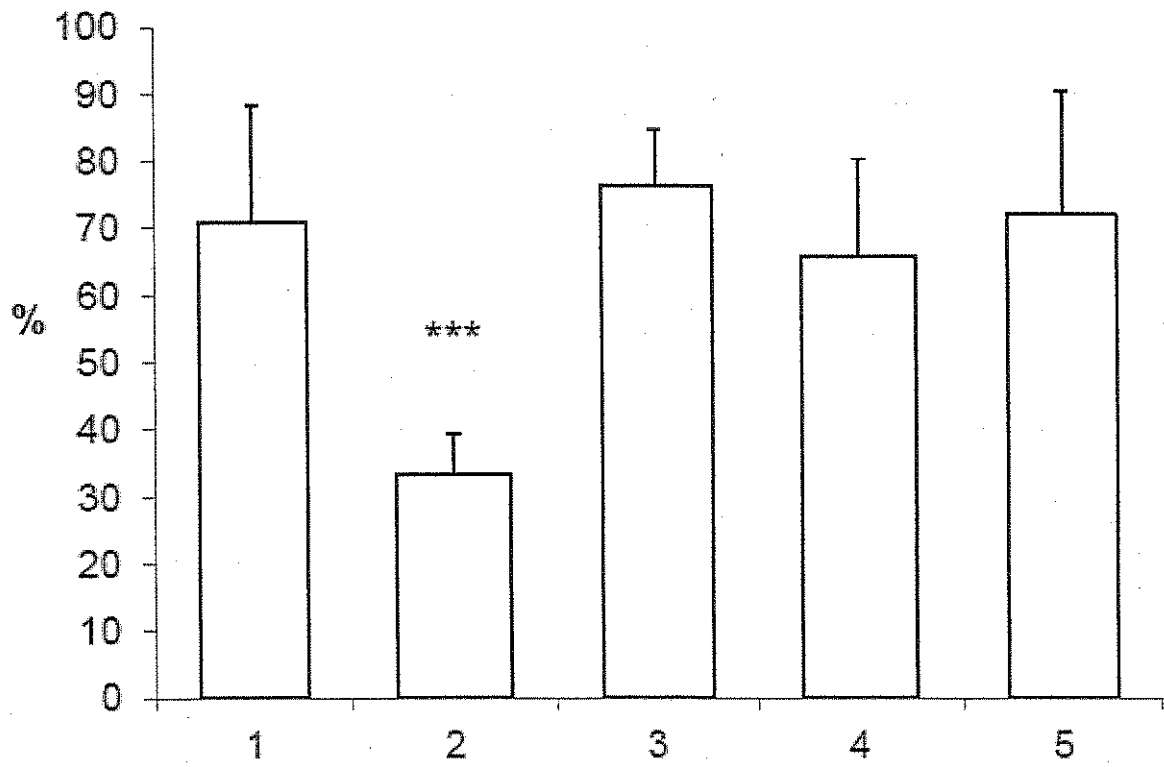

FIG. 6B

TRACP 5b at day 24

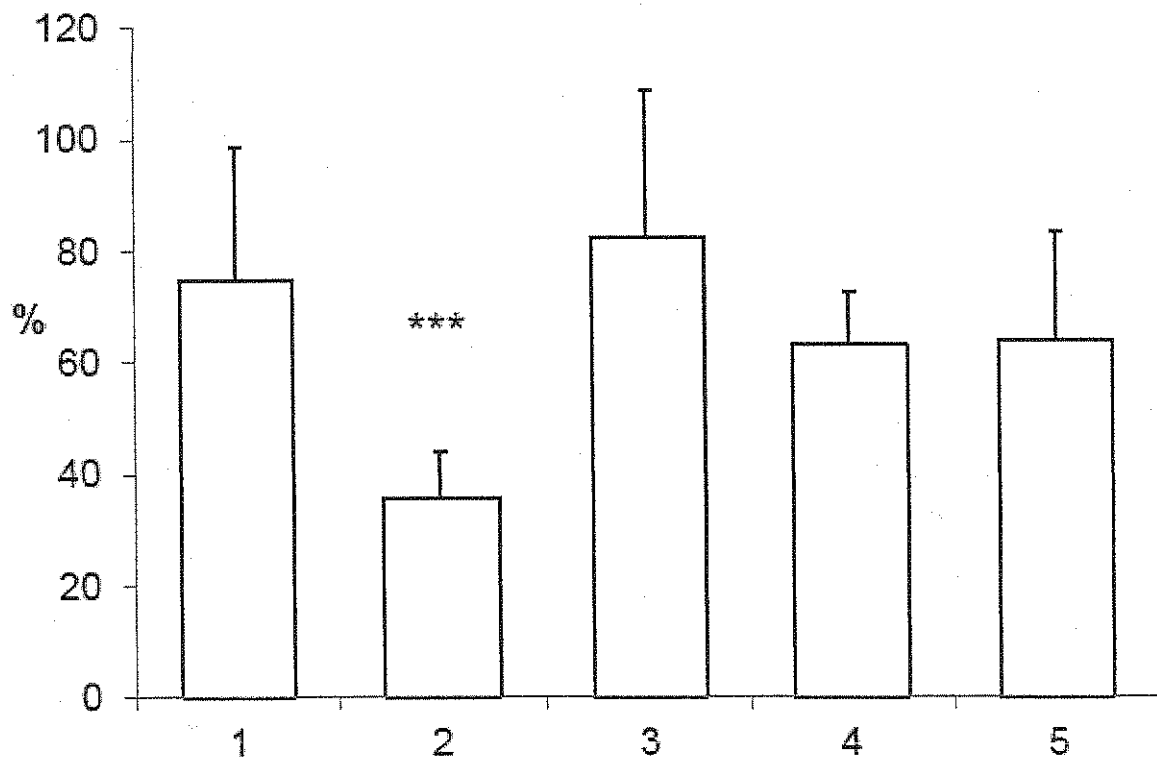

FIG. 7

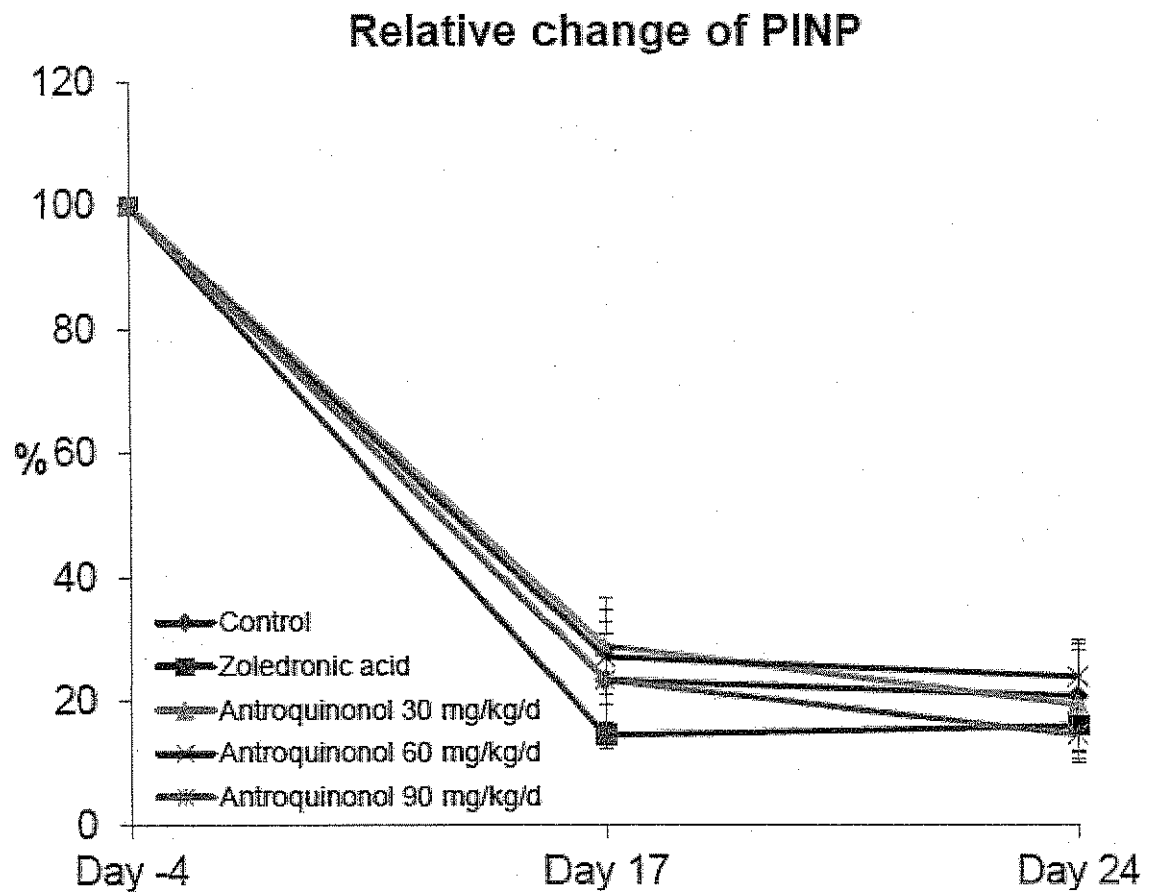

FIG. 8A

PINP at day 17

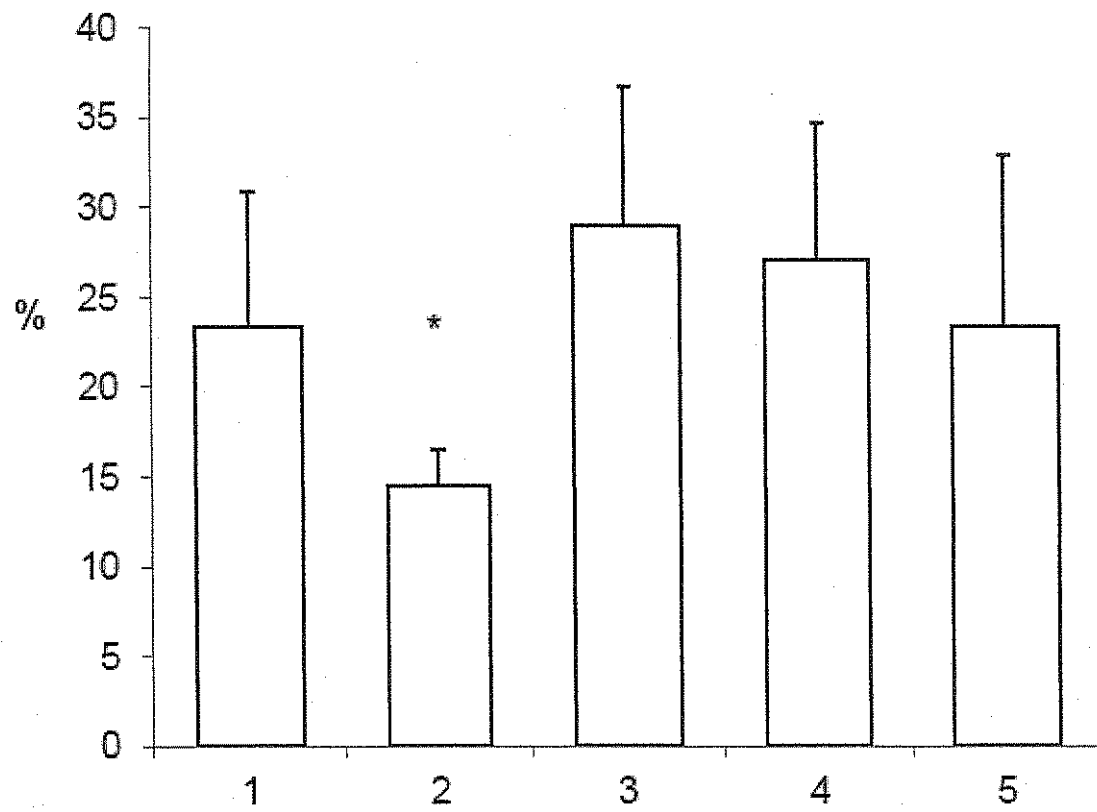

FIG. 8B

PINP at day 24

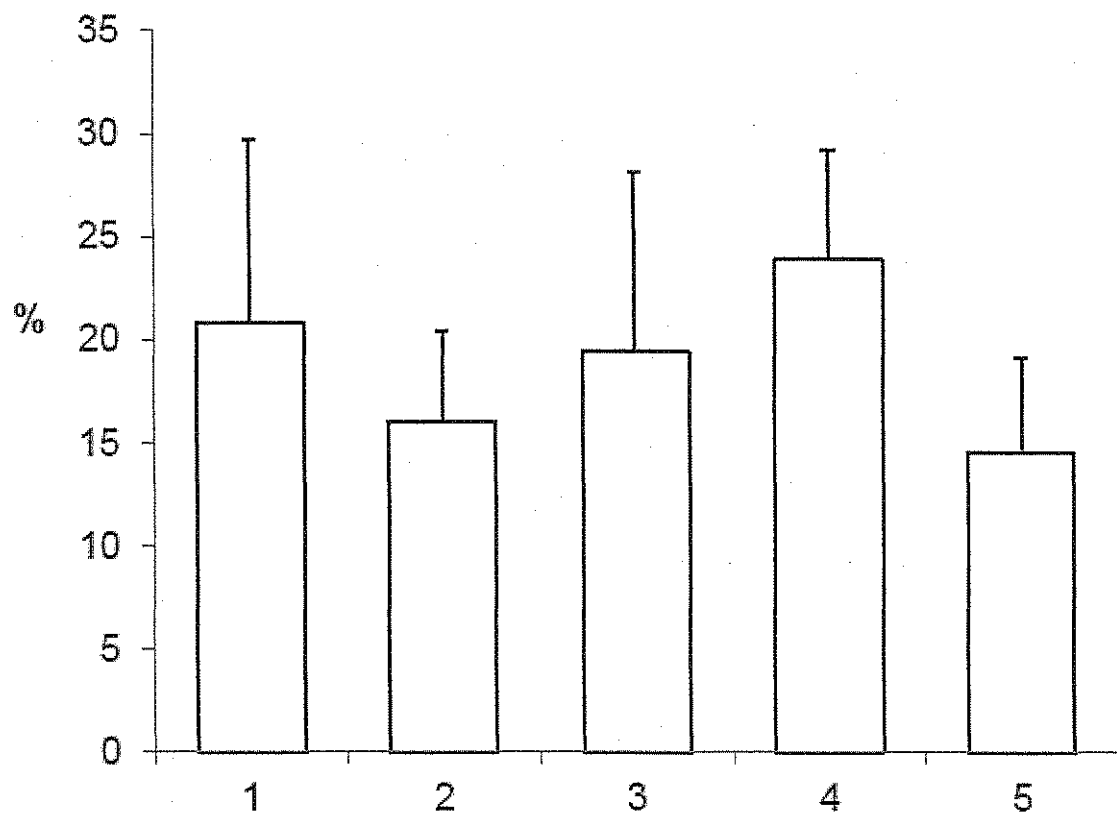

FIG. 9

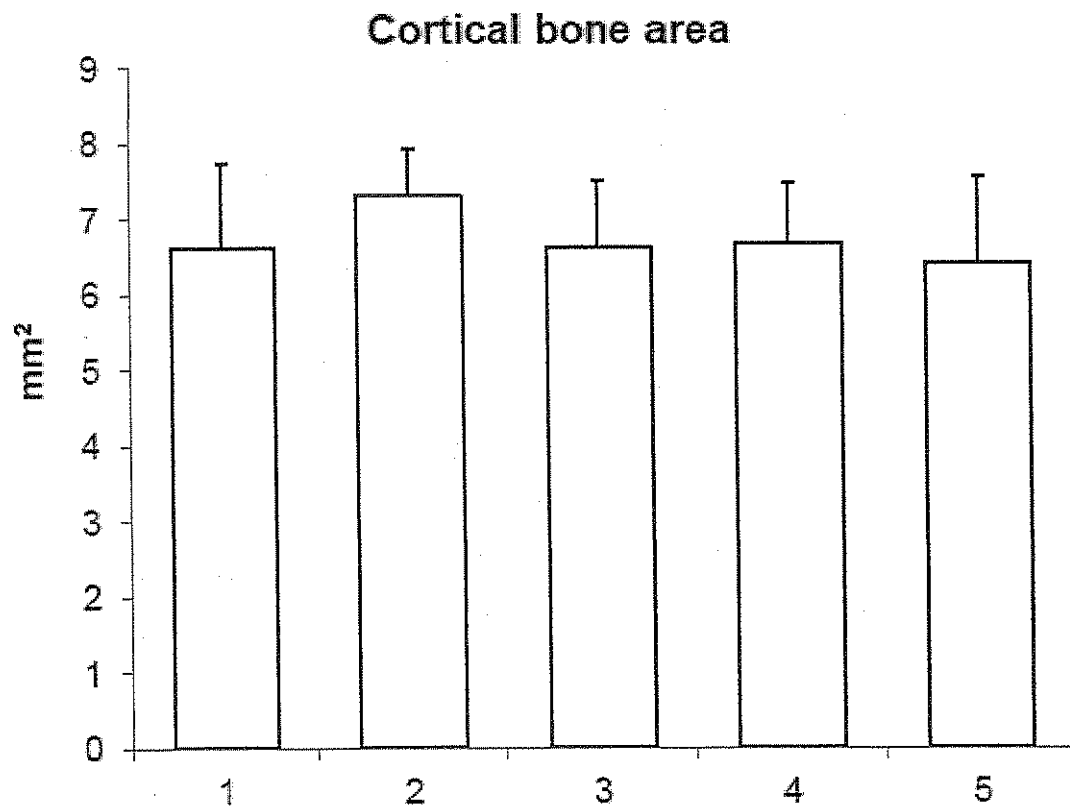

FIG. 10

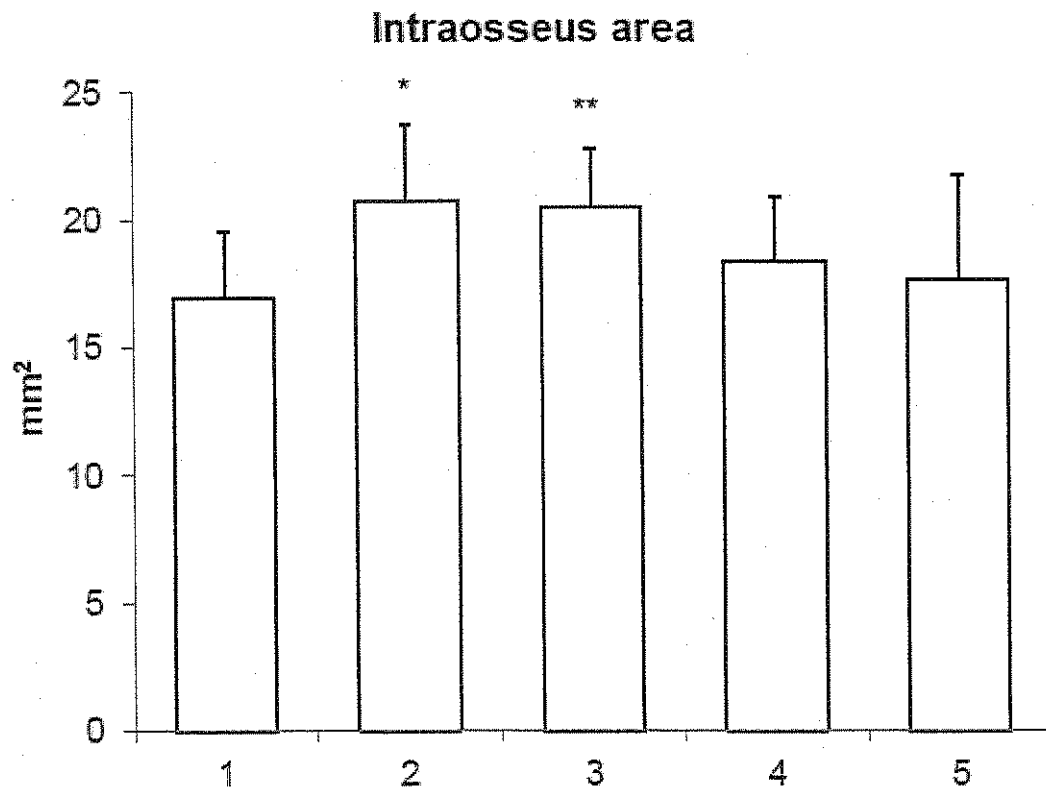

FIG. 11

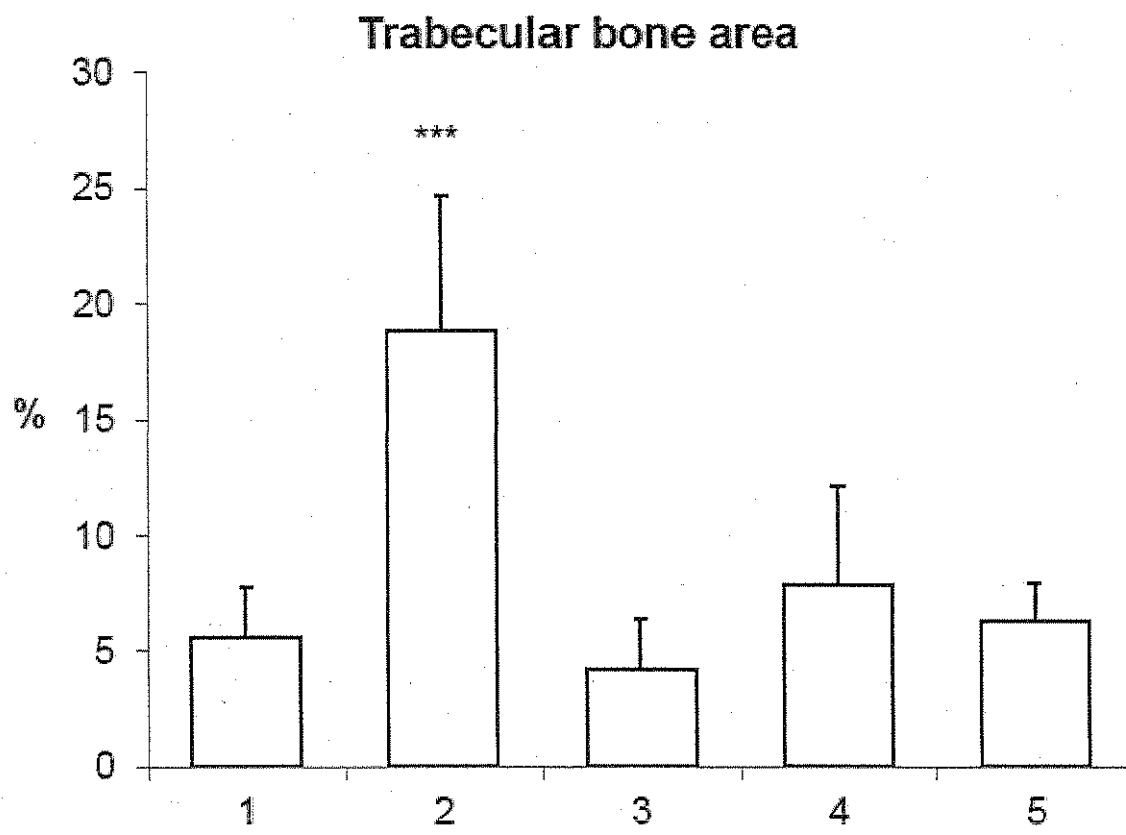

FIG. 12

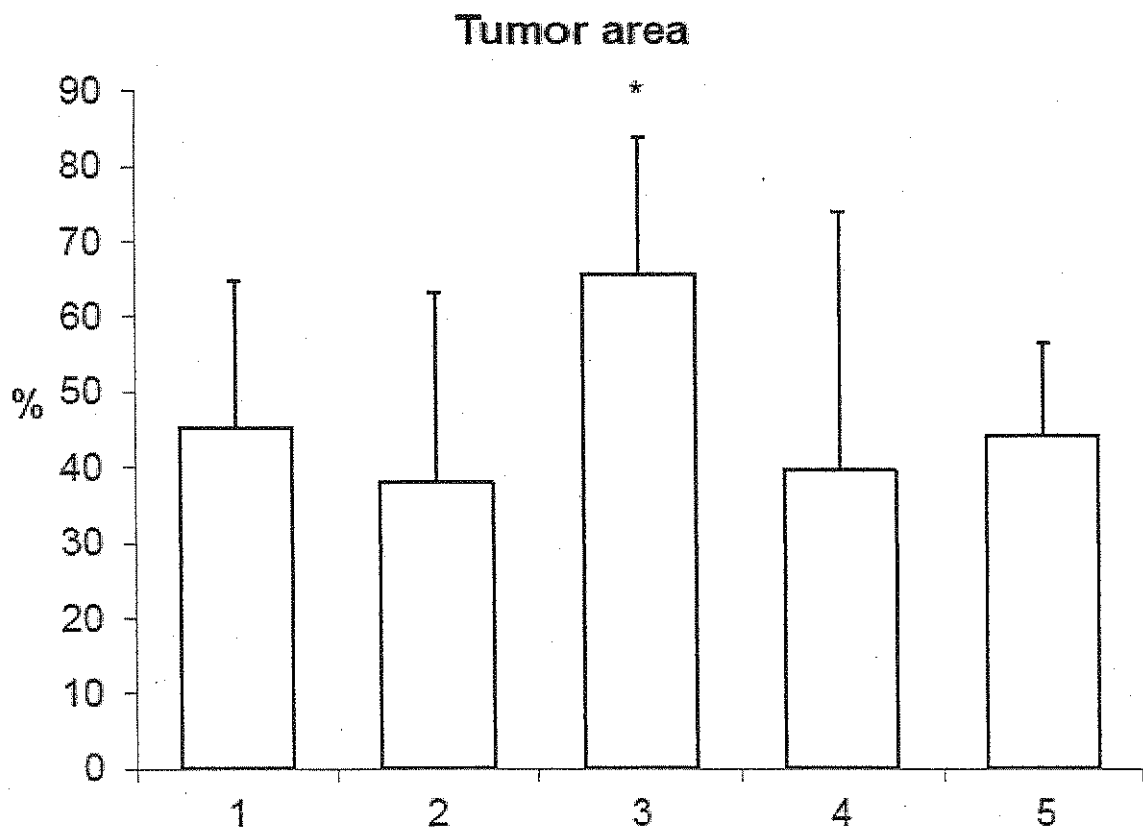

FIG. 13.

Osteoclasts at tumor-bone interface

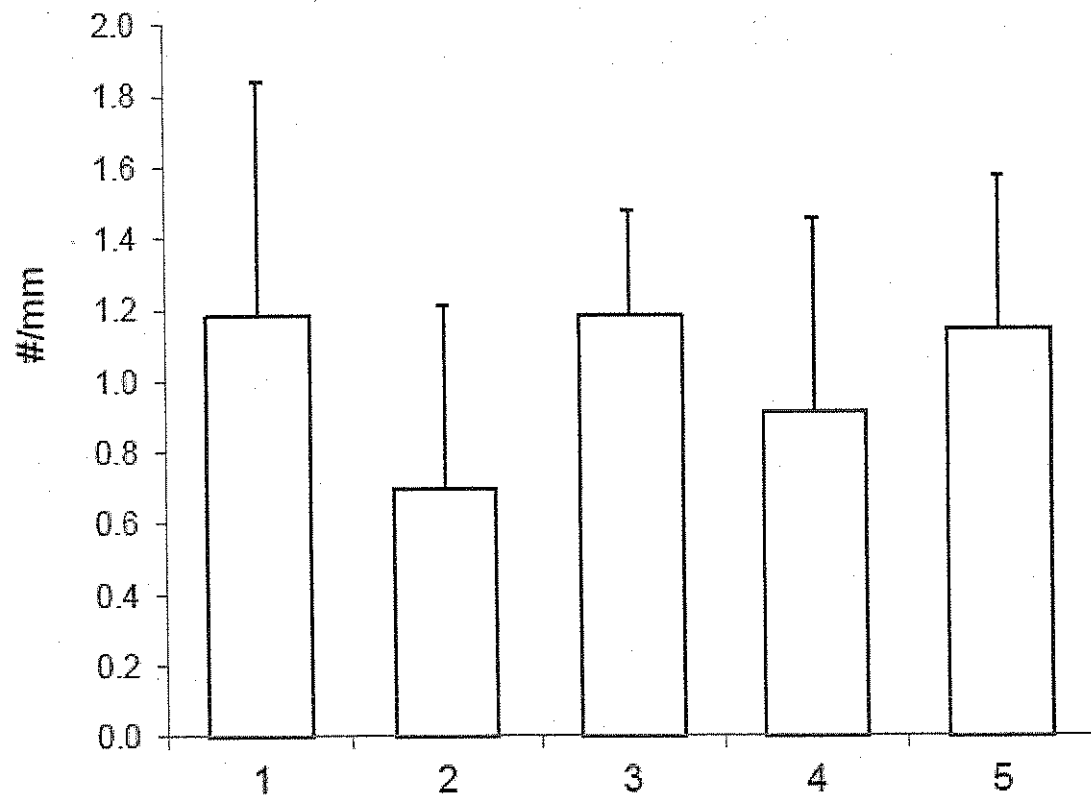

FIG. 14A

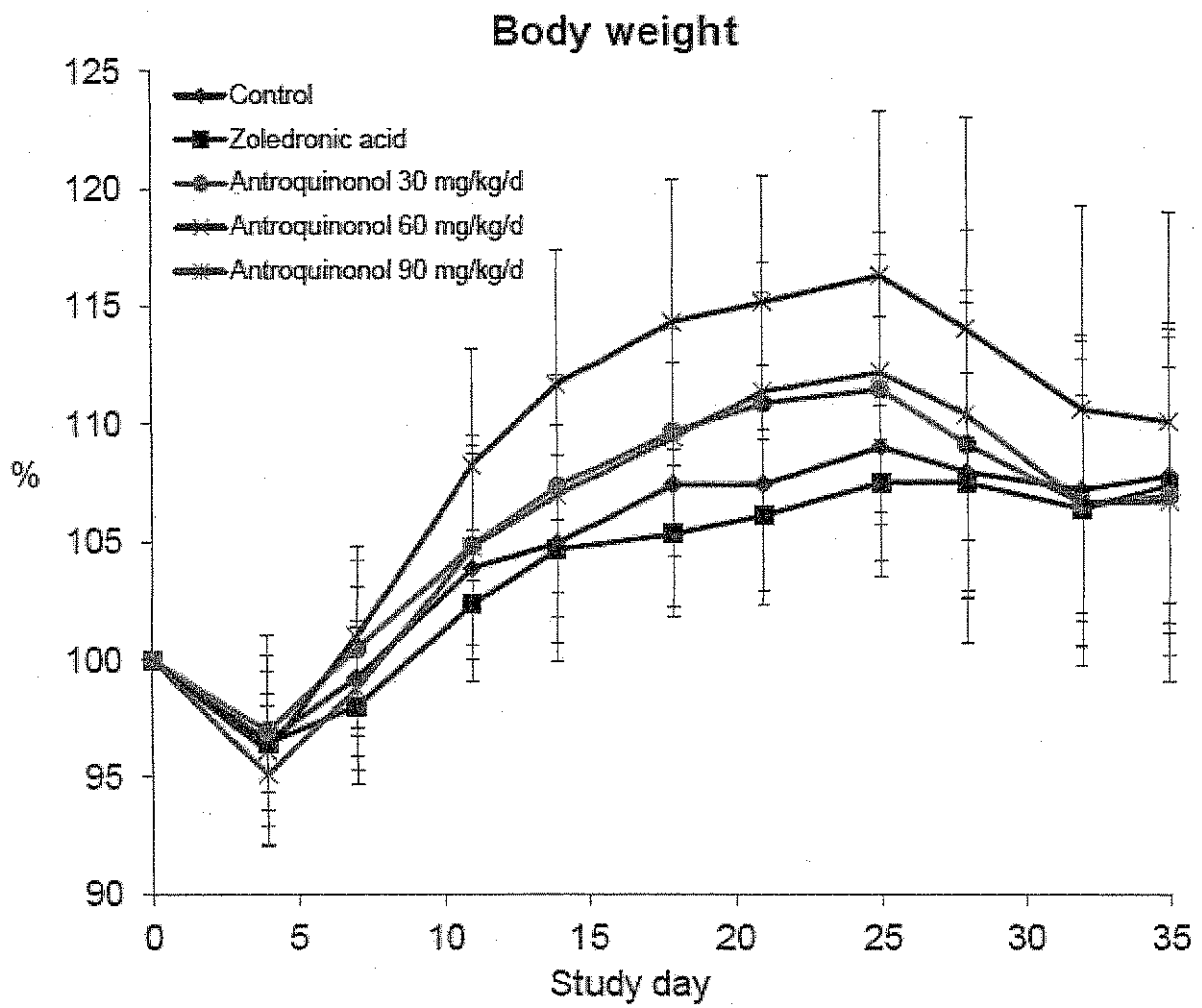

FIG. 14B



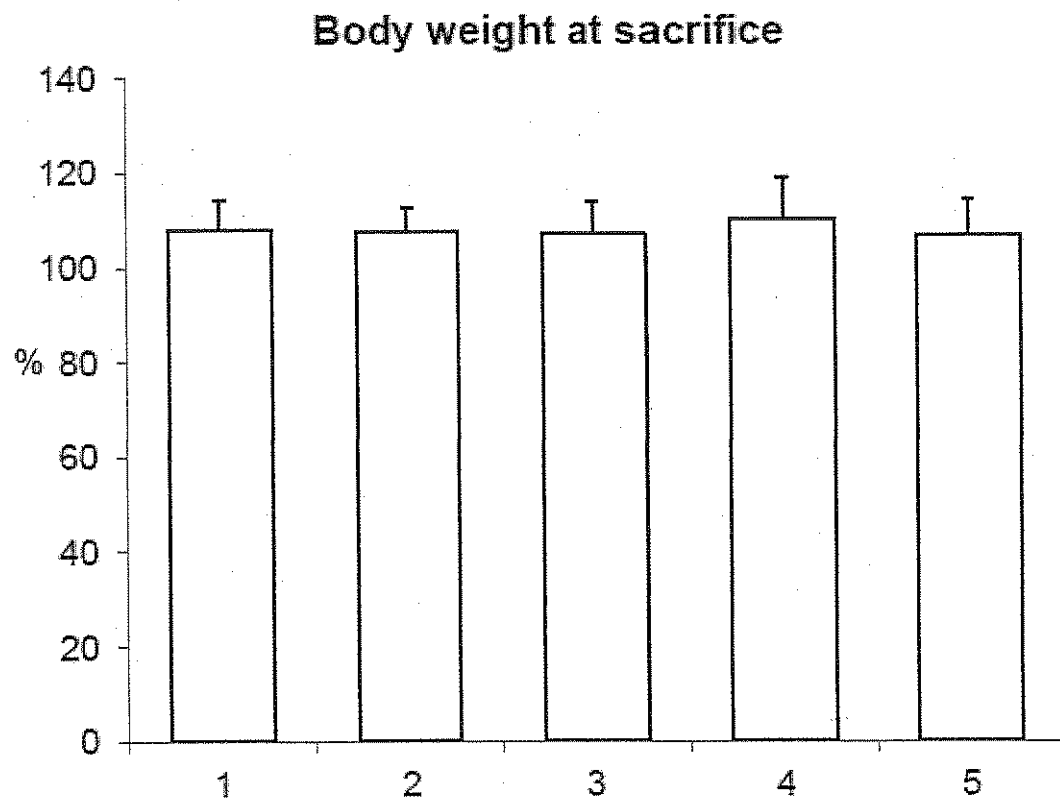

FIG. 15A

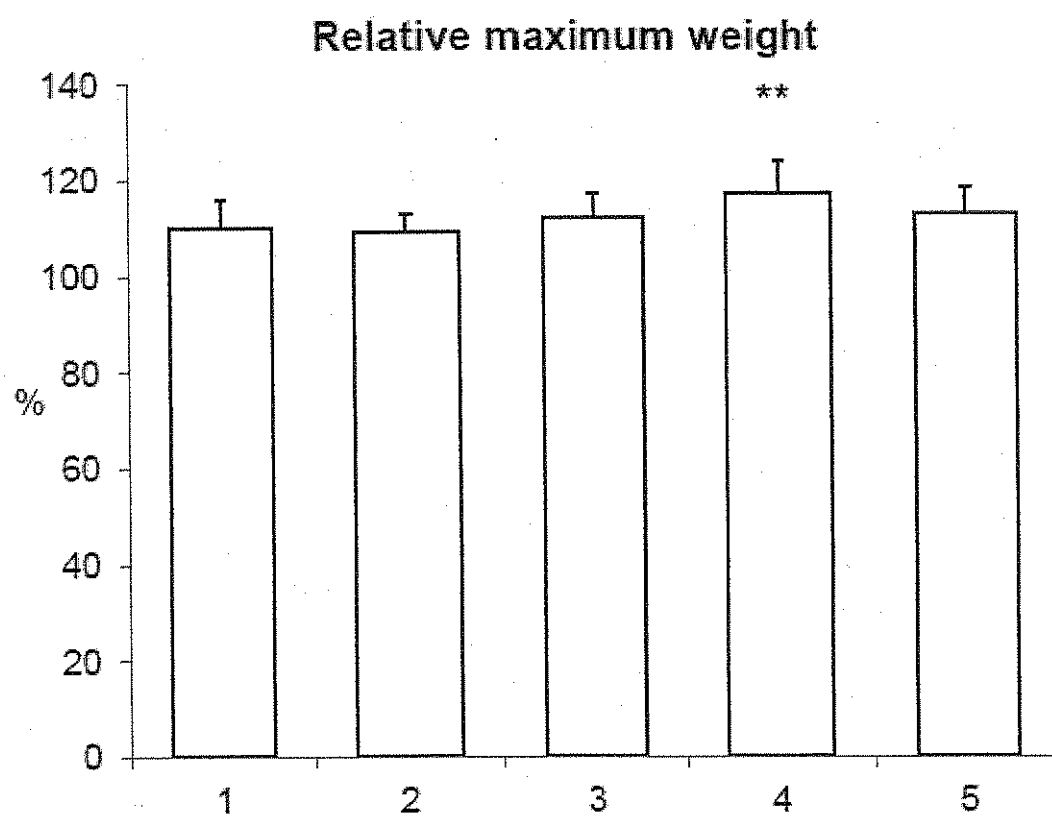

FIG. 15B

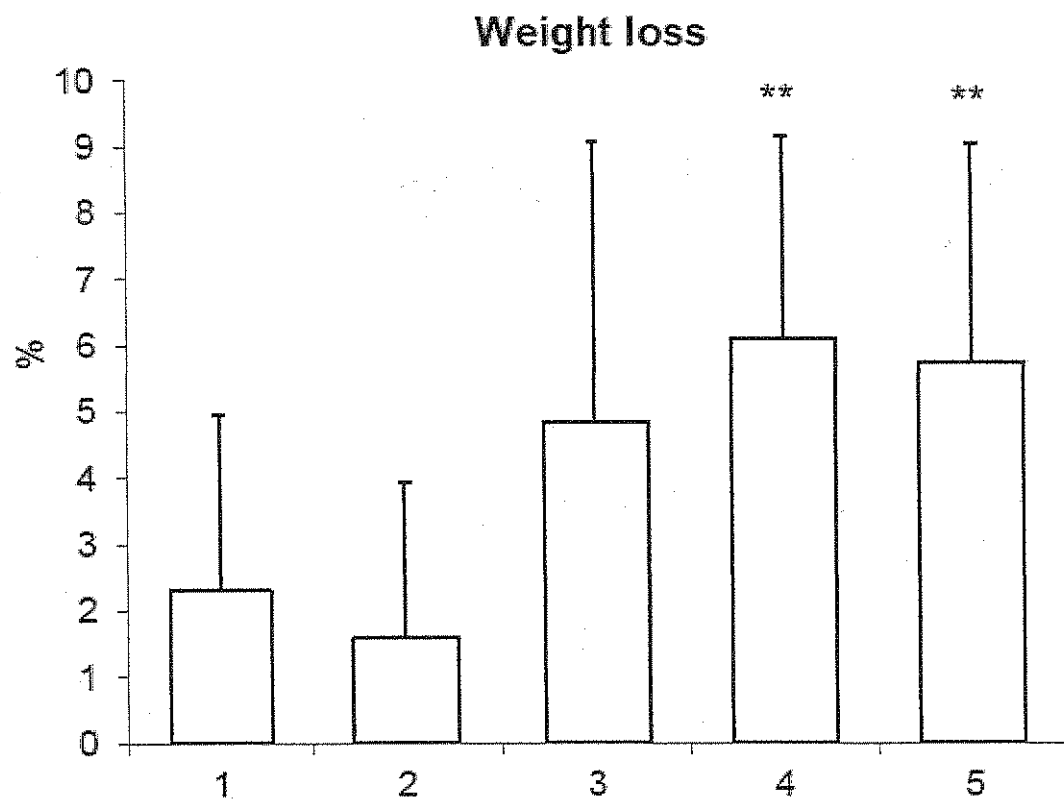

FIG. 16A

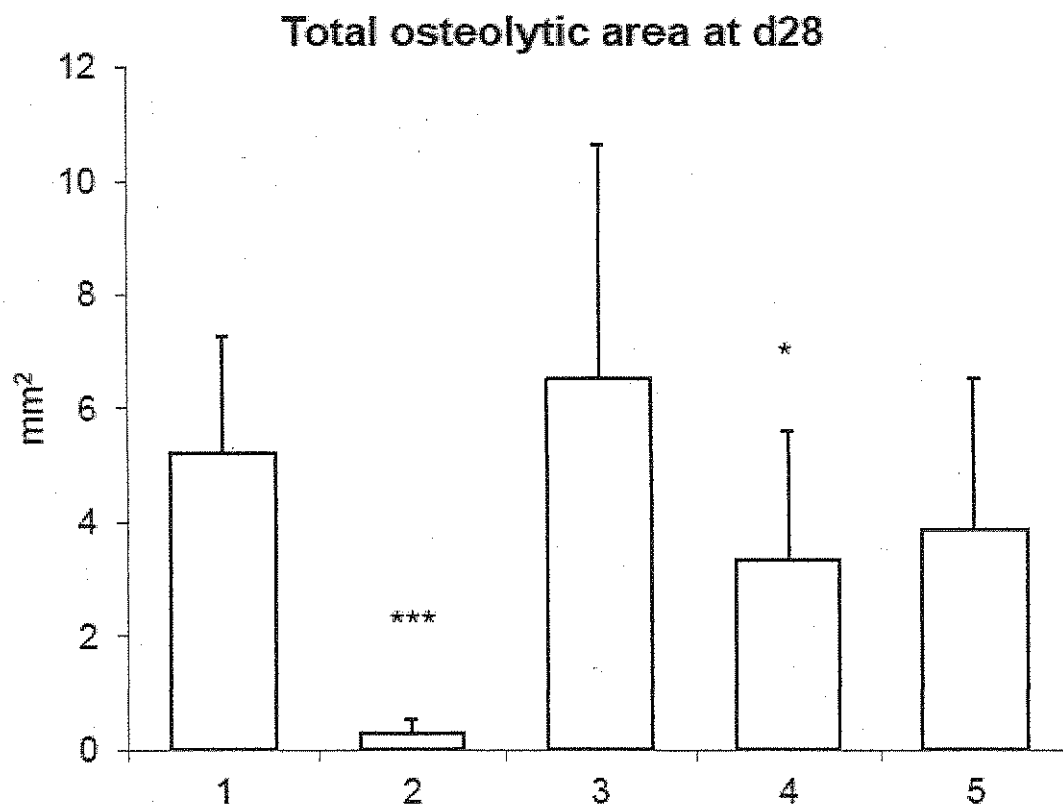

FIG. 16B

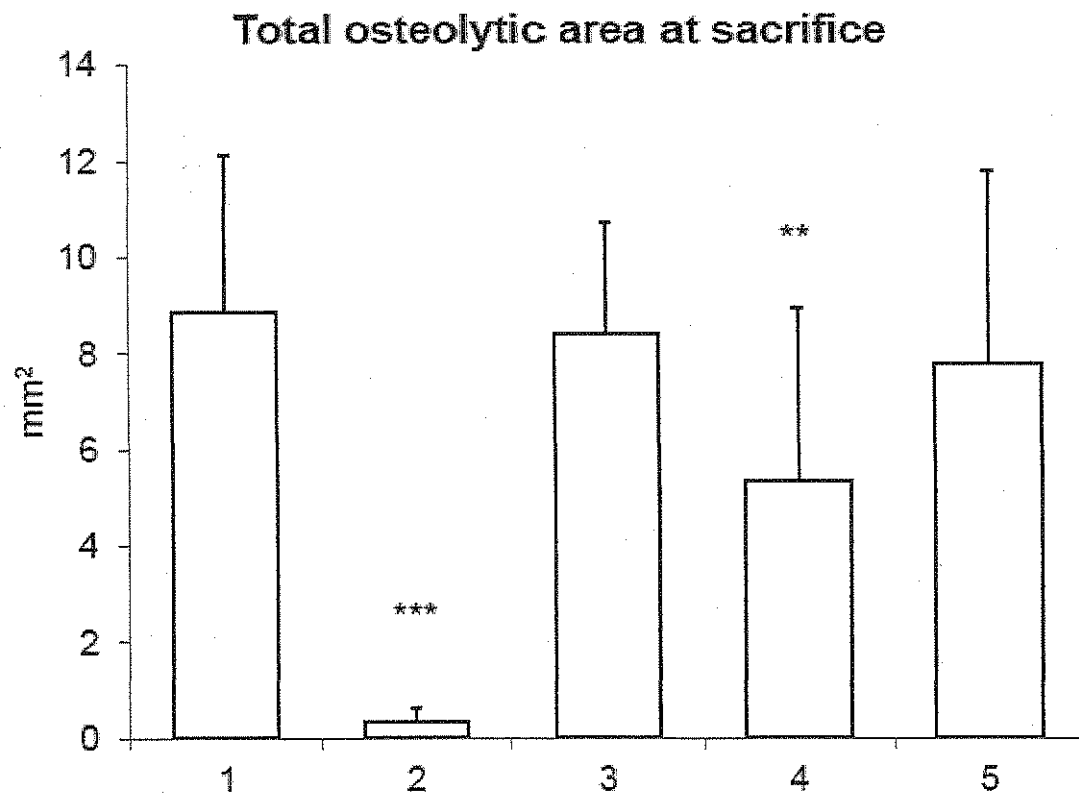

FIG. 17A

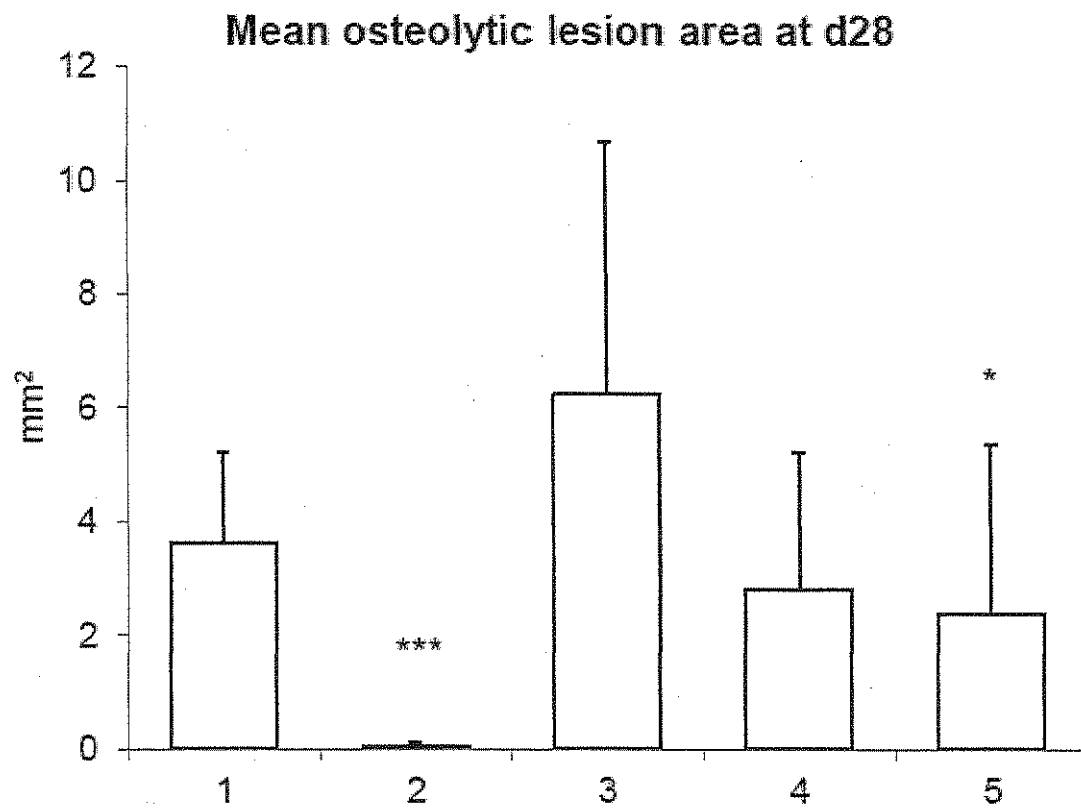

FIG. 17B

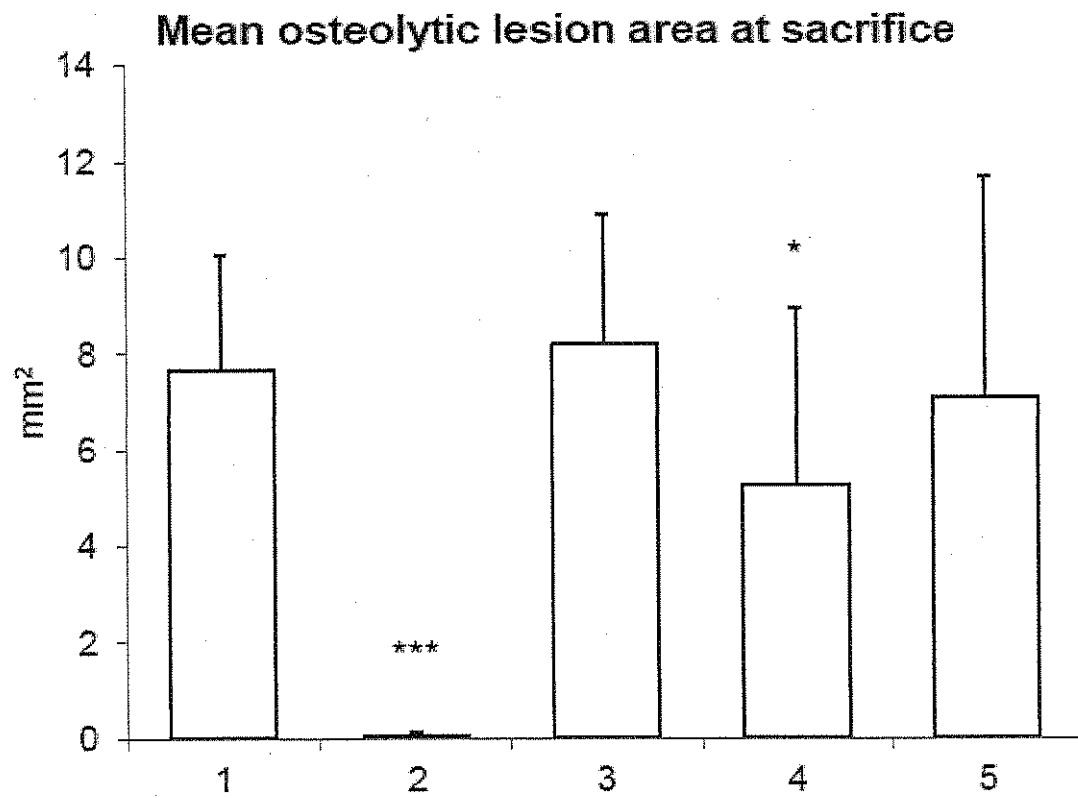

FIG. 18A

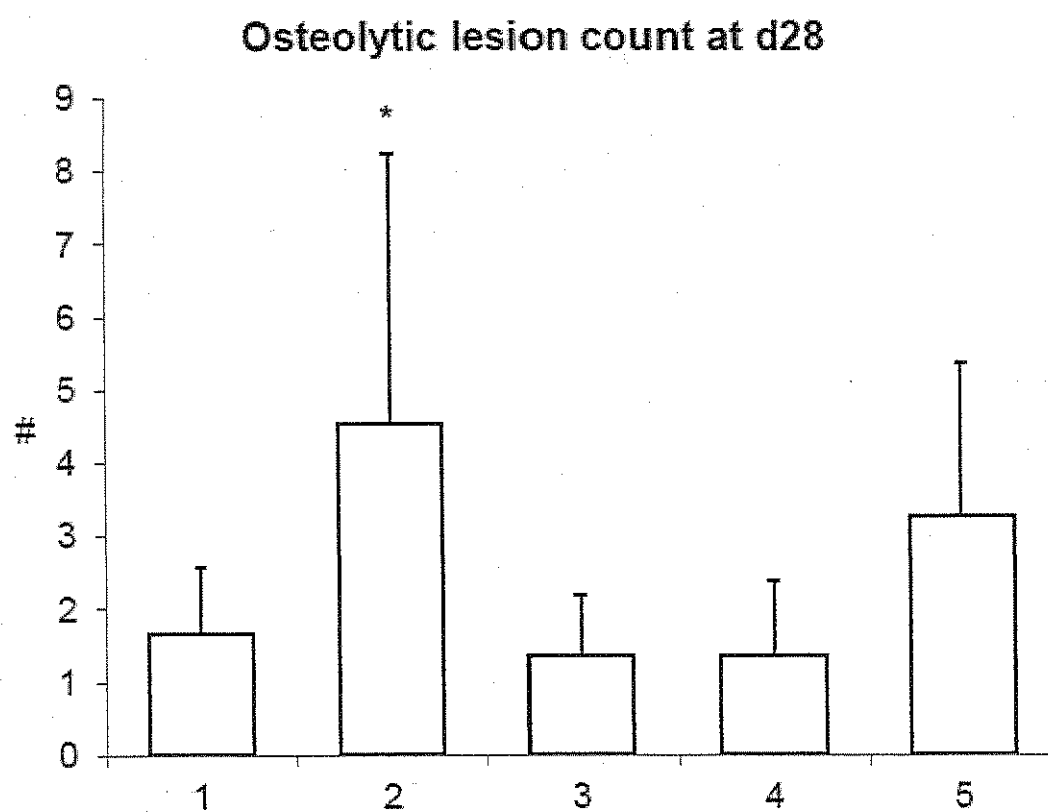

FIG. 18B

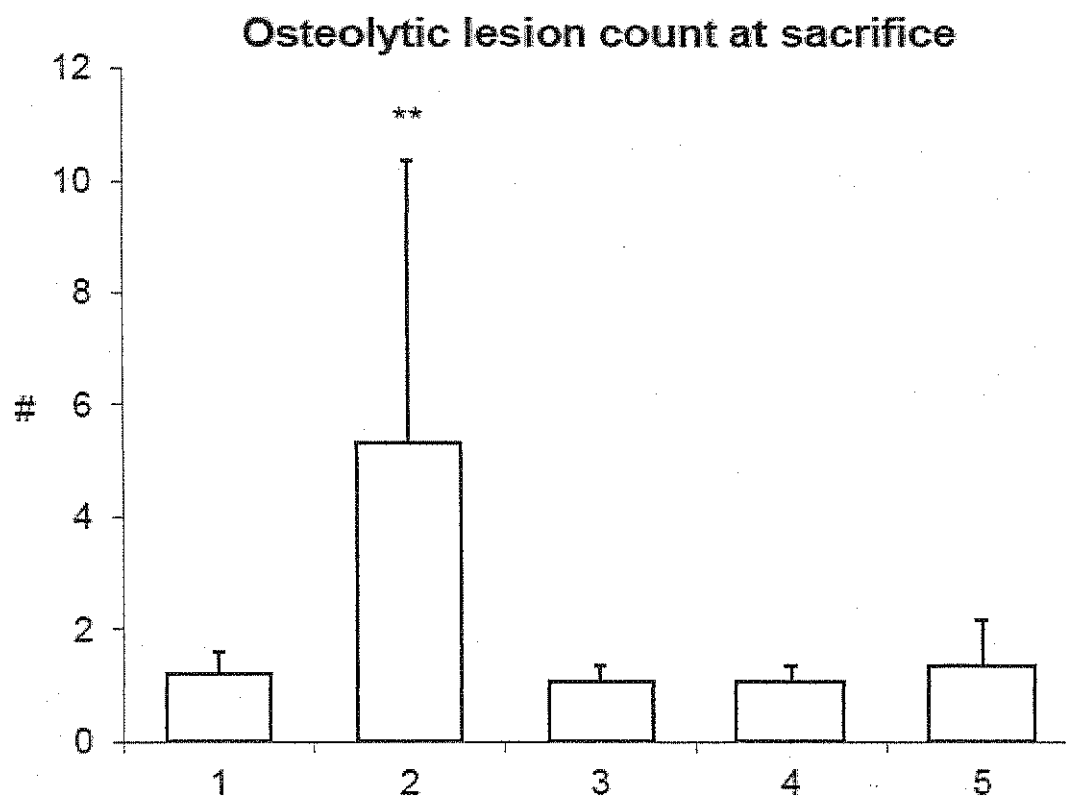

FIG. 19

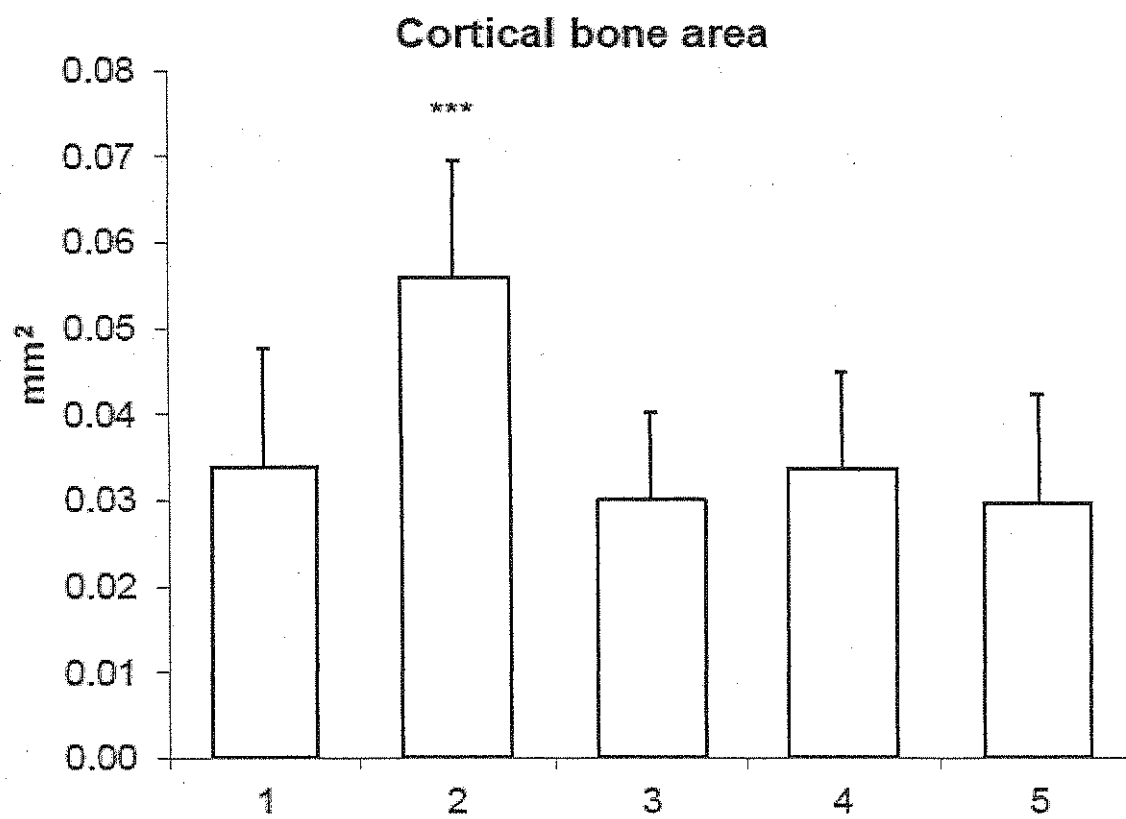

FIG. 20

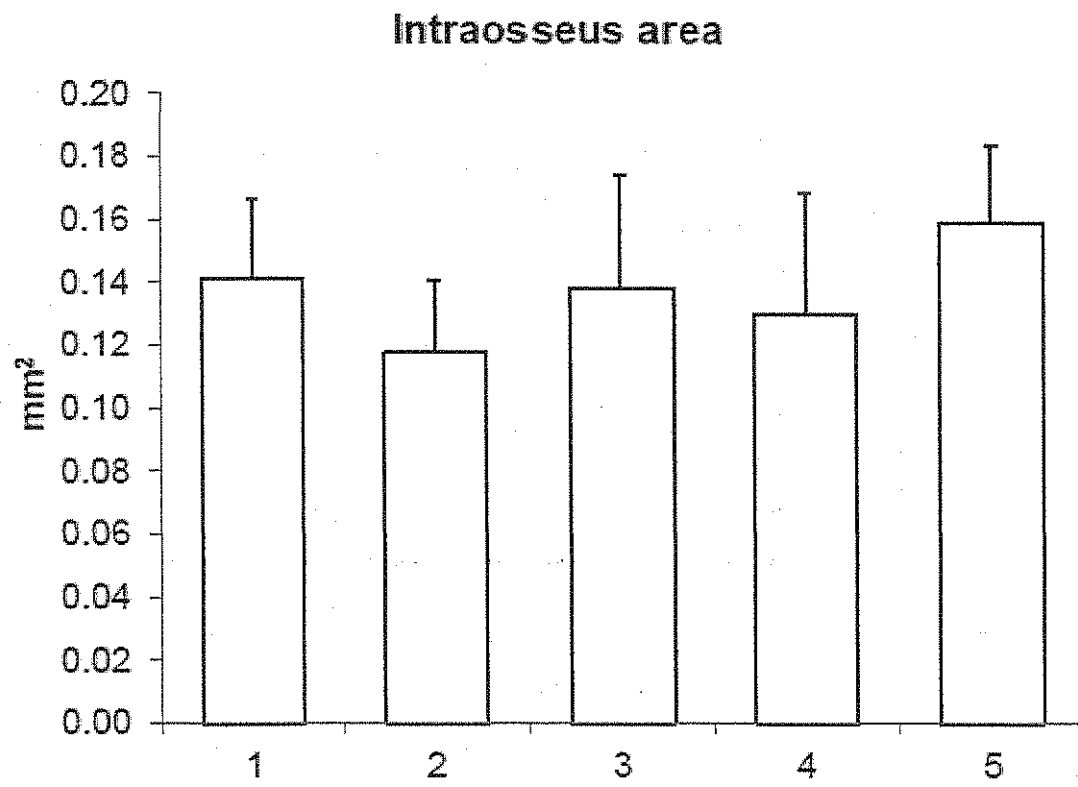

FIG. 21

Trabecular bone area

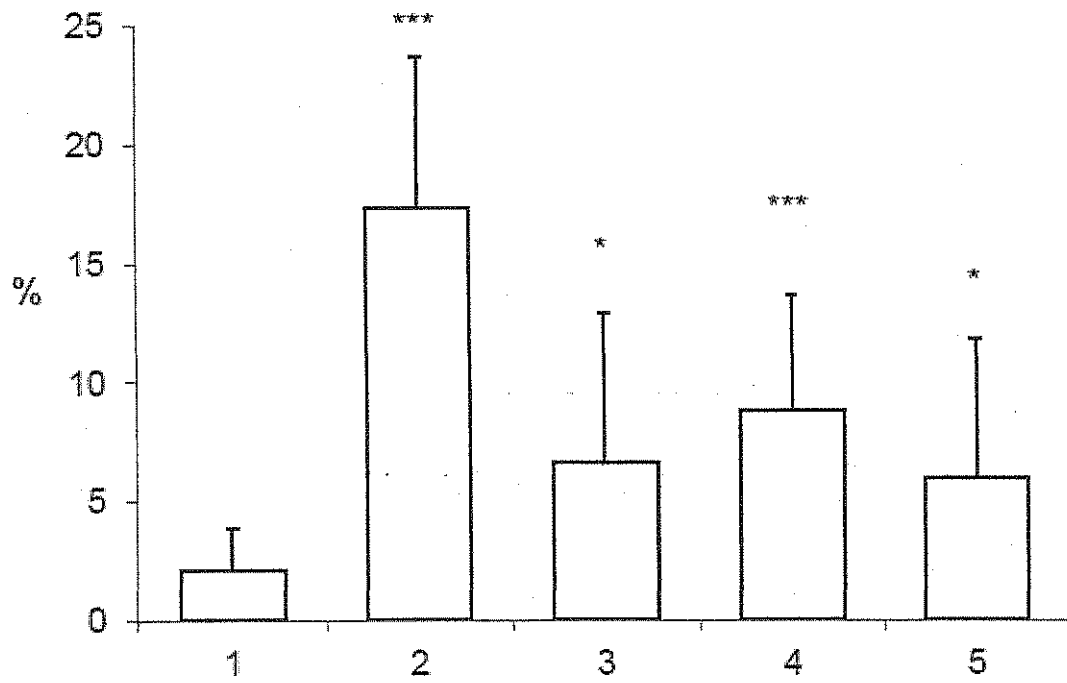

FIG. 22A

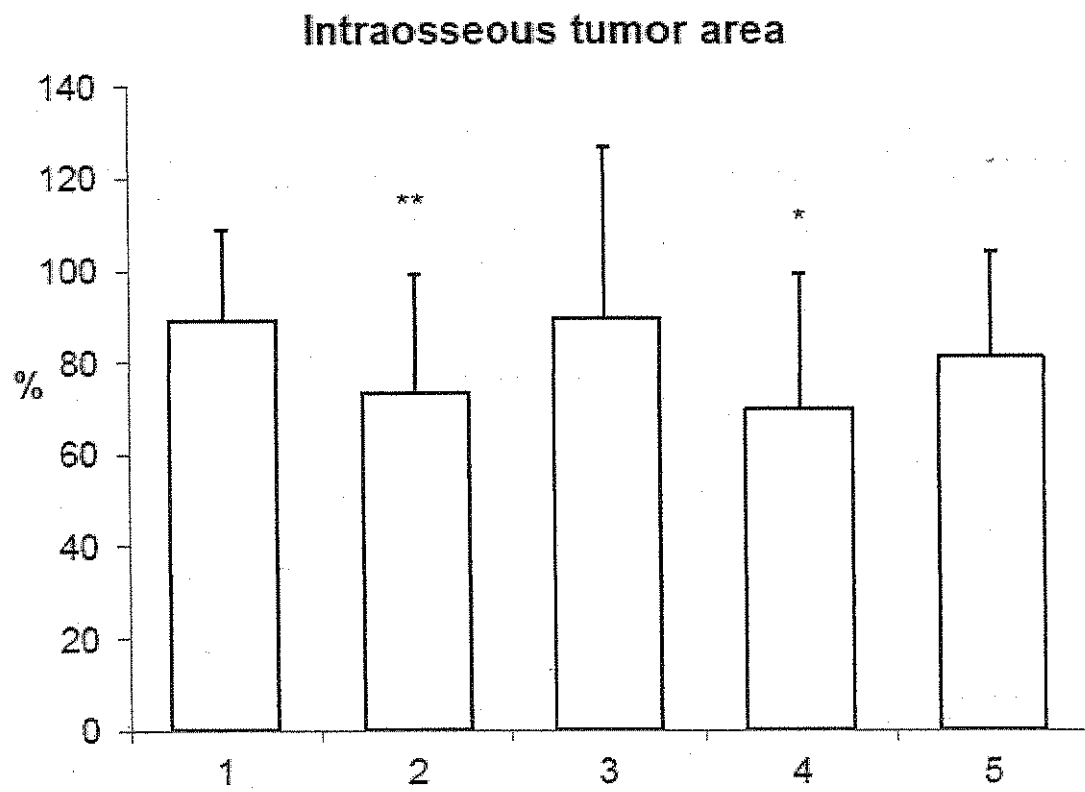

FIG. 22B

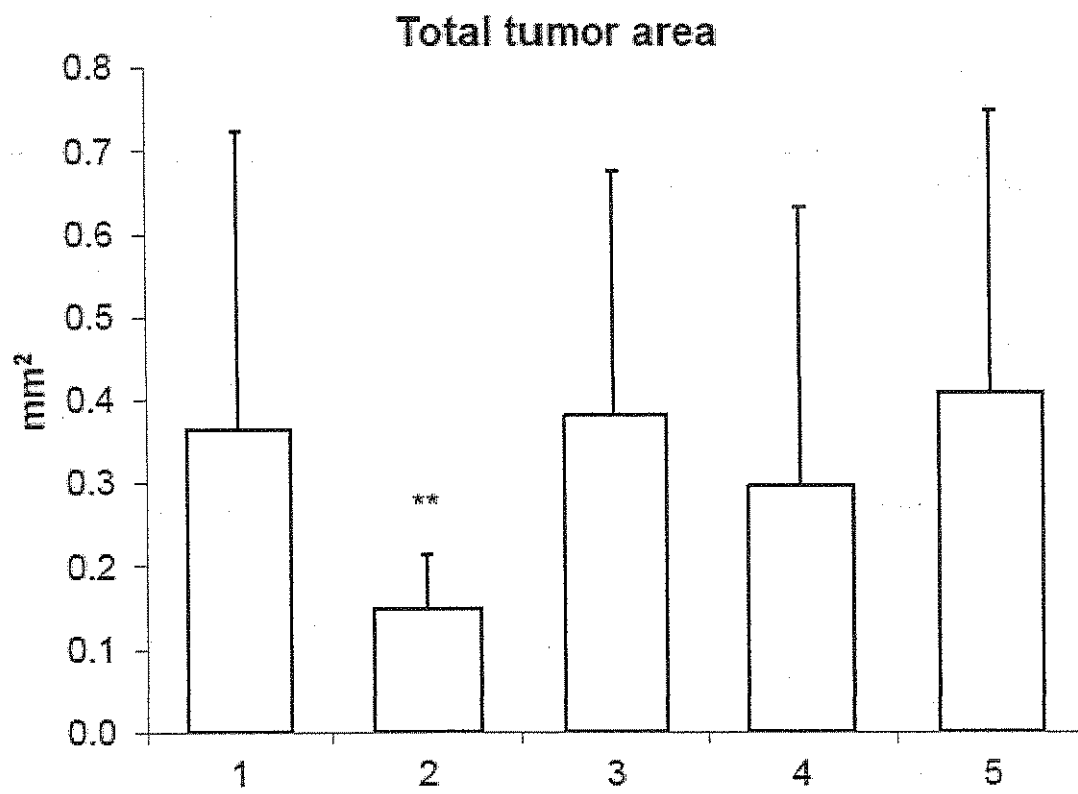

FIG. 23

