

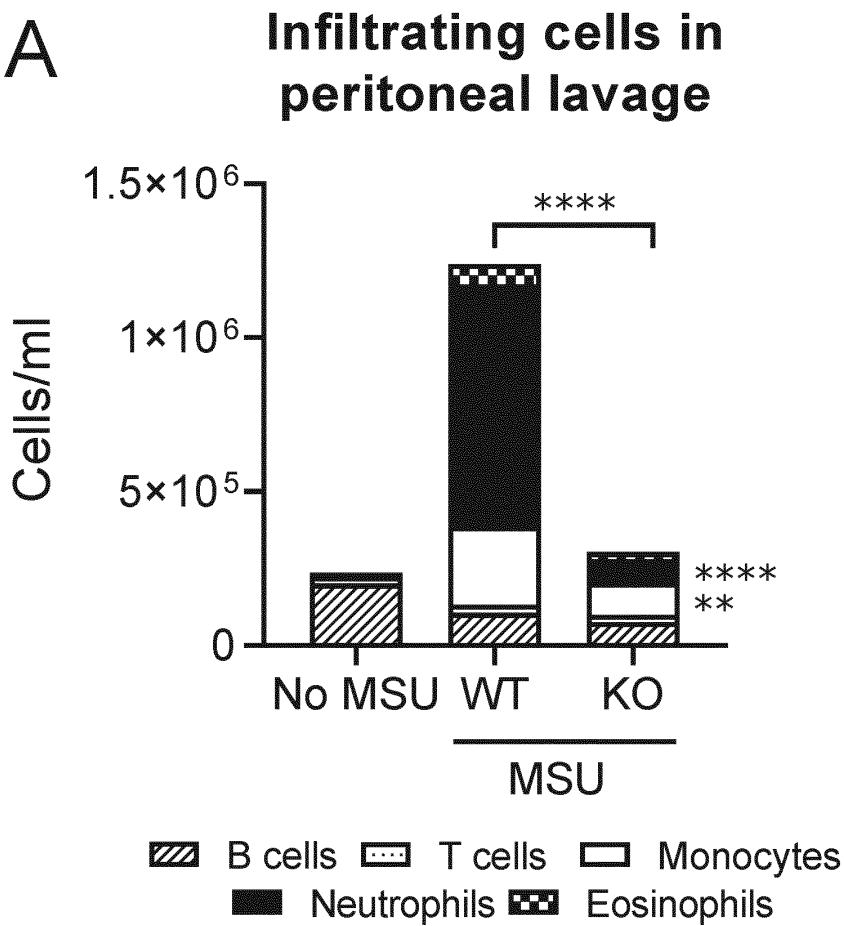


Fig. 1

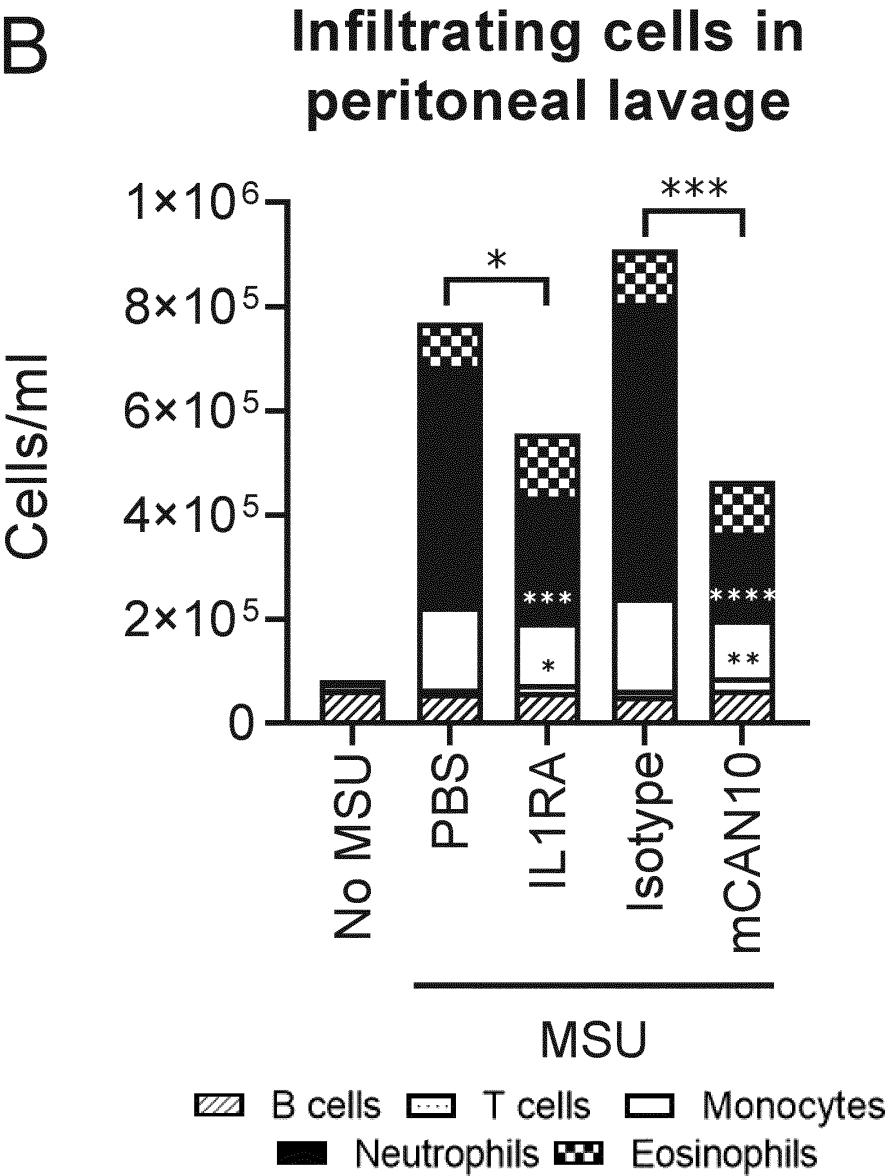

Fig. 1 cont.

C

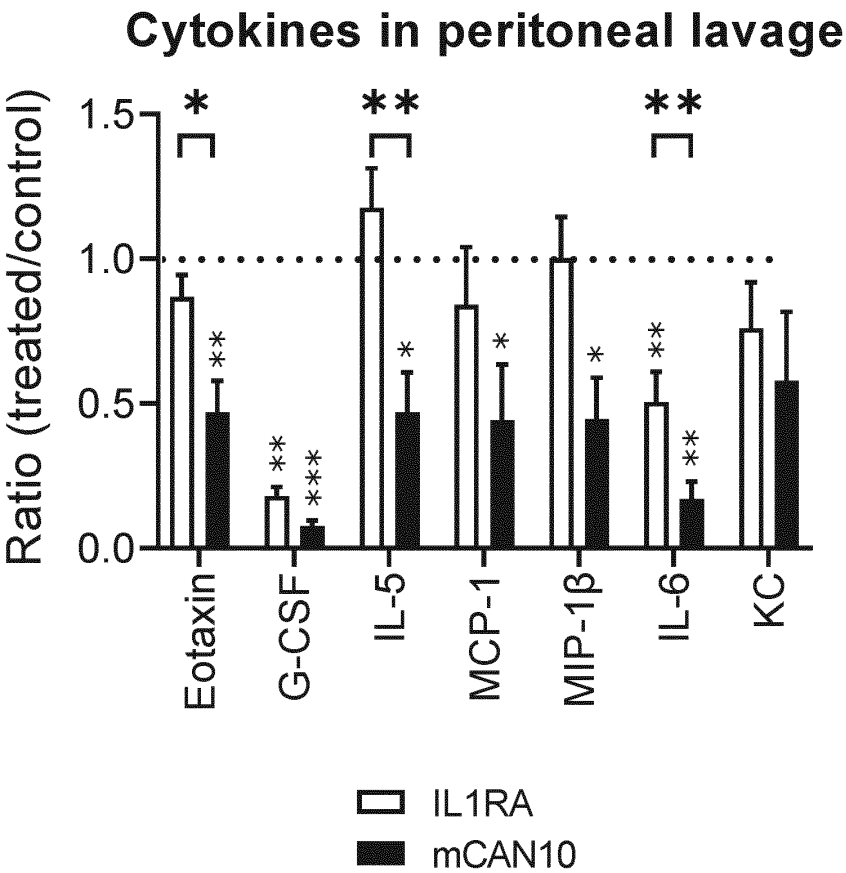

Fig. 1 cont.

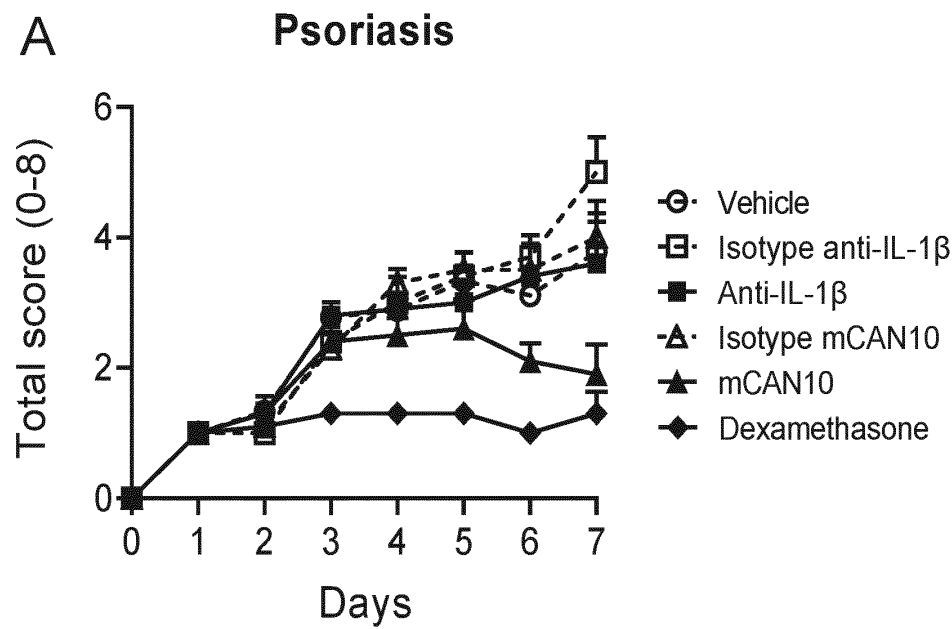

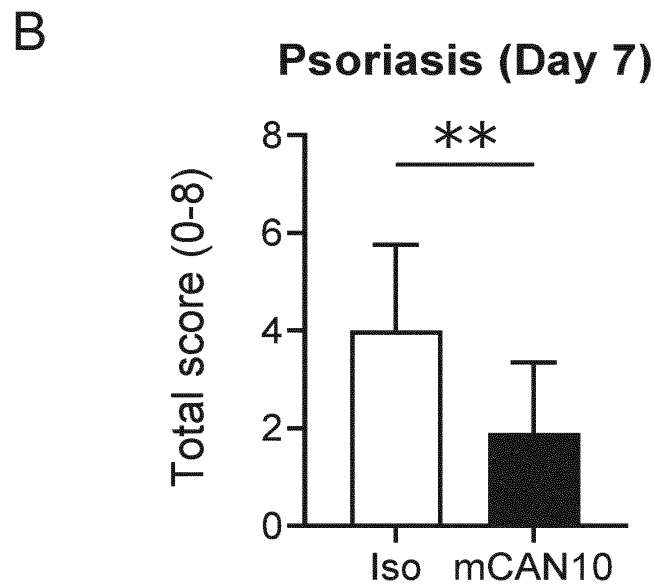

Fig. 2

C Psoriatic arthritis



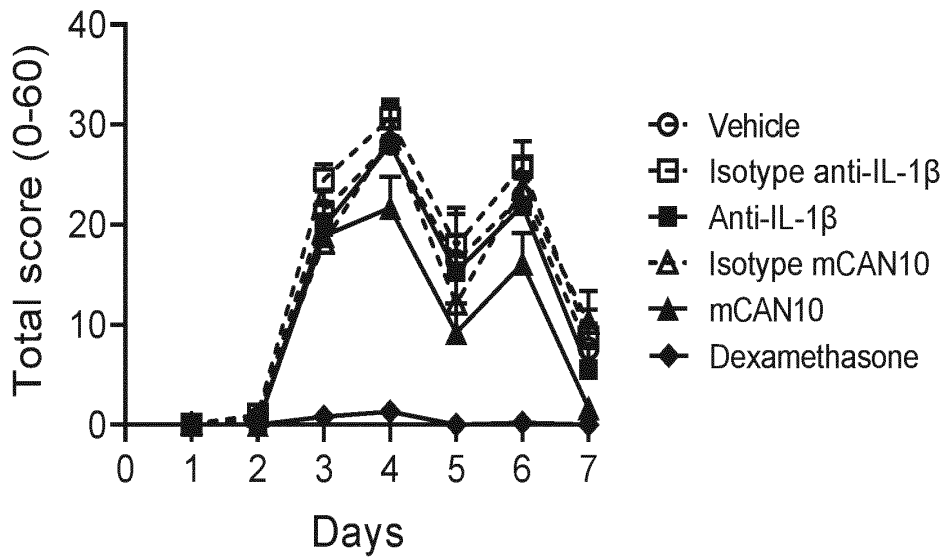

D Psoriatic arthritis (Day 6)

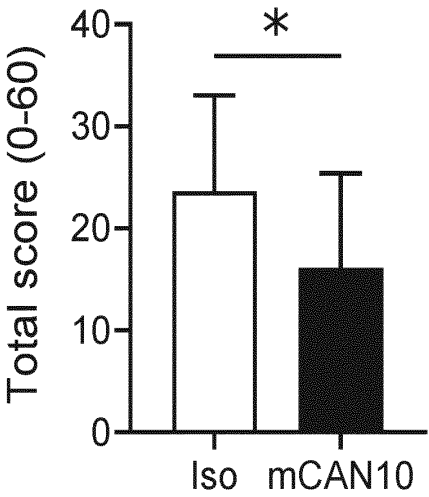

Fig. 2 cont.

E

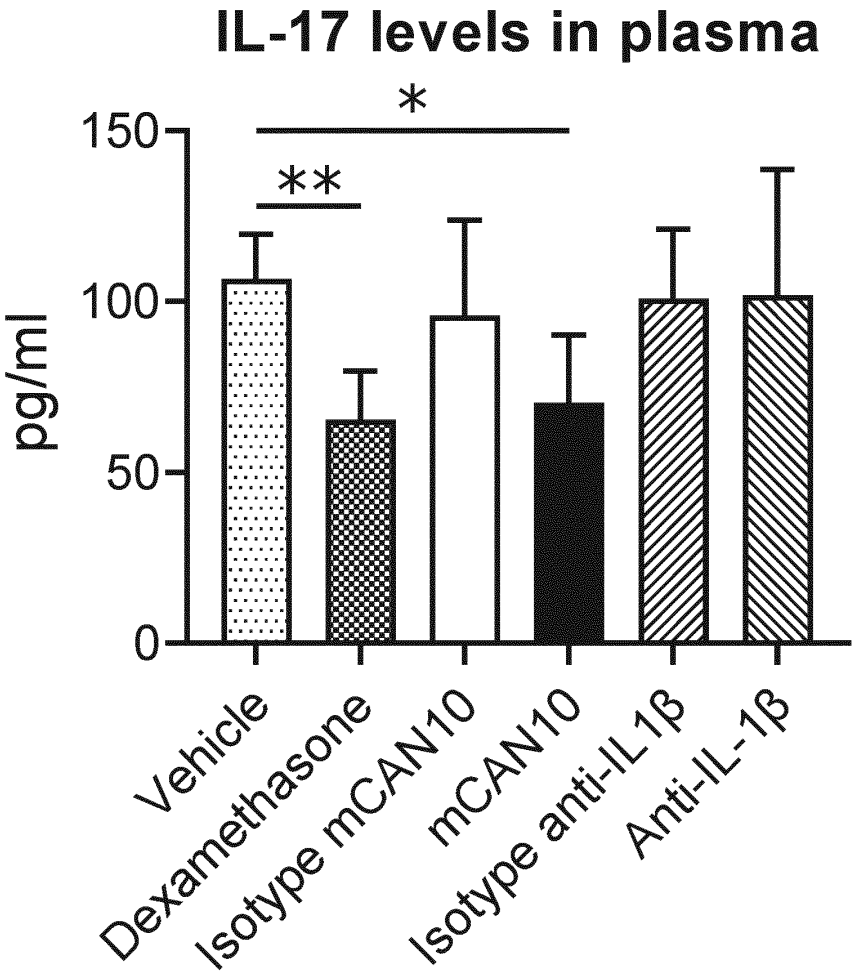

Fig. 2 cont.

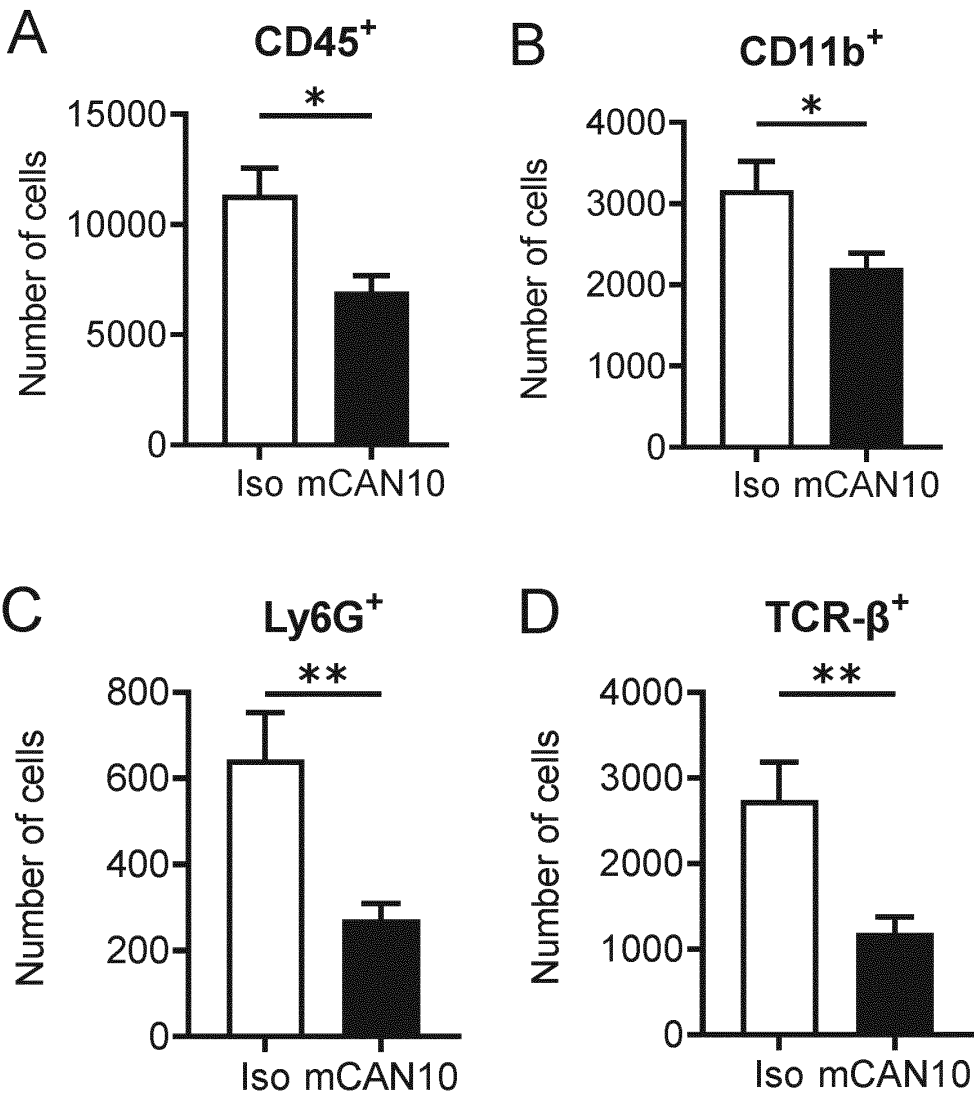

Fig. 3

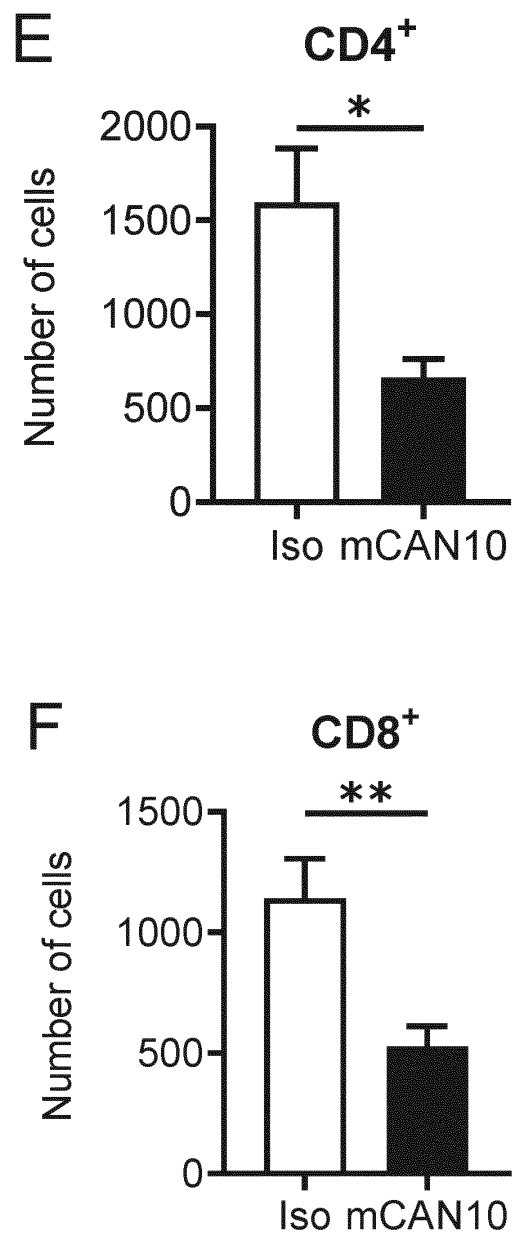

Fig. 3 cont.

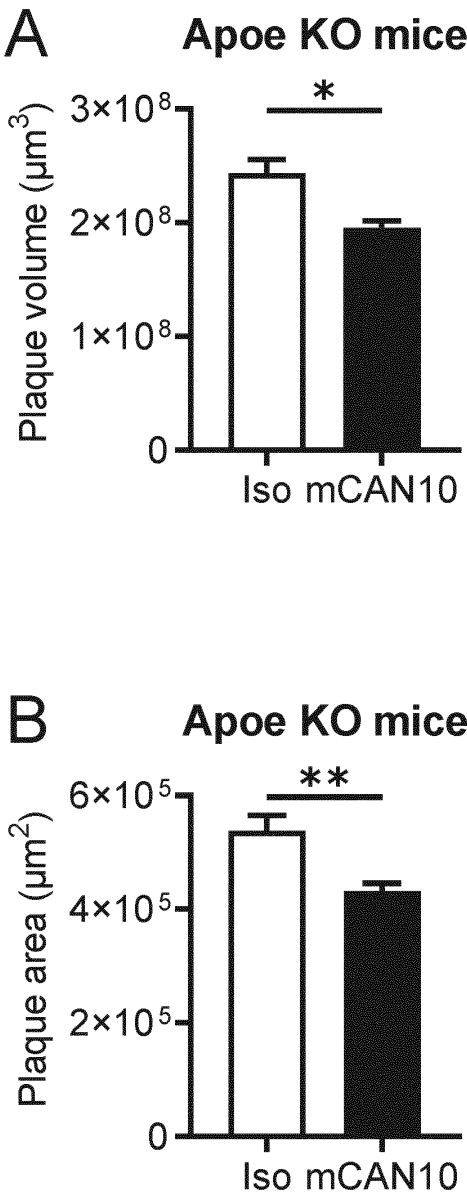

Fig. 4

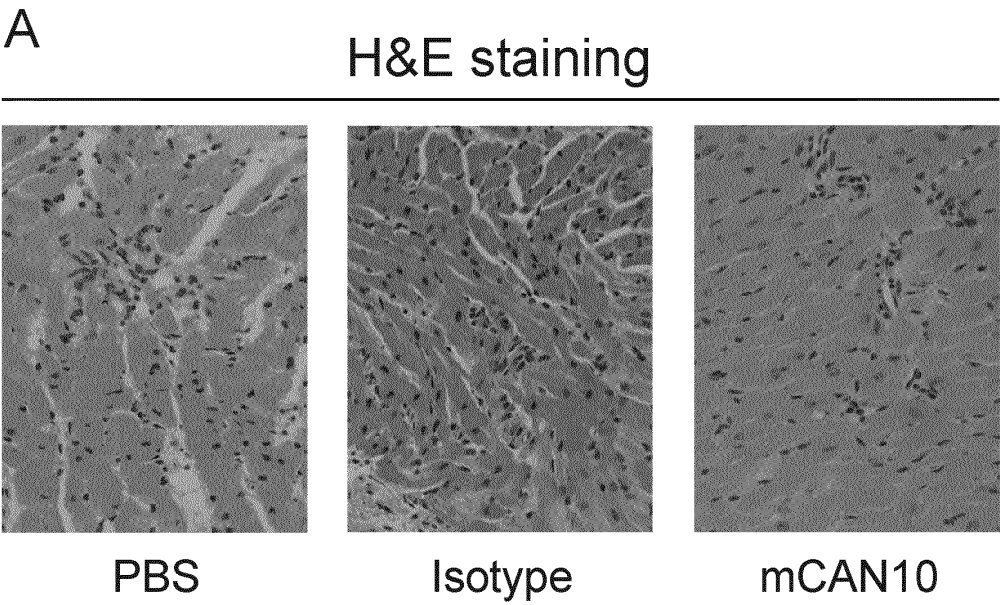

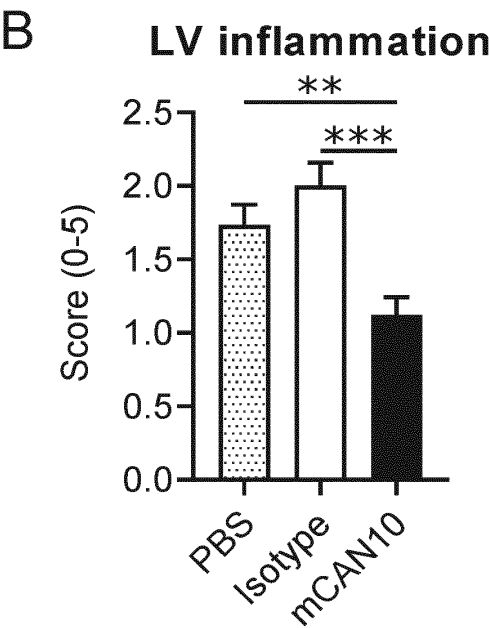

Fig. 5

C

Masson's trichrome staining



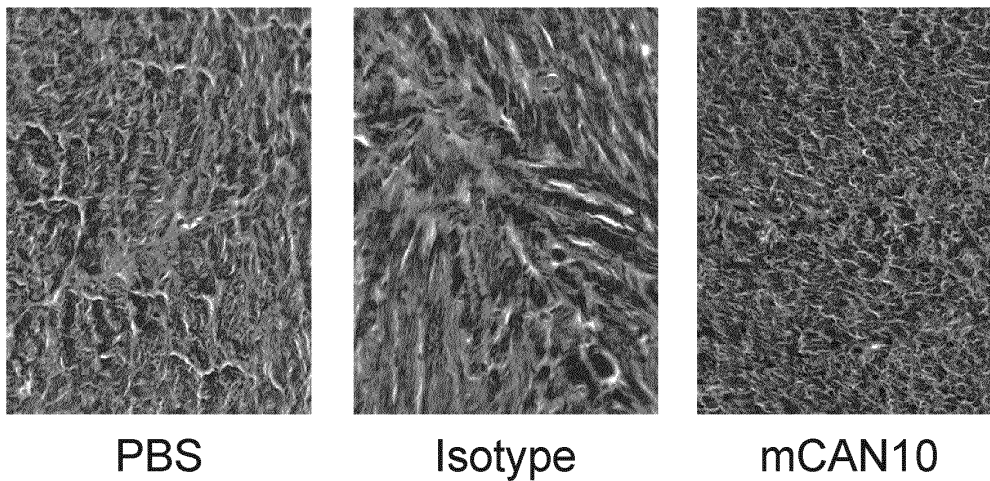

D

Cardiac fibrosis

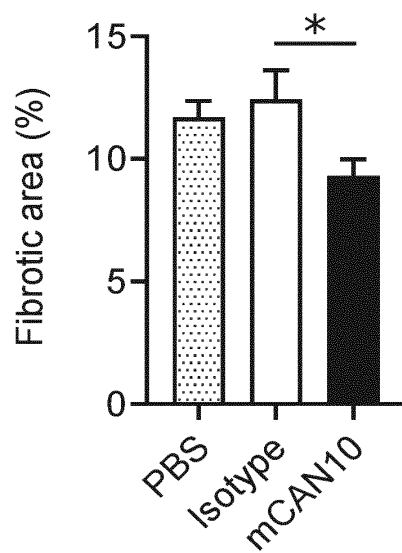

Fig. 5 cont.

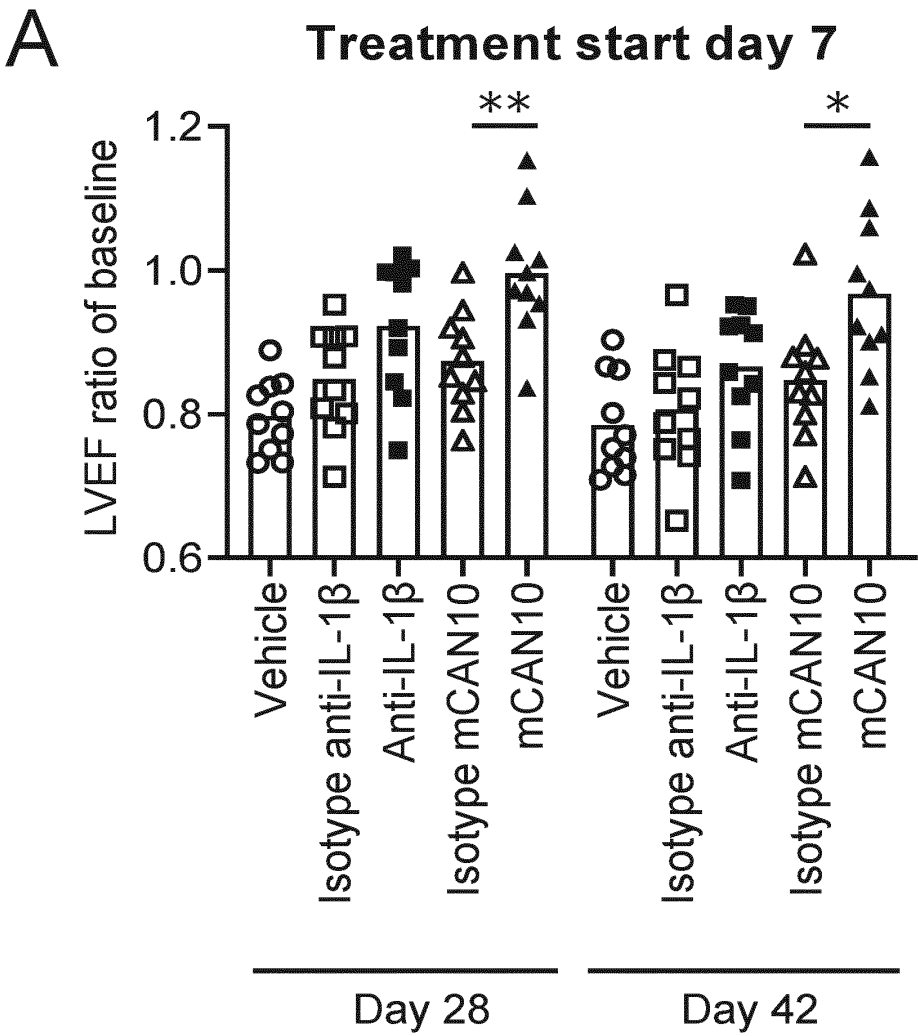

Fig. 6

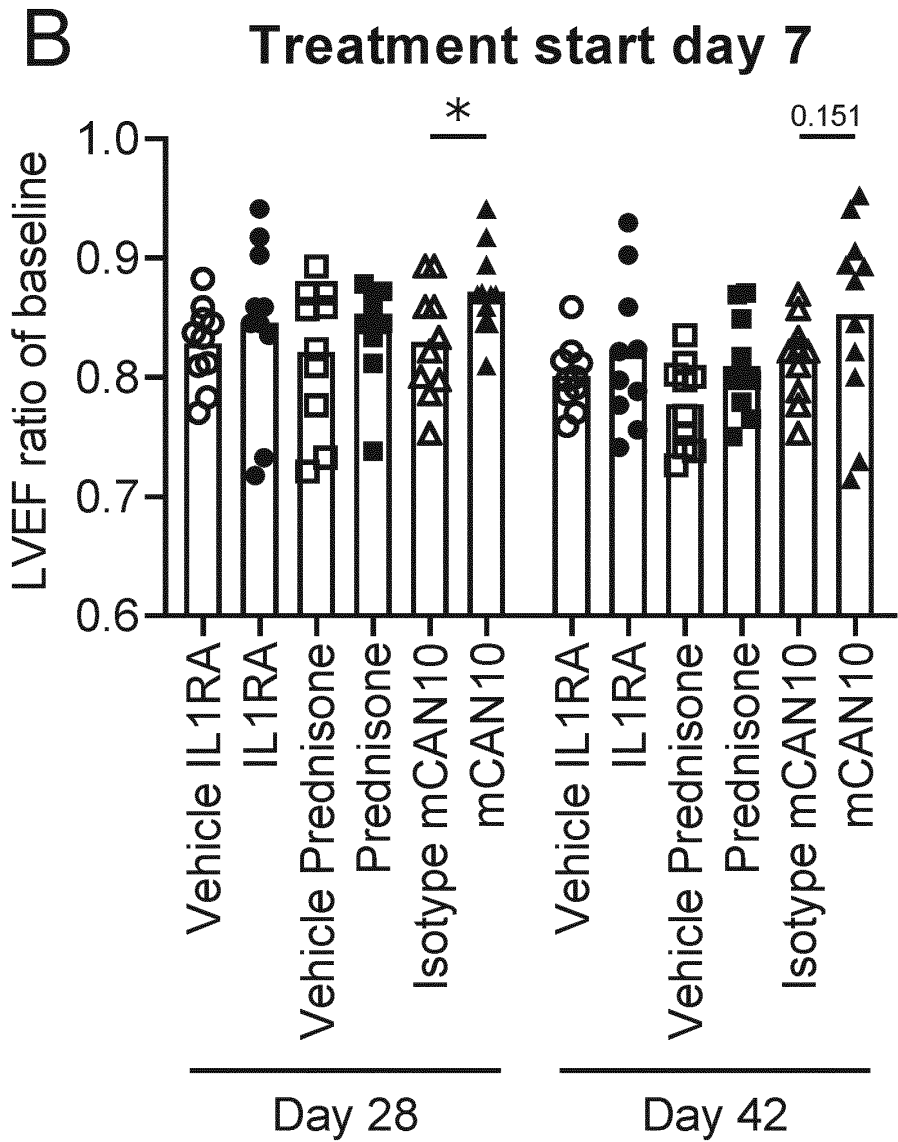

Fig. 6 cont.

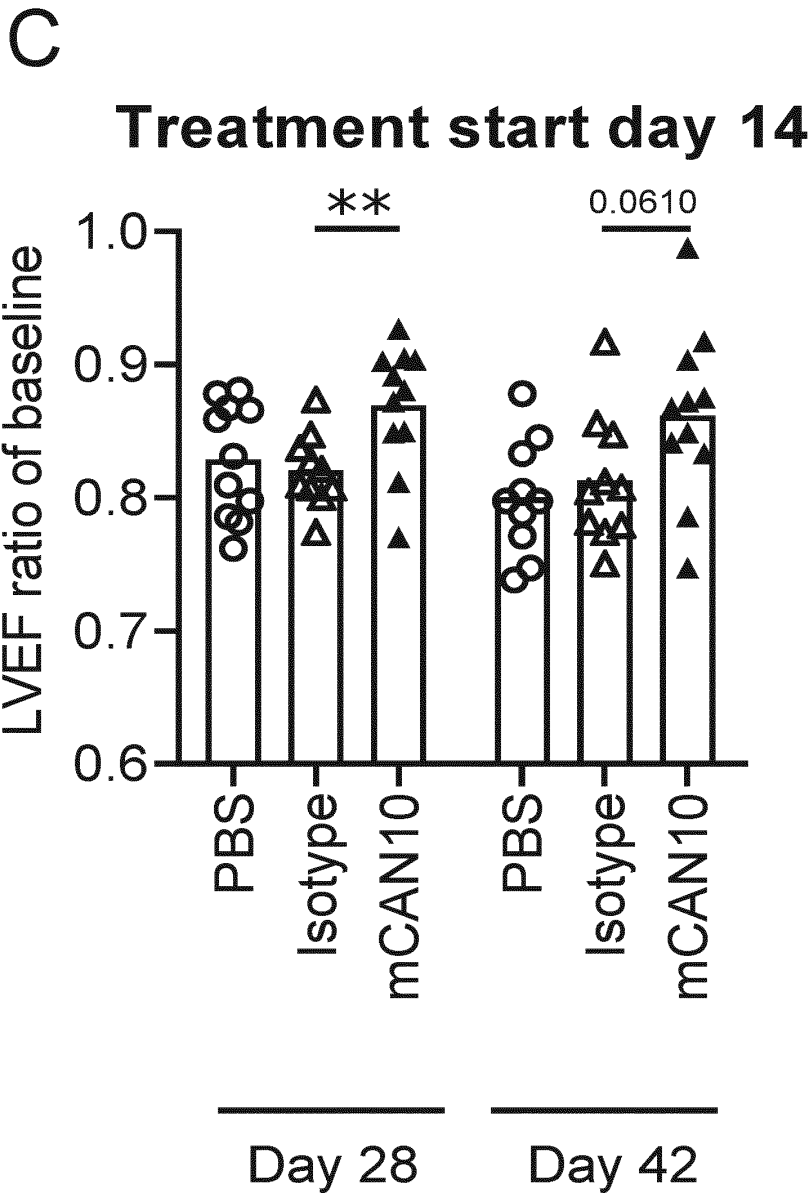

Fig. 6 cont.

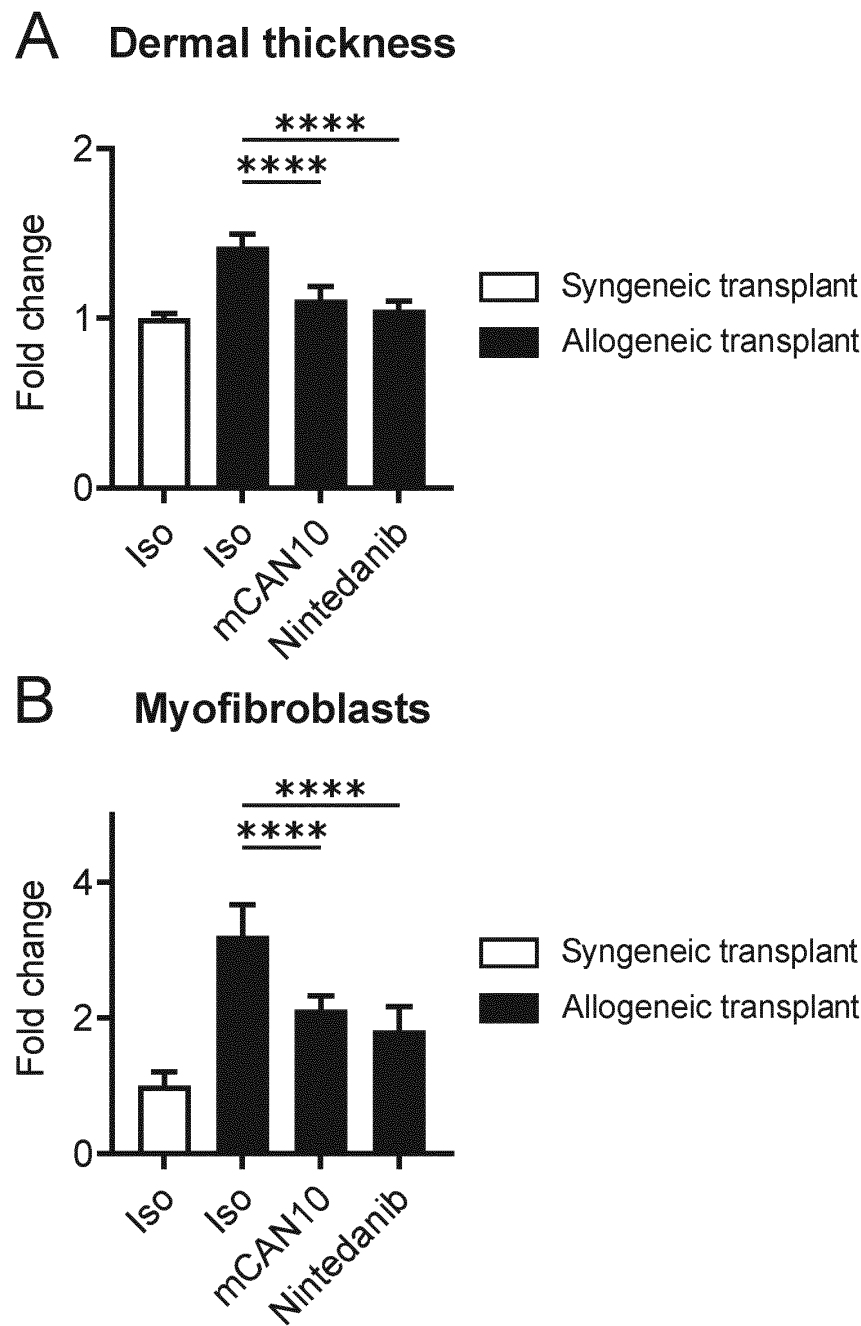

Fig. 7

16 / 54

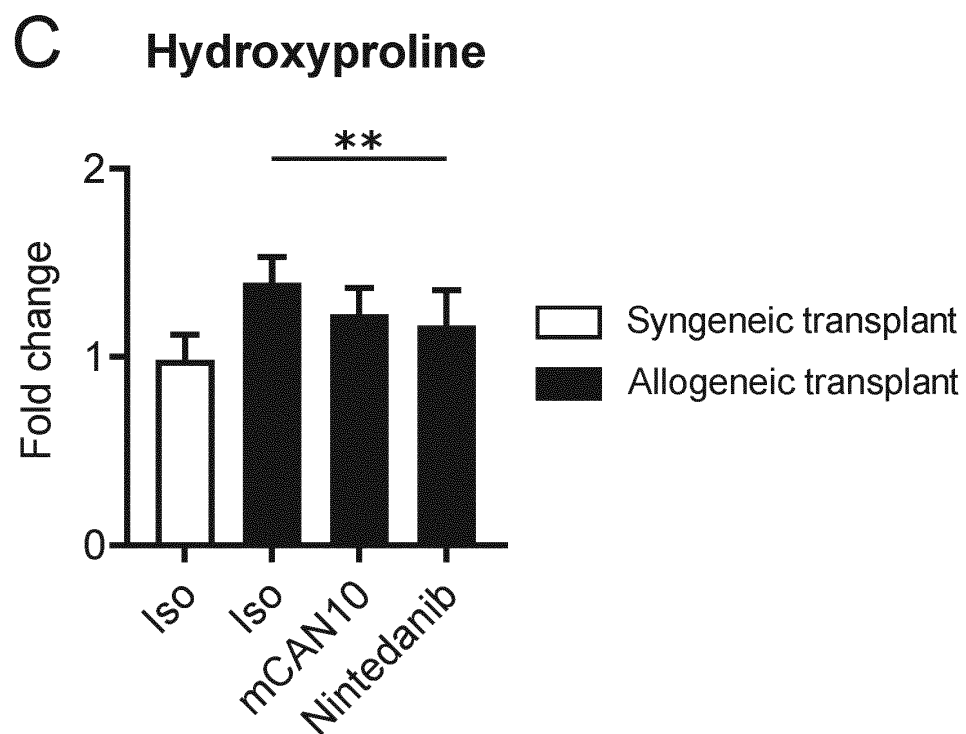

Fig. 7 cont.

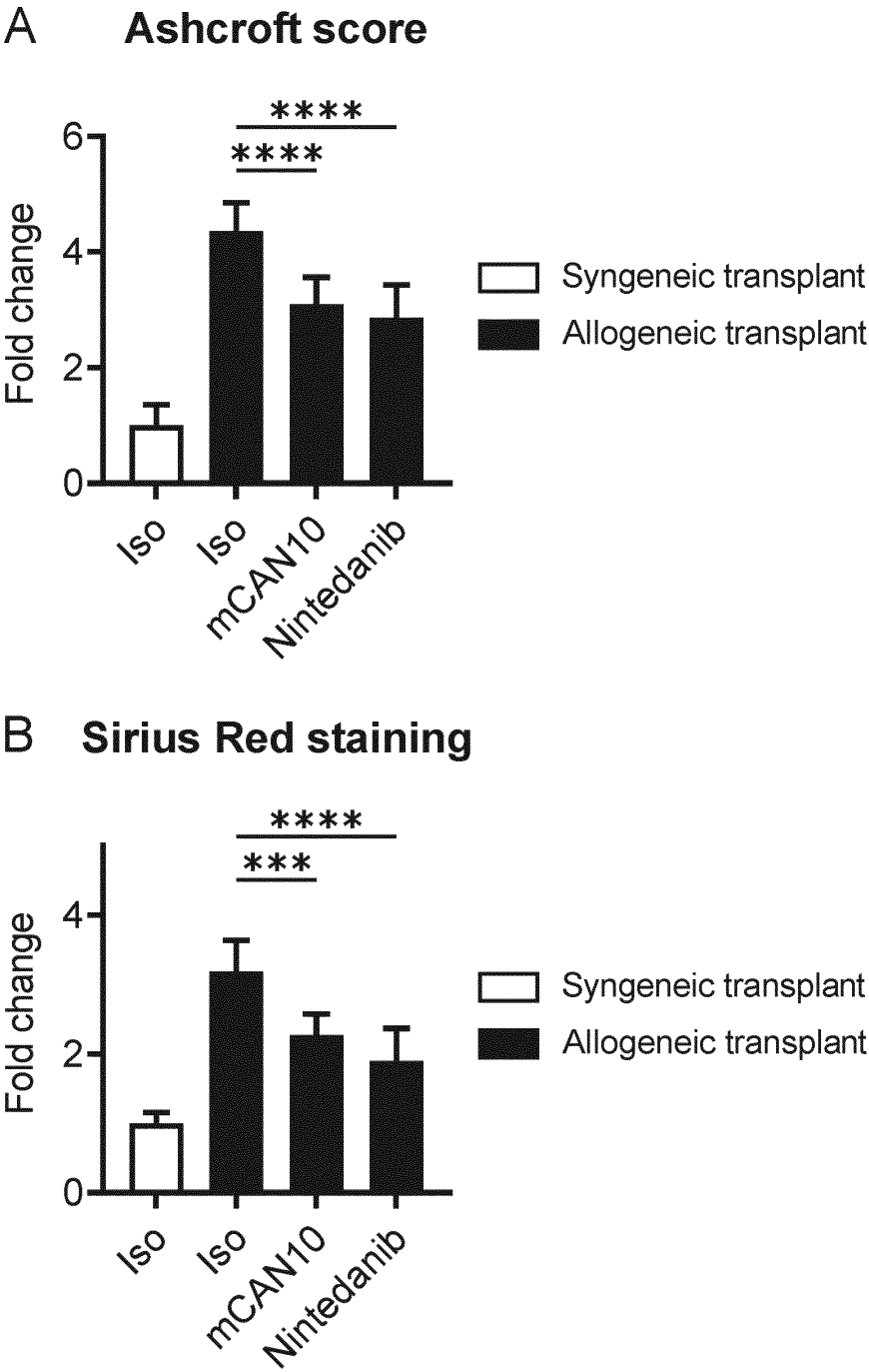

Fig. 8

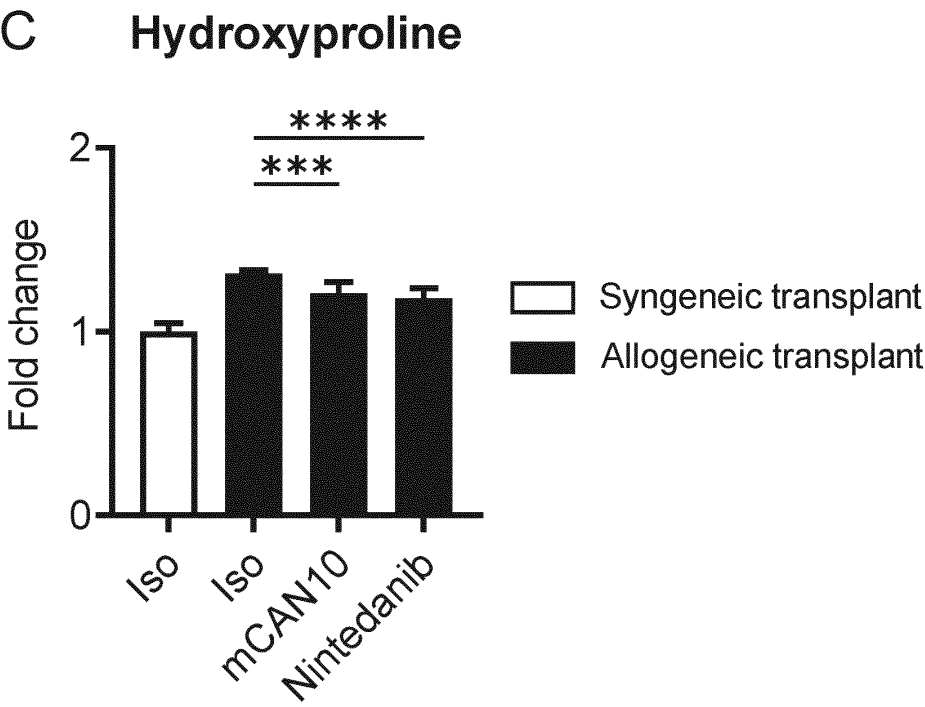

Fig. 8 cont.

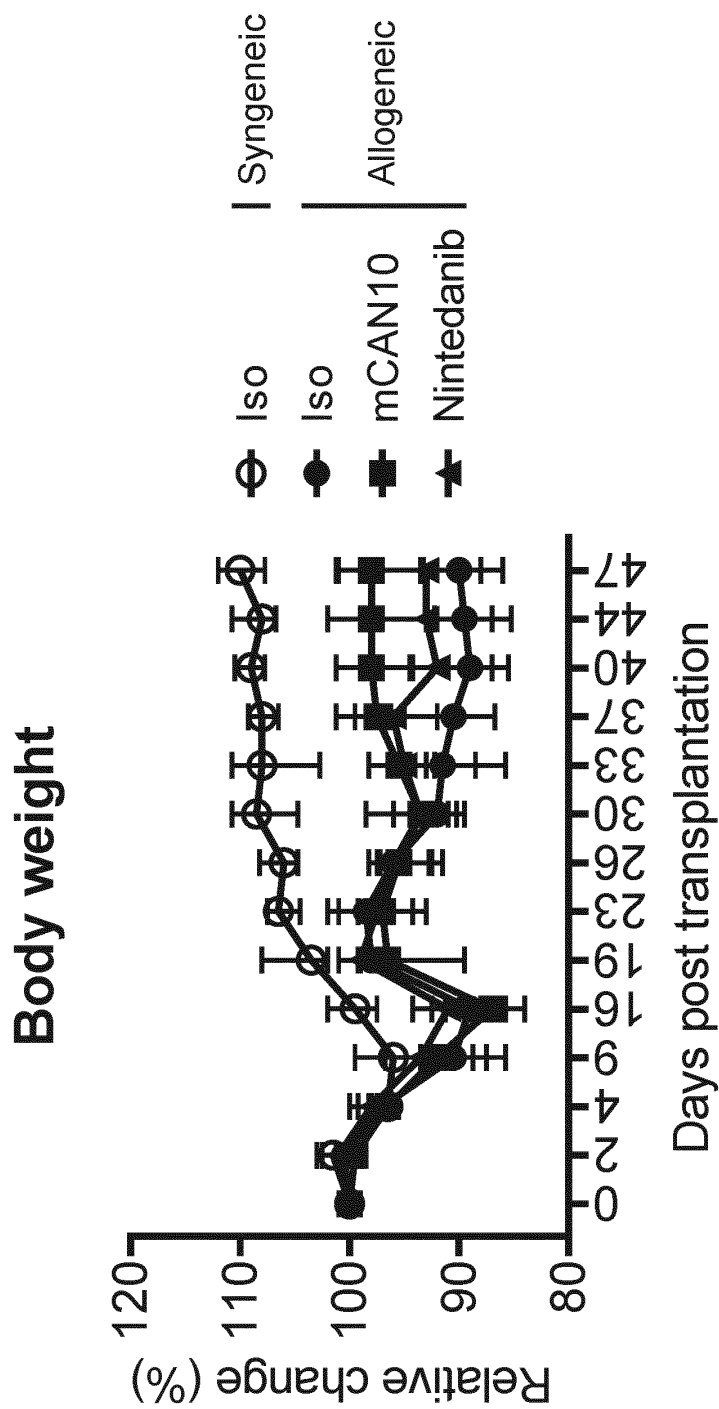

Fig. 9

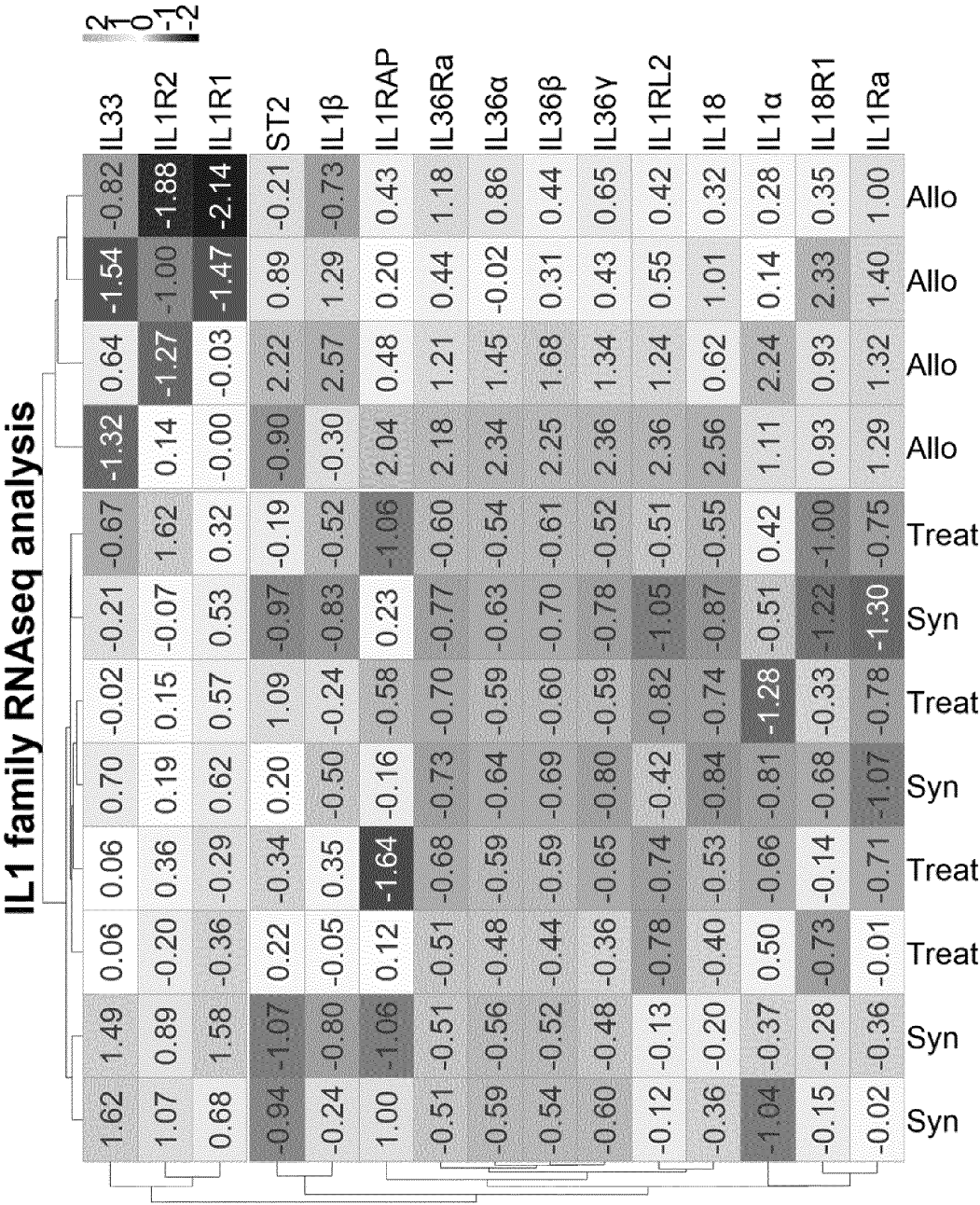

Fig. 10

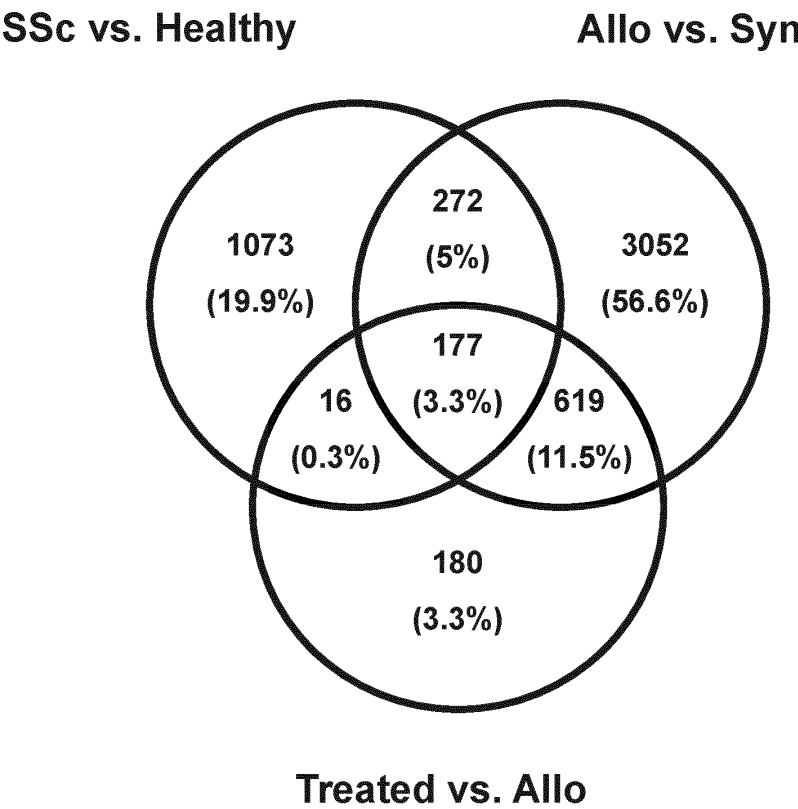

Fig. 11

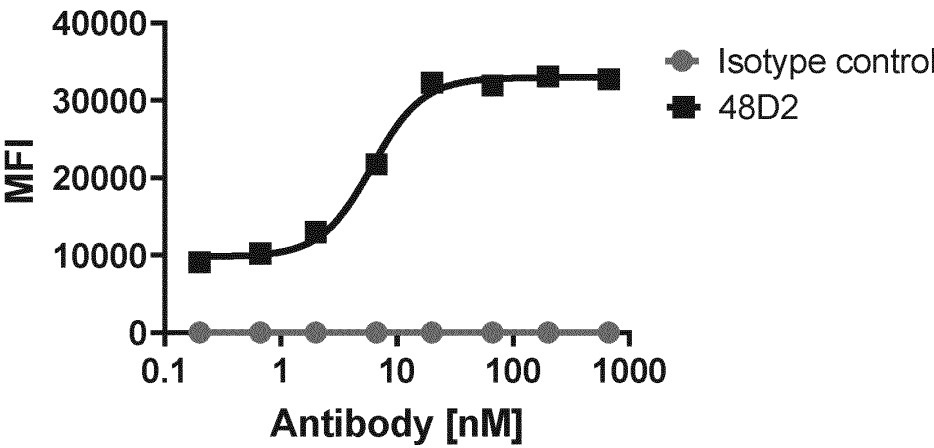

Fig. 12

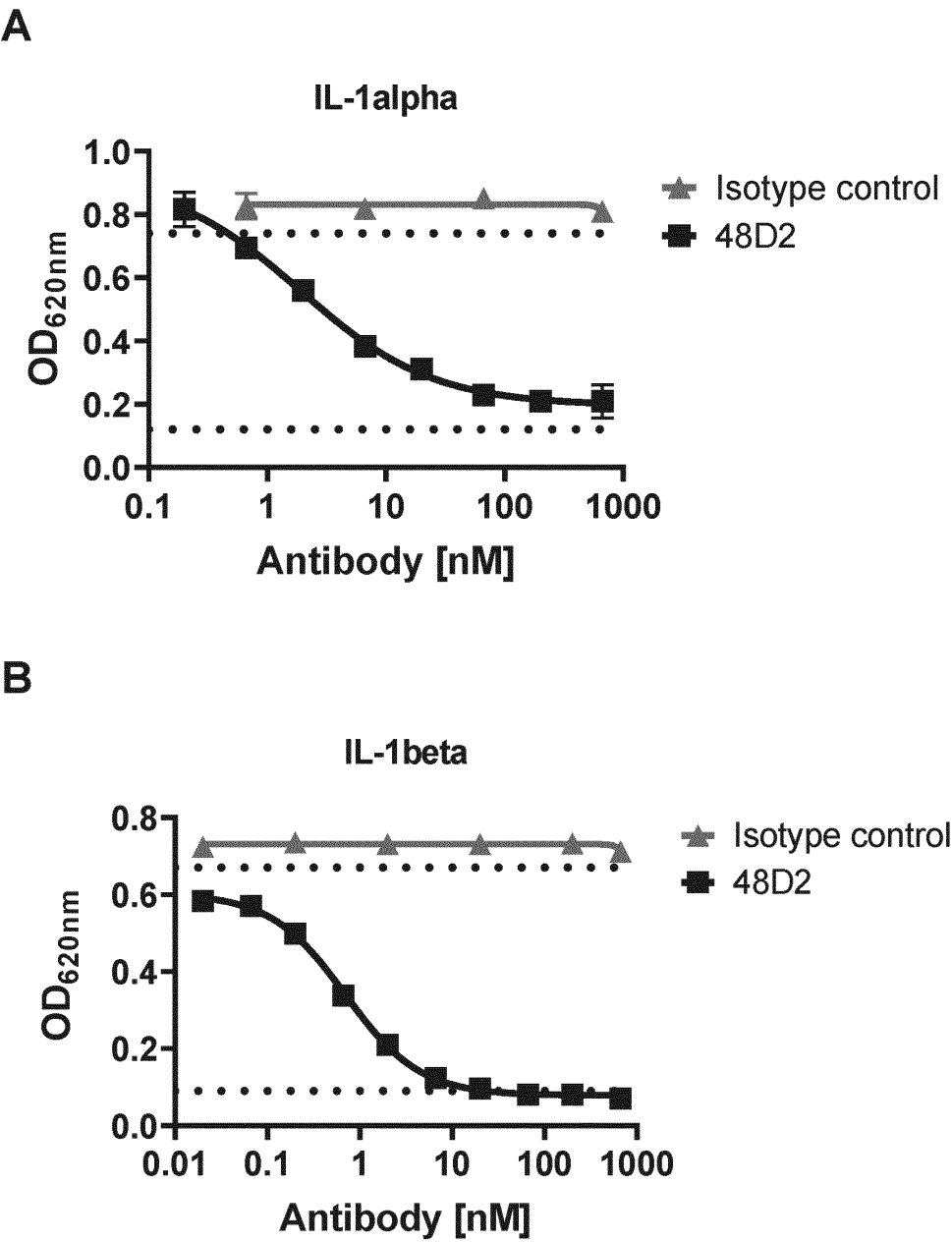

Fig. 13

C



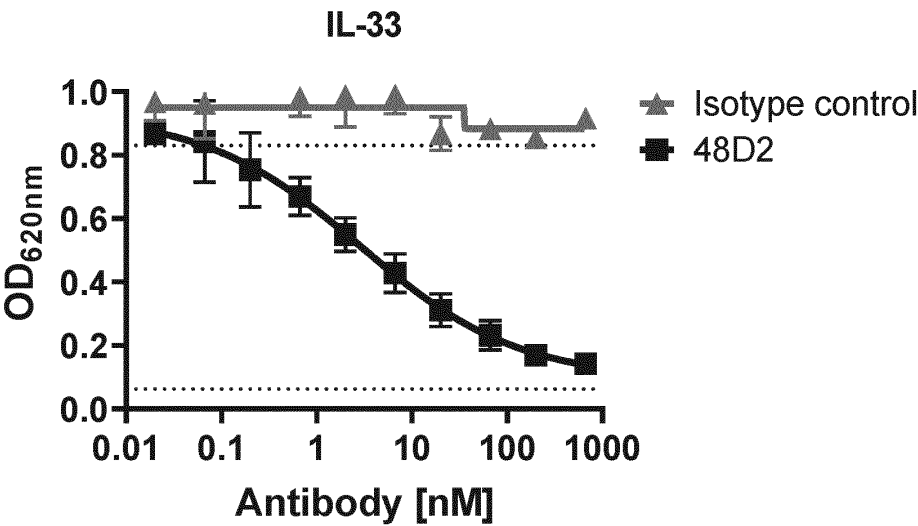

D

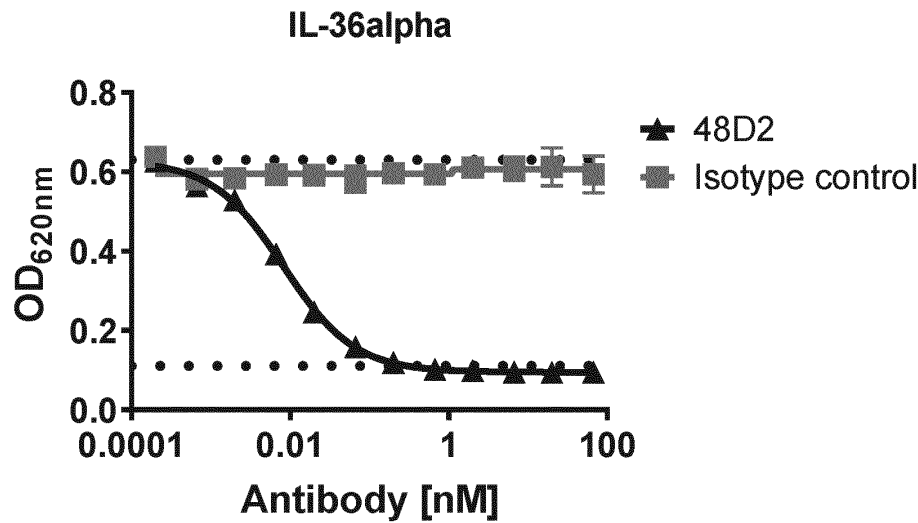

Fig. 13 cont.

E



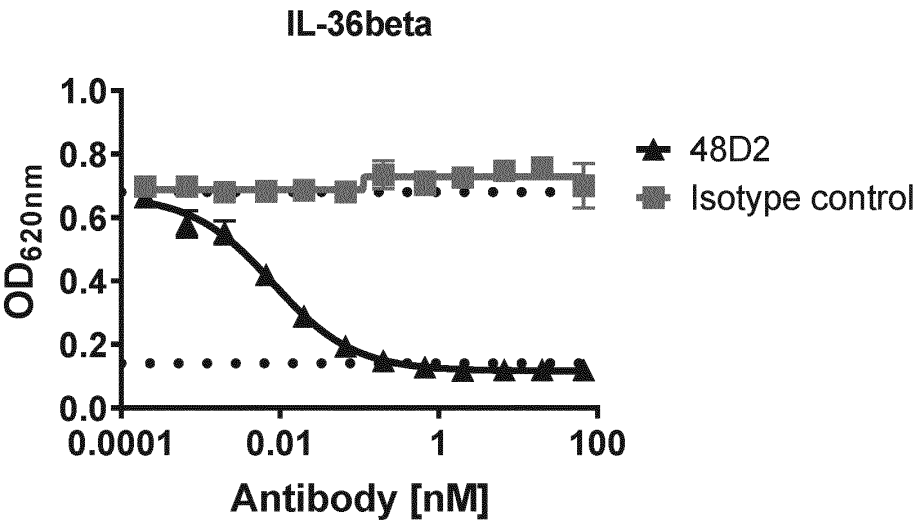

F

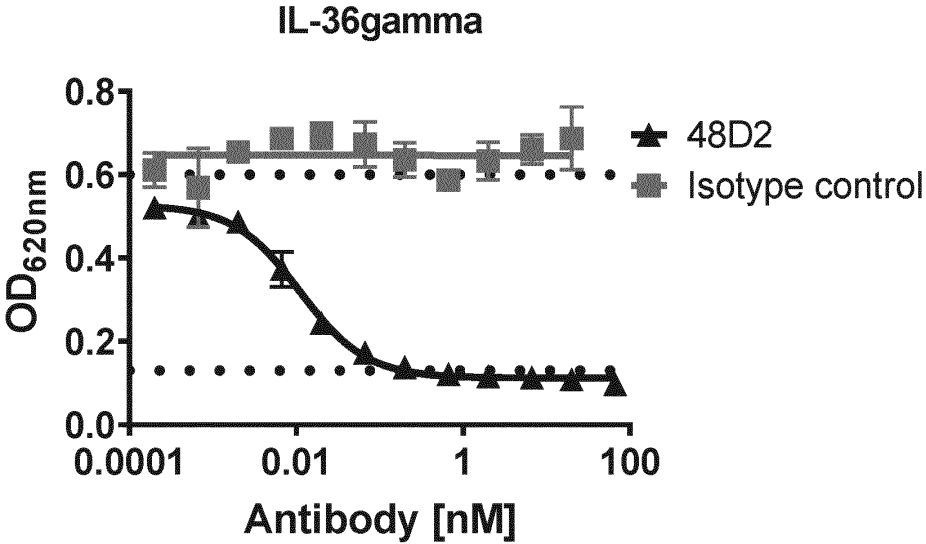

Fig. 13 cont.

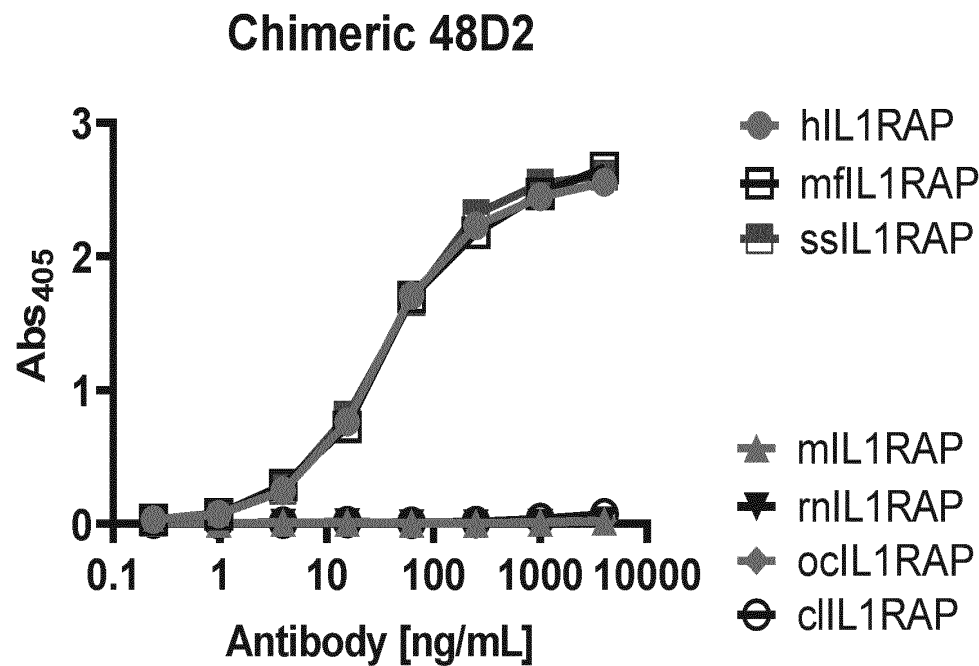

Fig. 14

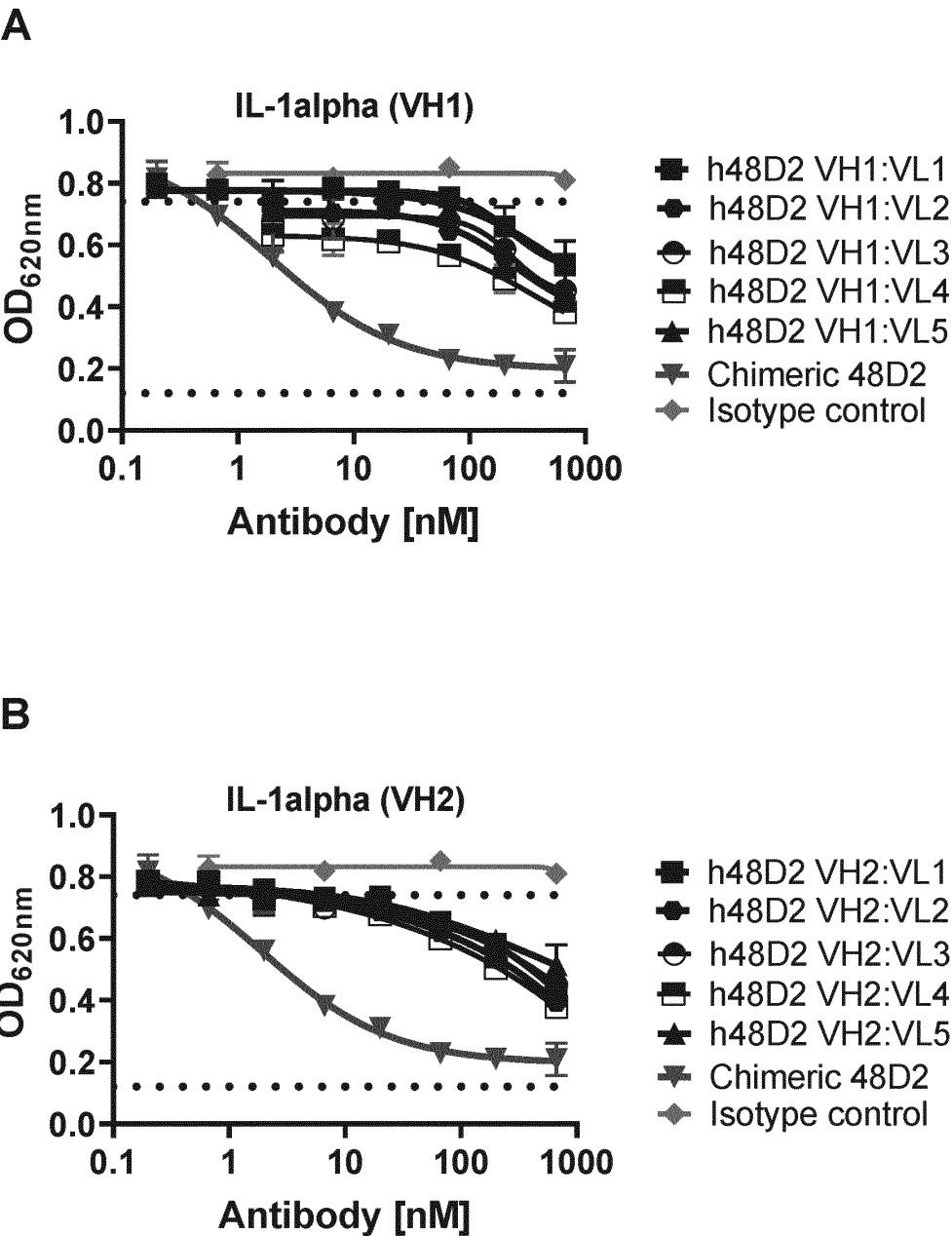

Fig. 15

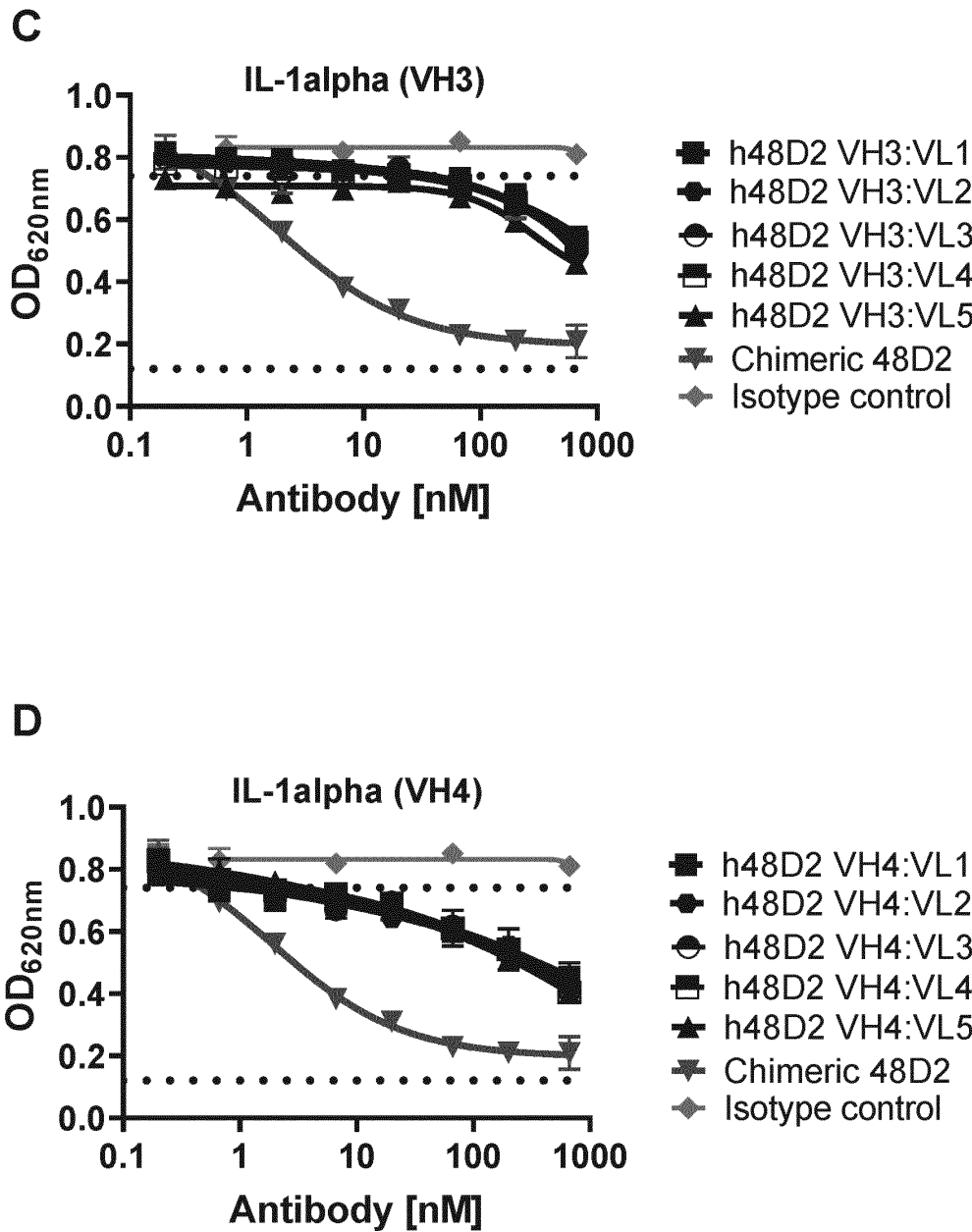

Fig. 15 cont.

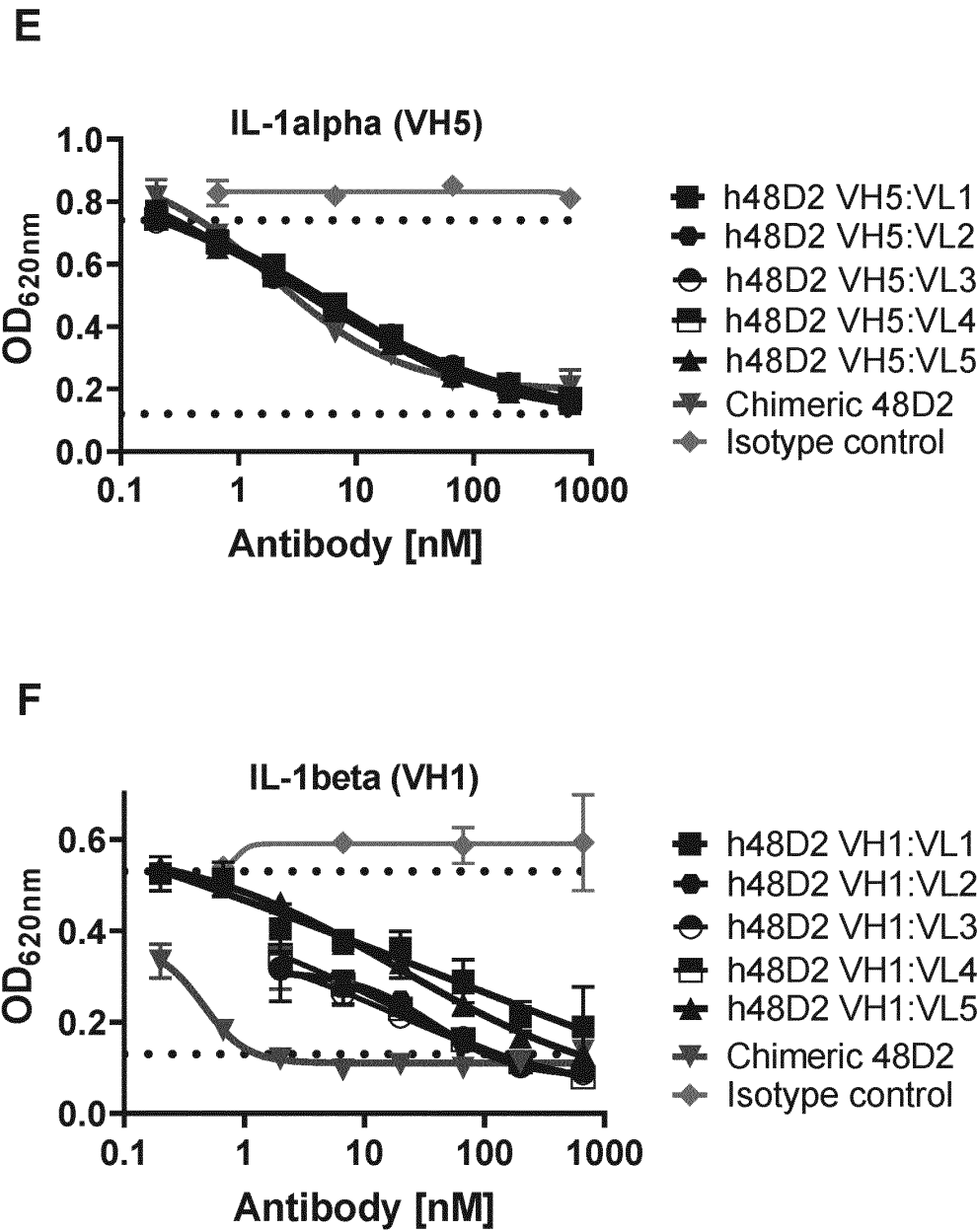

Fig. 15 cont.

G



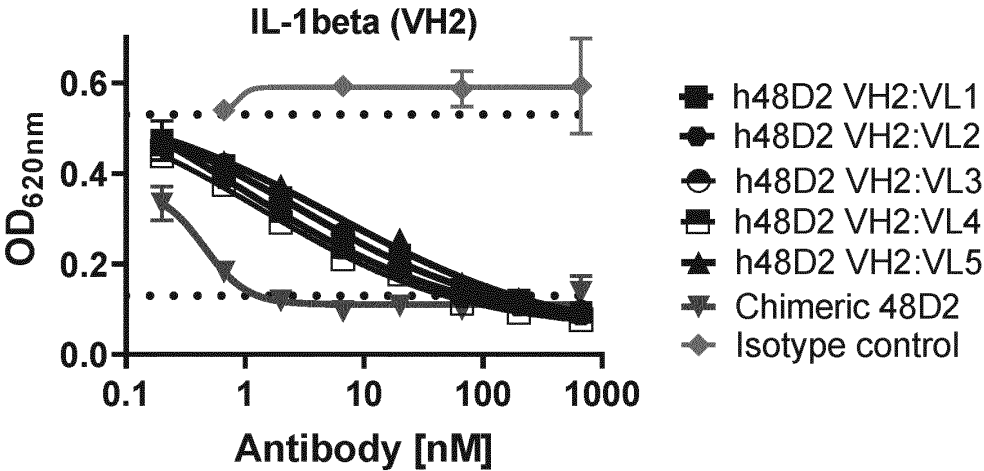

H

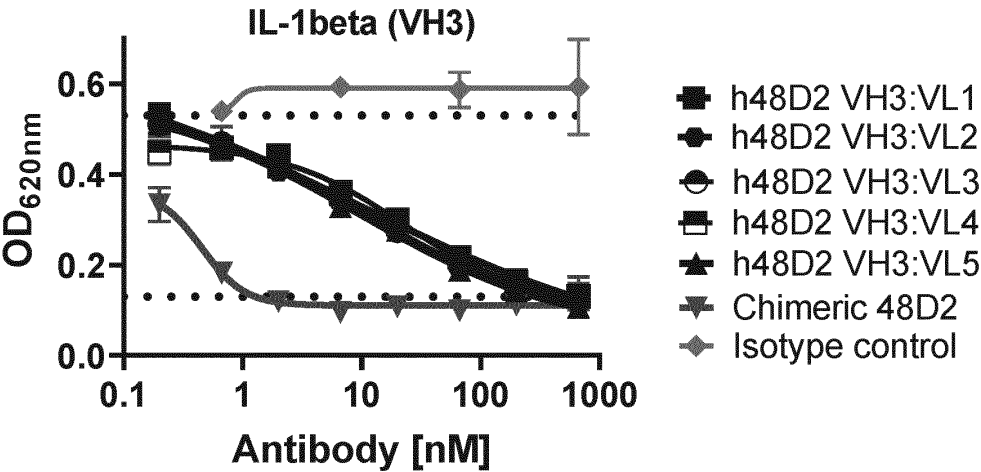

Fig. 15 cont.

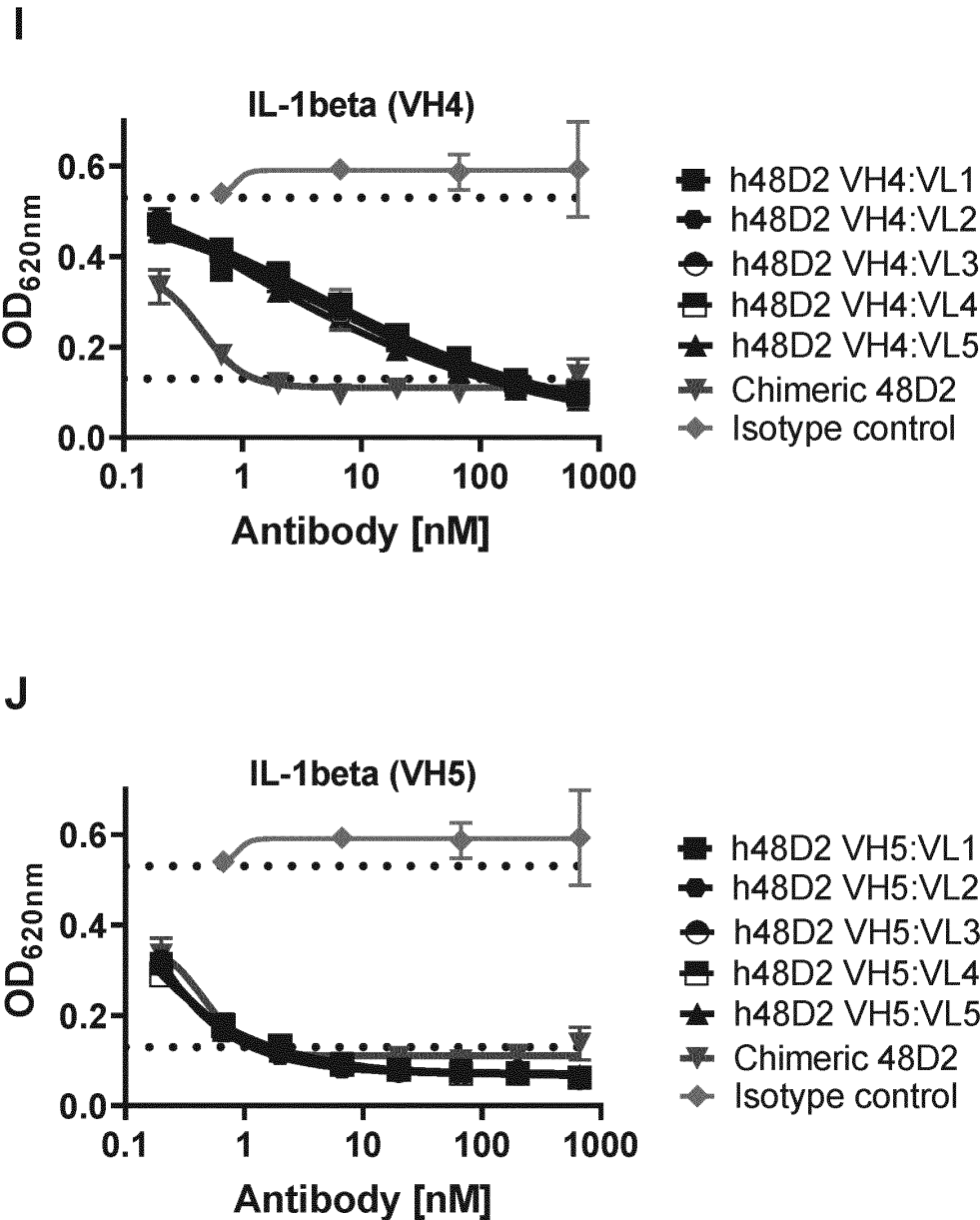

Fig. 15 cont.

K



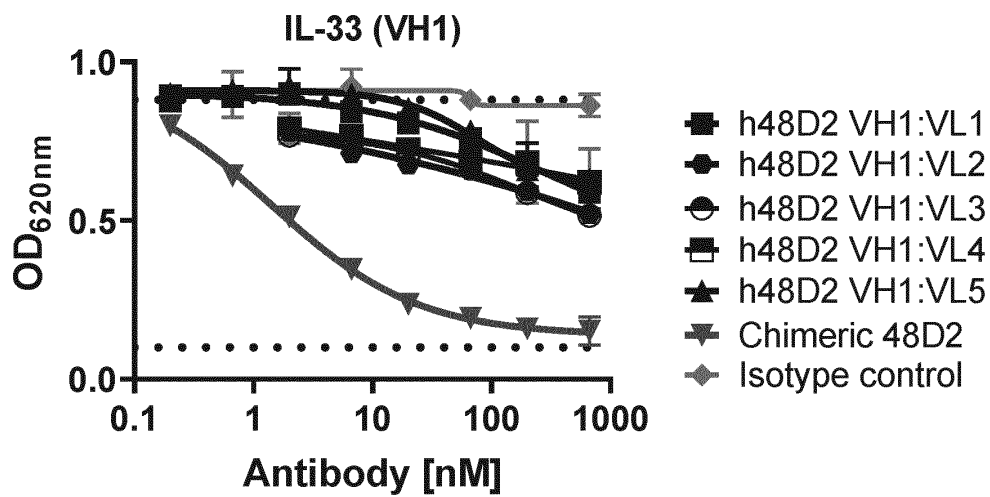

L

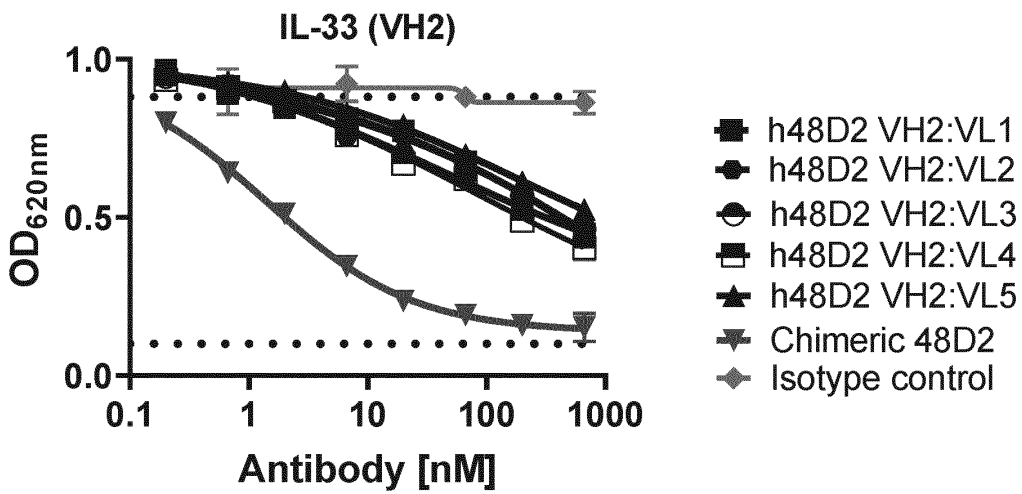

Fig. 15 cont.

M



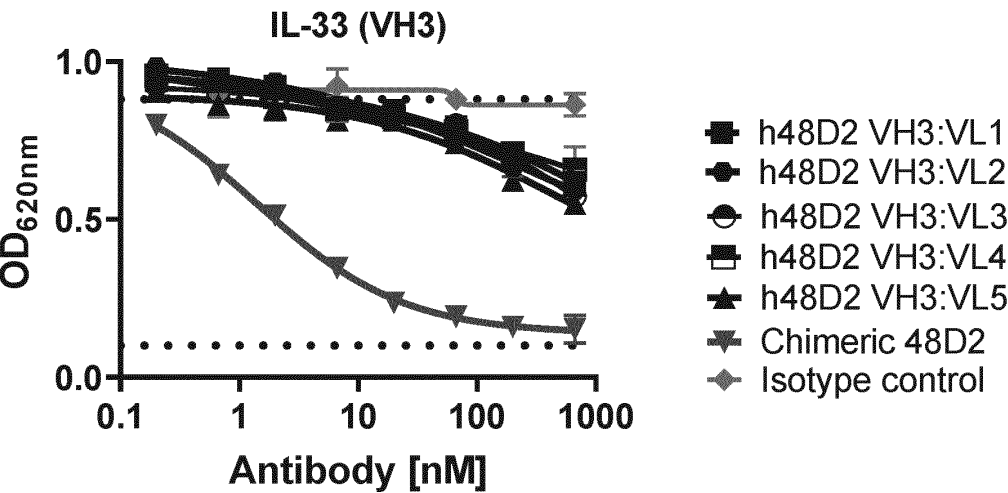

N

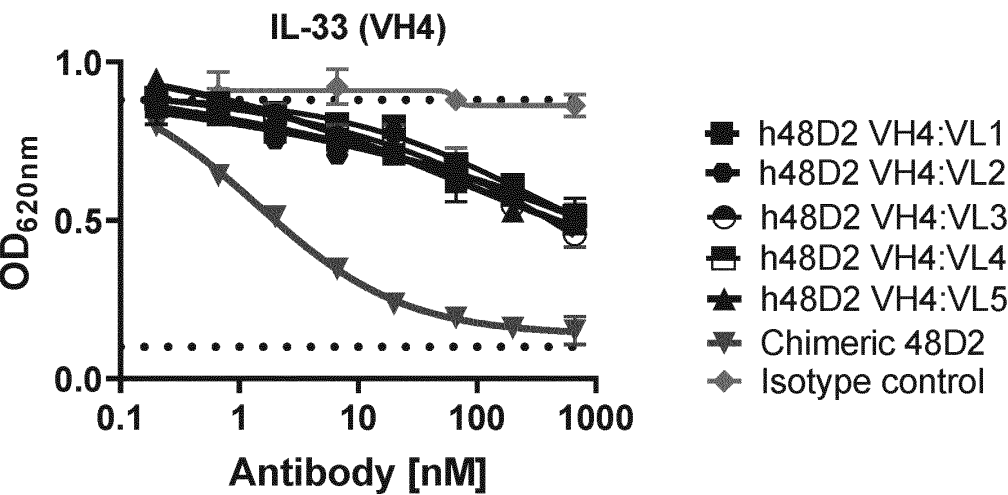

Fig. 15 cont.

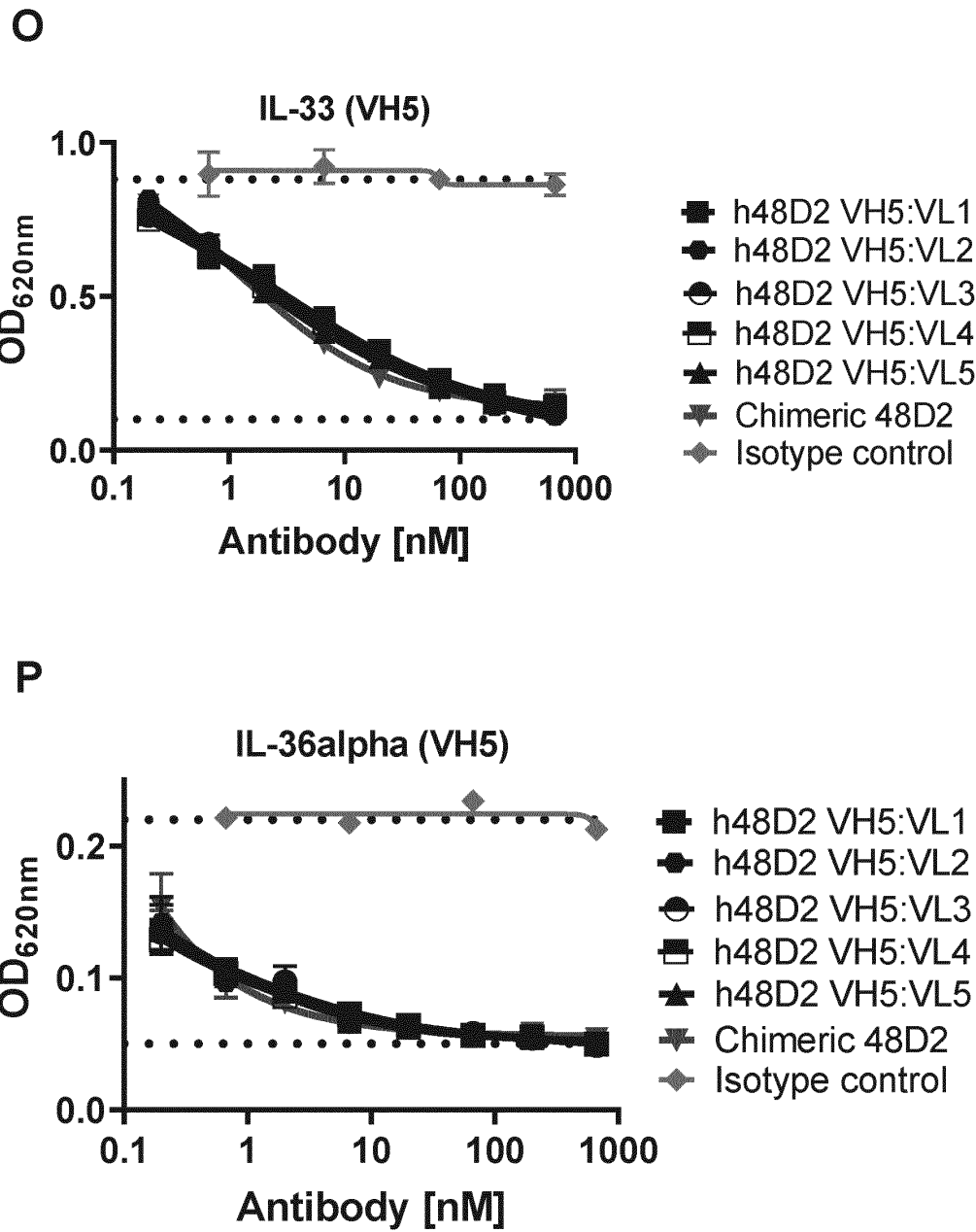

Fig. 15 cont.

Q



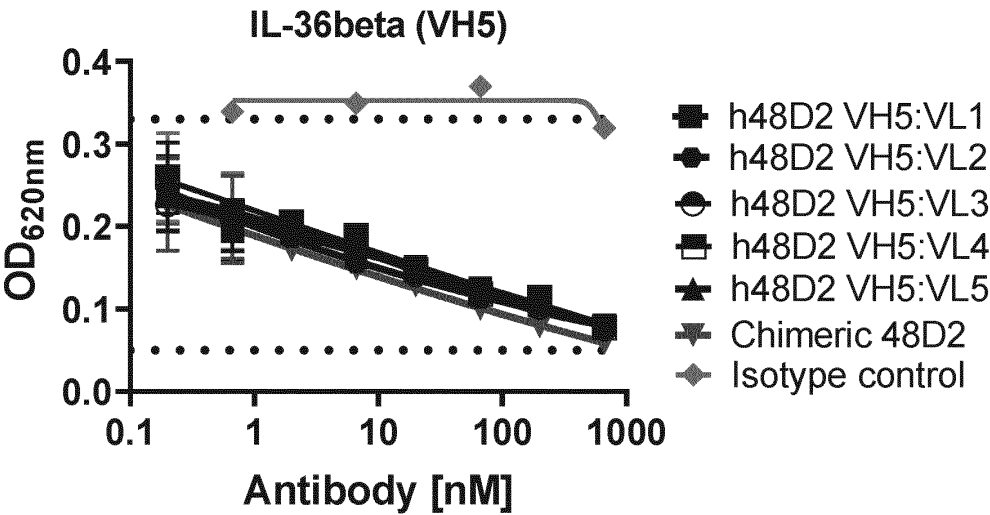

R

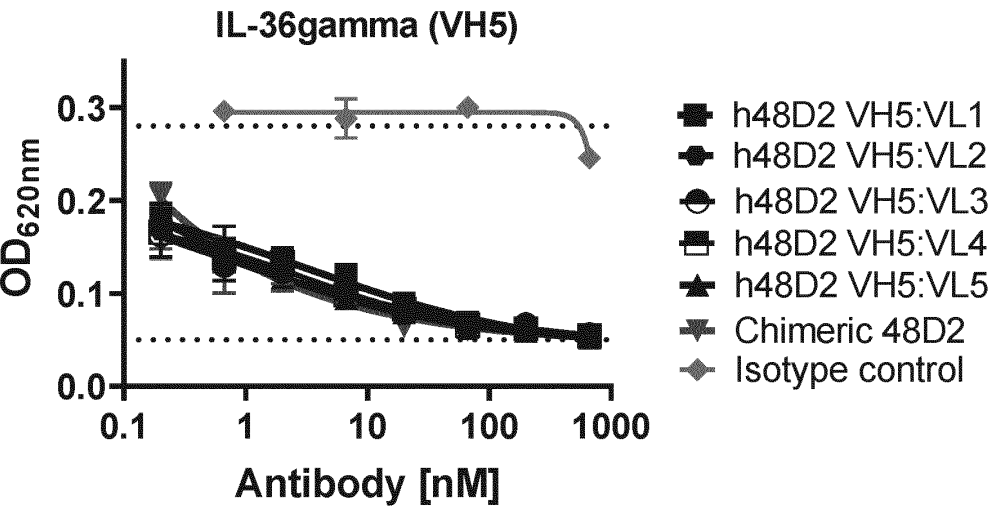

Fig. 15 cont.

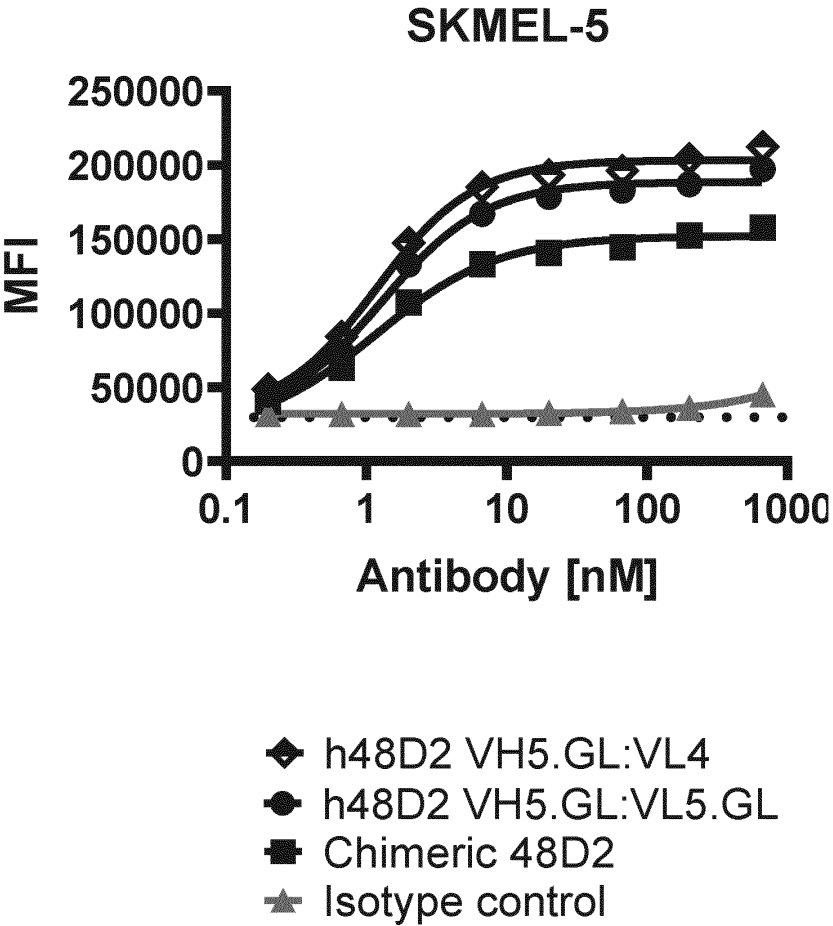

Fig. 16

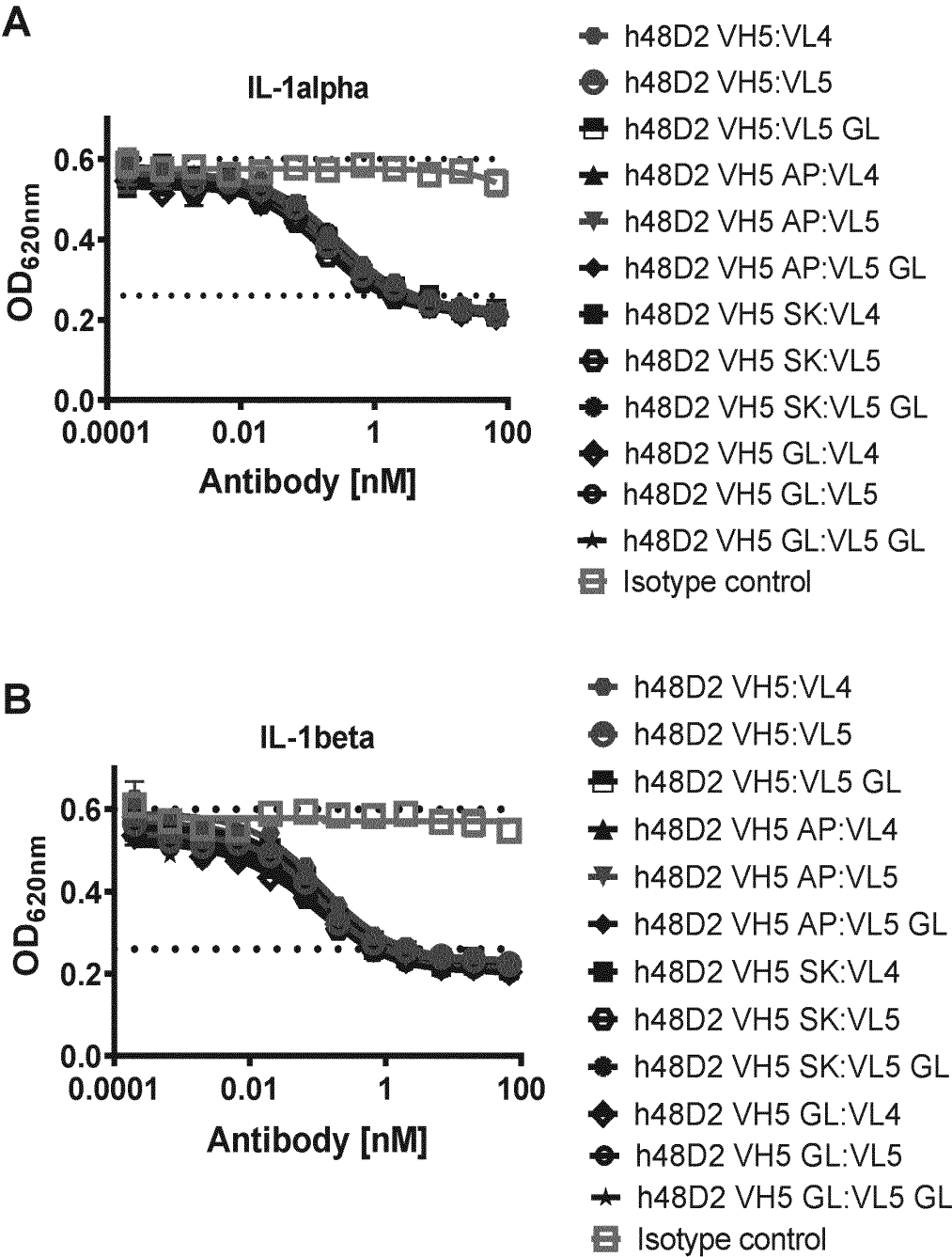

Fig. 17

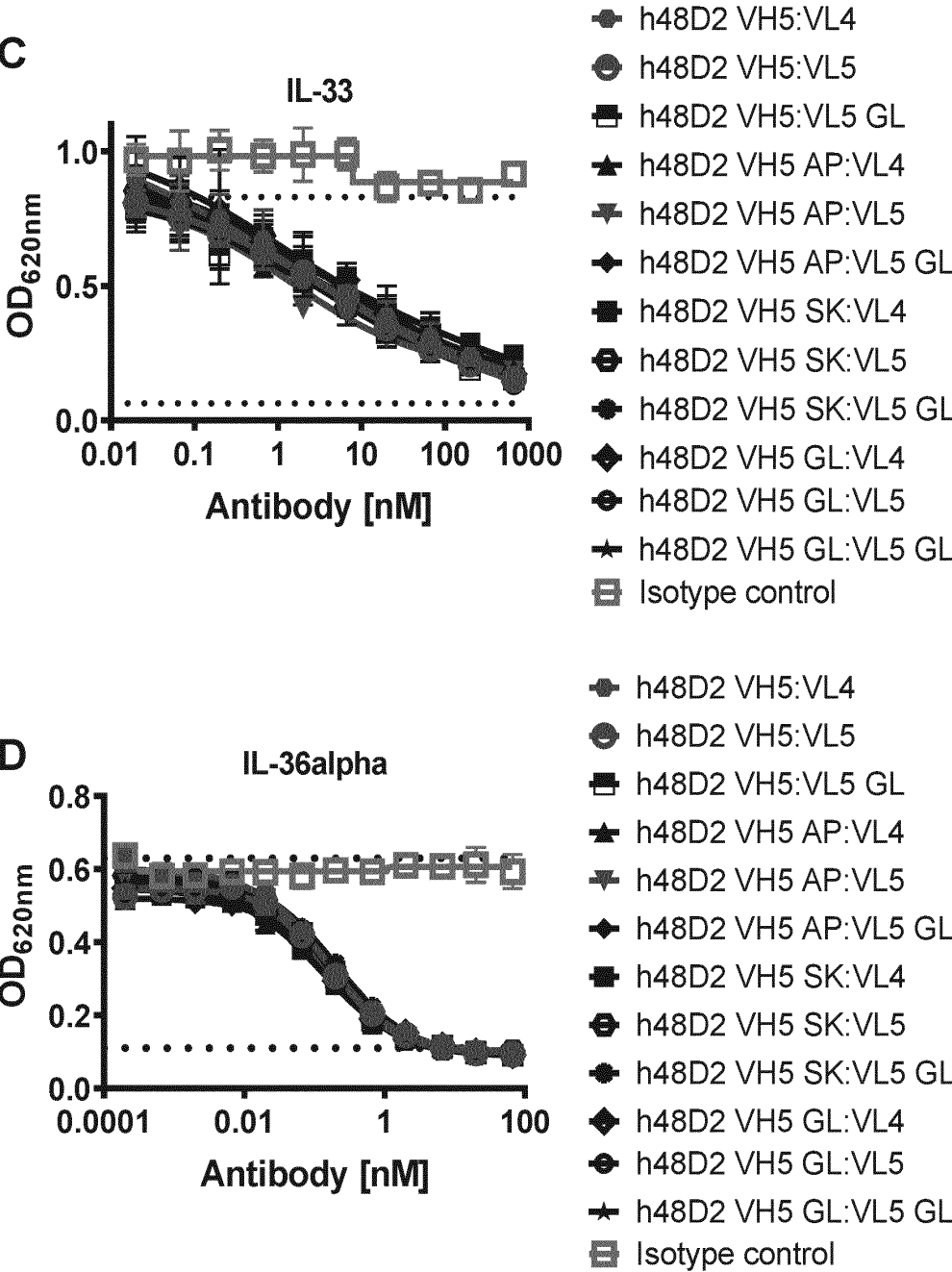

Fig. 17 cont.

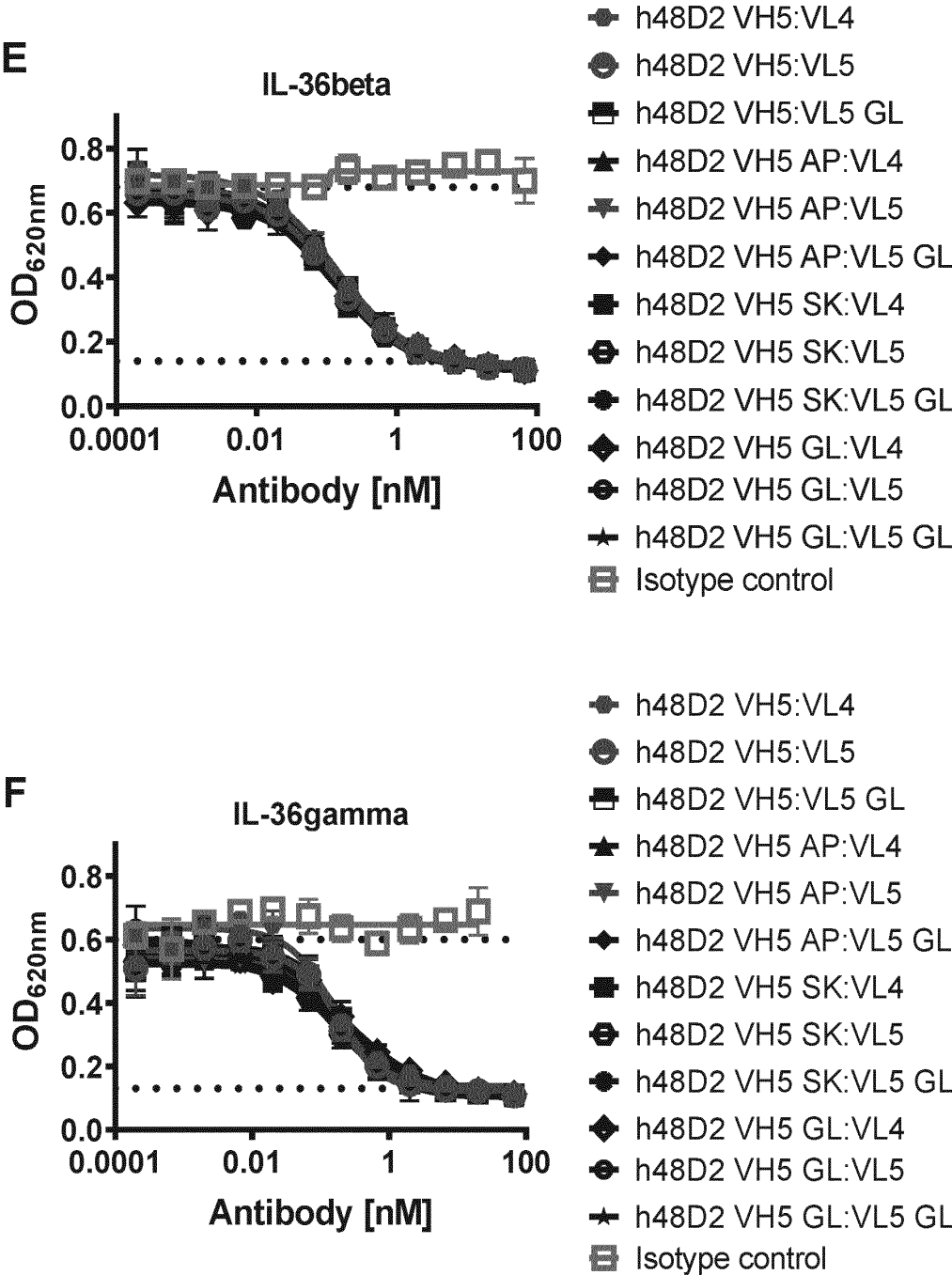

Fig. 17 cont.

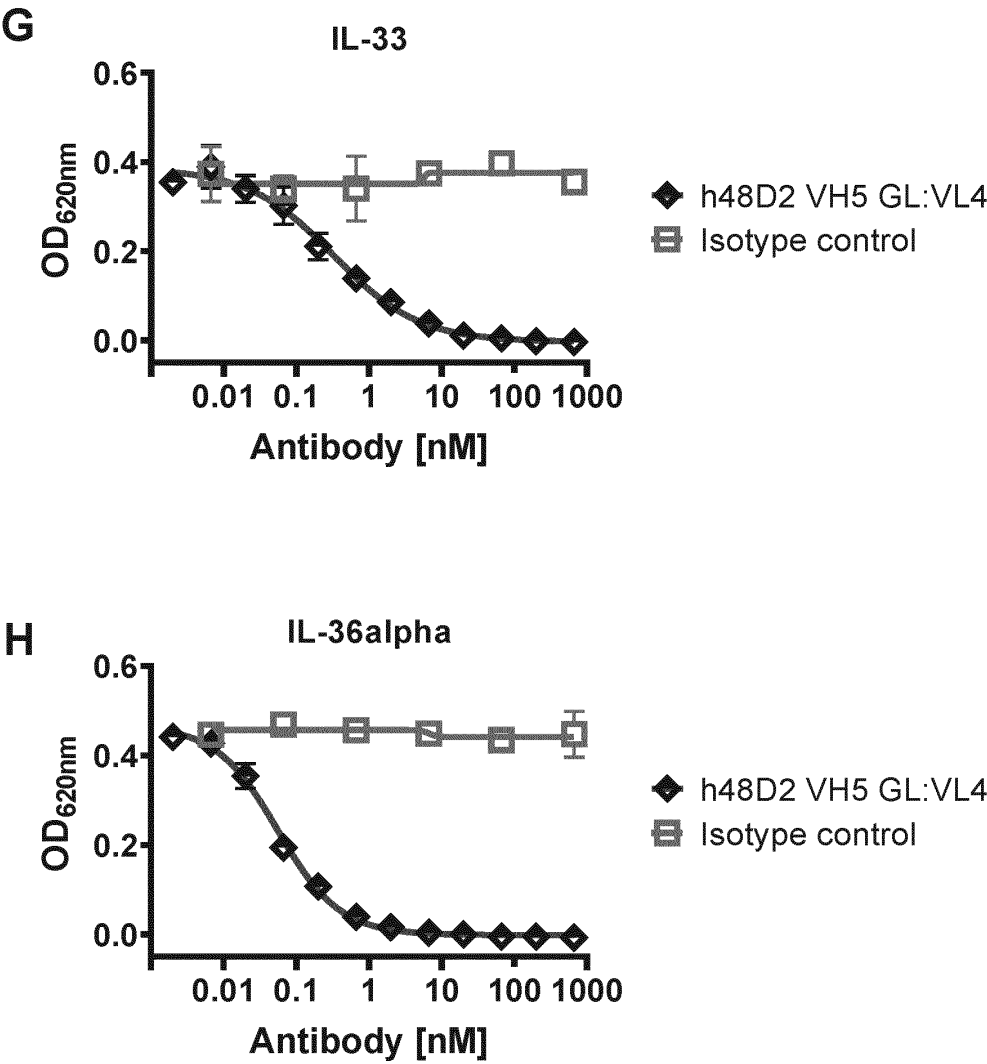

Fig. 17 cont.

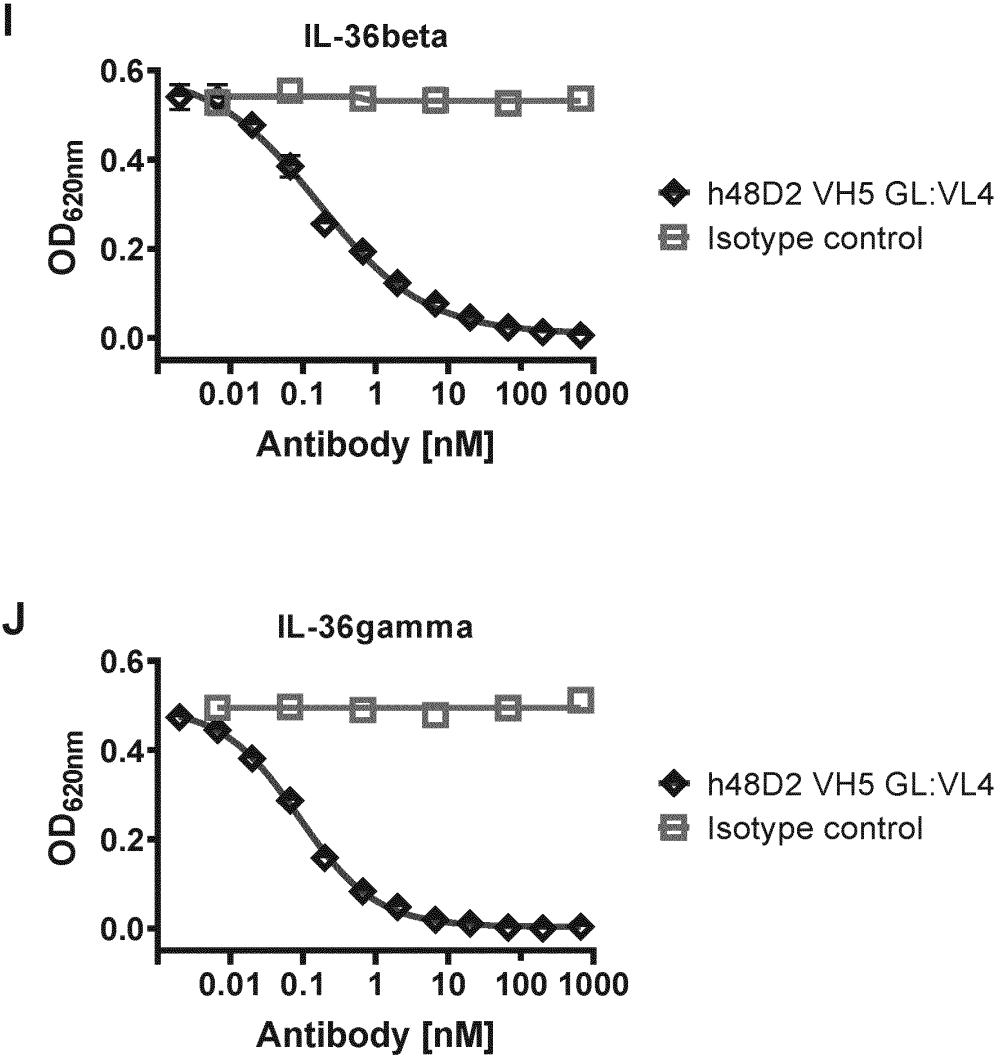

Fig. 17 cont.

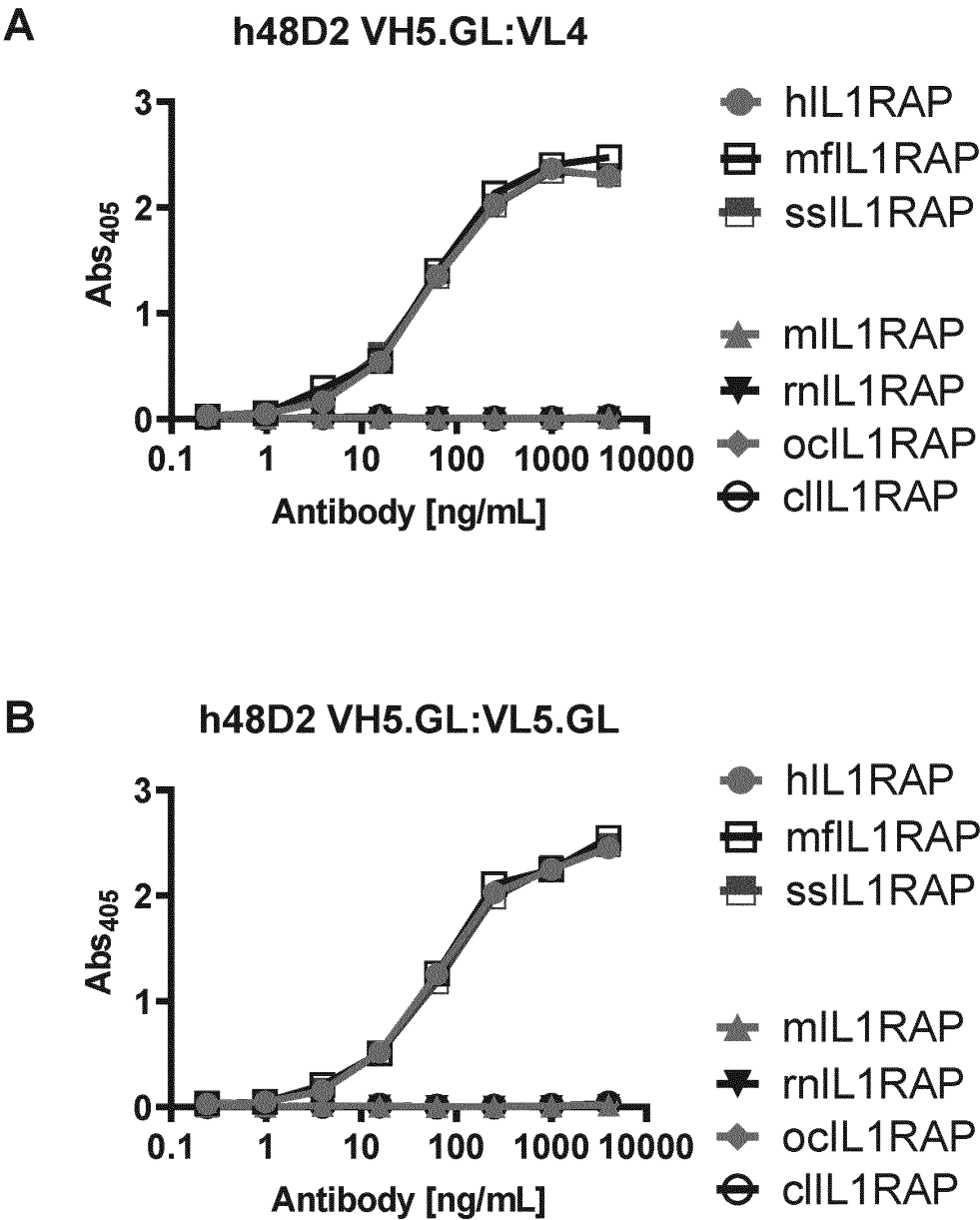

Fig. 18

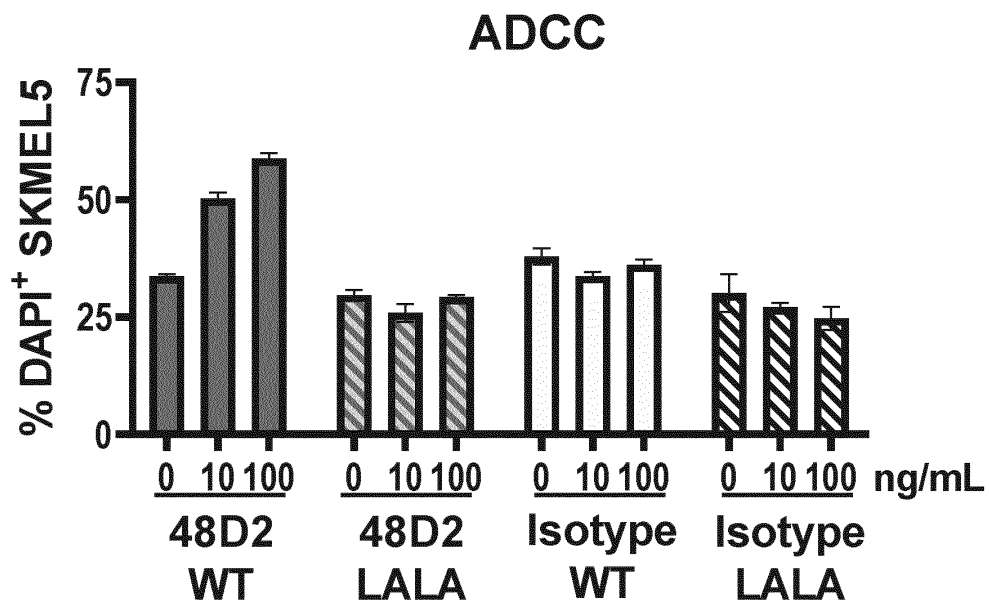

Fig. 19

44 / 54

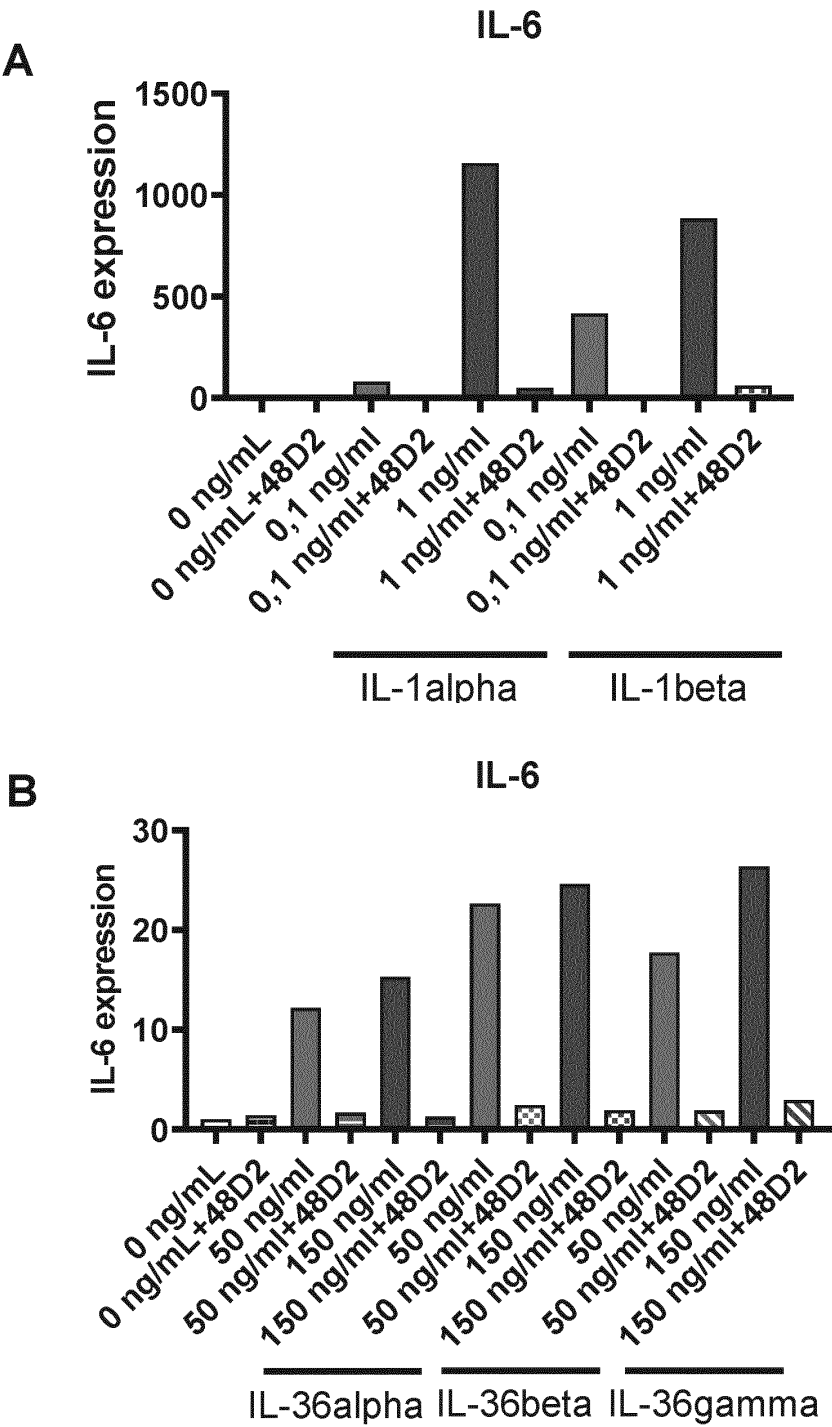

Fig. 20

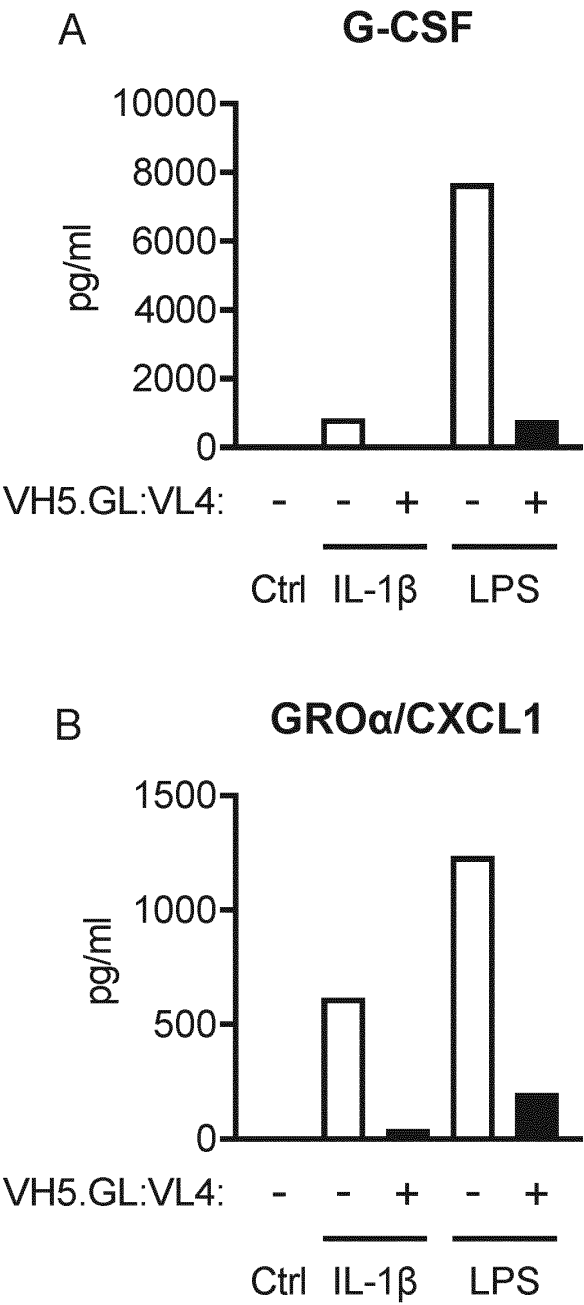

Fig. 21

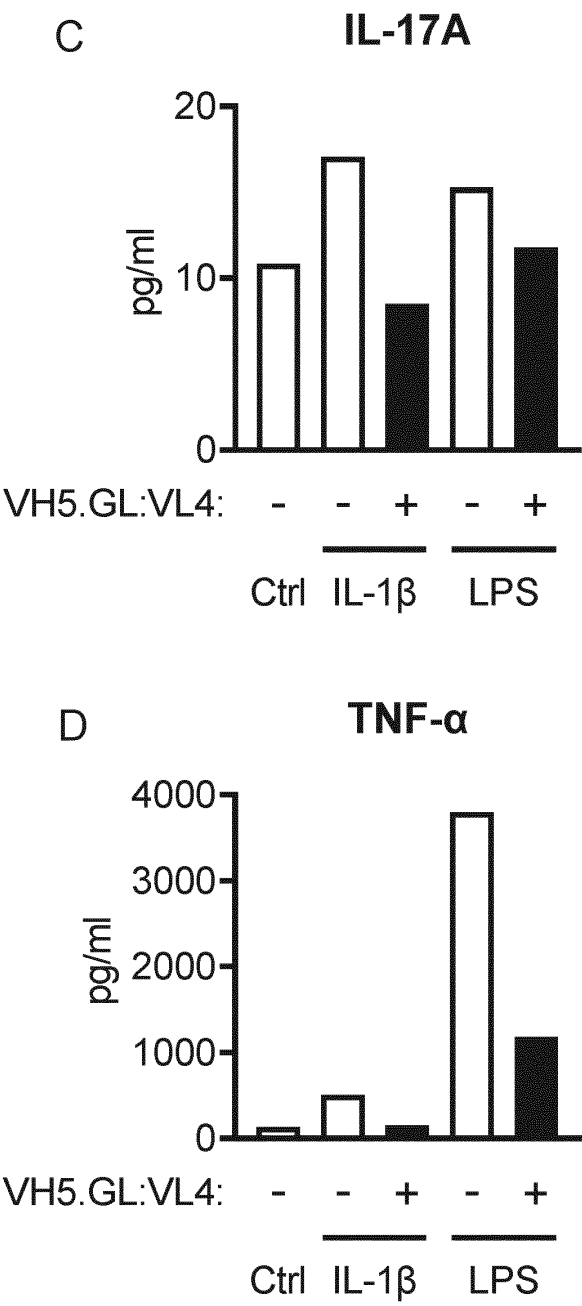

Fig. 21 cont.

47 / 54

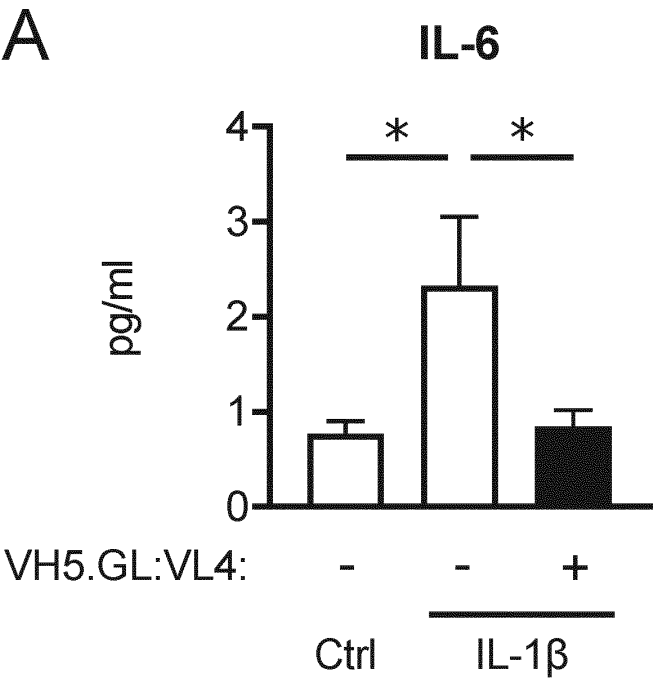

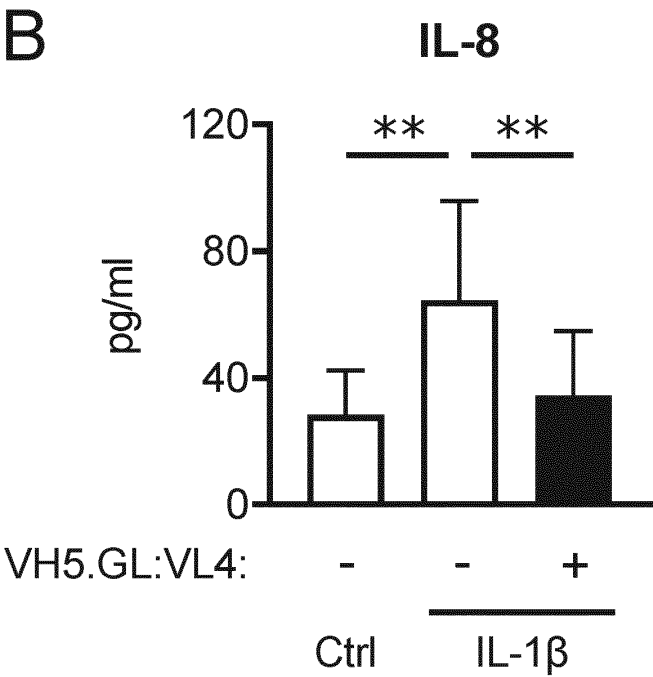

Fig. 22 cont.

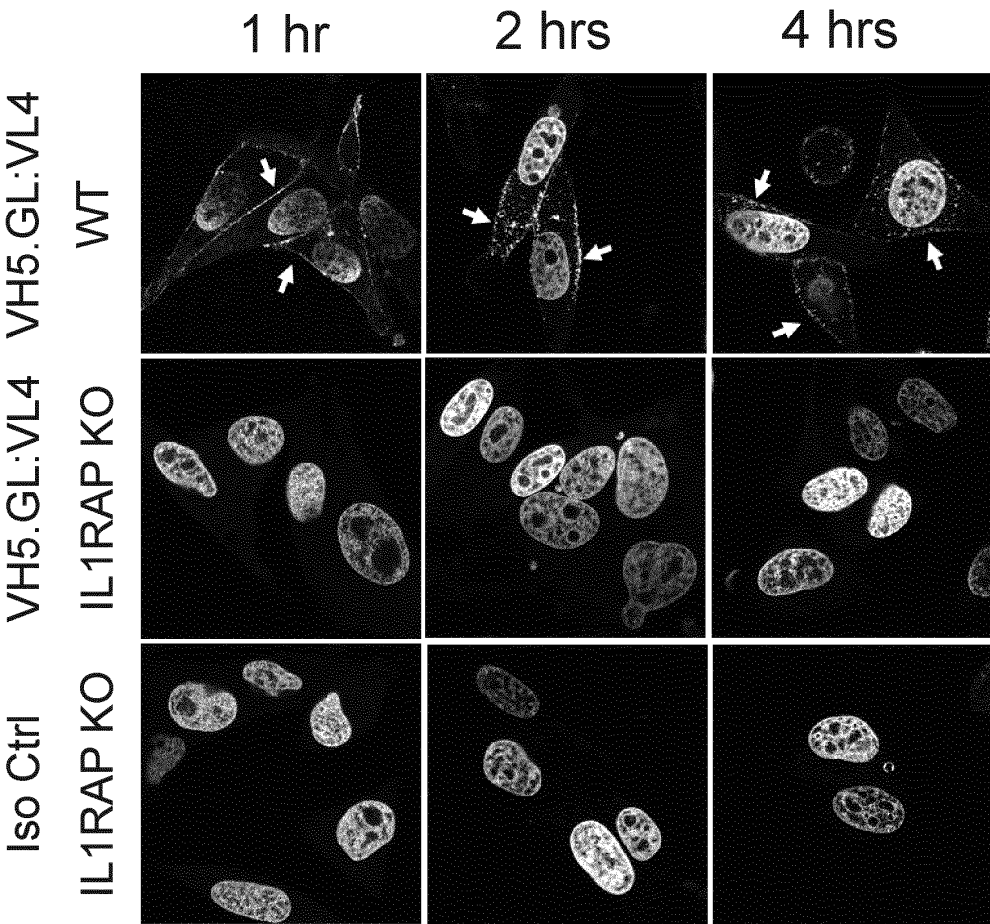

Fig. 23

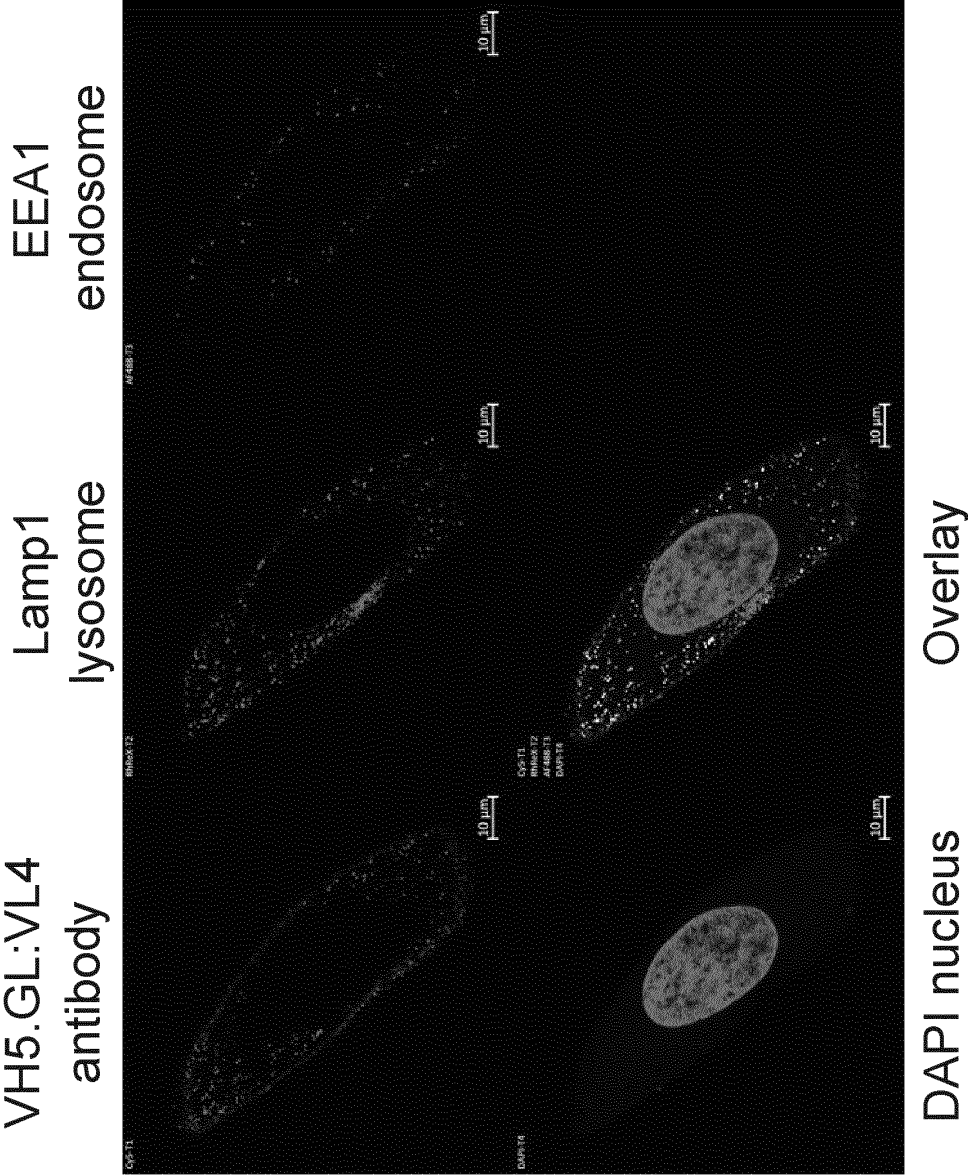

Fig. 24

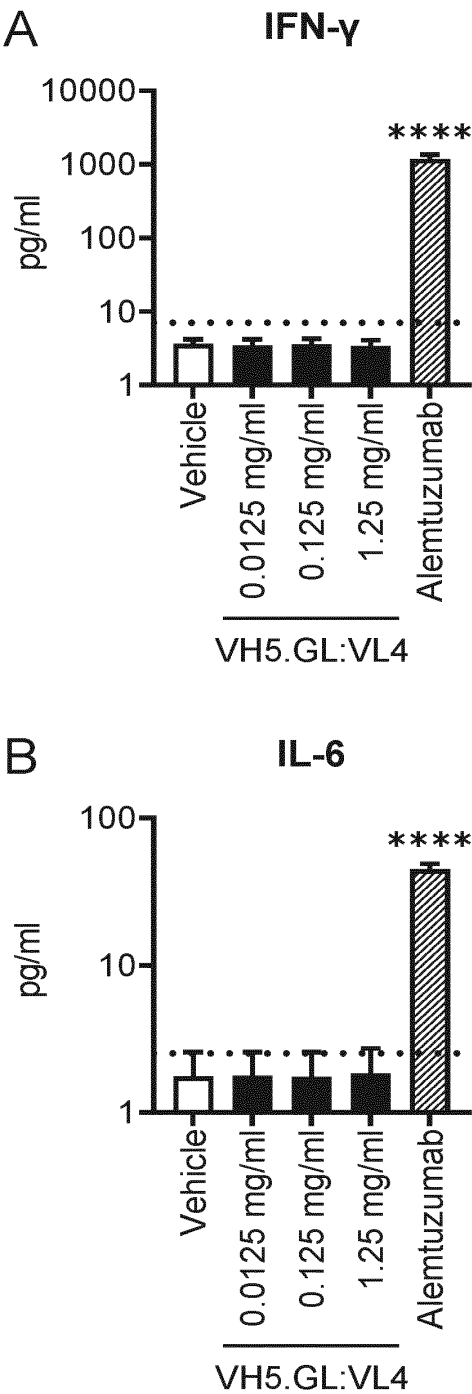

Fig. 25

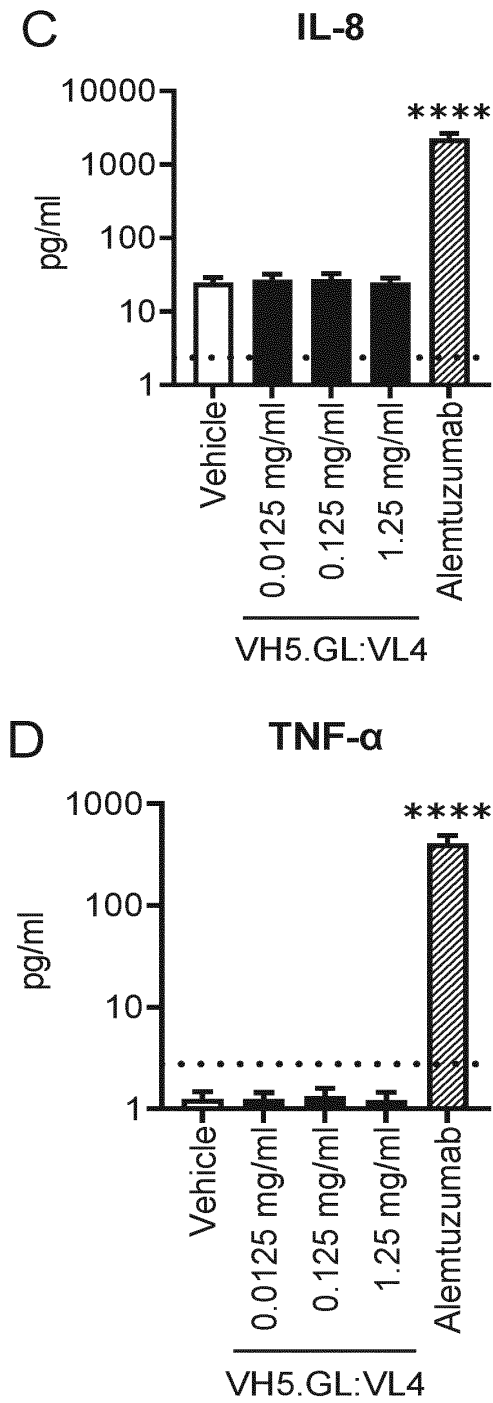

Fig. 25 cont.

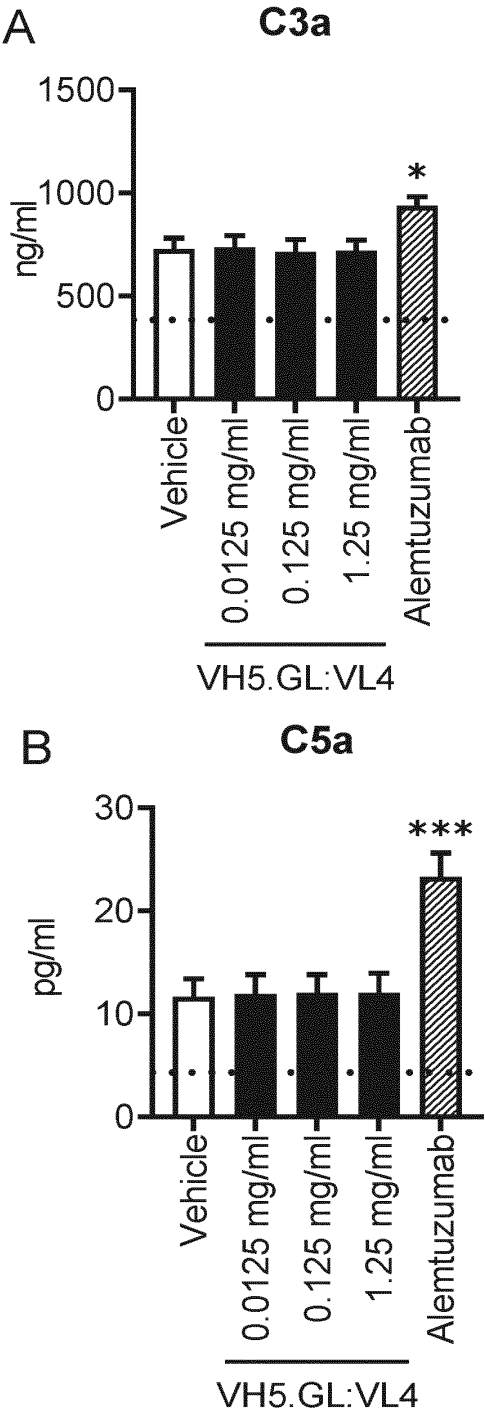

Fig. 26

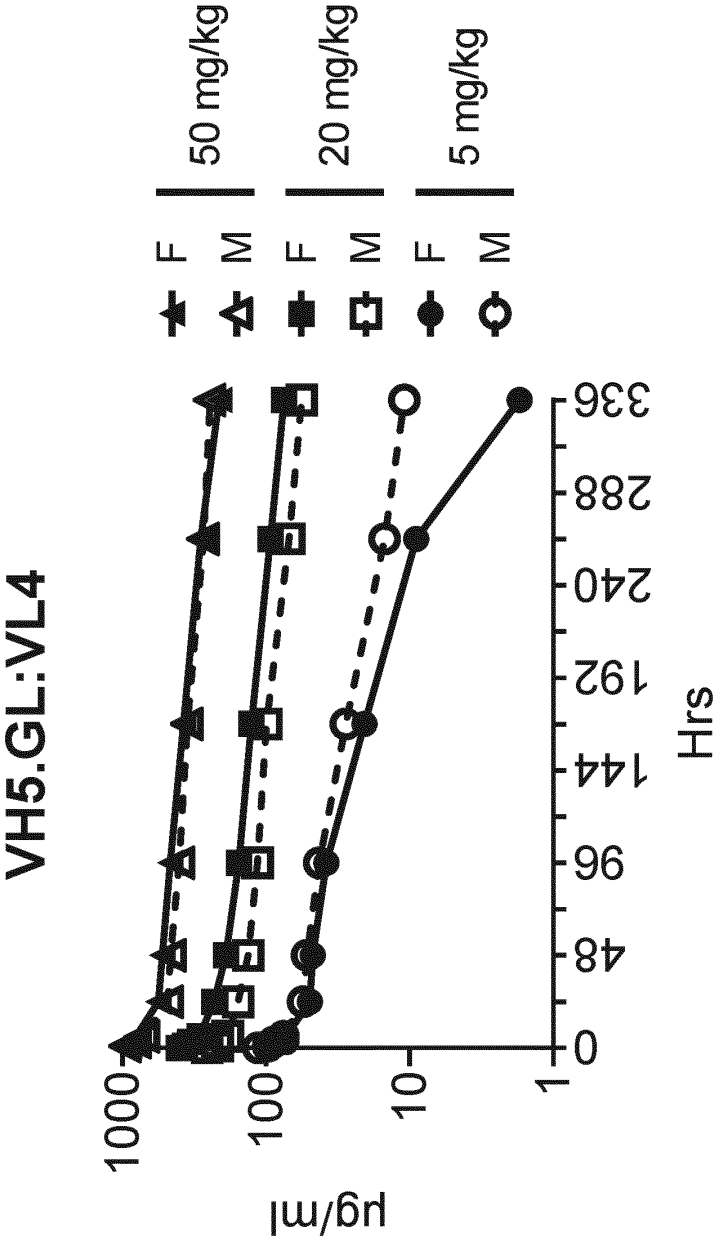

Fig. 27

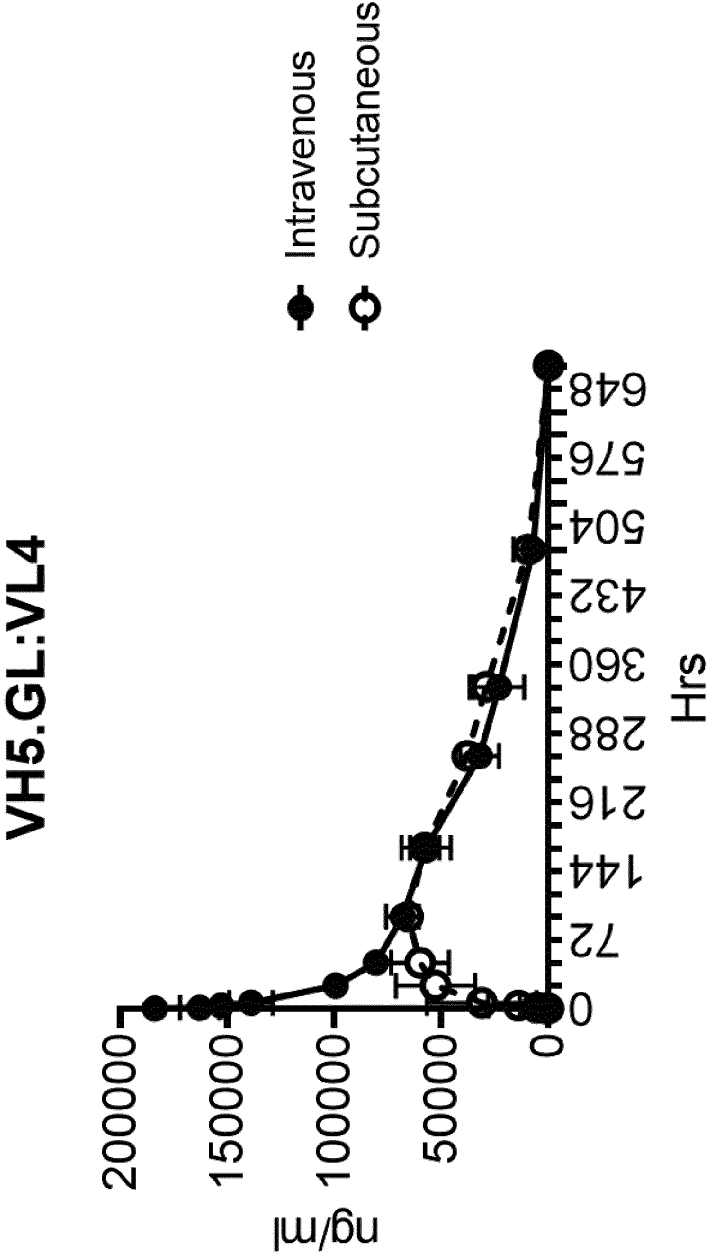

Fig. 28