

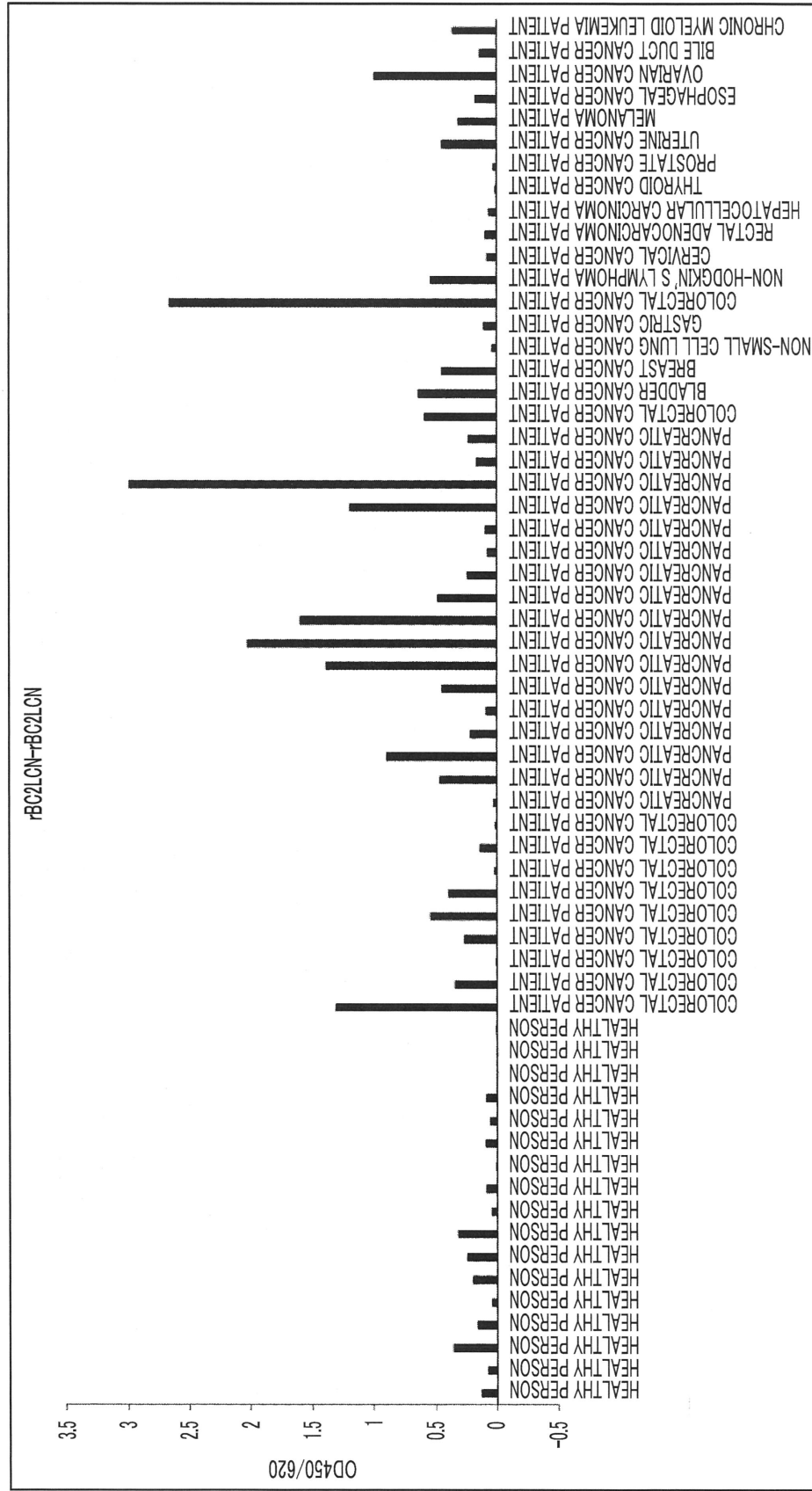
FIG. 1

FIG. 2



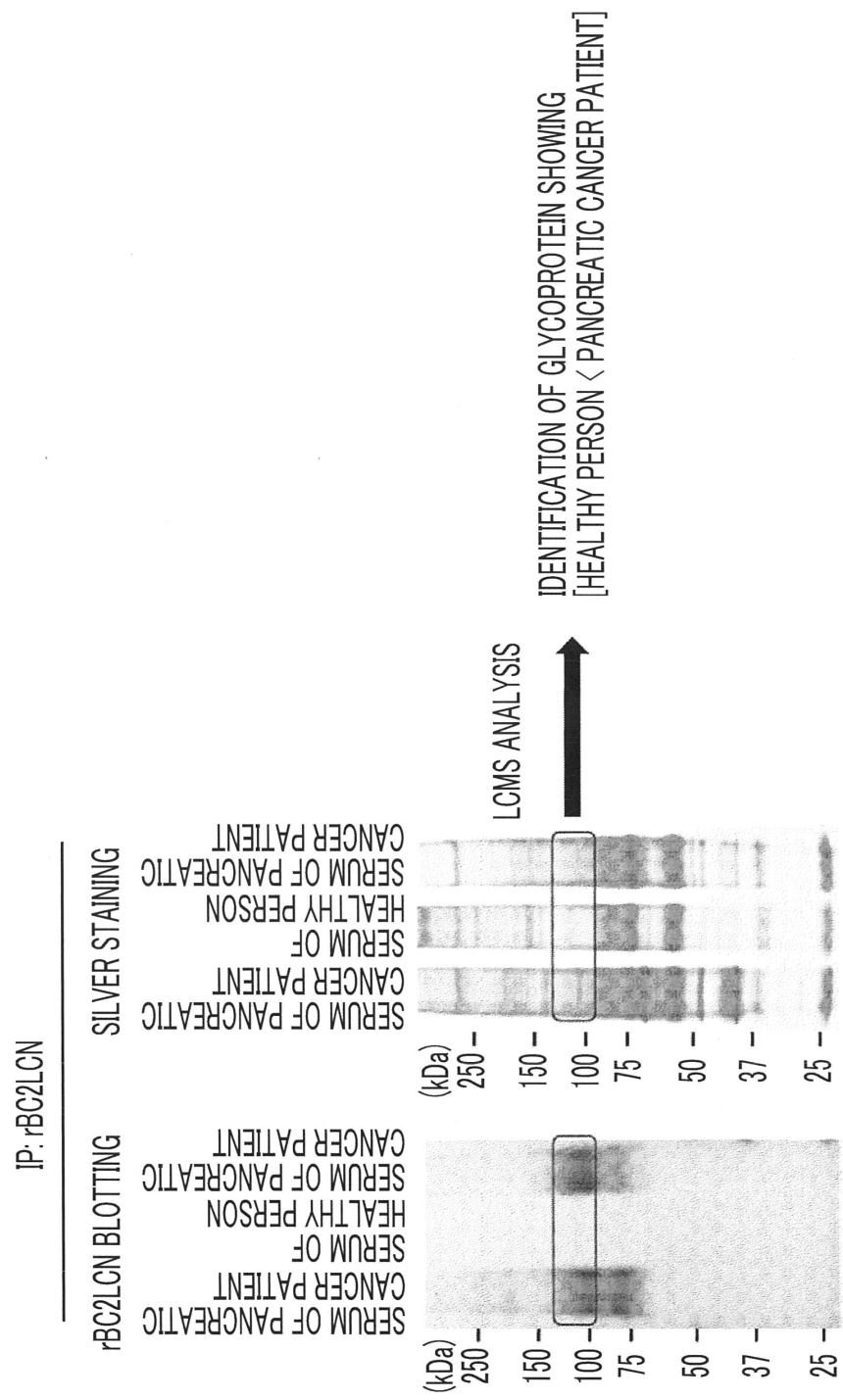

3/20
FIG. 3

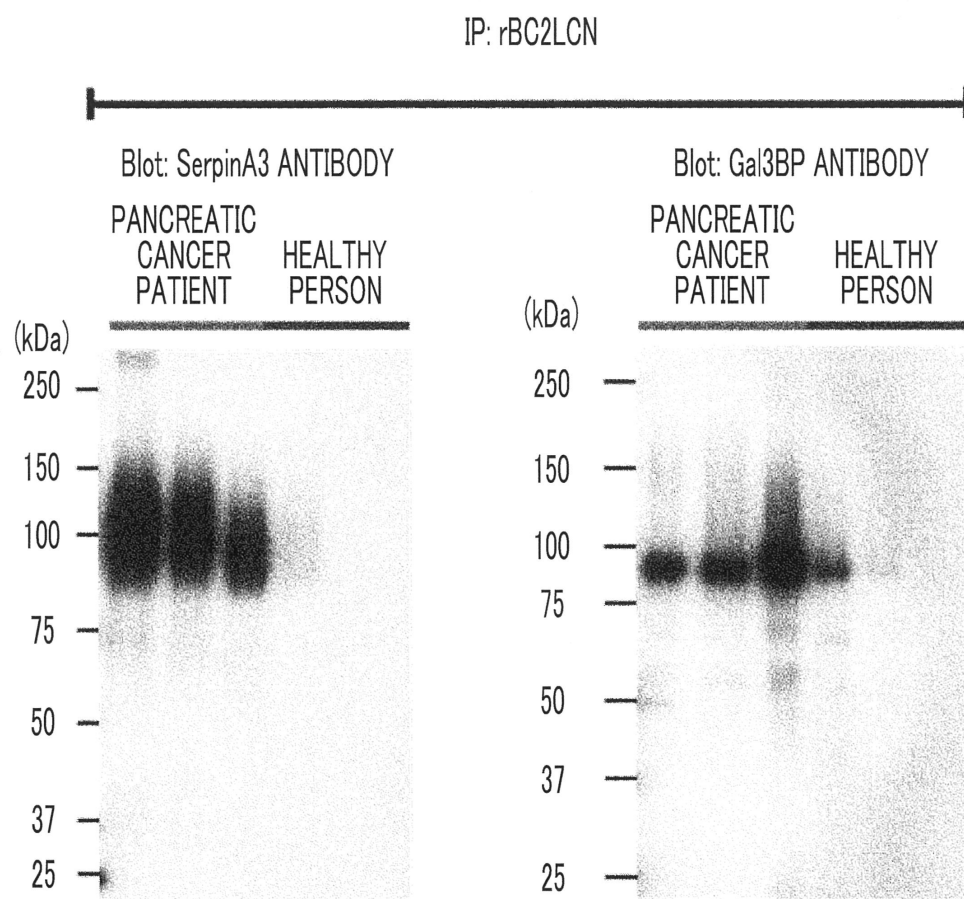

FIG. 4

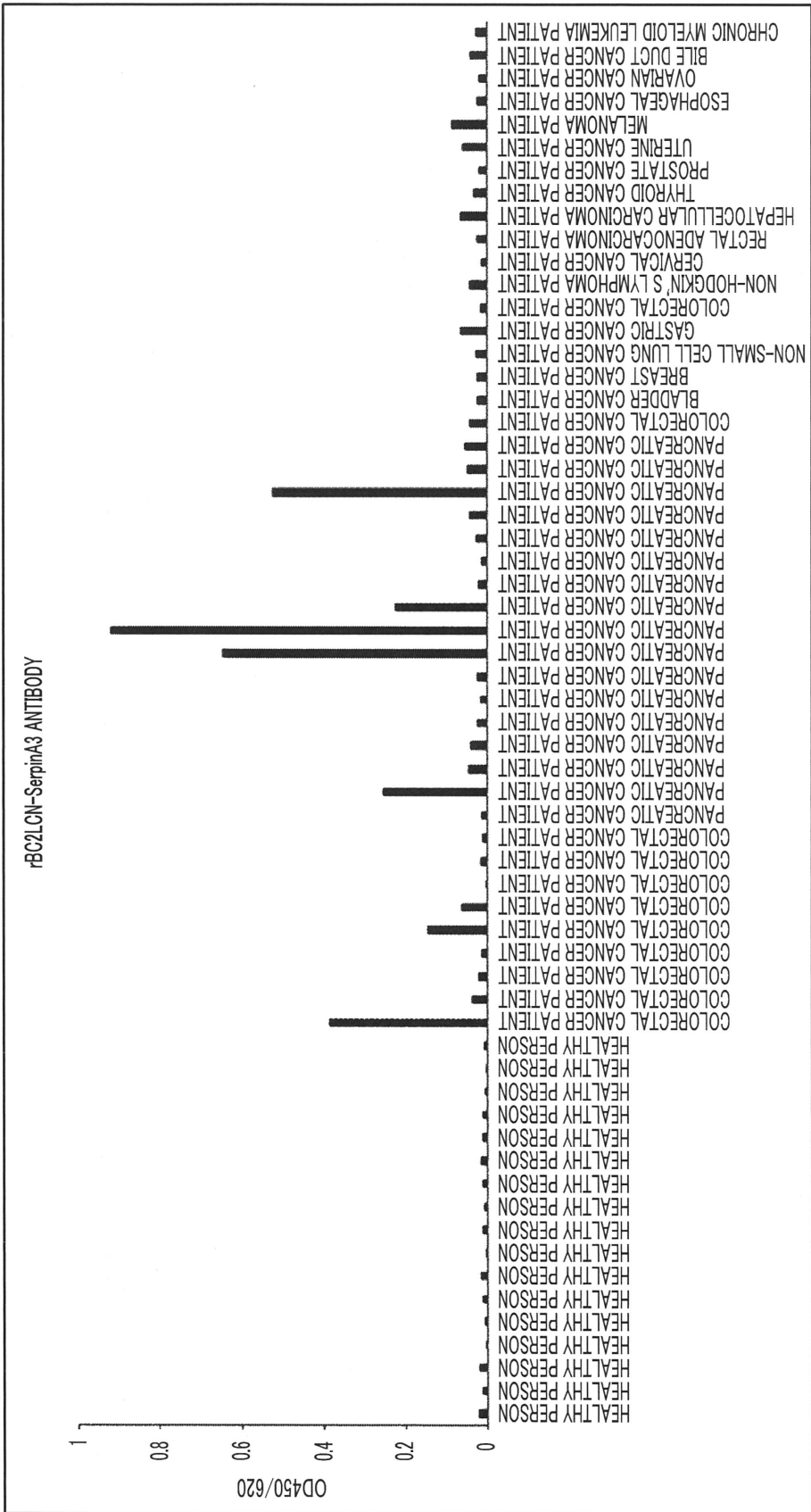

FIG. 5

FIG. 6

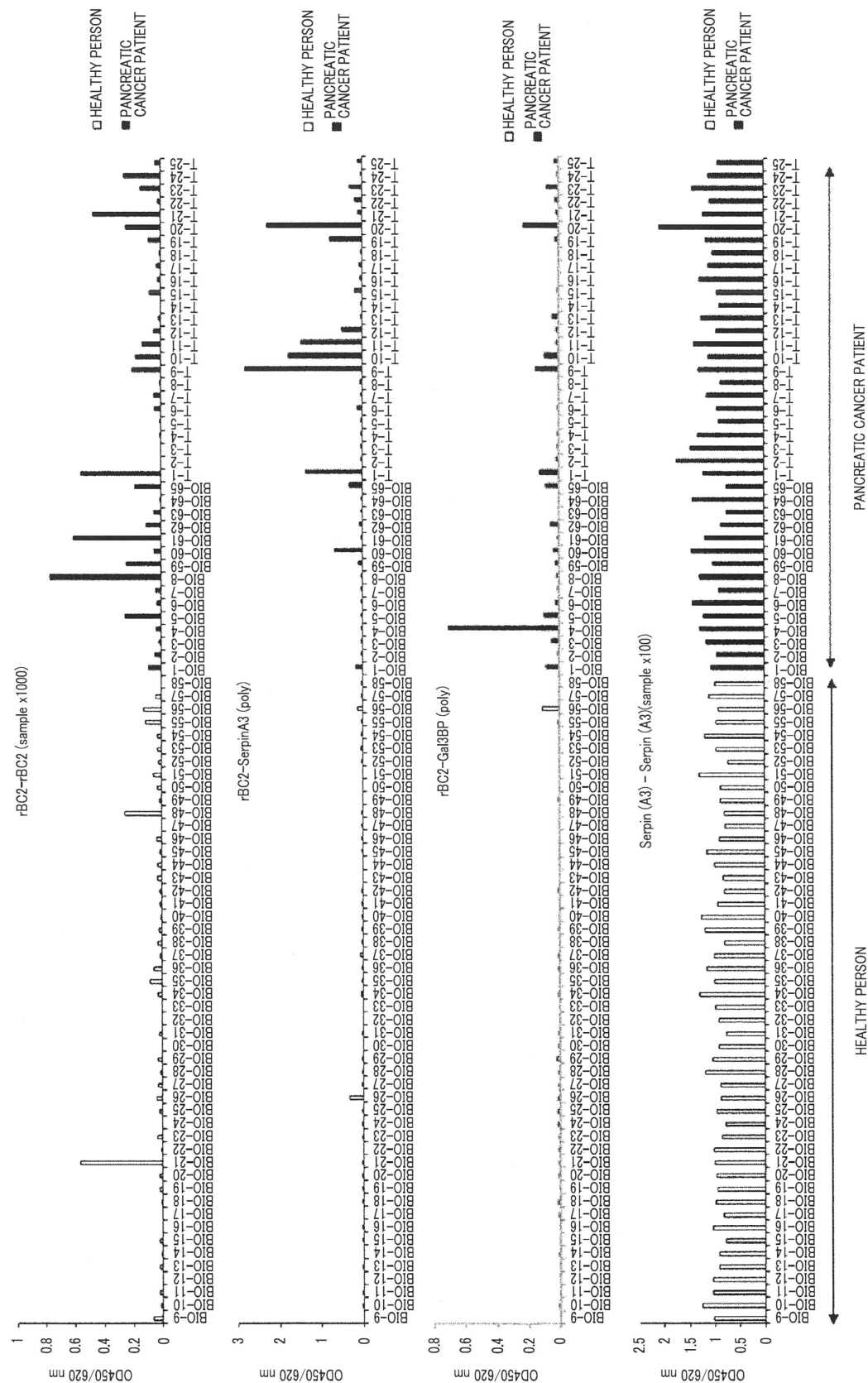

7/20
FIG. 7

rBC2-rBC2



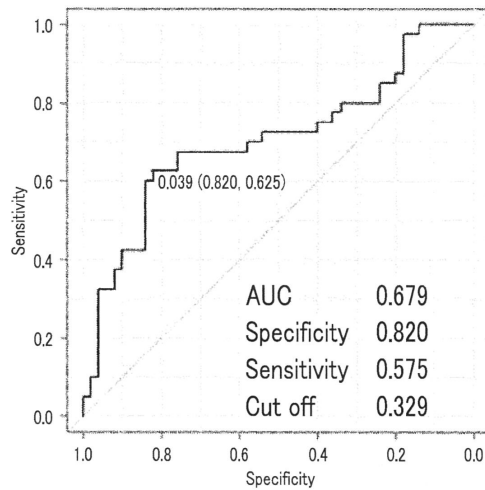

rBC2-SerpinA3



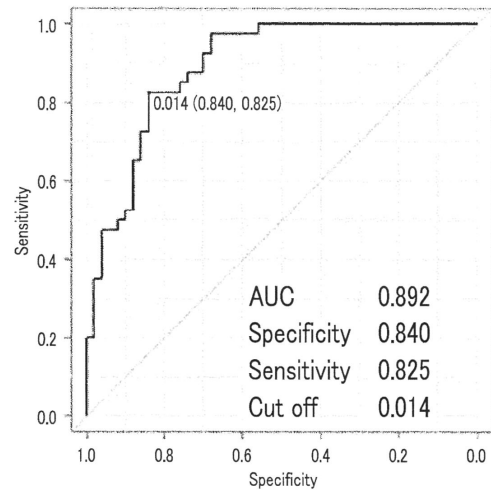

rBC2-Gal3BP



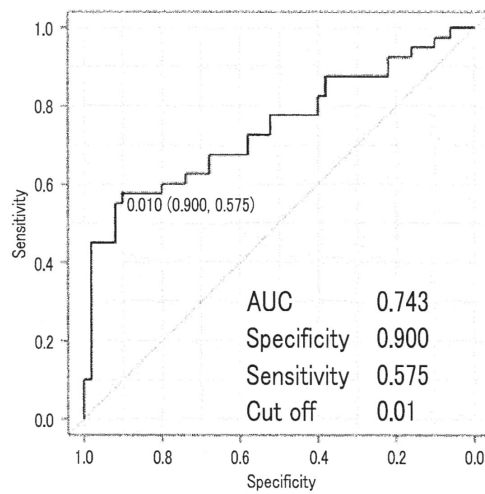

SerpinA3-SerpinA3



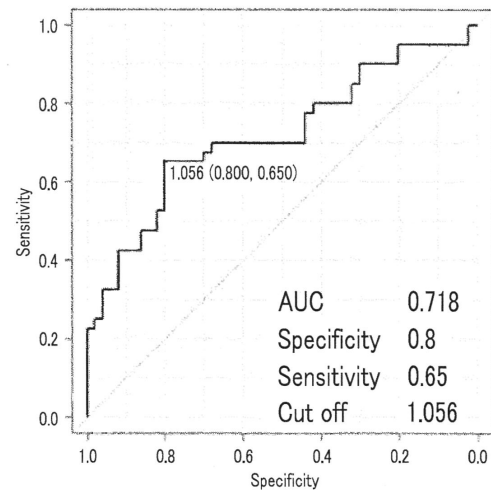

8/20
FIG. 8A



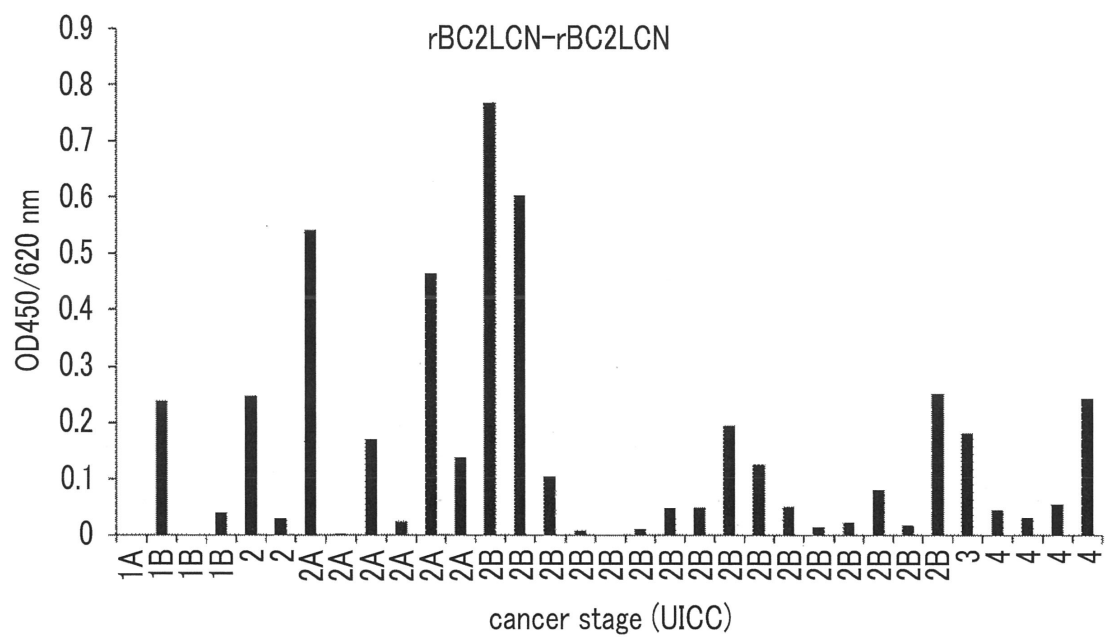

FIG. 8B



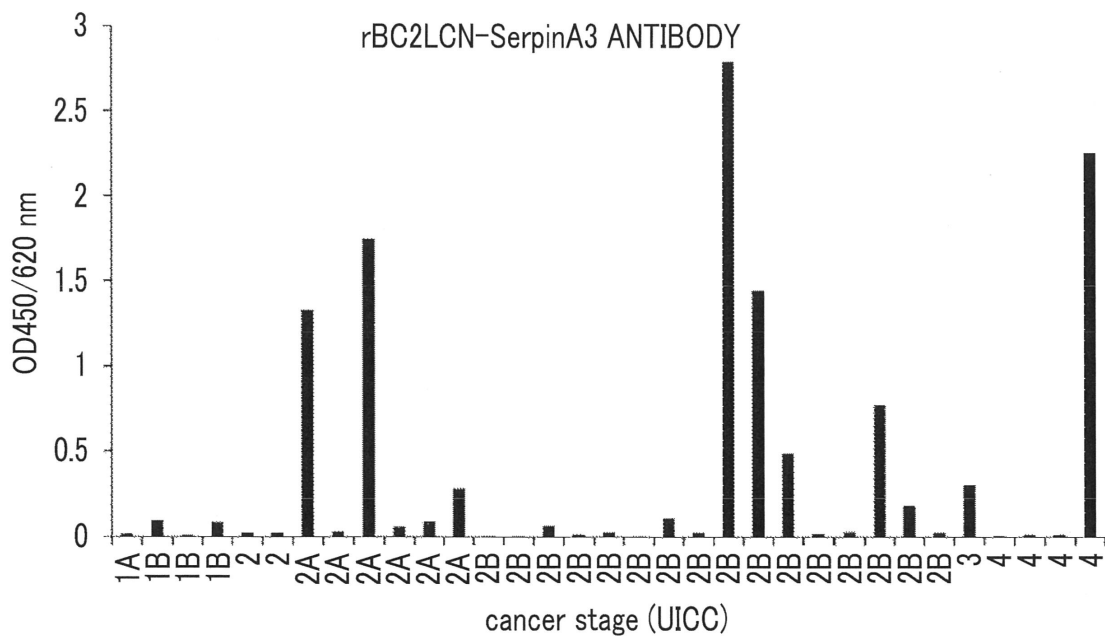

9/20
FIG. 8C

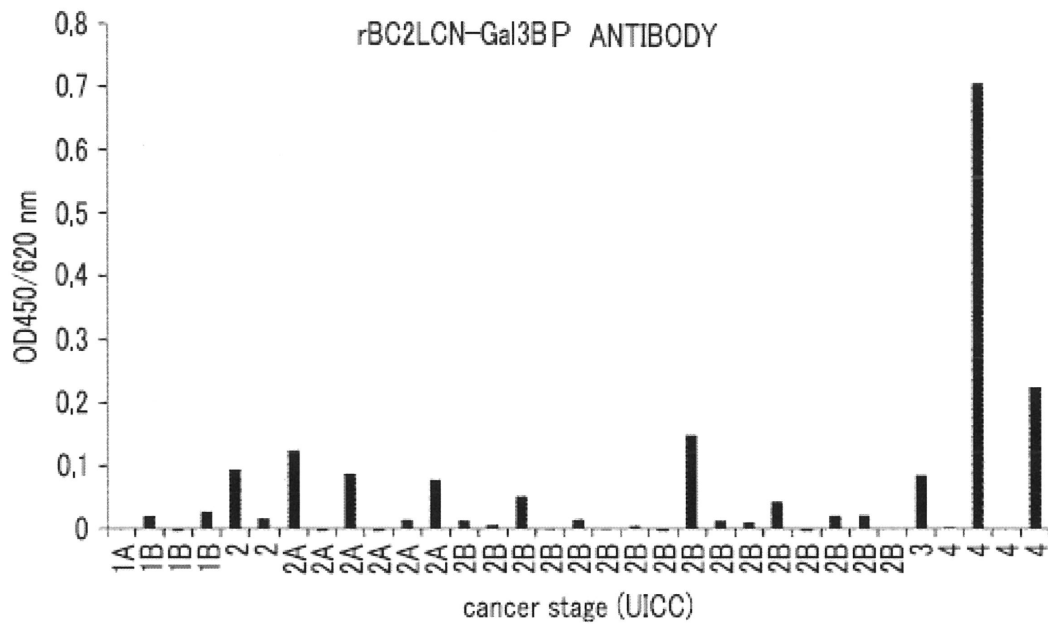

FIG. 8D

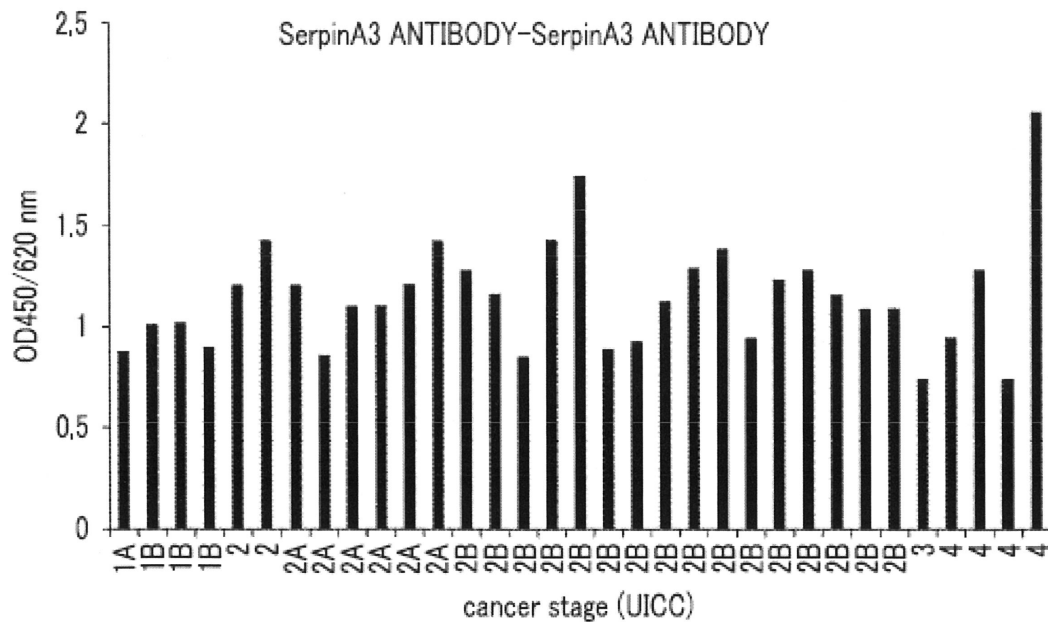

FIG. 9

HISTOLOGICAL STAINING OF PANCREATIC TISSUES



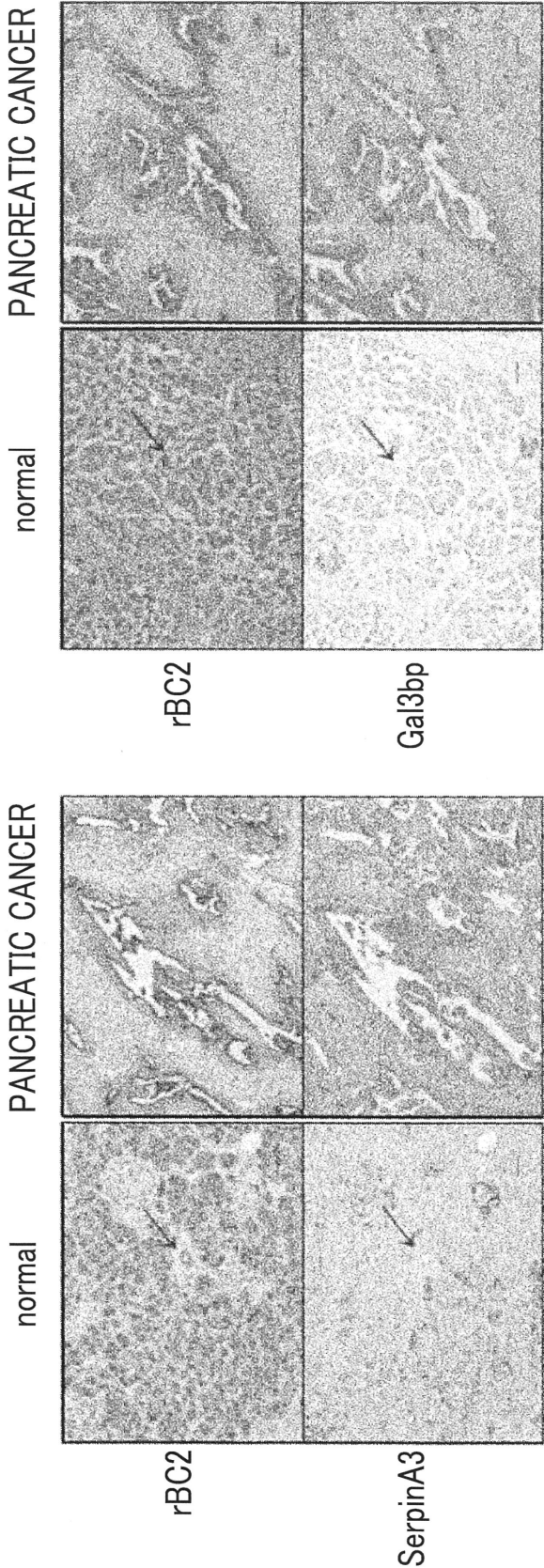

Scale bar: 100 μ m

FIG. 10



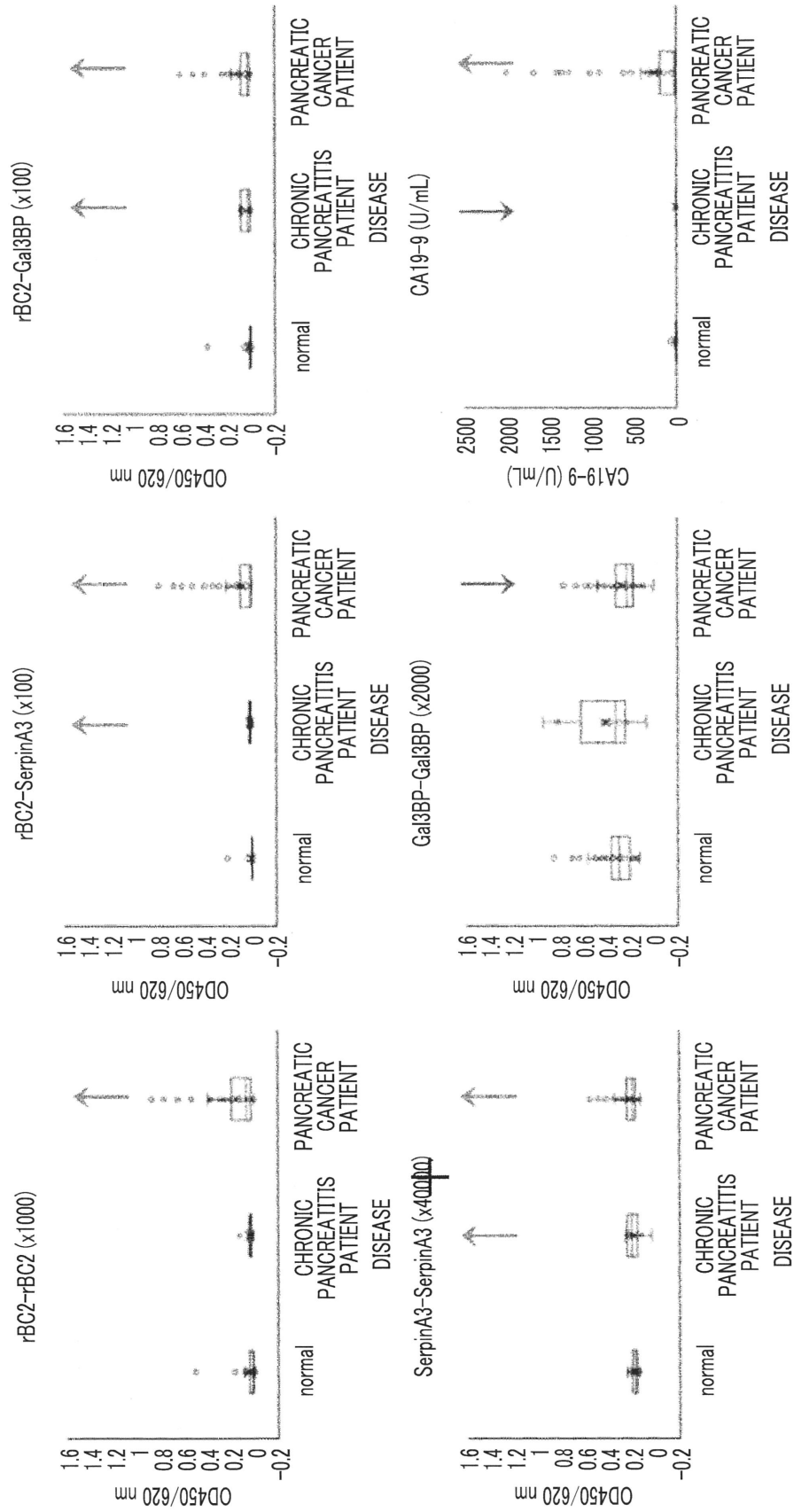

*, COMPARISON WITH AVERAGE VALUE OF normal AND Wilcoxon-Mann-Whitney assay

FIG. 11
ROC (HEALTHY PERSON/CHRONIC PANCREATITIS PATIENT vs PANCREATIC CANCER PATIENT)

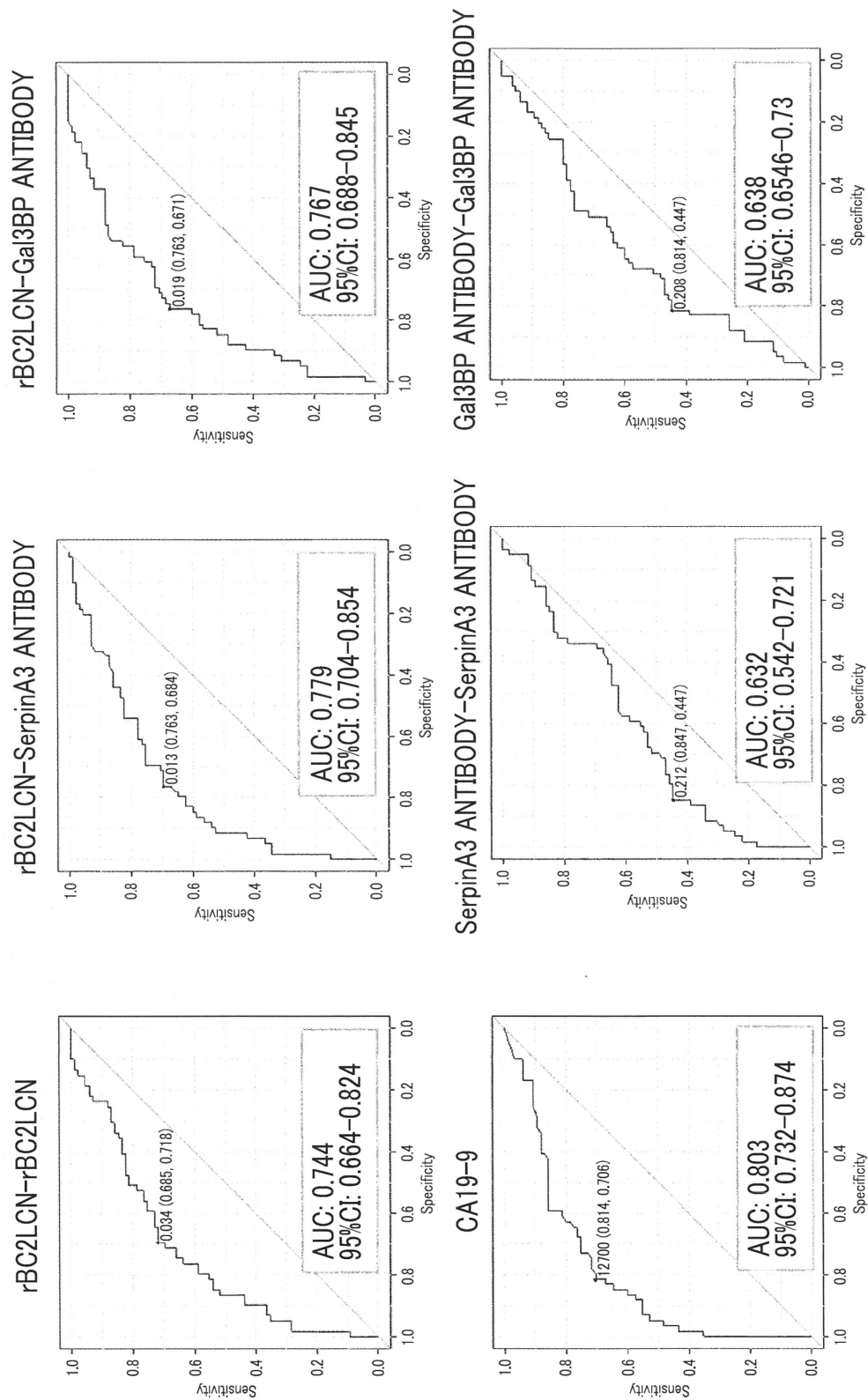

FIG. 12



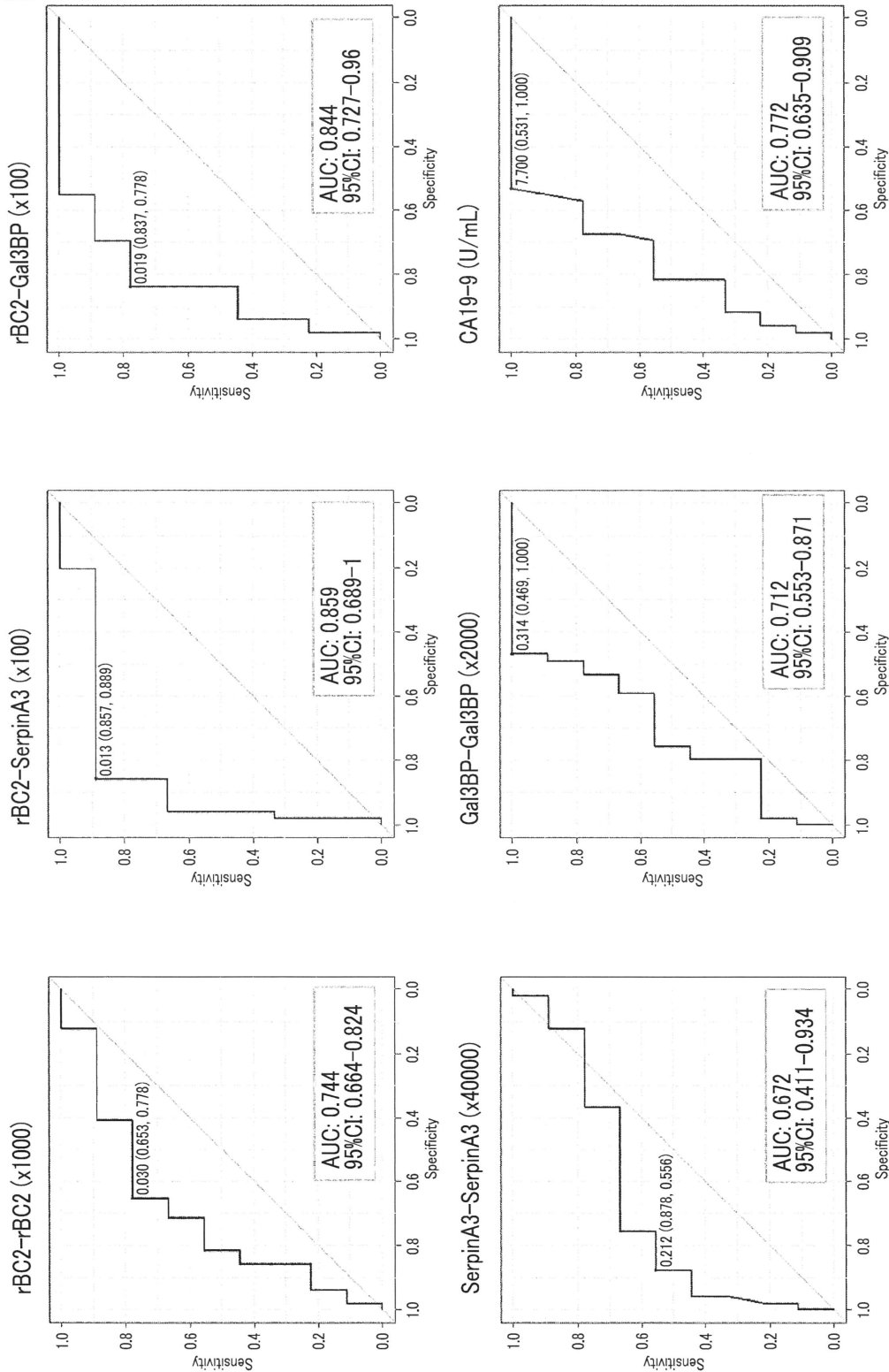

st2 vs pane

FIG. 13



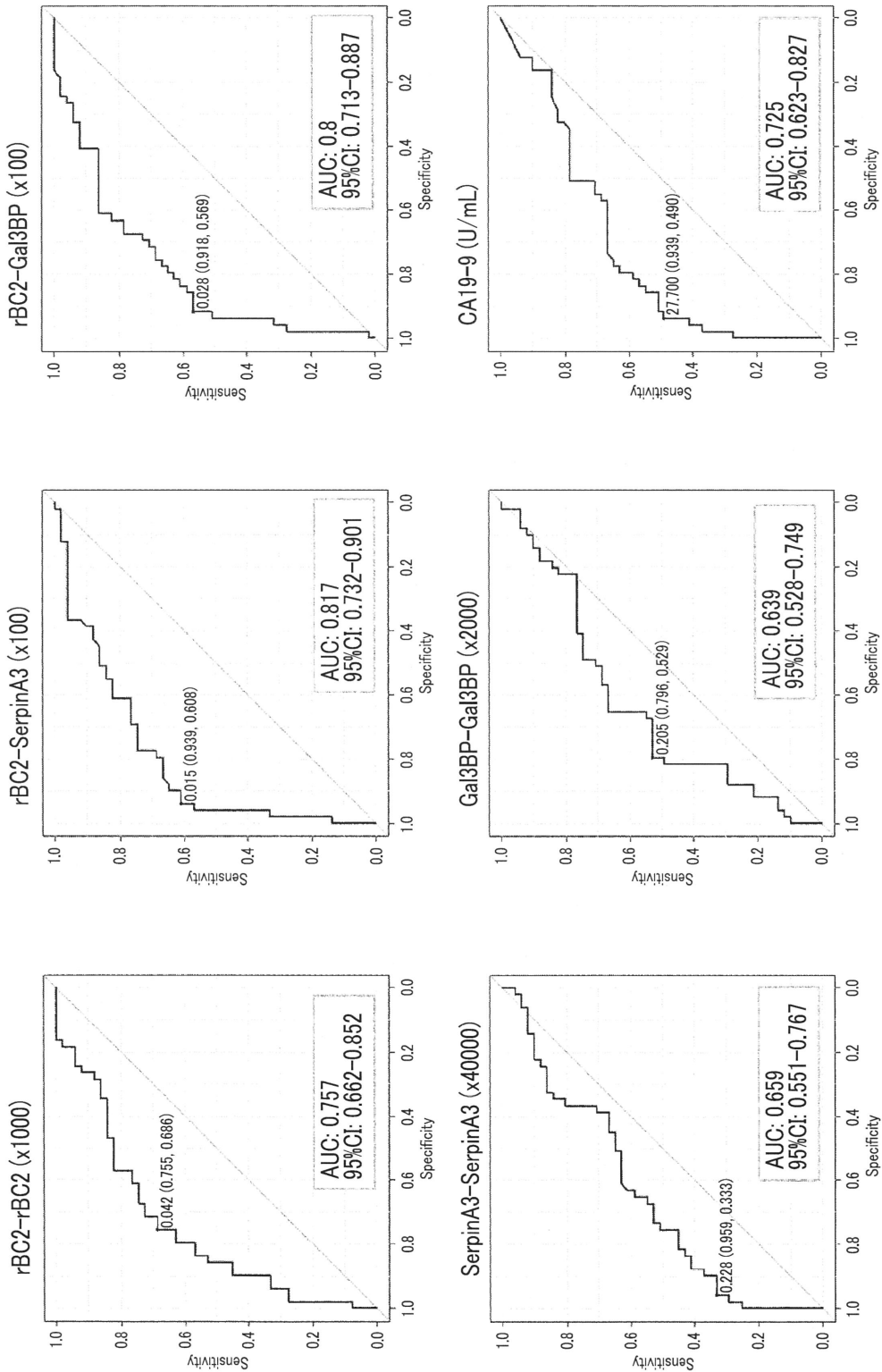

stb vs. pang

FIG. 14

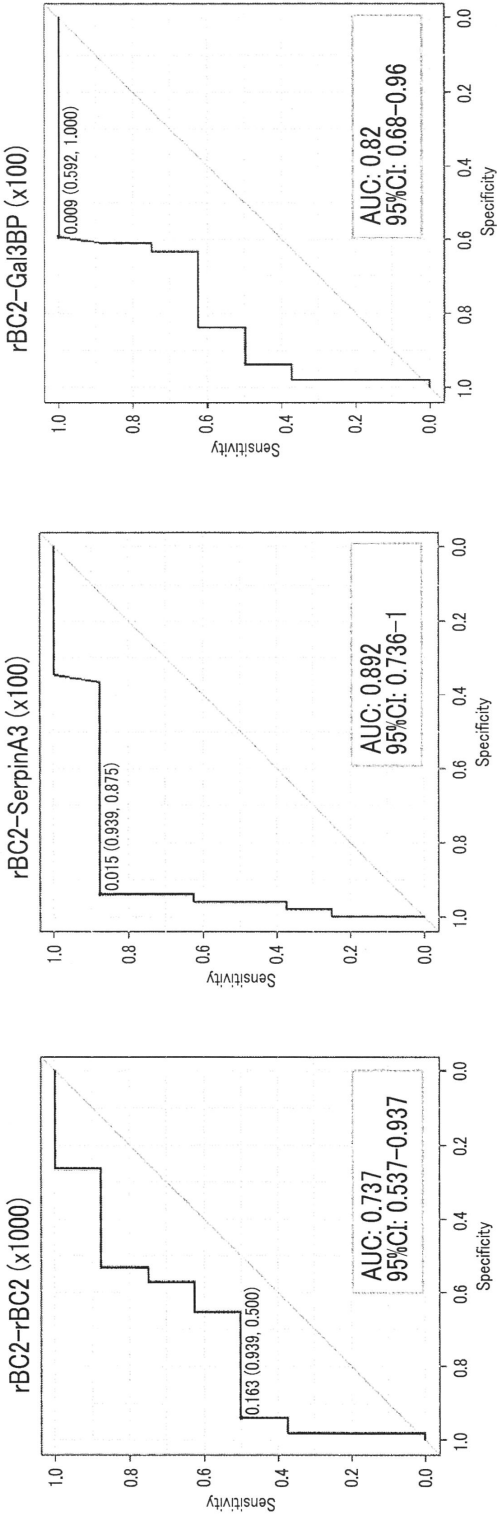

FIG. 15

314 vs 318C



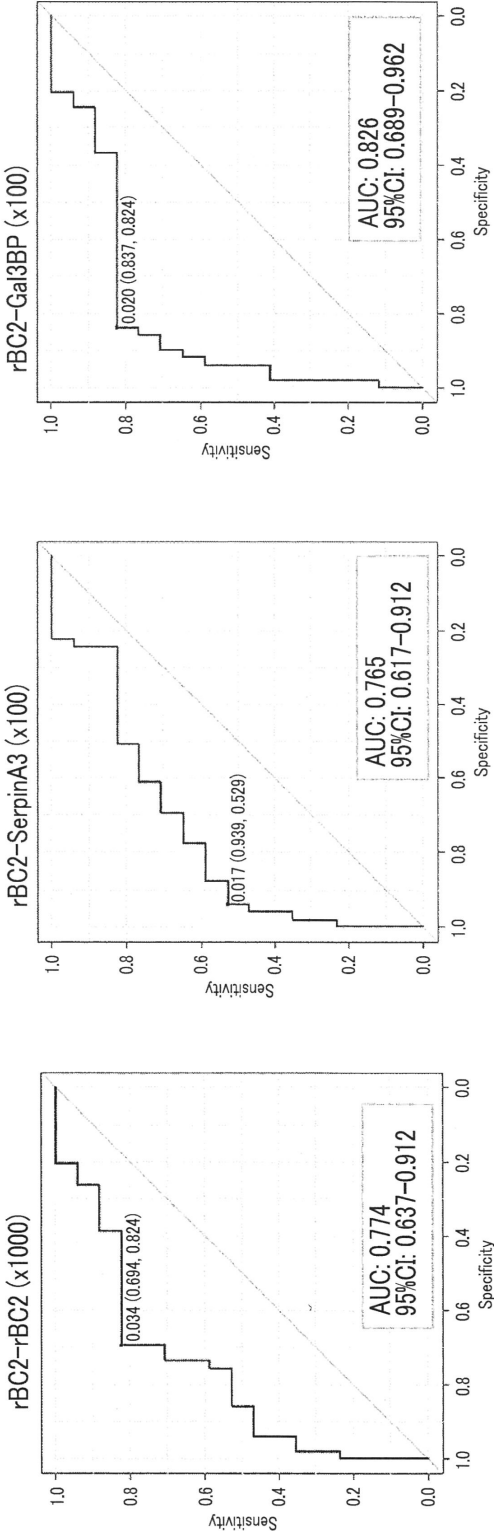

17/20
FIG. 16



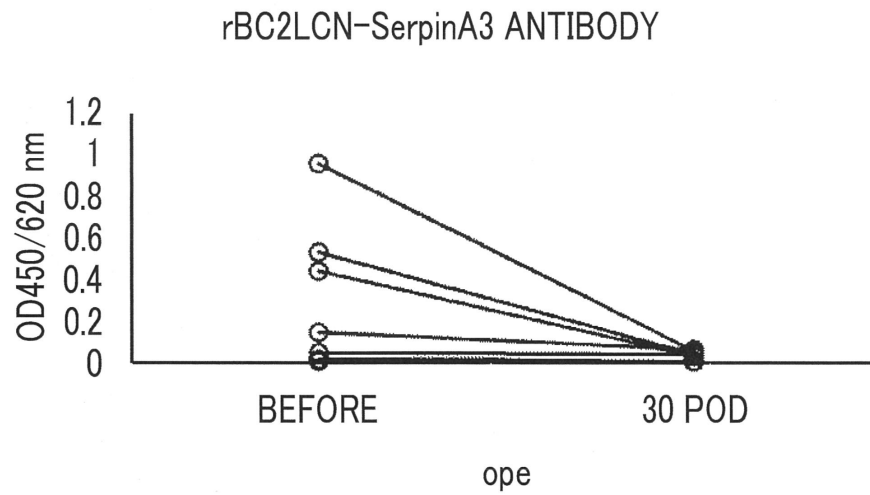

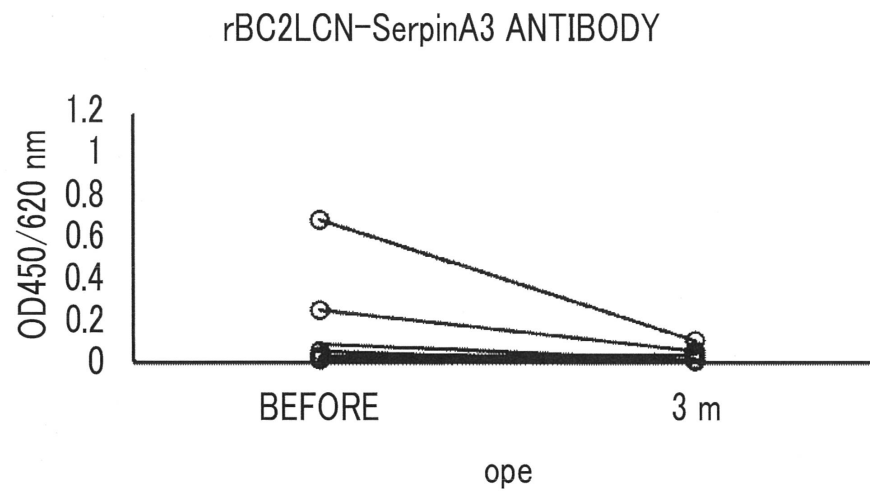

18/20
FIG. 17



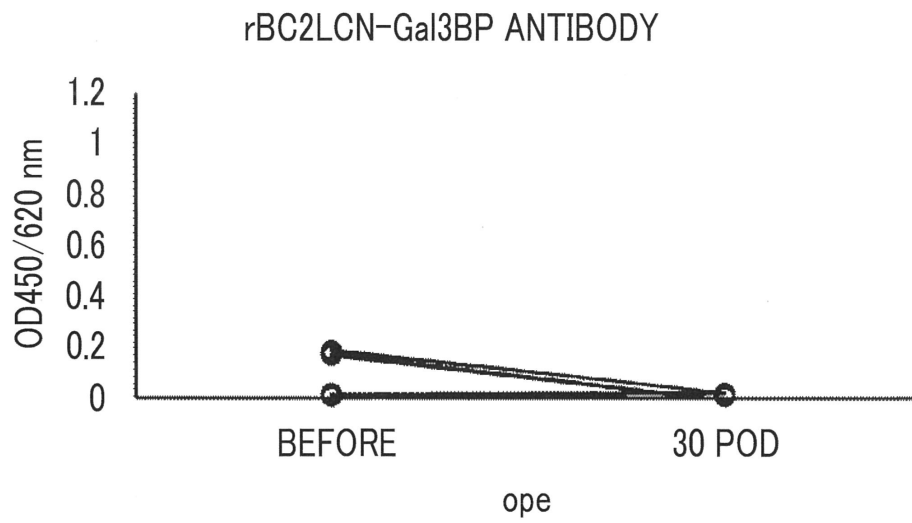

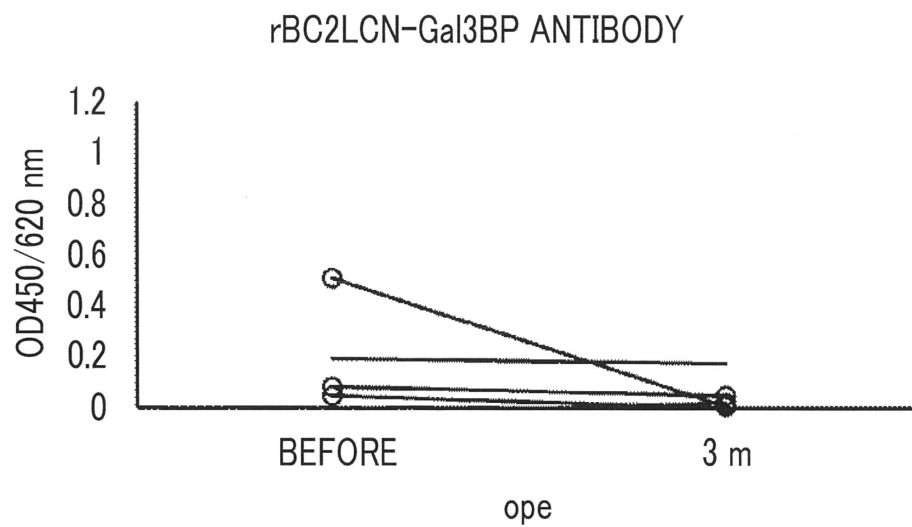

19/20
FIG. 18



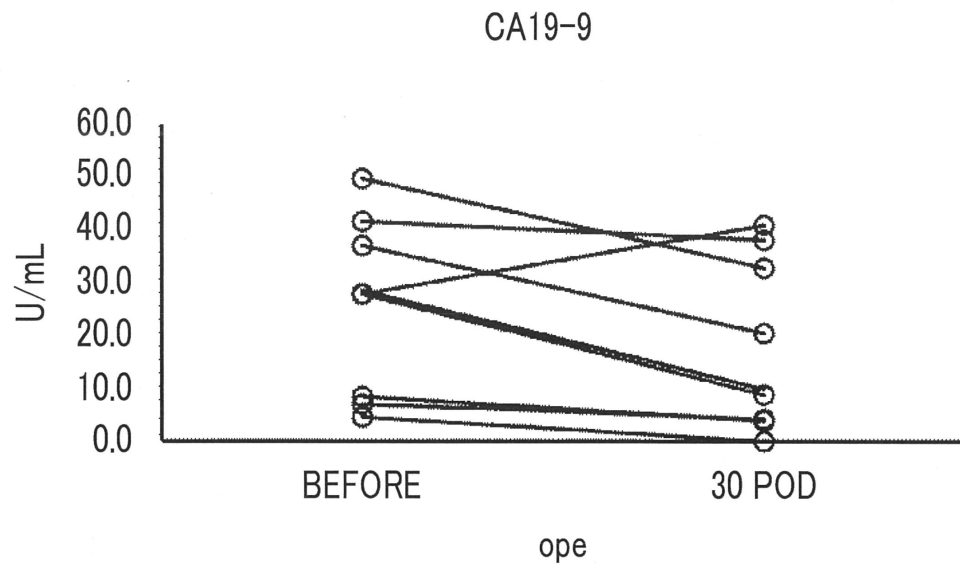

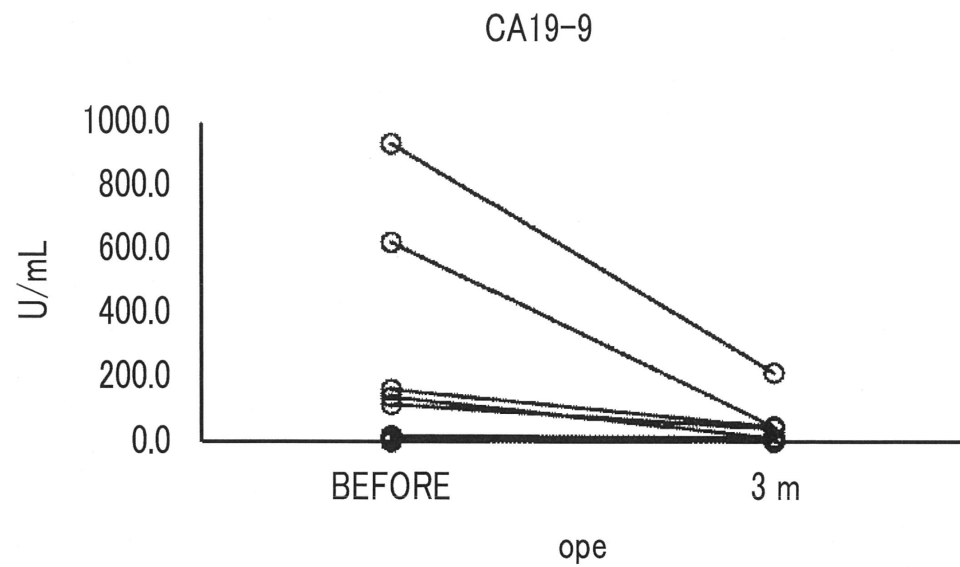

20/20
FIG. 19

