

**A. ECG in rest**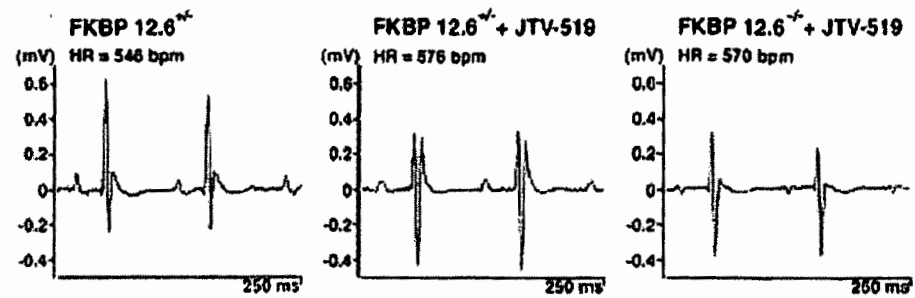 **B. ECG following exercise + epinephrine**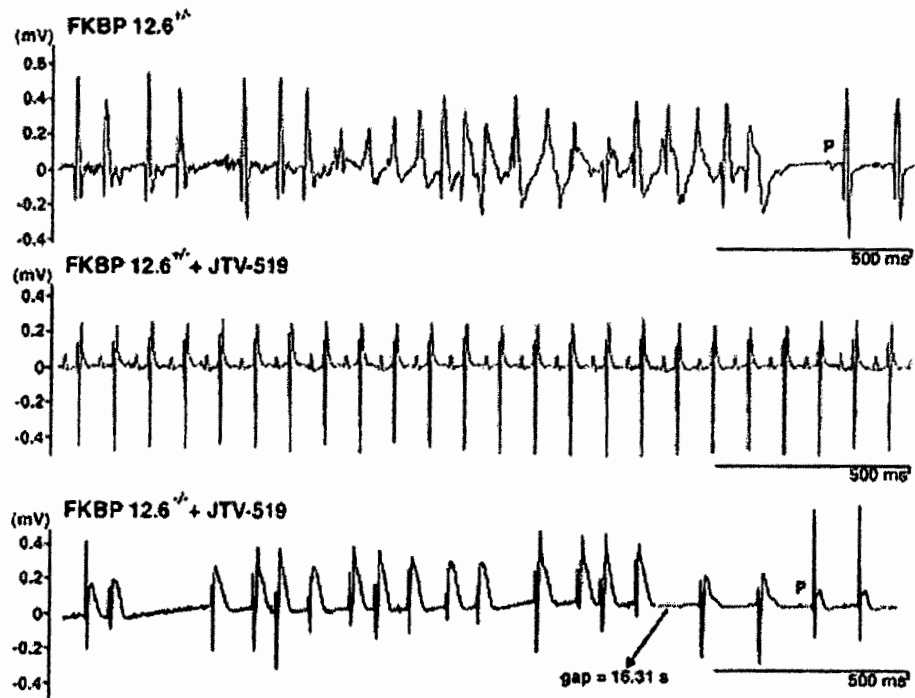 **C. Sudden cardiac death**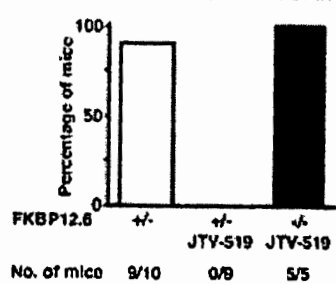 **Sustained VT**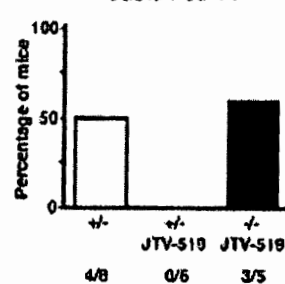 **Non-sustained VT**

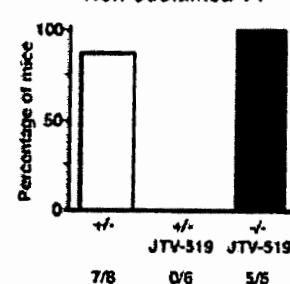

FIG. 1

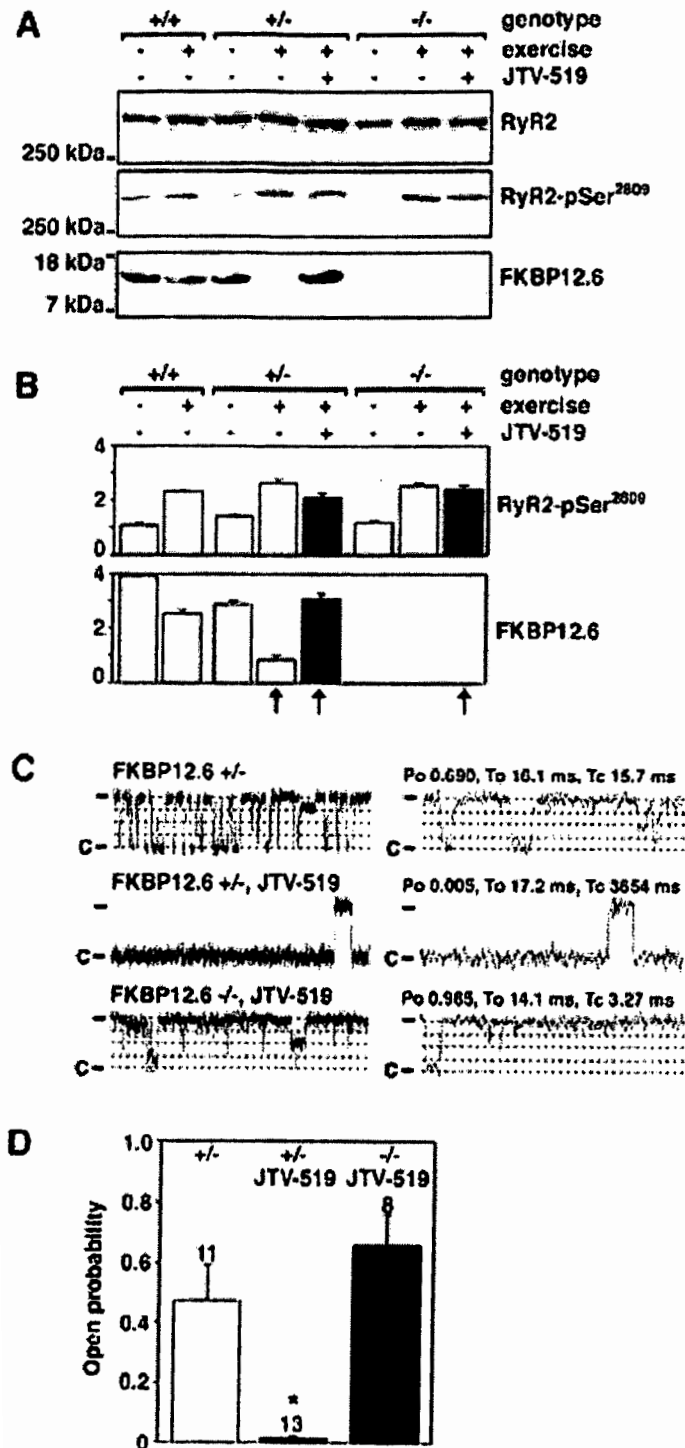

FIG. 2

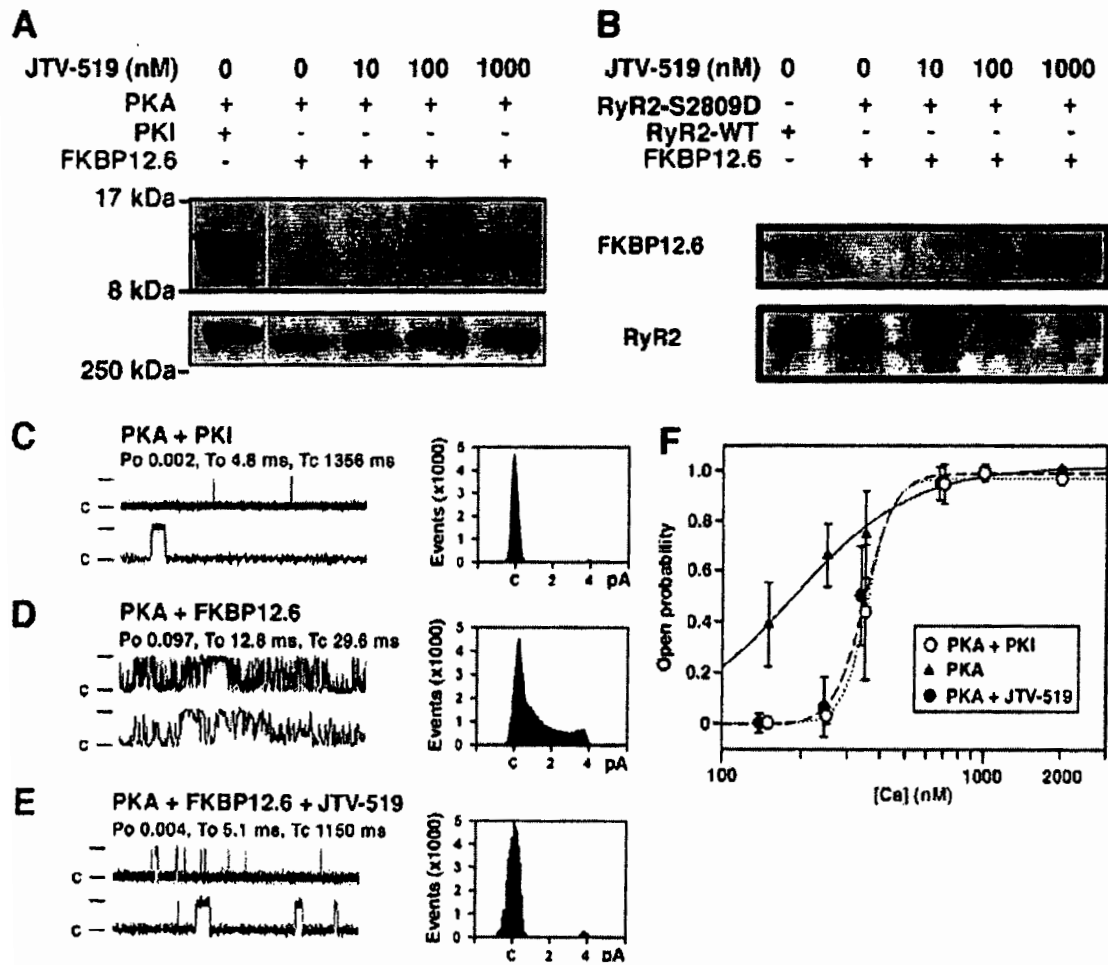

FIG. 3

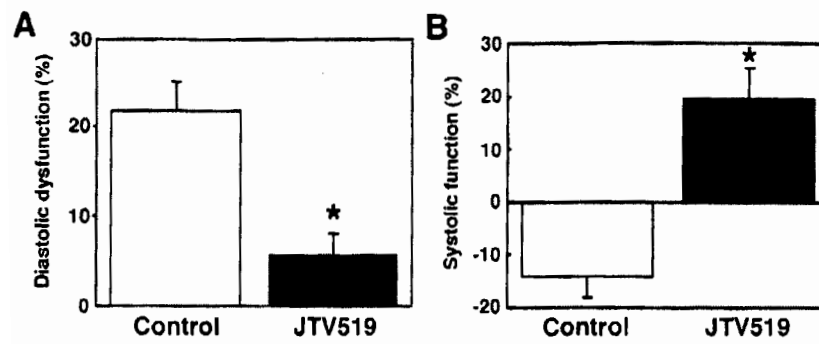

FIG. 4

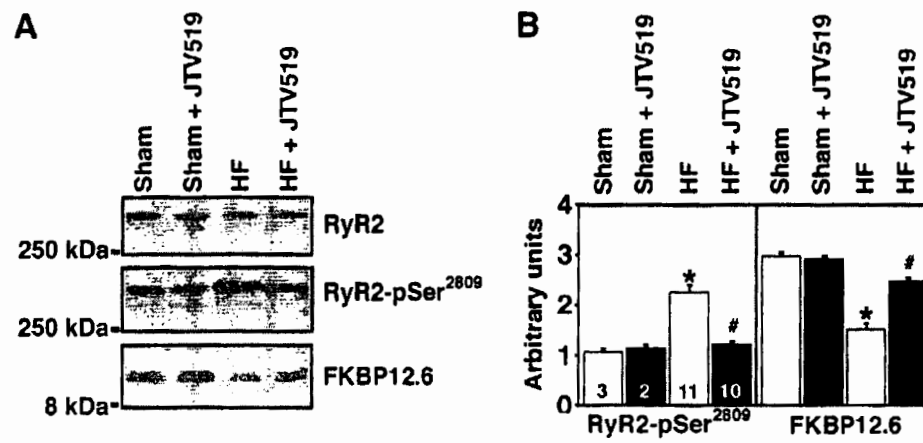

FIG. 5

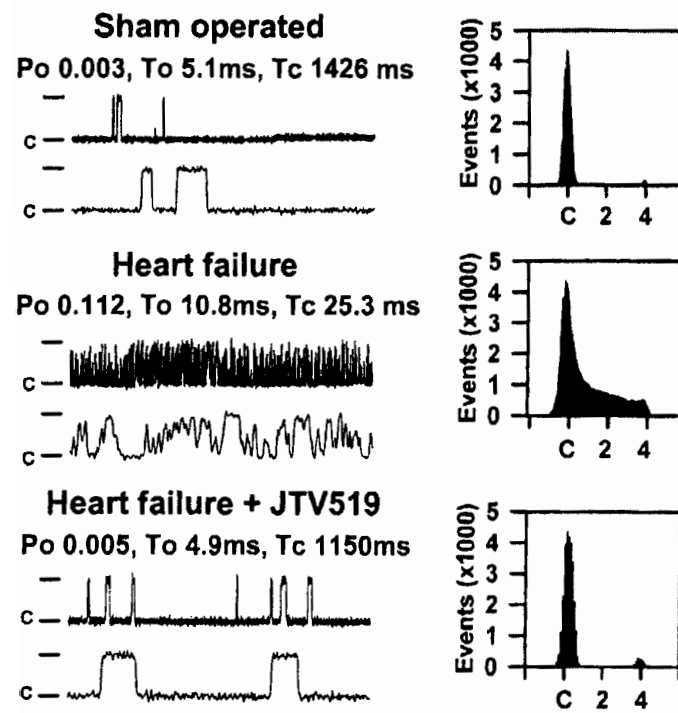

FIG. 6

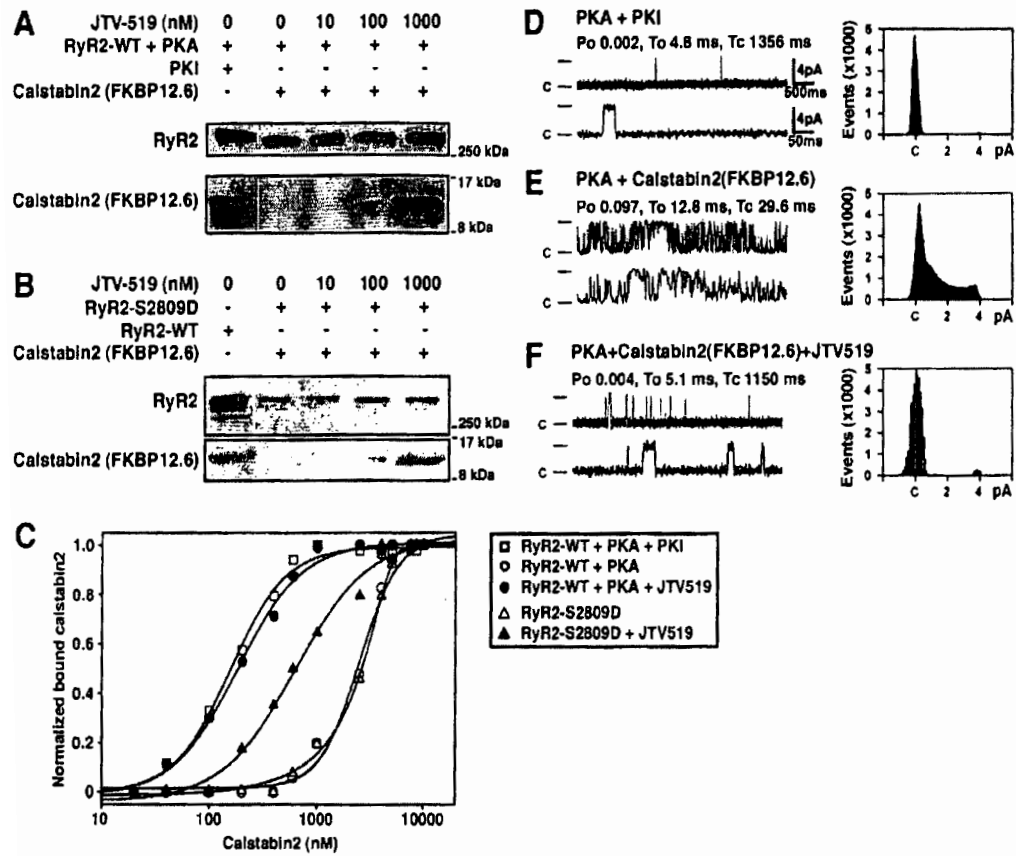

FIG. 7

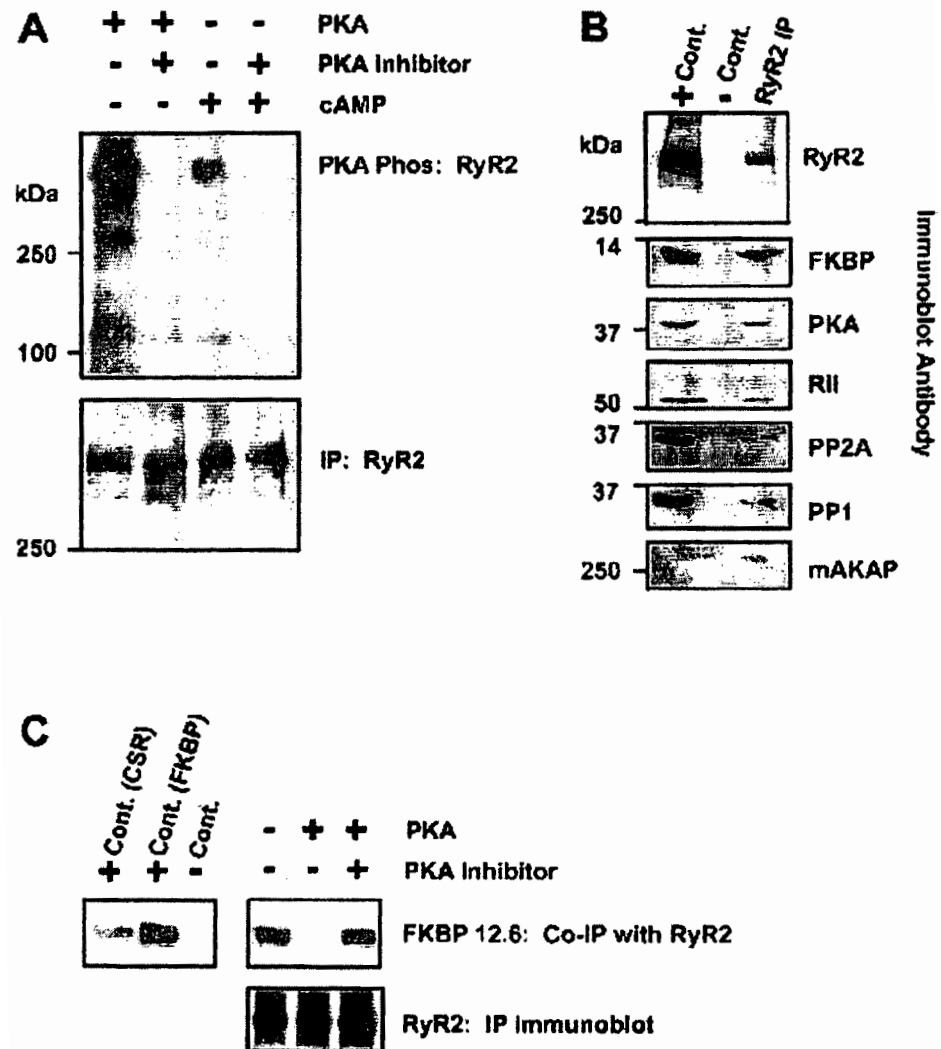

FIG. 8

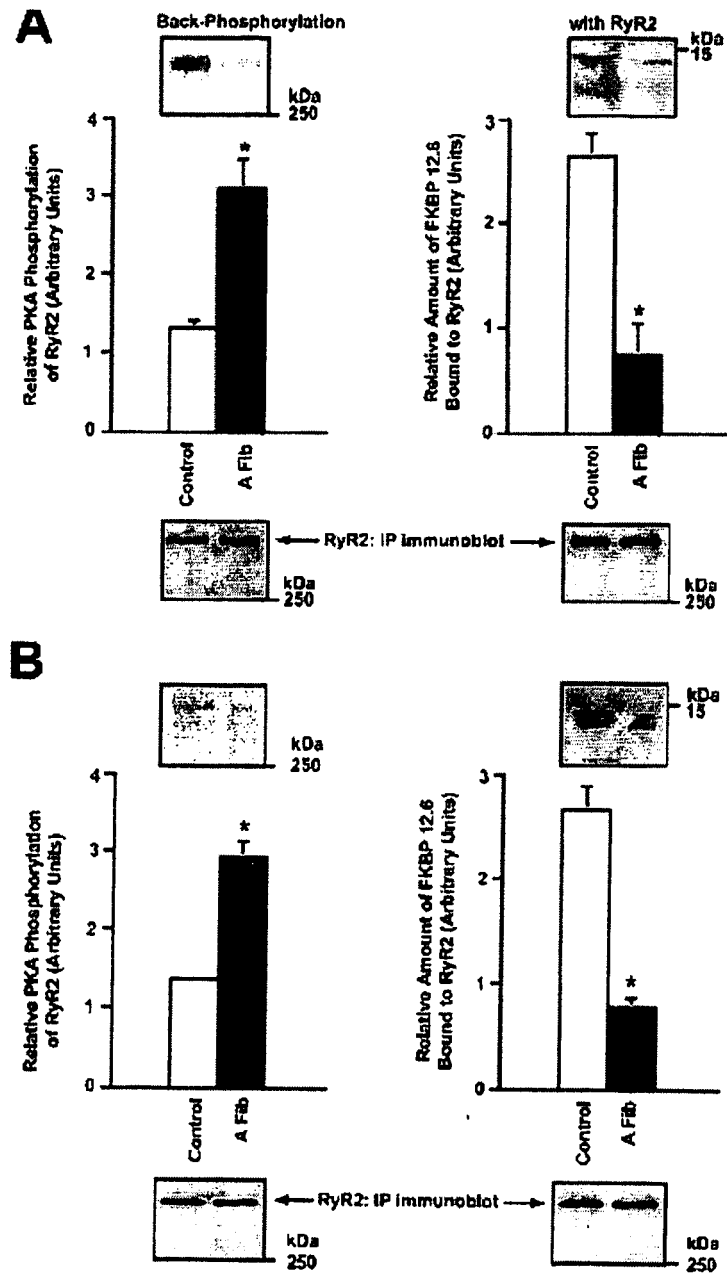

FIG. 9

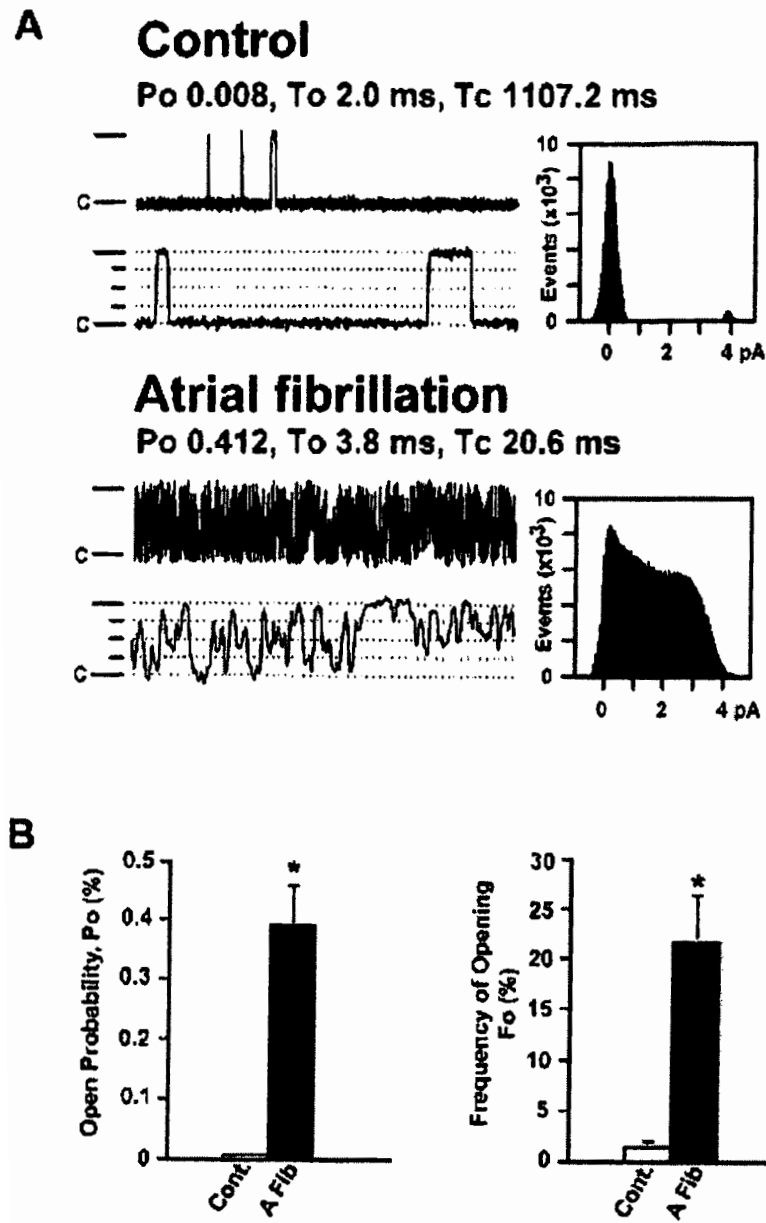

FIG. 10

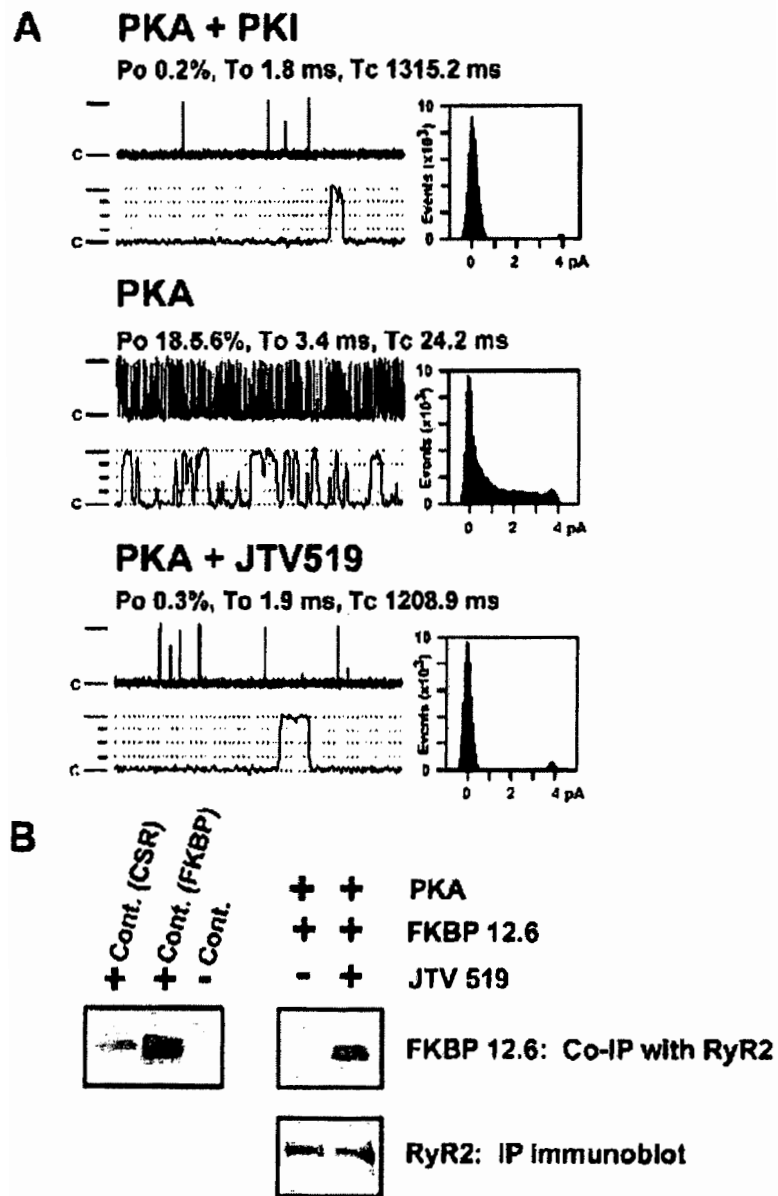

FIG. 11

12/15

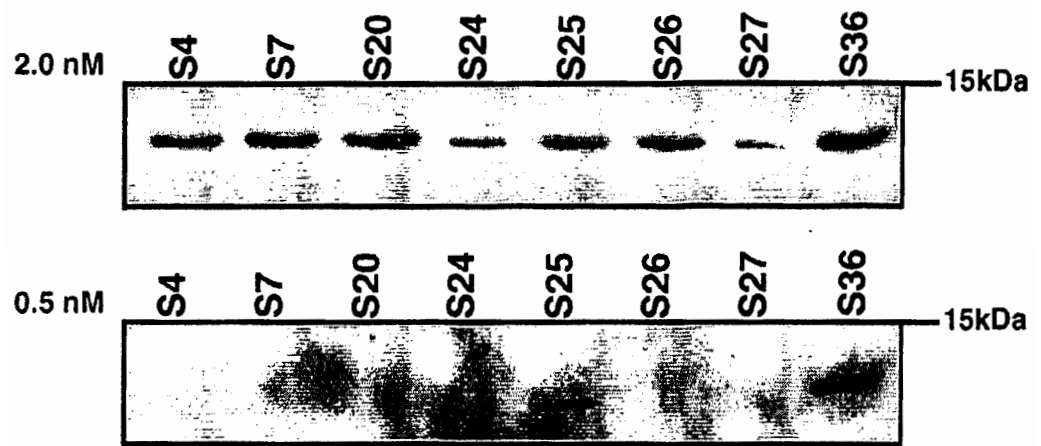

FIG. 12

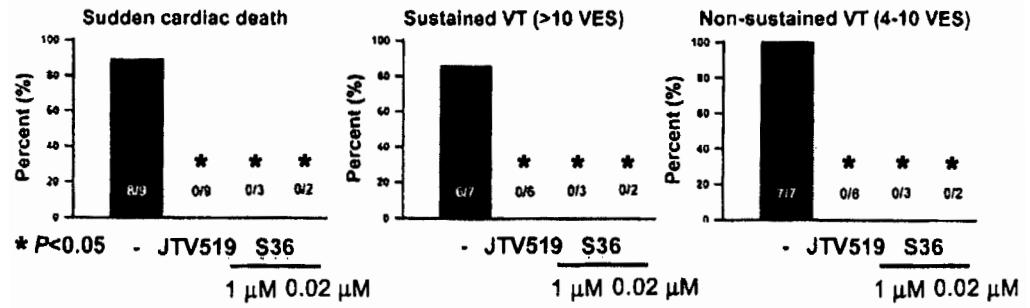

FIG. 13

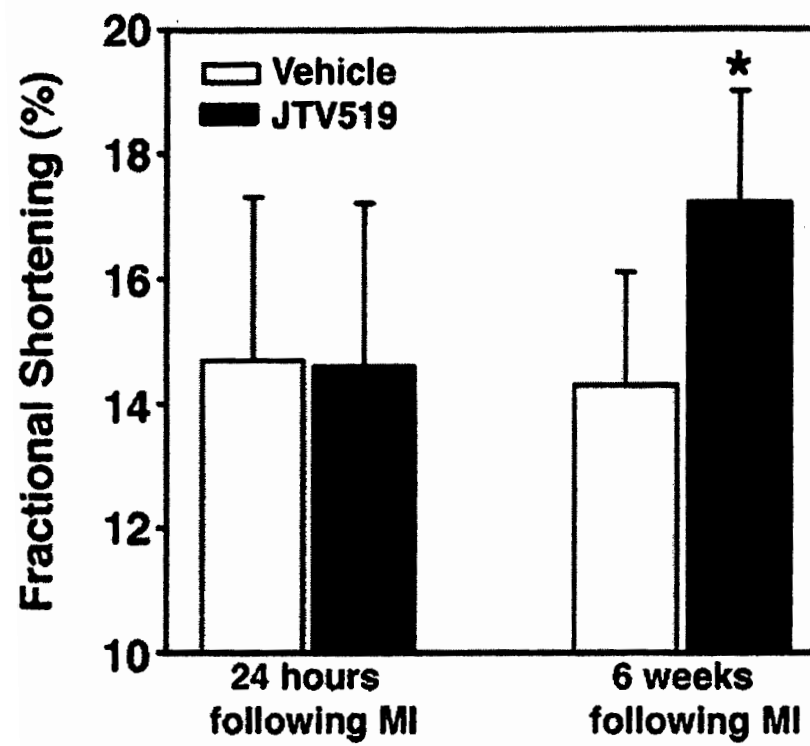

FIG. 14

15/15



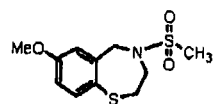

S4



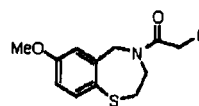

S7



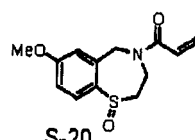

S-20



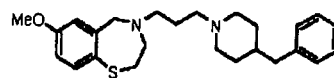

S-24



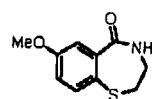

S-25



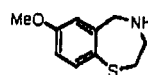

S-26



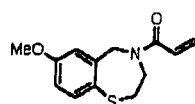

S-27



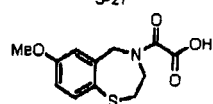

S36

FIG. 15