

FIG. 1

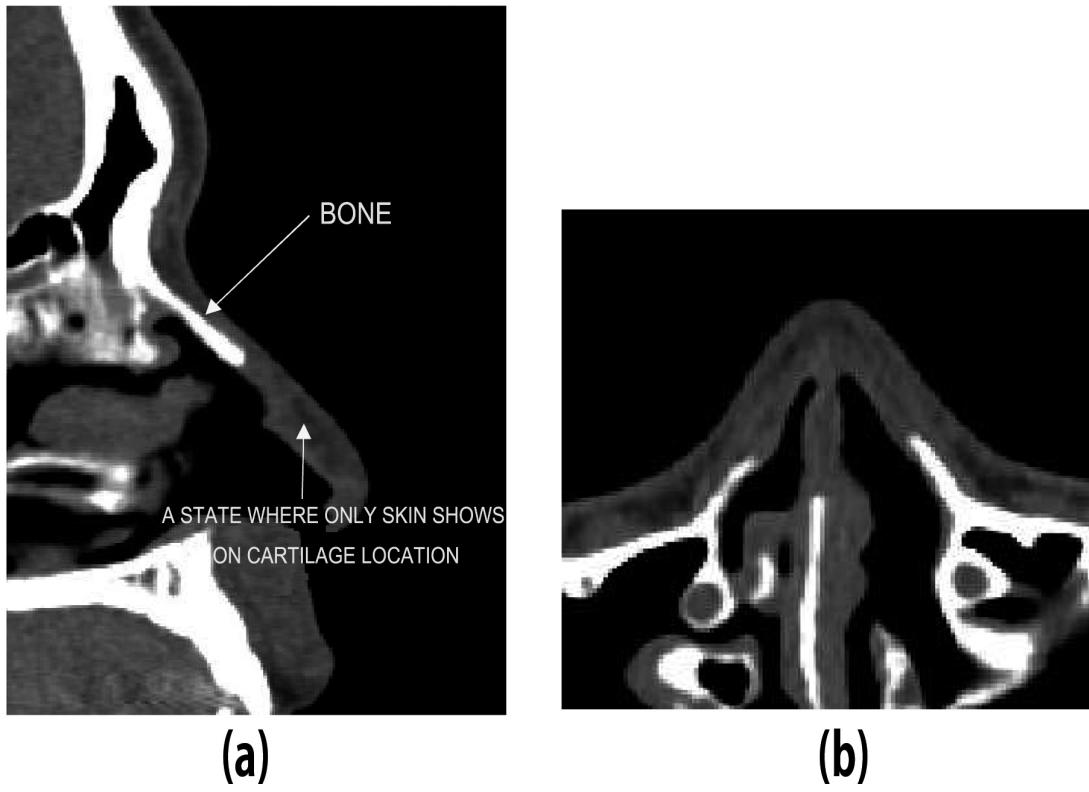

FIG. 2



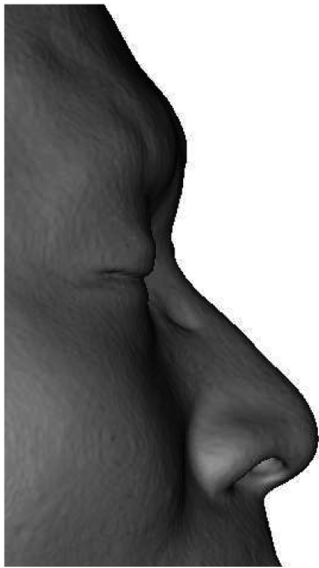

(a) SKIN

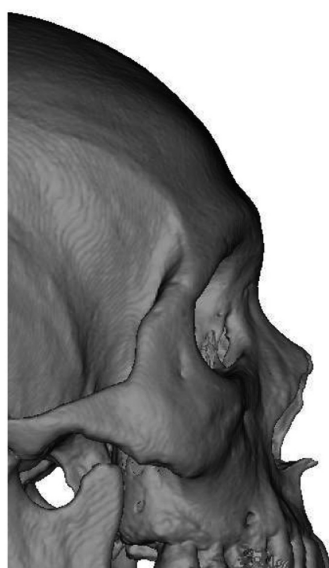

(b) BONE

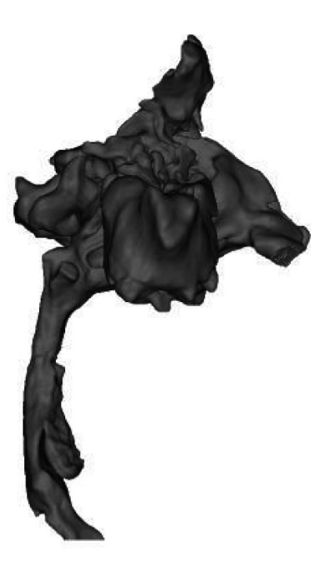

(c) NASAL CAVITY

FIG. 3



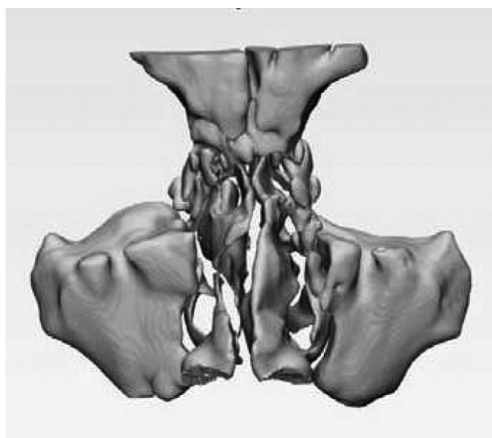

(a)



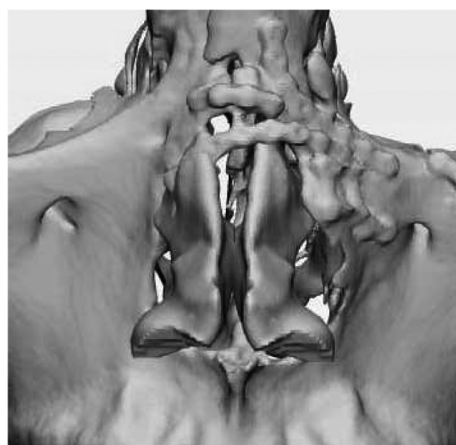

(b)



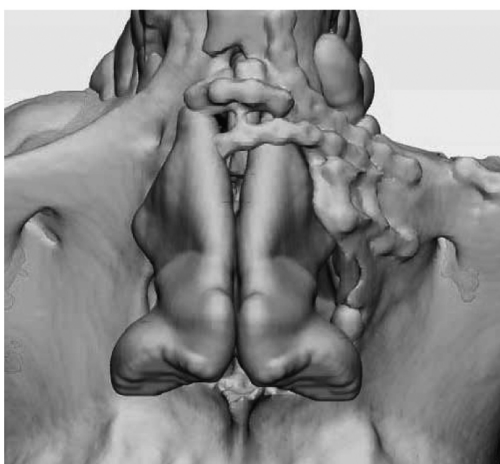

(c)



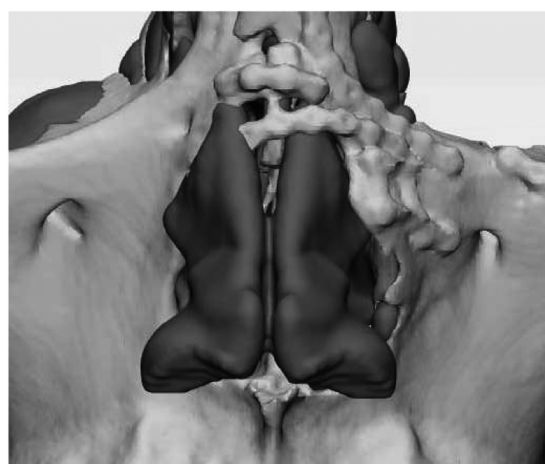

(d)

FIG. 4

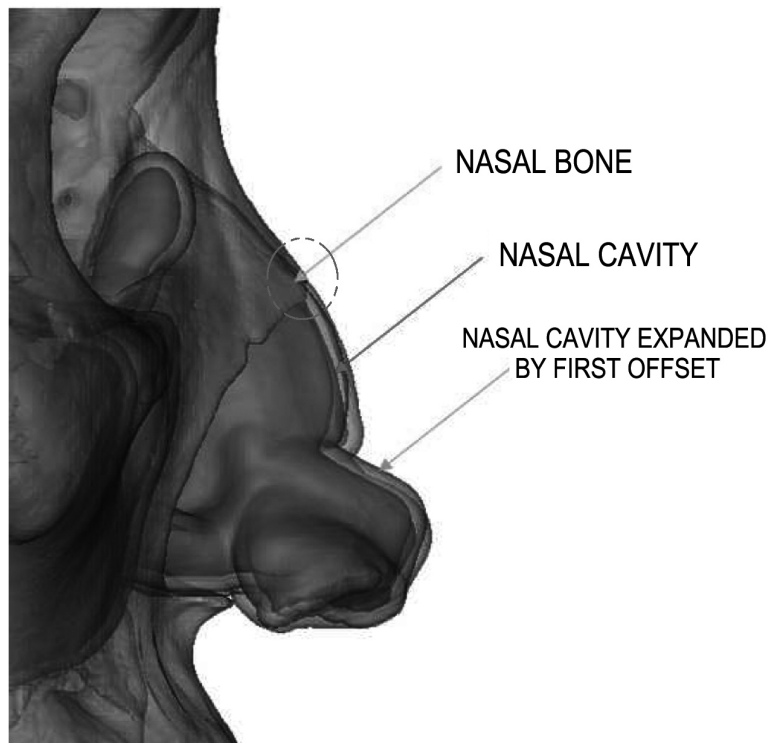

FIG. 5

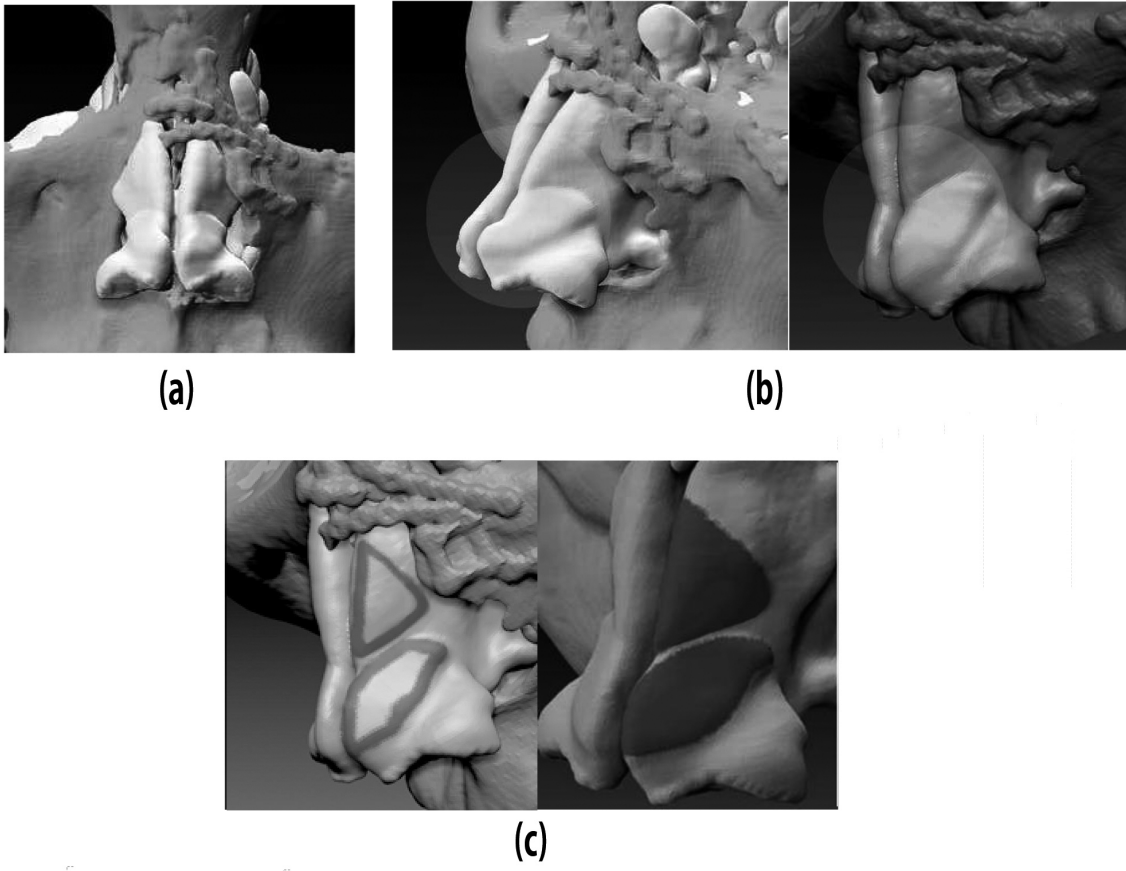

FIG. 6

IDENTICAL TO ACTUAL ANATOMICAL STRUCTURE



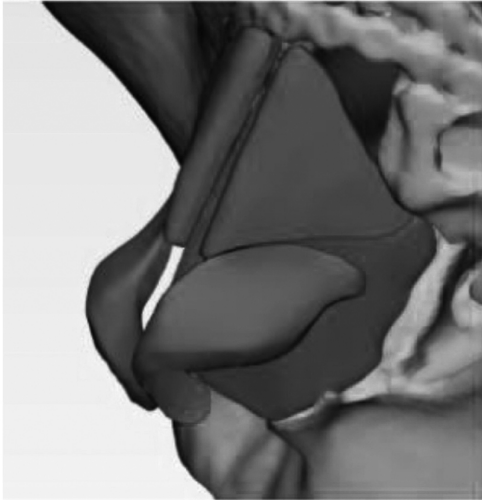

(a)



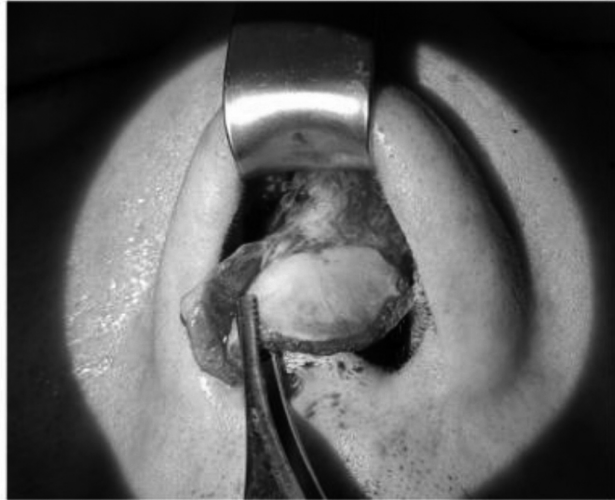

(b)

FIG. 7

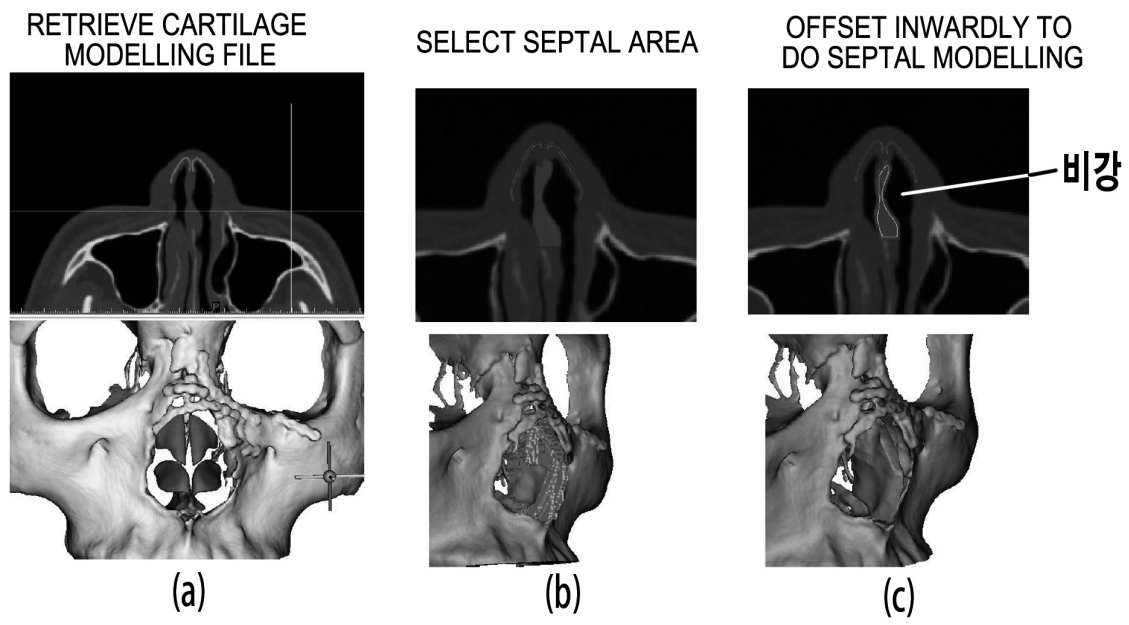

FIG. 8

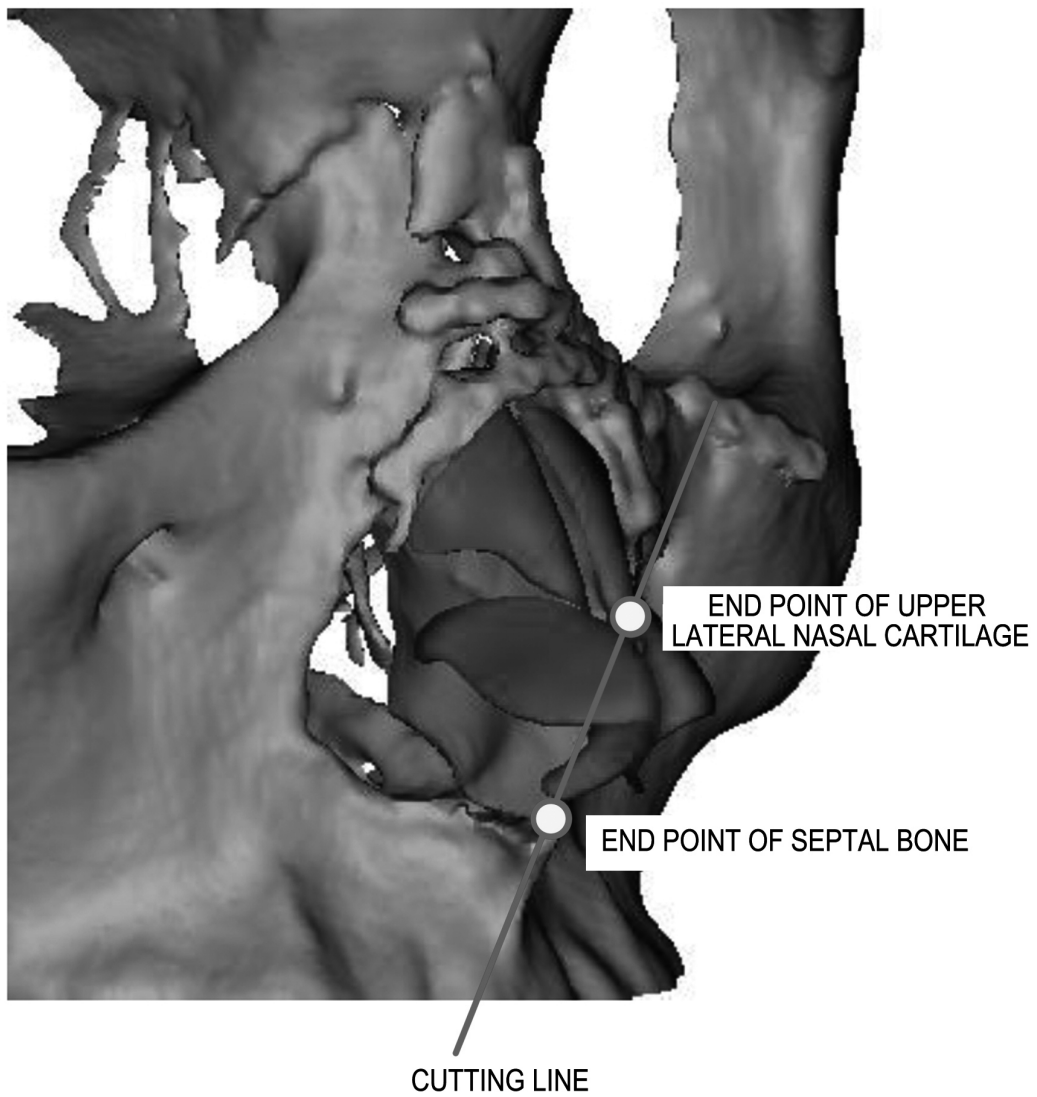

FIG. 9



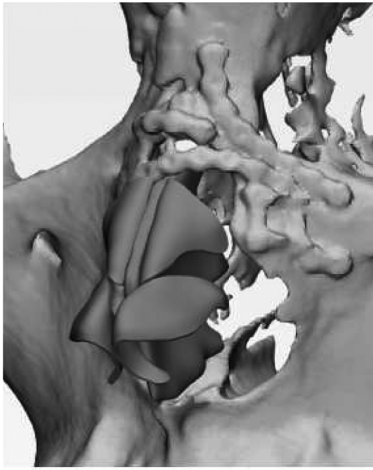

(a)



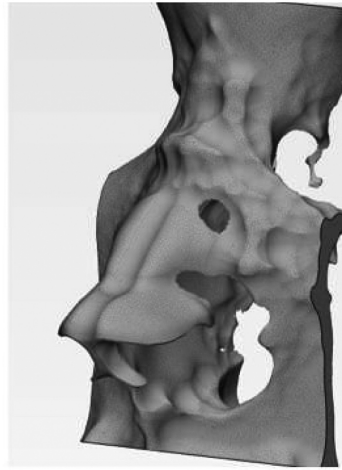

(b)



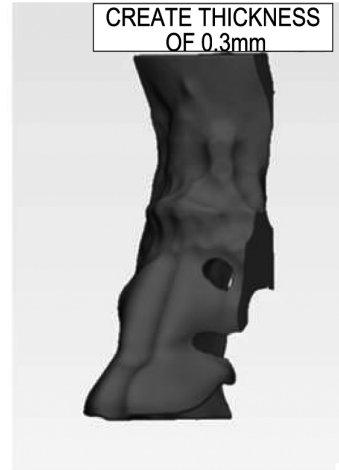

(c)

FIG. 10

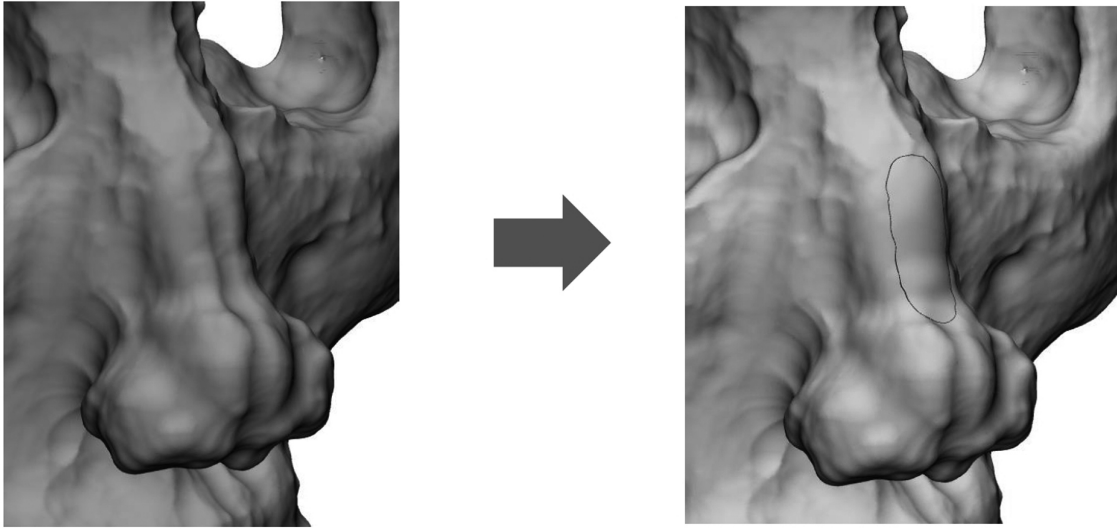

FIG. 11

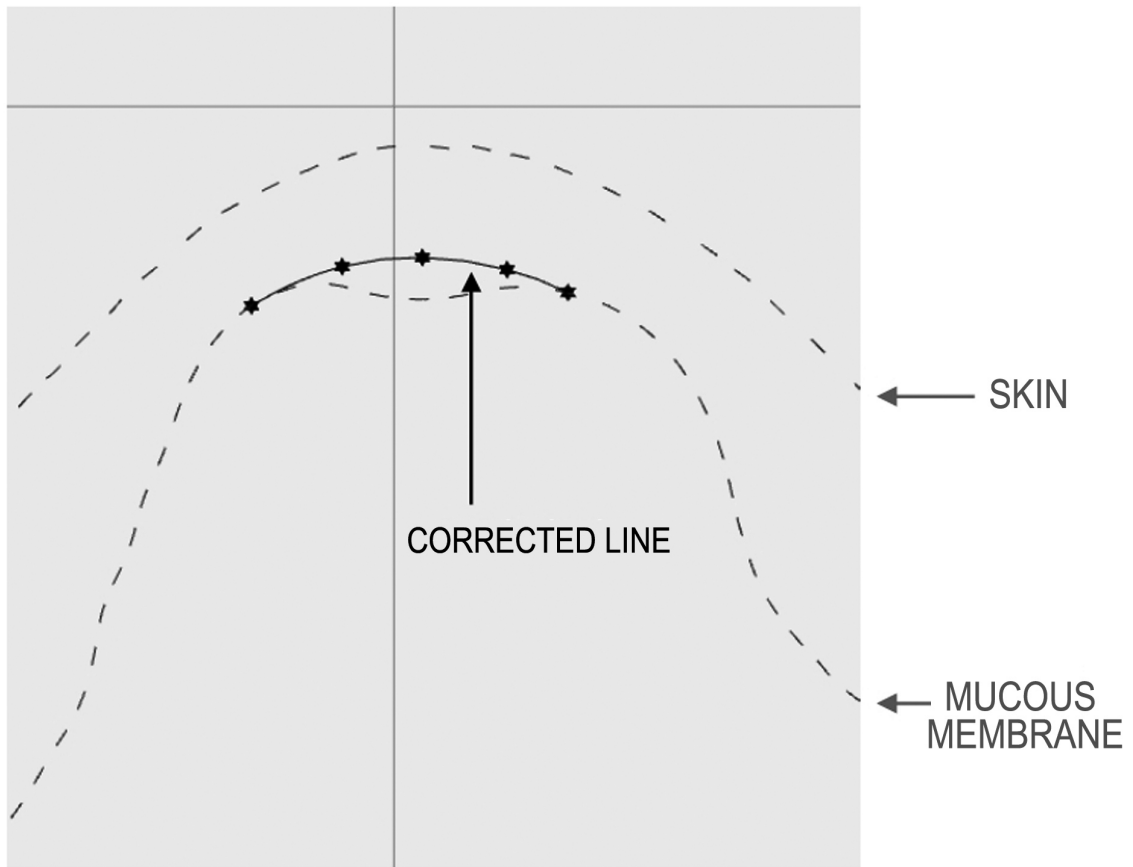

FIG. 12

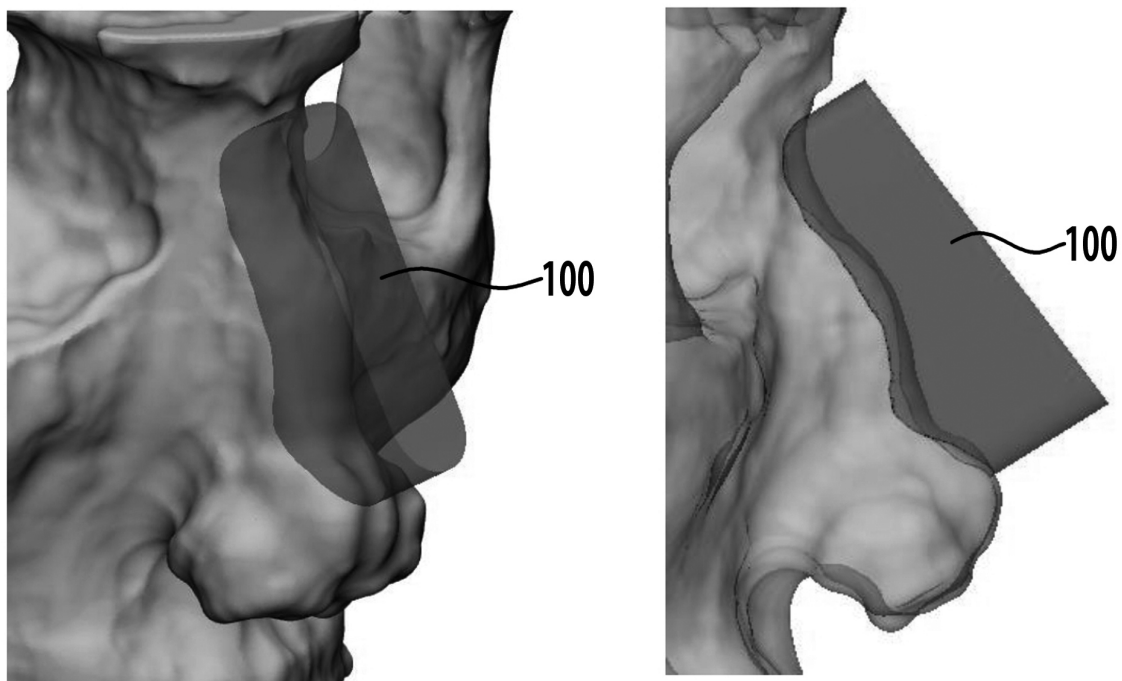

FIG. 13

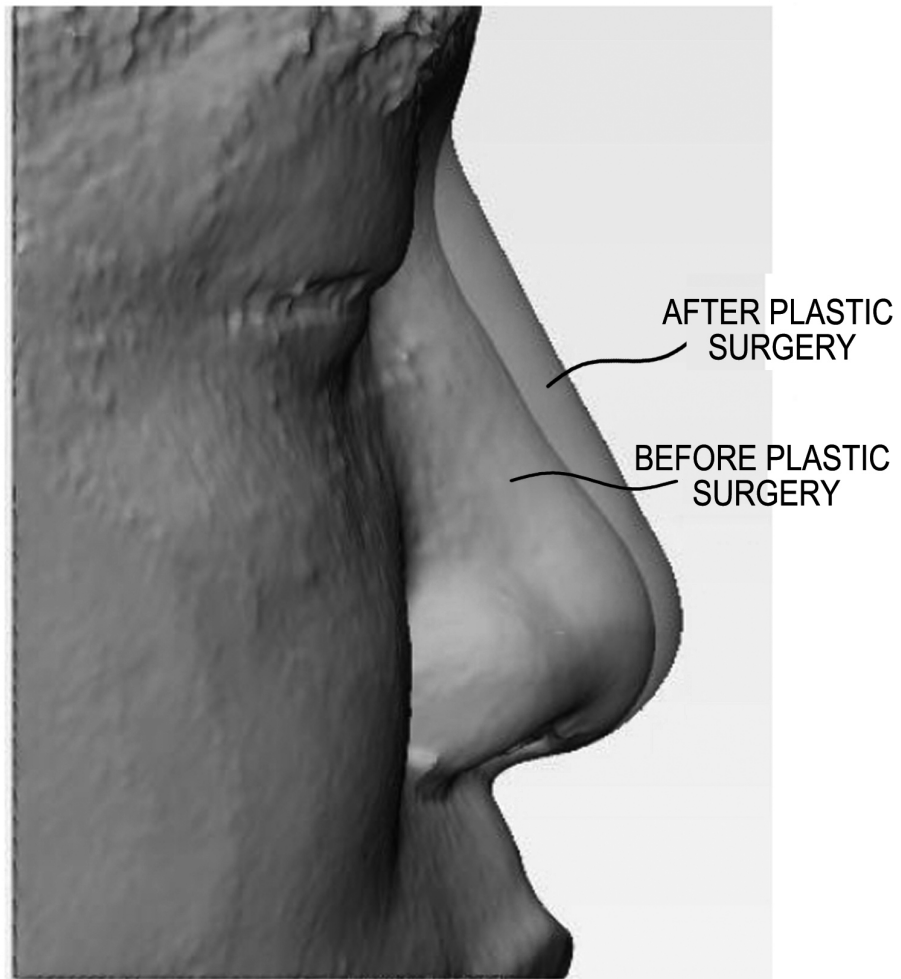

FIG. 14

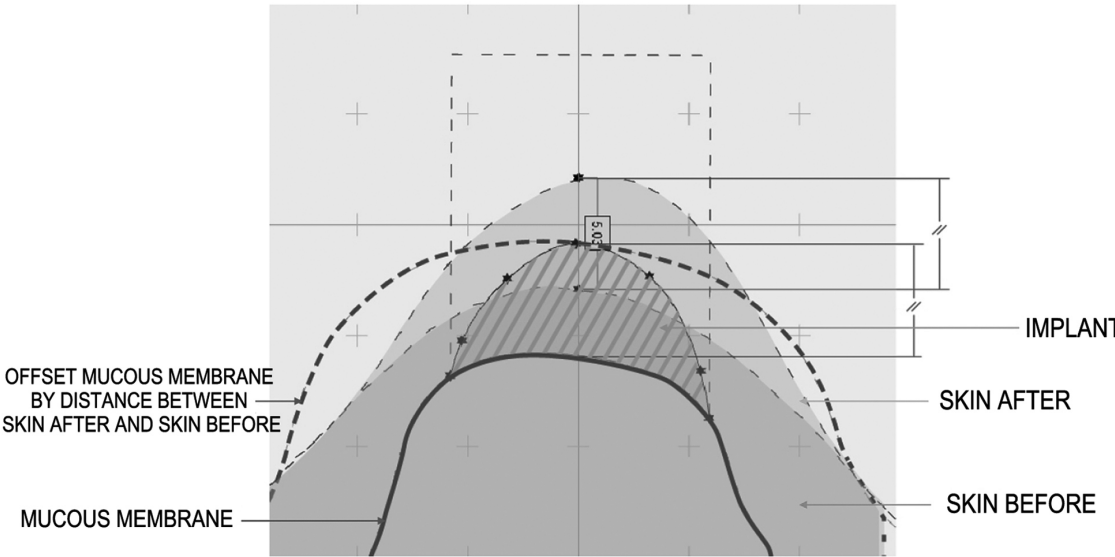

FIG. 15

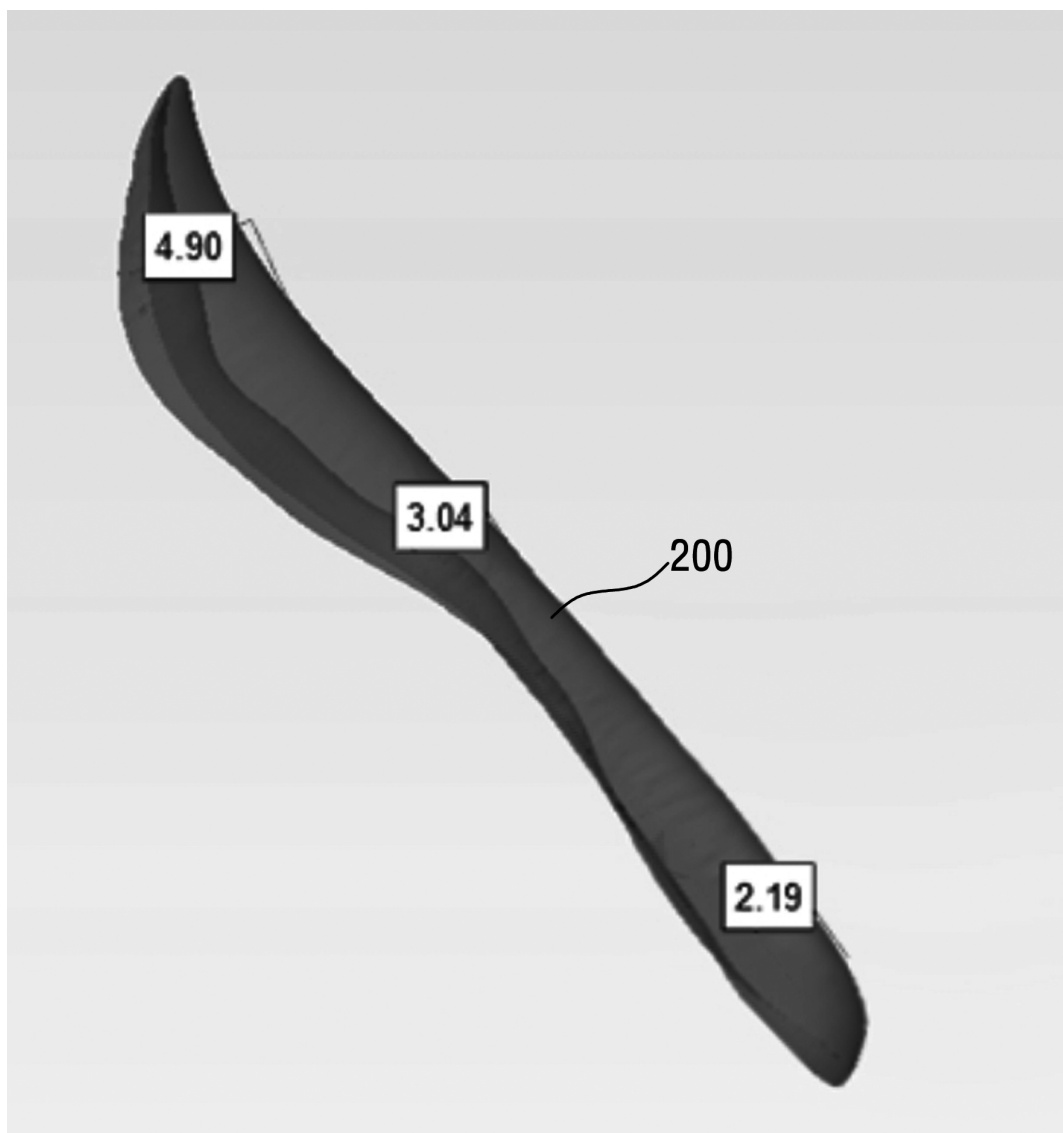

FIG. 16

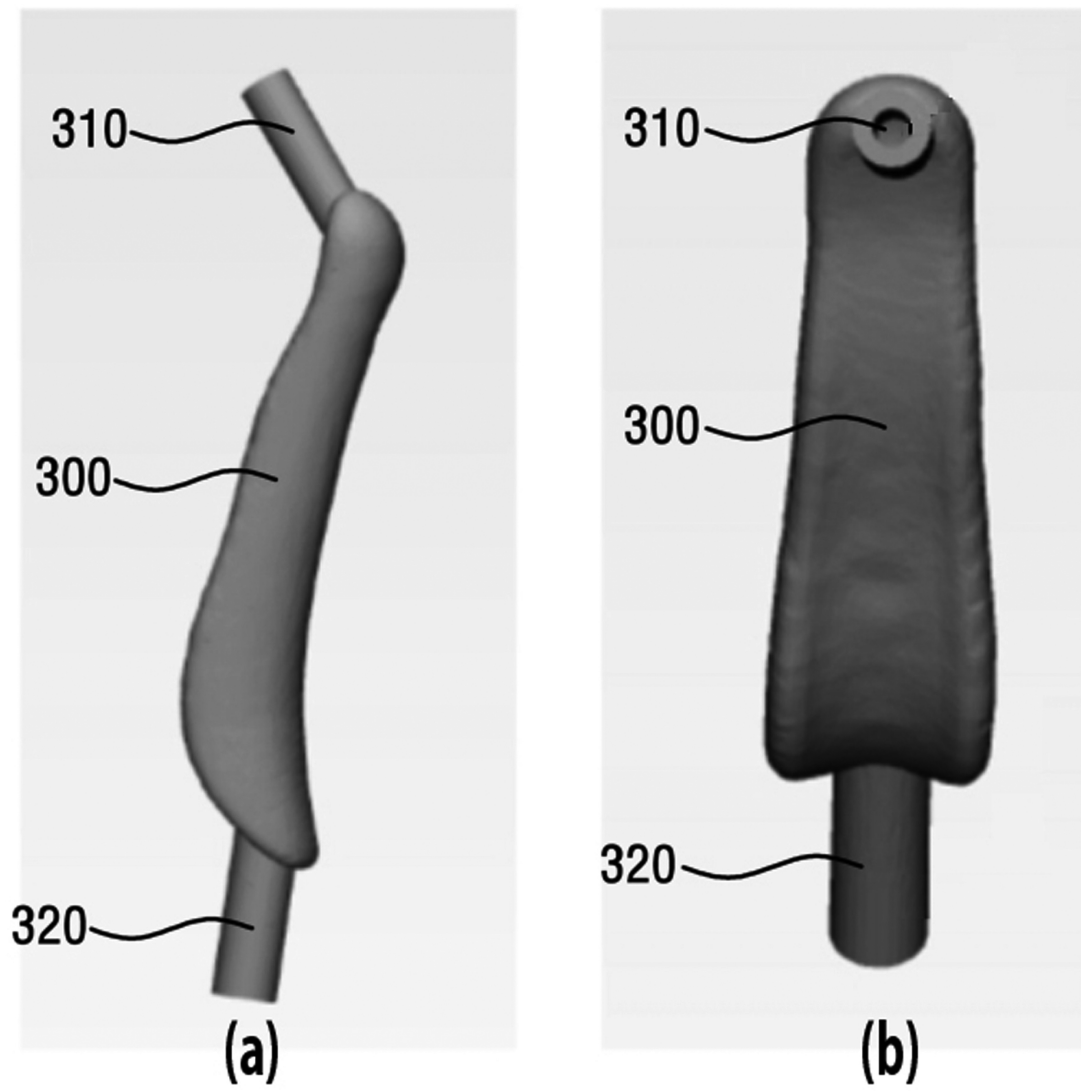

FIG. 17



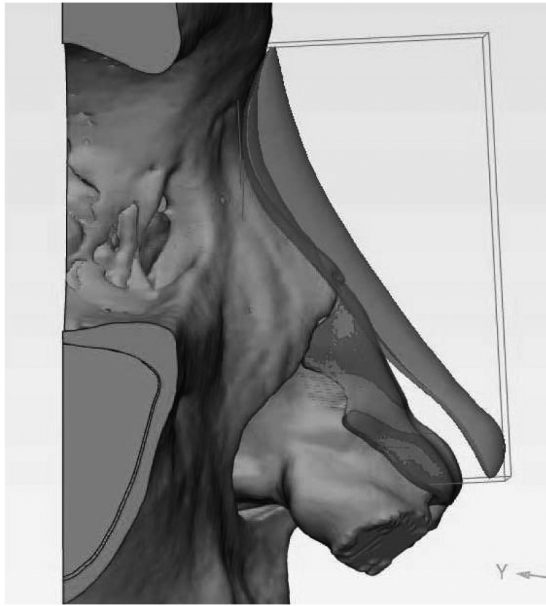

(a)



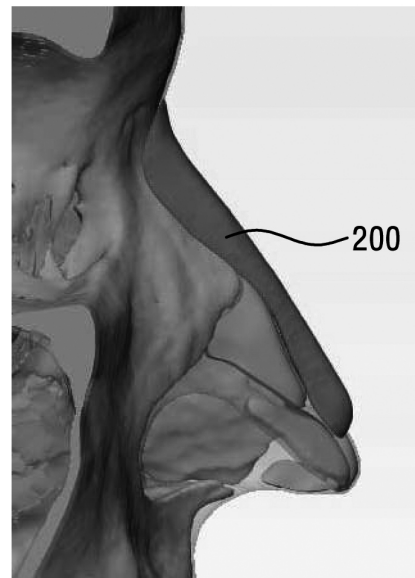

(b)