

FIG. 1

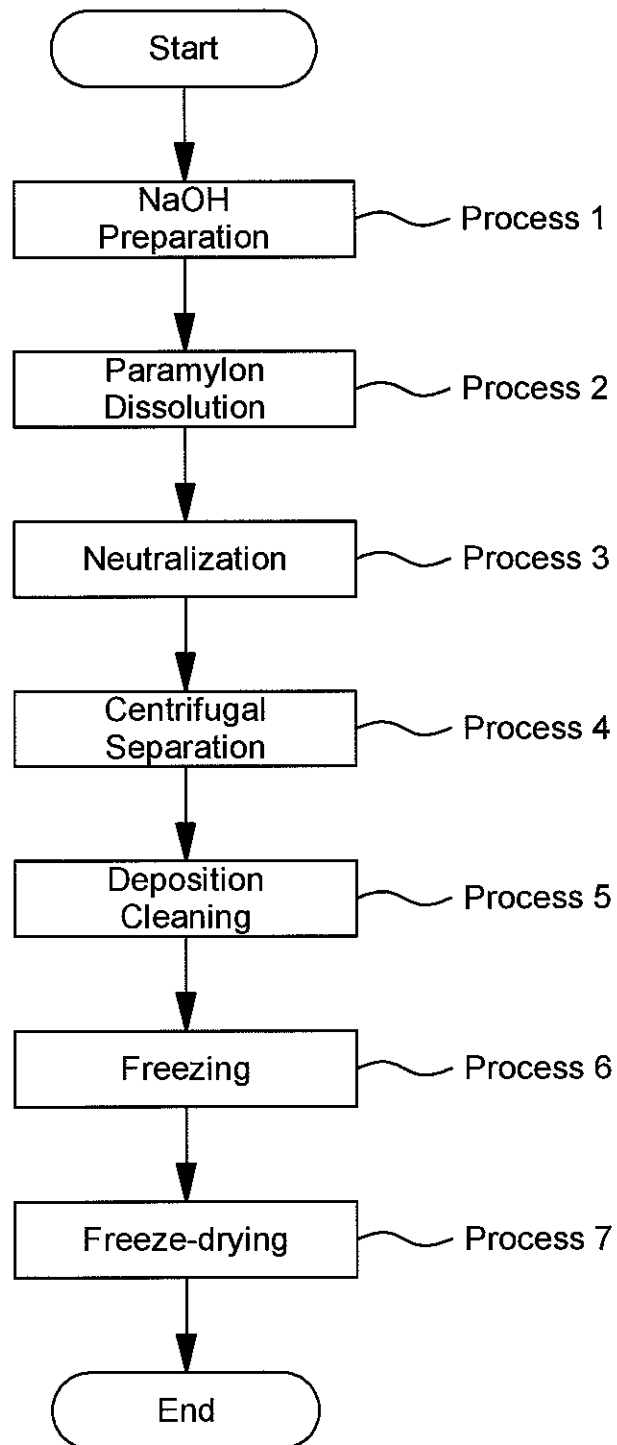

FIG. 2

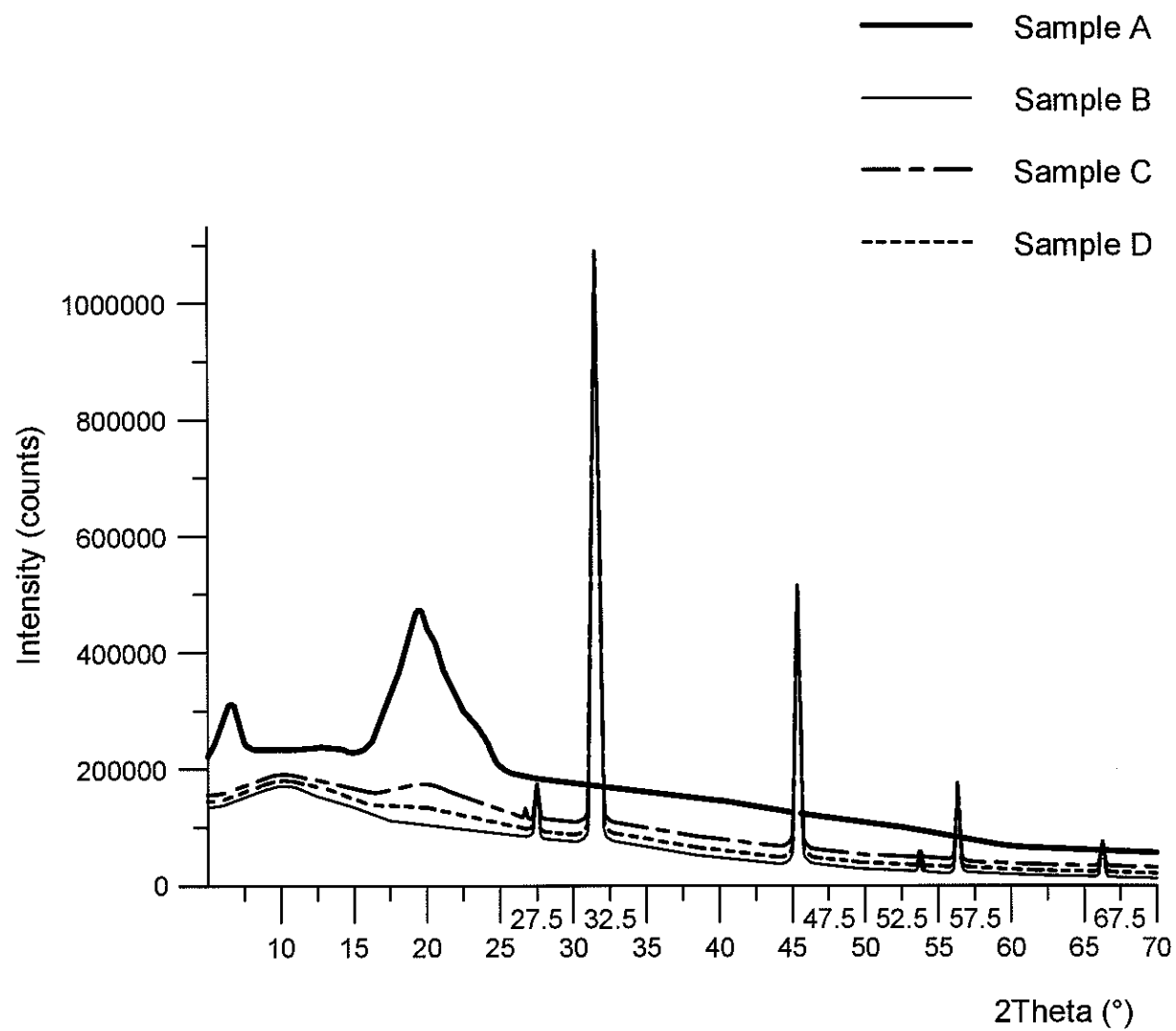

FIG. 3

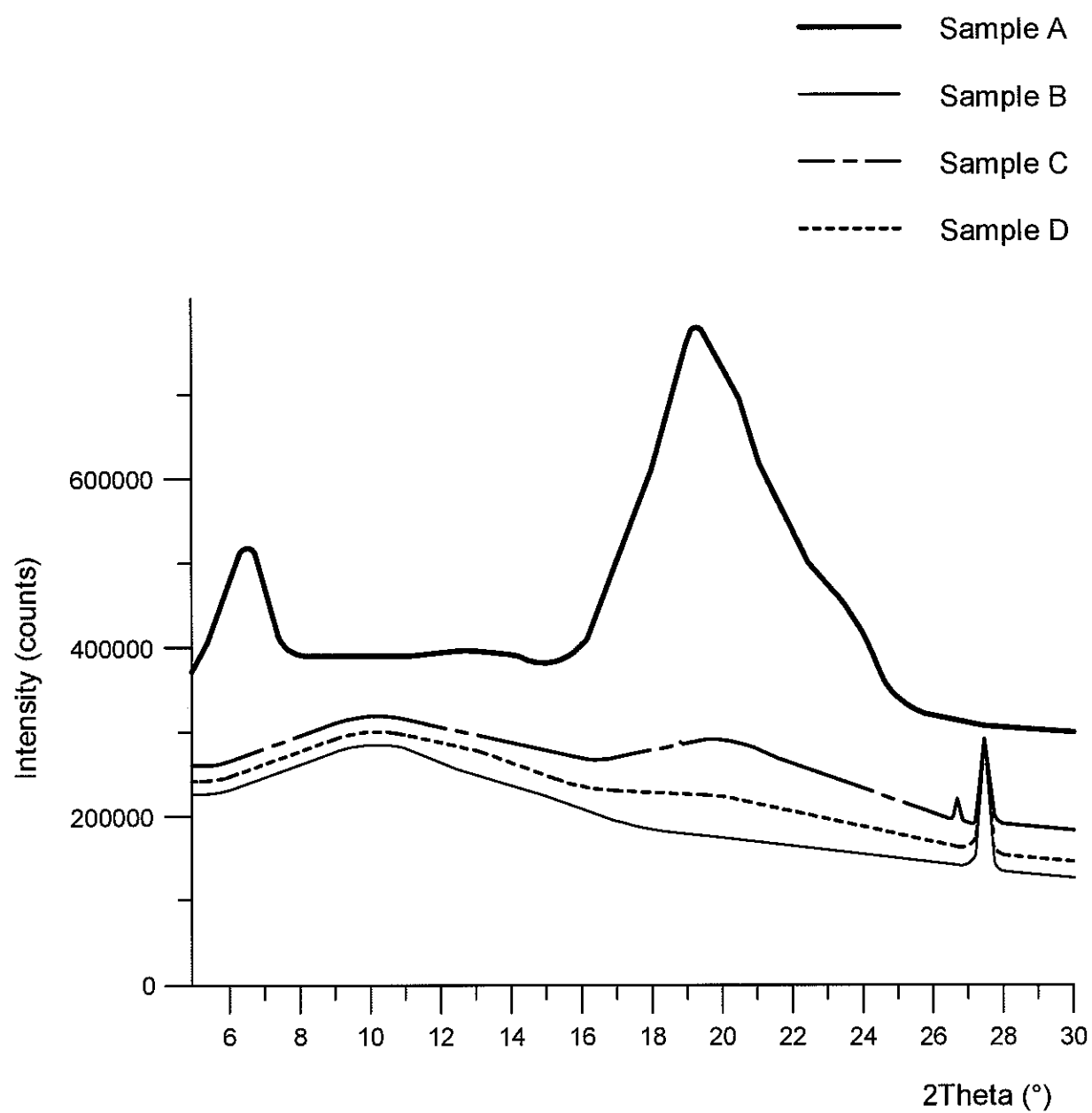

FIG. 4

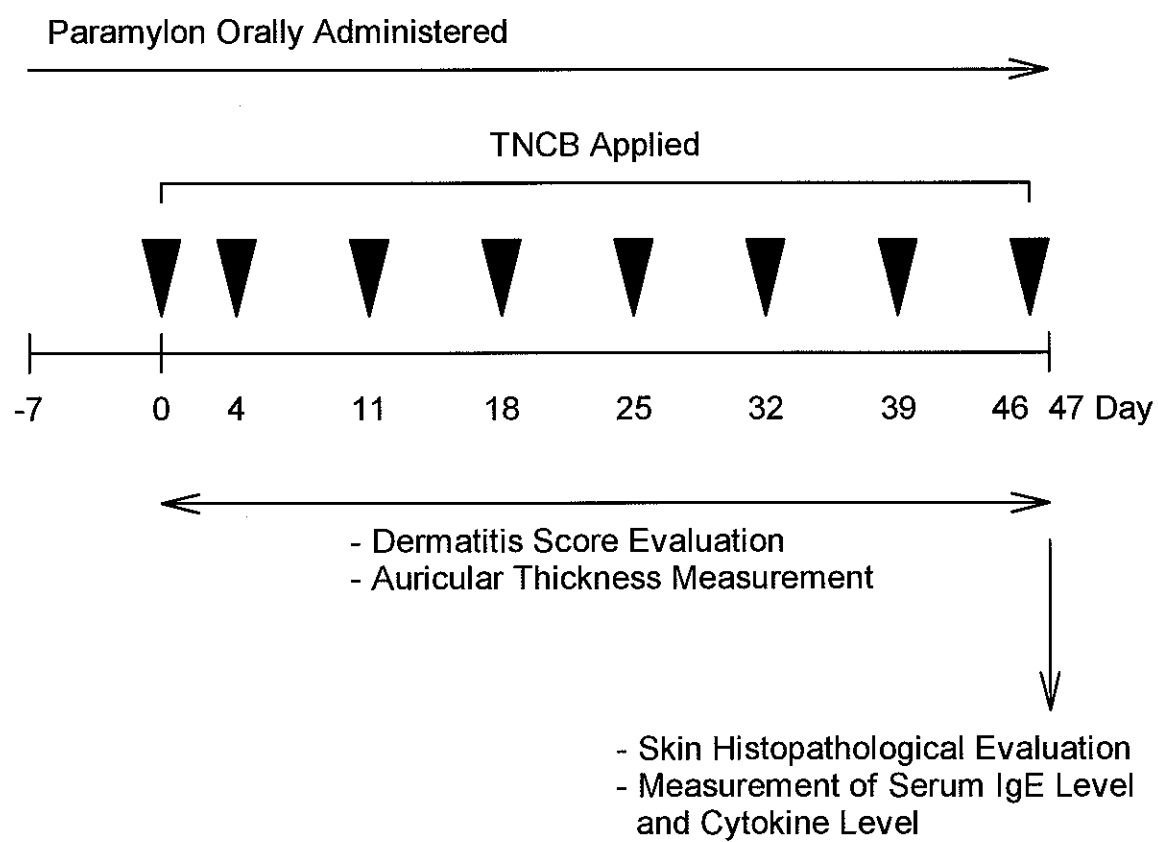

FIG. 5

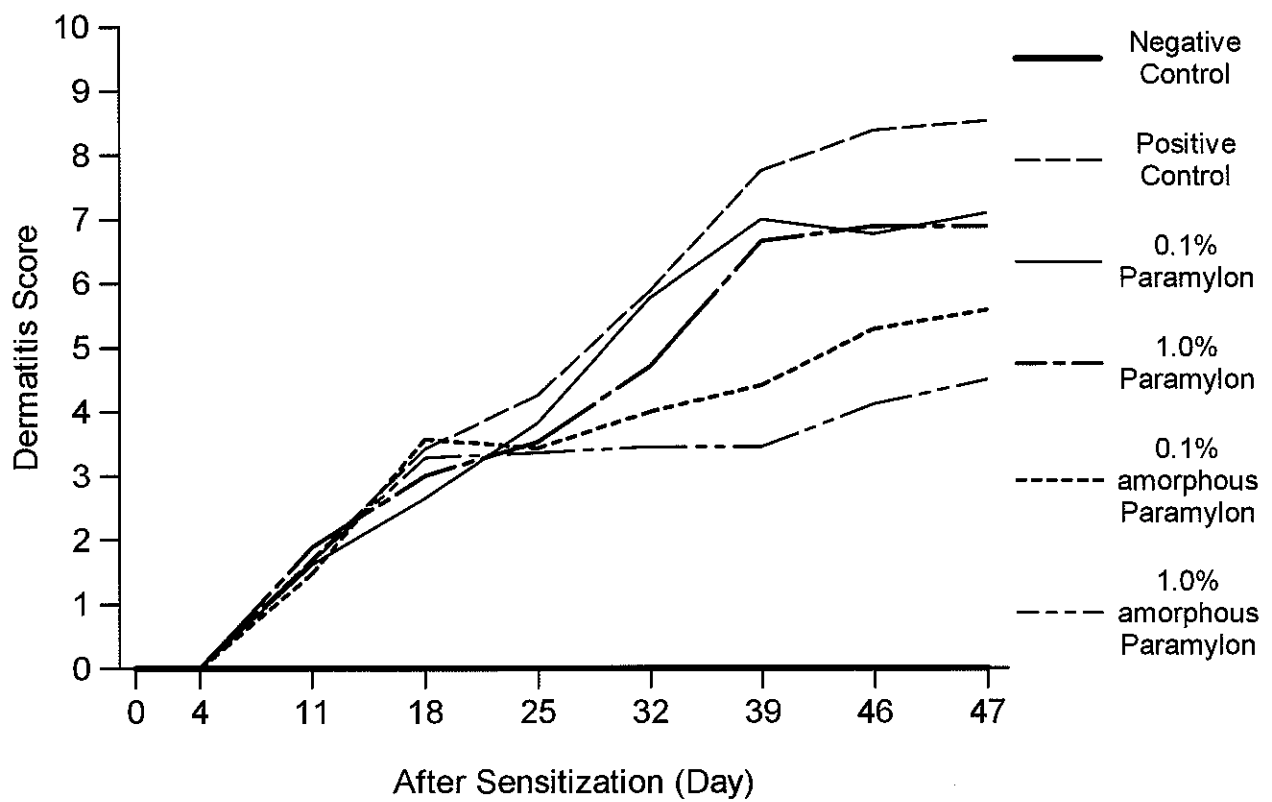

FIG. 6

Effects of Paramylon on TNCB-induced Dermatitis

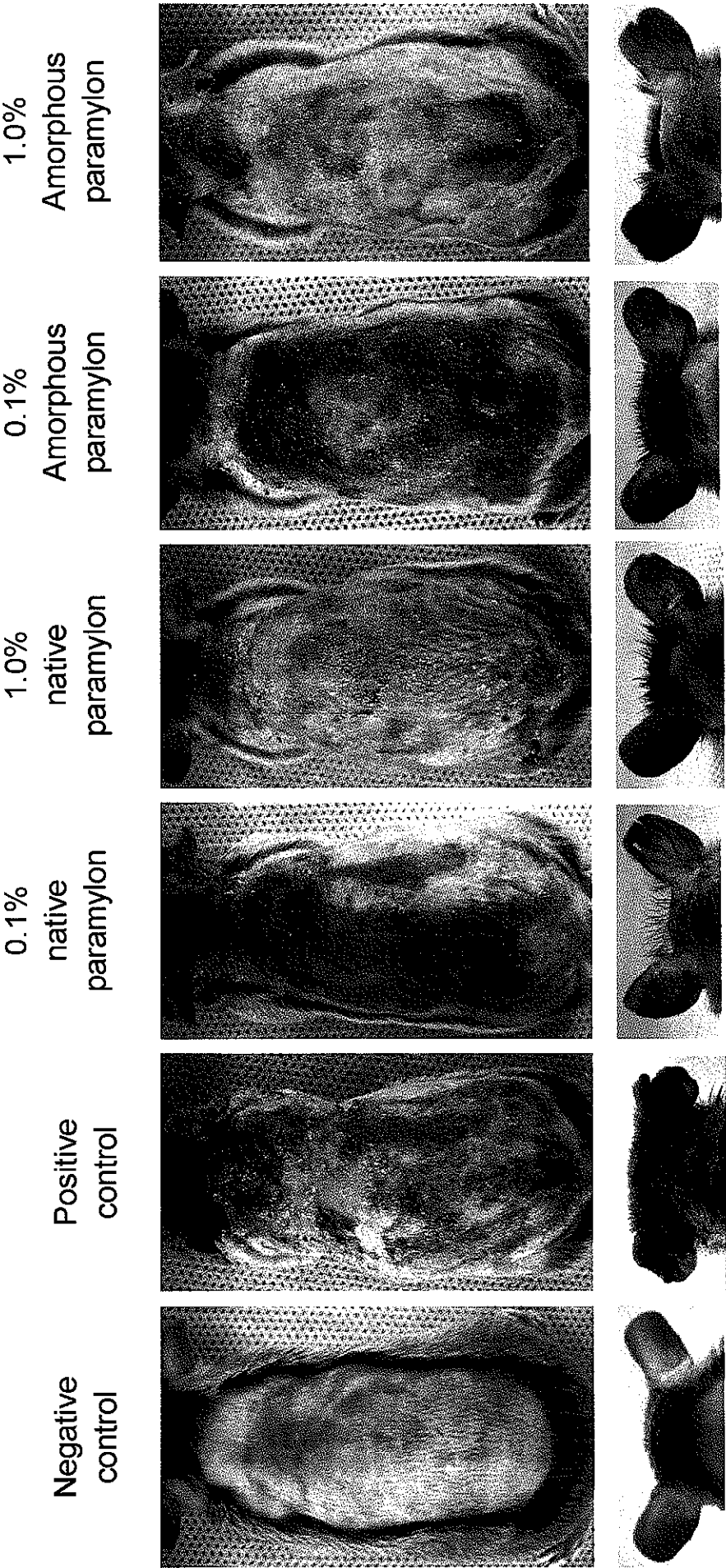

FIG. 7



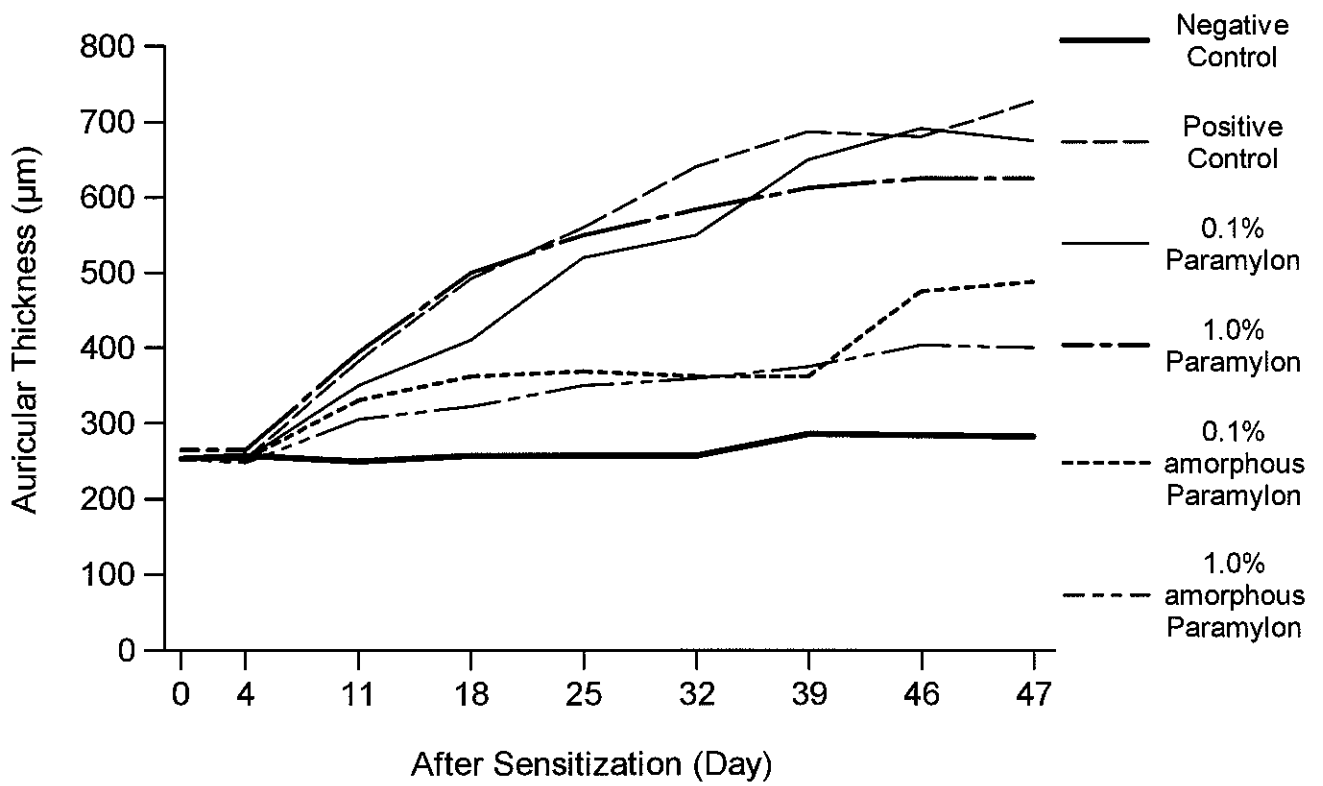

Histopathological Properties of Auricular Skin

FIG. 8

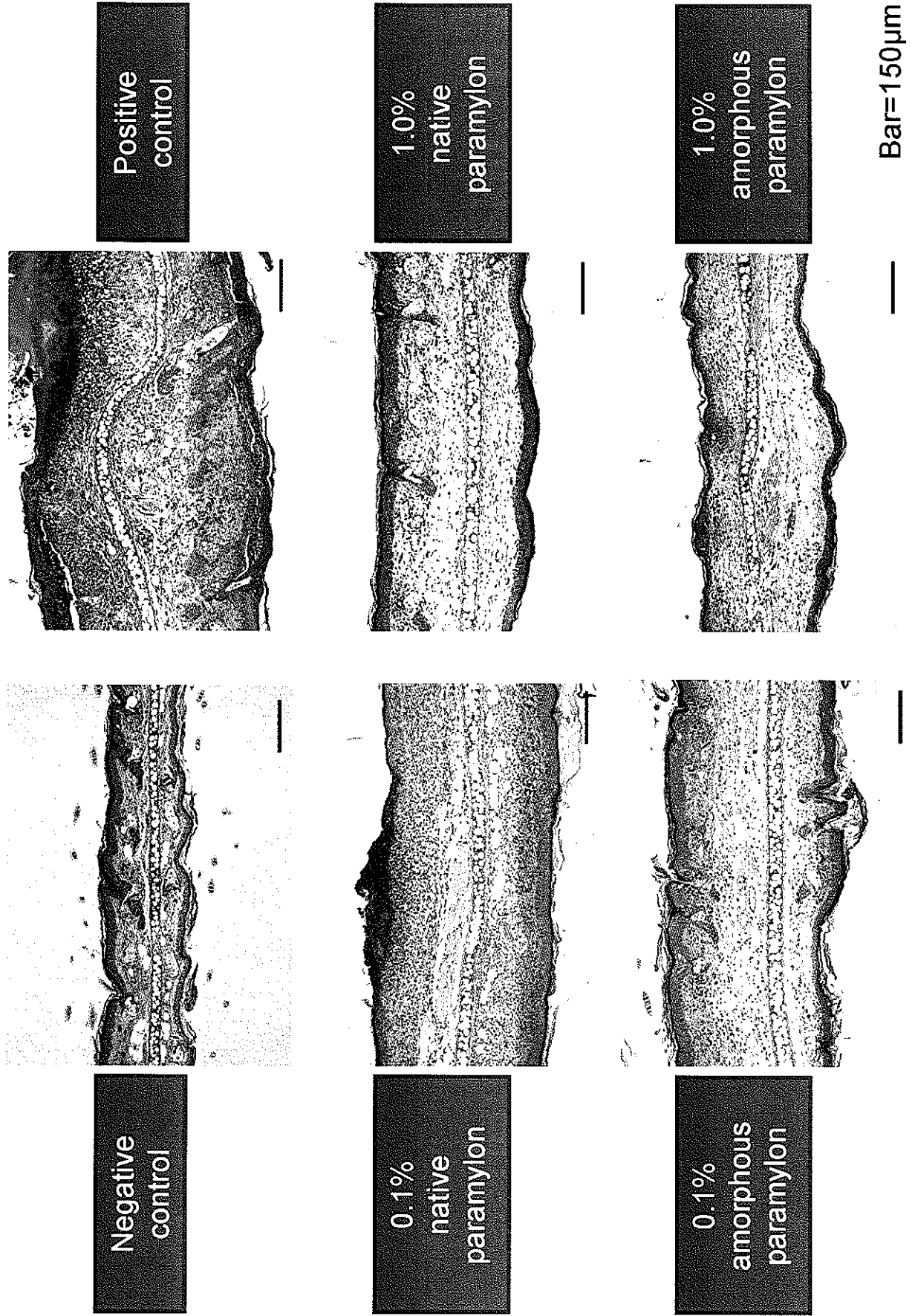

FIG. 9

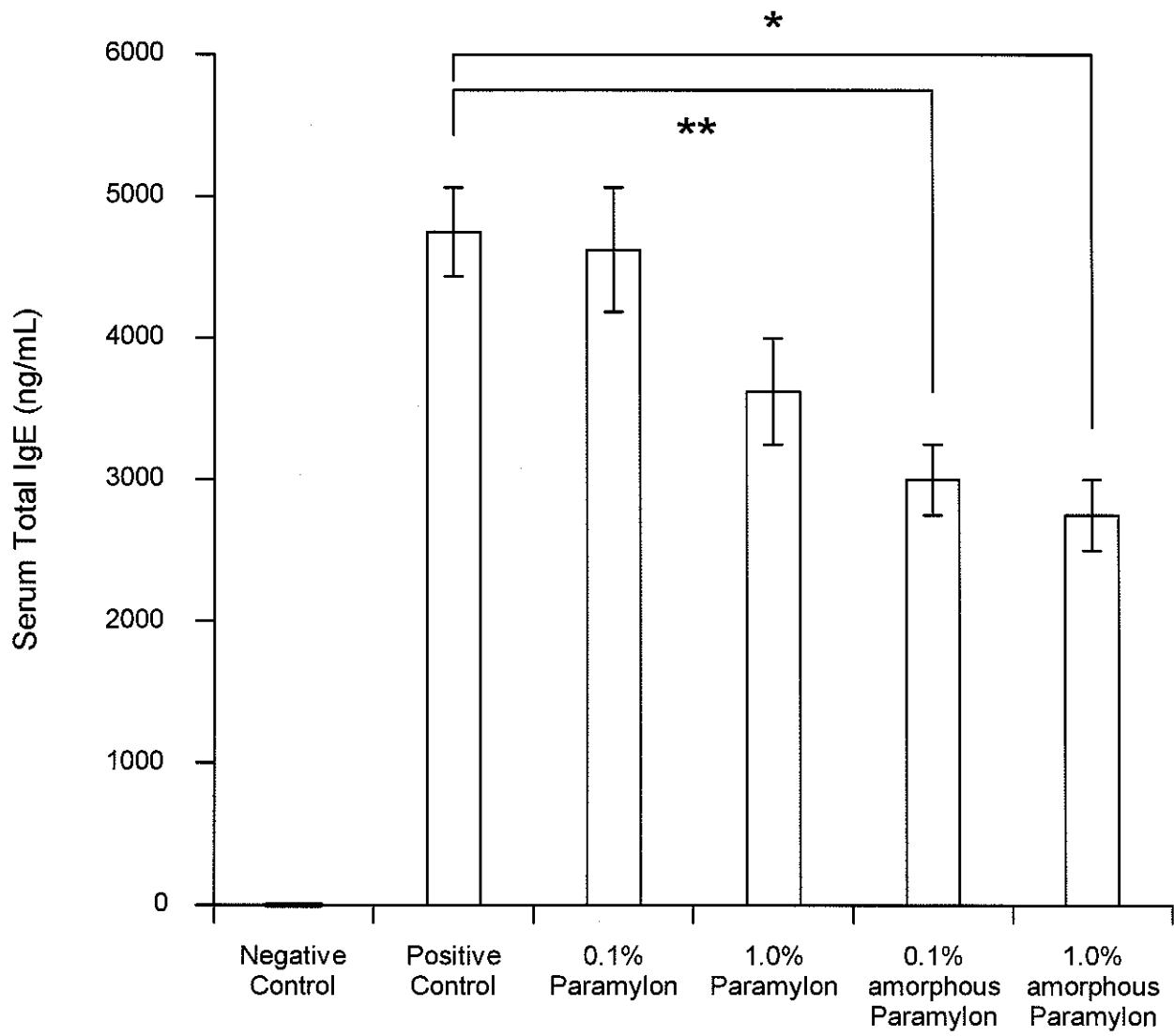

* $p < 0.05$

** $p < 0.05$

FIG. 10



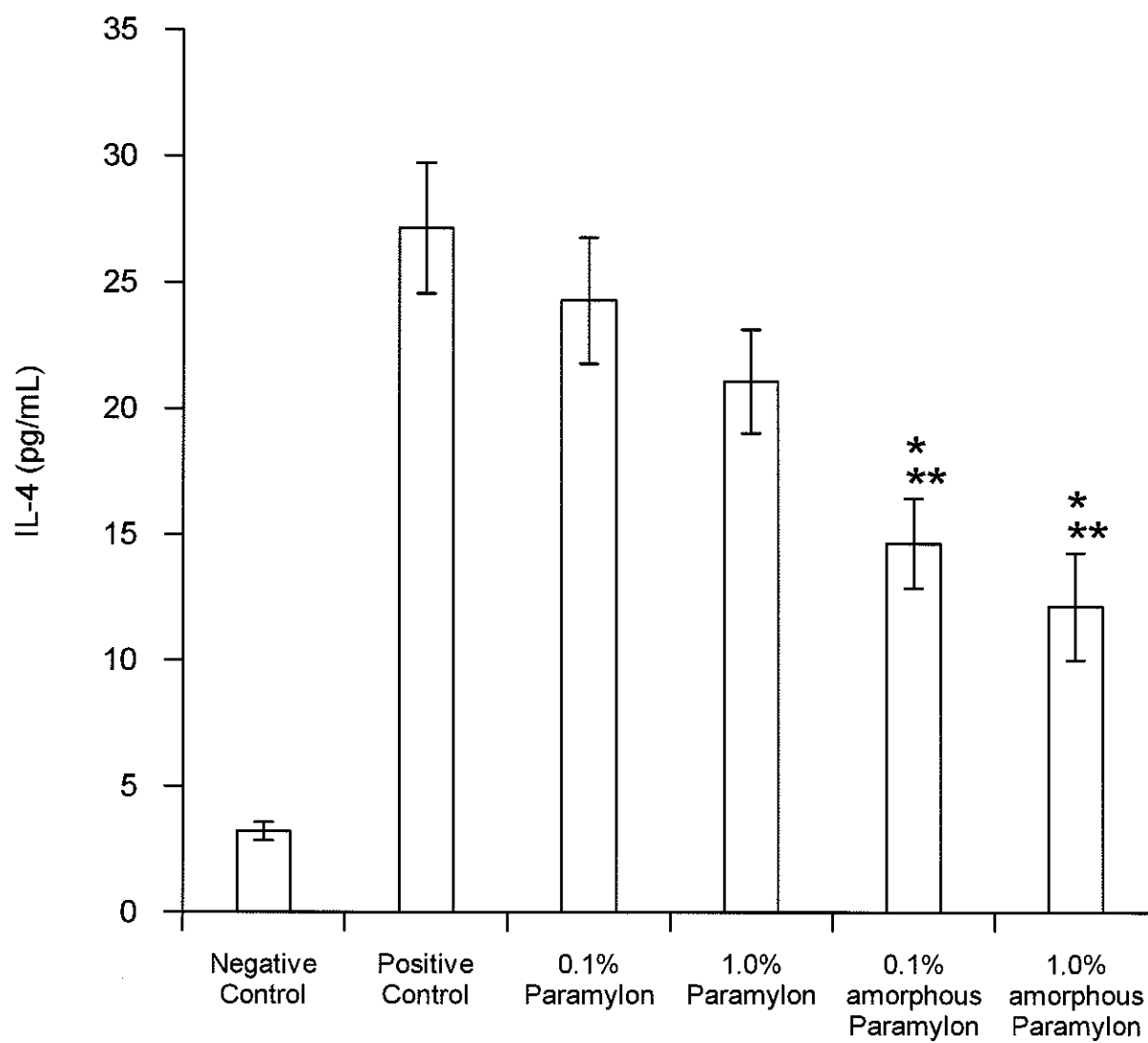

* Significantly different from positive control group ($p < 0.05$)

** Significantly different from 0.1% control group ($p < 0.05$)

FIG. 11

