

FIG. 1

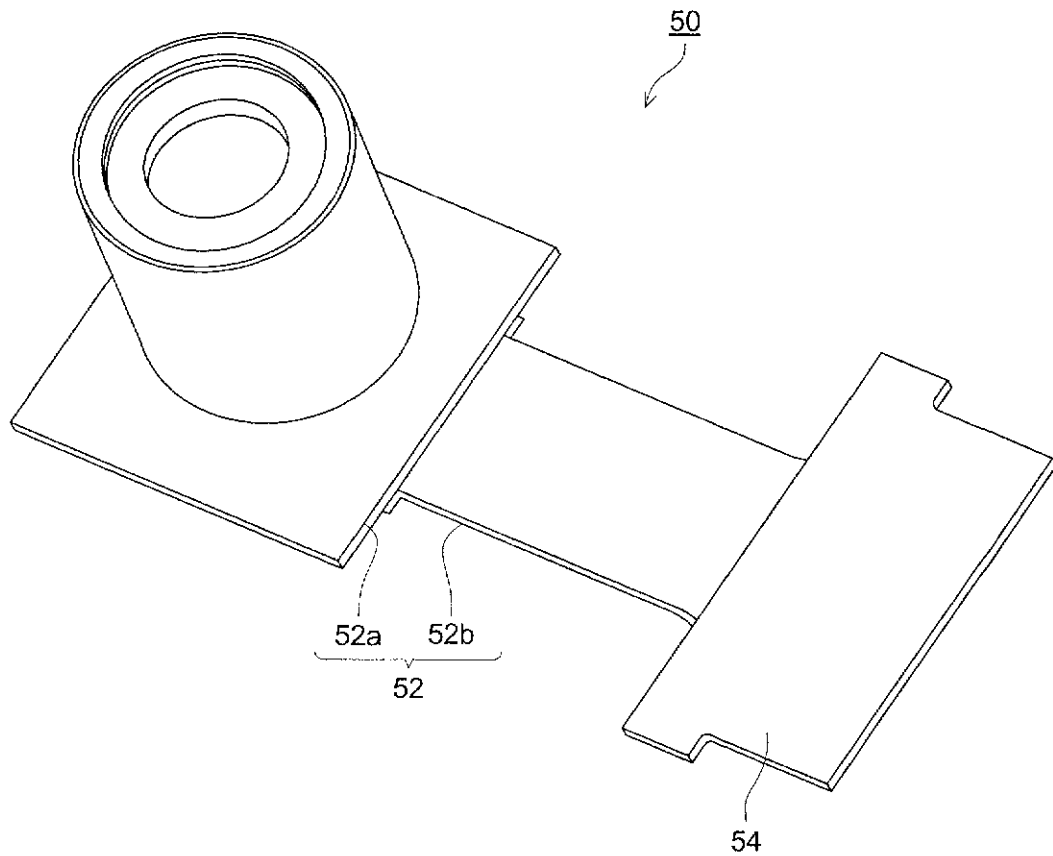

FIG. 2

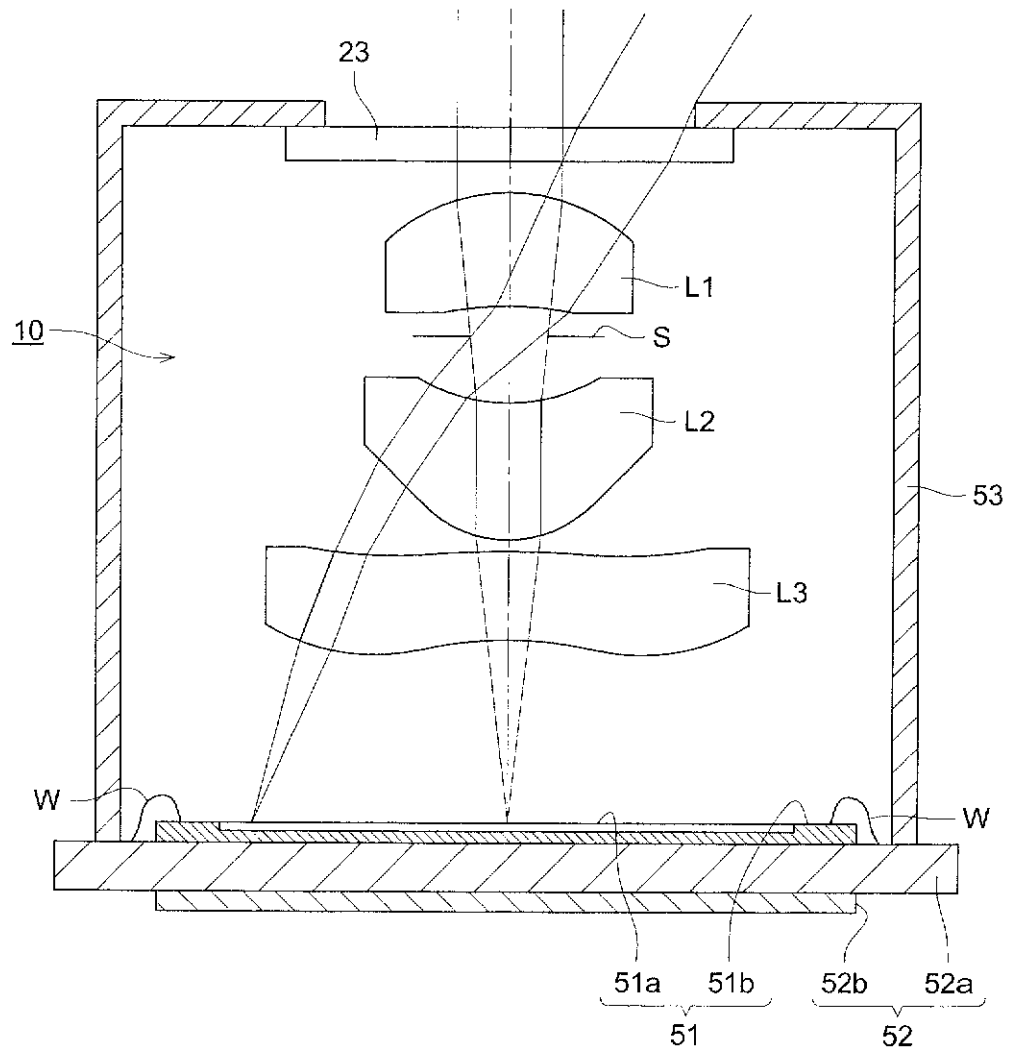

FIG. 3 (b)

FIG. 3 (a)

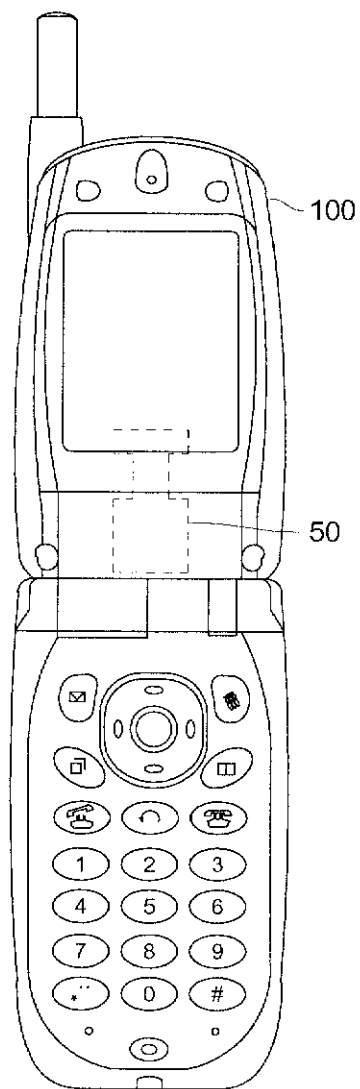

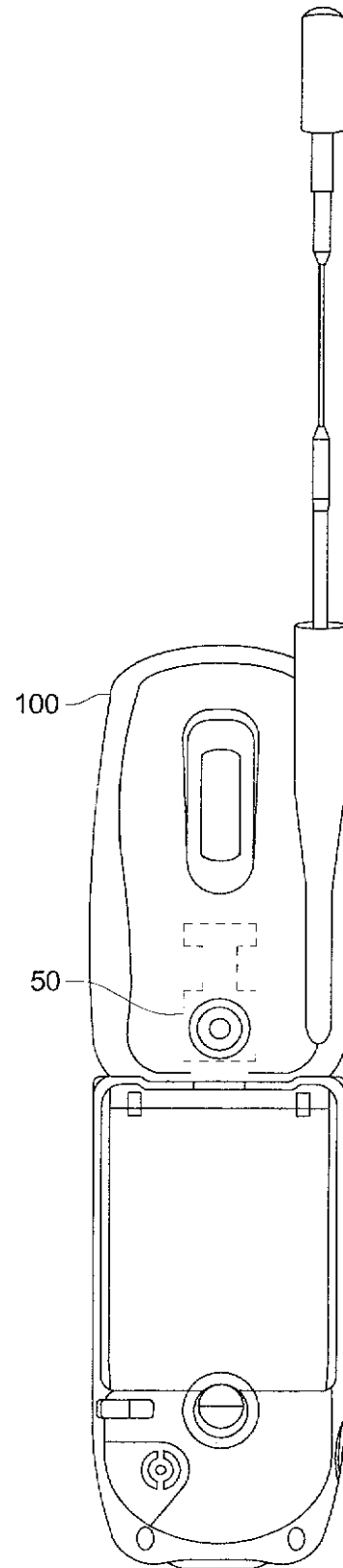

FIG. 4

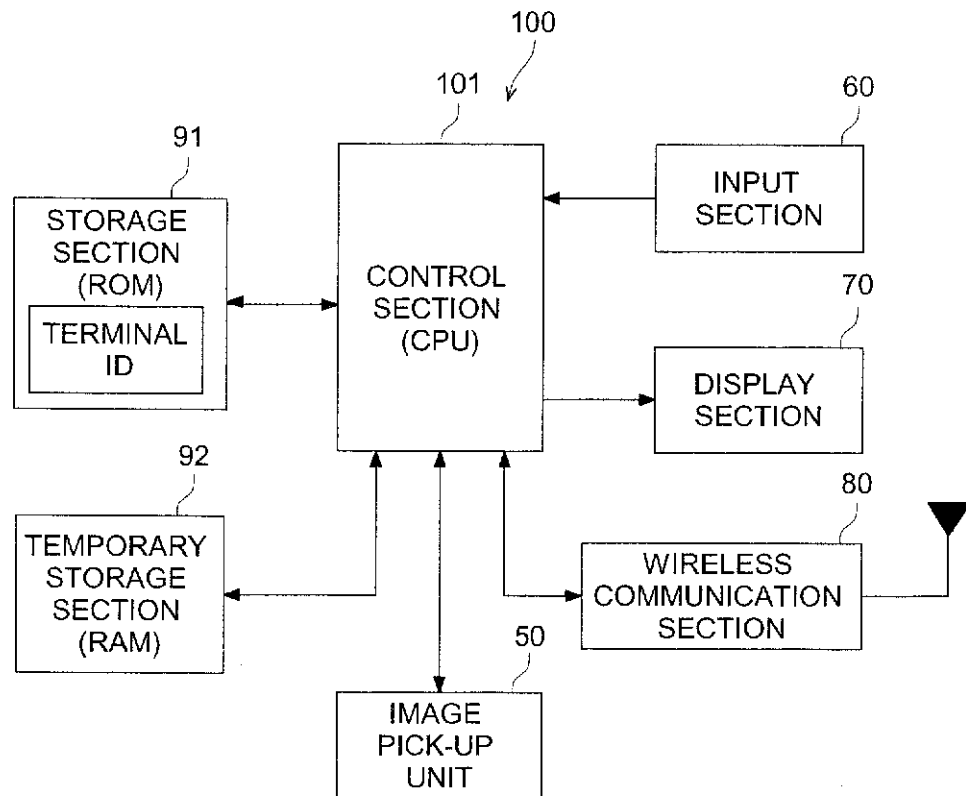

FIG. 5

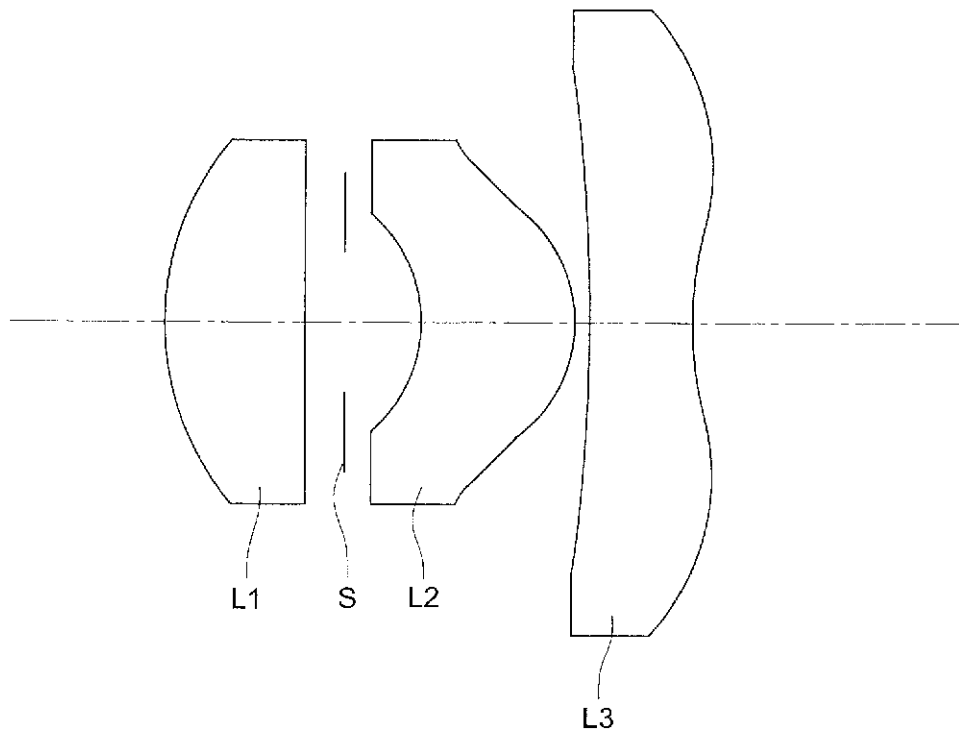

FIG. 6 (a)

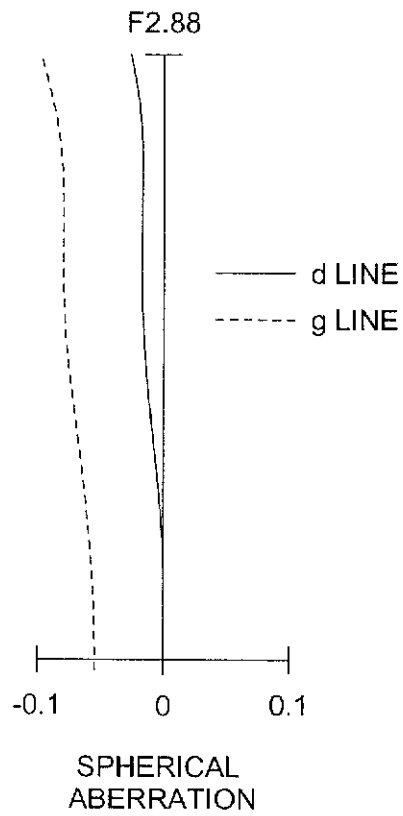

FIG. 6 (b)

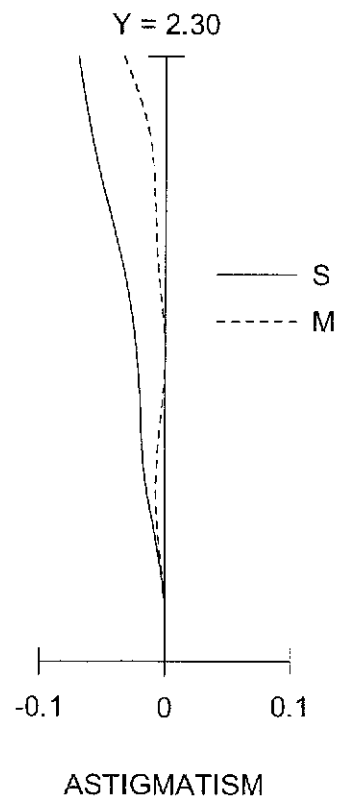

FIG. 6 (c)

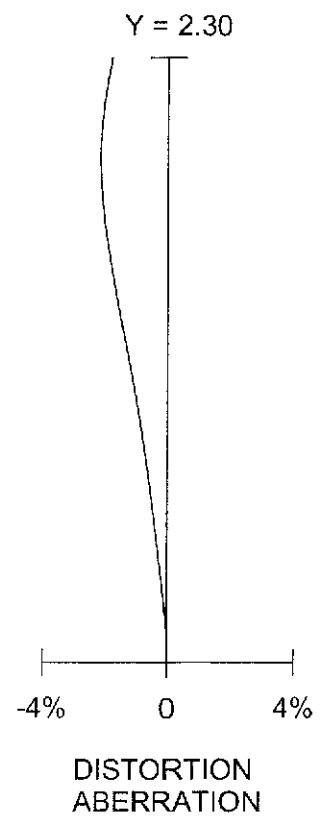

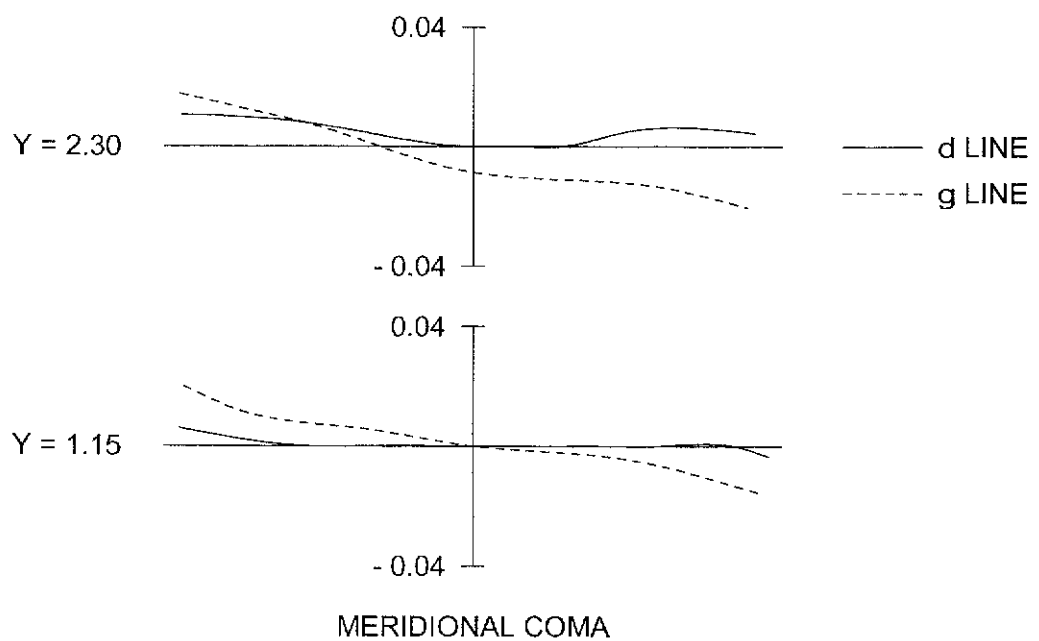

FIG. 7

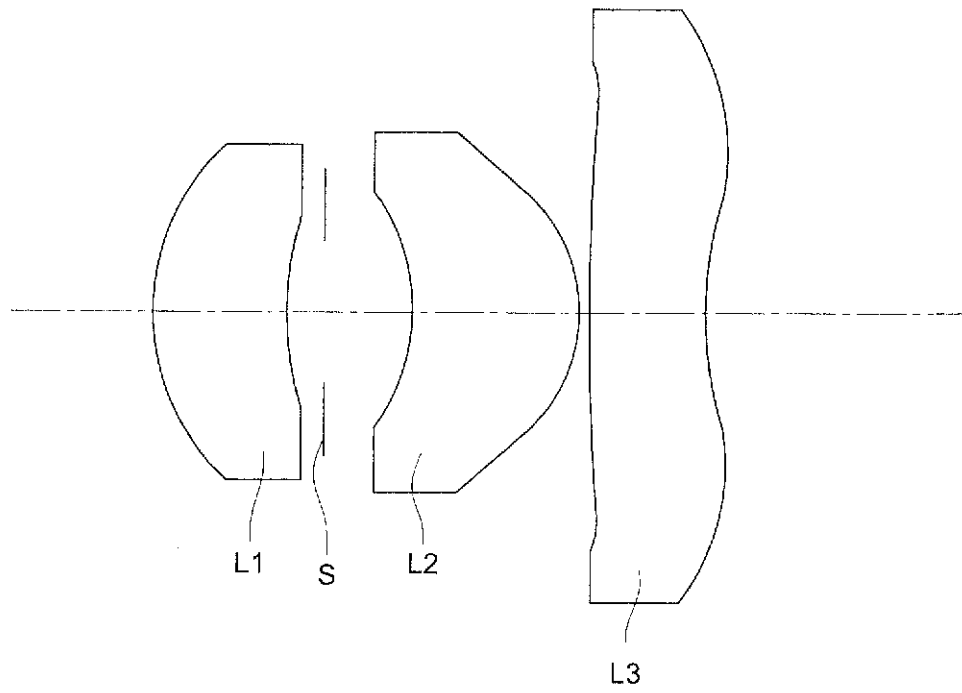

FIG. 8 (a)

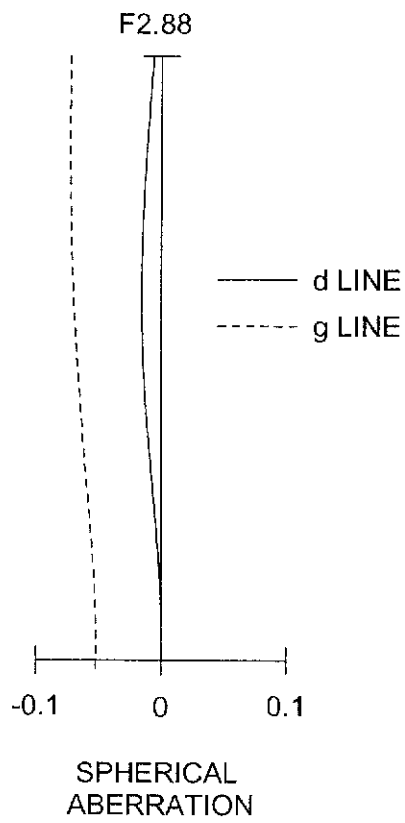

FIG. 8 (b)

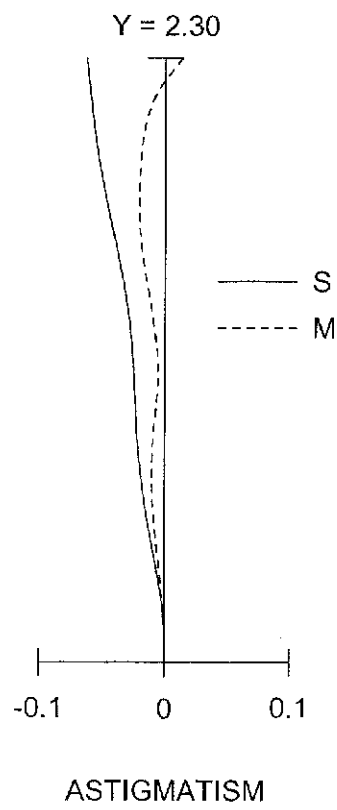

FIG. 8 (c)

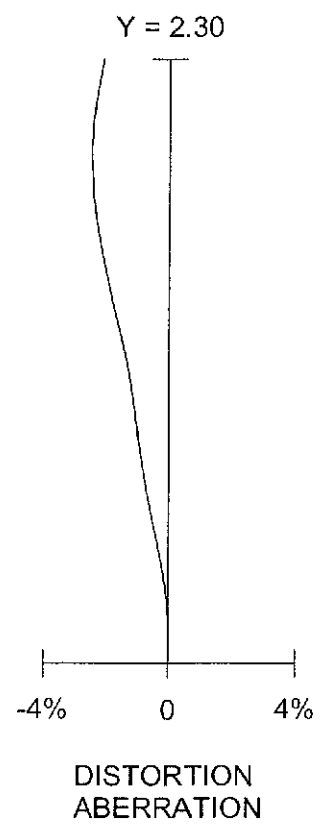

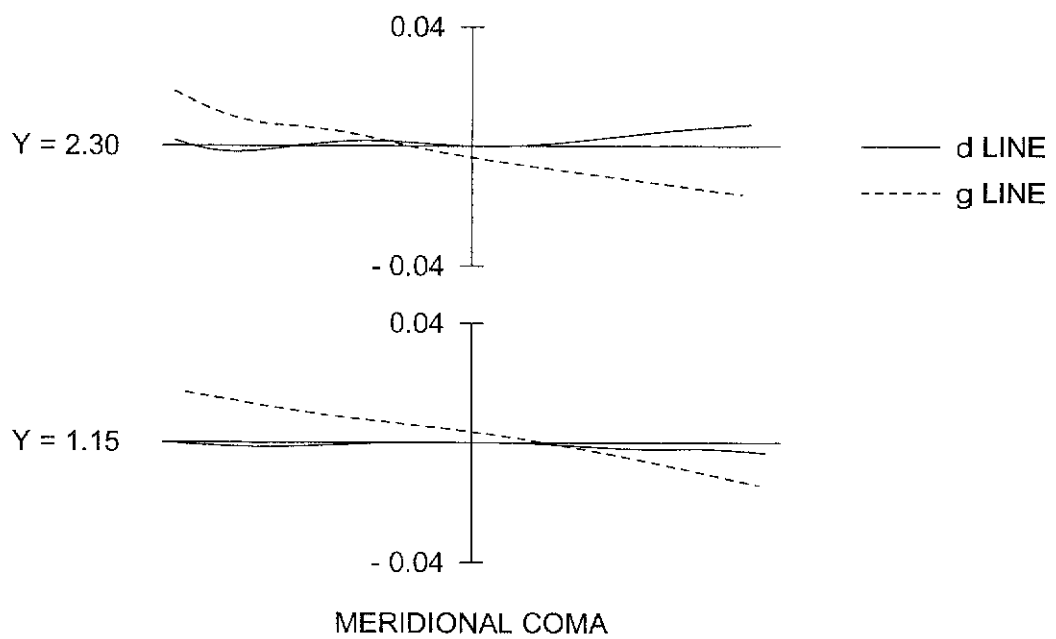

FIG. 9

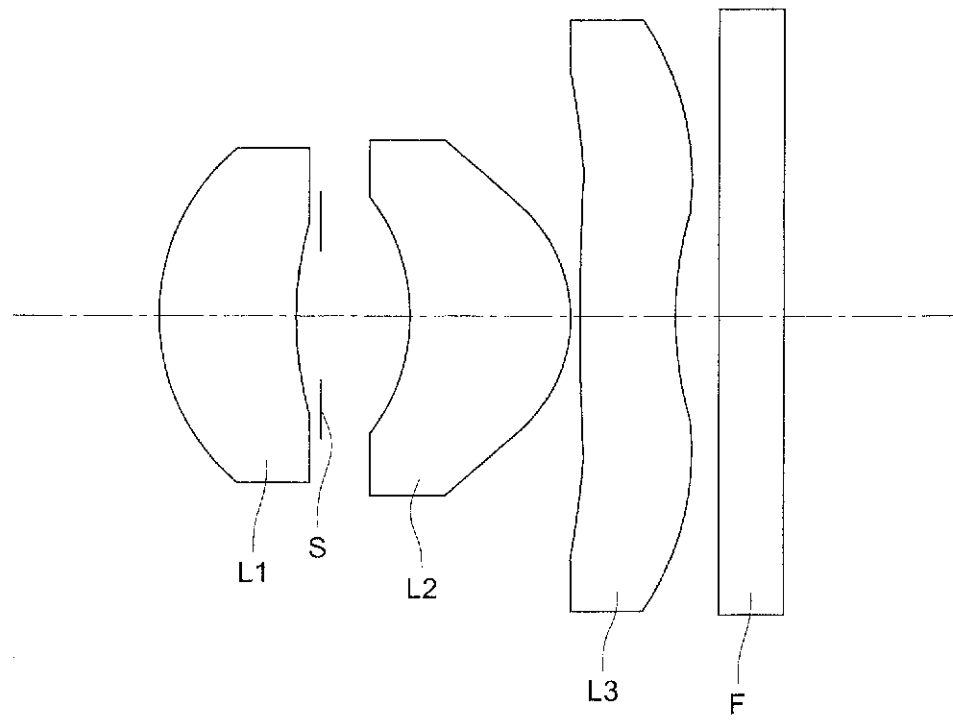

FIG. 10 (a)

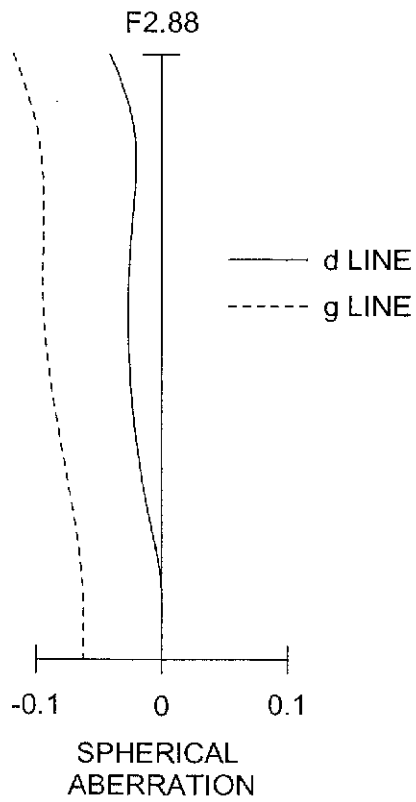

FIG. 10 (b)

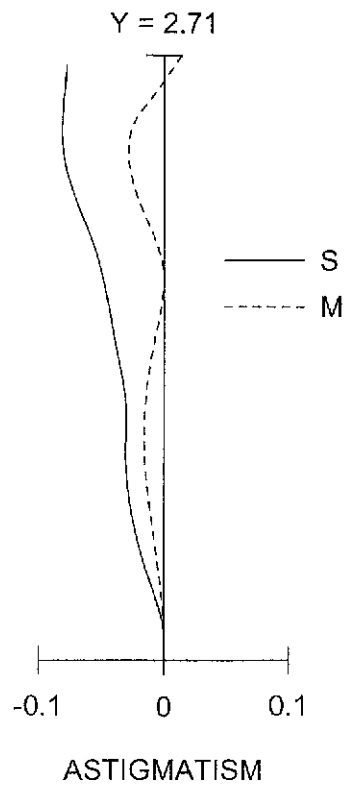

FIG. 10 (c)

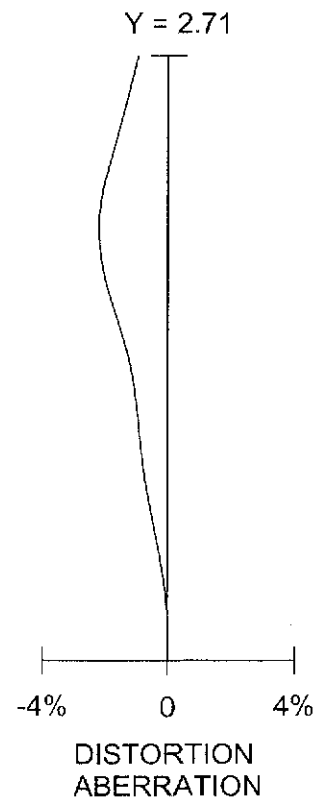

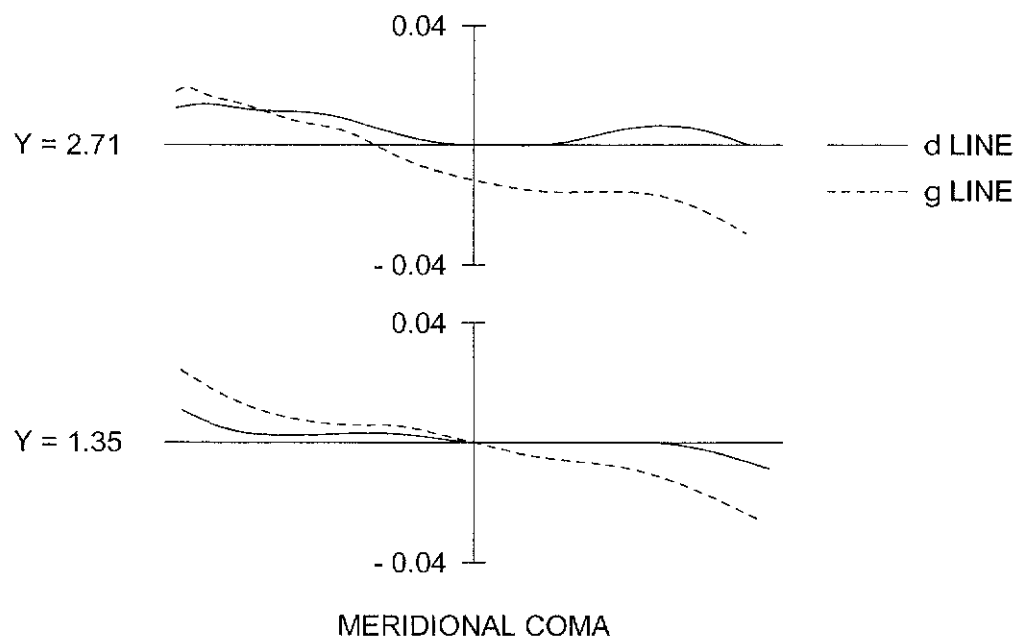

FIG. 11

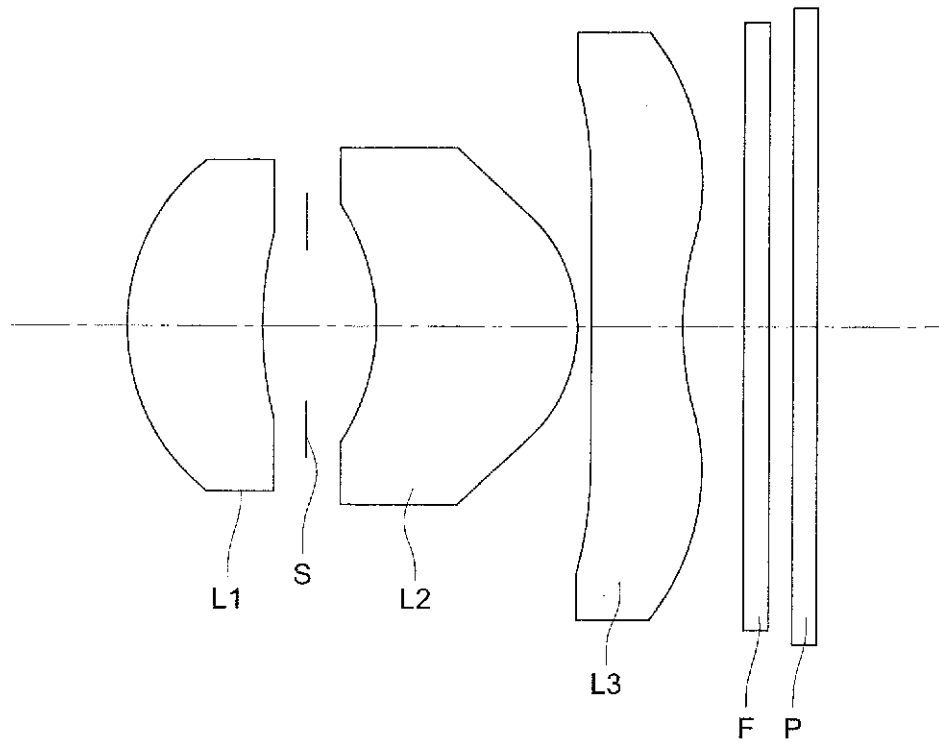

FIG. 12 (a)

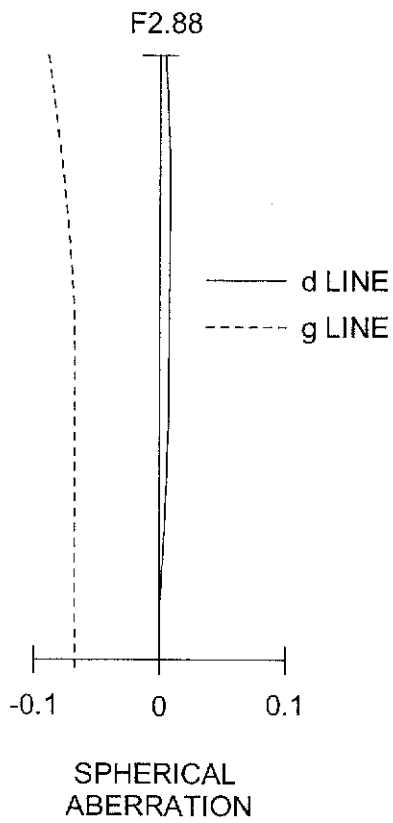

FIG. 12 (b)

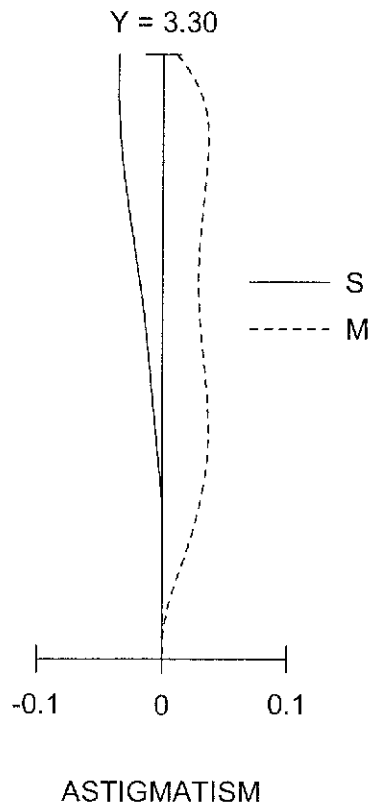

FIG. 12 (c)

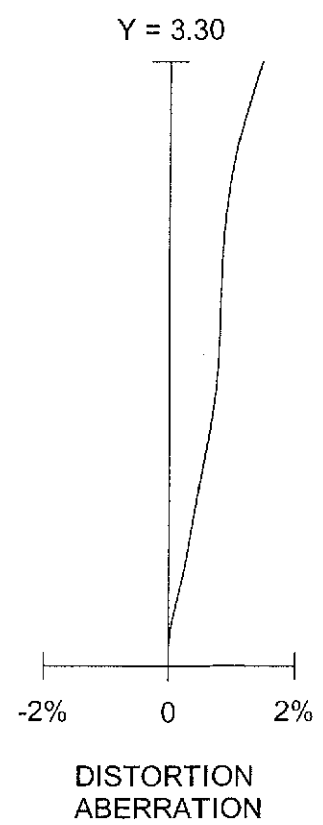

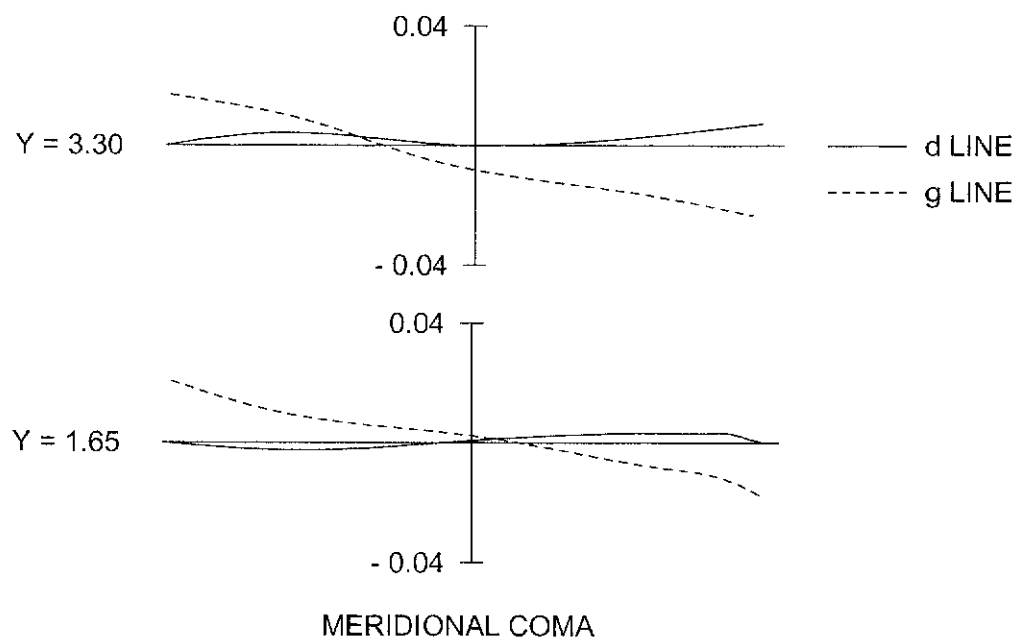

FIG. 13

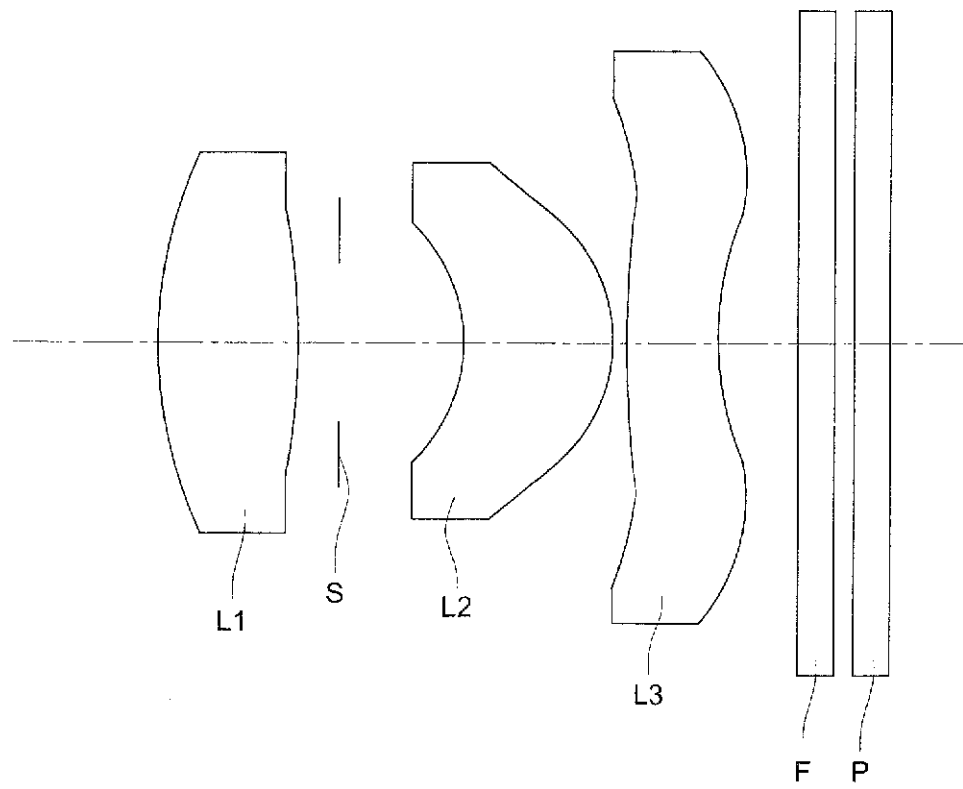

FIG. 14 (a)

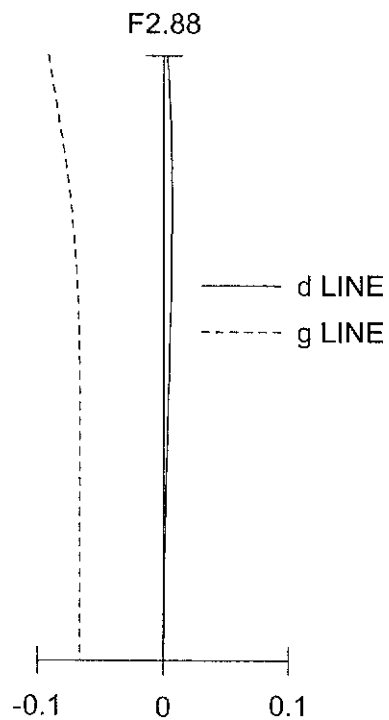

SPHERICAL
ABERRATION

FIG. 14 (b)



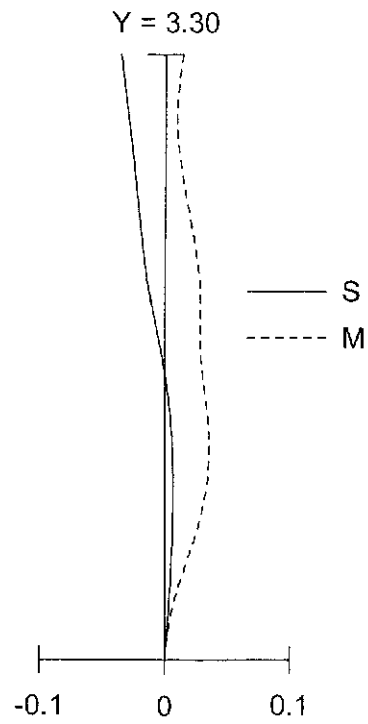

ASTIGMATISM

FIG. 14 (c)

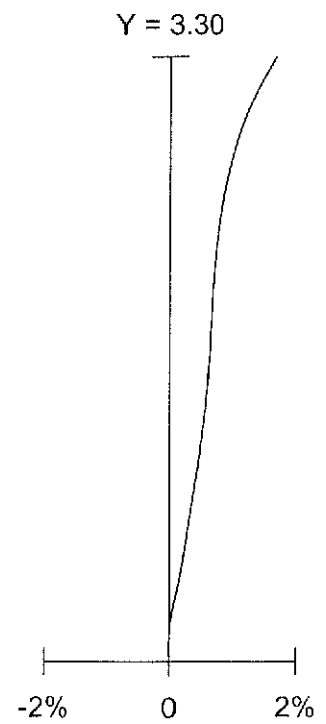

DISTORTION
ABERRATION

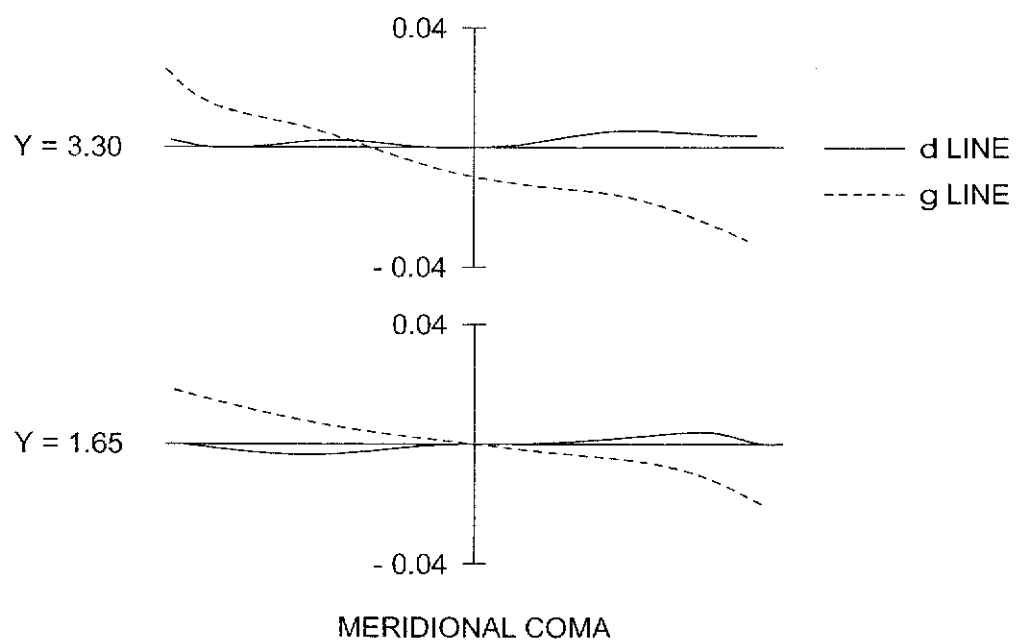

MERIDIONAL COMA