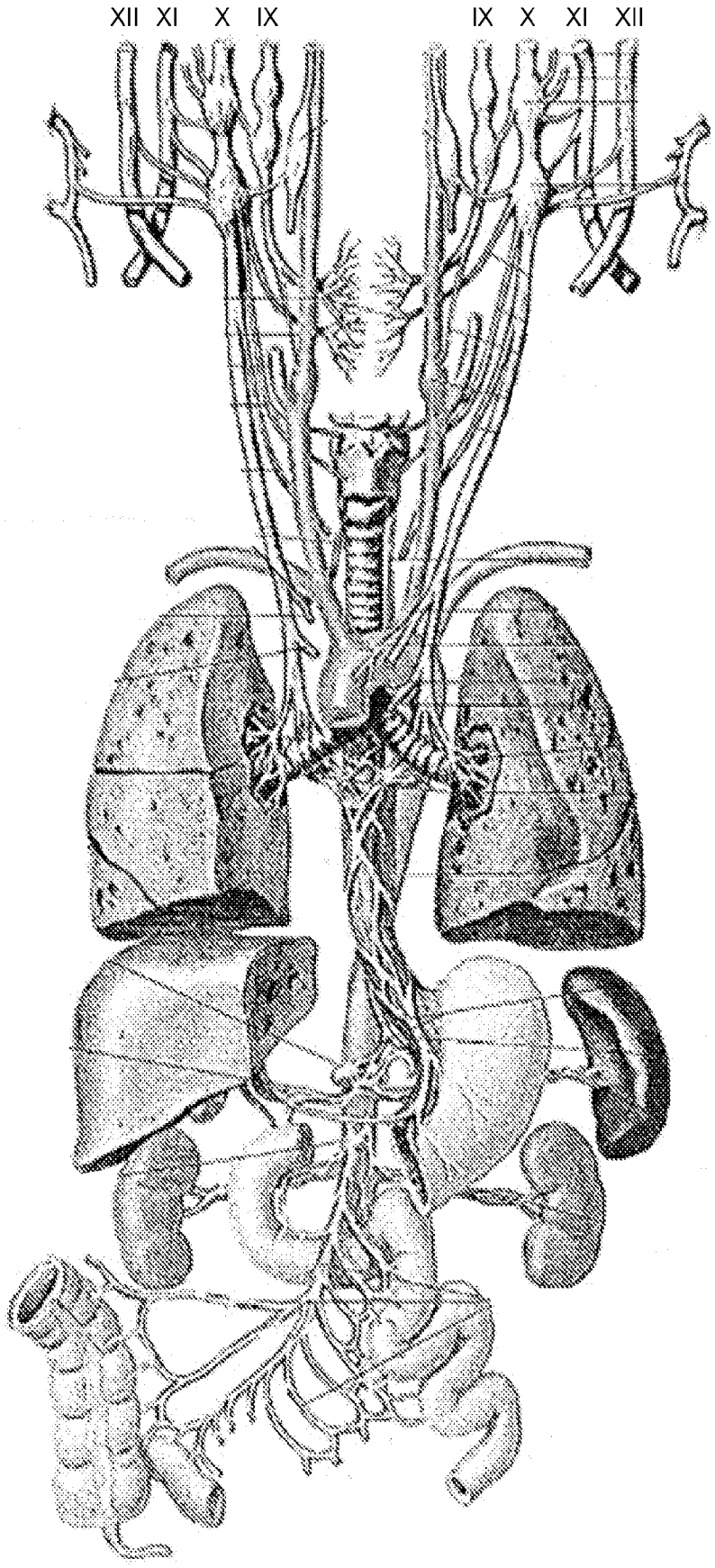


FIG. 1

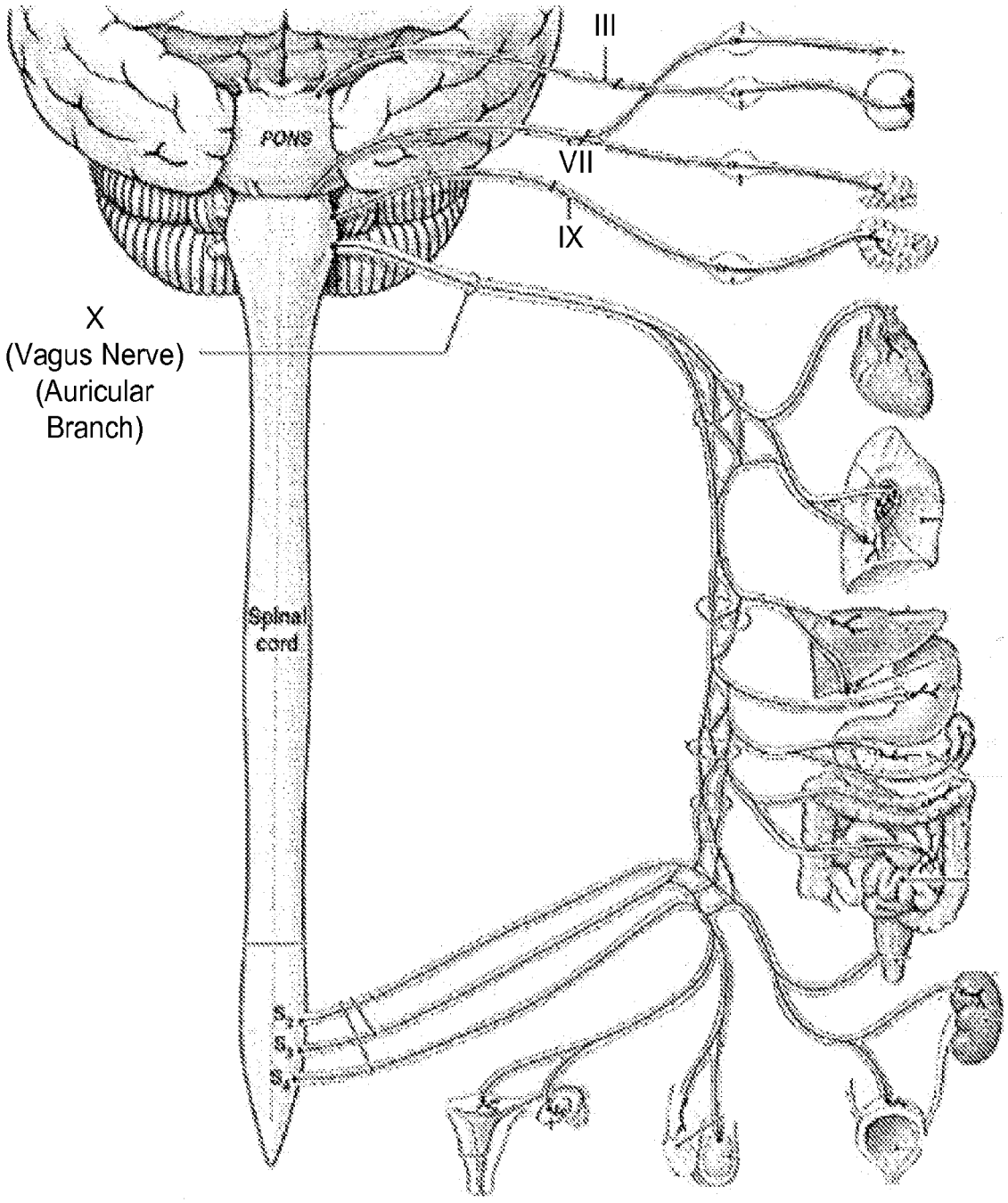


FIG. 2

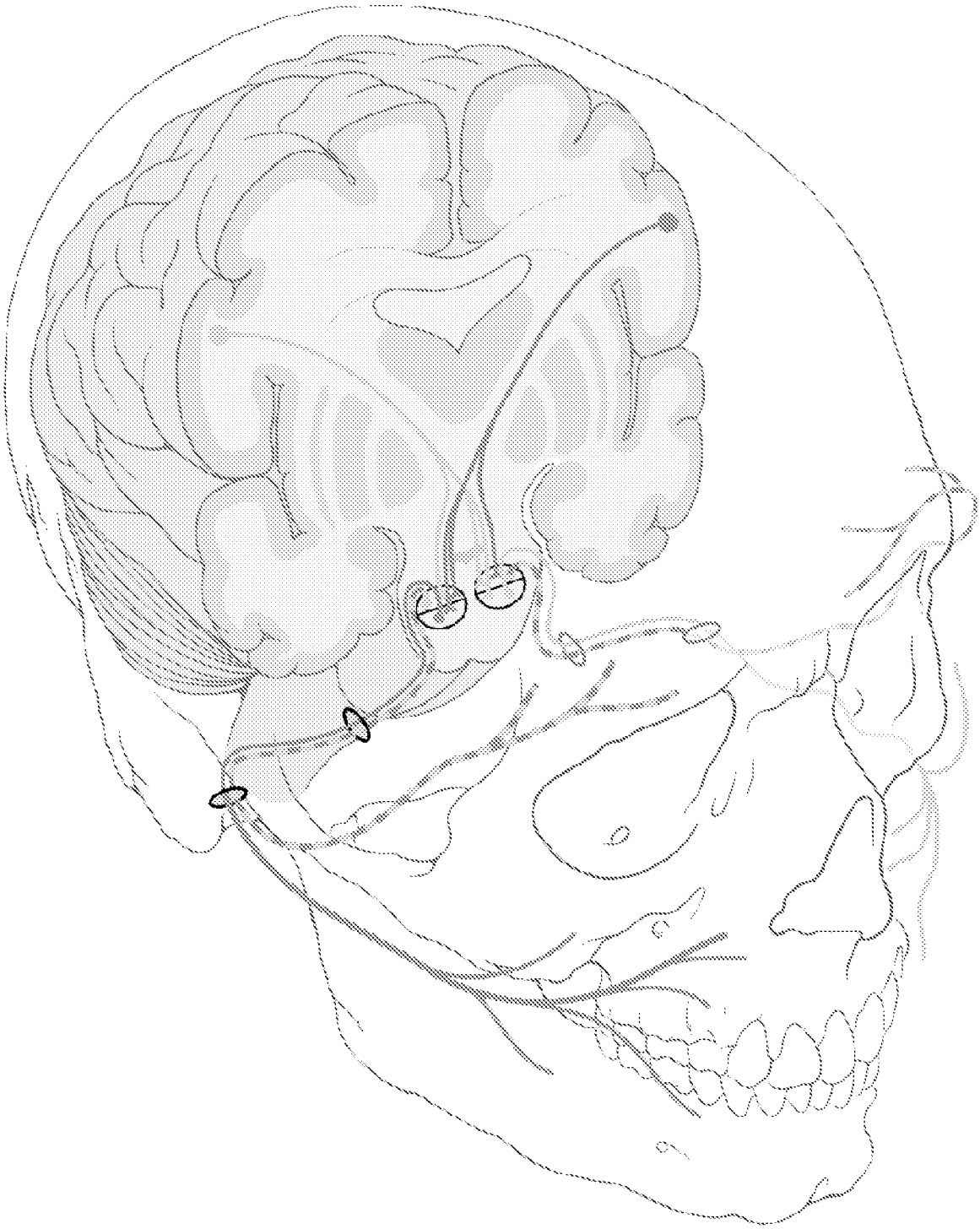


FIG. 3

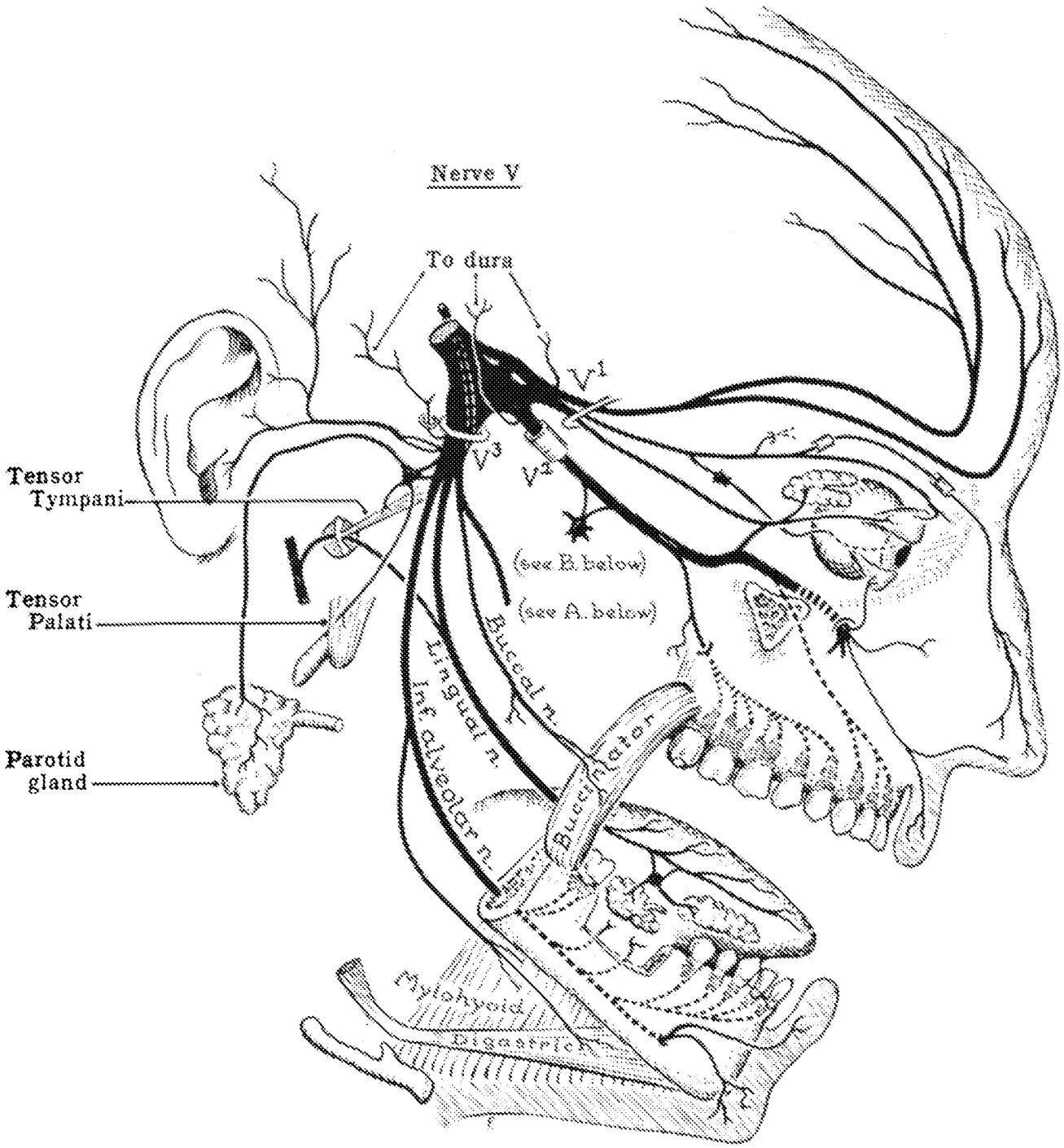

Nerve V
To dura
V1
V3
V2
(see B. below)
(see A. below)
Tensor Tympani
Tensor Palati
Parotid gland
Buccal n.
Lingual n.
Inf. alveolar n.
Buccinator
Mylohyoid
Digastric

FIG. 4

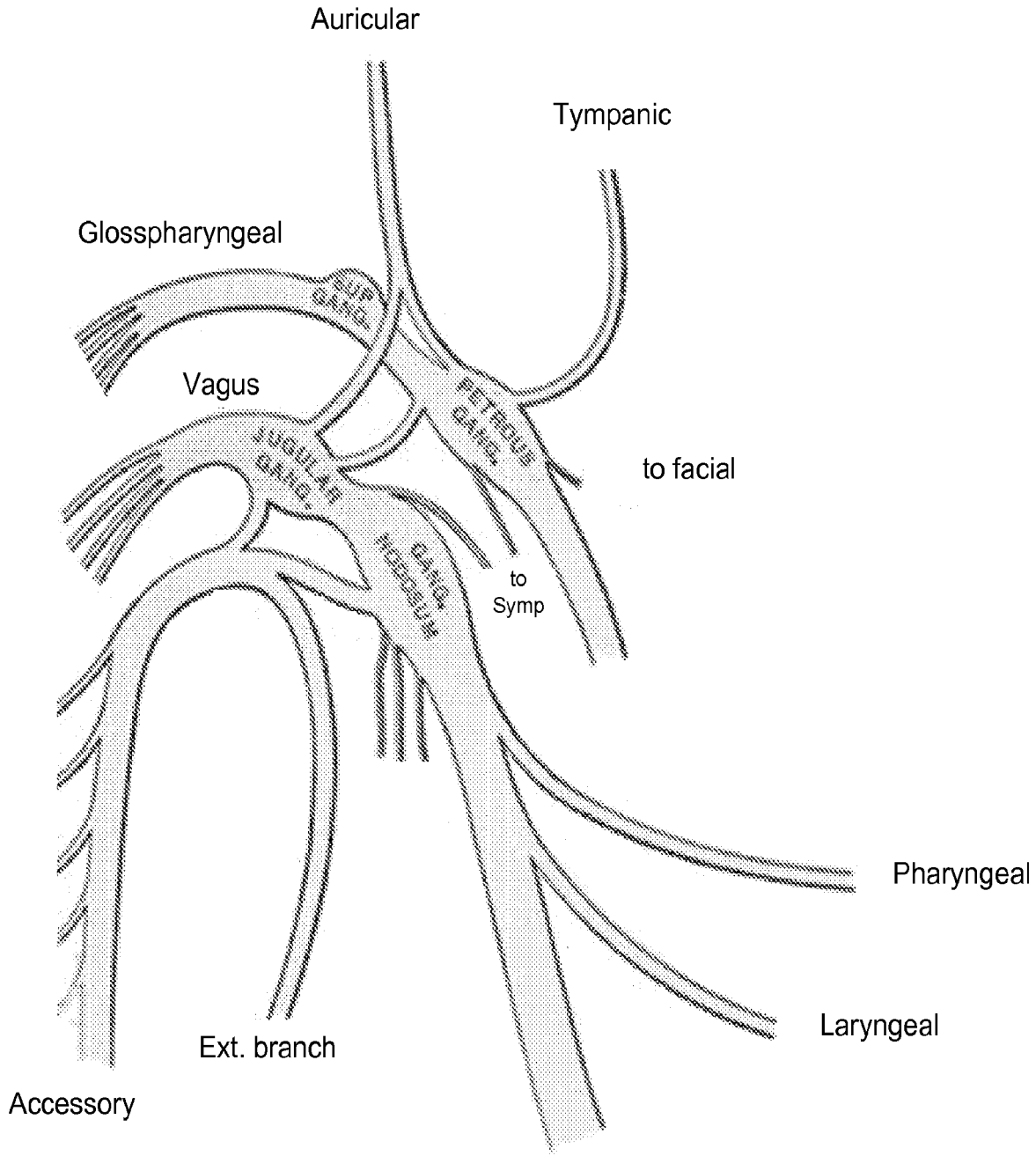

Auricular
Tympanic
Glossopharyngeal
Vagus
to facial
to
Symp
Pharyngeal
Laryngeal
Ext. branch
Accessory

FIG. 5

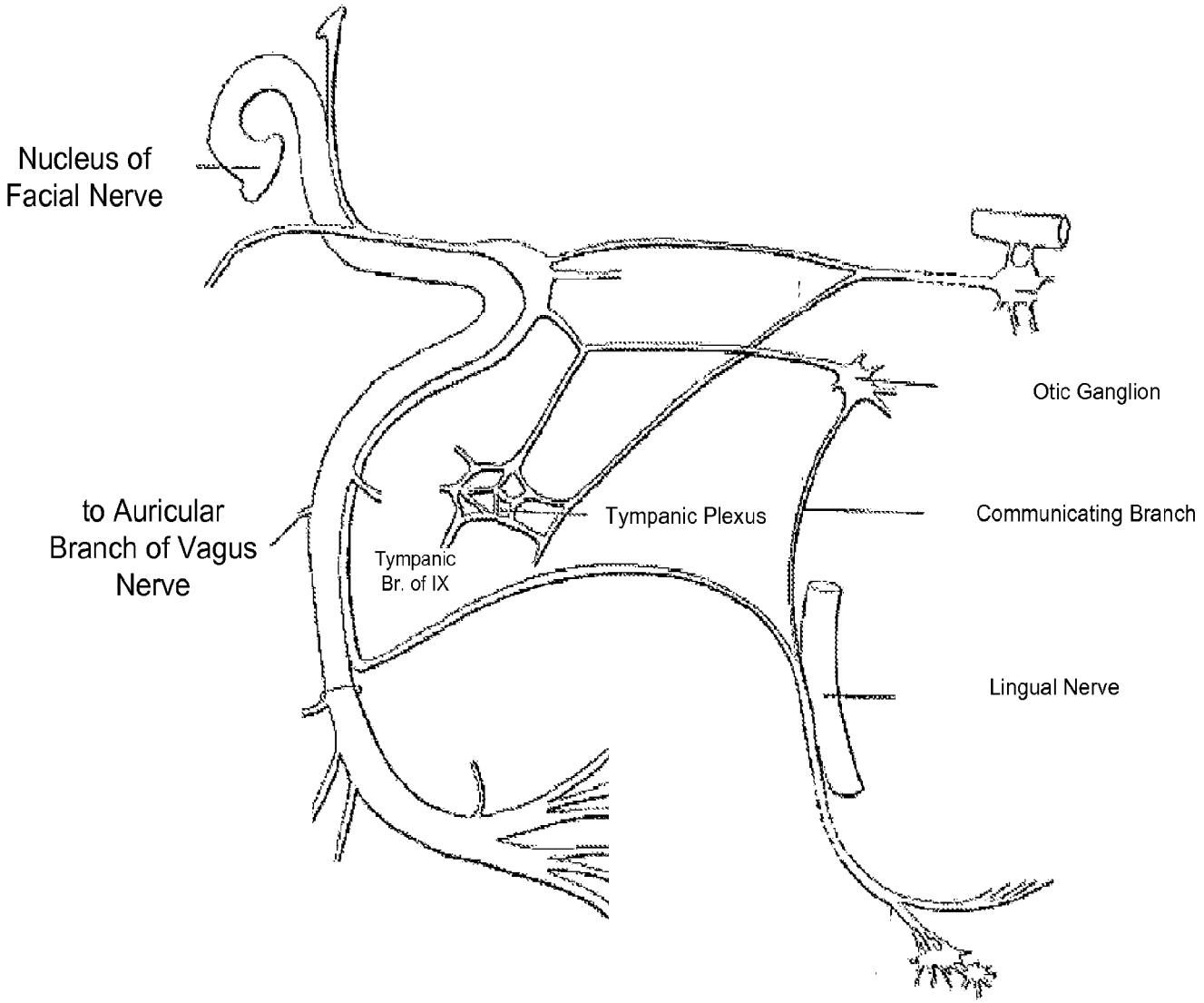

Nucleus of Facial Nerve
Otic Ganglion
to Auricular Branch of Vagus Nerve
Tympanic Plexus
Communicating Branch
Tympanic Br. of IX
Lingual Nerve

FIG. 6

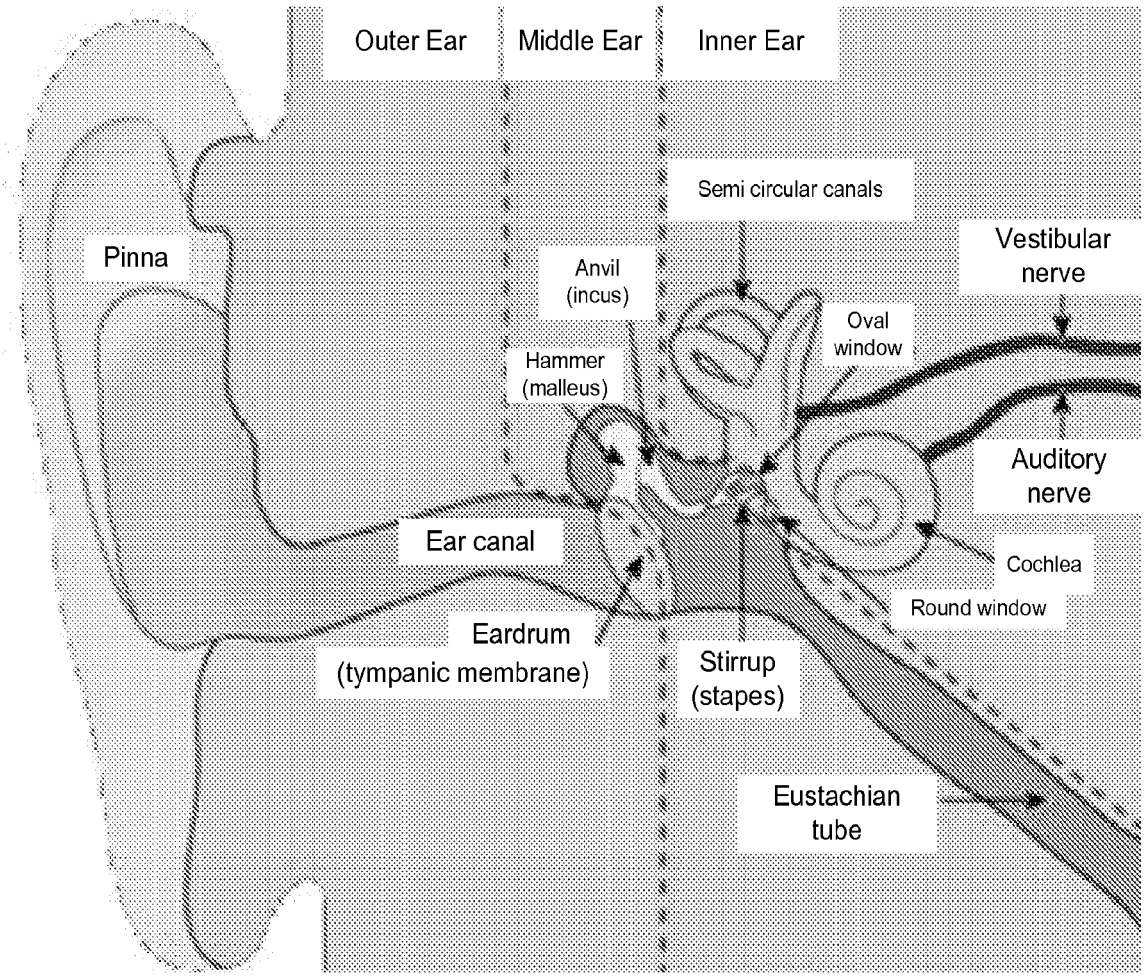

Outer Ear
Middle Ear
Inner Ear
Semi circular canals
Pinna
Anvil
(incus)
Vestibular
nerve
Oval
window
Hammer
(malleus)
Auditory
nerve
Ear canal
Cochlea
Round window
Eardrum
(tympanic membrane)
Stirrup
(stapes)
Eustachian
tube

FIG. 7