[図1]

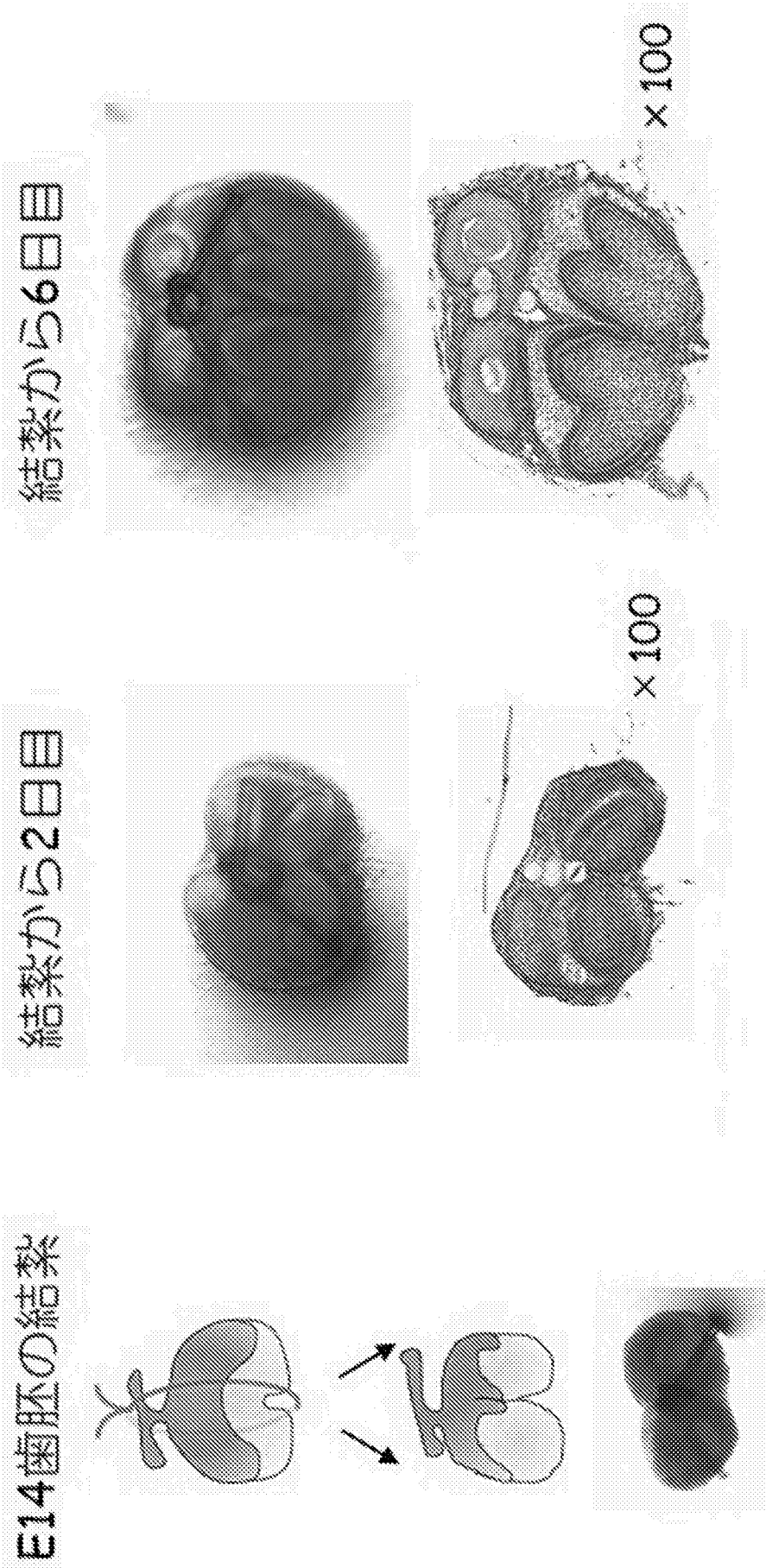

[図2]



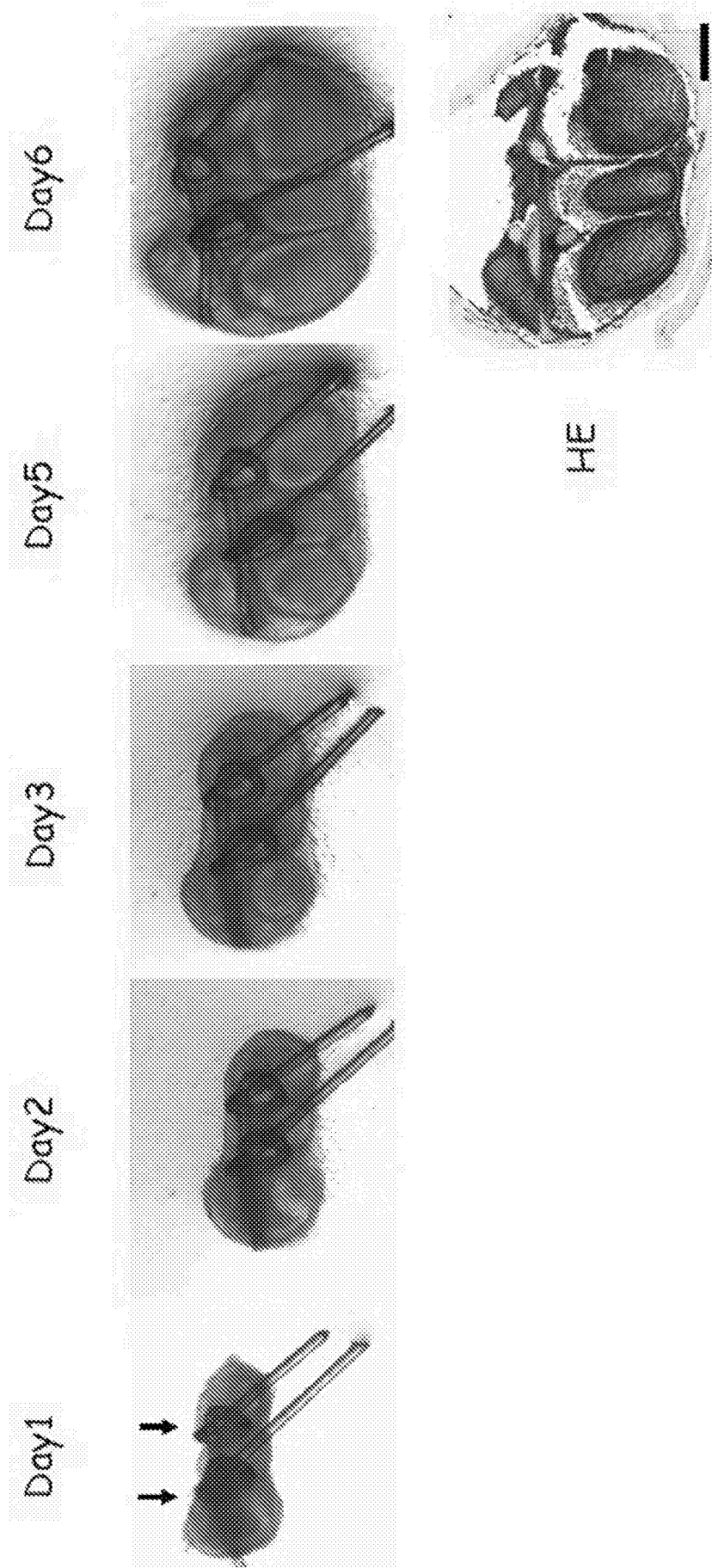

[図3]

E14歯胚の切断

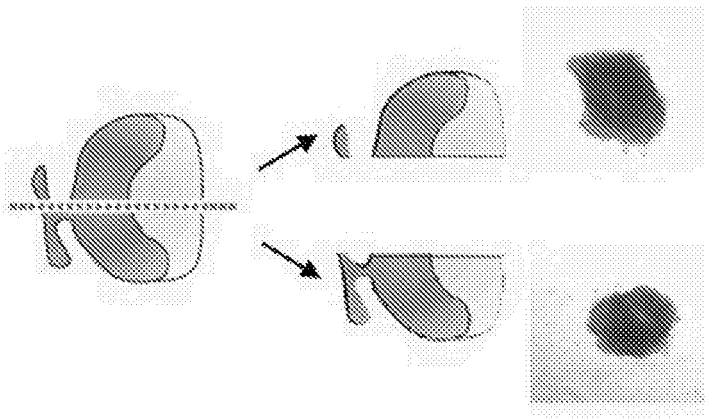

切断から4日目

切断左



切断右

切断から6日目

切断左

切断右

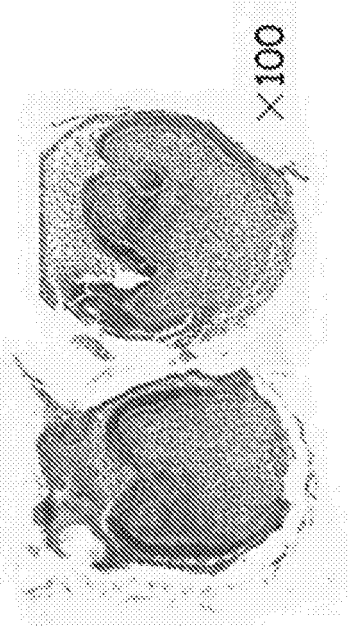

×100

[図4]



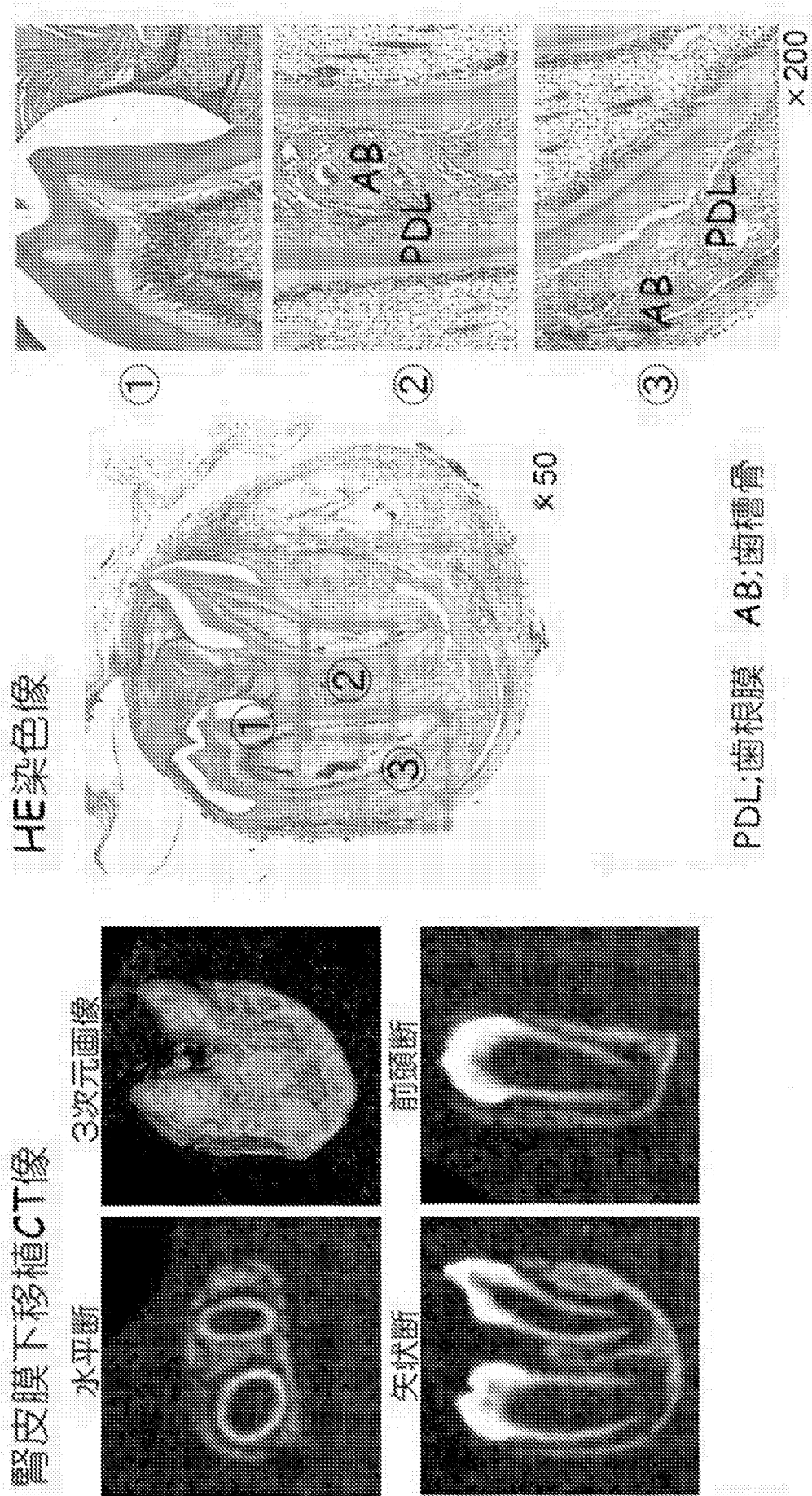

[図5]

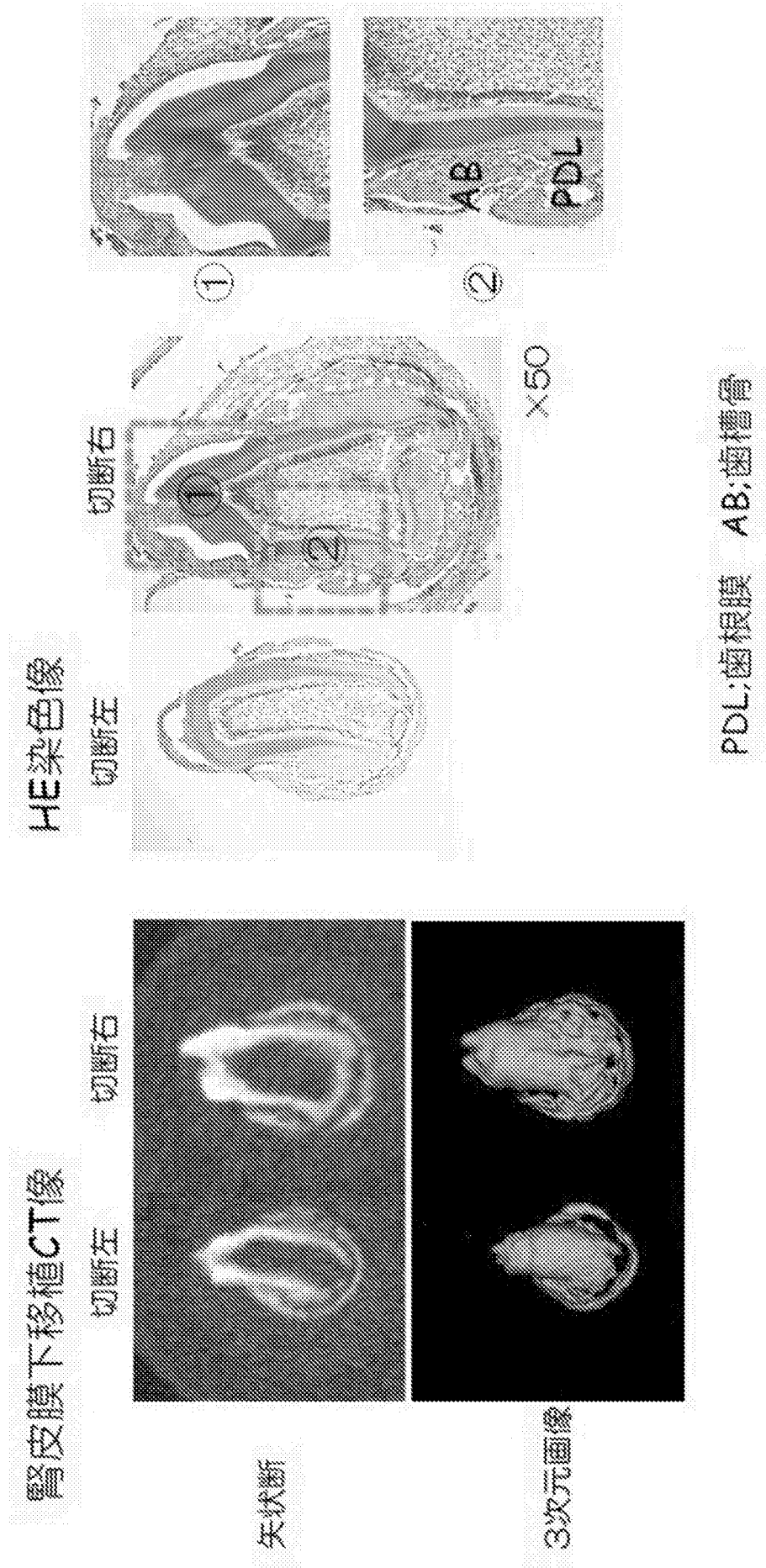

[図6]



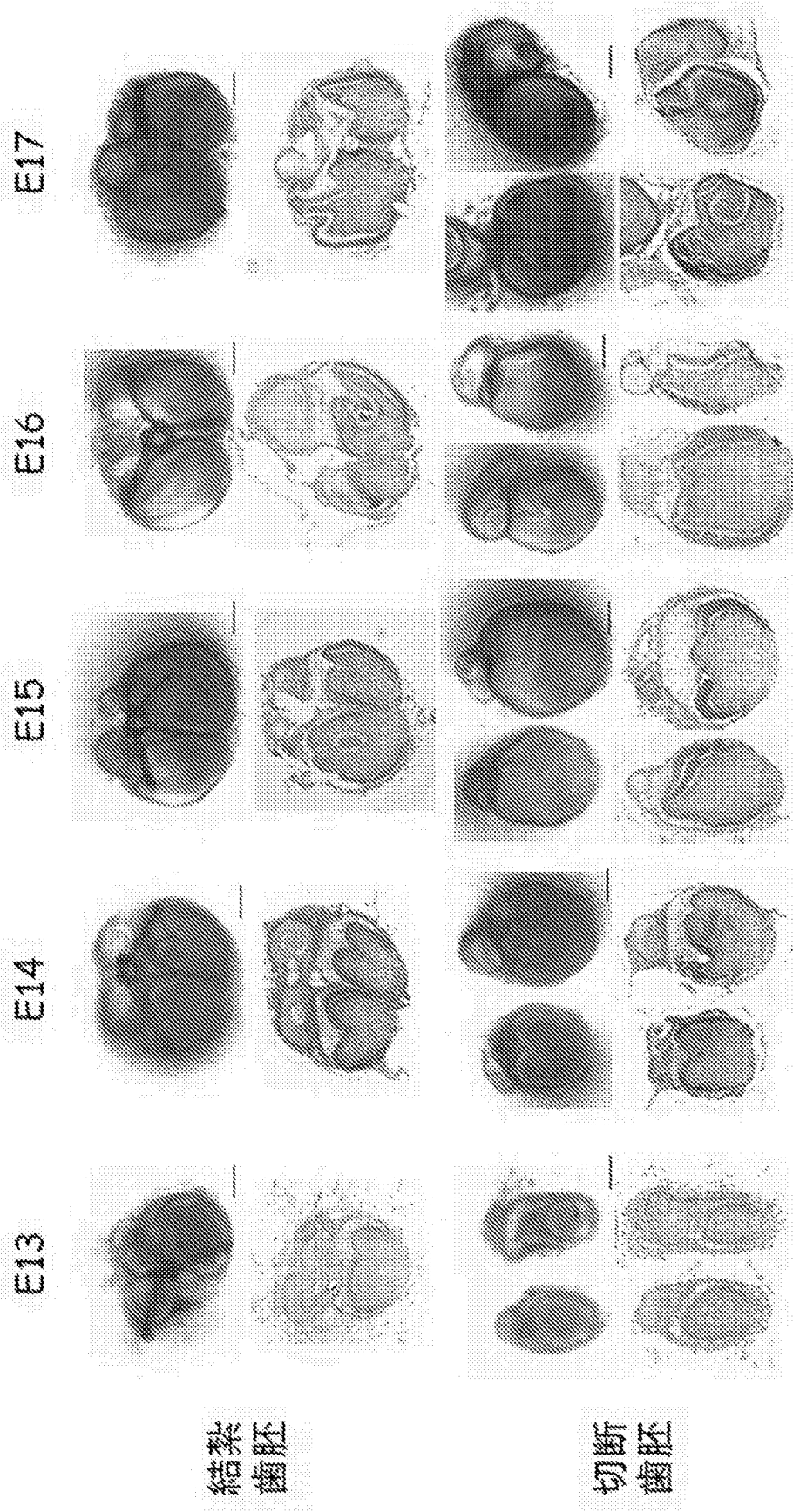

[図7]

上顎移植50日後、CT断層像



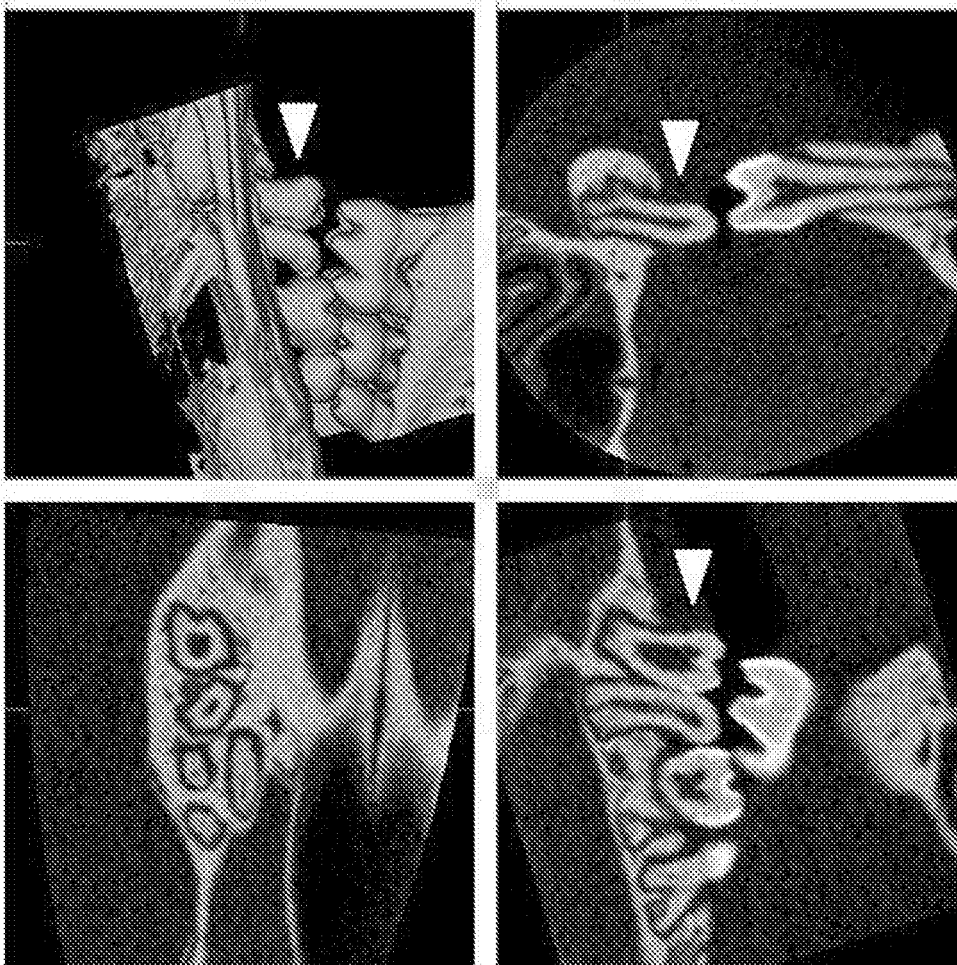

上顎骨移植 50日後



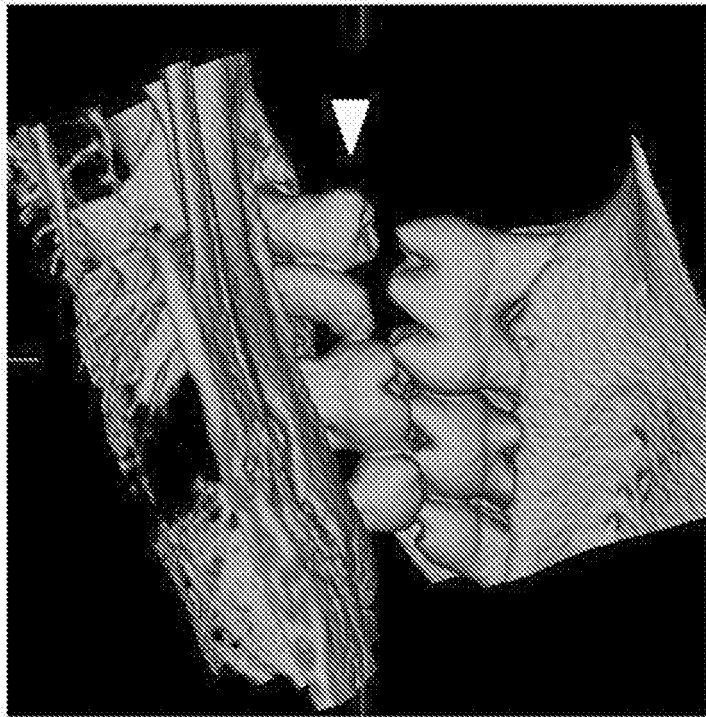

[図8]



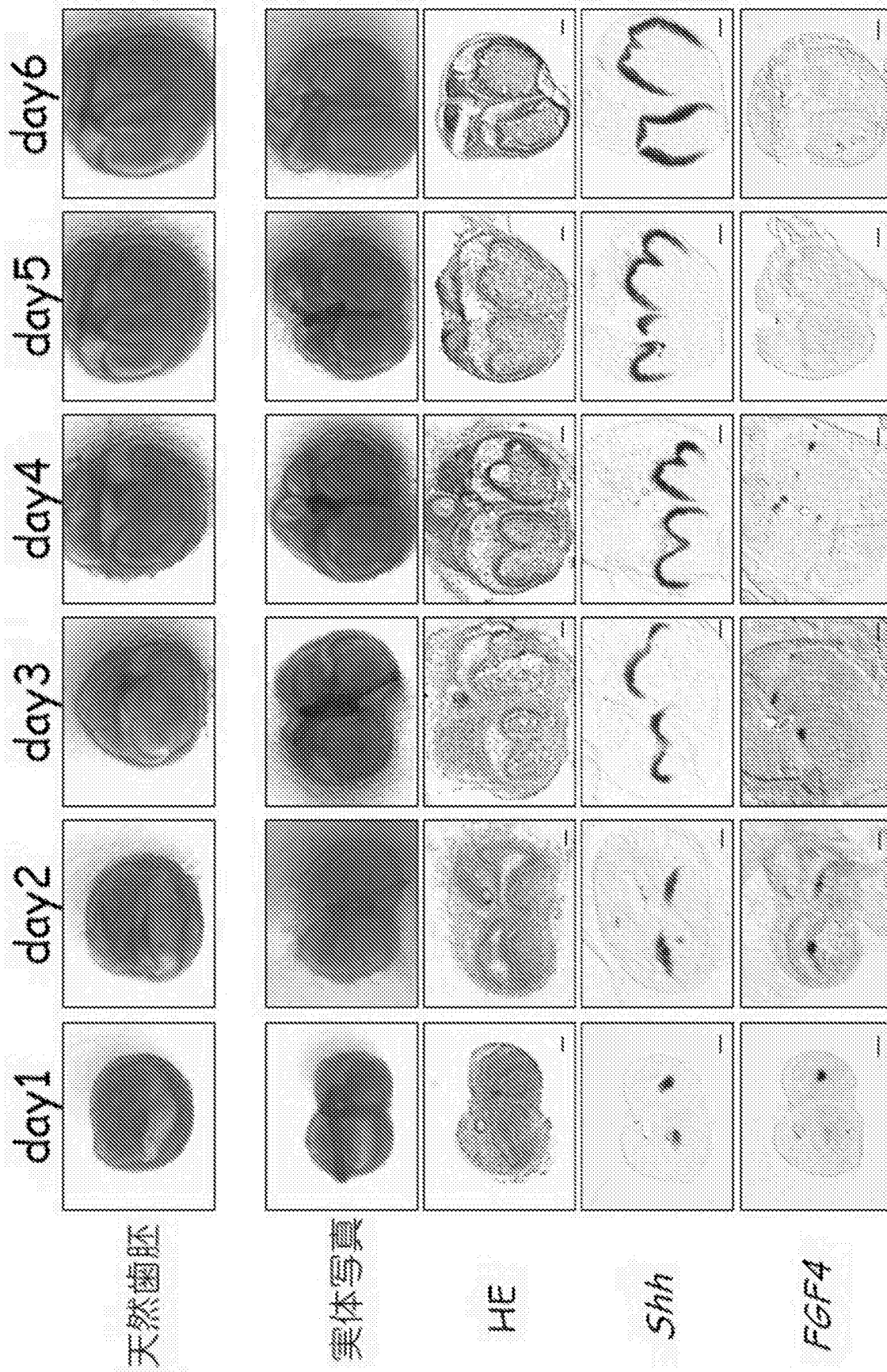

[図9]



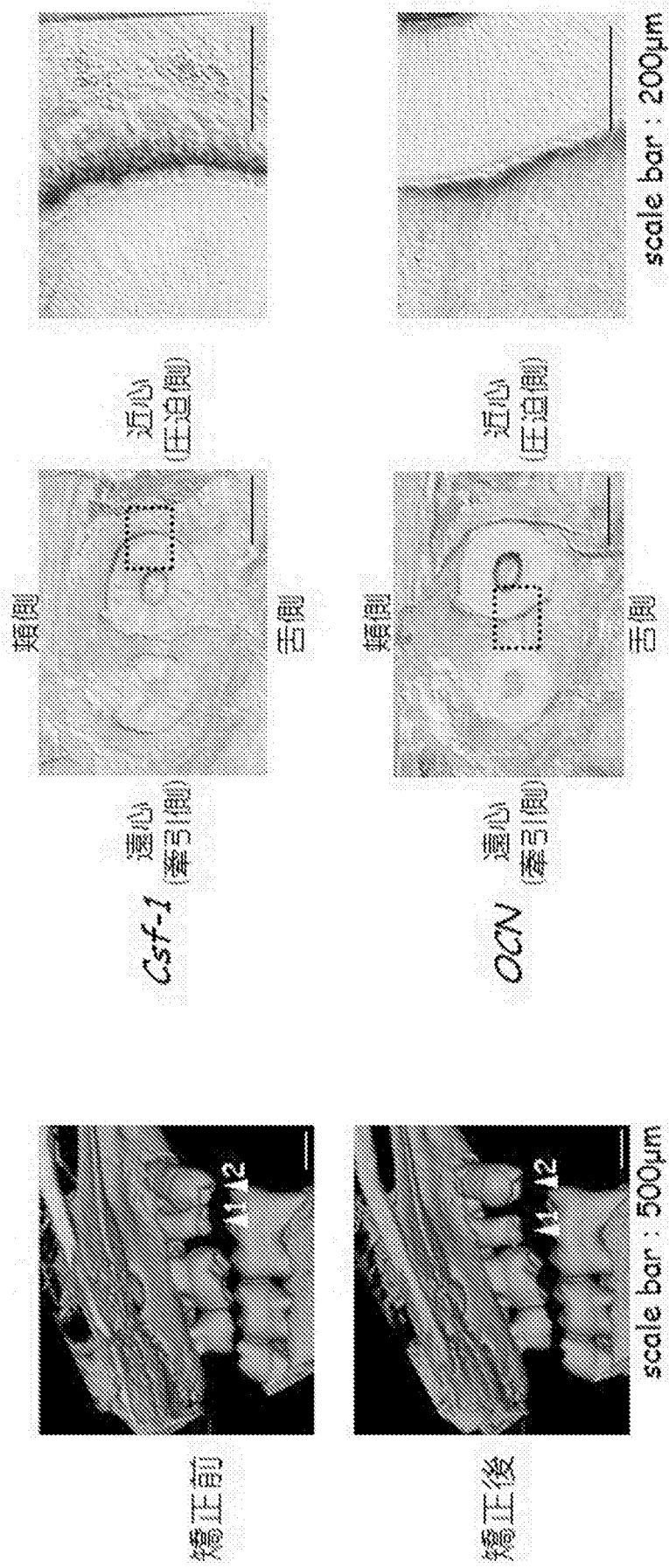

[図10]



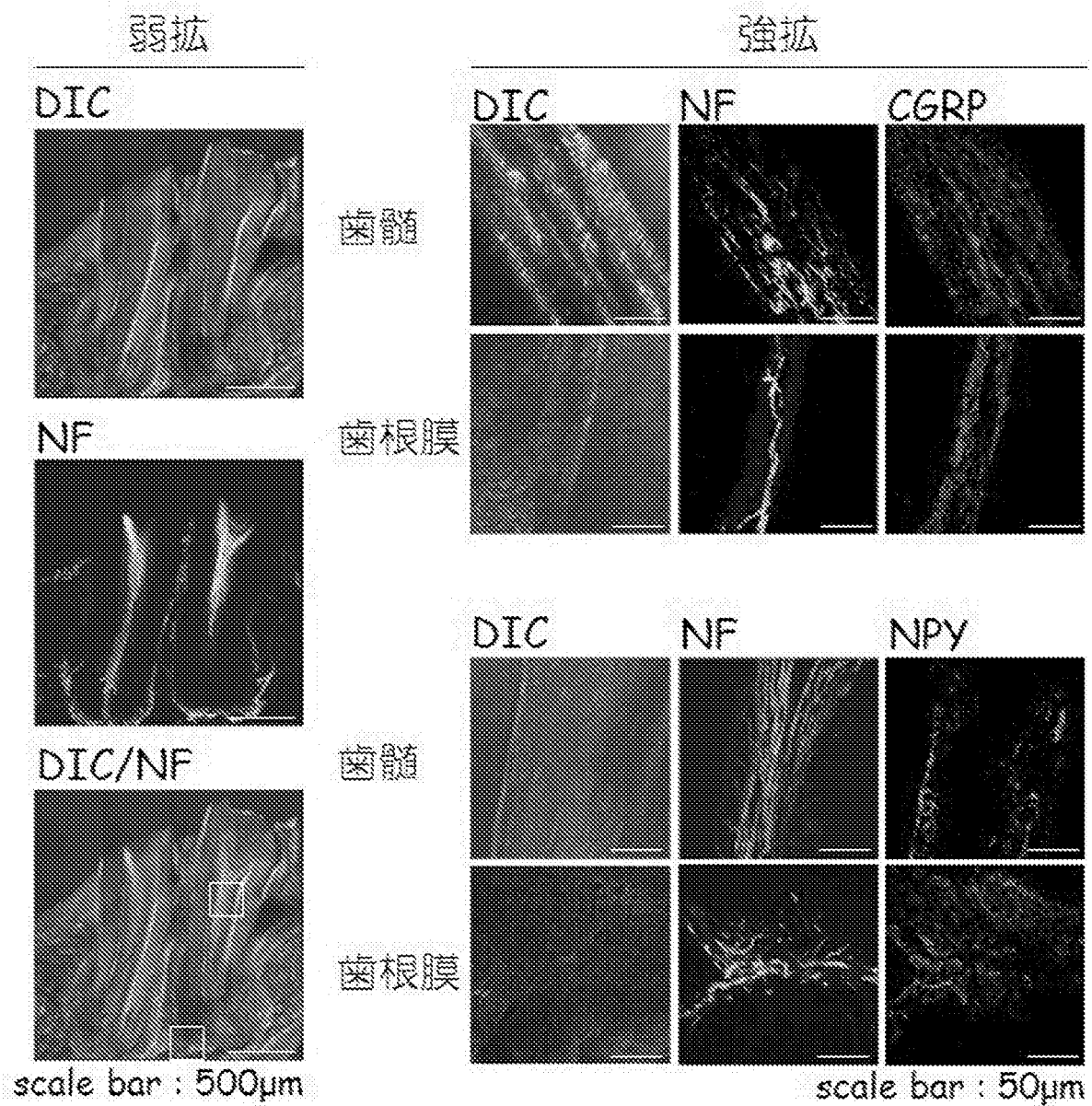

[図11]

