

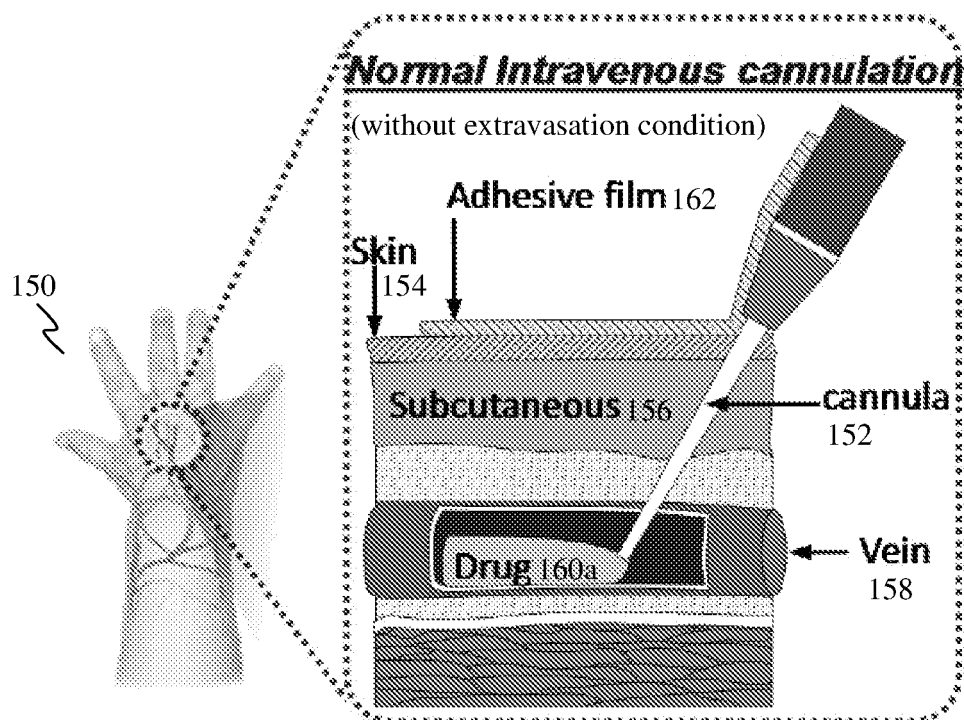


FIG. 1A

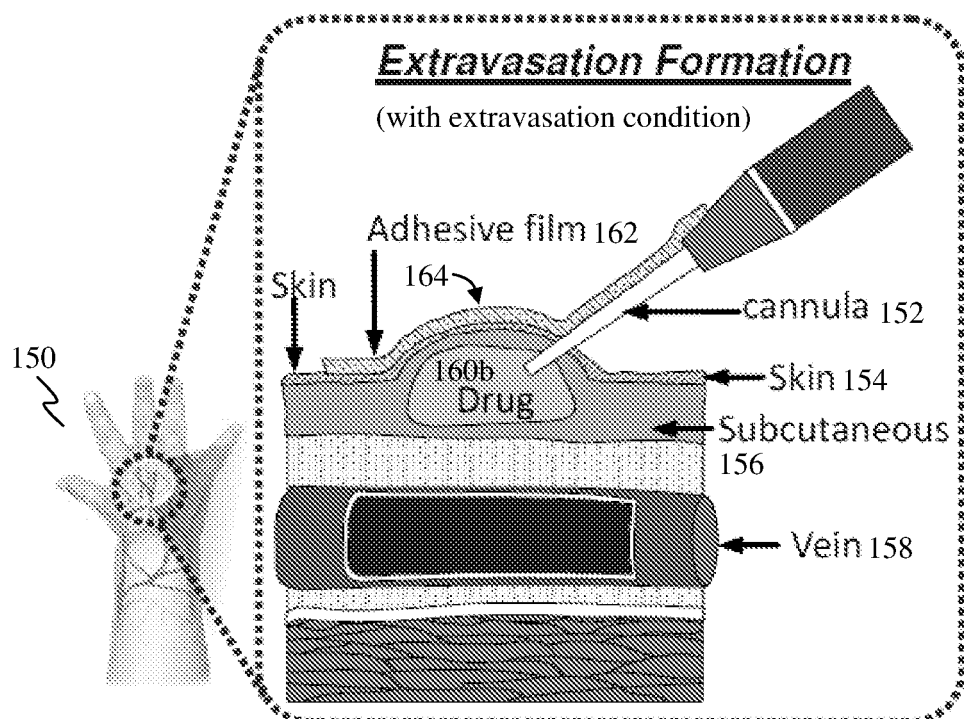

FIG. 1B

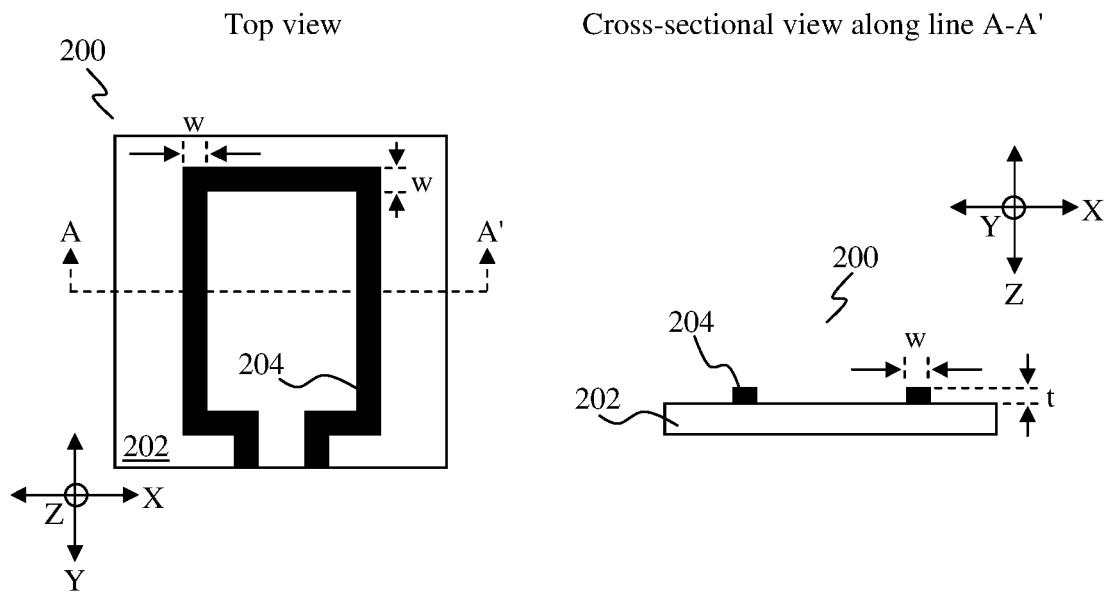

FIG. 2A

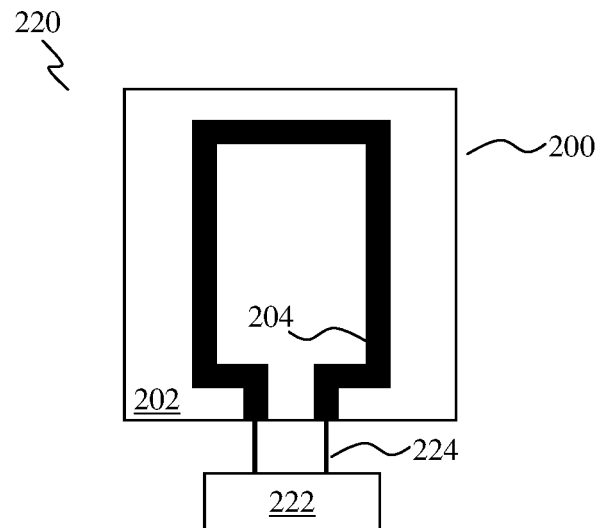

FIG. 2B

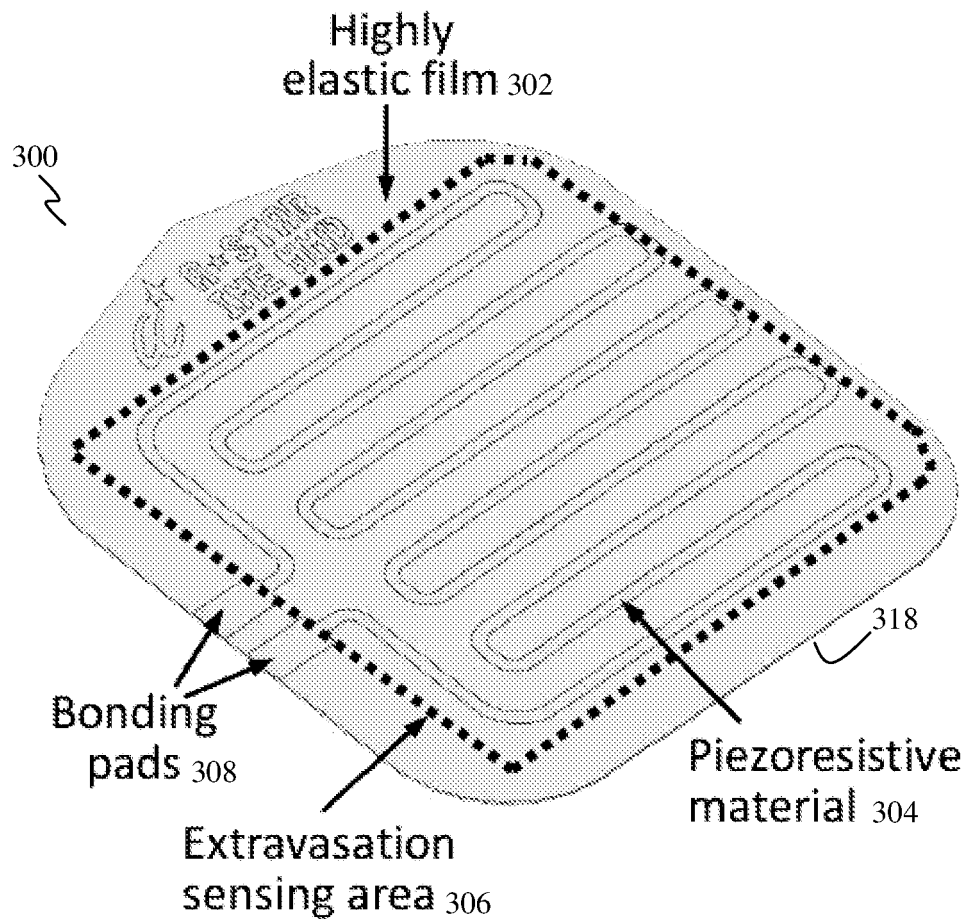

FIG. 3

Normal Intravenous Cannulation

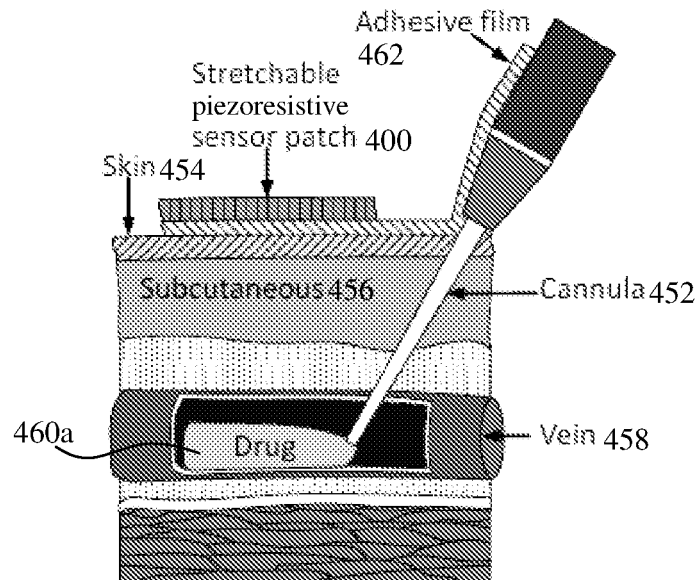

FIG. 4A

Extravasation Formation

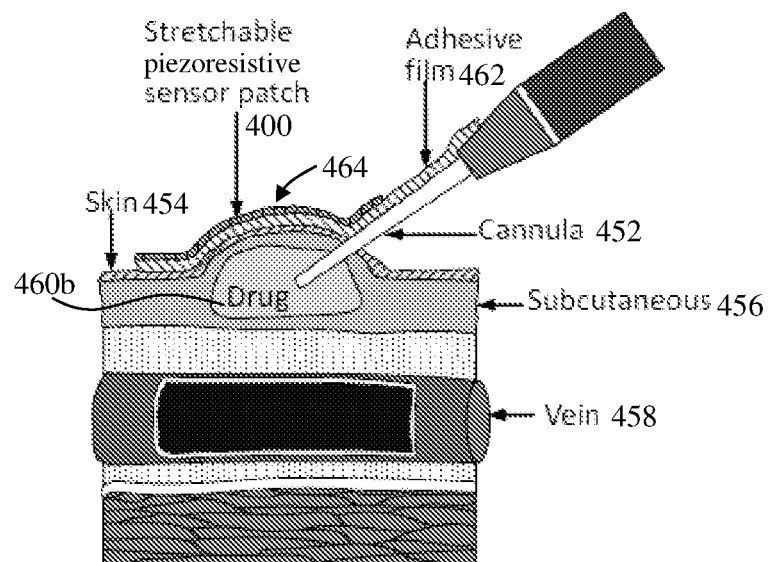

FIG. 4B

Extravasation Formation

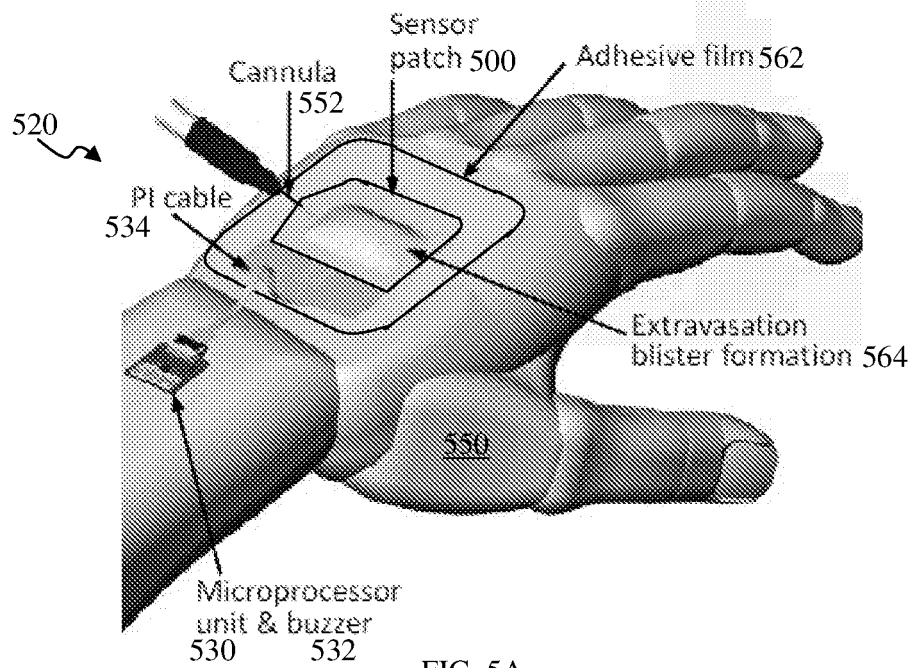

FIG. 5A

Exploded view

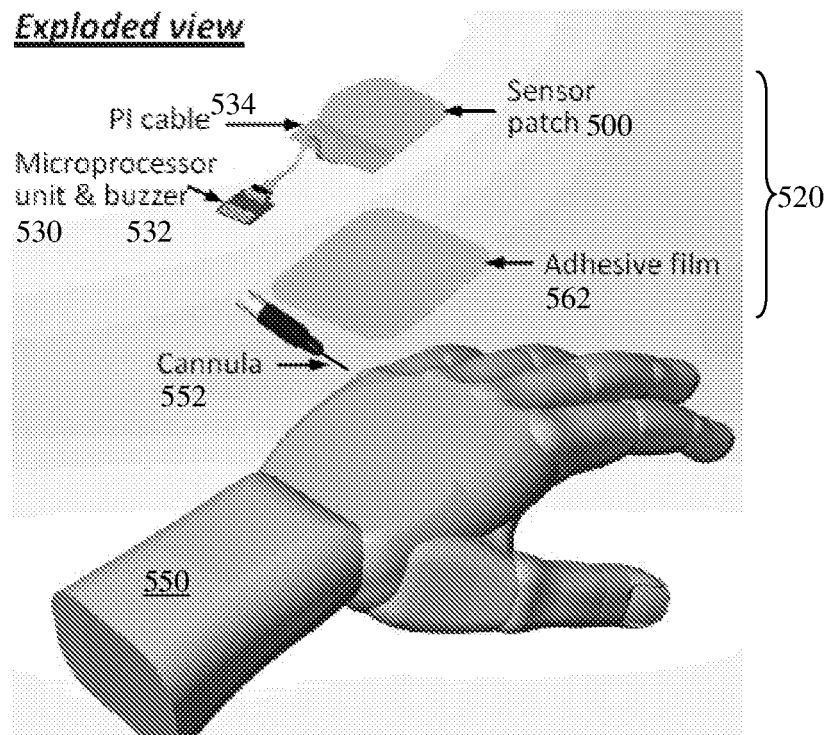

FIG. 5B





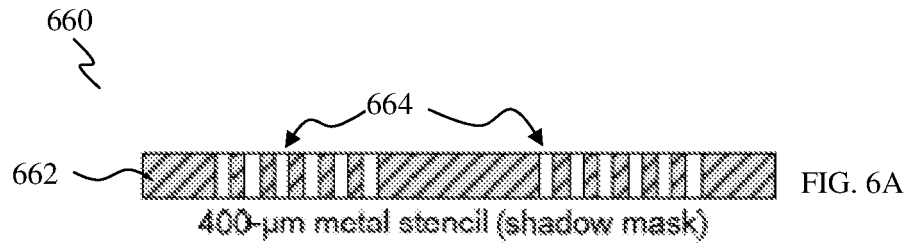

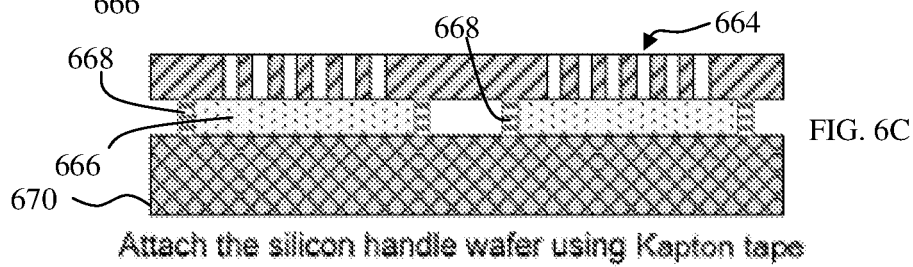

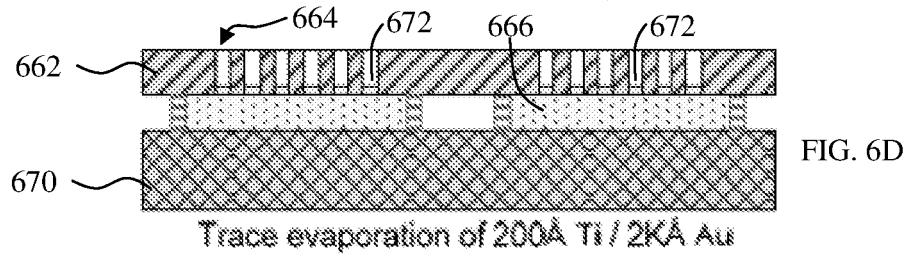

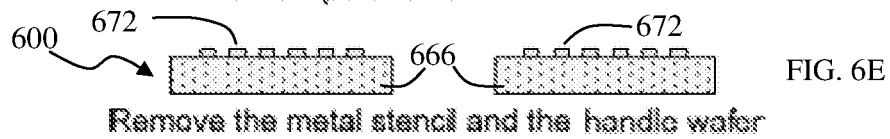

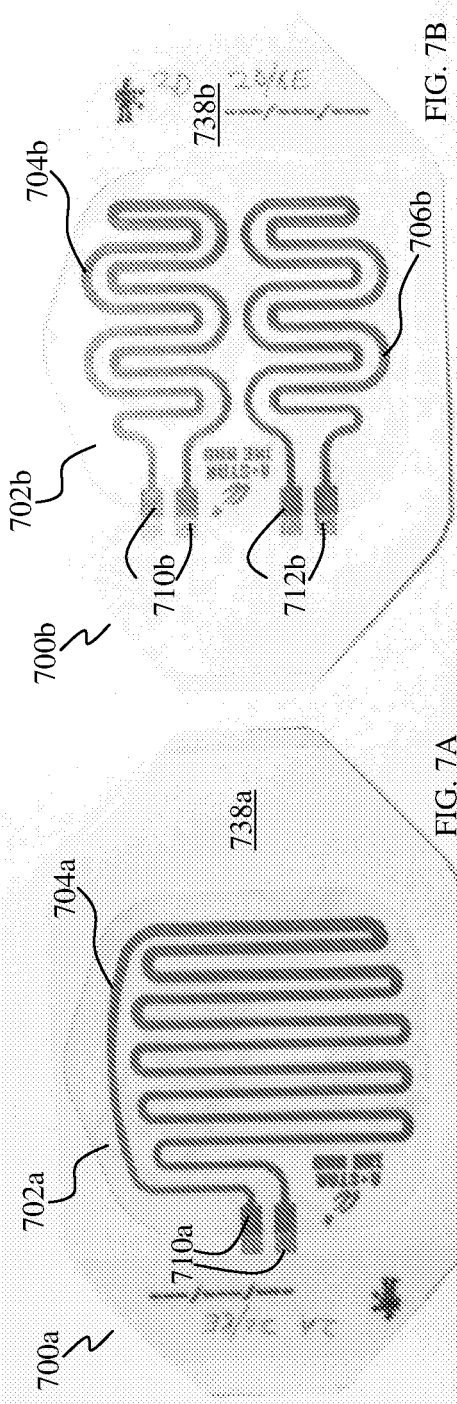

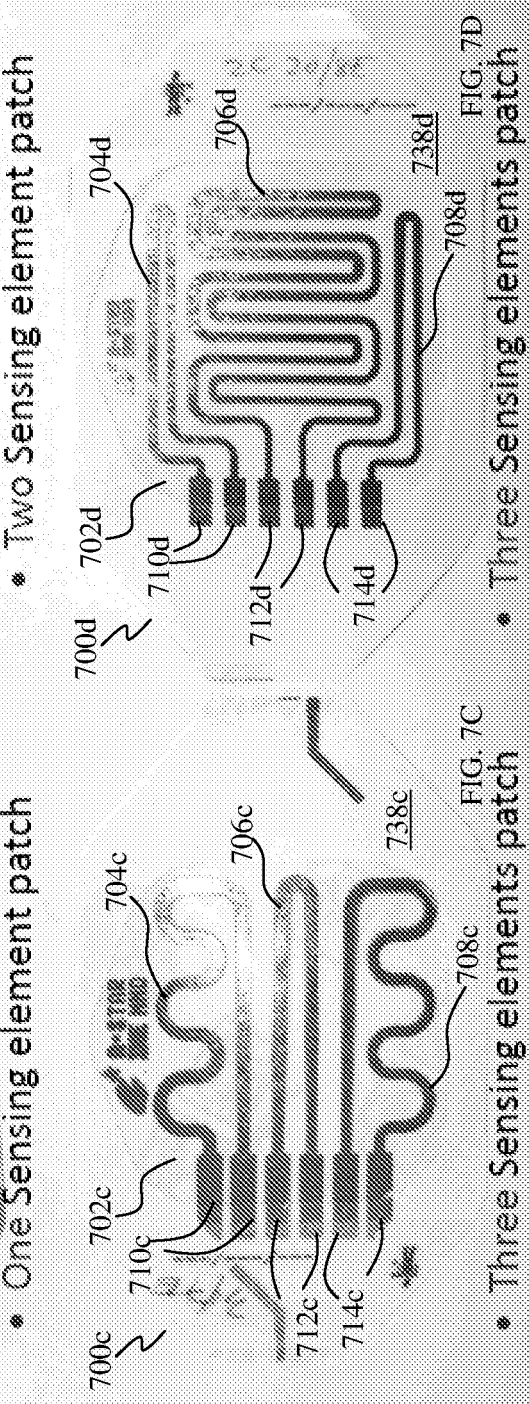

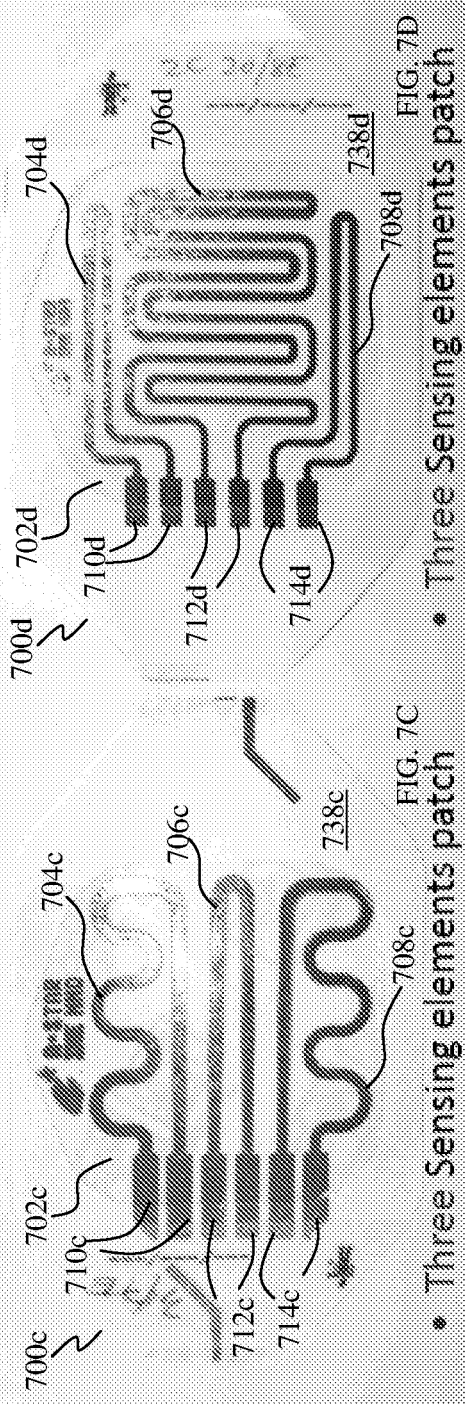

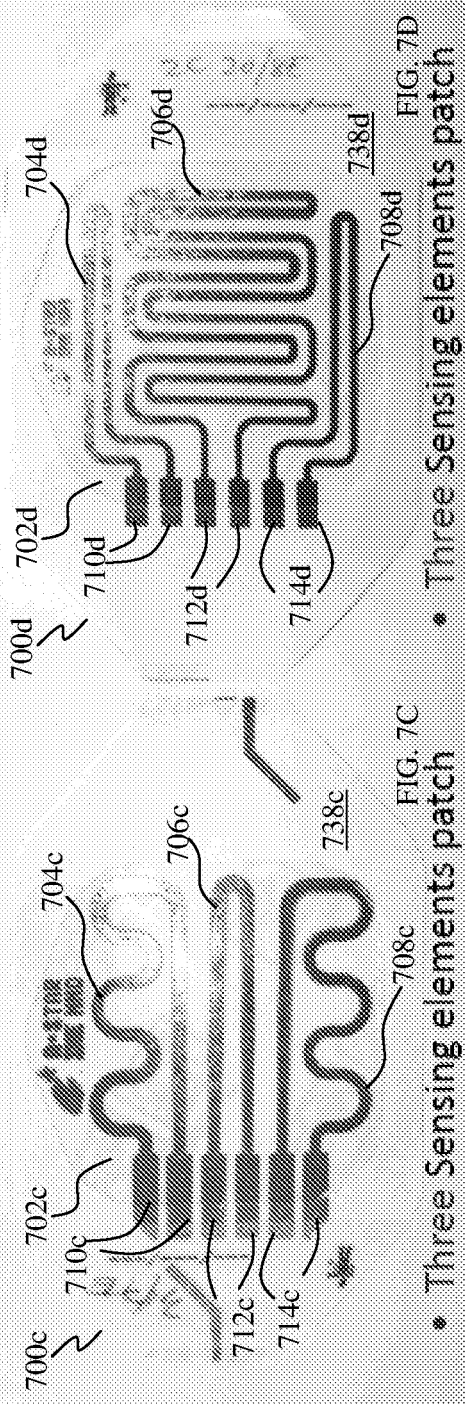

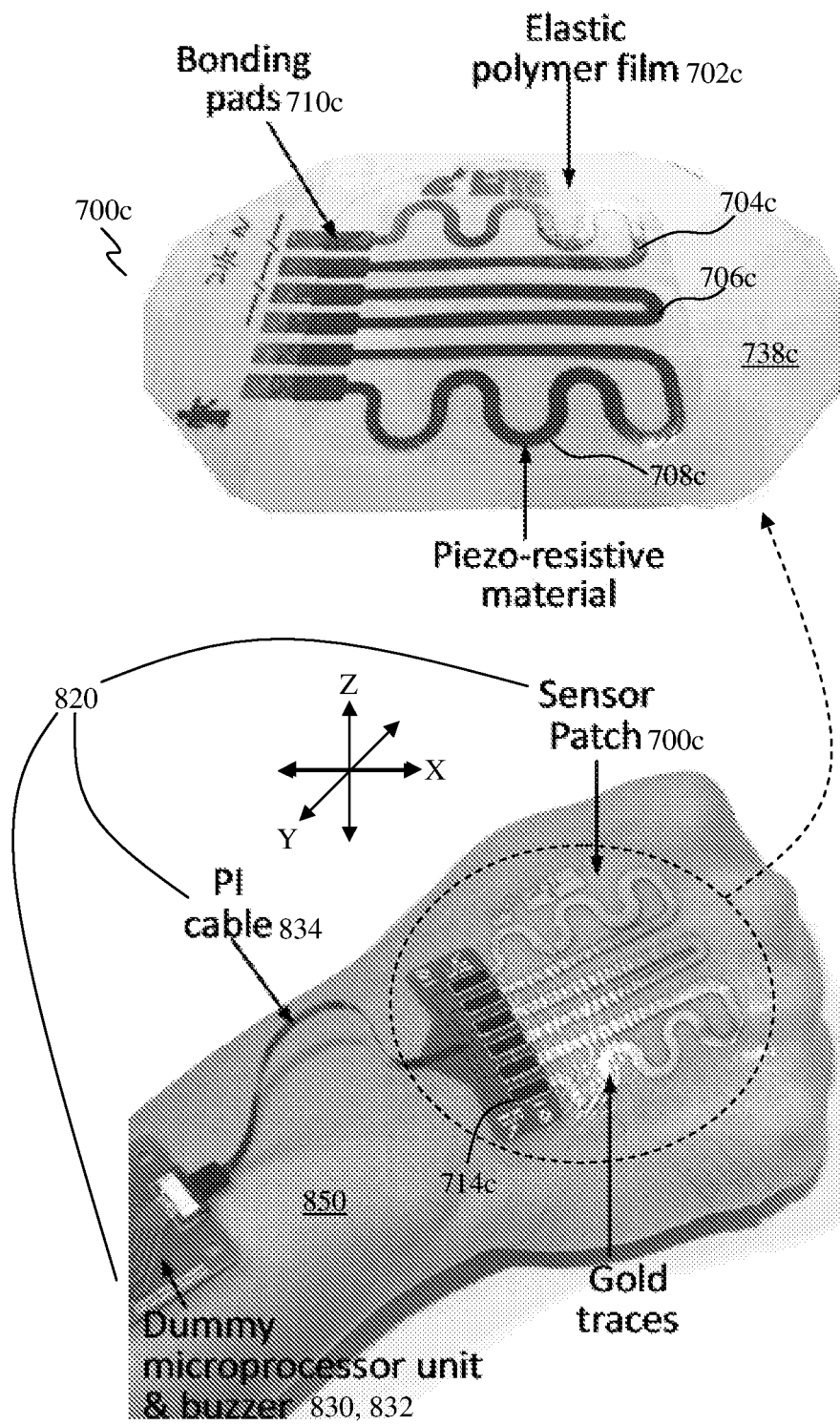

FIG. 8

FIG. 9A

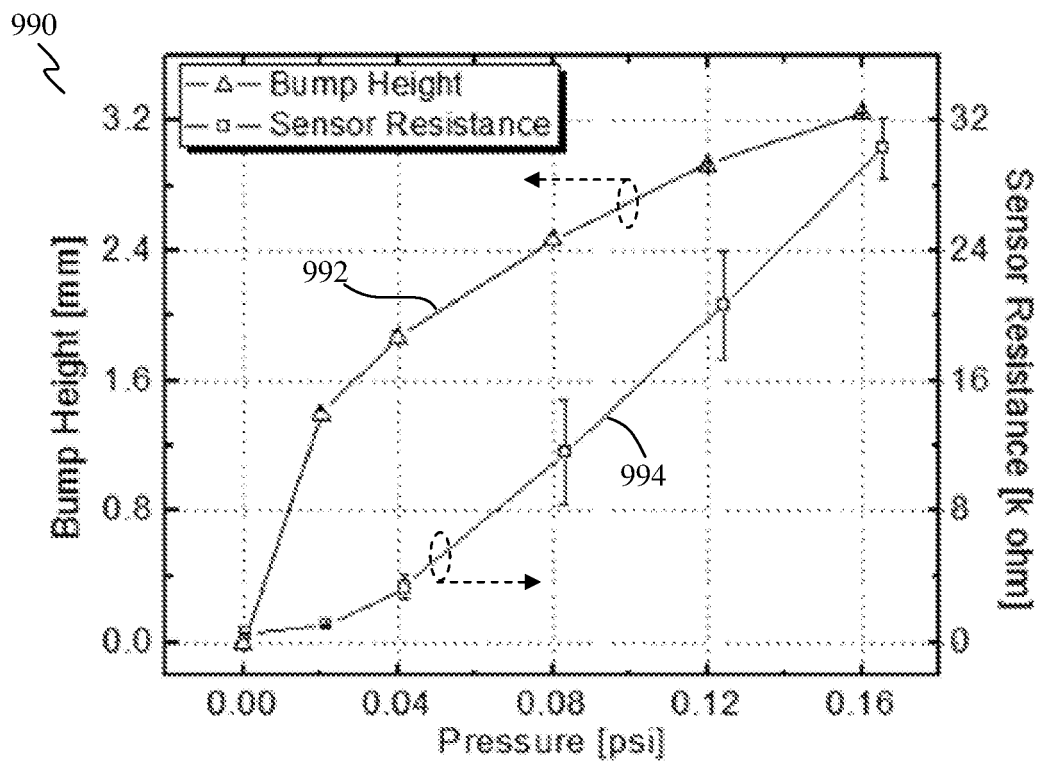

FIG. 9B

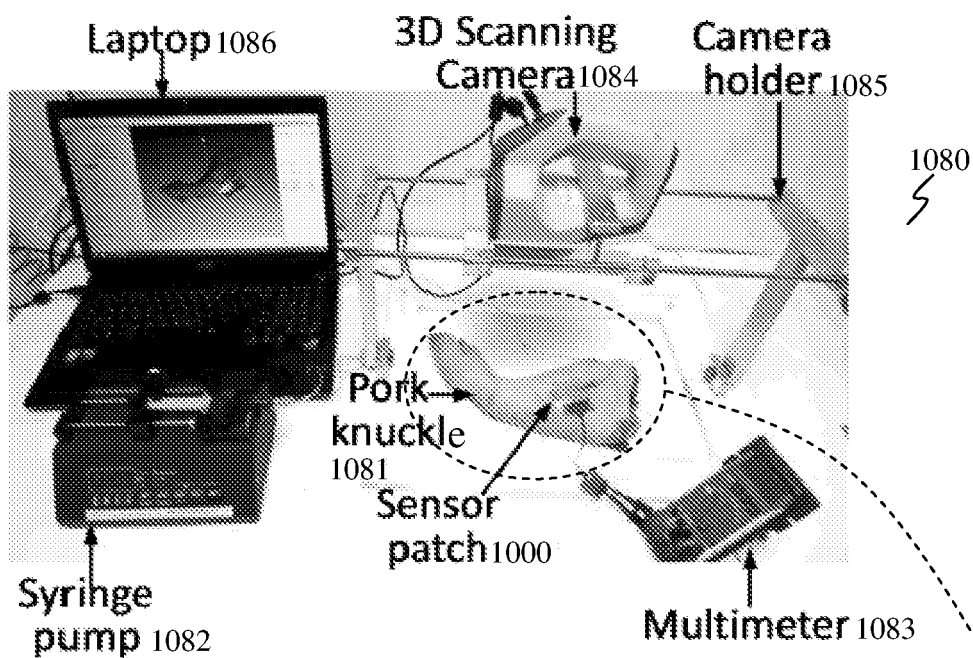

FIG. 10A

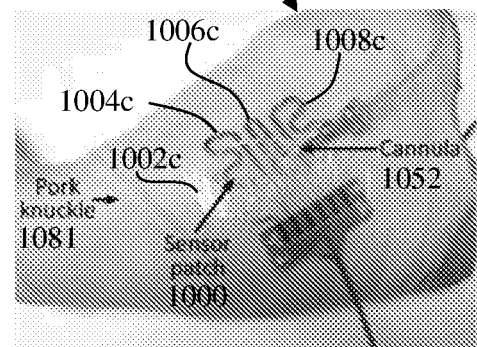

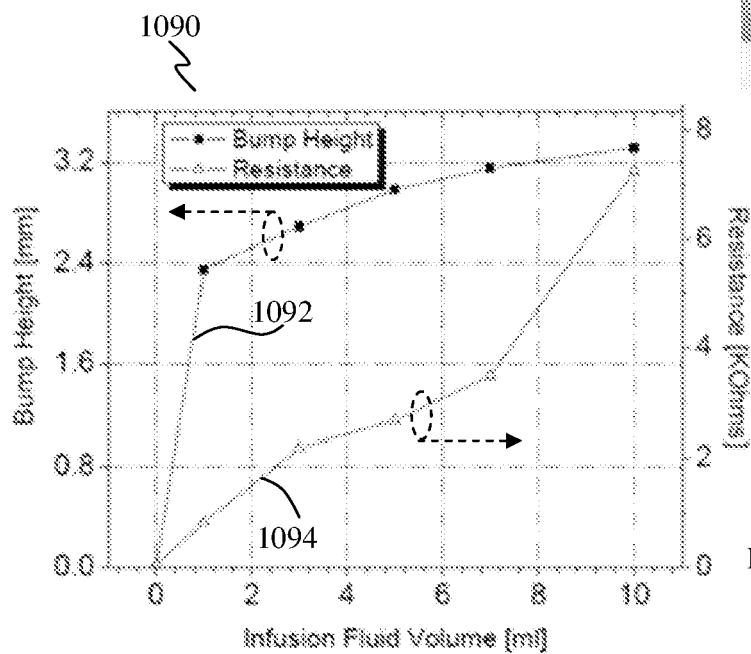

FIG. 10B