

(

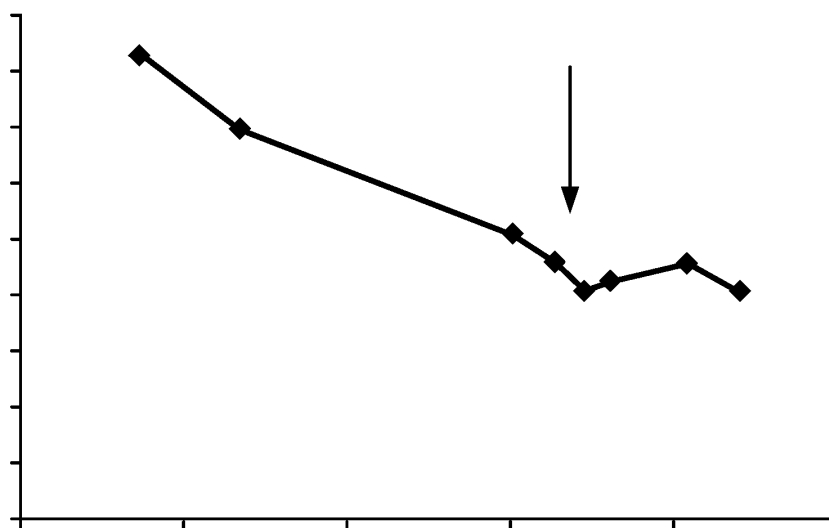

Figure 2 represents the histopathological improvement following treatment with compound 1.

