

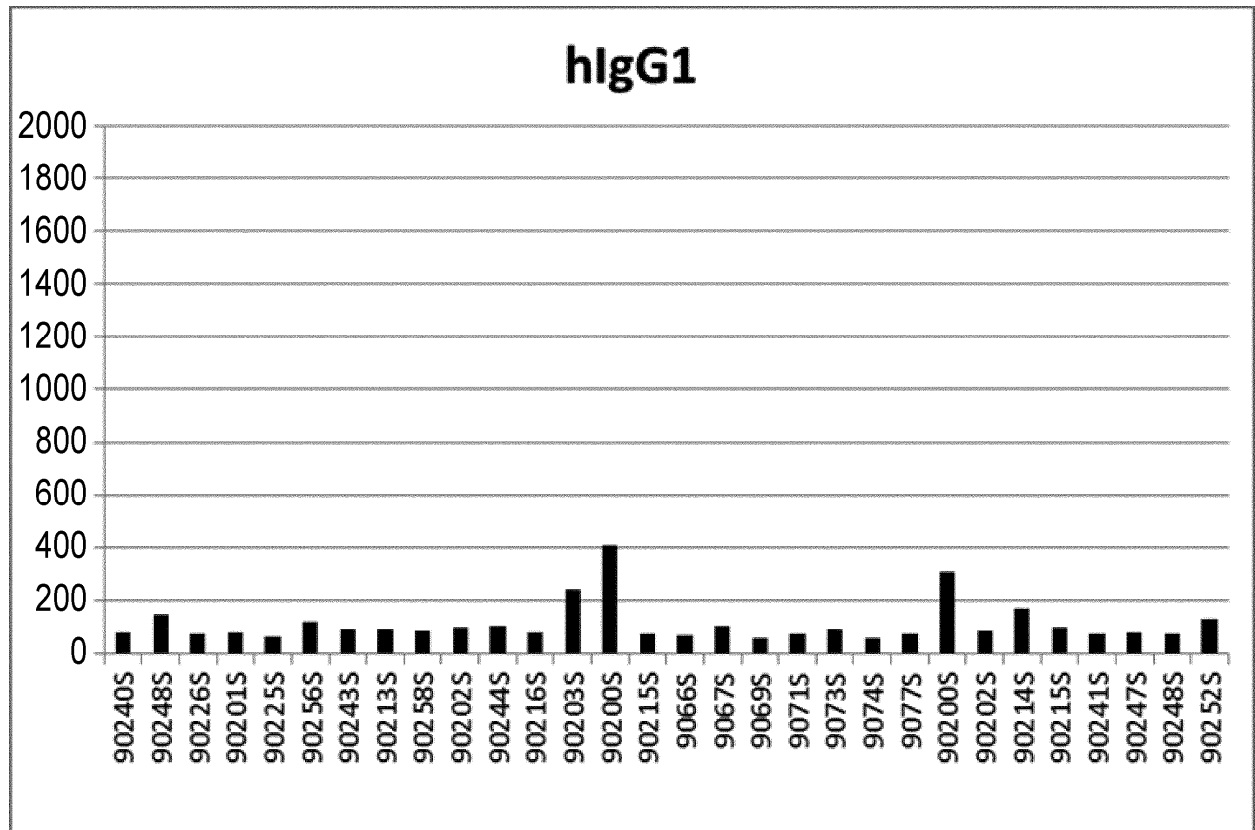


FIG. 1

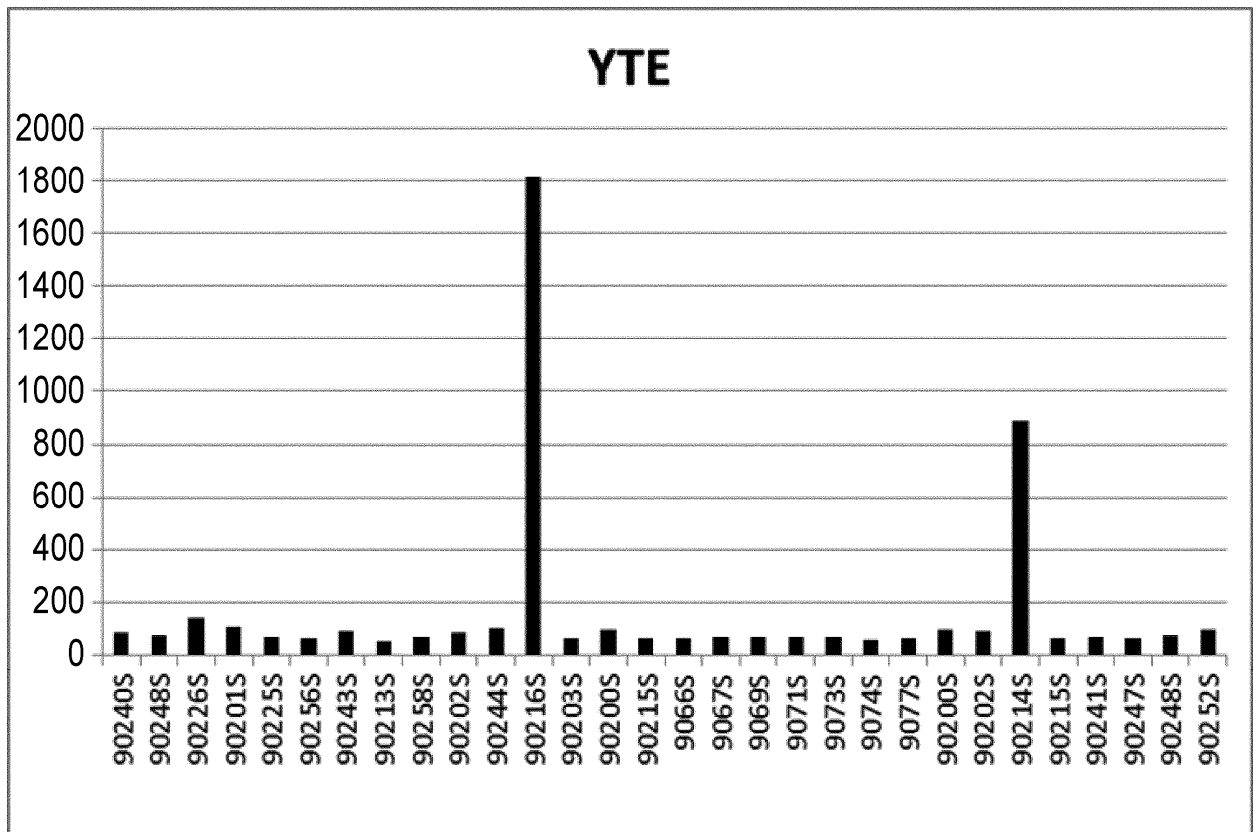

FIG. 2

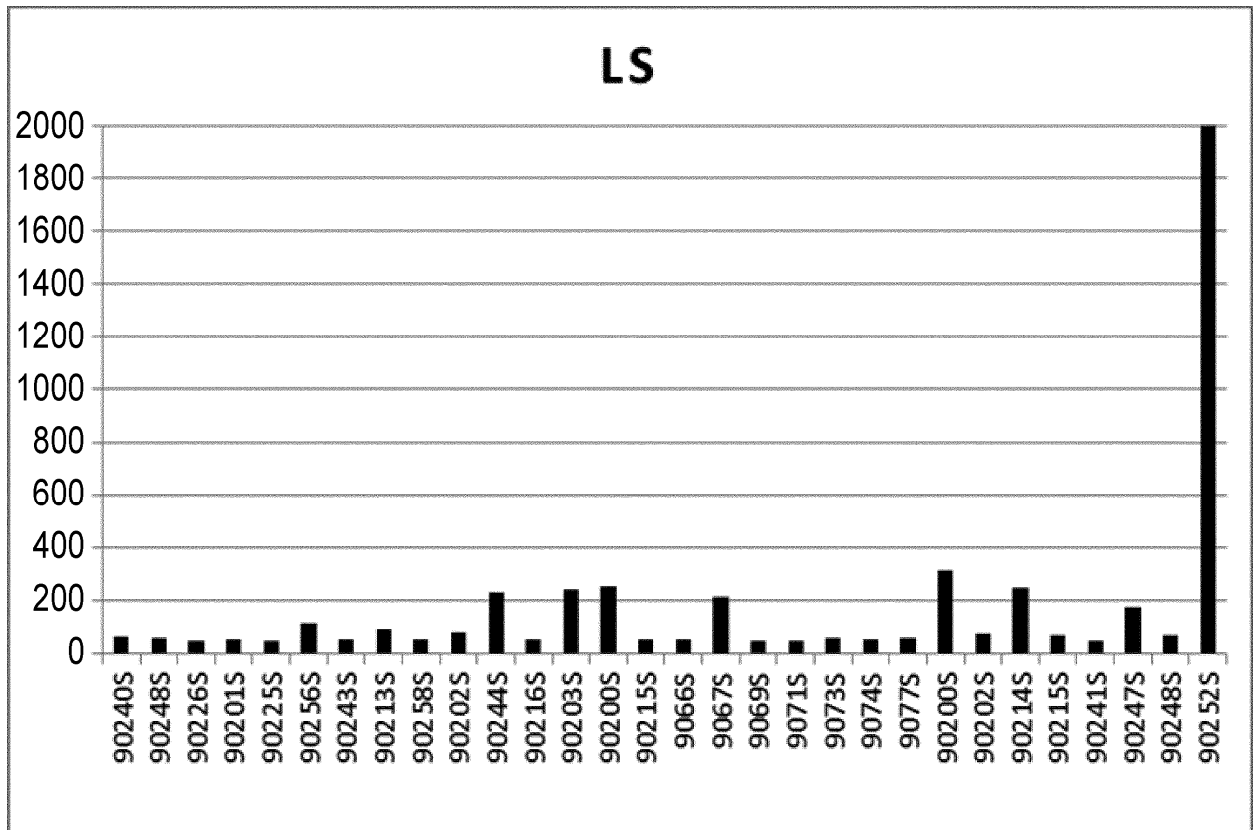

FIG. 3

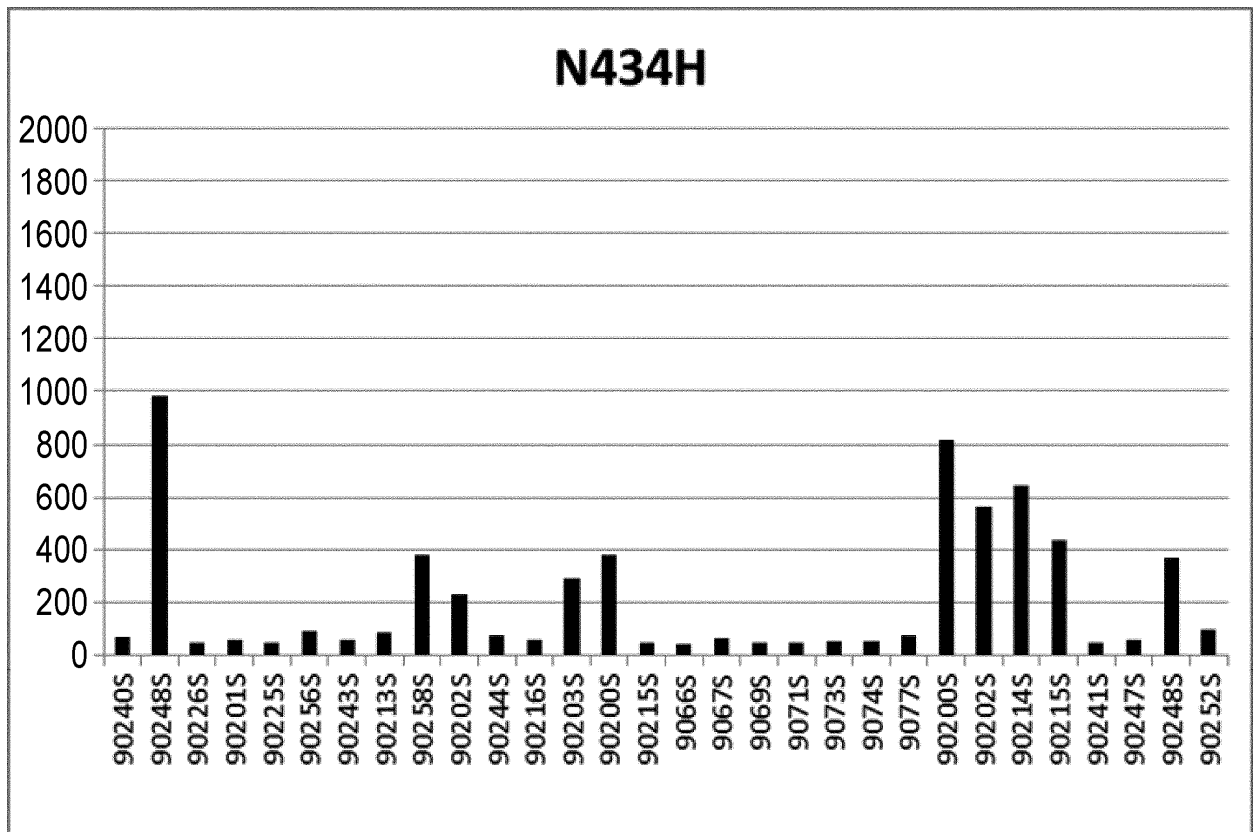

FIG. 4

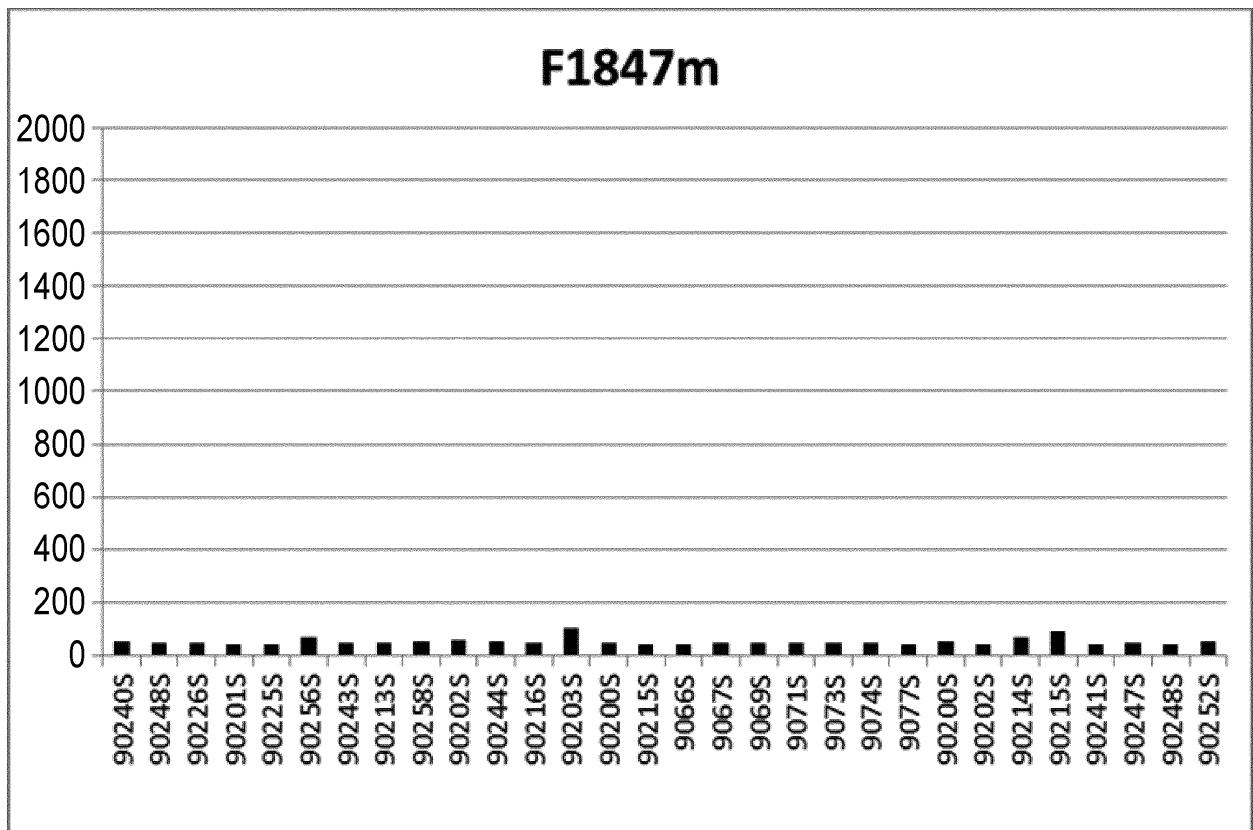

FIG. 5

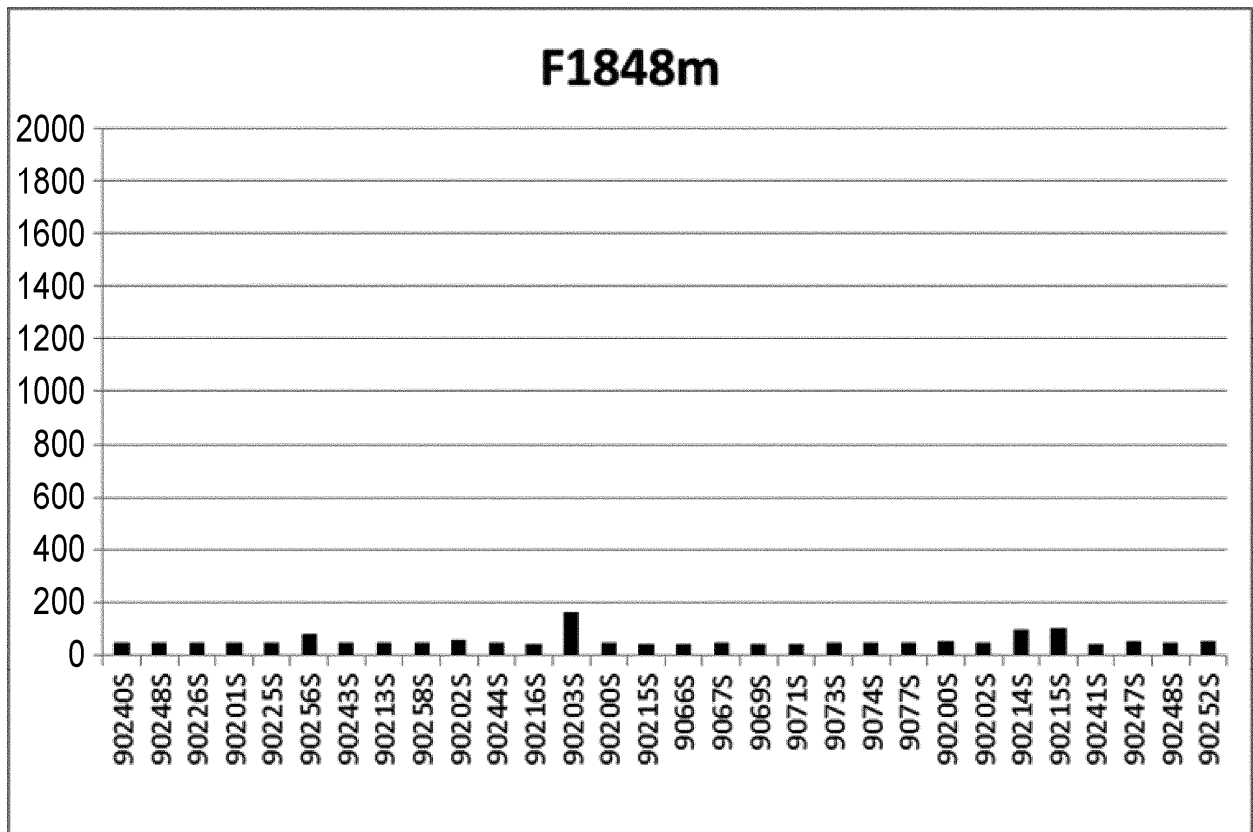

FIG. 6

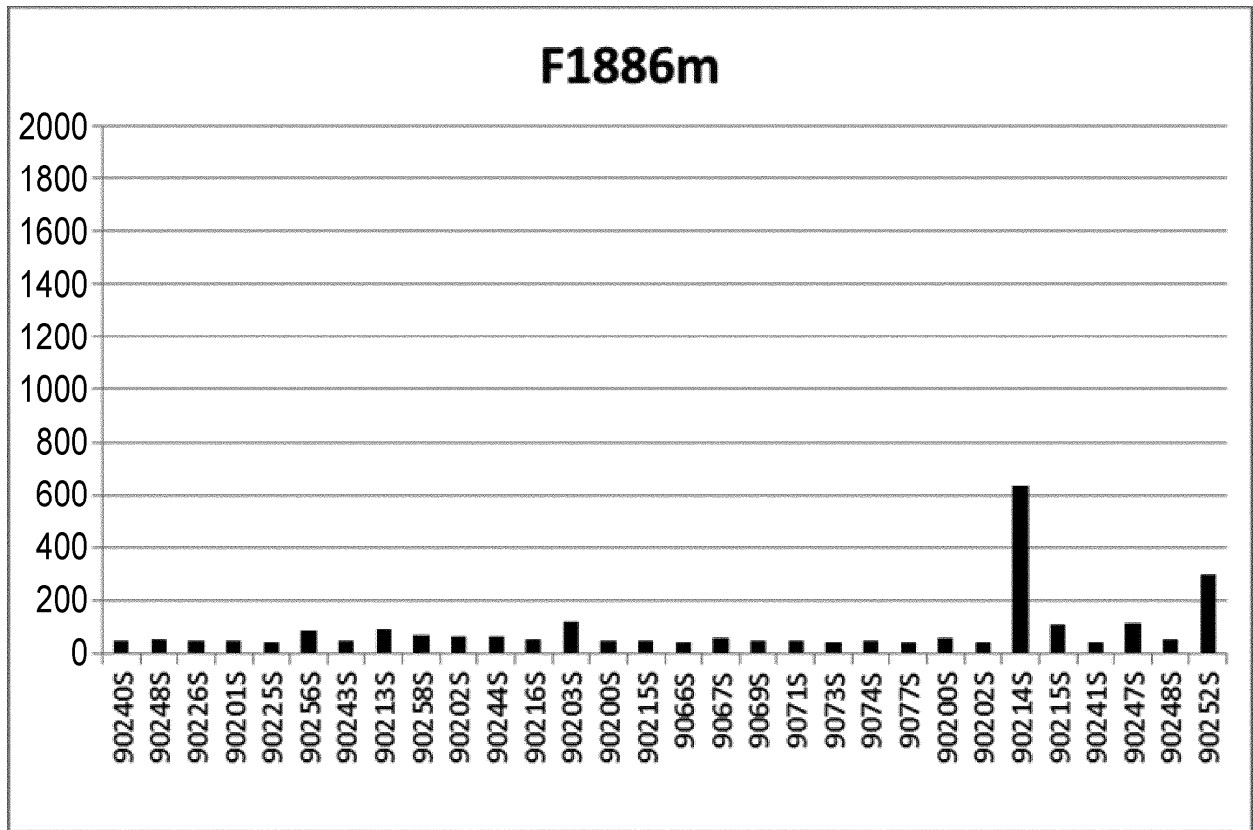

FIG. 7

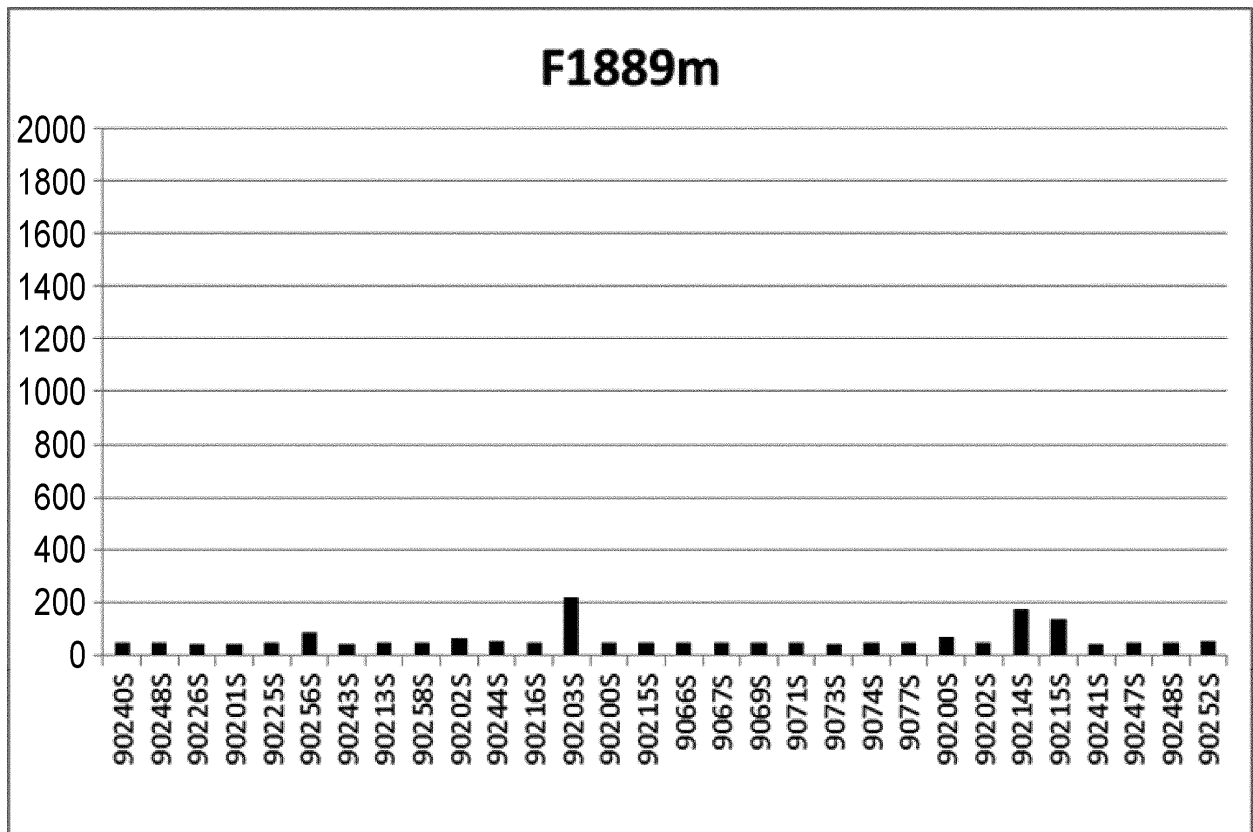

FIG. 8

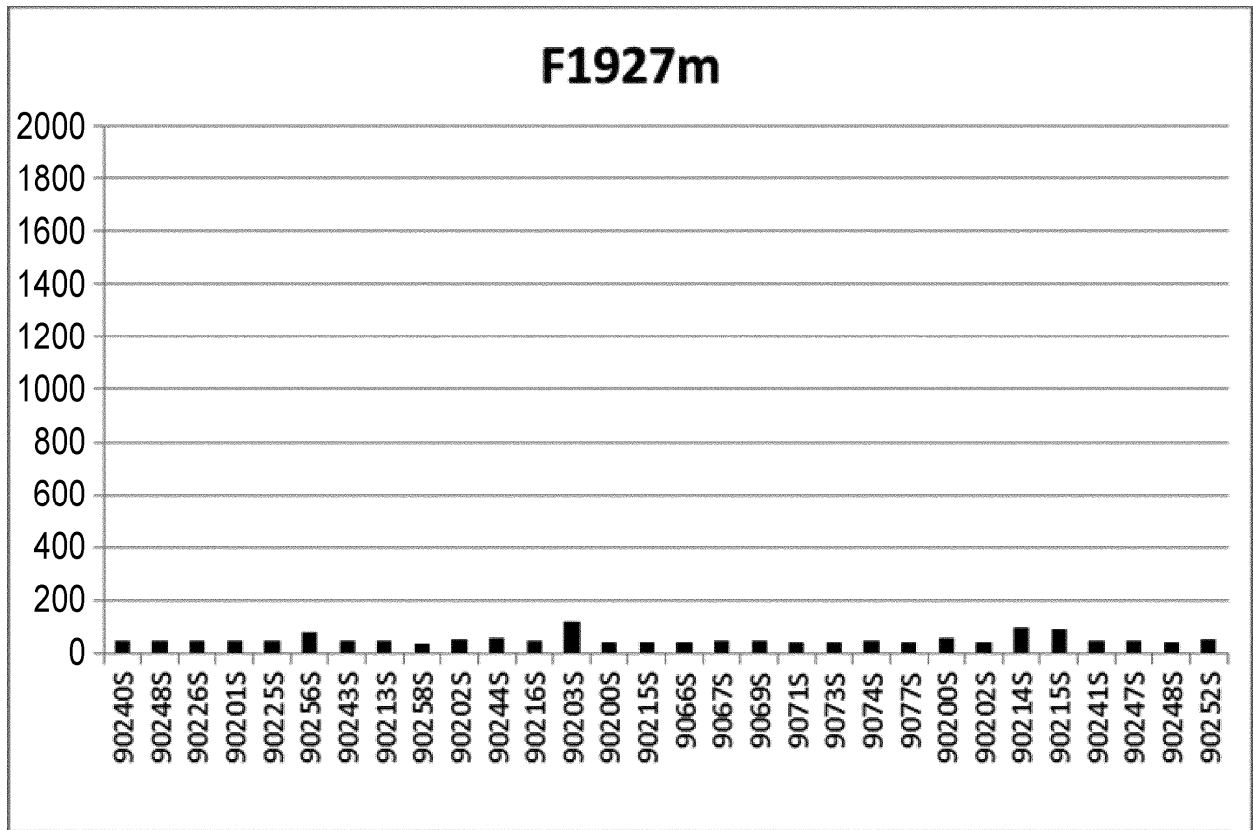

FIG. 9

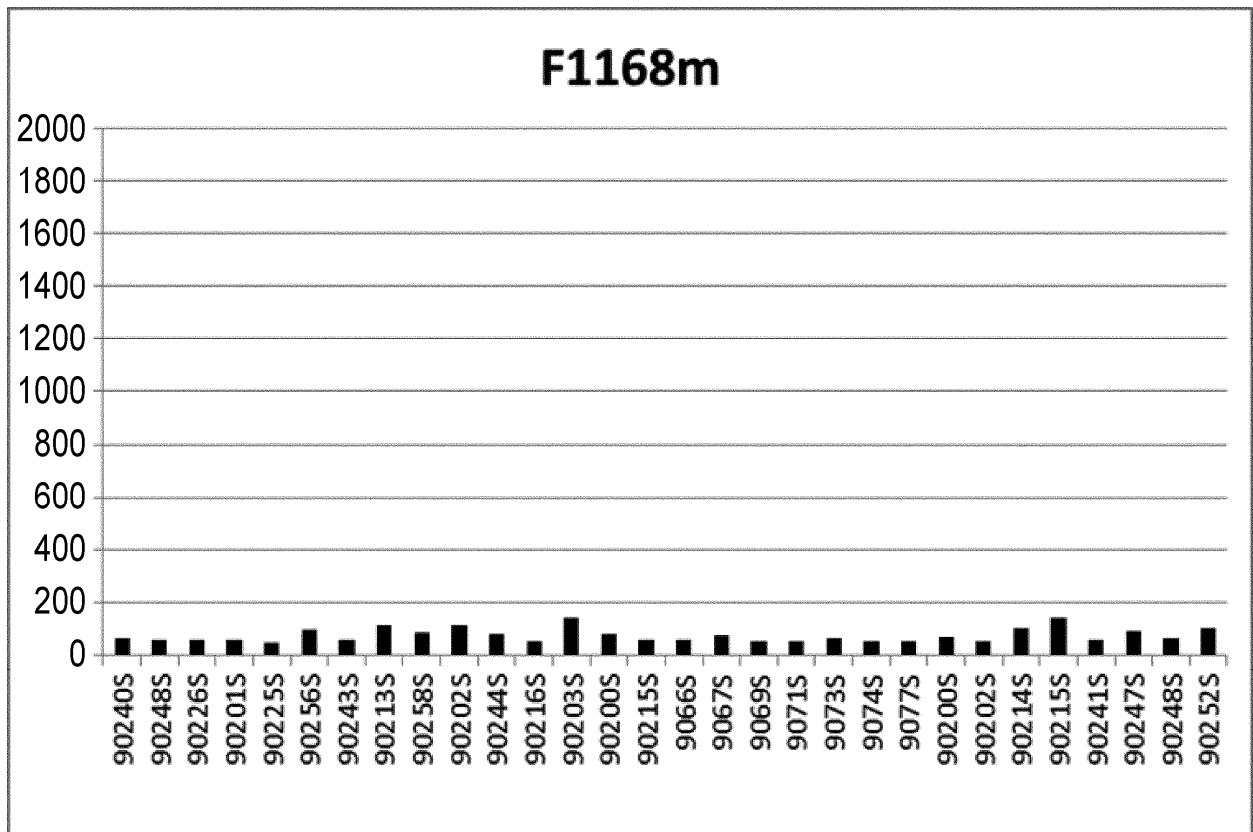

FIG. 10

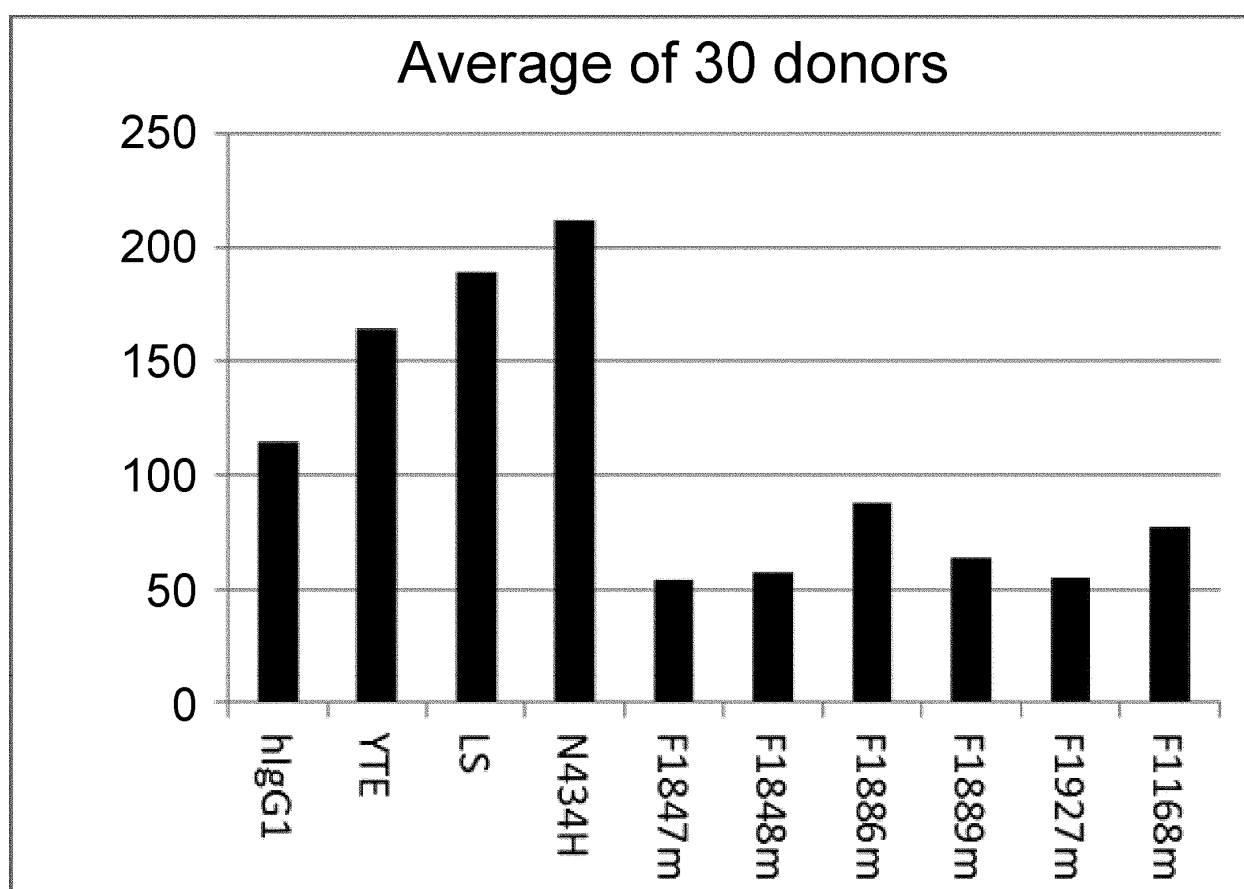

FIG. 11

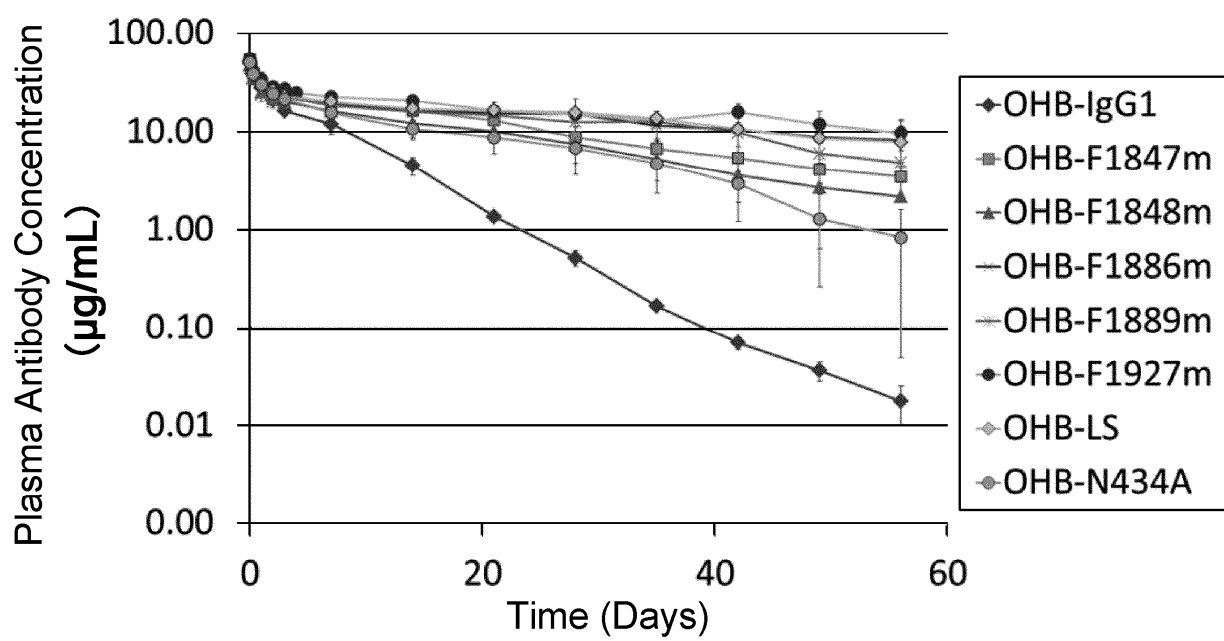

FIG. 12

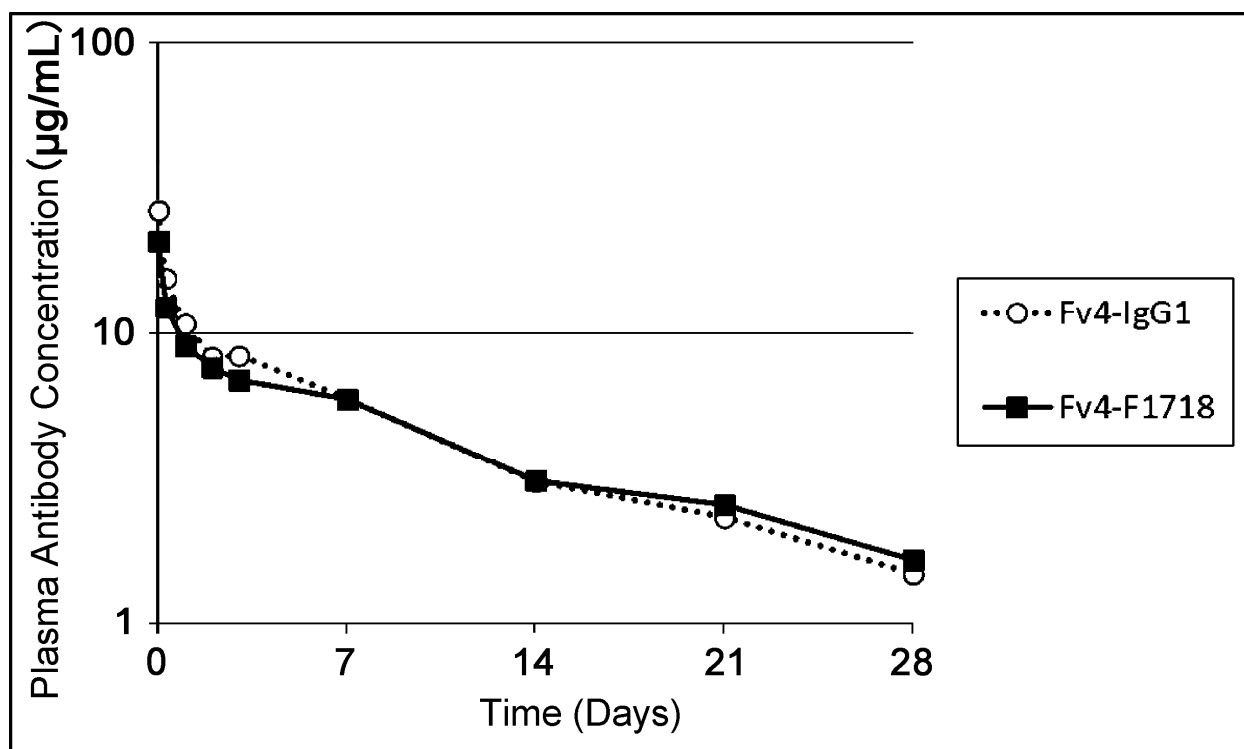

FIG. 13

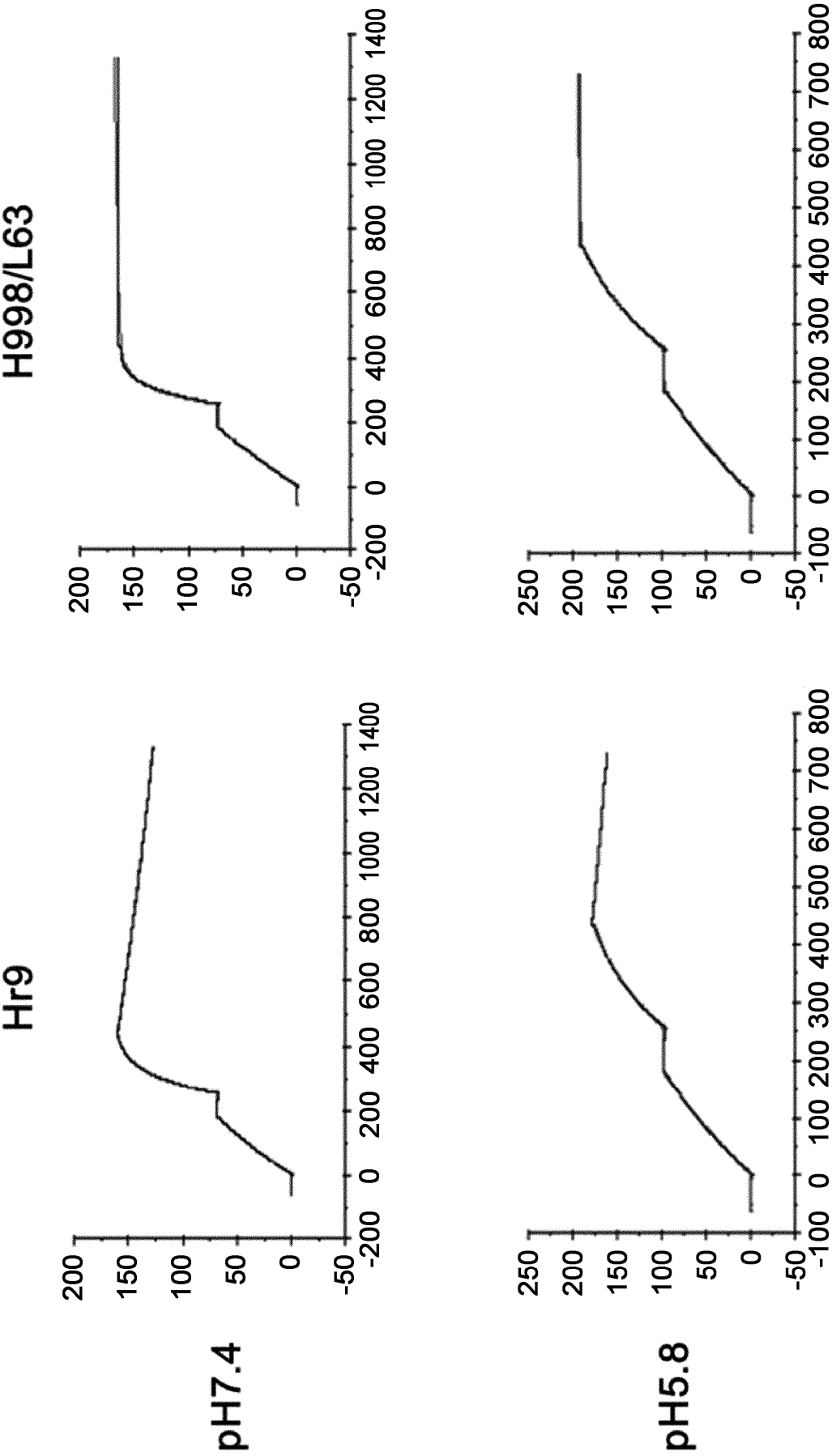

FIG. 14

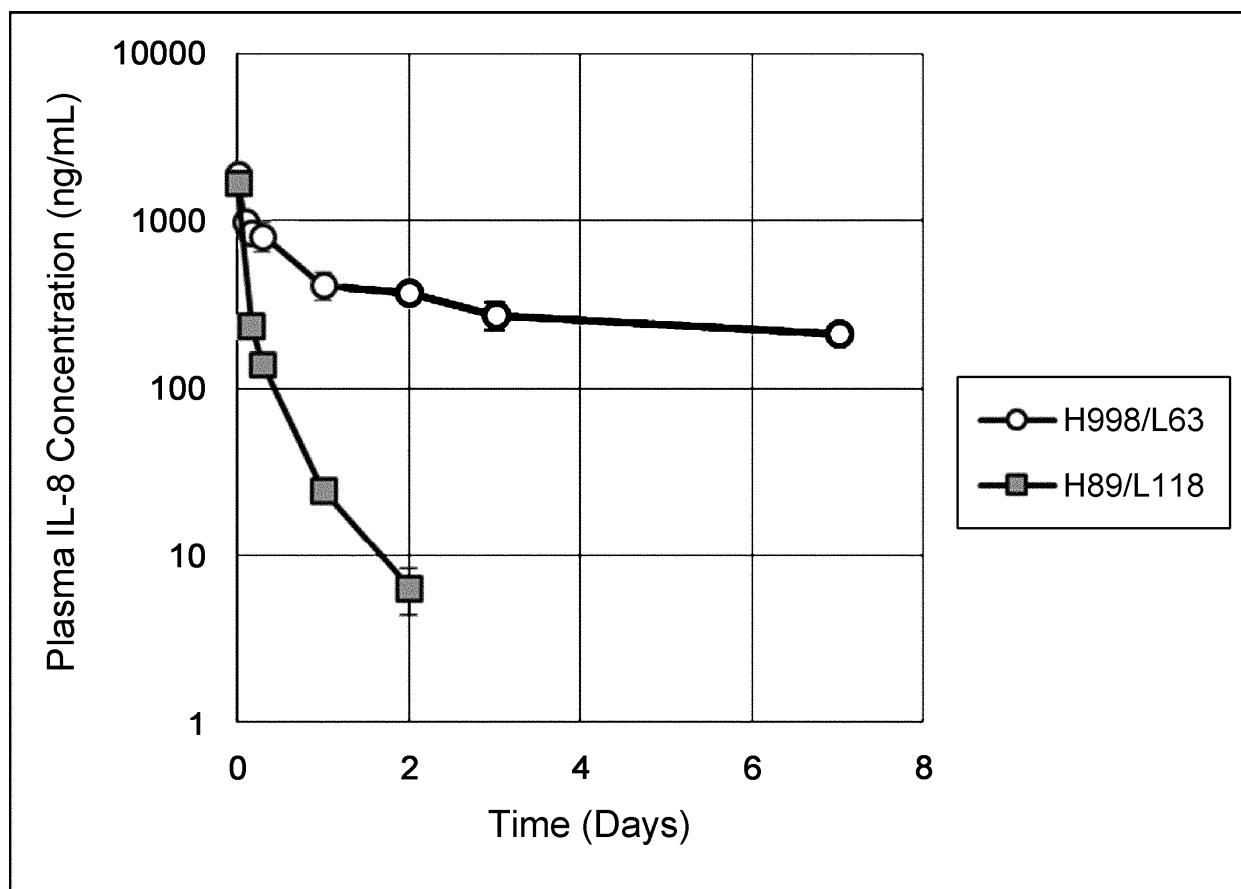

FIG. 15

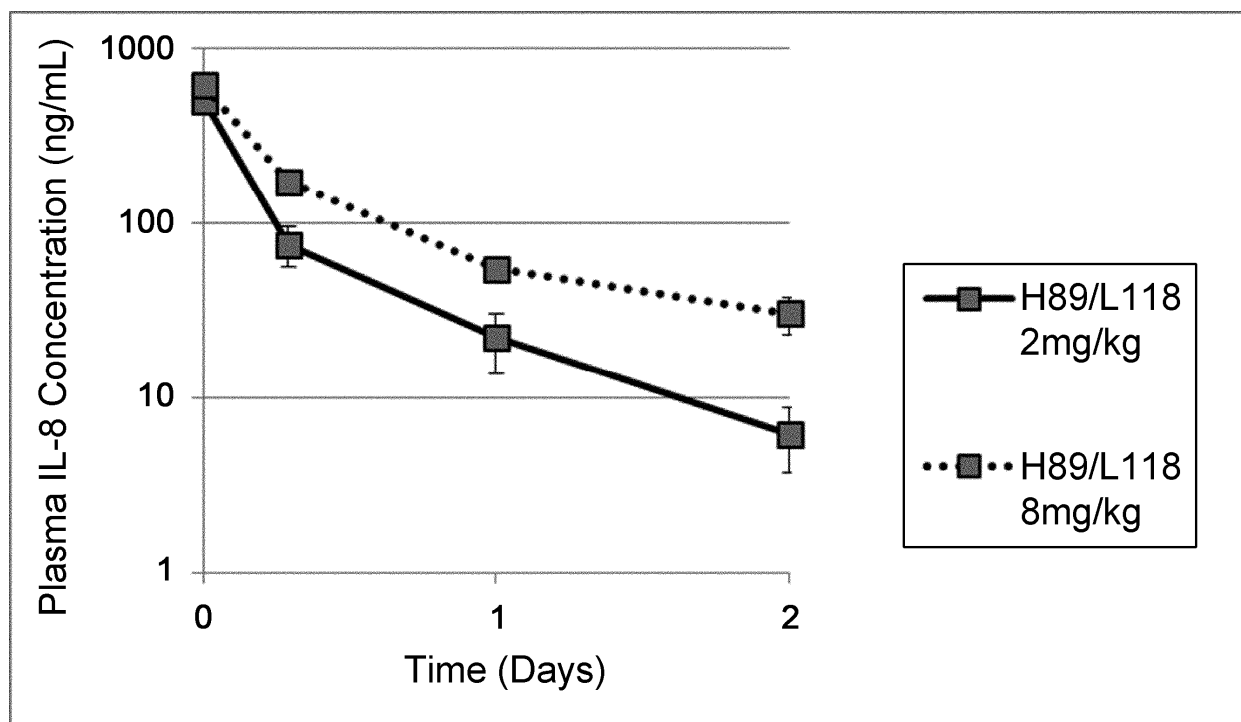

FIG. 16

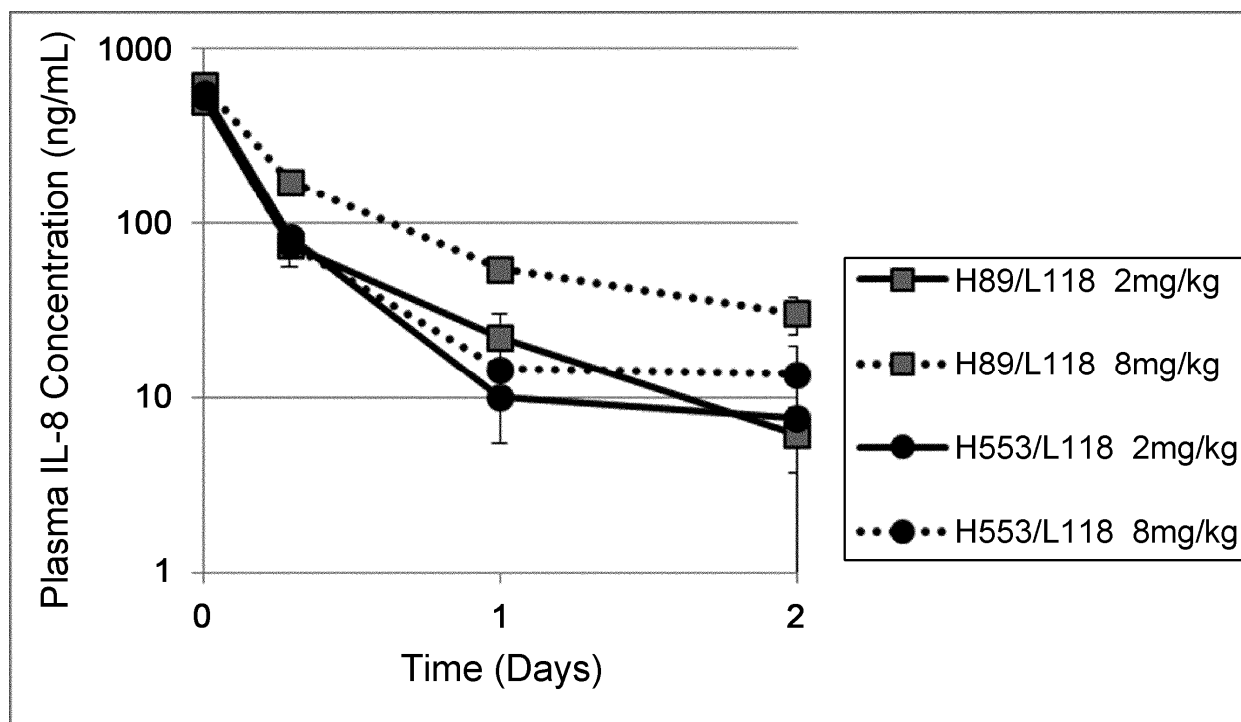

FIG. 17

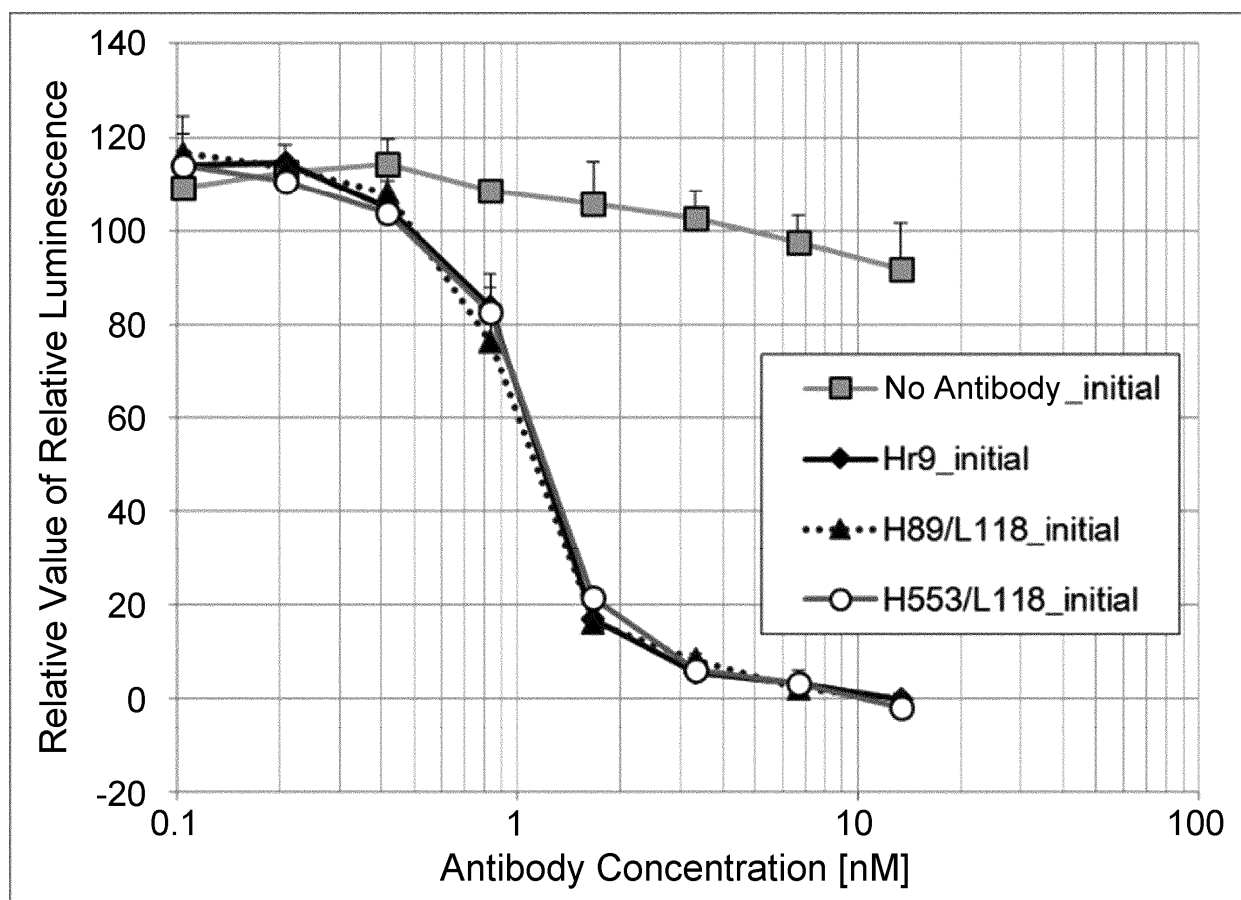

FIG. 18-1

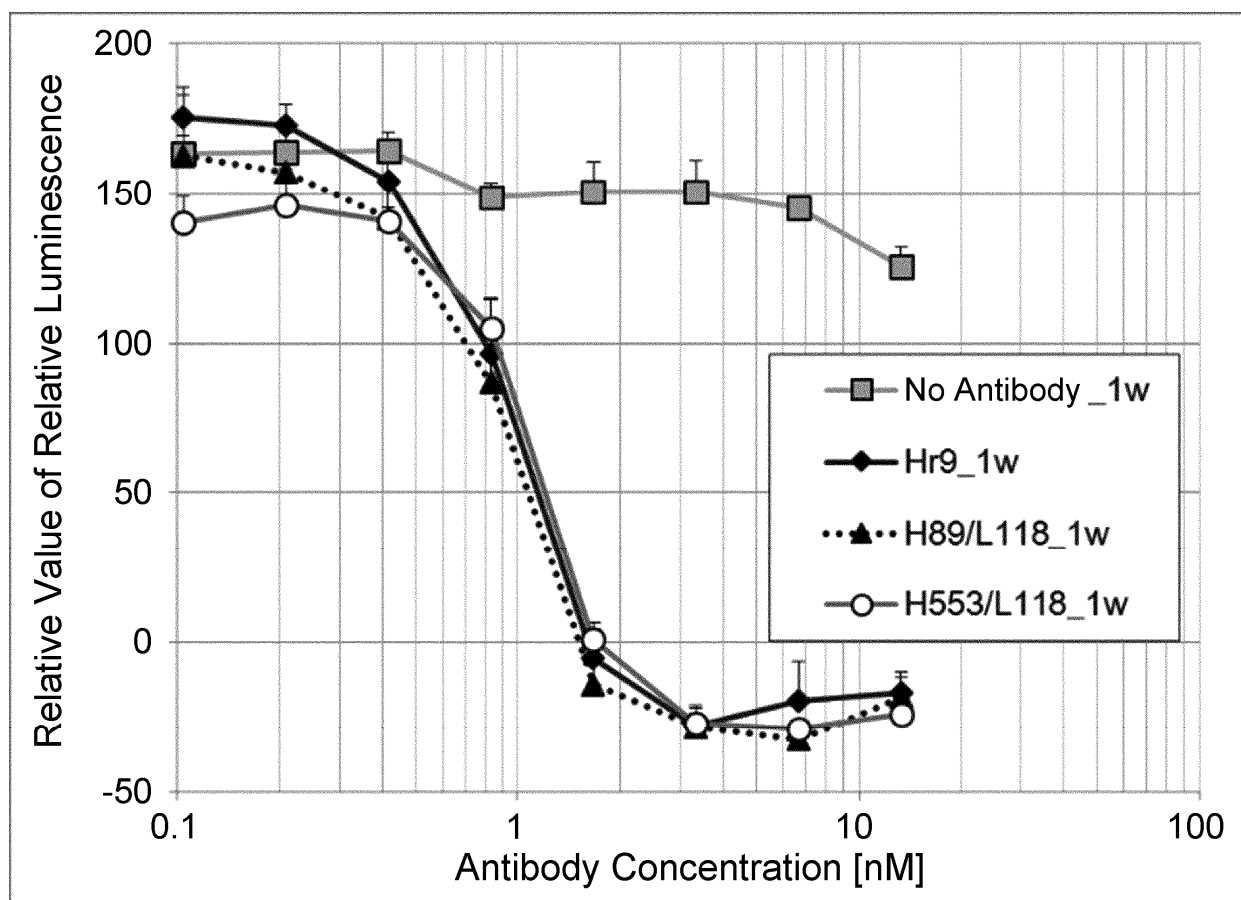

FIG. 18-2

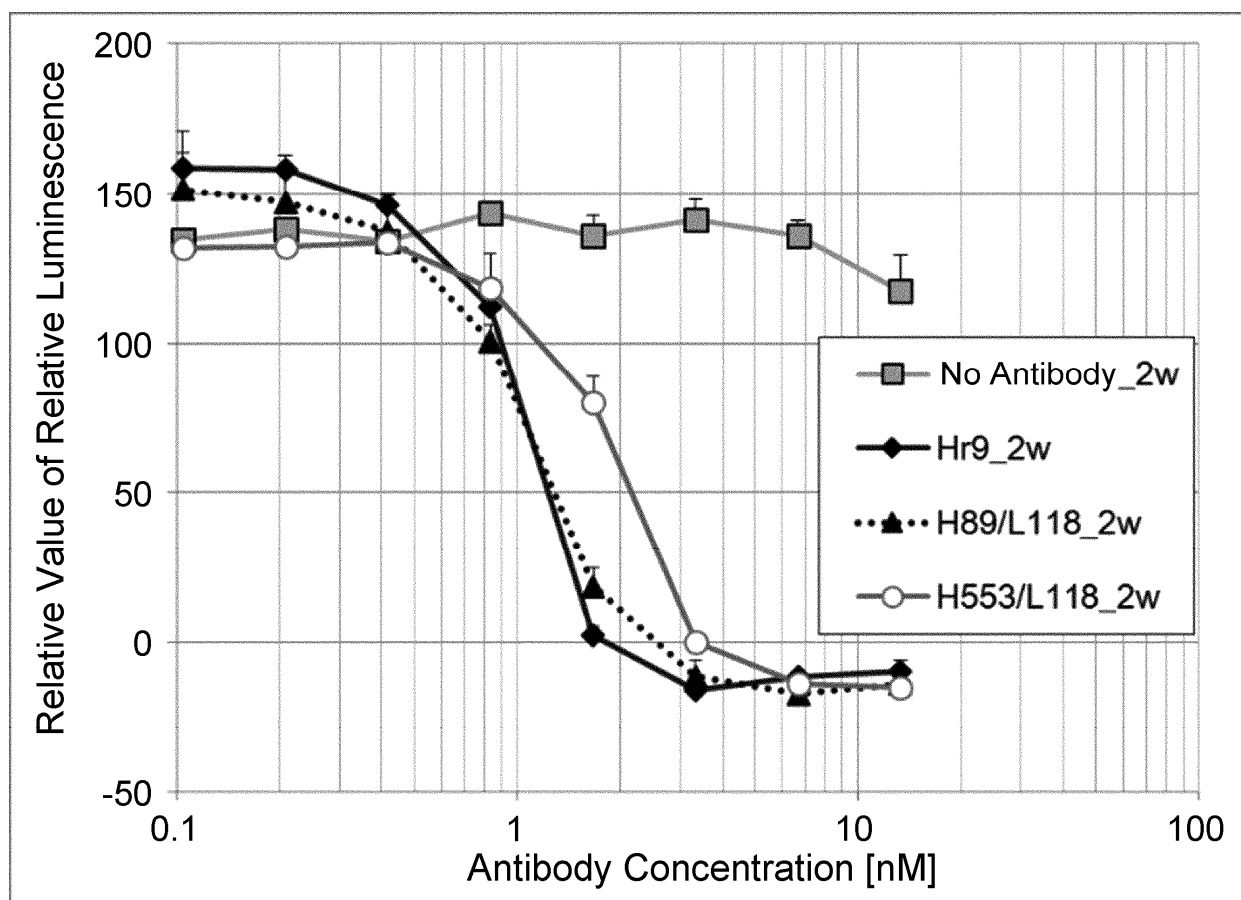

FIG. 18-3

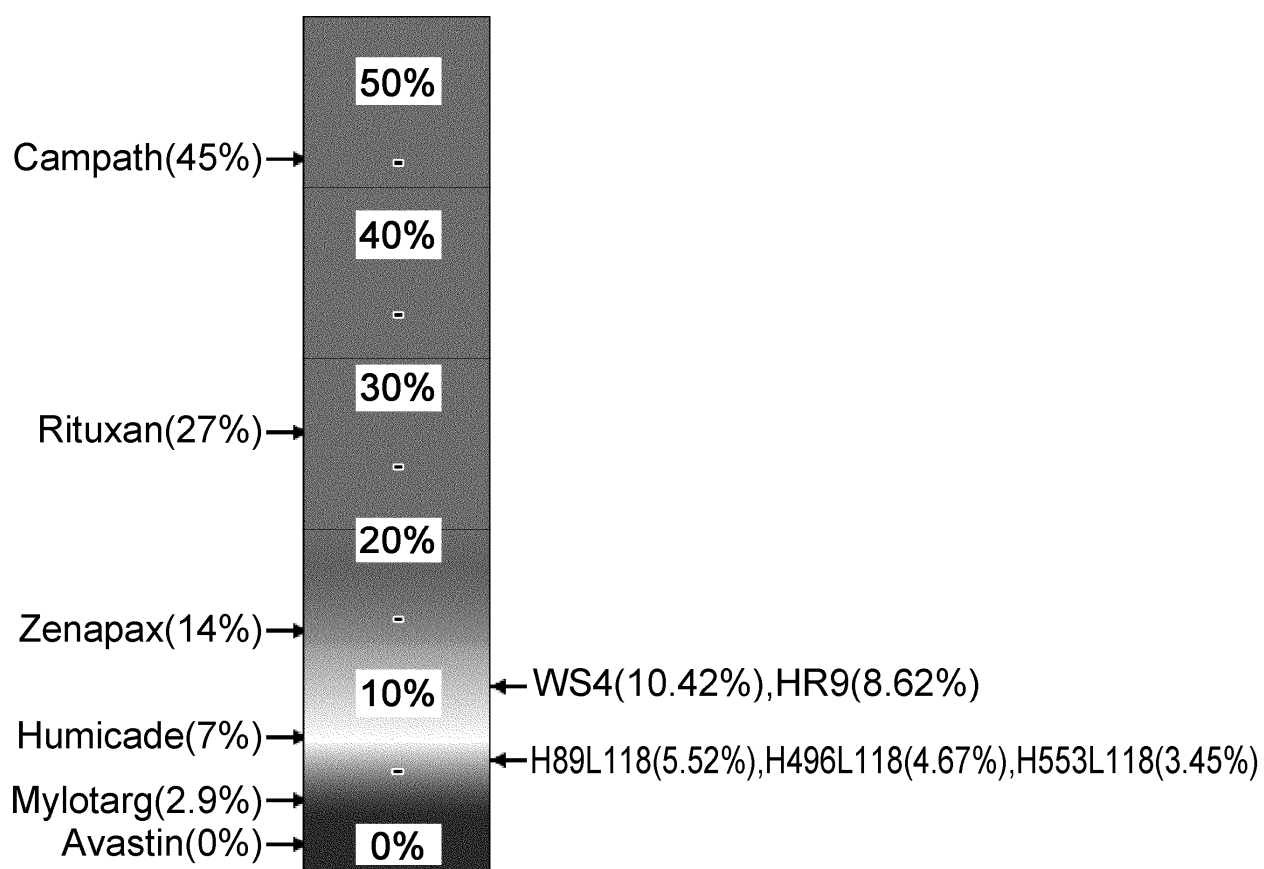

FIG. 19

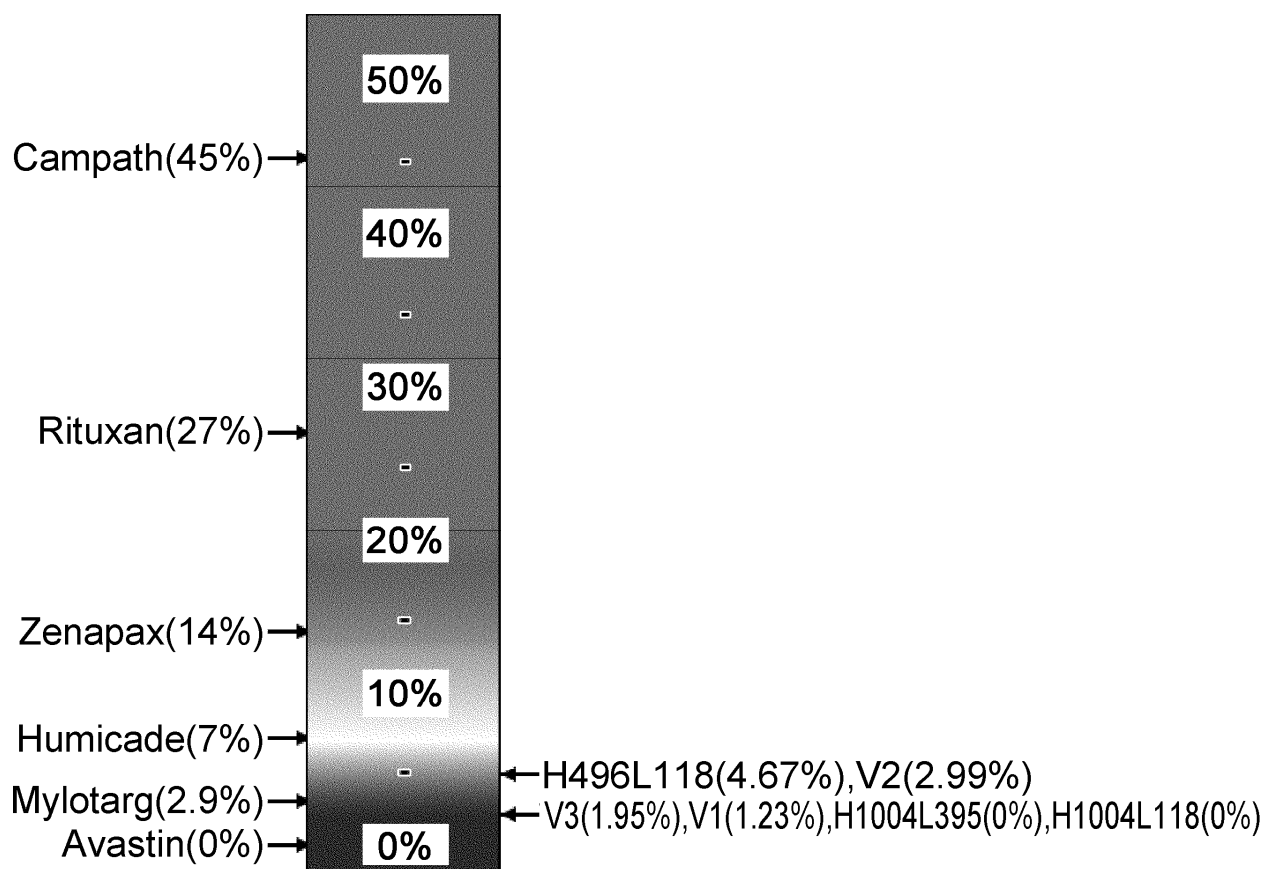

FIG. 20

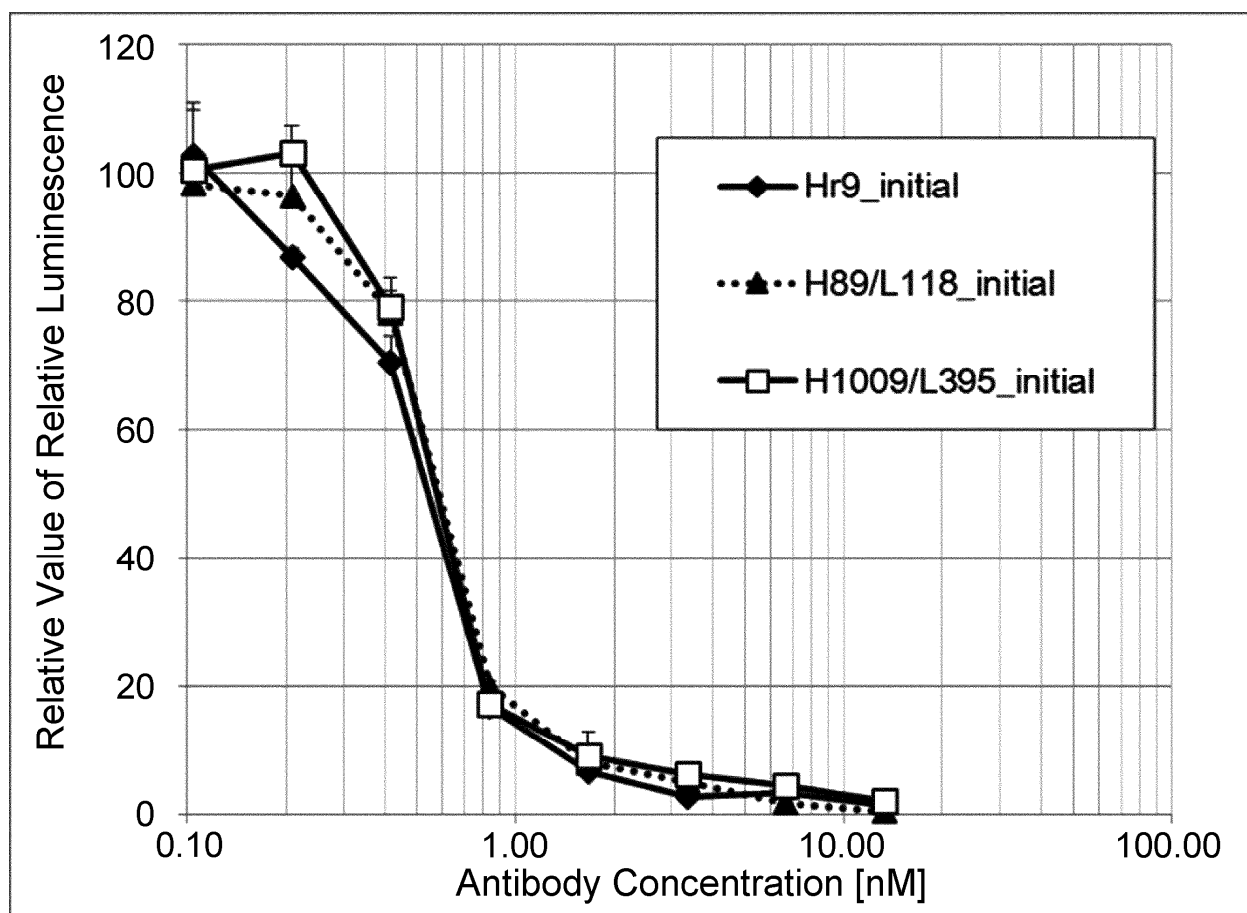

FIG. 21-1

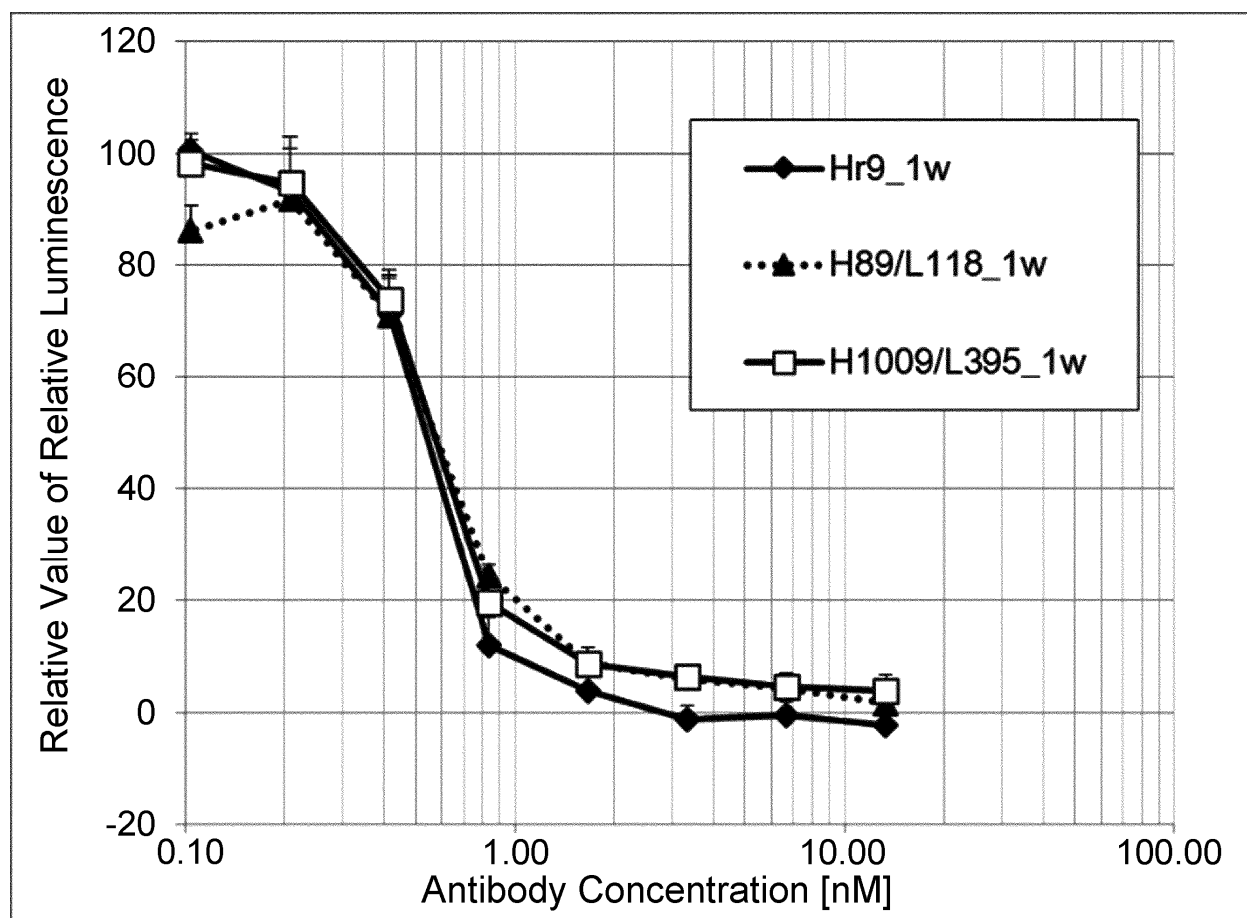

FIG. 21-2

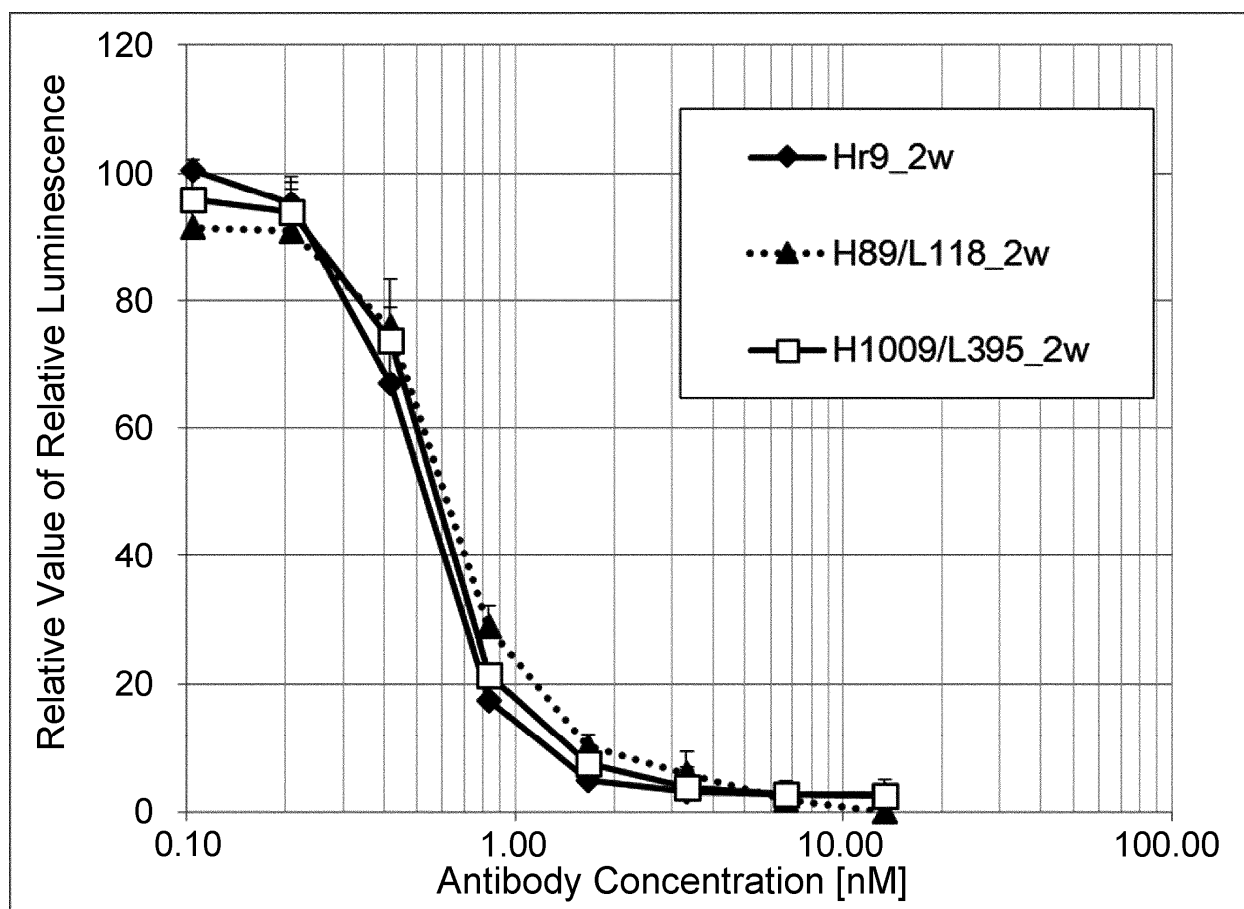

FIG. 21-3

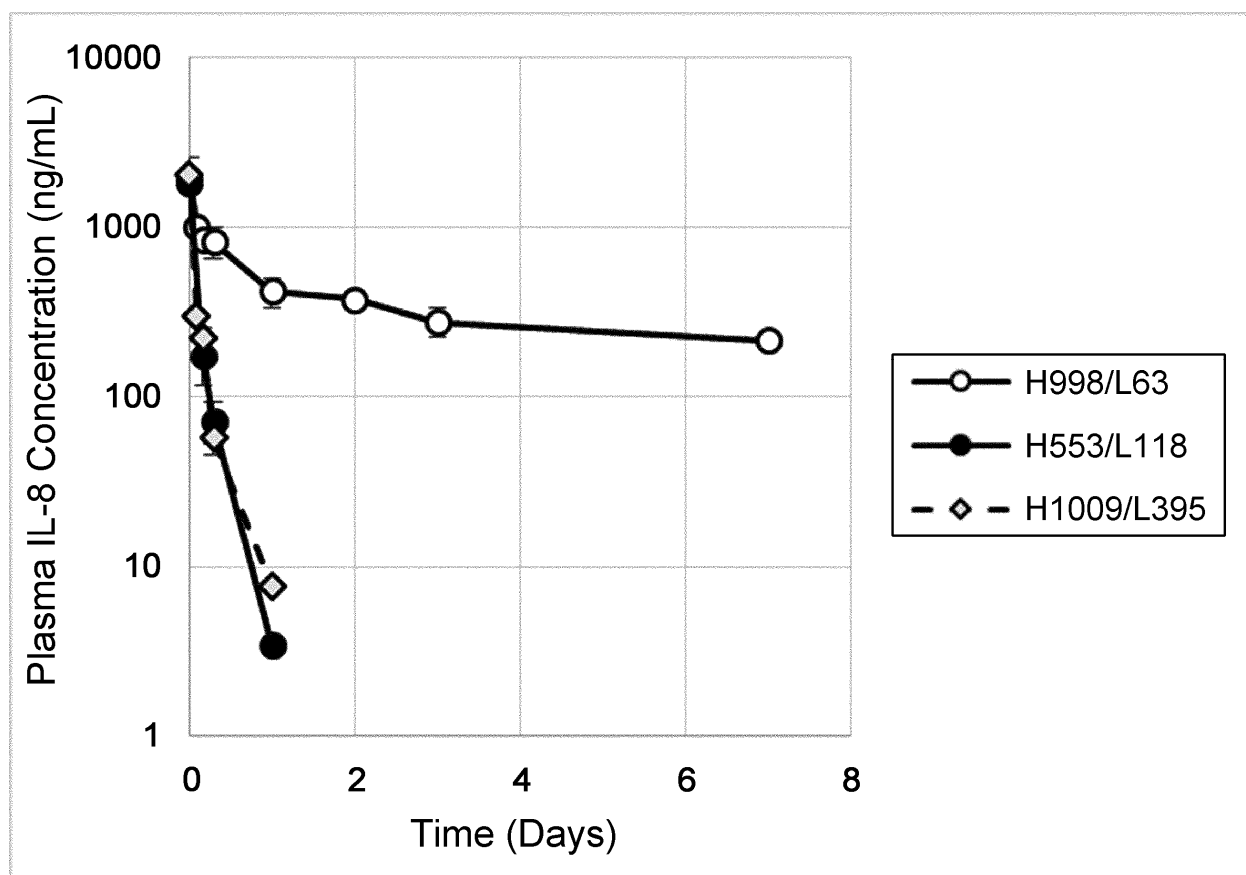

FIG. 22

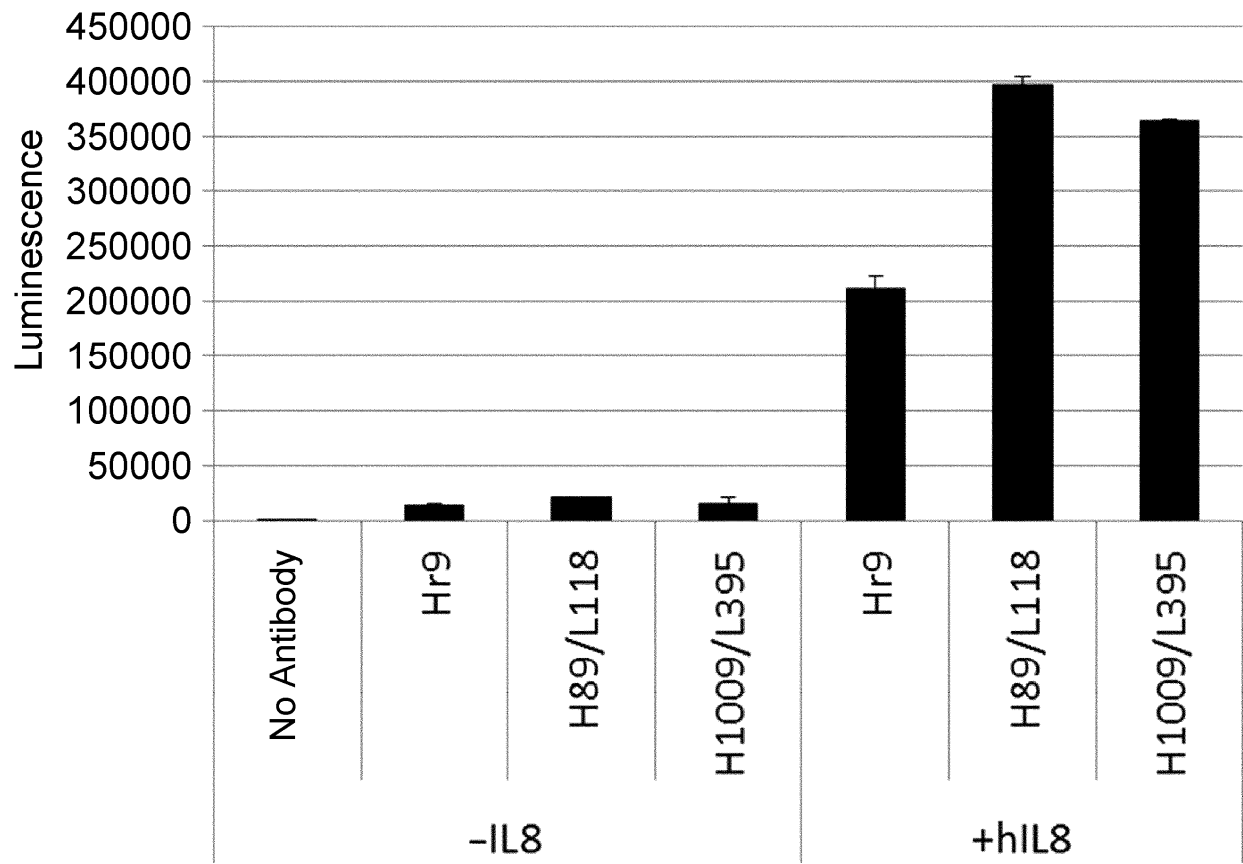

FIG. 23

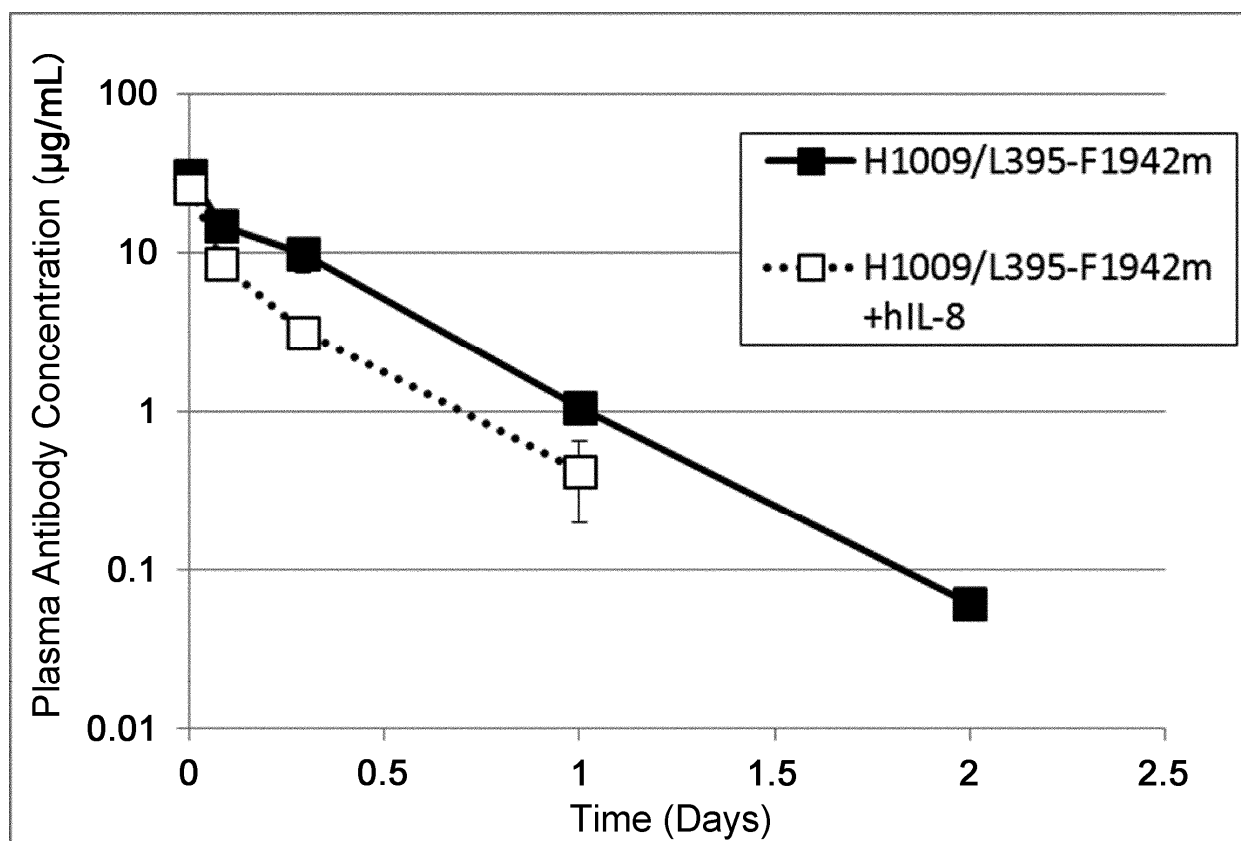

FIG. 24

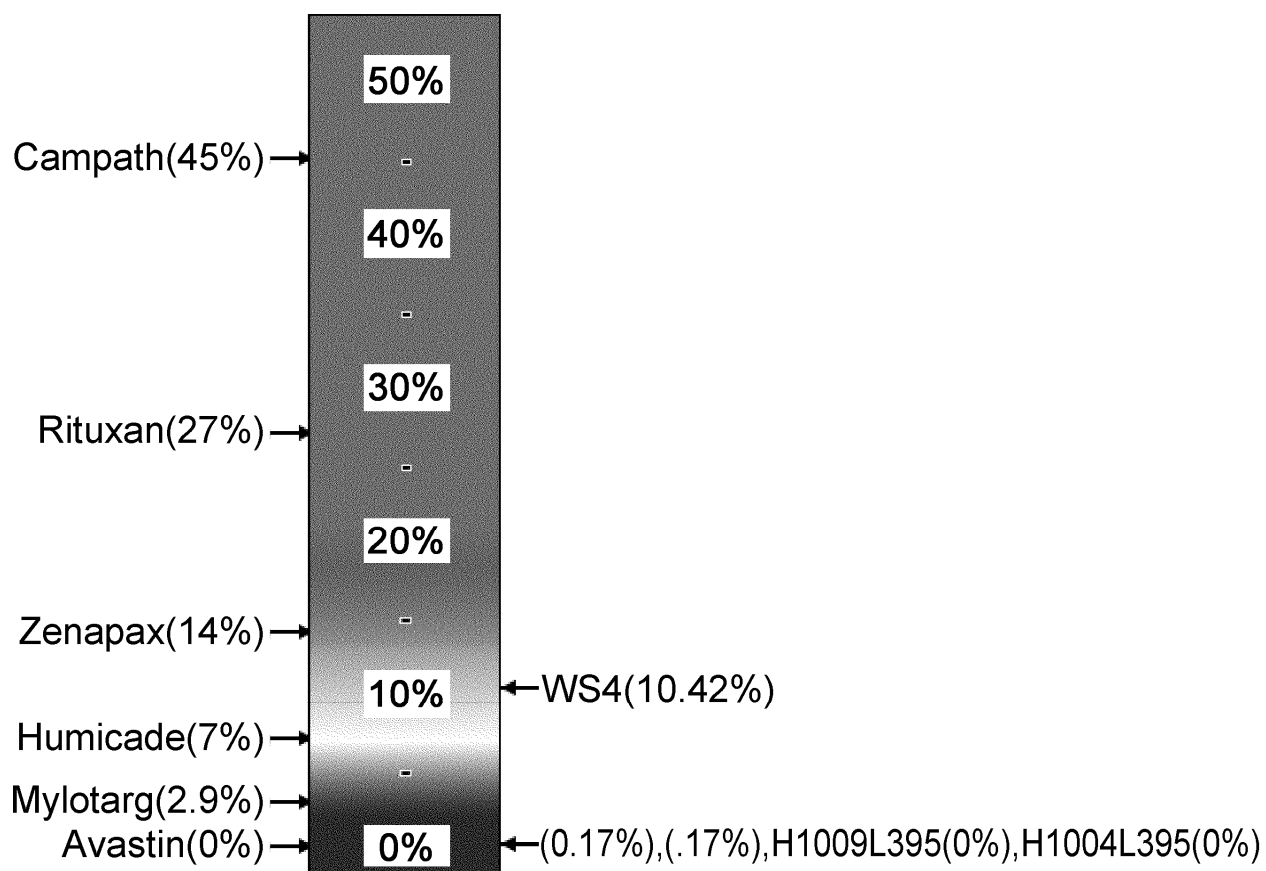

FIG. 25

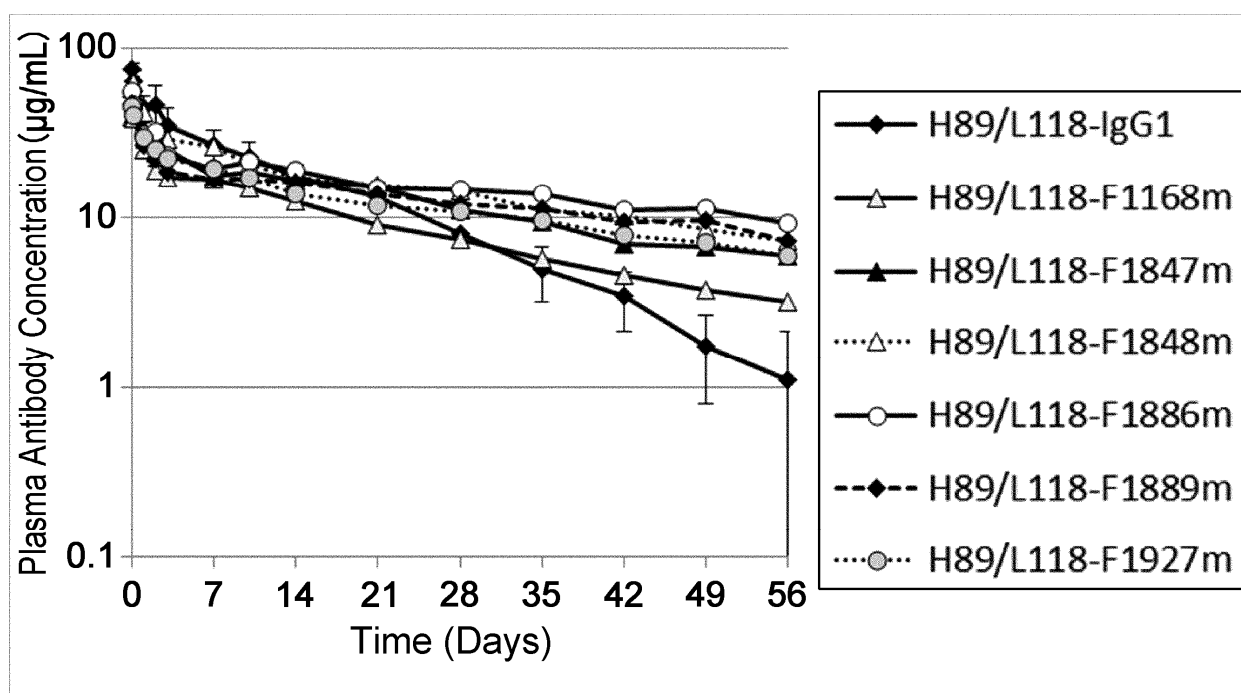

FIG. 26

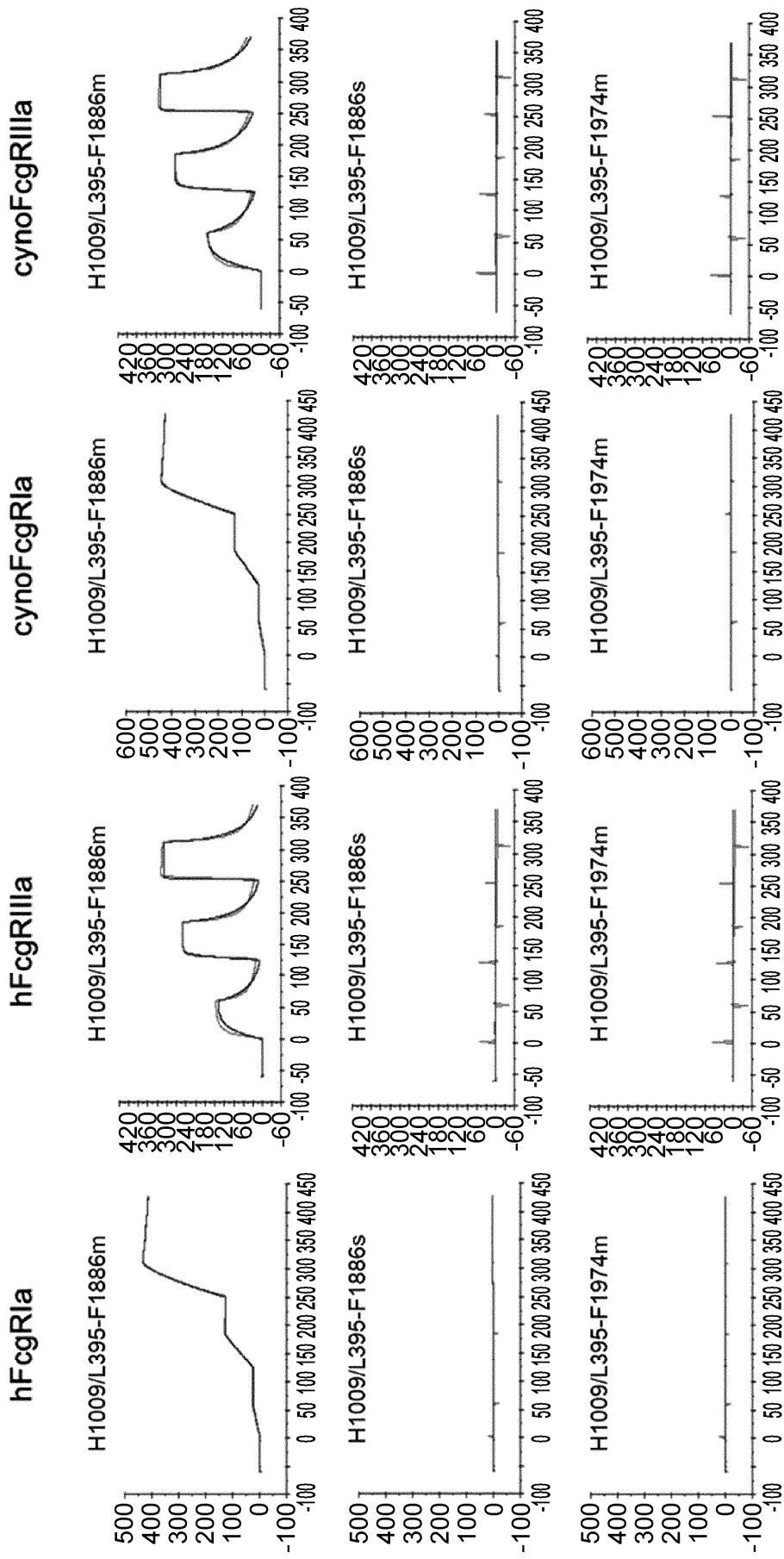

FIG. 27

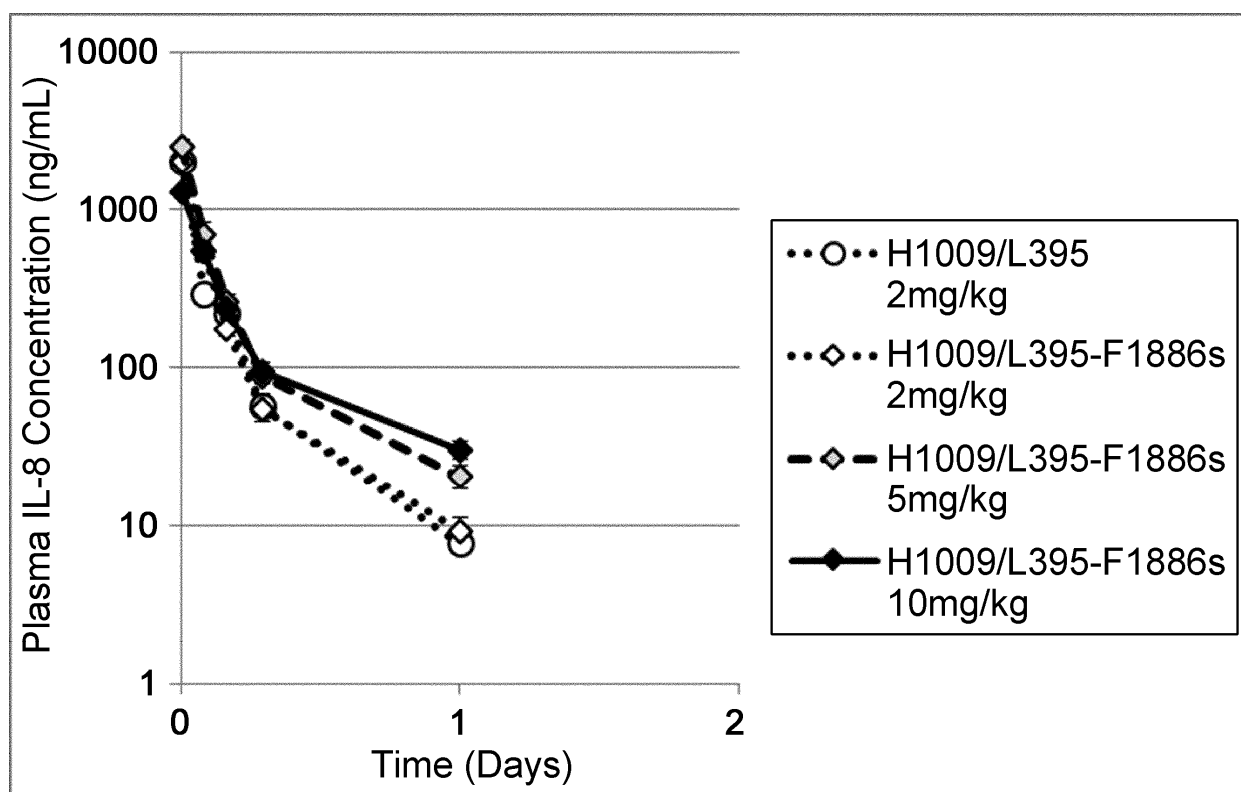

FIG. 28

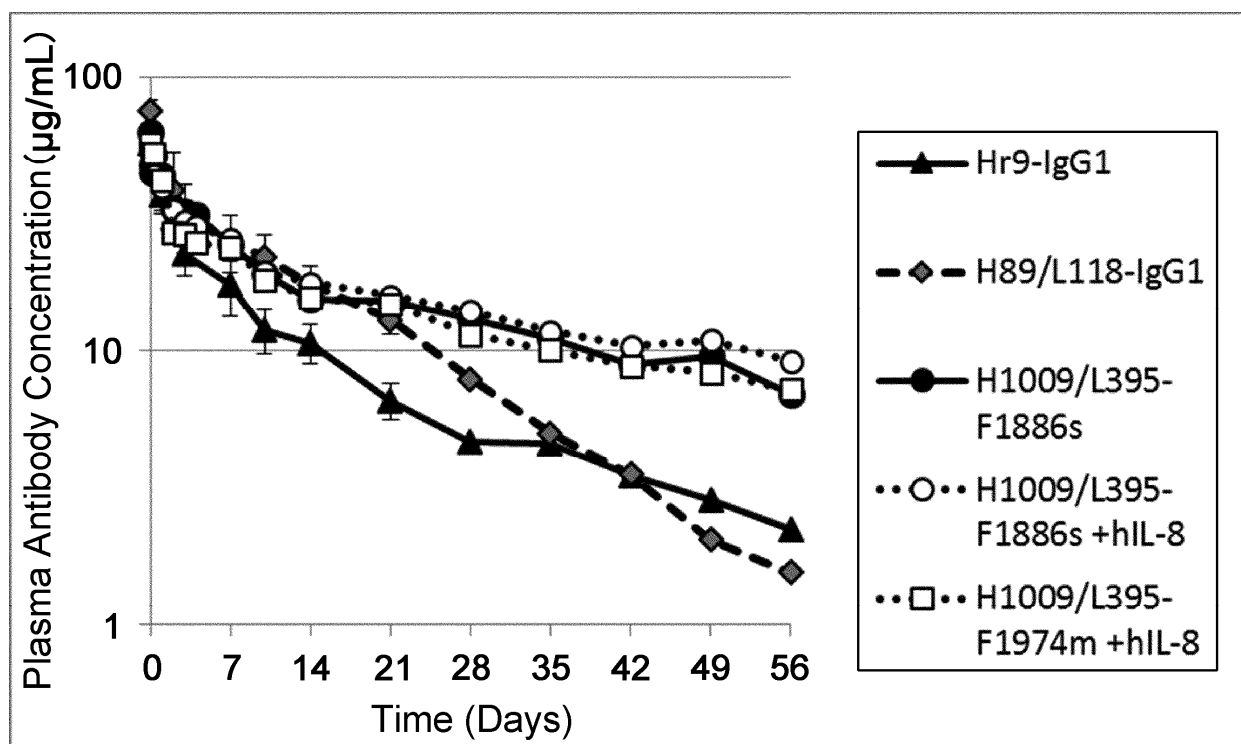

FIG. 29

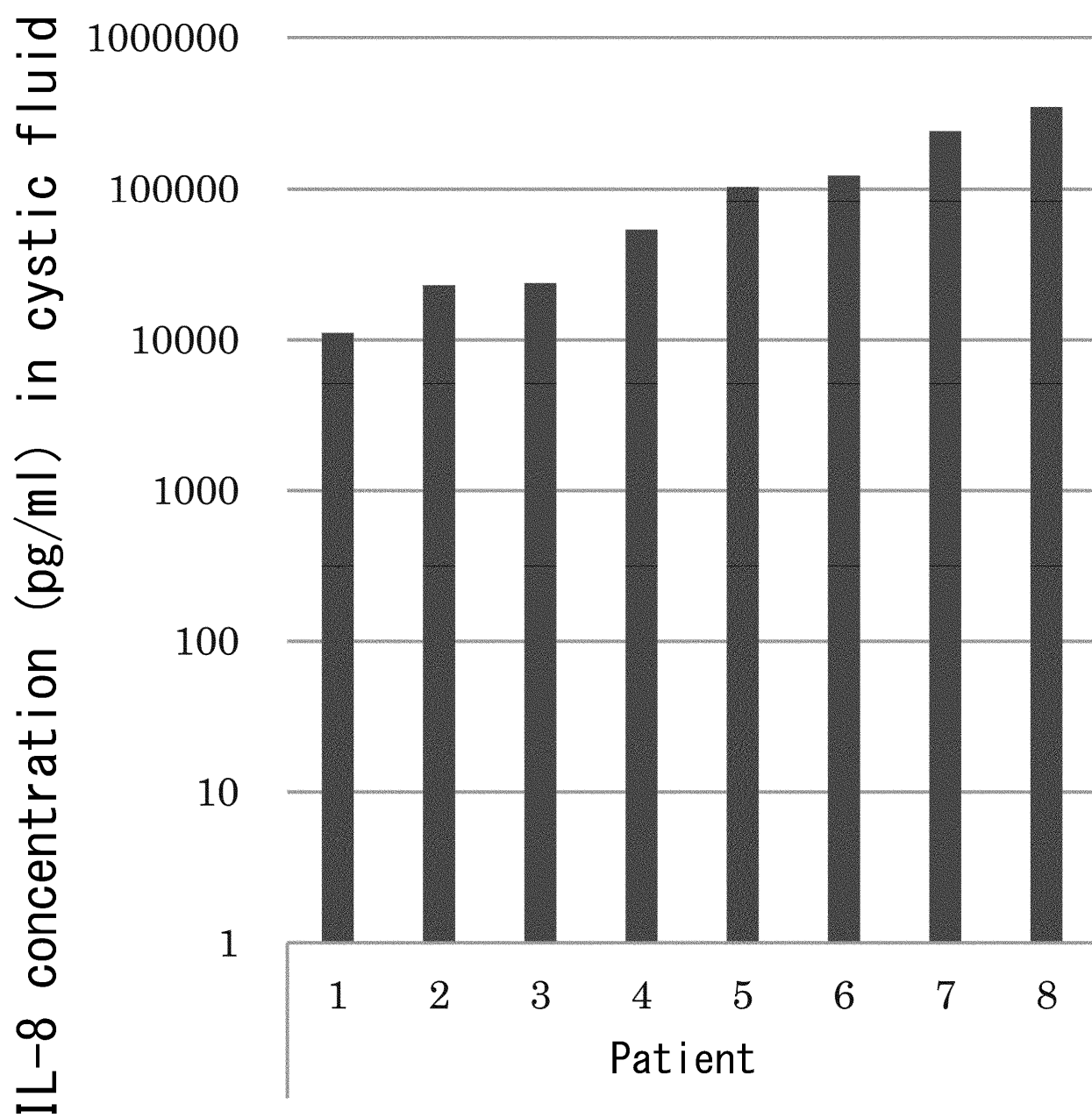

FIG. 30

Size

Area		Depth	Size			Total score
			<3mm	3-10mm	>10mm	
Other peritoneal walls		Superficial	1	2	4	
		Deep	2	4	6	
Ovary	Left	Superficial	1	2	4	
		Deep	4	16	20	
	Right	Superficial	1	2	4	
		Deep	4	16	20	

Adhesion

Area		Unobliterated	Partially obliterated	Obliterated	Total score
Douglas' pouch		0	4	40	
Vesicouterine pouch		0	4	40	
Area	Depth	<1/3	1/3-2/3	>2/3	
Ovary	Left	Film-like	1	2	4
		Dense	4	8	16
	Right	Film-like	1	2	4
		Dense	4	8	16
Oviduct	Left	Film-like	1	2	4
		Dense	4	8	16
	Right	Film-like	1	2	4
		Dense	4	8	16



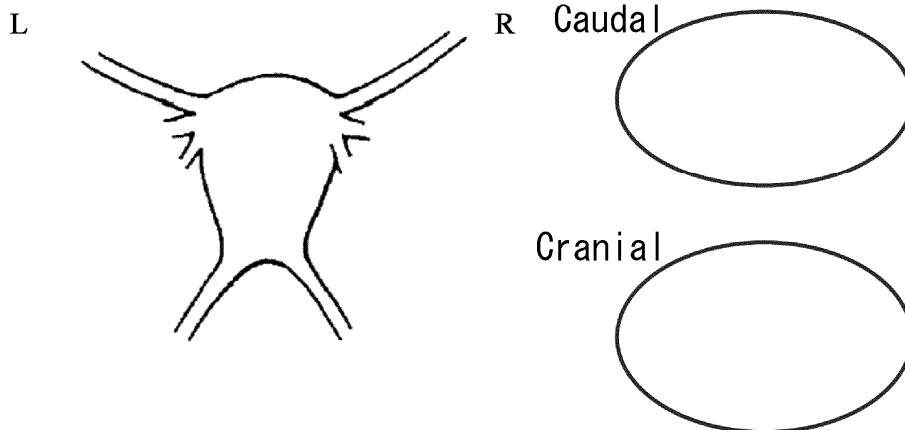

Data sheet of laparoscopic observation

FIG. 31



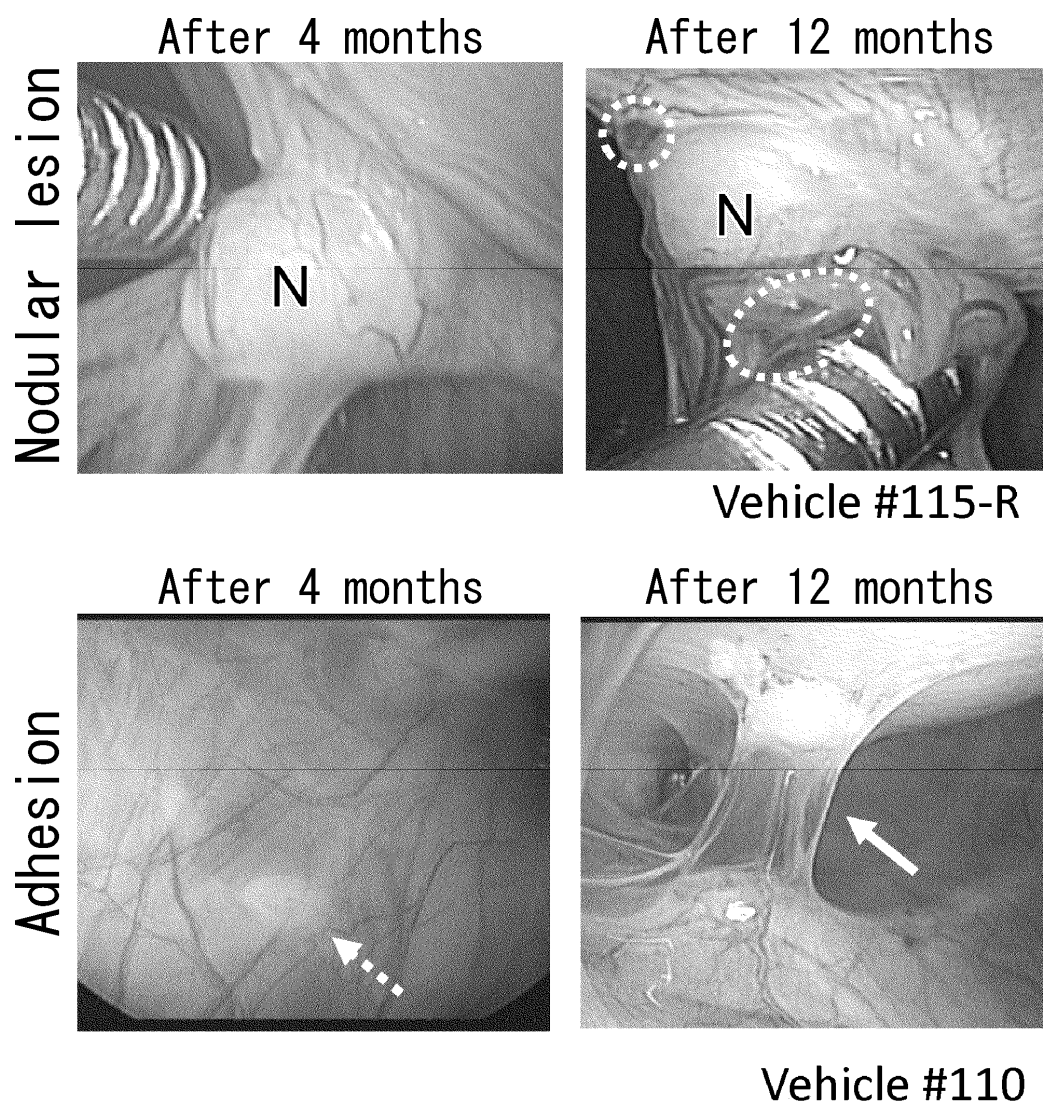

N: Nodular lesion

Dotted line: Cystic adhesion

Solid arrow: Adhesion

Dotted arrow: Superficial lesion

FIG. 32



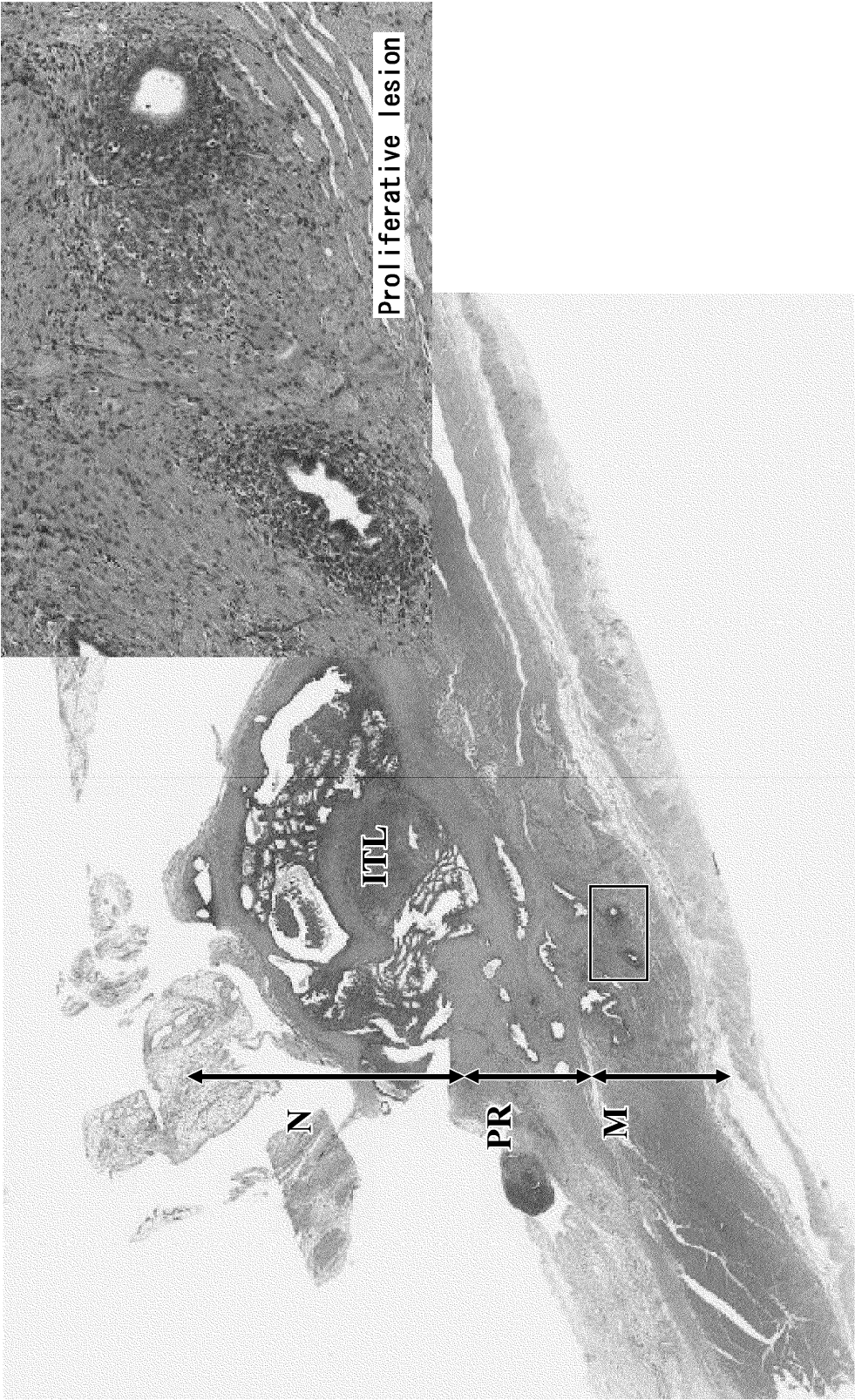

Vehicle115-8 Right

(ITL): Initial transplant ; (N) : Nodule; (PR) : Peritoneum; (M) : Abdominal wall muscle

FIG. 33

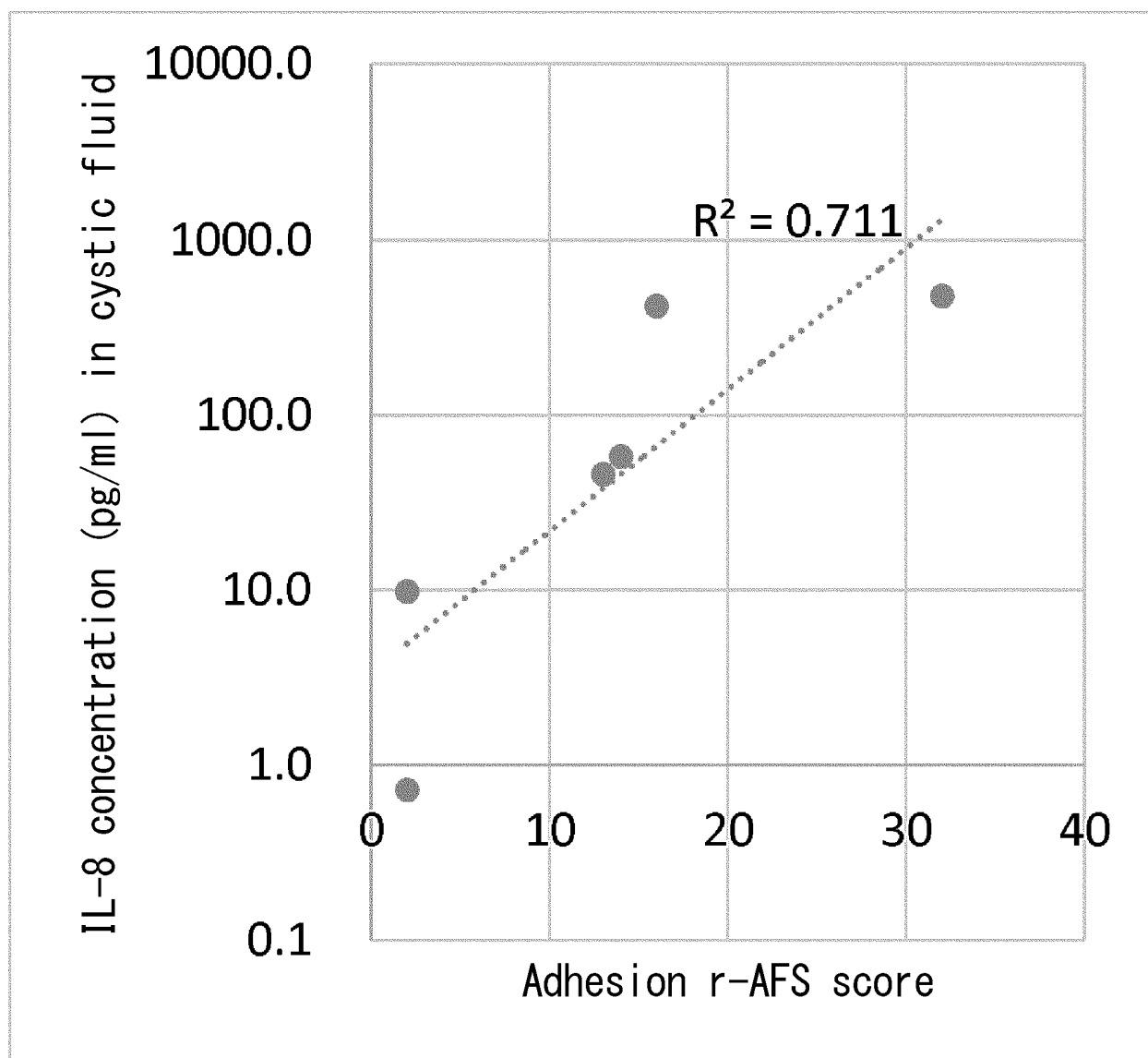

FIG. 34-1

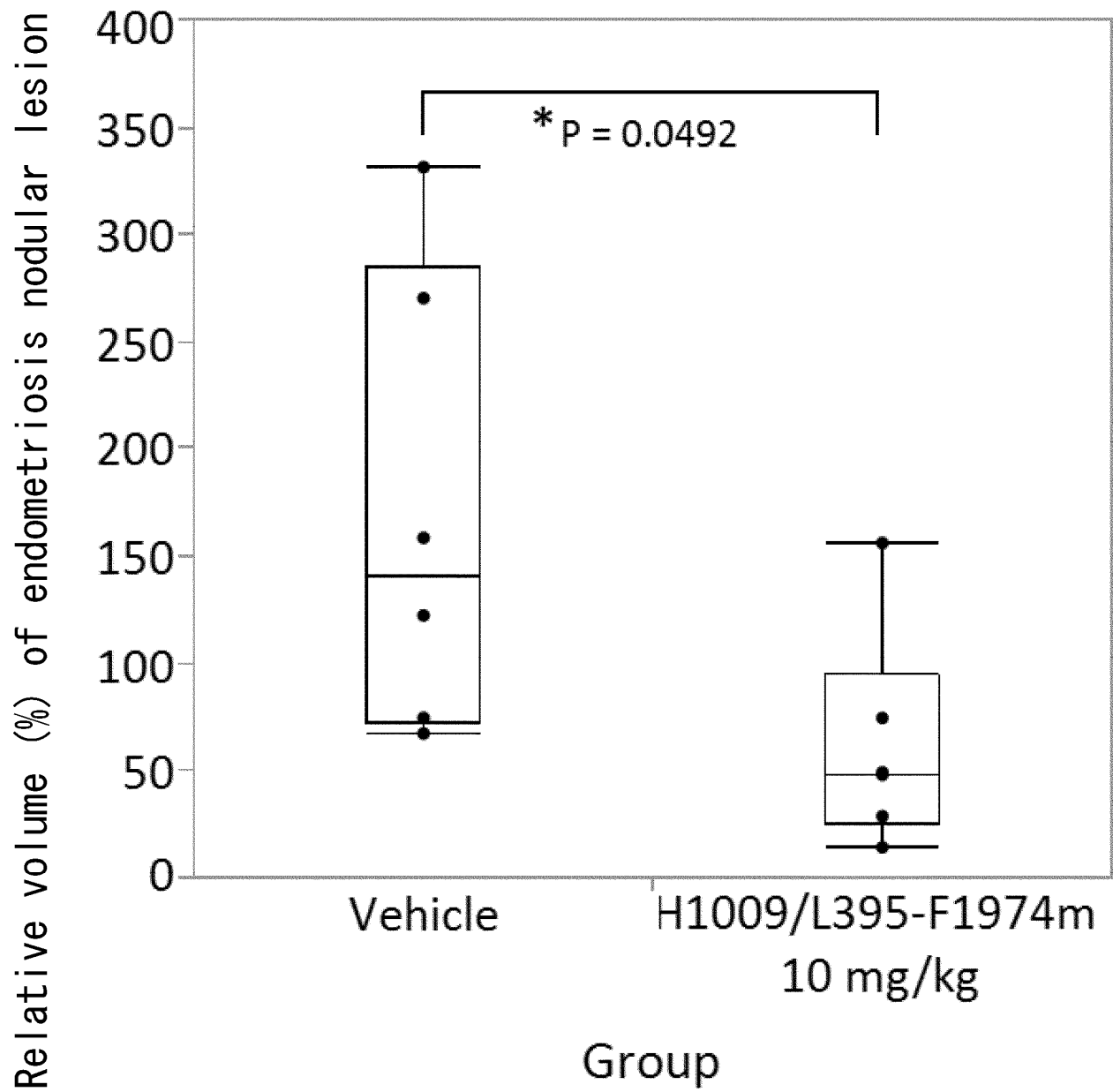

FIG. 34-2

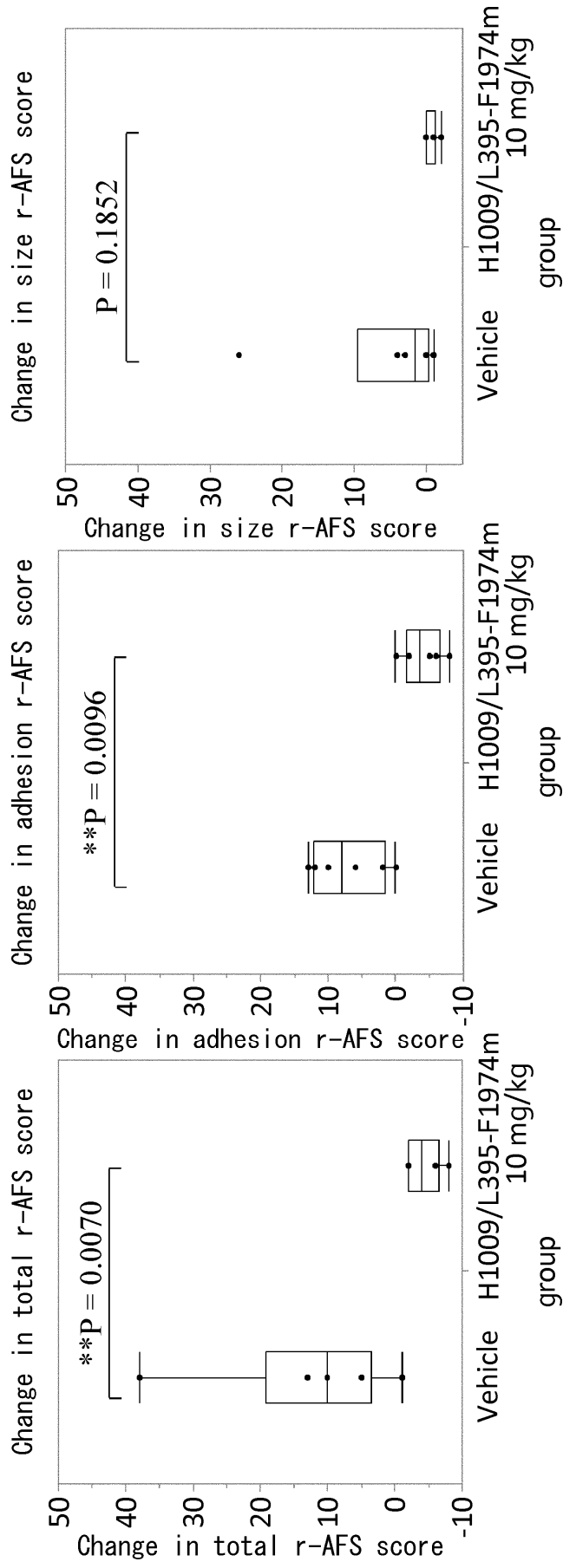

FIG. 35-1

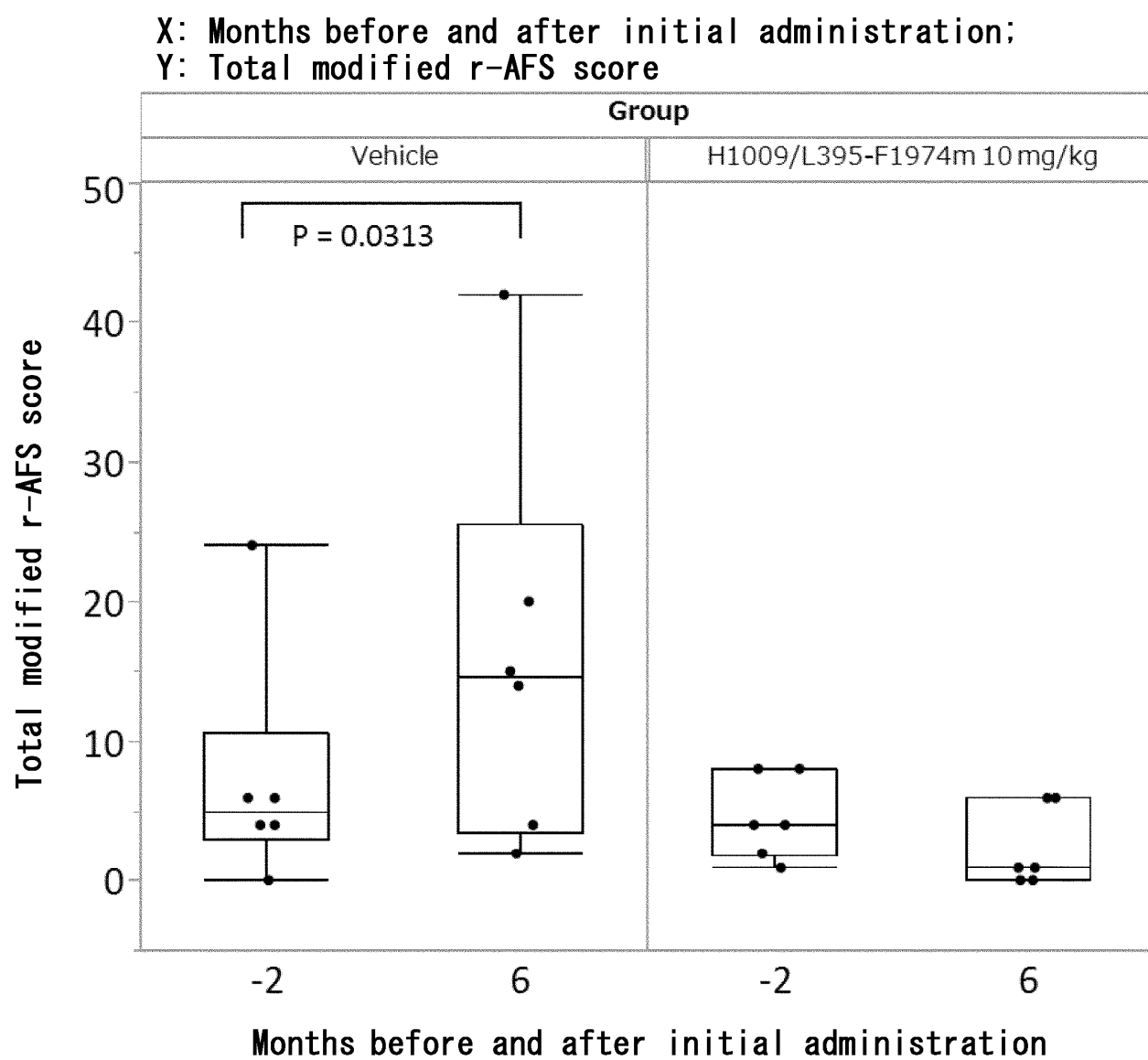

FIG. 35-2

Vehicle



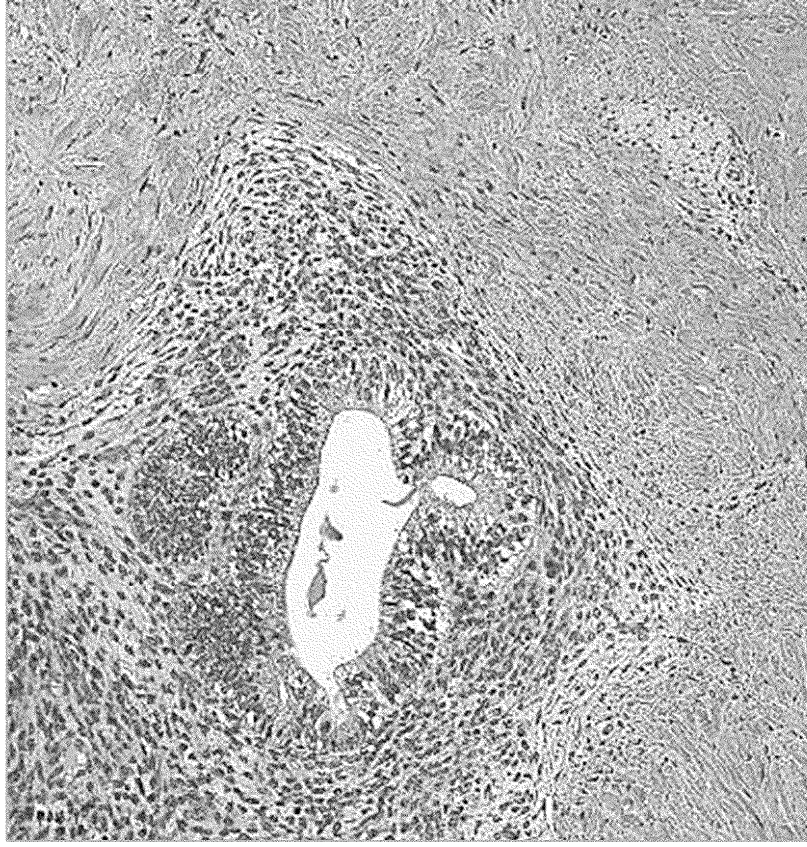

#120-10, right

H1009/L395-F1974m 10 mg/kg



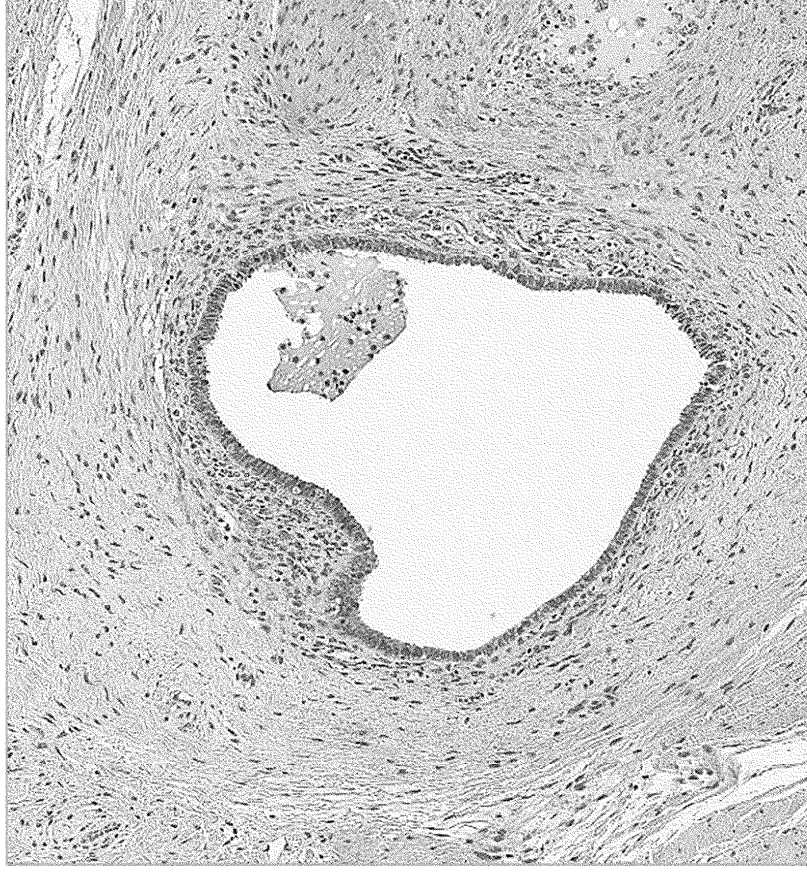

#117-11, left cranial

FIG. 36



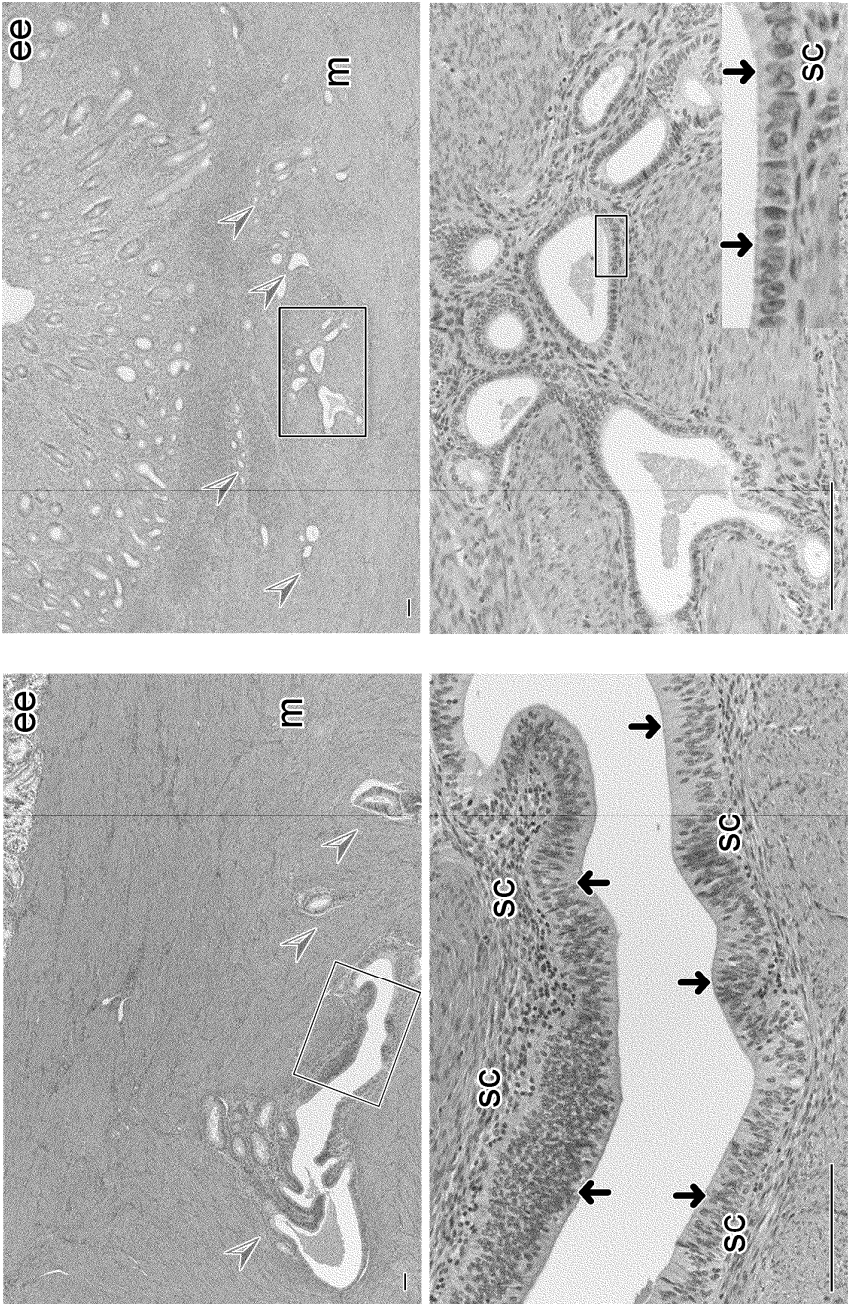

Vehicle

H1009/L395-F1974m 10mg/kg

➤: Ectopic endometriosis lesion, ee: Ectopic endometrium, m: Myometrium
➡: Epithelial tissue, sc: Stromal cell area Bar = 10 μ m

FIG. 37

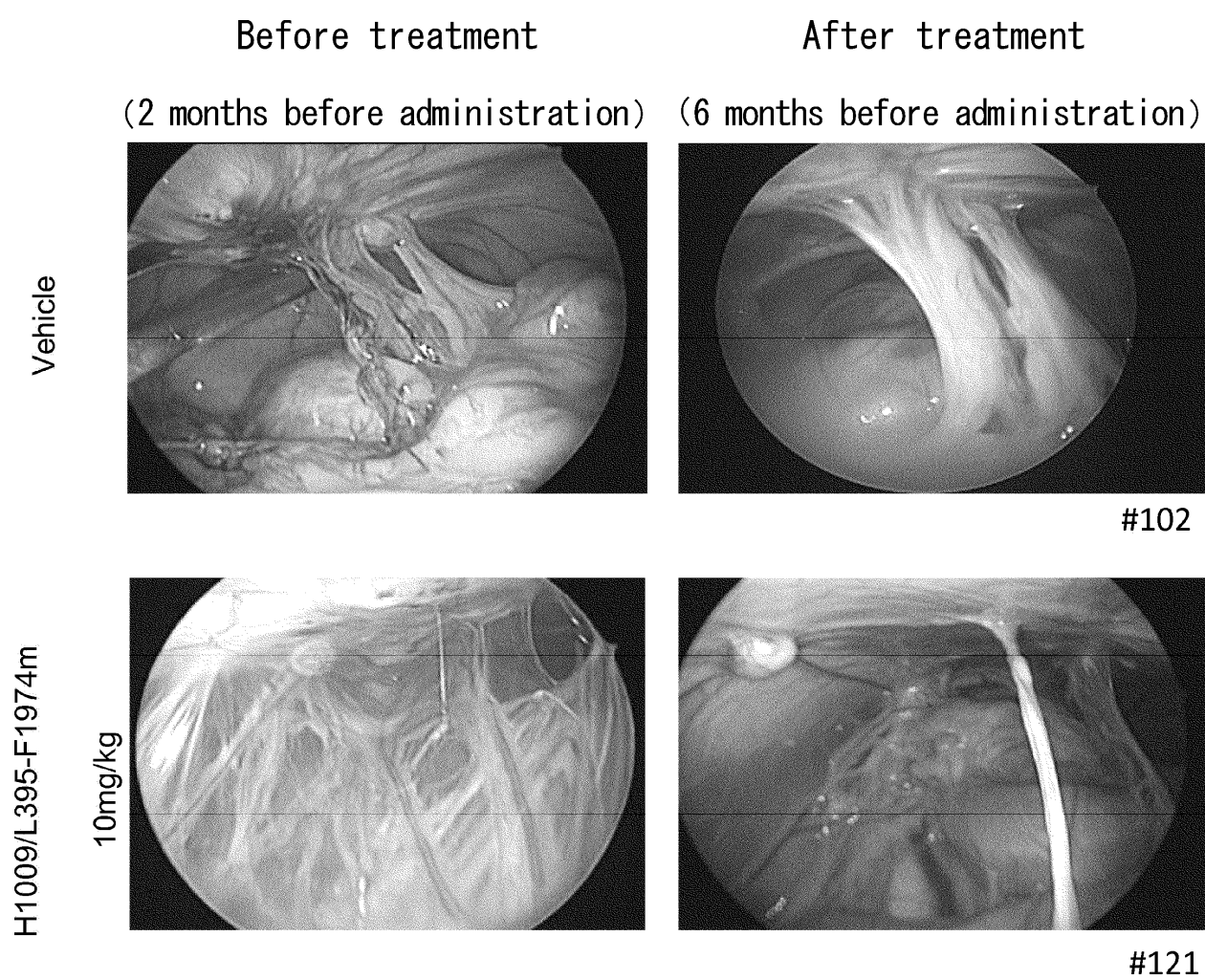

FIG. 38

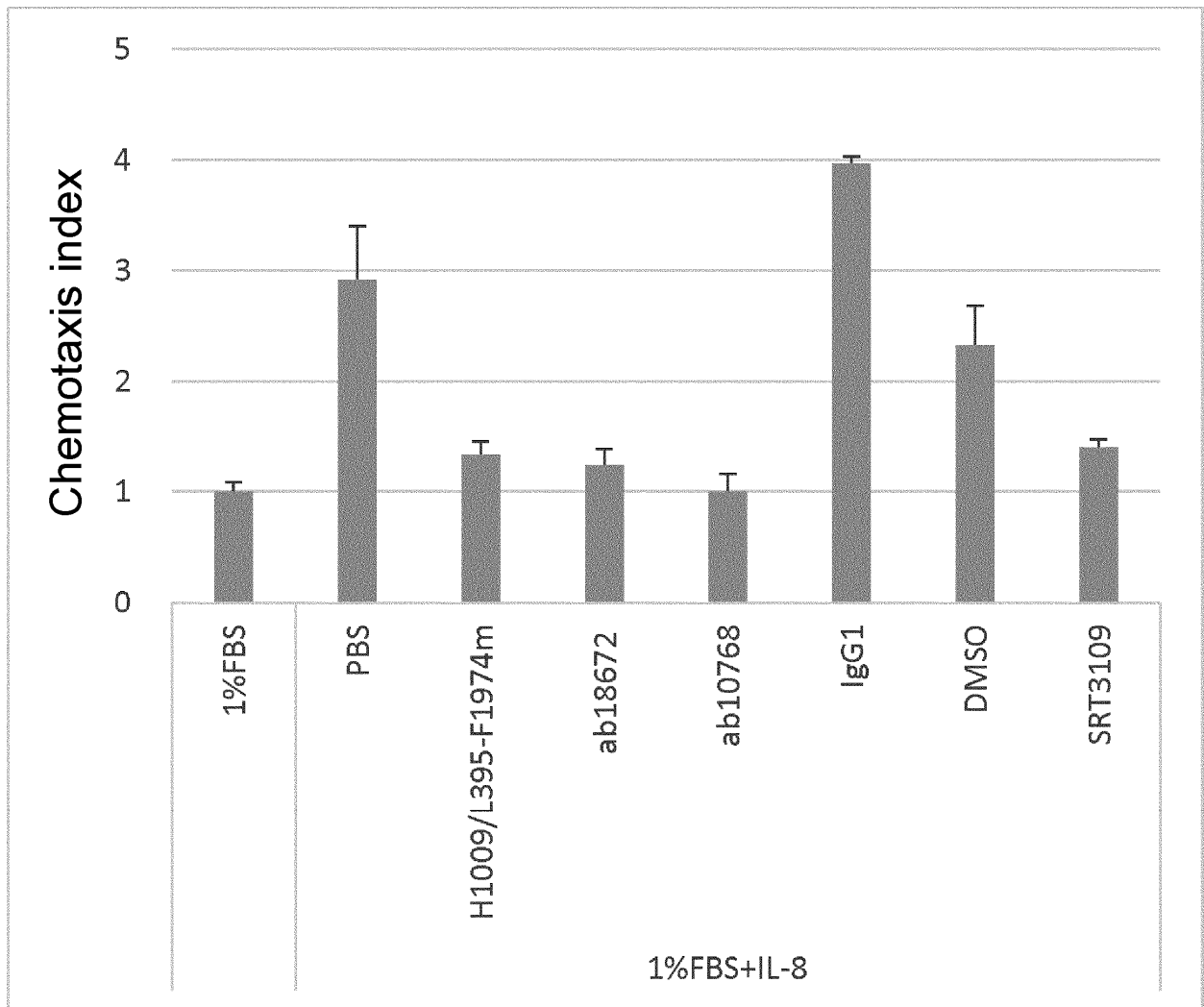

FIG. 39

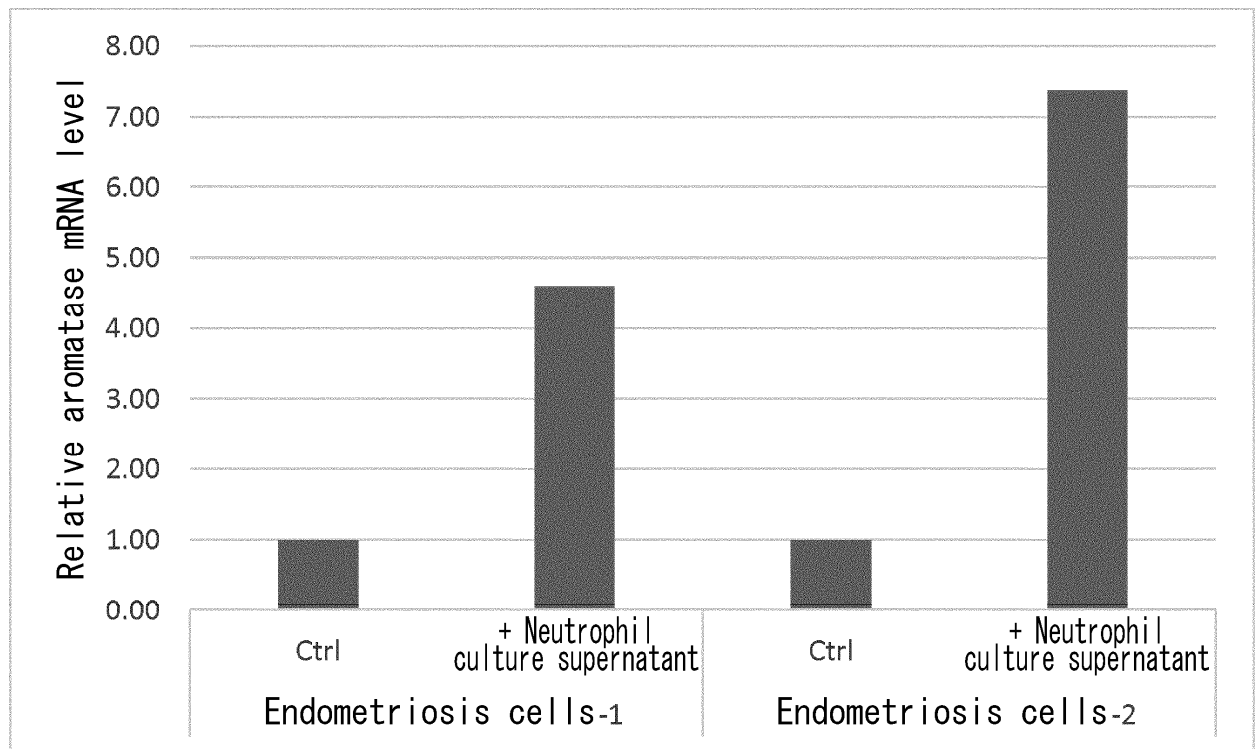

FIG. 40



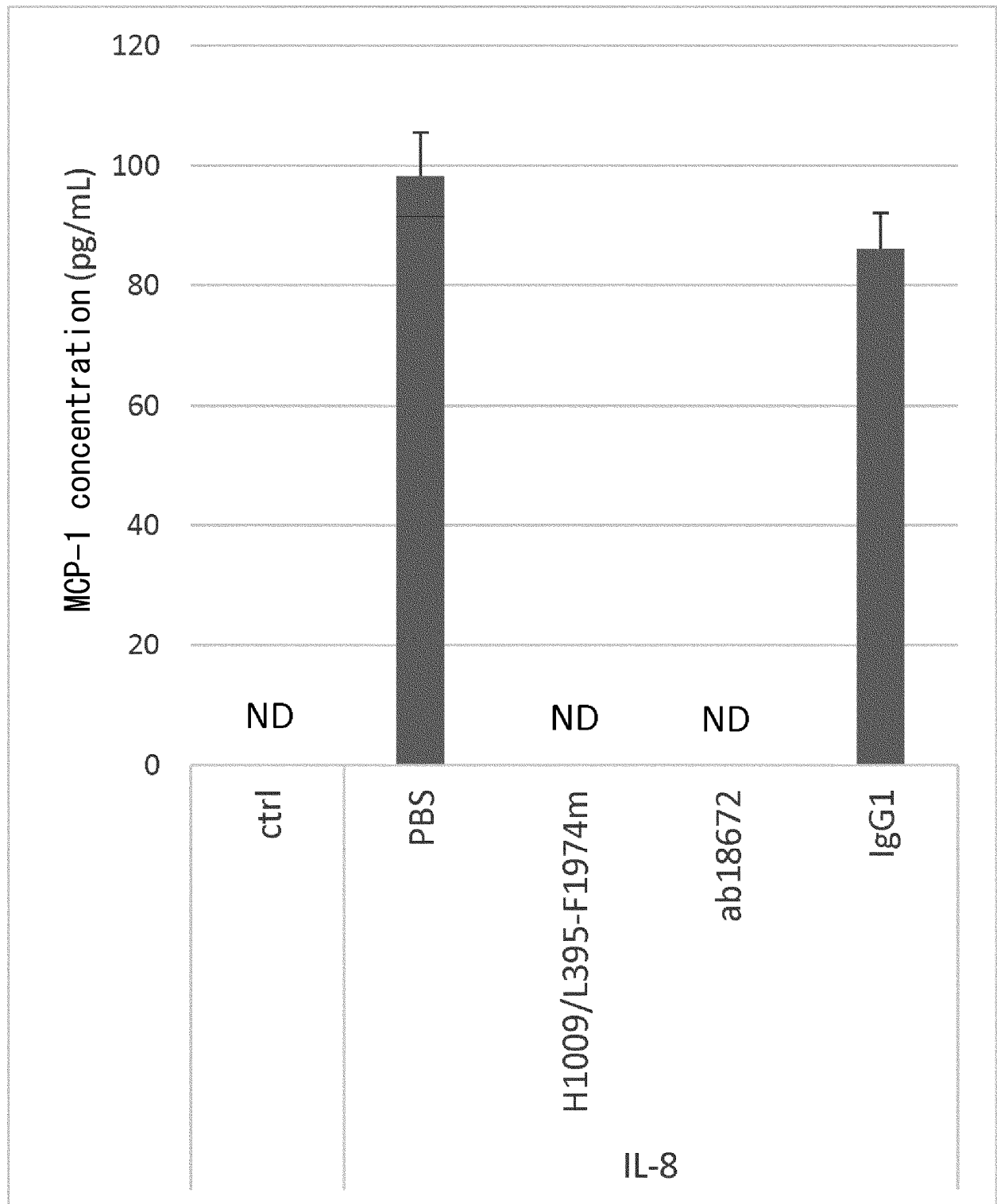

ND: Not detected

FIG. 41



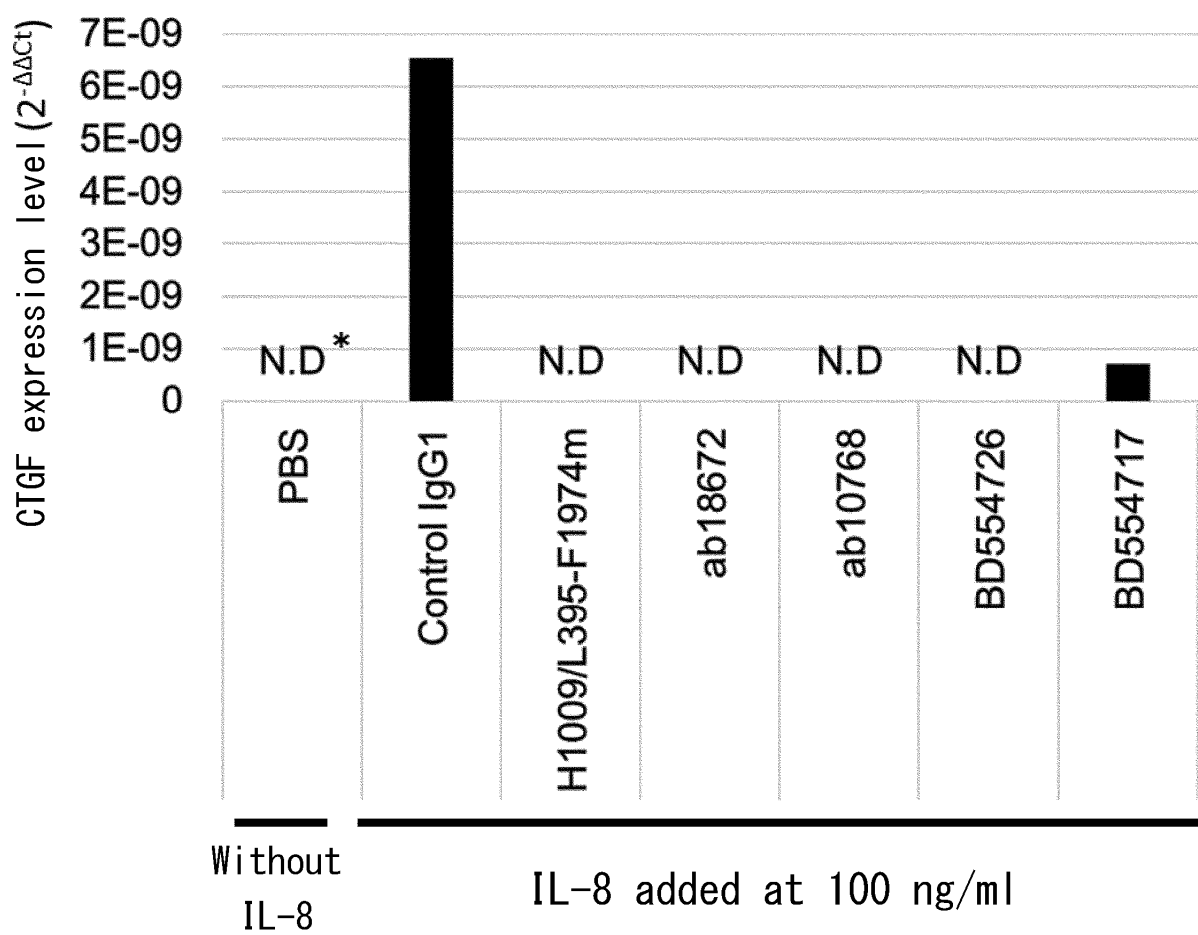

*N.D: CTGF expression was not detected at all

FIG. 42