

Figure 1: Femoral template

All views (1-A, 1-B, 1-C, 1-D, 1-E, 1-F, 1-G, 1-H)

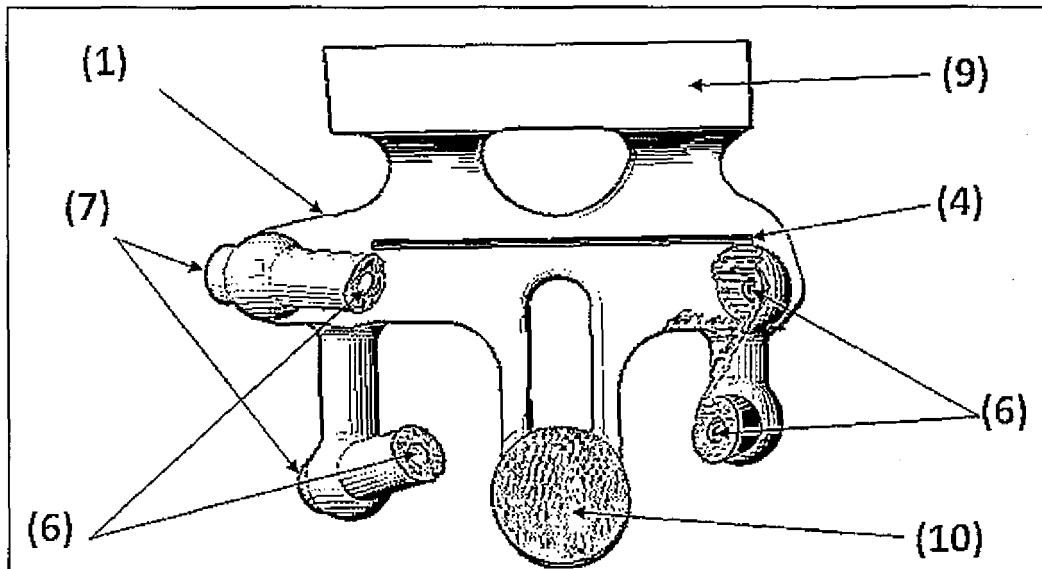

Figure 1-A Femoral template, inside view

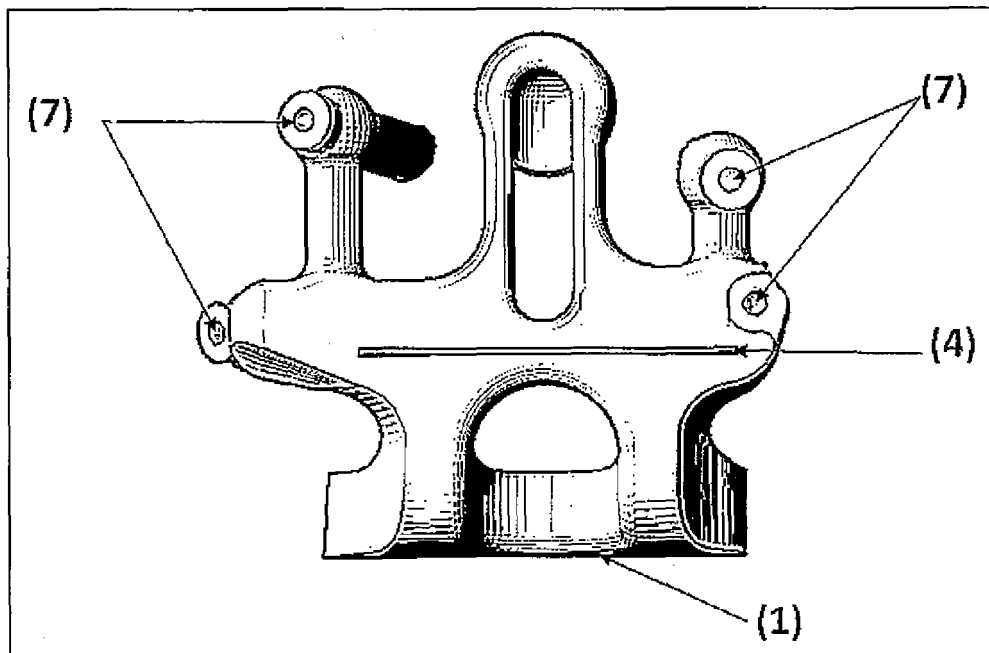

Figure 1-B Femoral template, top view

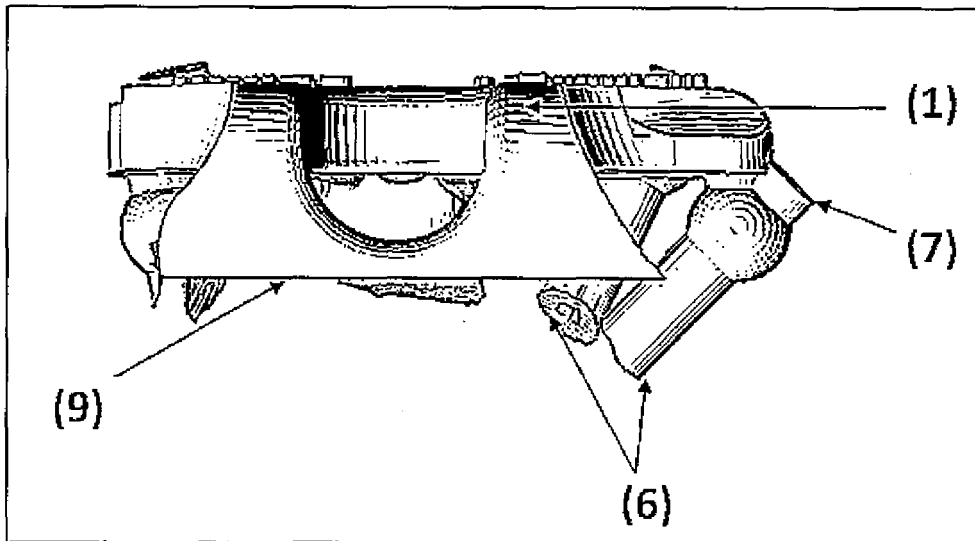

Figure 1-C Femoral template, front view

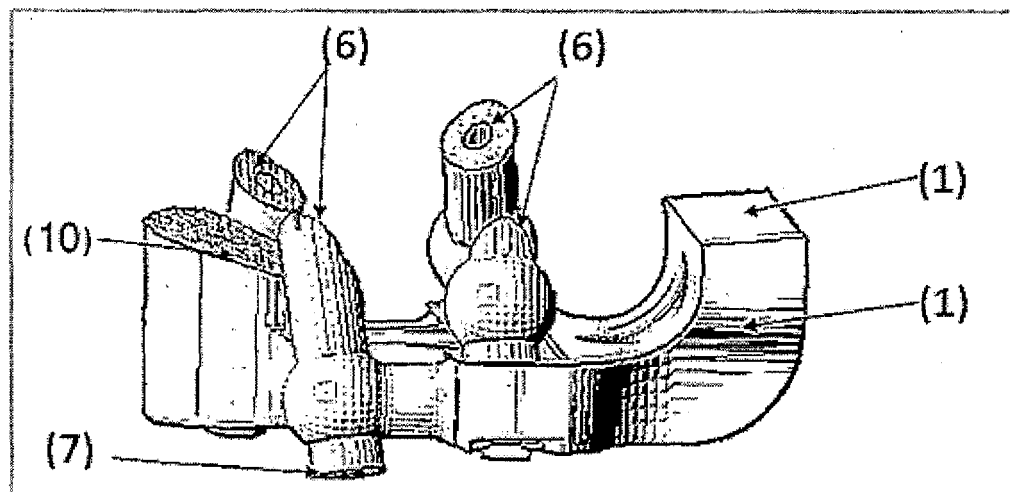

Figure 1-D Femoral template, side view

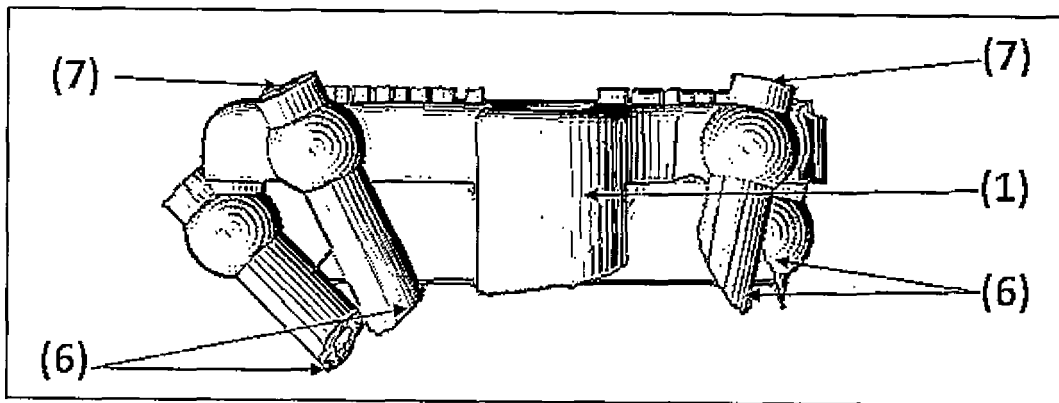

Figure 1-E Femoral template, Back view

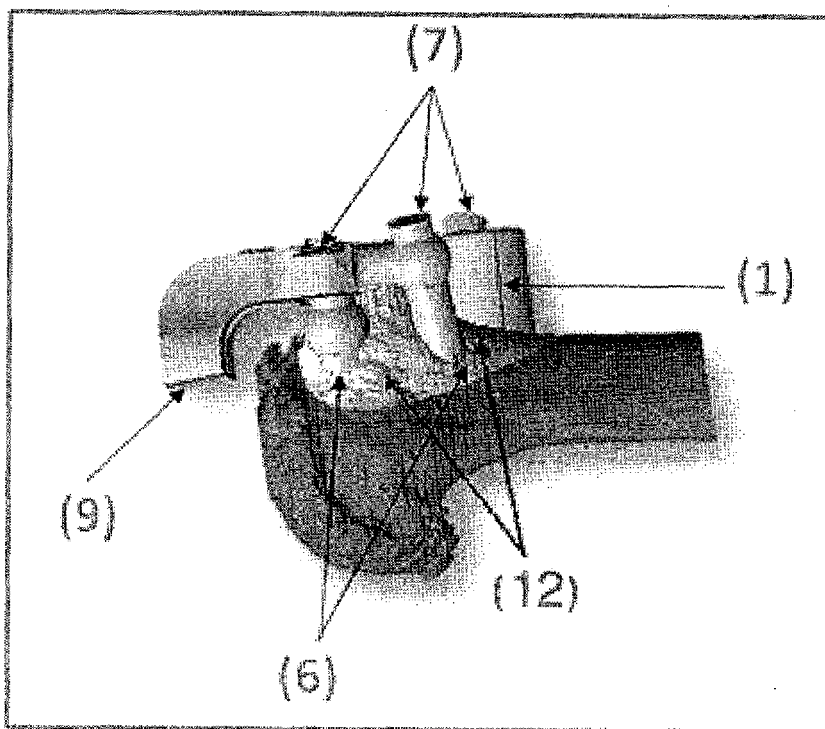

Figure 1-F Femoral template on a bone model (distal femur), side view

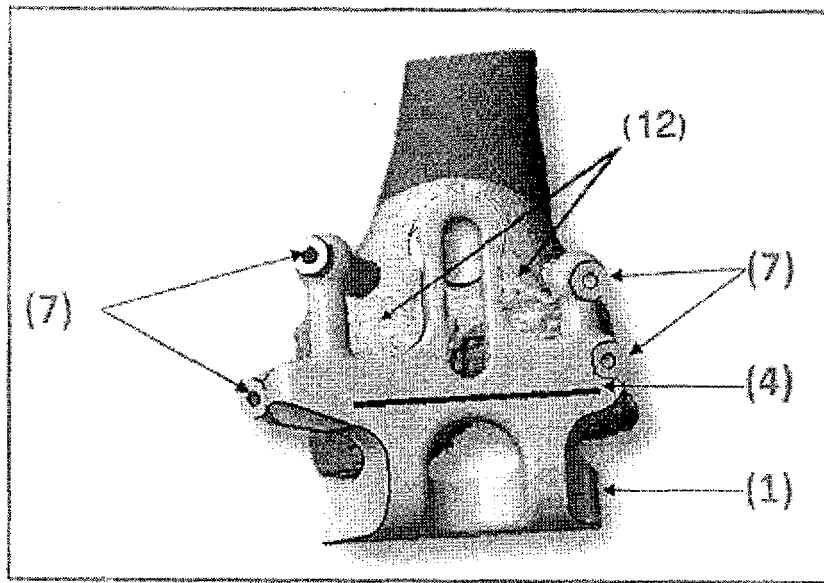

Figure 1-G Femoral template on a bone model (distal femur), top view

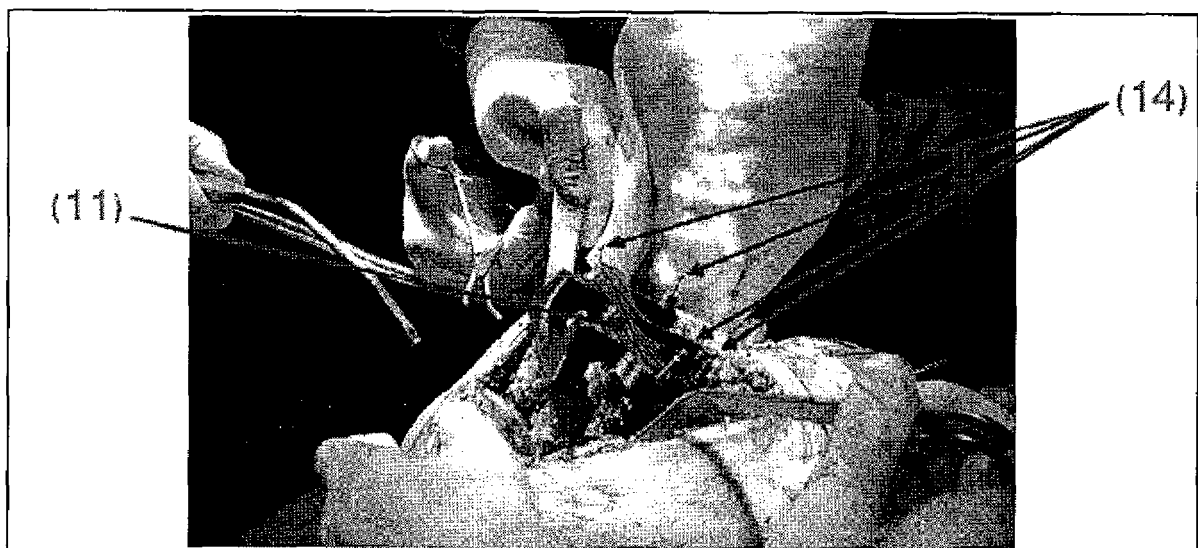

Figure 1-H Femoral template on a patient (distal femur), oblique view shows the top, the front and the side views while the template is fixed by pins

Figure 2 Tibial template

All views (2-A, 2-B, 2-C, 2-D, 2-E, 2-F, 2-G, 2-H, 2-I)

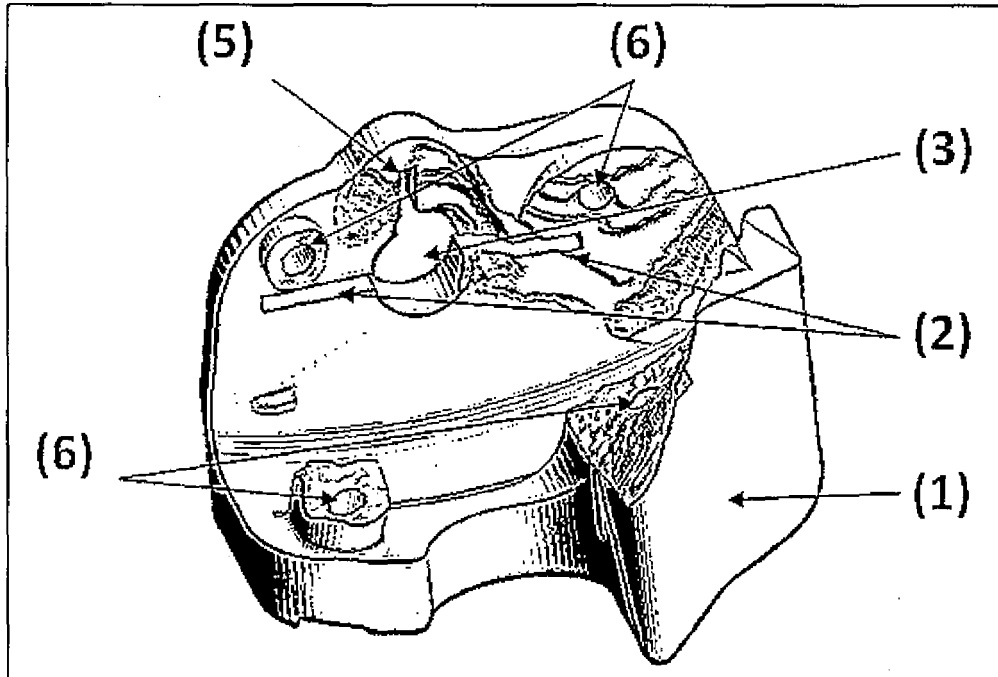

Figure 2-A Tibial template, inside view

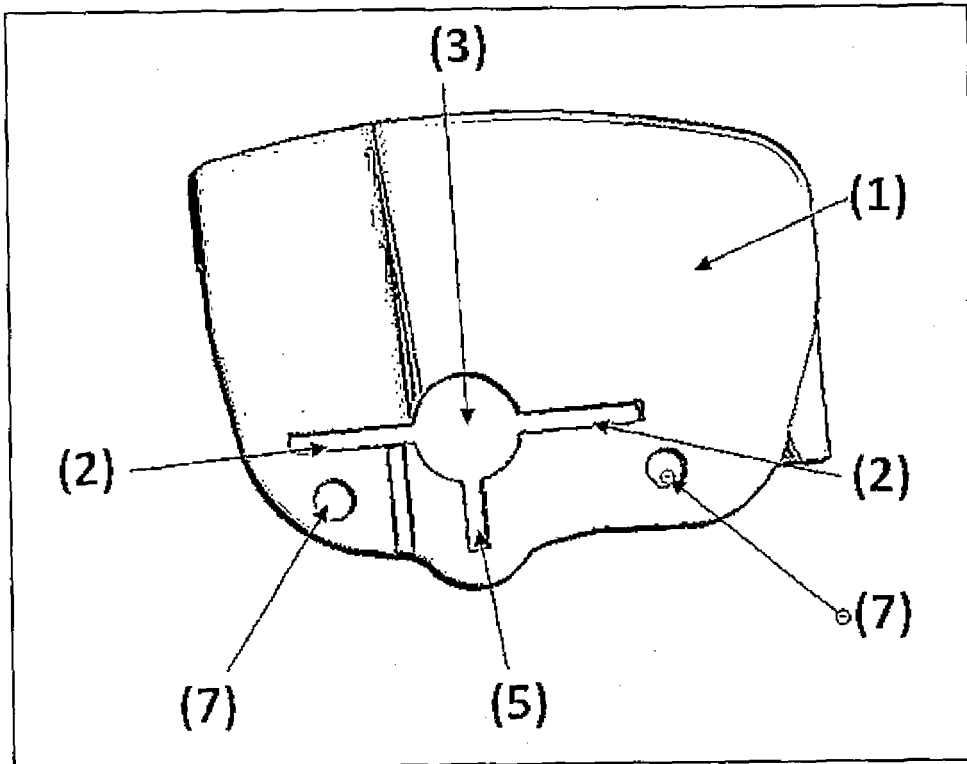

Figure 2-B Tibial template, top view

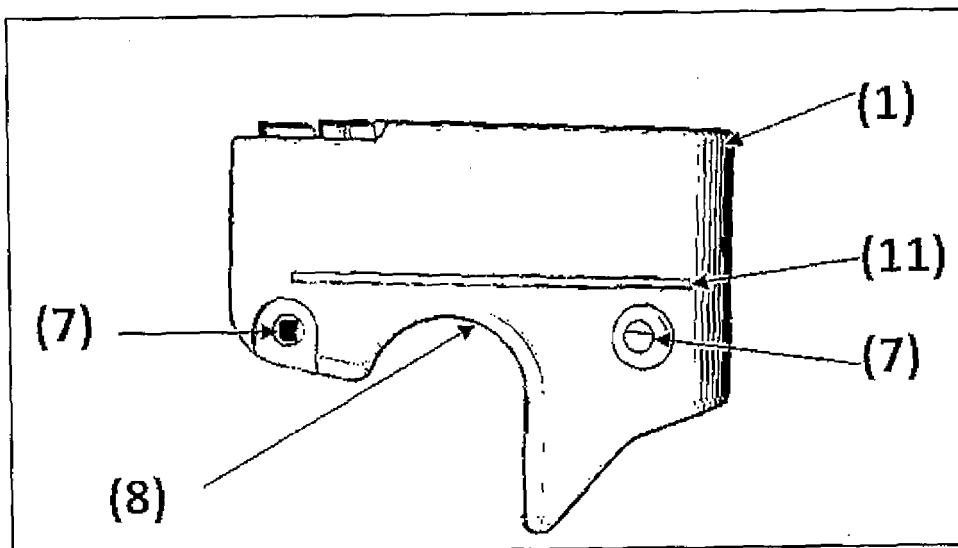

Figure 2-C Tibial template, front view

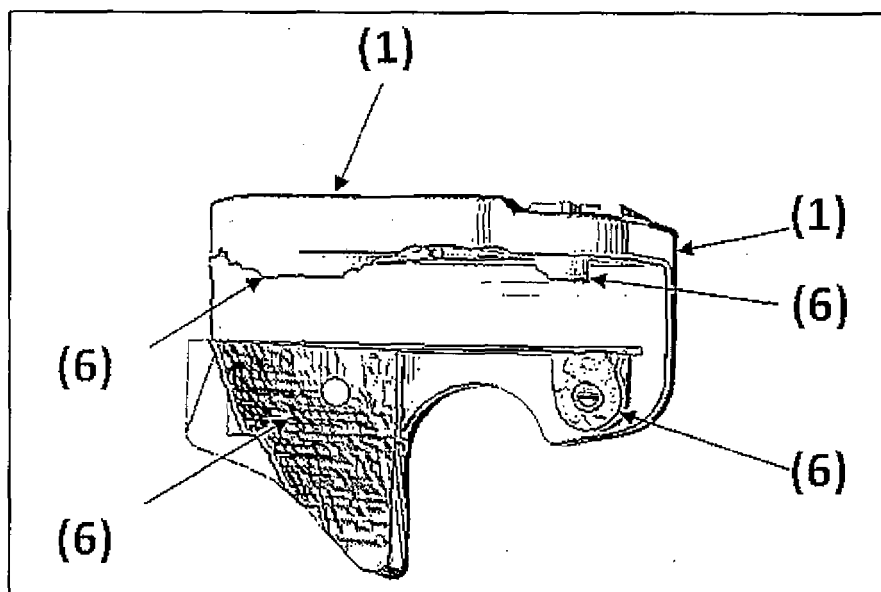

Figure 2-D Tibial template, back view

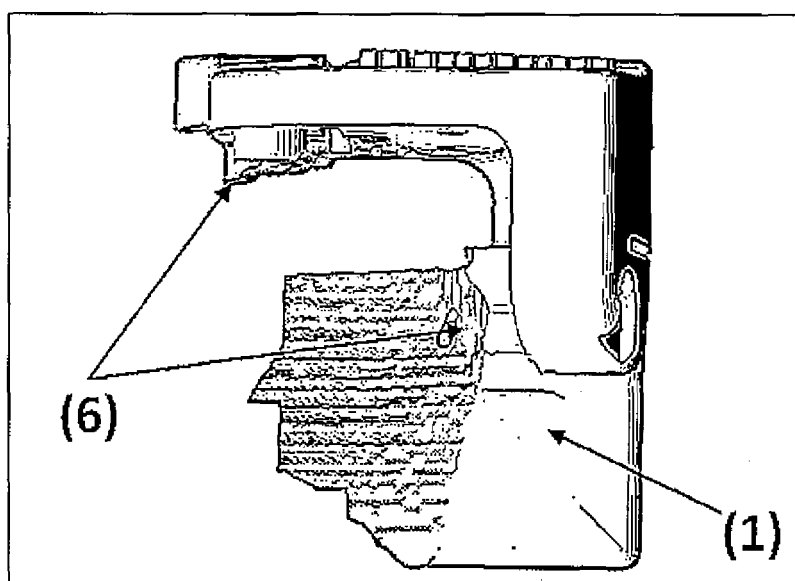

Figure 2-E Tibial template, side view-right

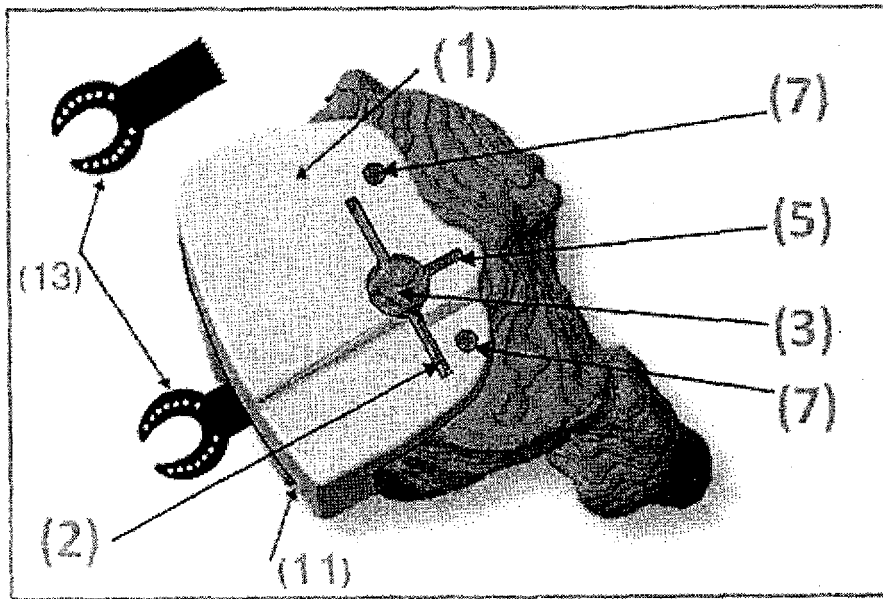

Figure 2-F Tibial template on a bone model, top view

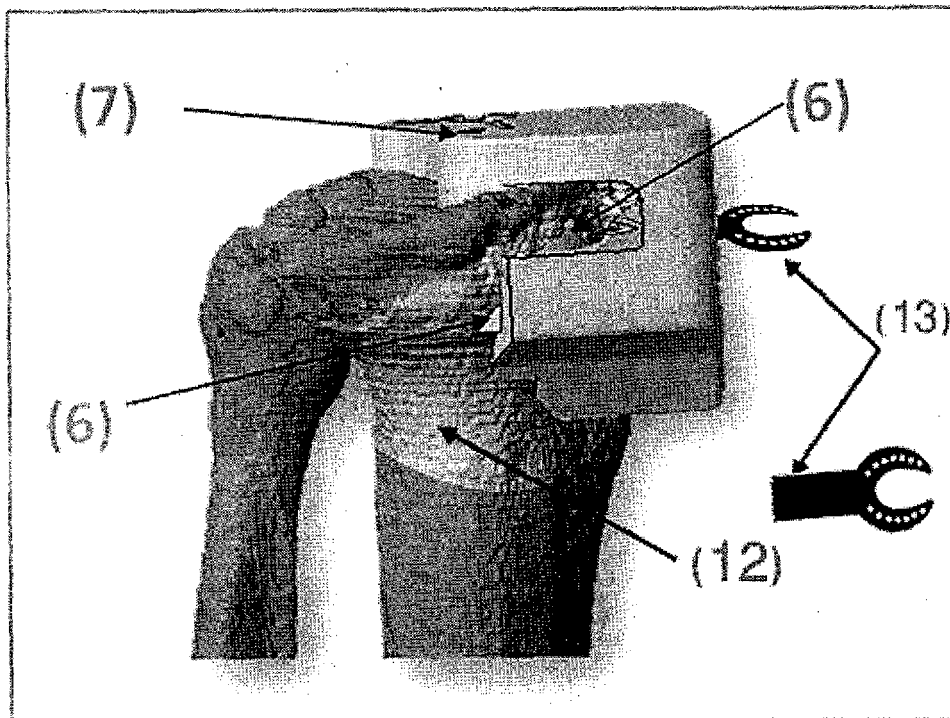

Figure 2-G Tibial template on a bone model, side view-left

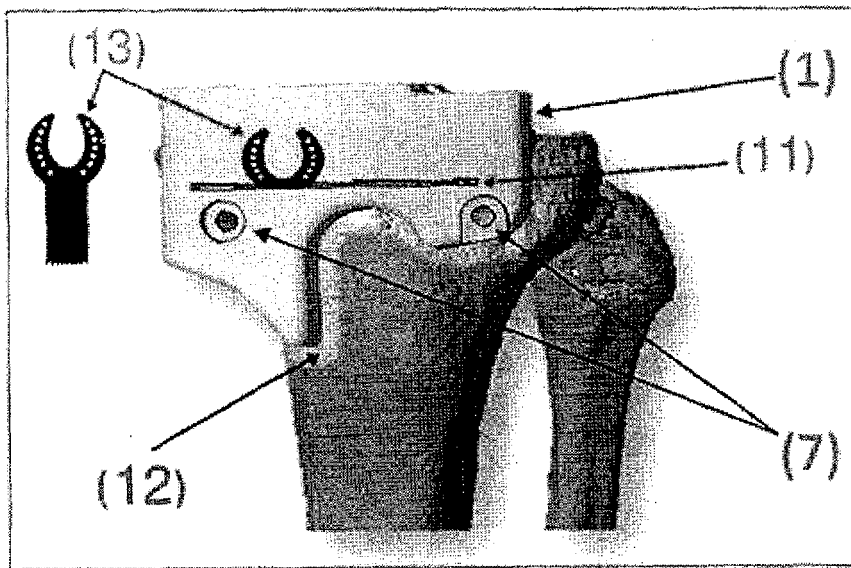

Figure 2-H Tibial template on a bone model, front view

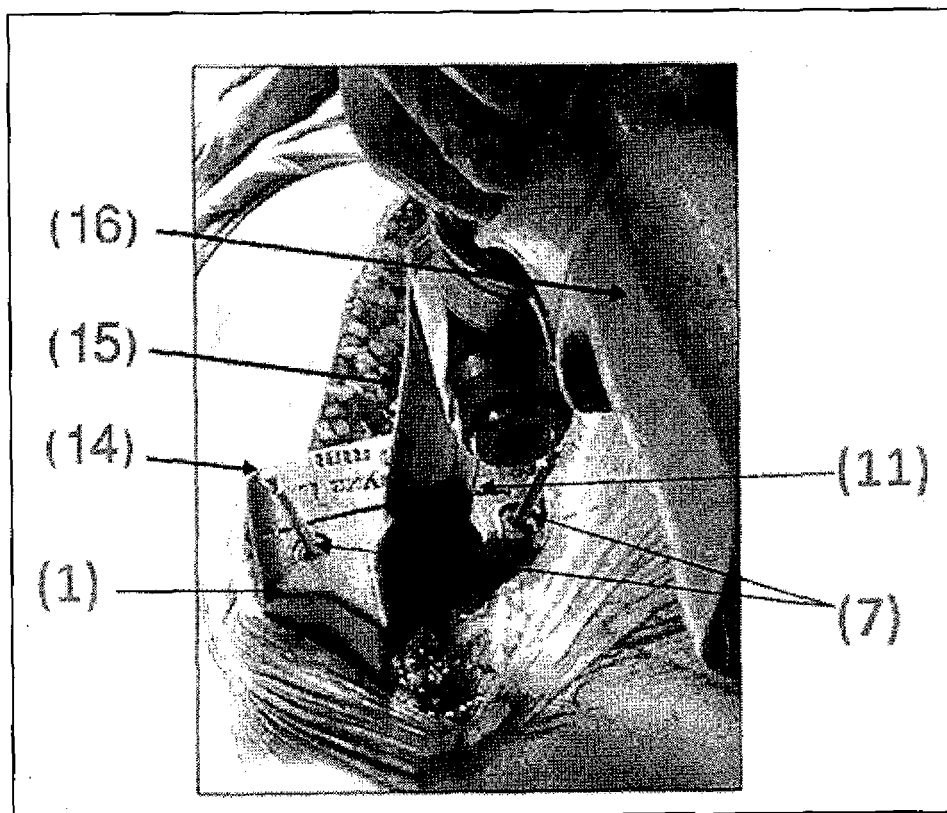

Figure 2-I Tibial template on a patient , front view with the saw blade inside the slit ready to cut the bone