

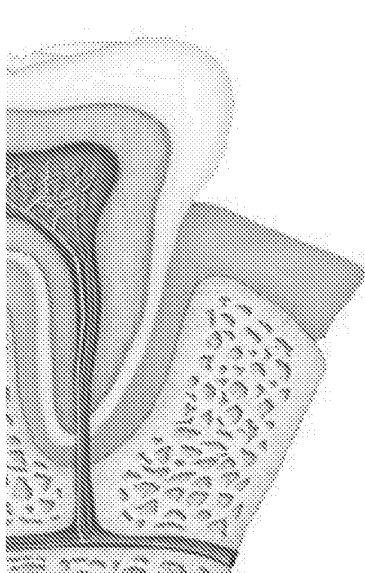


FIG. 1A

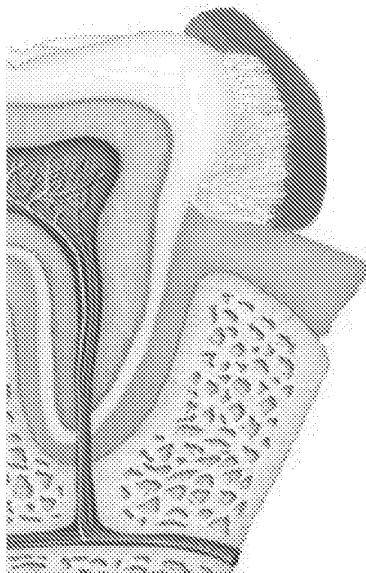

FIG. 1B



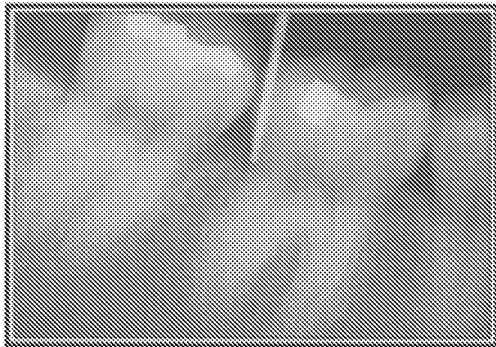

A healthy sulcus is shallow when measured with a dental probe.

FIG. 2A



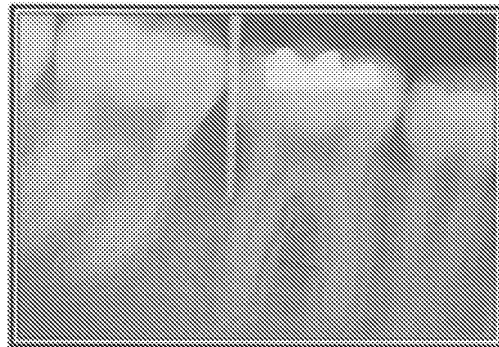

The sulcus measures deeper with a dental probe when a pocket develops as a result of disease.

FIG. 2B

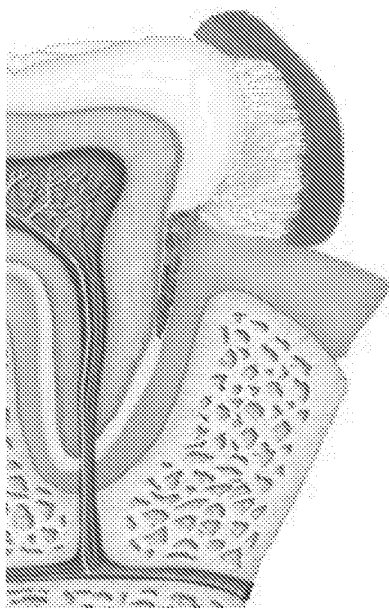

FIG. 3

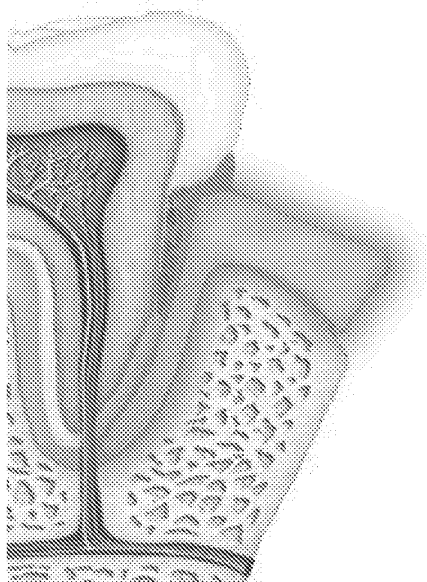

FIG. 4

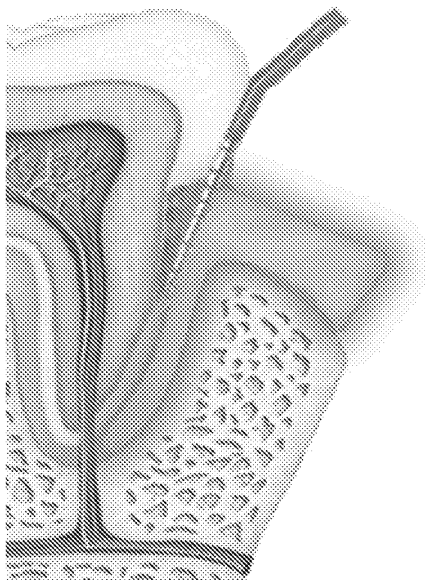

FIG. 5

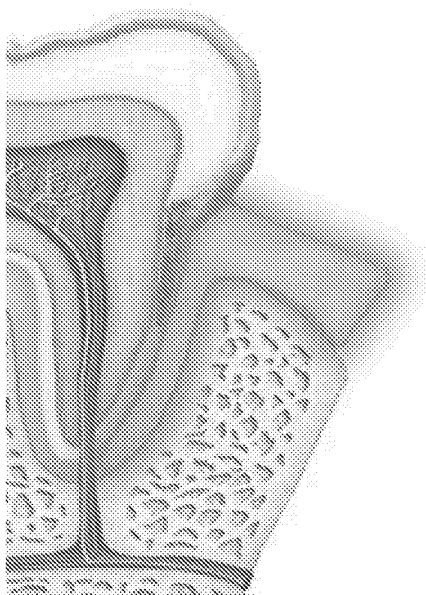

FIG. 6

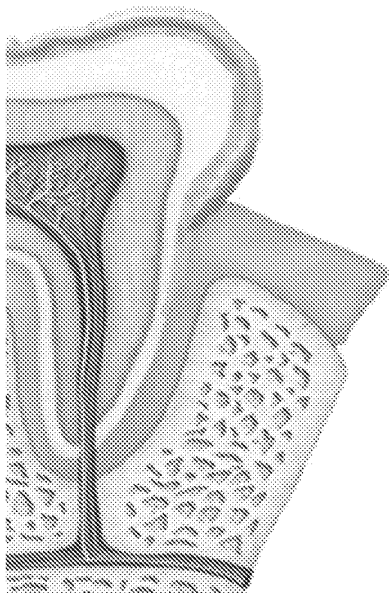

FIG. 7

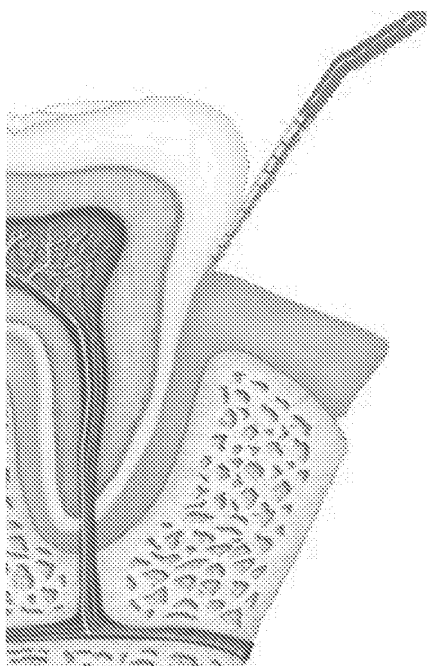

FIG. 8

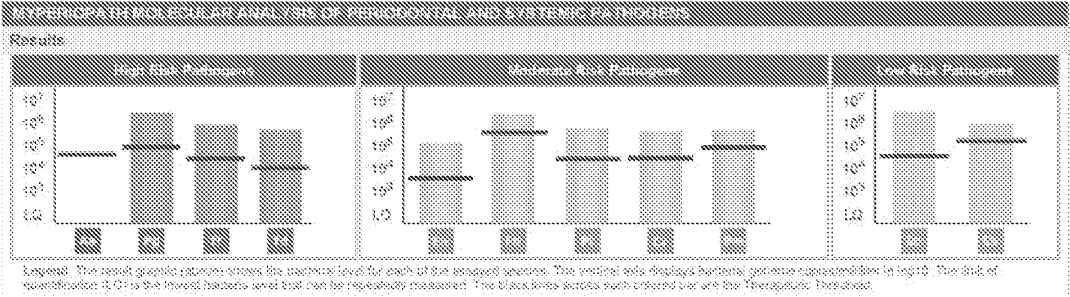

FIG. 9

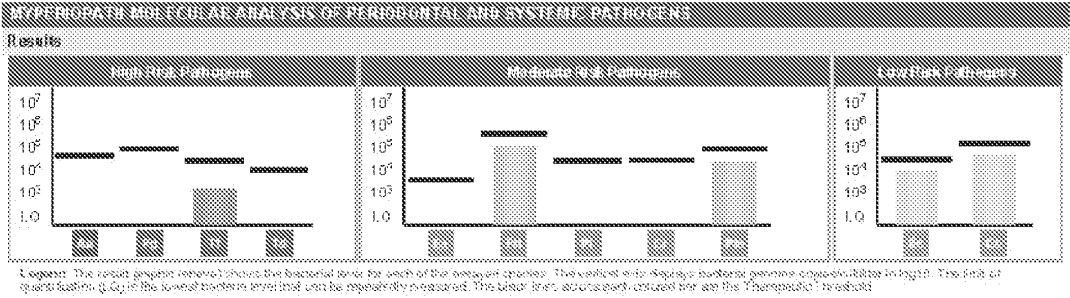

FIG. 10

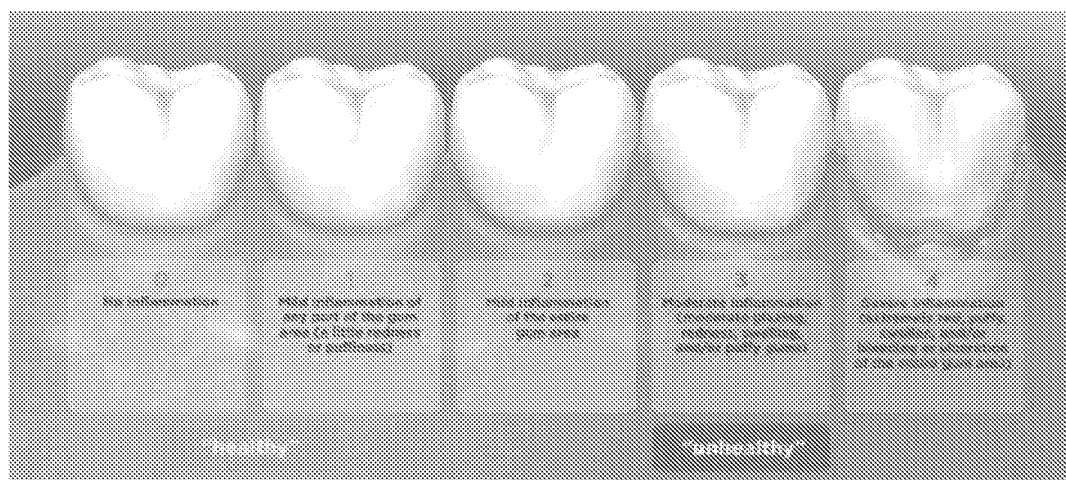

FIG. 11A

FIG. 11B

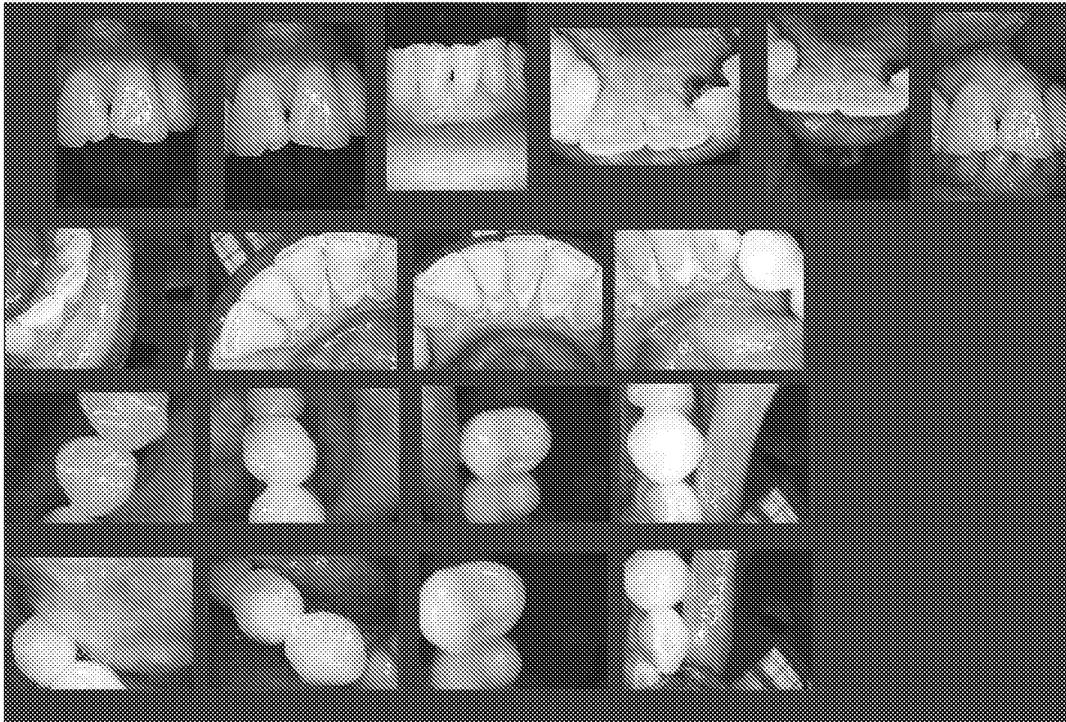

FIG. 12

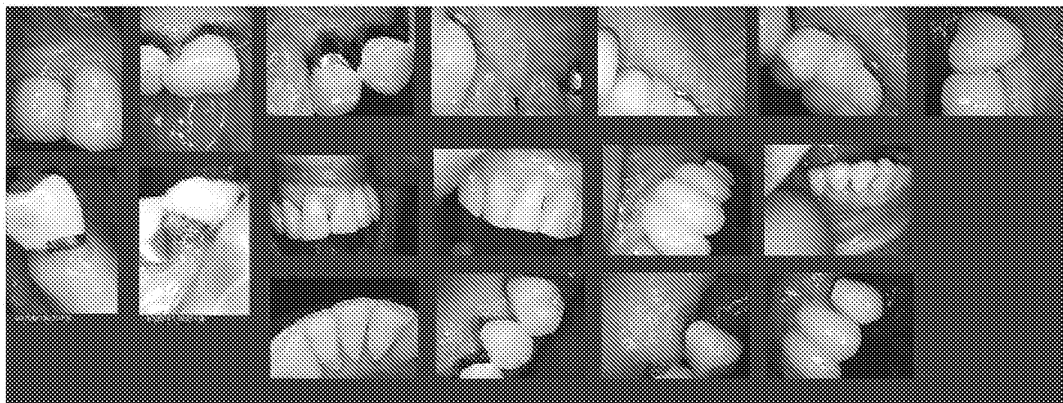

FIG. 13

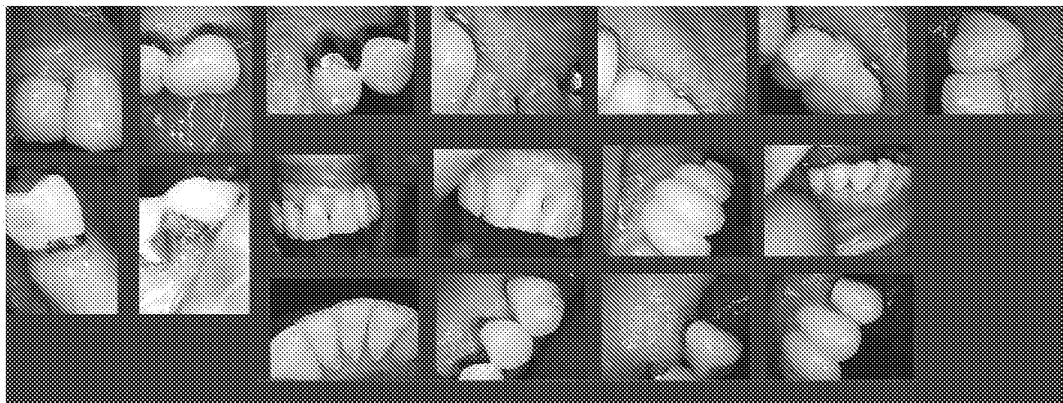

FIG. 14

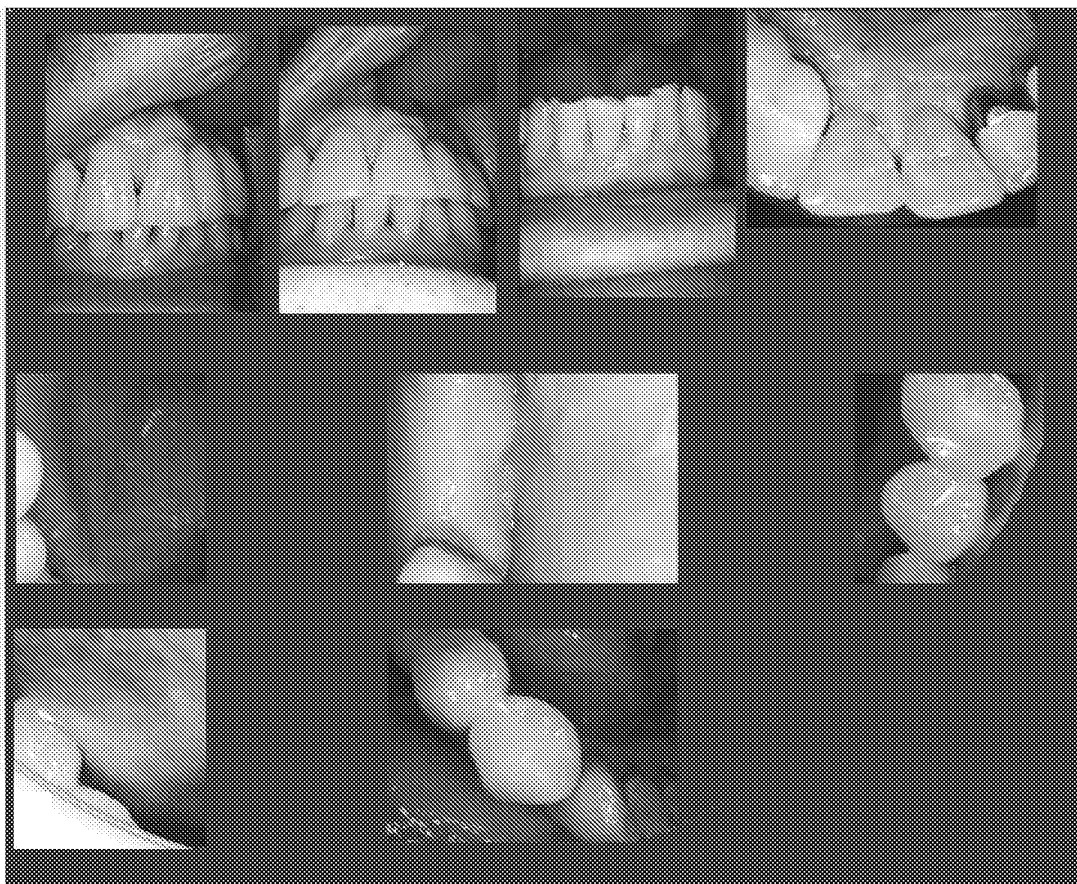

FIG. 15

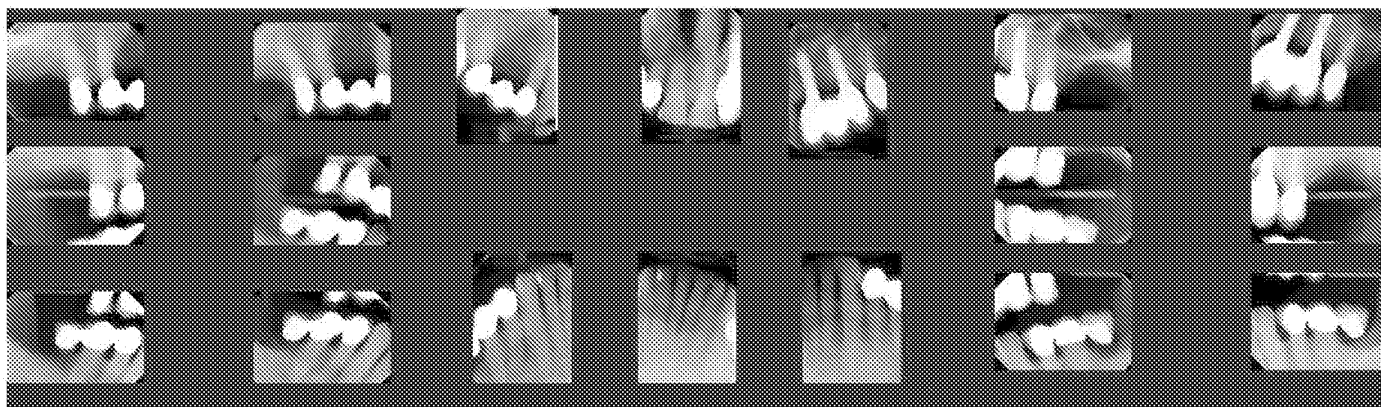

FIG. 17

FIG. 18A

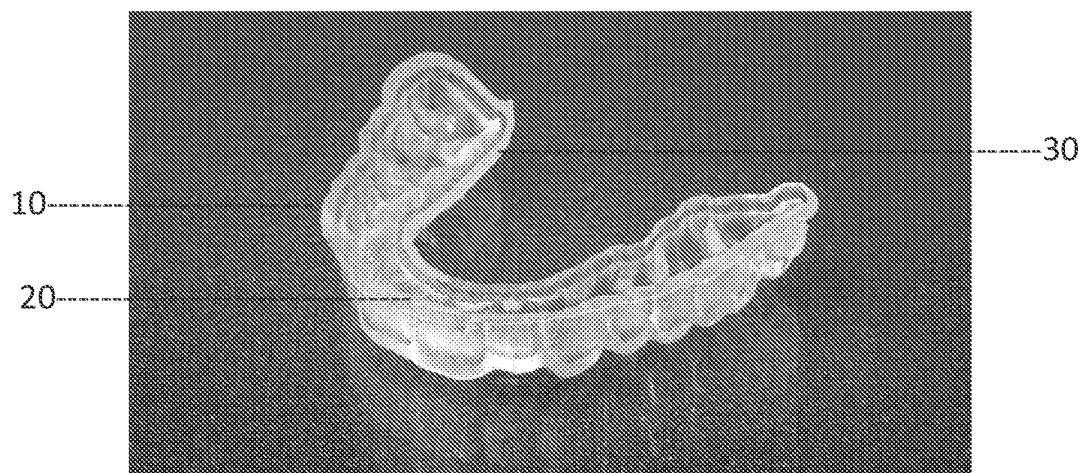

FIG. 18B

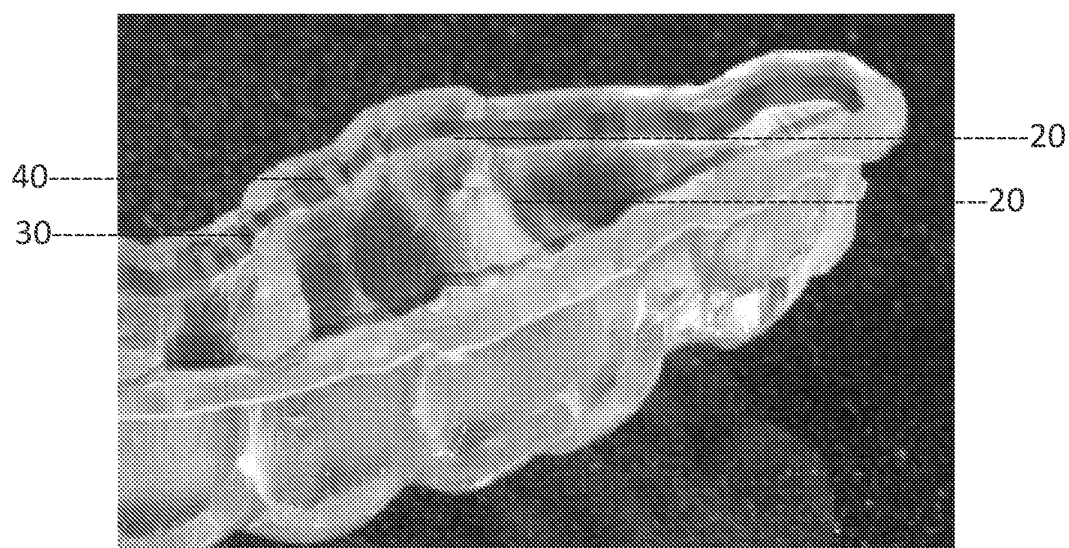

FIG. 19A

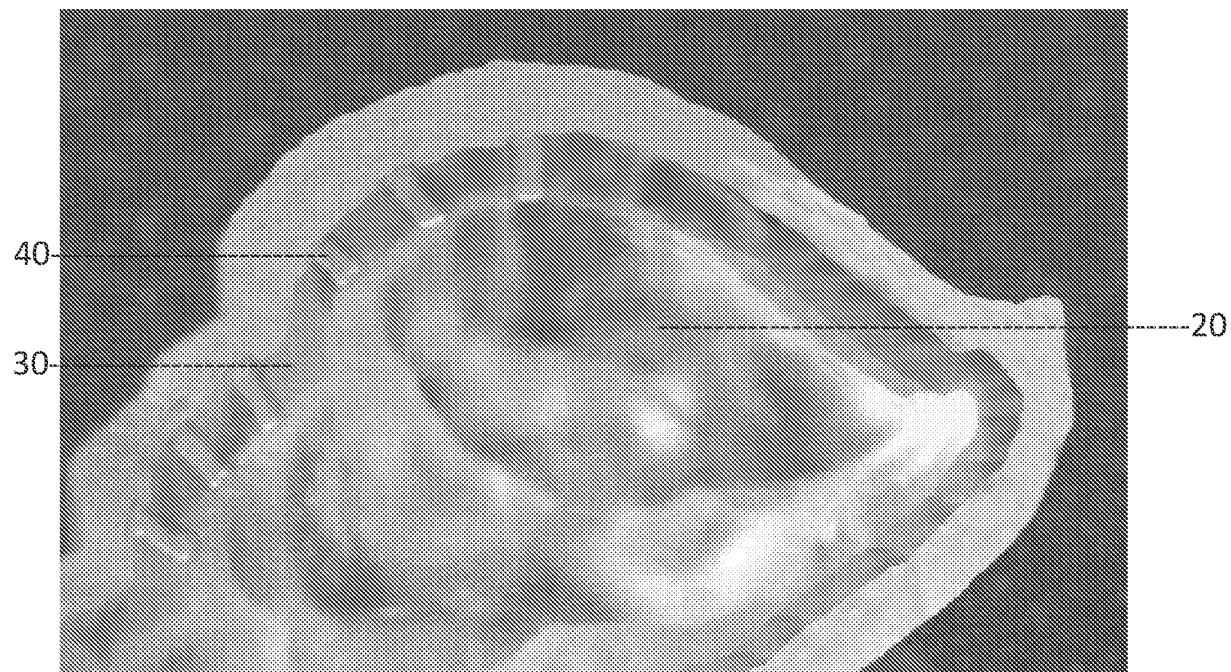

FIG. 19B

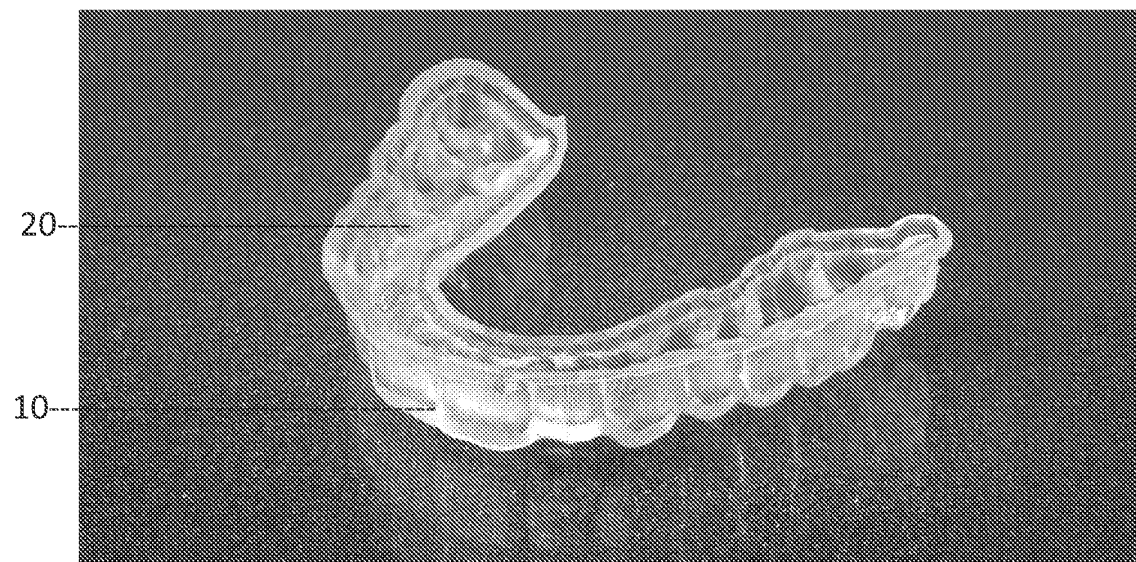

FIG. 20

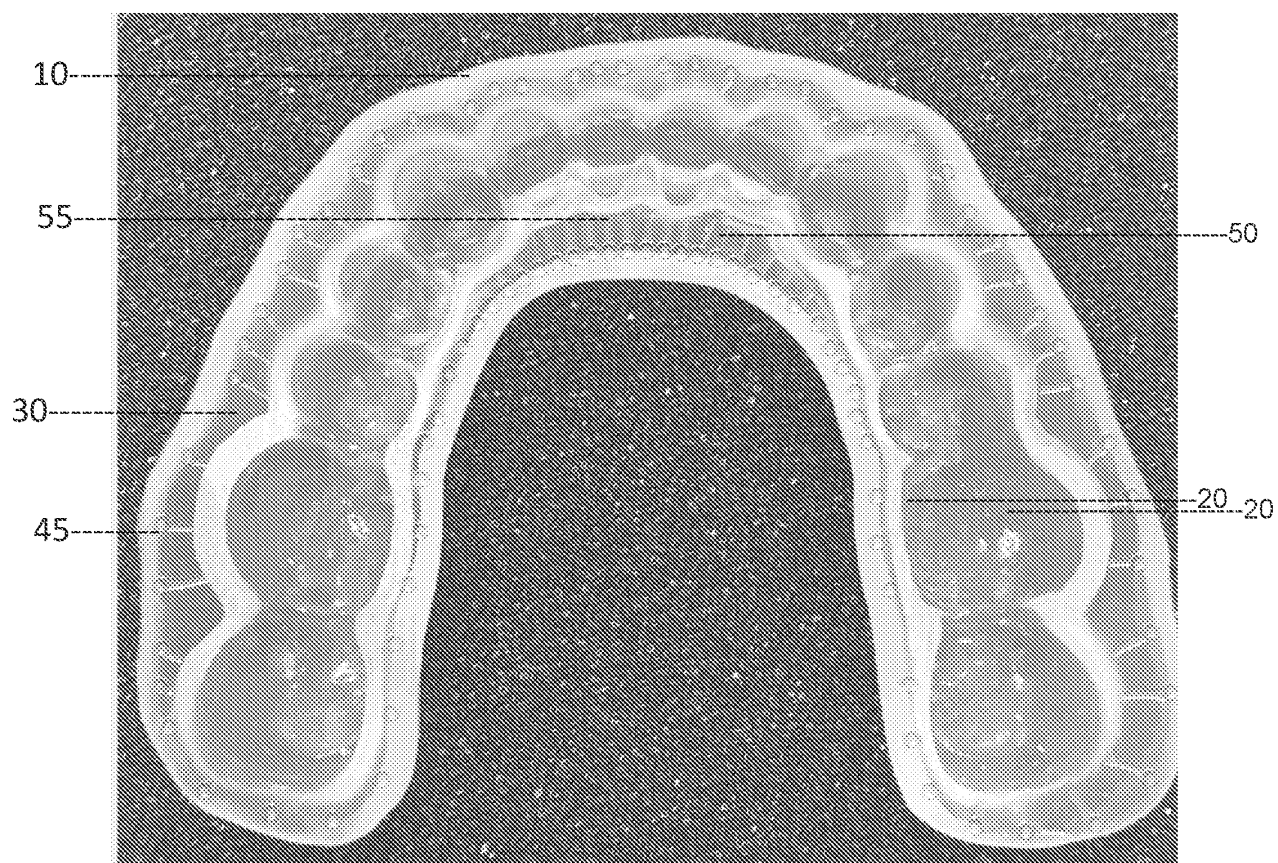

FIG. 21

BEFORE

AFTER

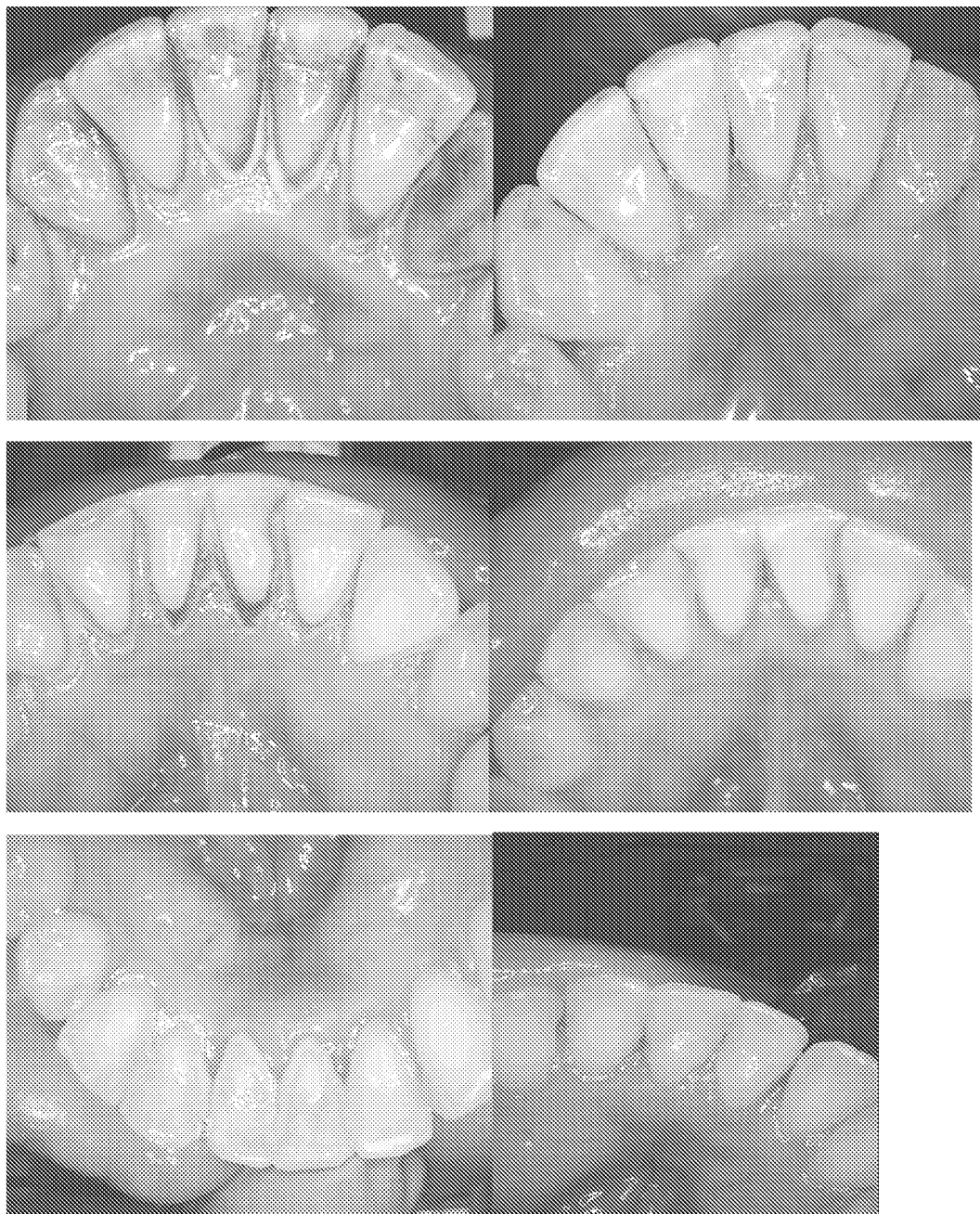

FIG. 22

BEFORE



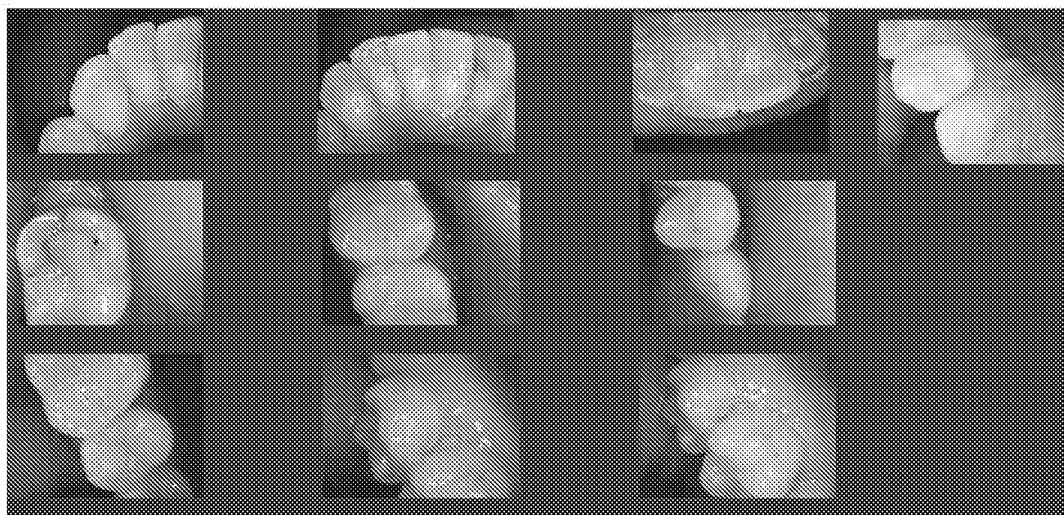

AFTER



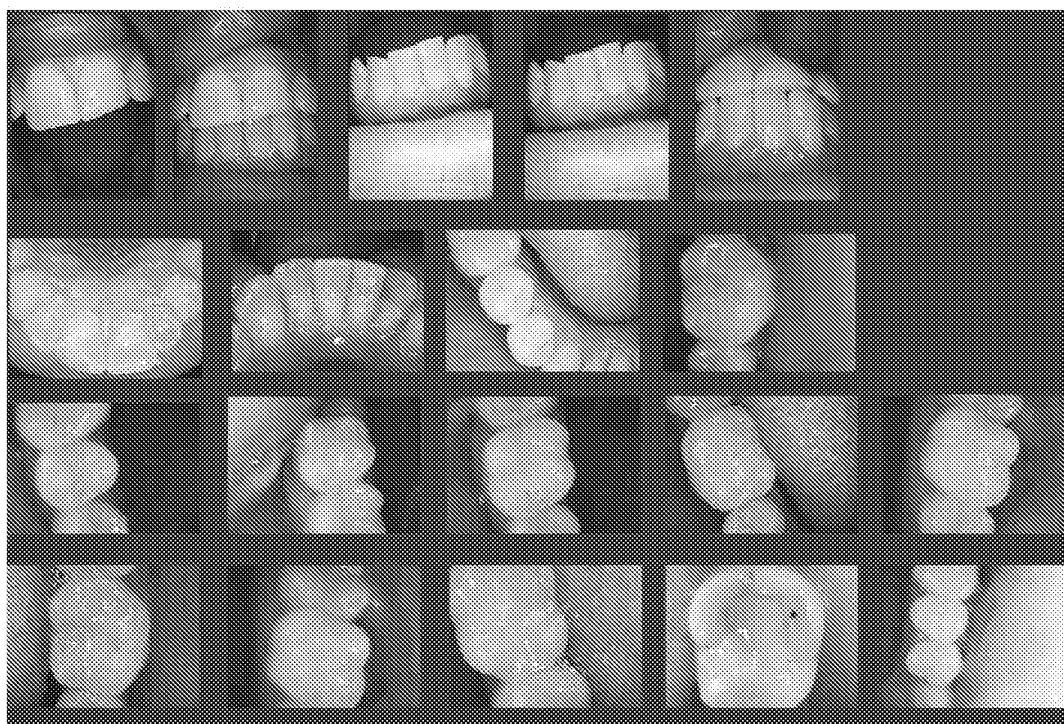

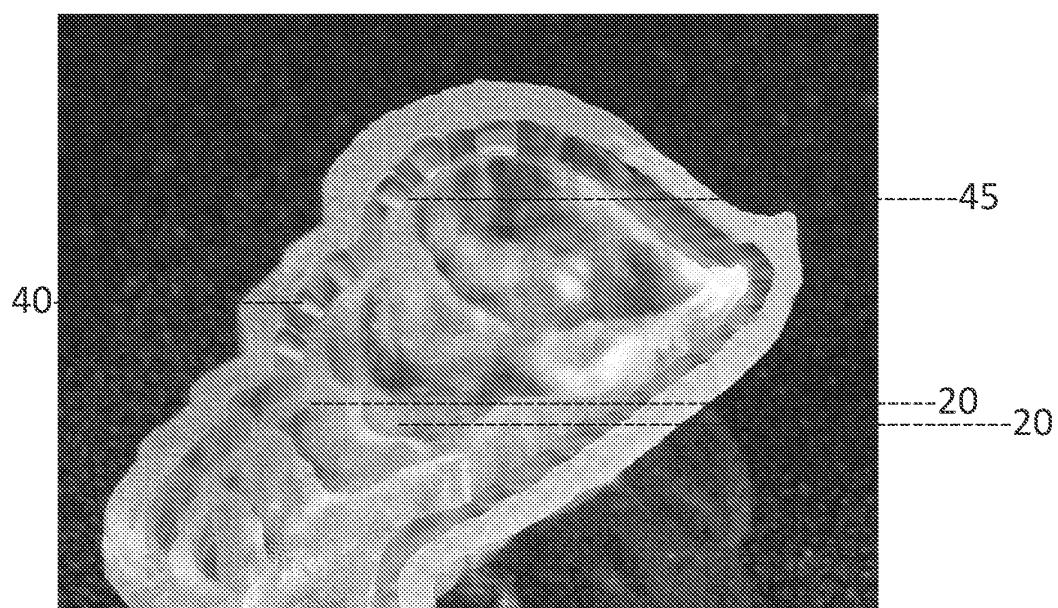

FIG. 23

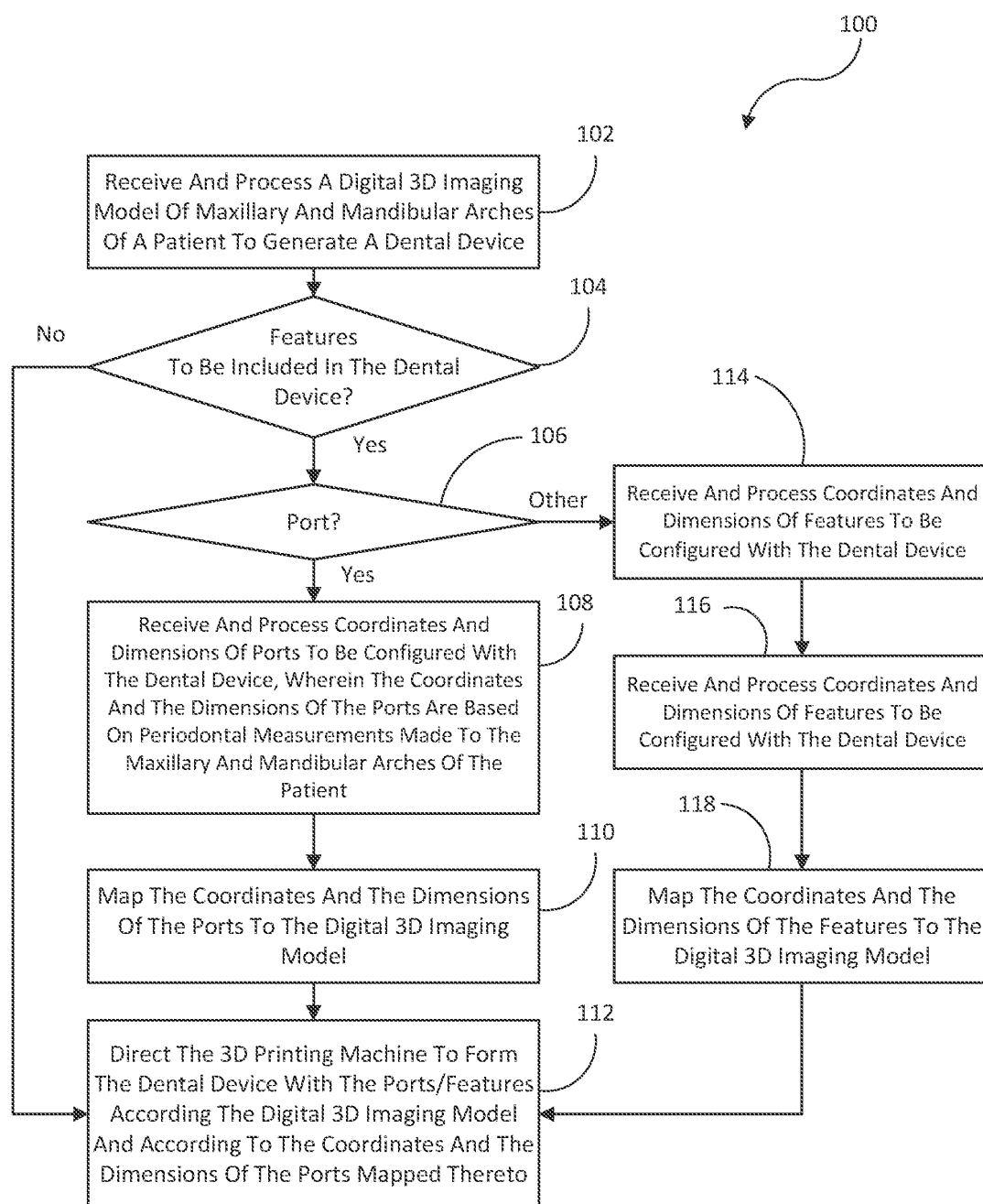

FIG. 24

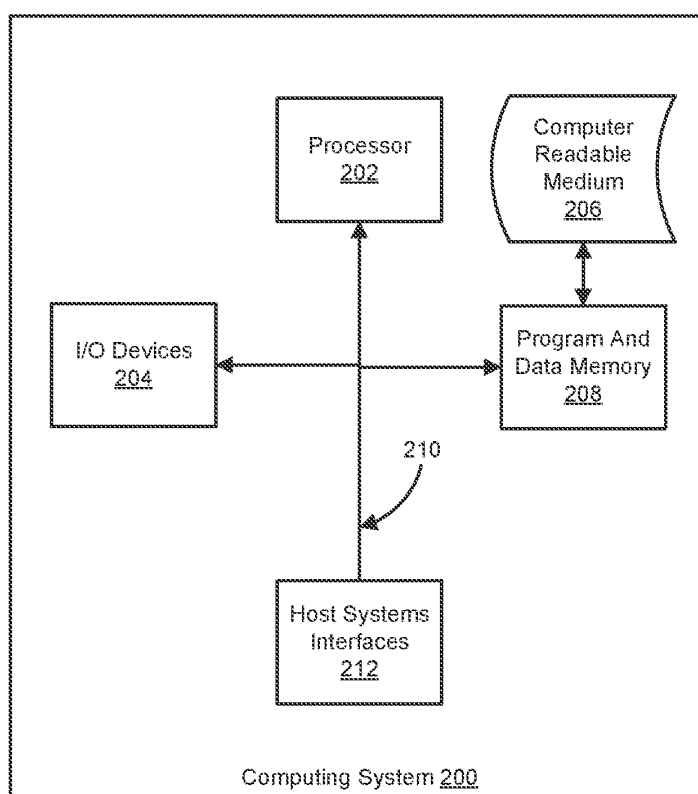

**FIG. 25**

FIG. 26

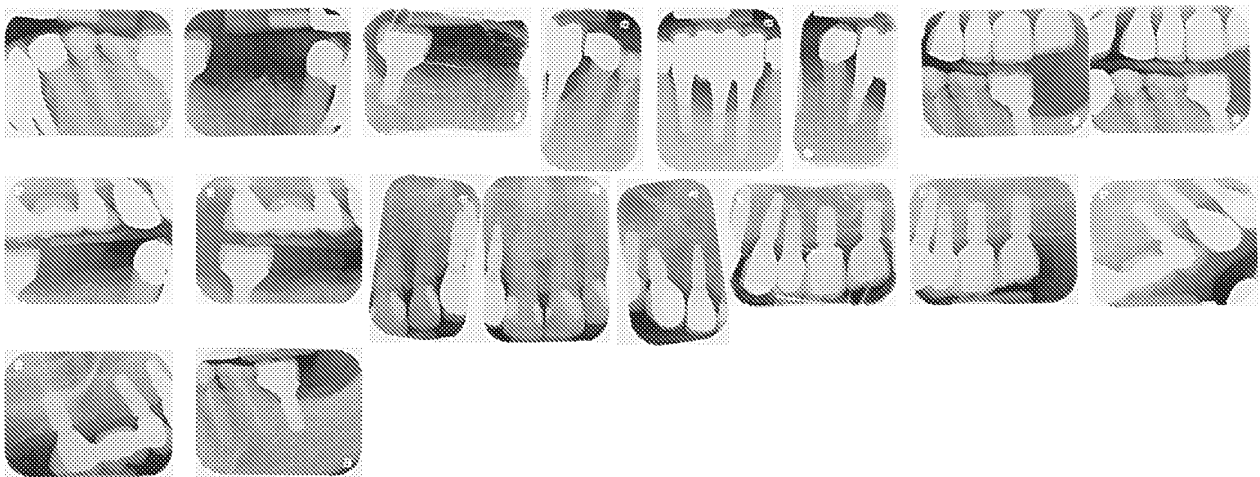

FIG. 27

