

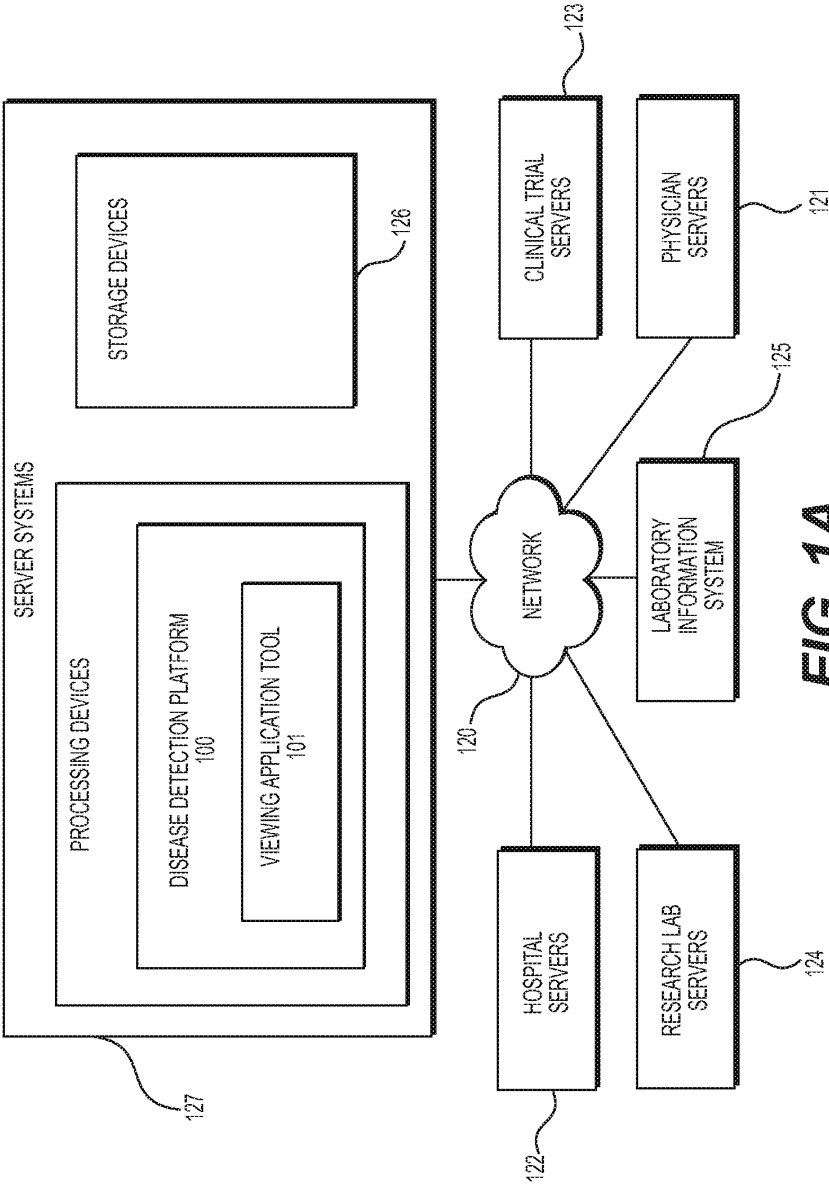


FIG. 1A

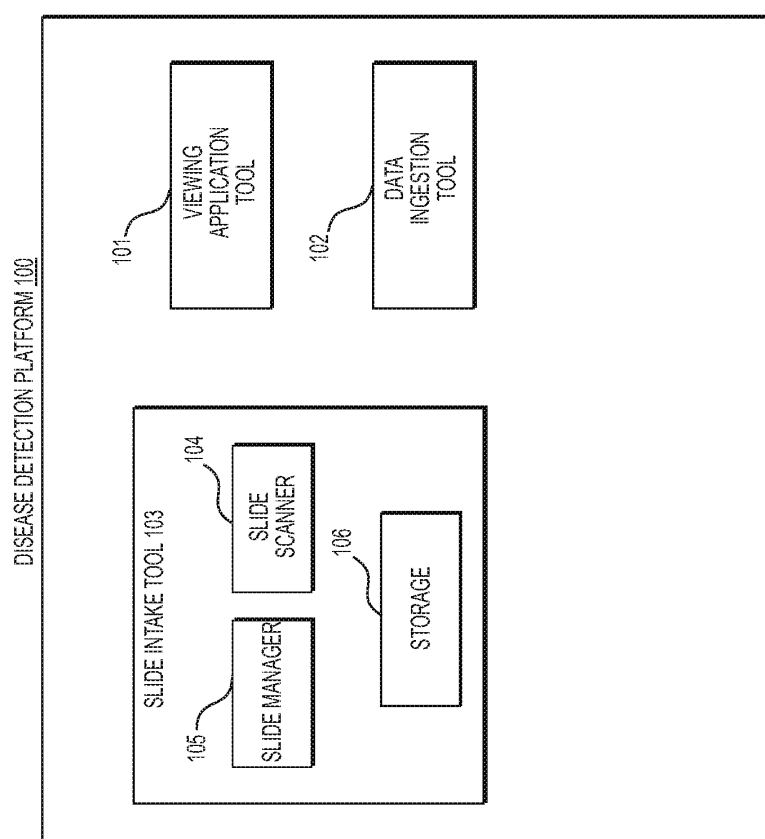

FIG. 1B

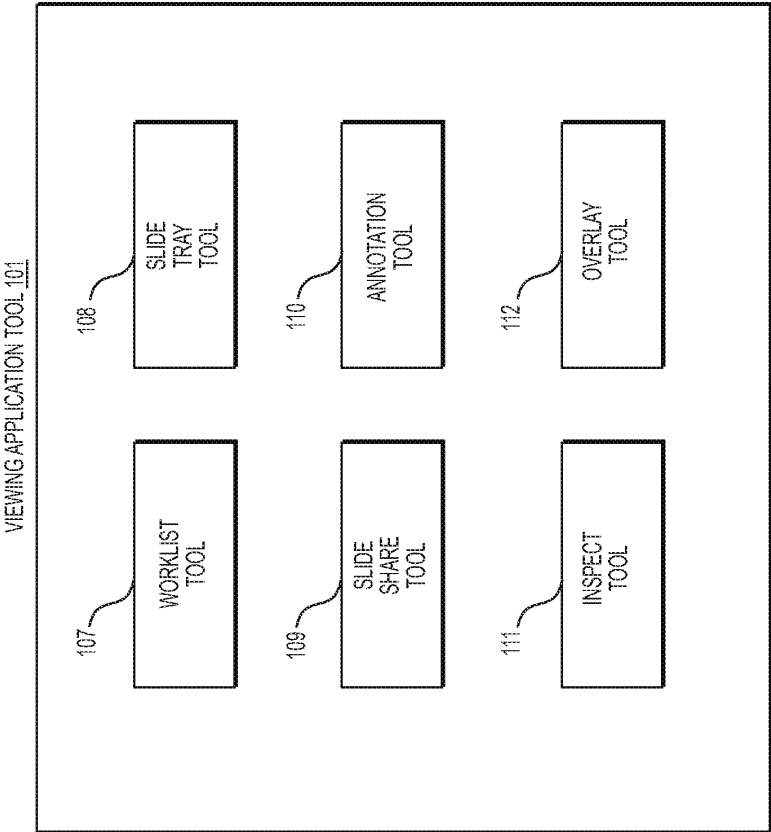

FIG. 1C

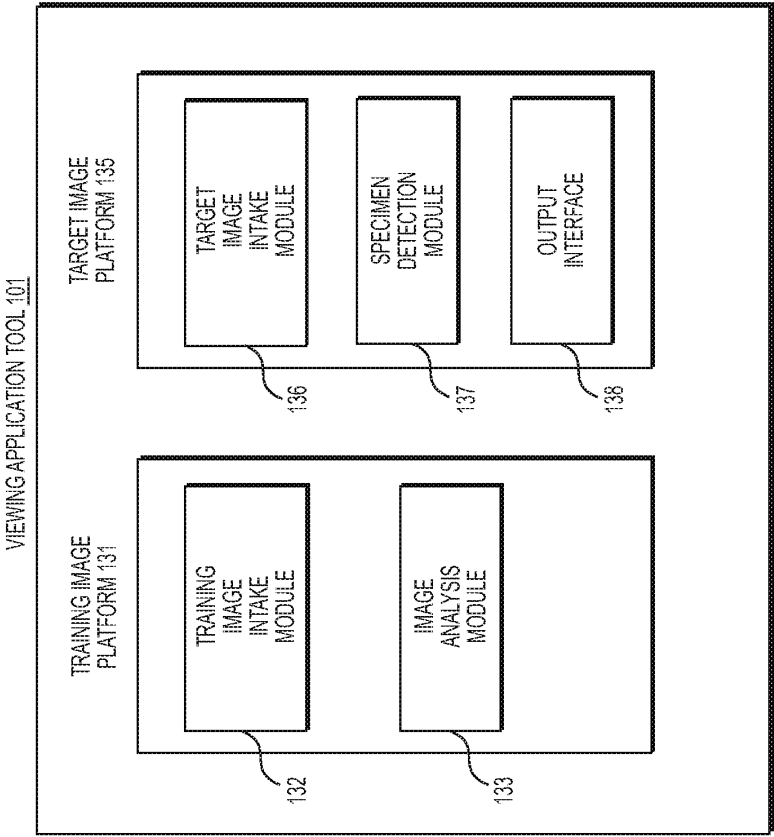

FIG. 1D

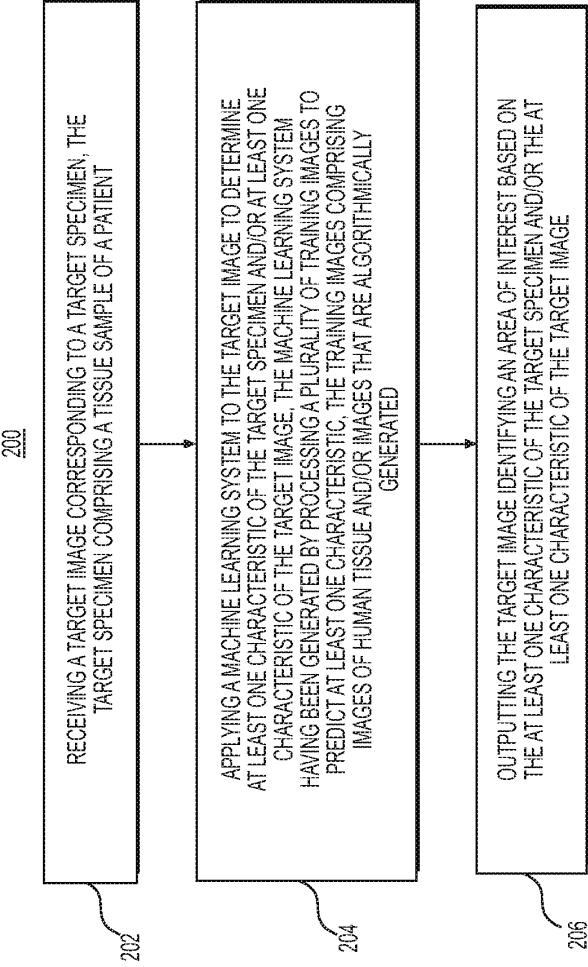

FIG. 2

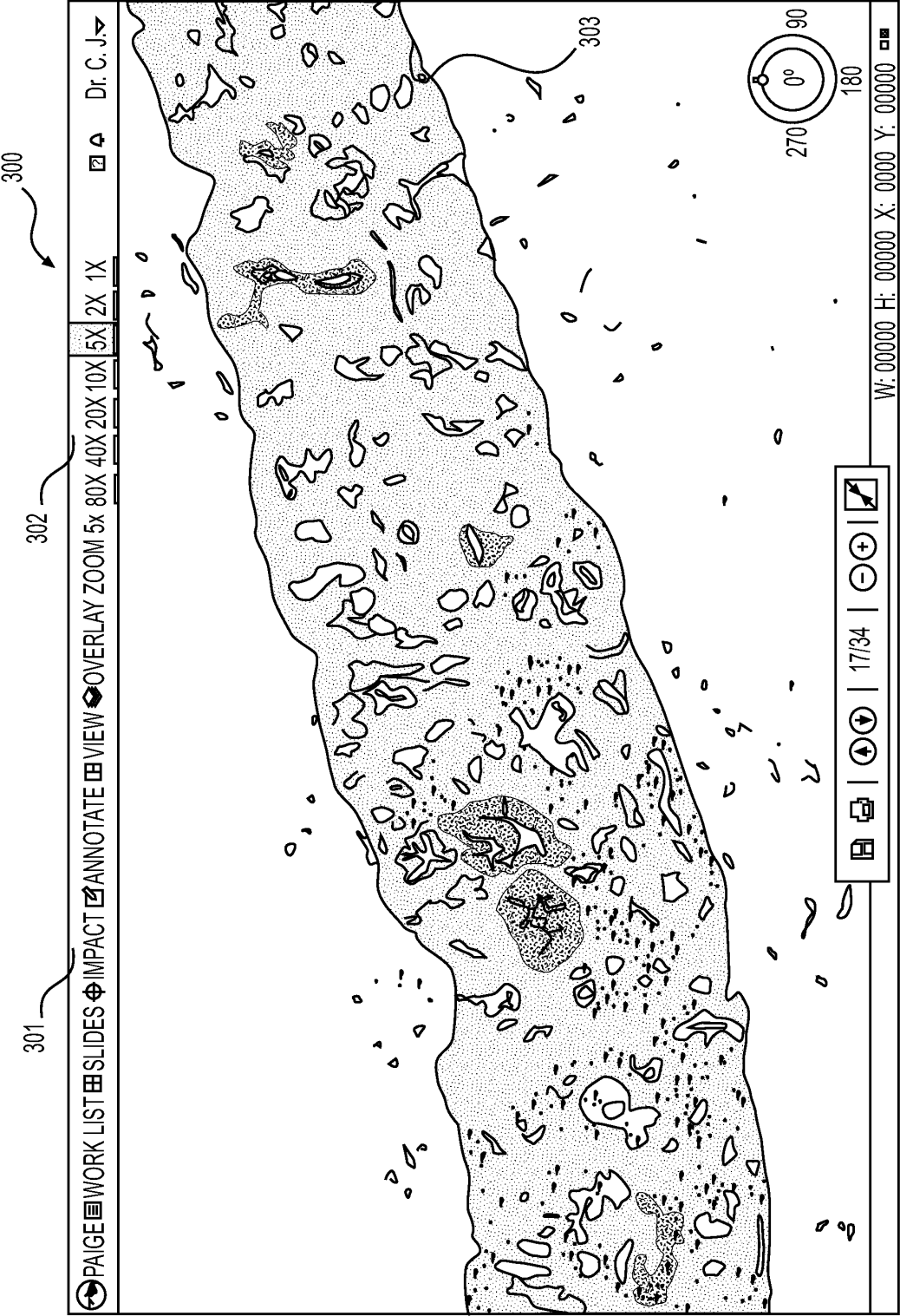

FIG. 3

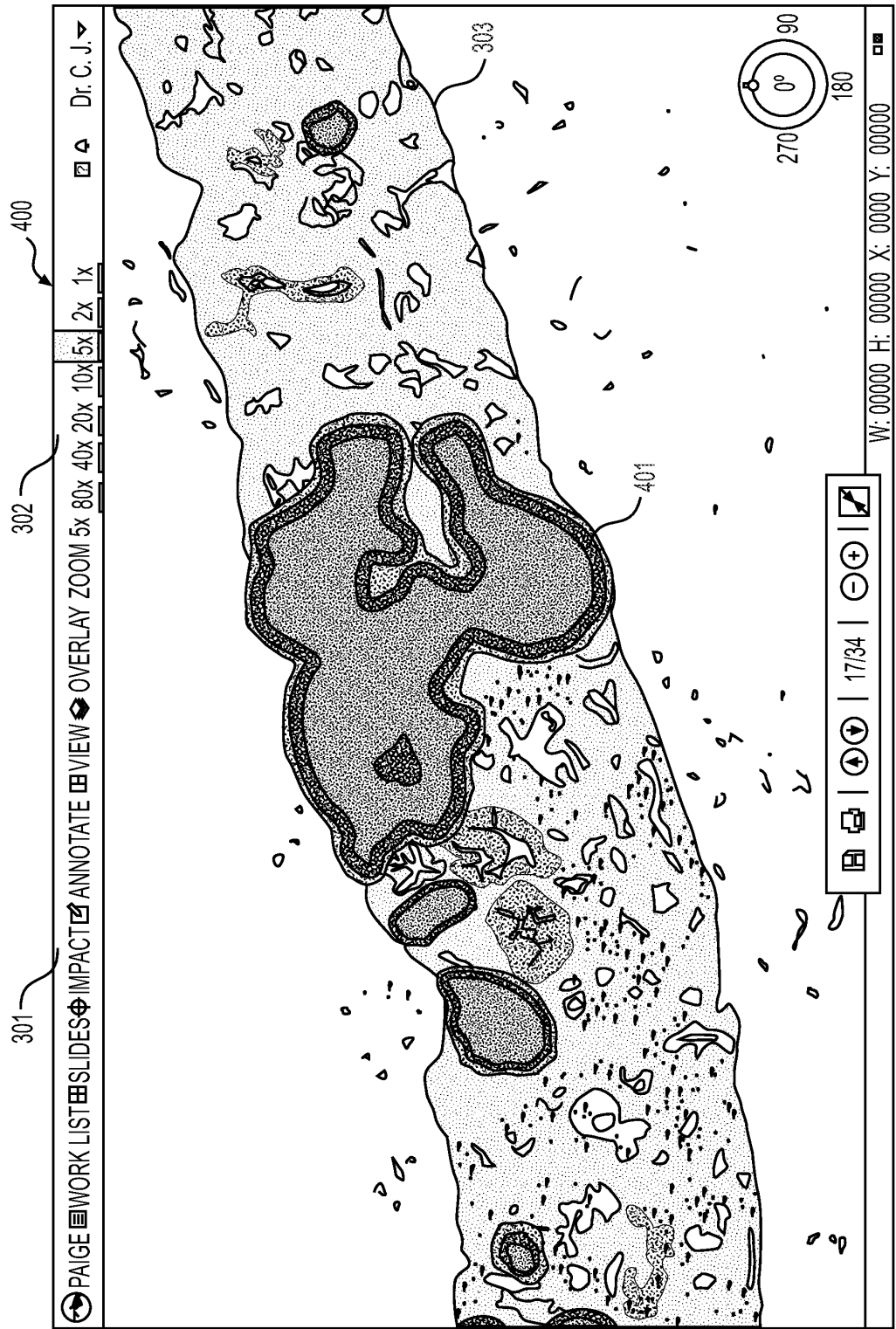

FIG. 4

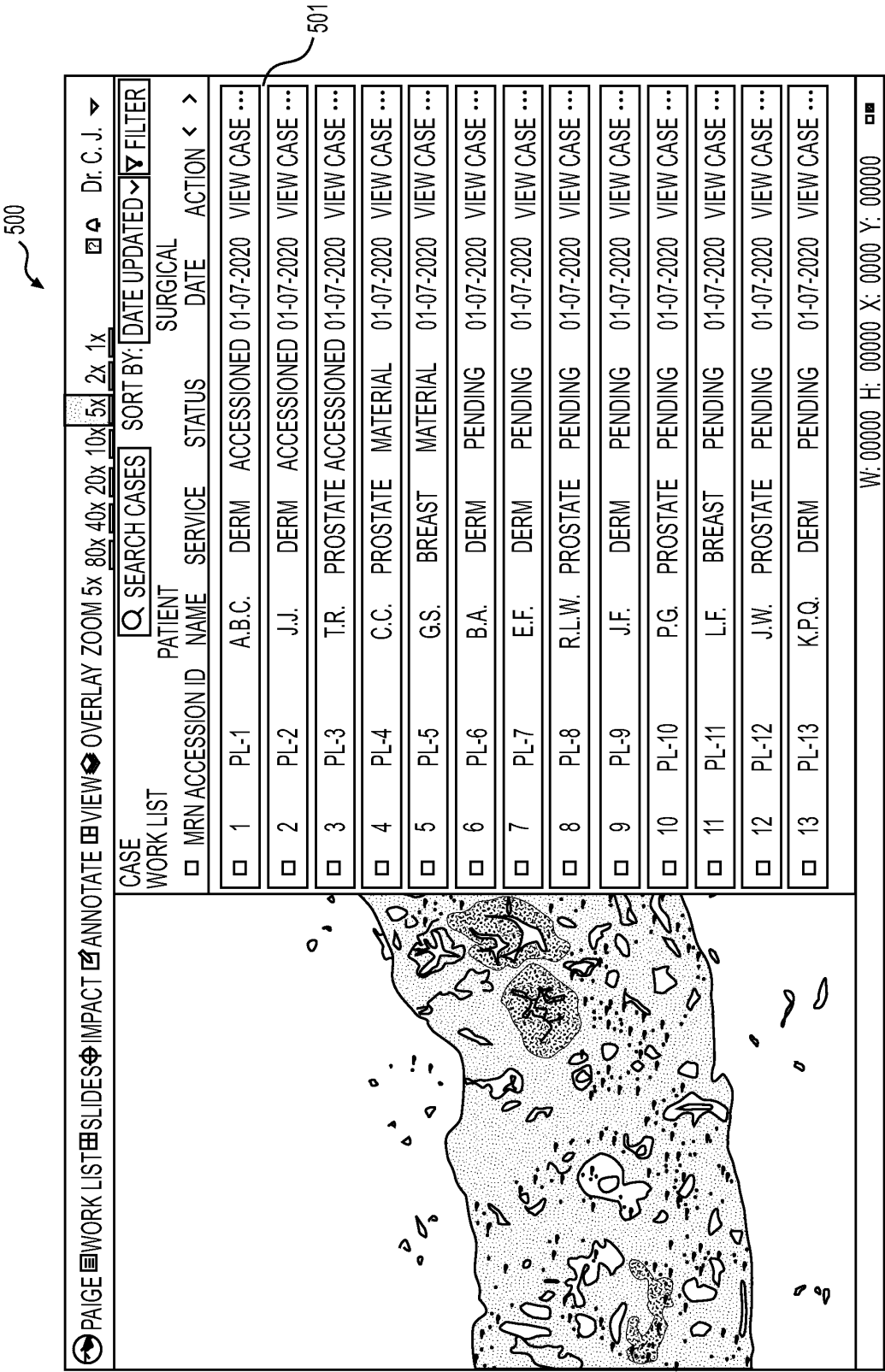

FIG. 5

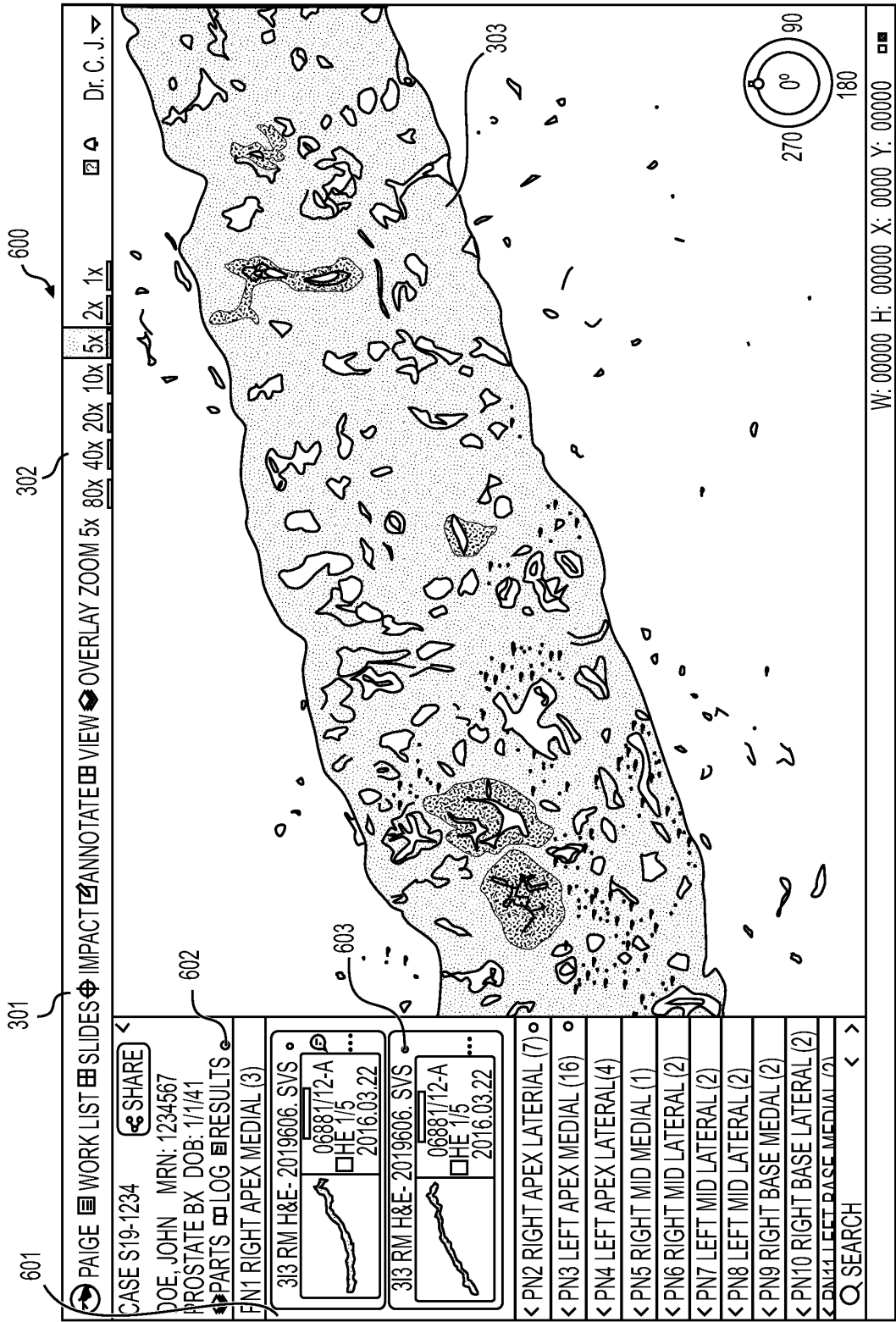

FIG. 6







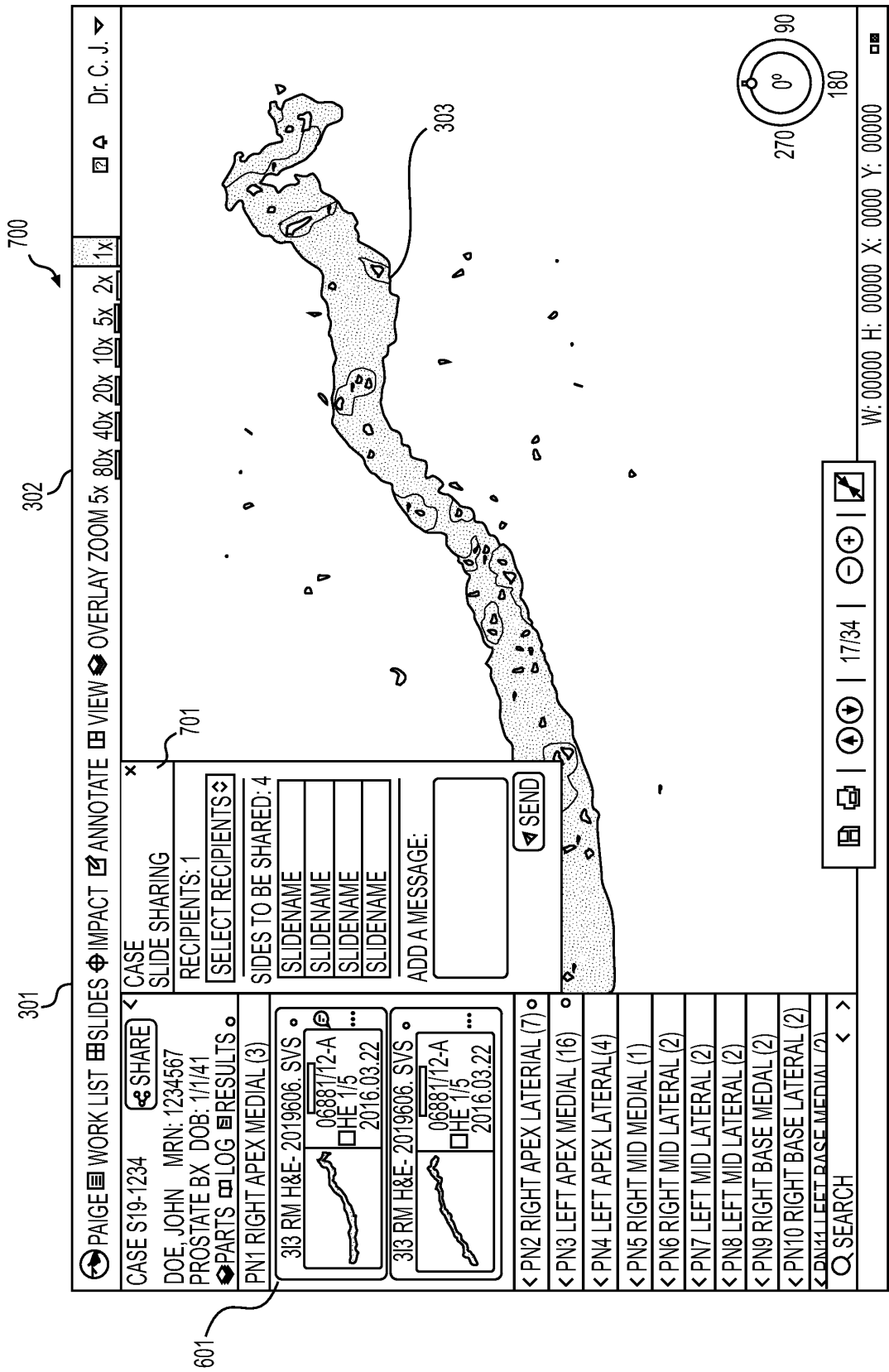

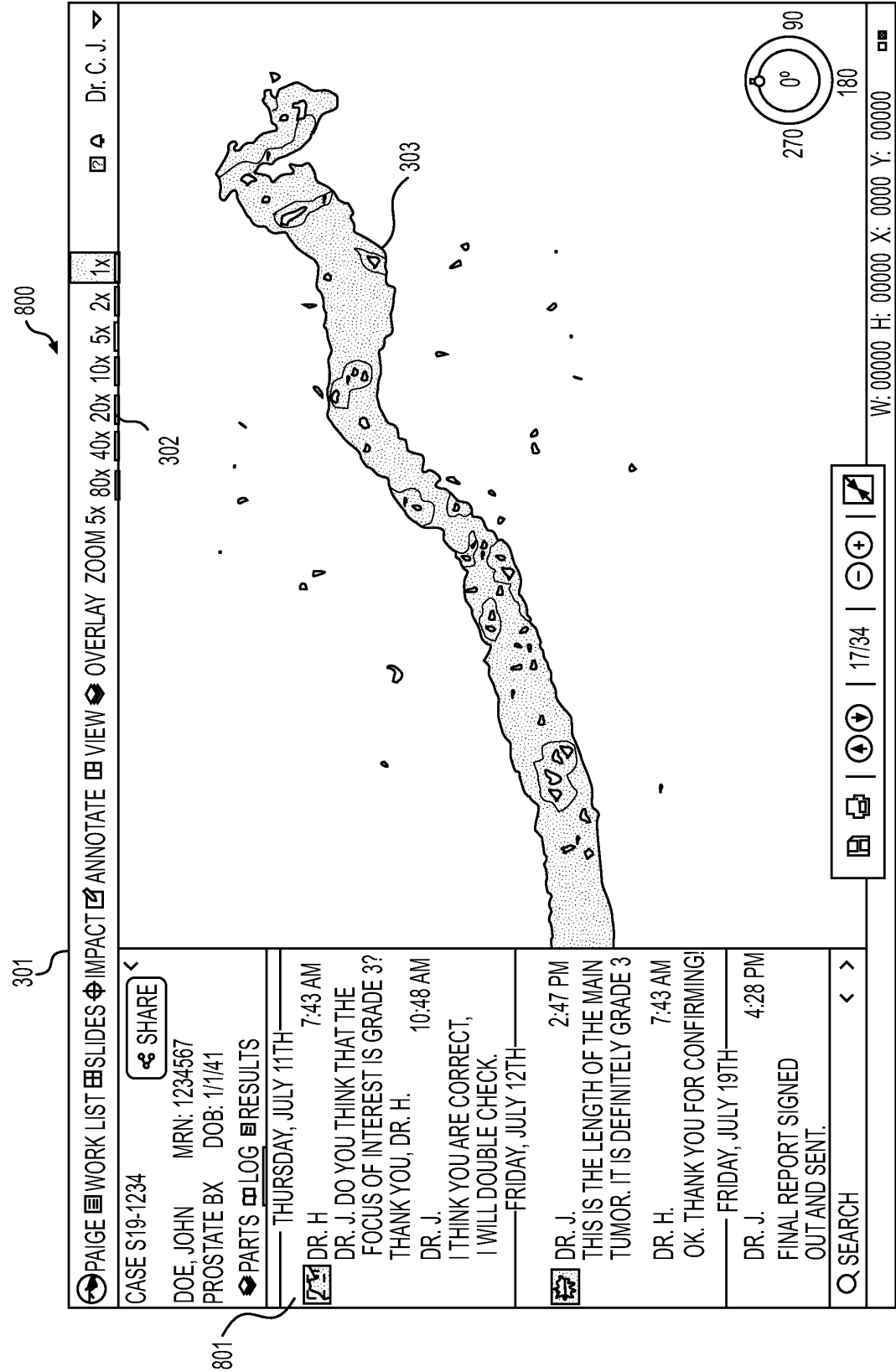

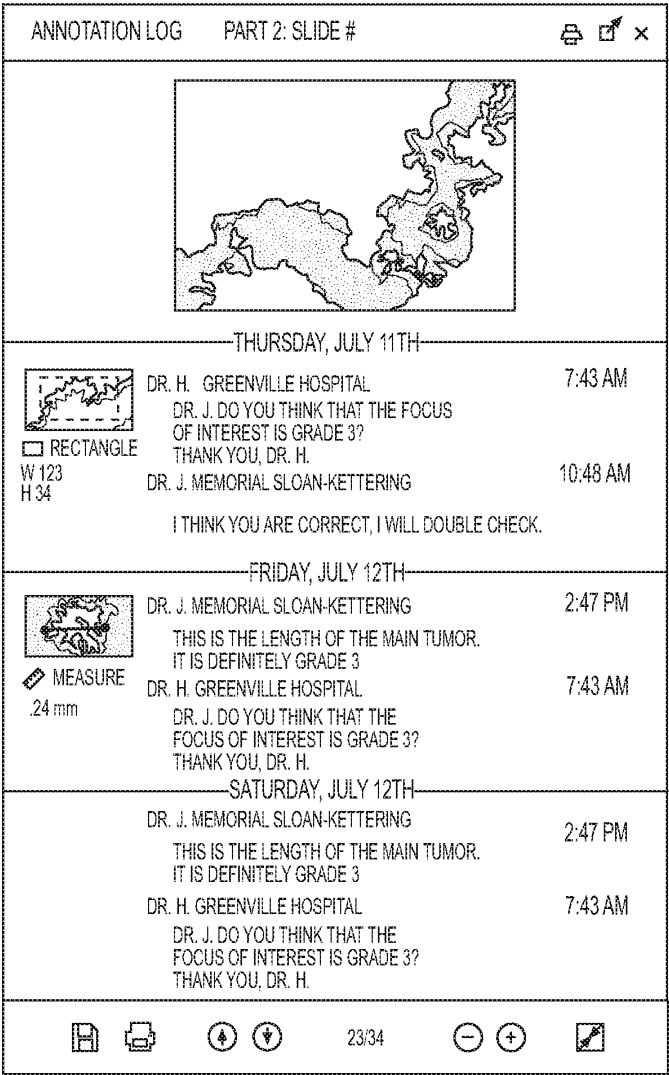

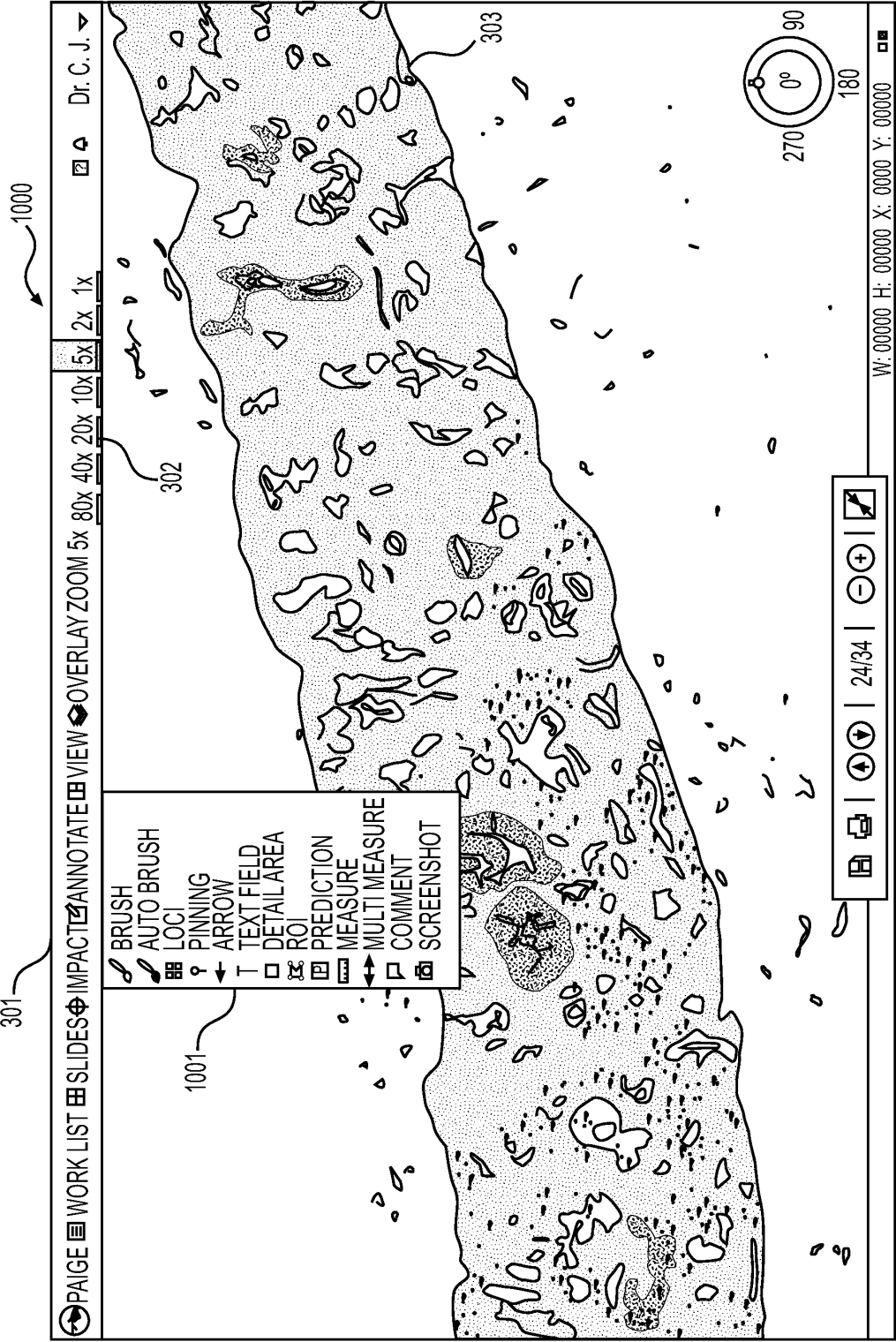

FIG. 10

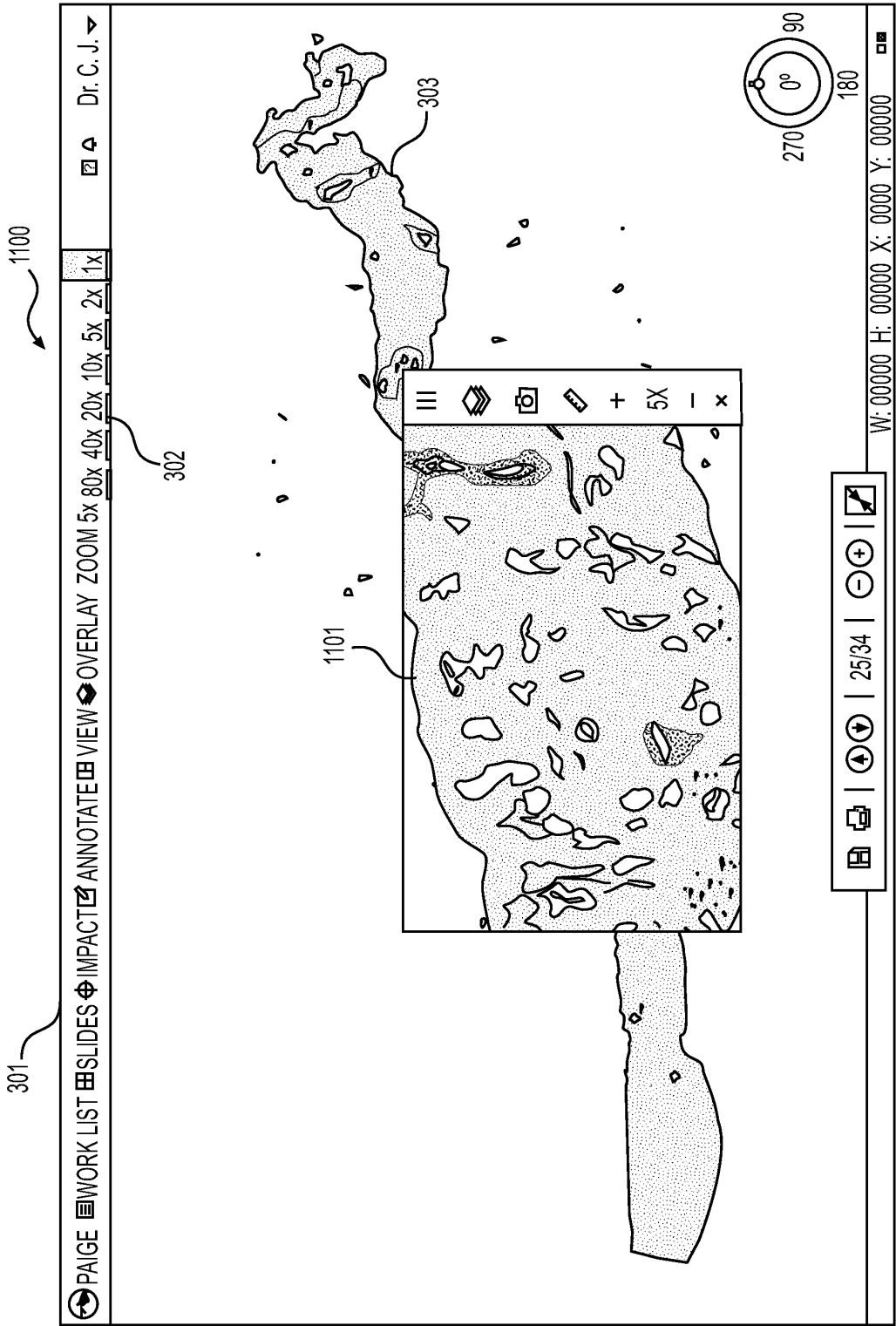

FIG. 11

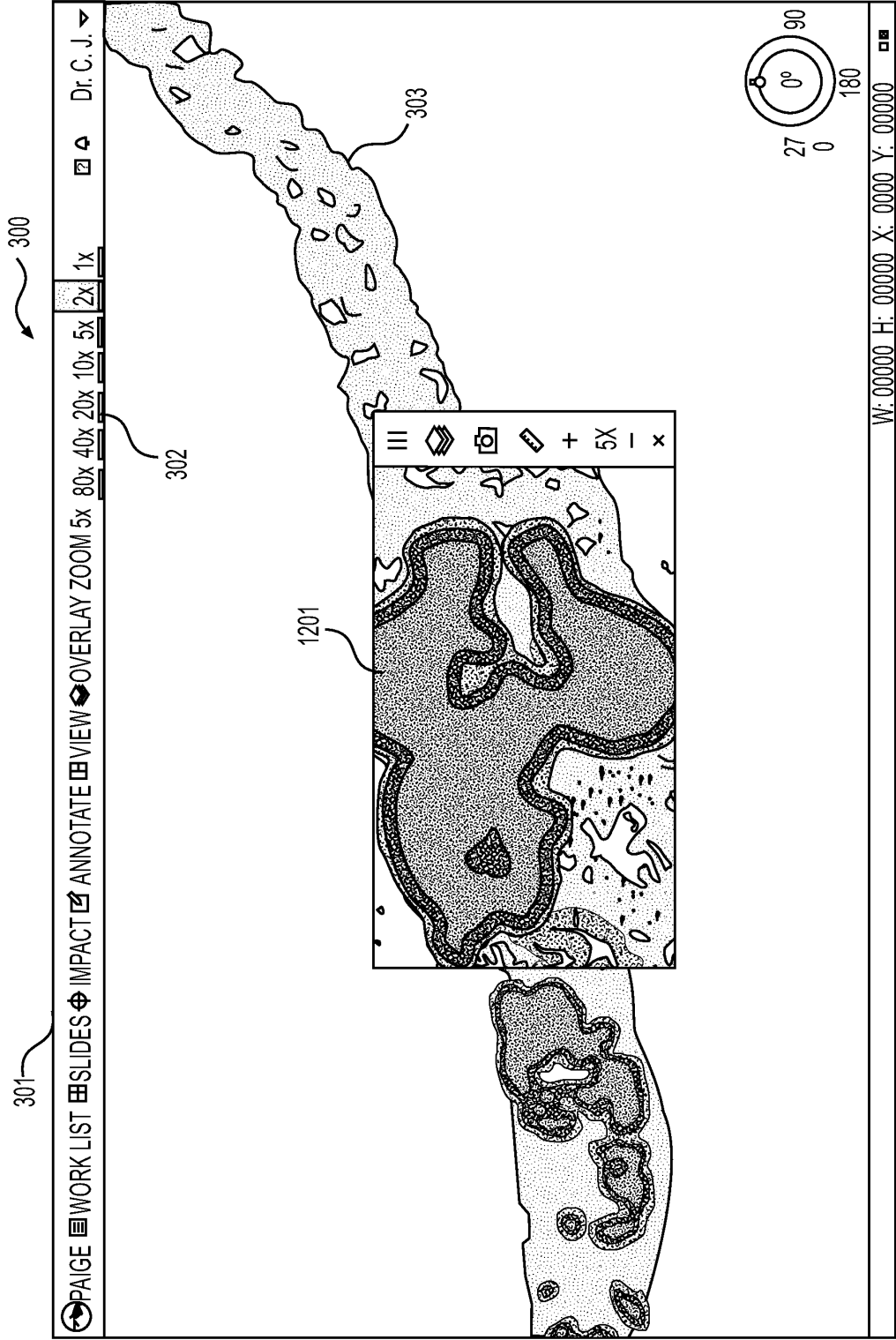

FIG. 12

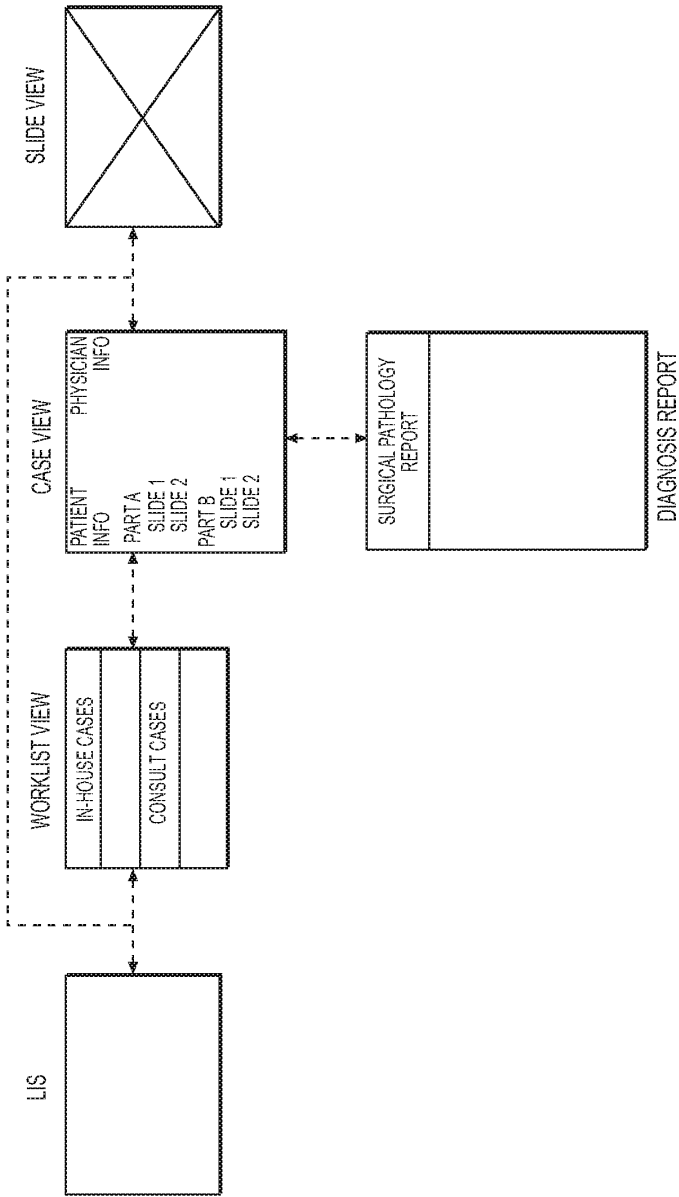

FIG. 13







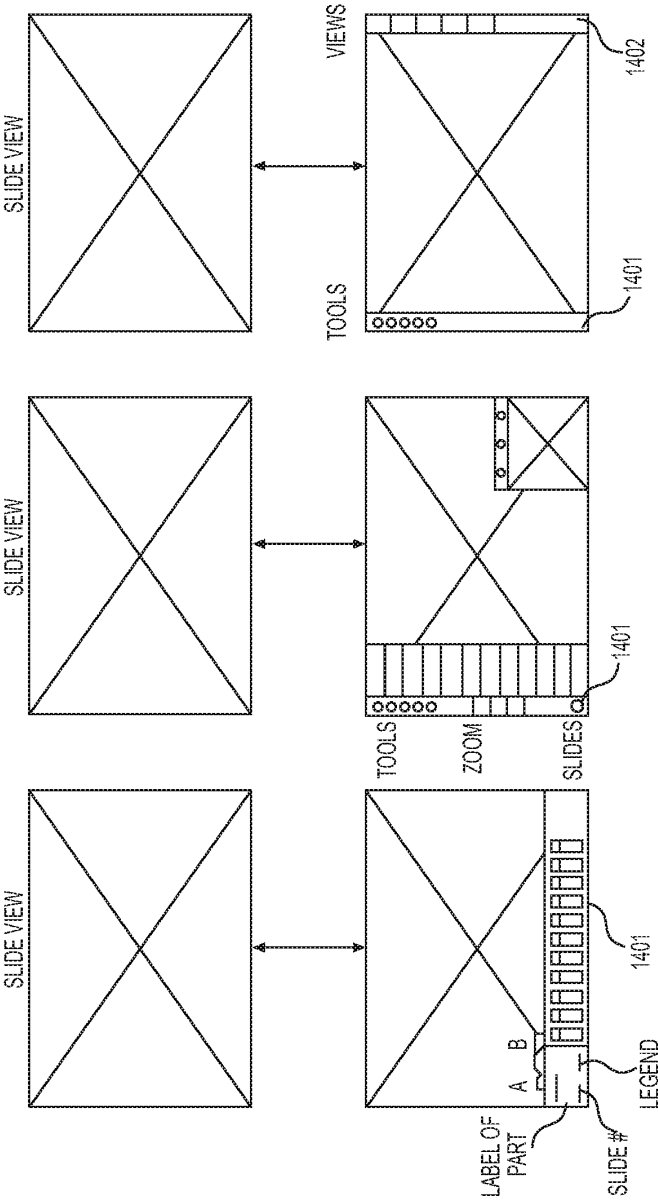

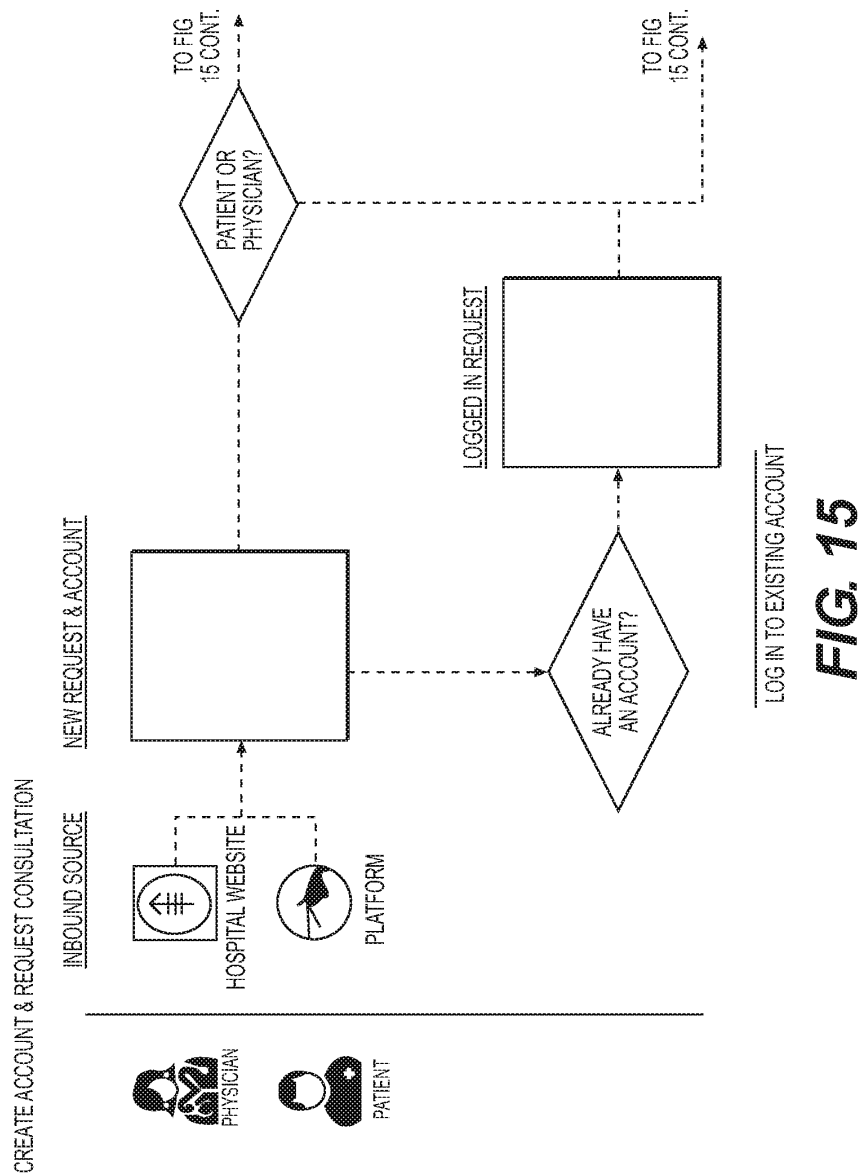

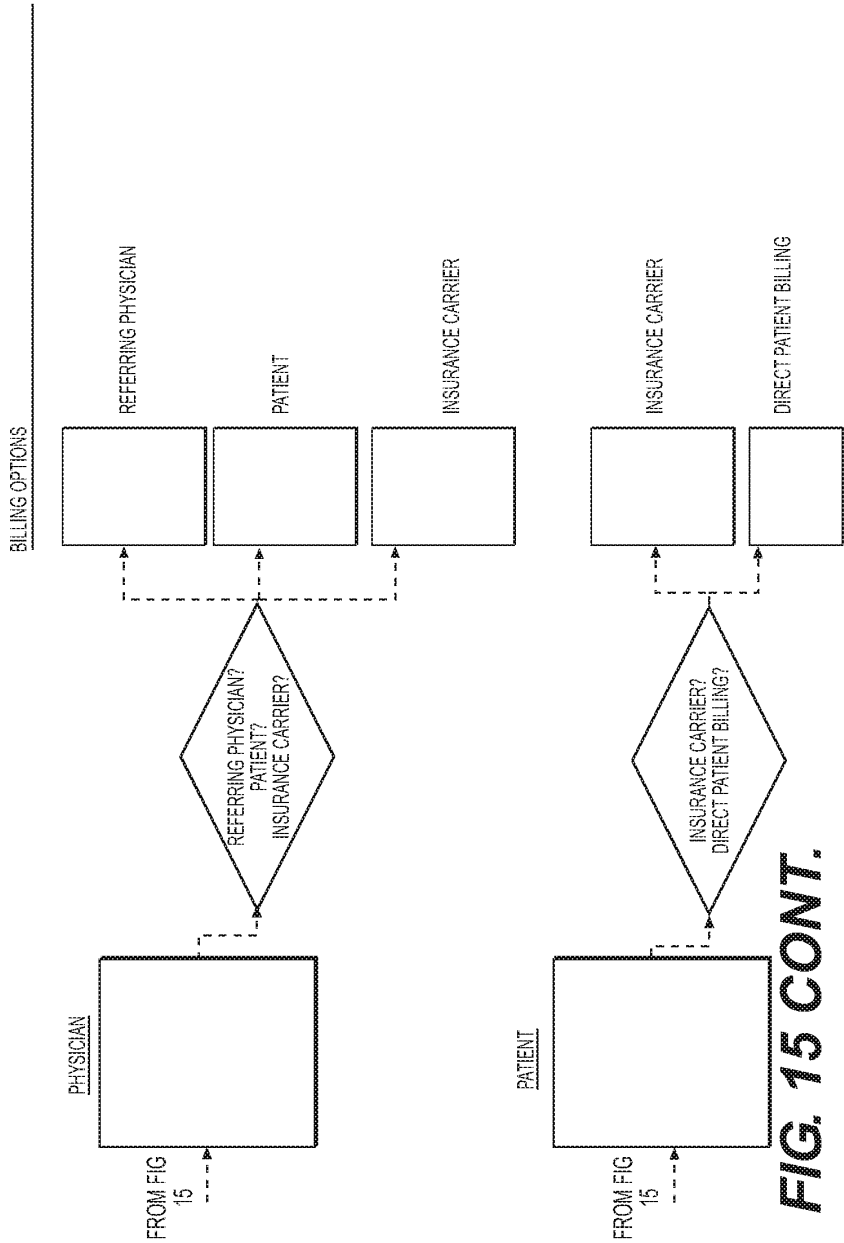

NEW REQUESTS

PATIENT NAME	REFERRING PHYSICIAN	OUTSIDE ID	MSK ID	CLIENT INSTITUTION	DATE REQUESTED	STATUS	DATE UPDATED	DETAILS
K.D.	DR.C.J.	P14-1	- ENTER ID -	GREENVILLE HOSPITAL	7/1/2019	NEW	7/1/2019	VIEW
L.J.	DR.C.J.	P14-2	- ENTER ID -	GREENVILLE HOSPITAL	6/29/2019	NEW	7/1/2019	VIEW
C.B.	DR.C.J.	P14-3	- ENTER ID -	GREENVILLE HOSPITAL	6/16/2019	NEW	6/28/2019	VIEW
L.B.	DR.C.J.	P14-4	S19-5	GREENVILLE HOSPITAL	6/16/2019	PENDING	6/28/2019	VIEW

ACCESSIONED CONSULTS (LAST TWO WEEKS)

PATIENT NAME	REFERRING PHYSICIAN	OUTSIDE ID	MSK ID	CLIENT INSTITUTION	DATE REQUESTED	STATUS	DATE UPDATED	DETAILS
W.C.	DR.C.J.	P14-1	S19 - 1	GREENVILLE HOSPITAL	6/7/2019	ACCESSIONED	7/9/2019	VIEW
M.B.	DR.C.J.	P14-2	S19 - 2	GREENVILLE HOSPITAL	5/29/2019	ACCESSIONED	6/1/2019	VIEW
K.I.	DR.C.J.	P14-3	S19 - 3	GREENVILLE HOSPITAL	5/16/2019	CLOSED	5/28/2019	VIEW
K.M.	DR.C.J.	P14-4	S19 - 4	GREENVILLE HOSPITAL	5/16/2019	CLOSED	5/28/2019	VIEW

FIG. 16A

PATHOLOGY CONSULTATION DASHBOARD

SEARCH CONSULT CASES

CONSULTATION REQUESTS

PATIENT NAME	REFERRING PHYSICIAN	INSITUATION	DATE REQUESTED	STATUS	DATE UPDATED	DETAILS
K.D.	DR.C.J.	GREENVILLE HOSPITAL	7/1/2019	SUBMITTED	7/1/2019	VIEW
L.J.	DR.C.J.	GREENVILLE HOSPITAL	6/29/2019	ACCEPTED	7/1/2019	VIEW
C.B.	DR.C.J.	GREENVILLE HOSPITAL	6/16/2019	READY FOR REVIEW	6/28/2019	VIEW
L.B.	DR.C.J.	GREENVILLE HOSPITAL	6/16/2019	READY FOR REVIEW	6/28/2019	VIEW

+ SUBMIT NEW CONSULTATION REQUEST

FIG. 16B

CASE VIEW: SR2-1234		DR. C.J.J.	
MRN:	PHYSICIAN:	STATUS:	ANNOTATION LOG PART 2: SLIDE #
PATIENT NAME:	CLIENT:		
DOB (AGE):	SPEC. CLASS:		
GENDER:	ACC. DATE:		
PRIORS:	BILLING #:		
DIGITAL SLIDES			
SCAN	BLOCK	STAIN	STATUS
PART 1: LEFT PELVIC LYMPH NODES (6 SLIDES)			
PART 2: BLADDER, PROSTATE, SEMINAL VESICLES, BILATERAL PELVIC LYMPH NODES (6 SLIDES)			
1	10X 1BLN1 H&E (INITIAL)	READY 7/11/2019 9:18AM	3DHIST
1	10X 1BLN1 H&E (INITIAL)	READY 7/11/2019 9:18AM	3DHIST
1	10X 1BLN1 H&E (INITIAL)	READY 7/11/2019 9:18AM	3DHIST
THURSDAY, JULY 11TH DR. H. GREENVILLE HOSPITAL DR. J. DO YOU THINK THAT THE FOCUS OF INTEREST IS GRADE 3? THANK YOU, DR. H. DR. J. MEMORIAL SLOAN-KETTERING I THINK YOU ARE CORRECT, I WILL DOUBLE CHECK. FRIDAY, JULY 12TH DR. J. MEMORIAL SLOAN-KETTERING THIS IS THE LENGTH OF THE MAIN TUMOR. IT IS DEFINITELY GRADE 3. DR. H. GREENVILLE HOSPITAL DR. J. DO YOU THINK THAT THE FOCUS OF INTEREST IS GRADE 3? THANK YOU, DR. H. SATURDAY, JULY 12TH DR. J. MEMORIAL SLOAN-KETTERING THIS IS THE LENGTH OF THE MAIN TUMOR. IT IS DEFINITELY GRADE 3. DR. H. GREENVILLE HOSPITAL DR. J. DO YOU THINK THAT THE FOCUS OF INTEREST IS GRADE 3? THANK YOU, DR. H.			

FIG. 17

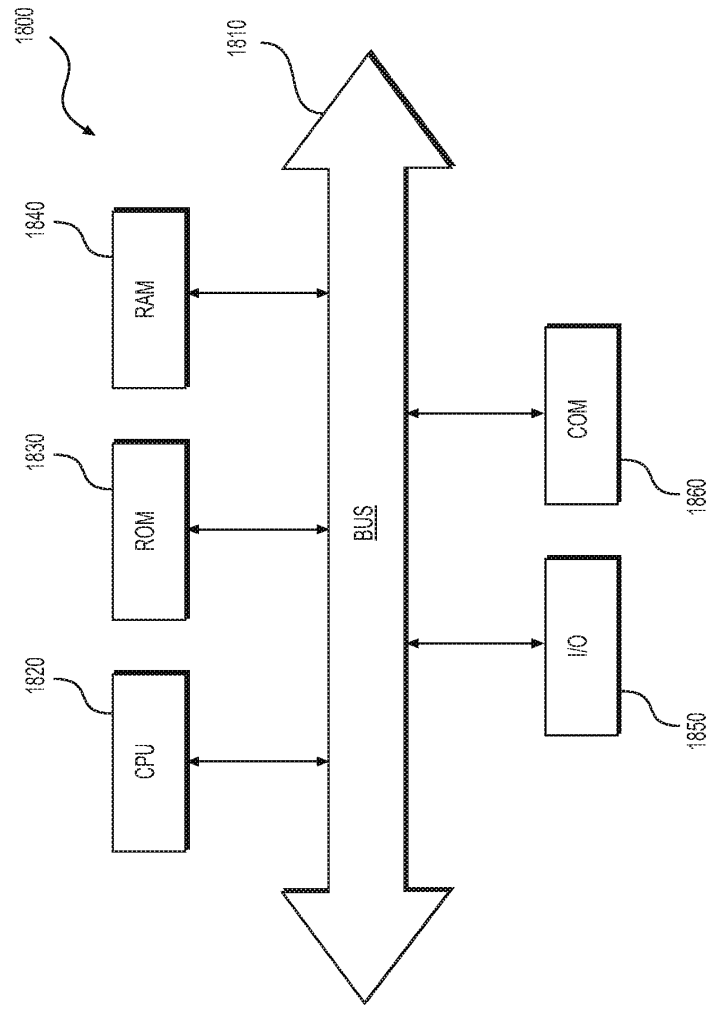

FIG. 18