

Fig. 1-1

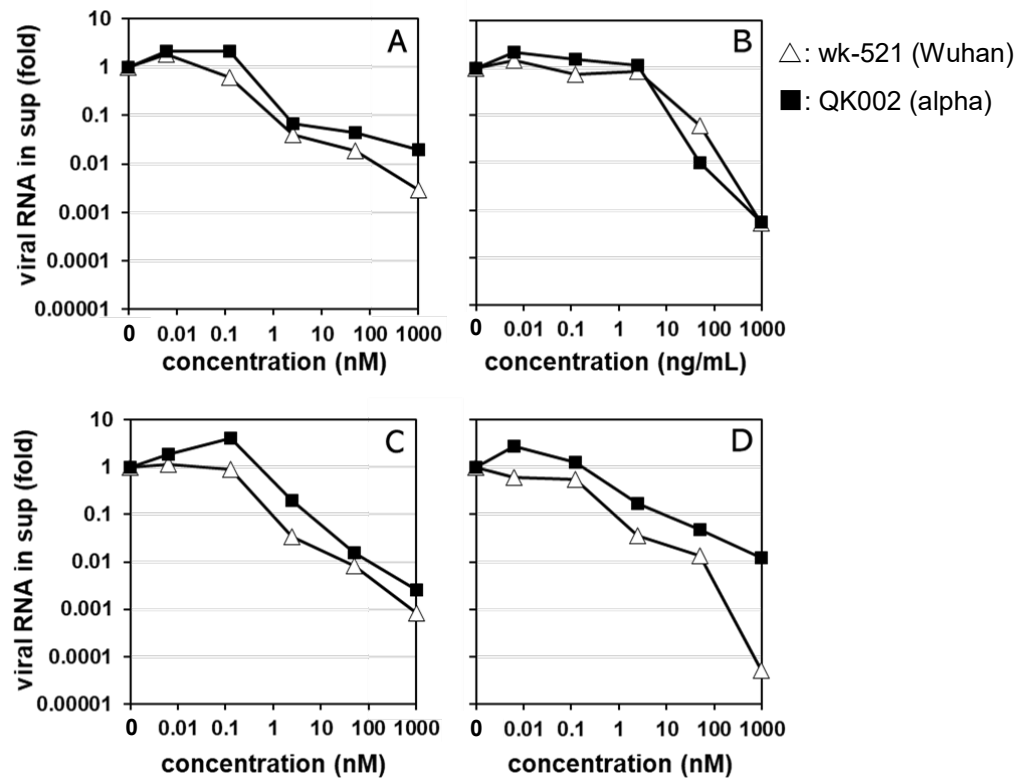

Fig. 1-2

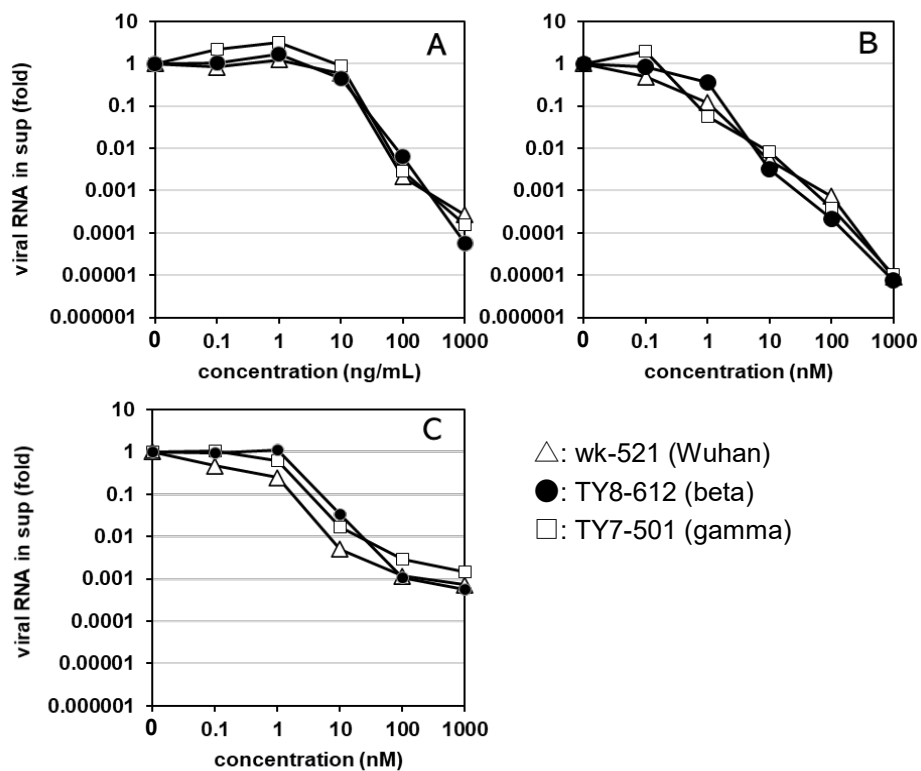

Fig. 1-3

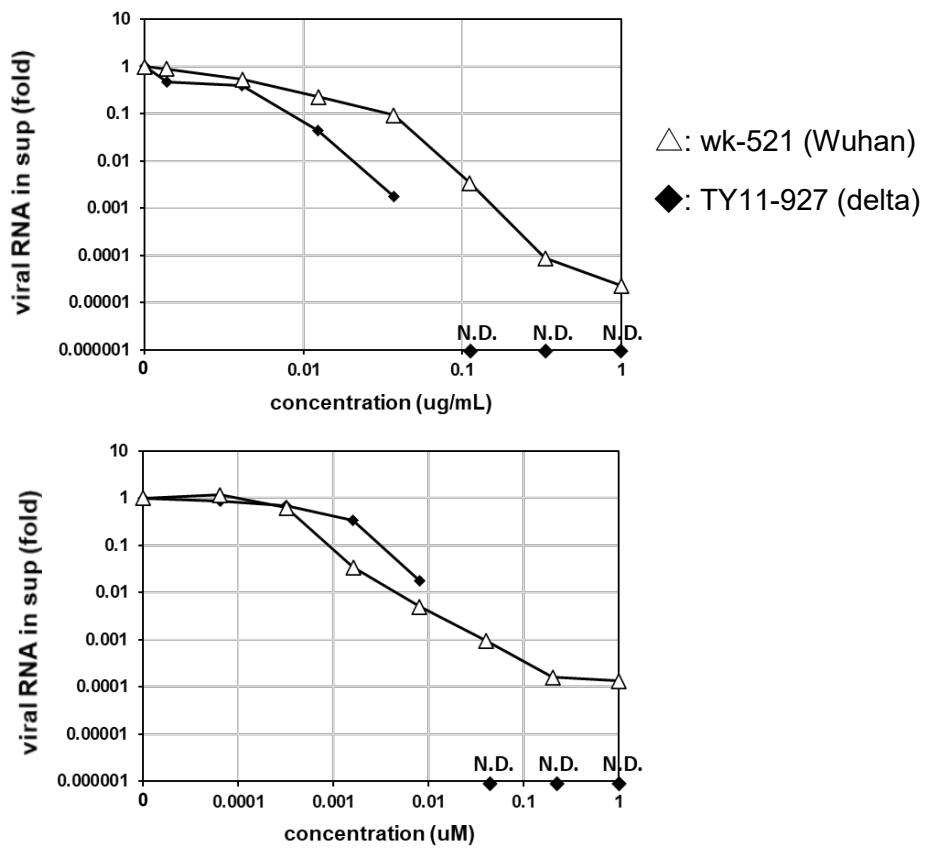

Fig. 1-4

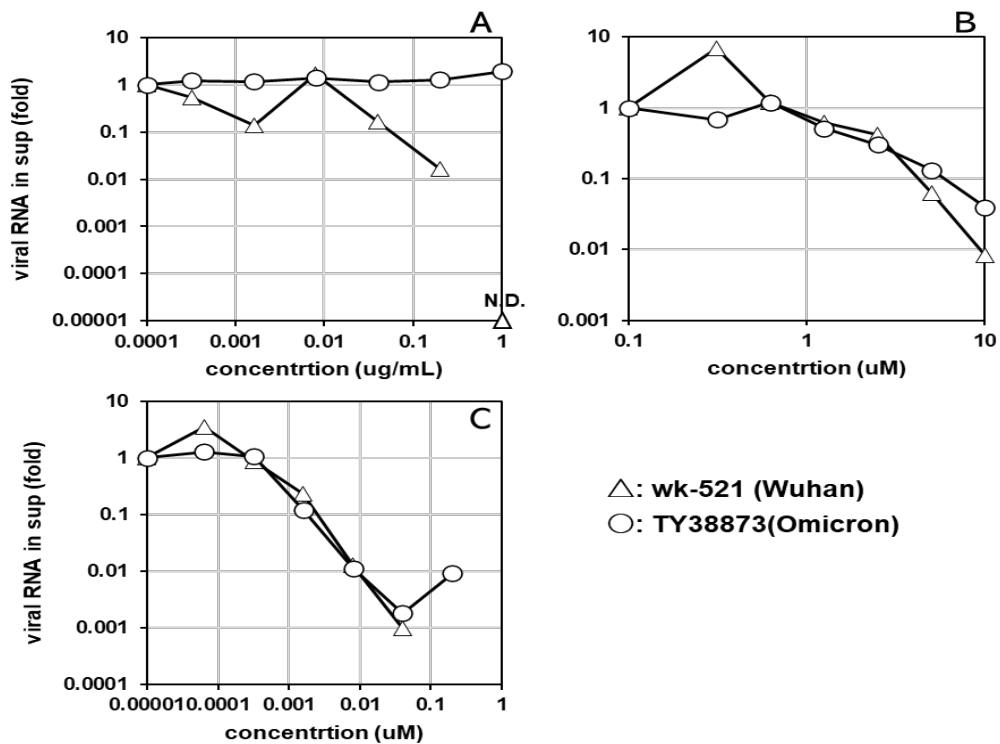

Fig. 2-1

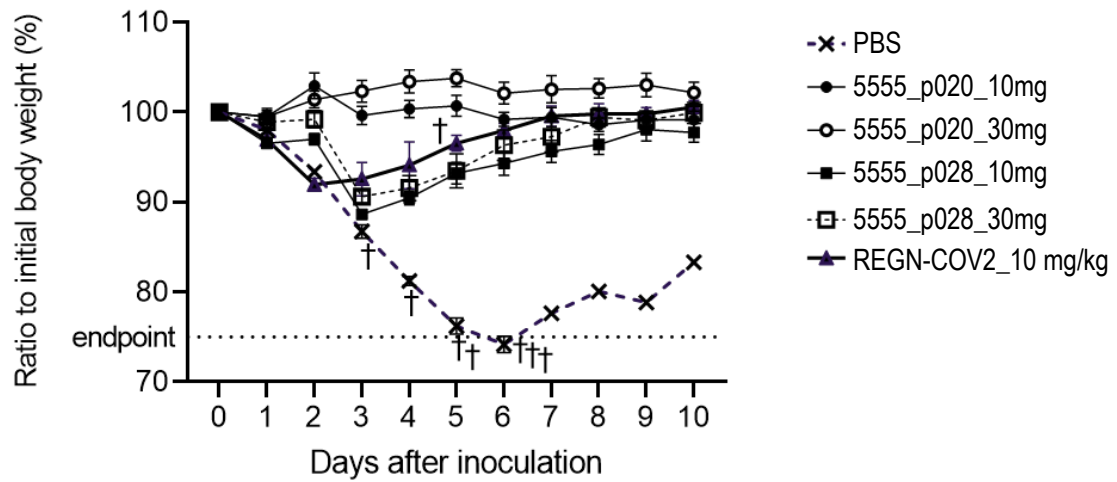

Fig. 2-2

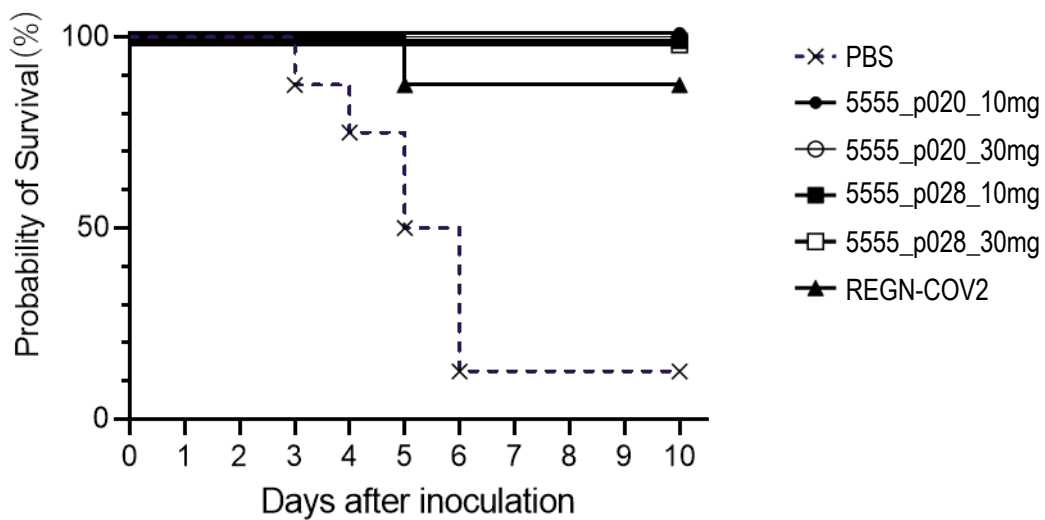

Fig. 3

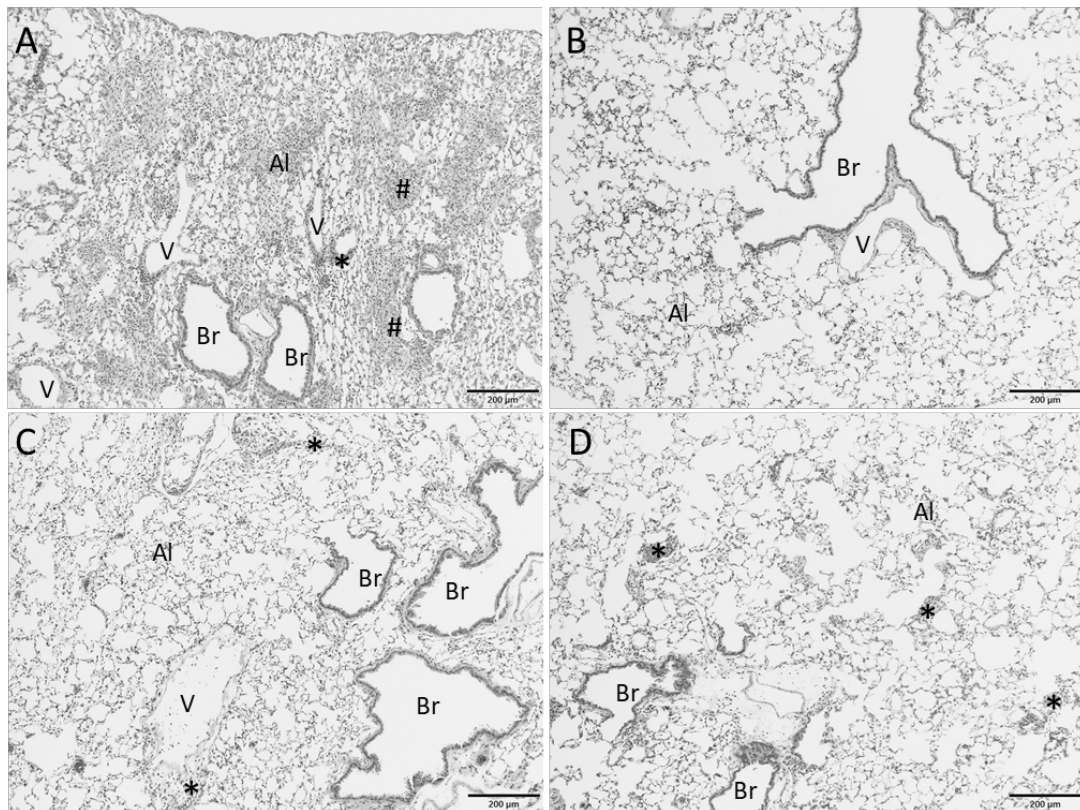

Fig. 4

Histological images of the posterior lobe of the lung

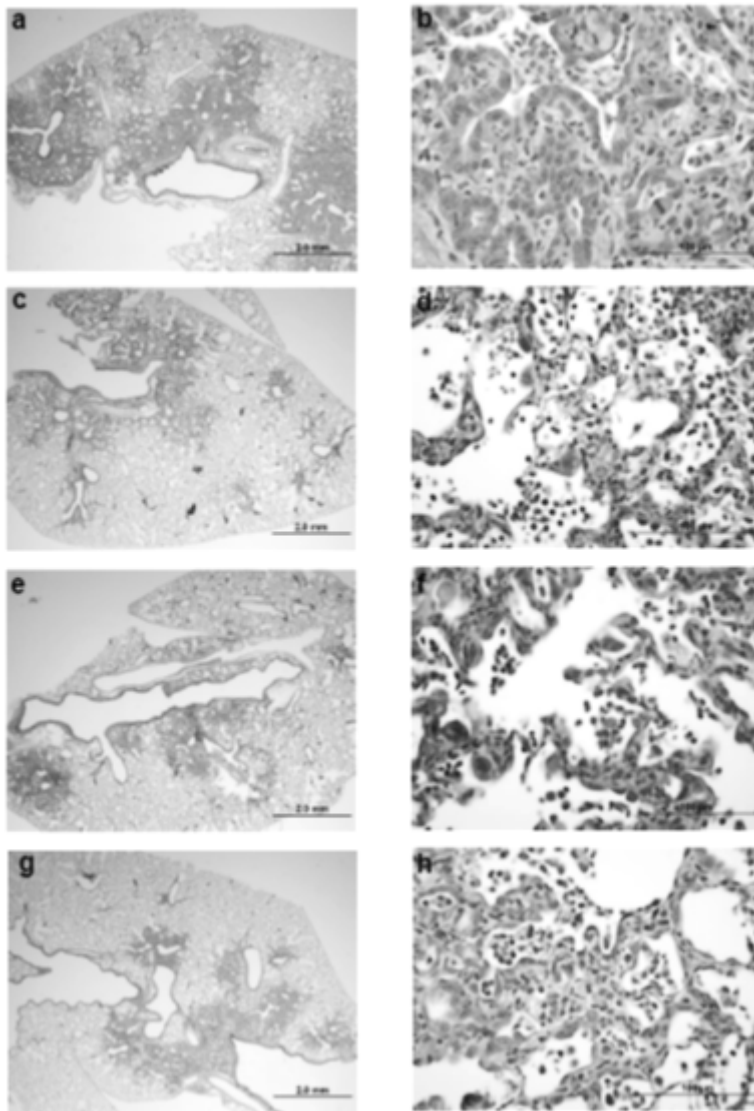

Fig .5-1

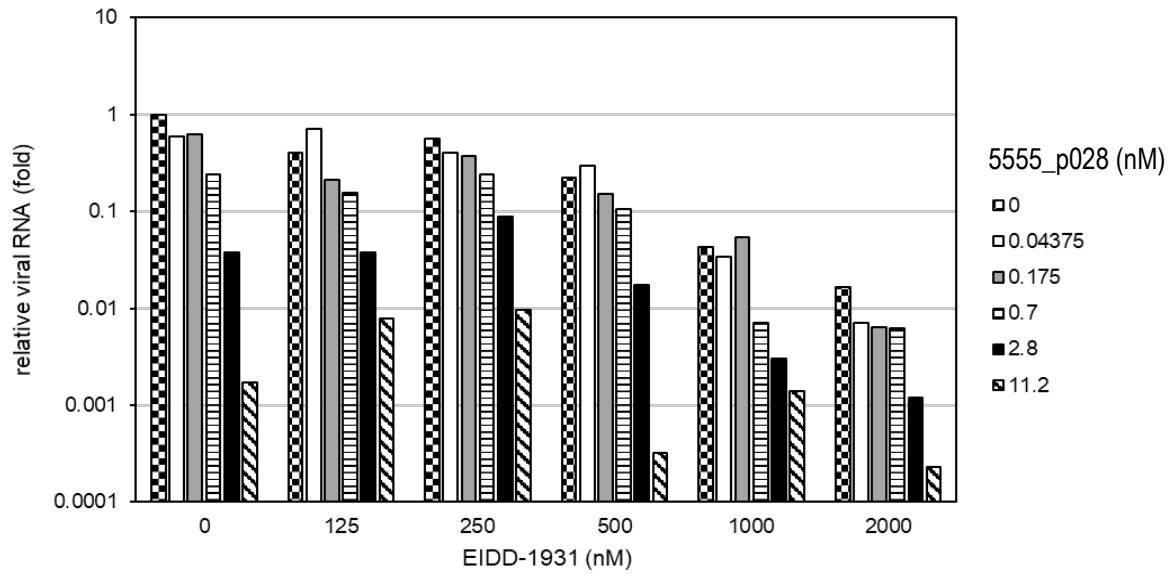

Fig. 5-2



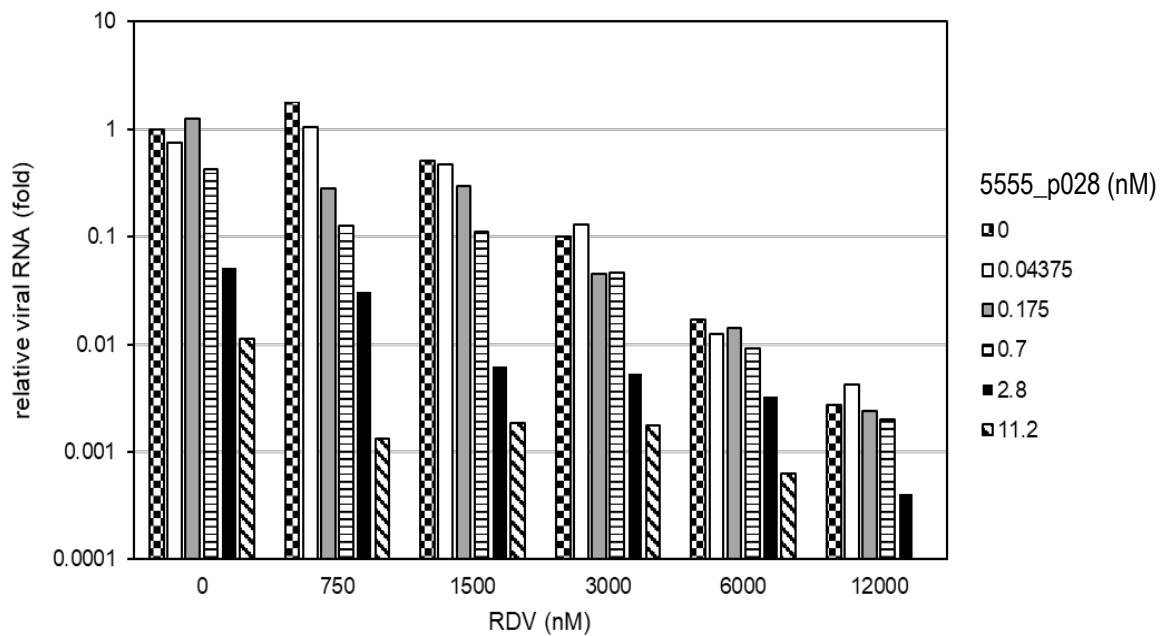

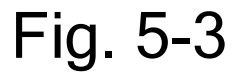

Fig. 5-5

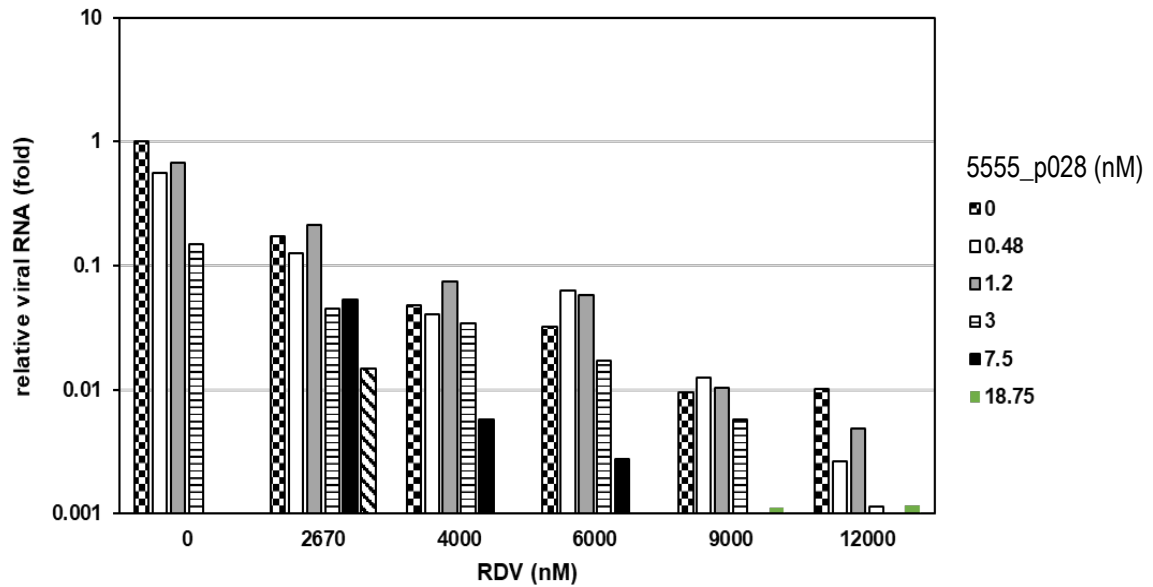

Fig. 5-6

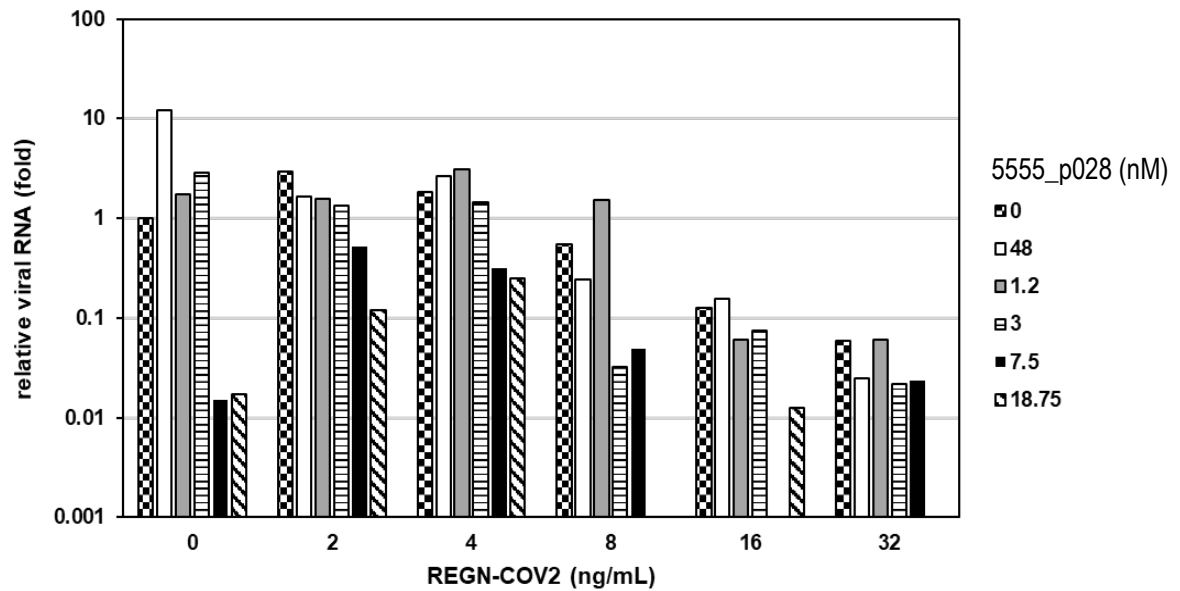

Fig. 5-7

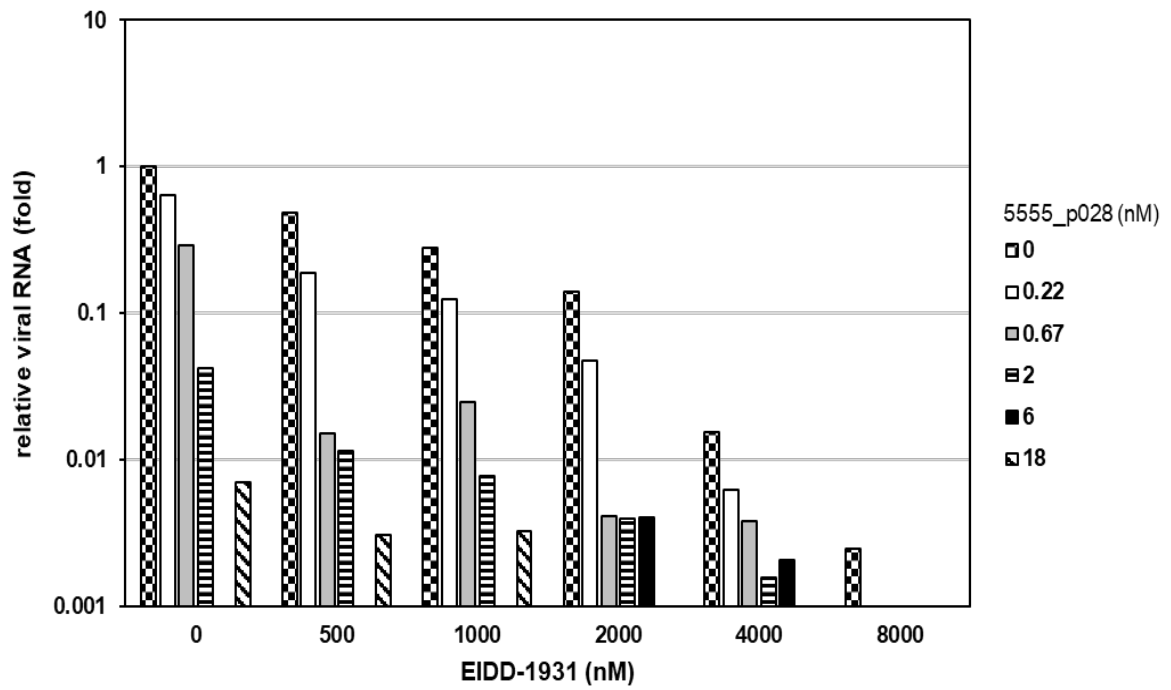

Fig. 5-8

