

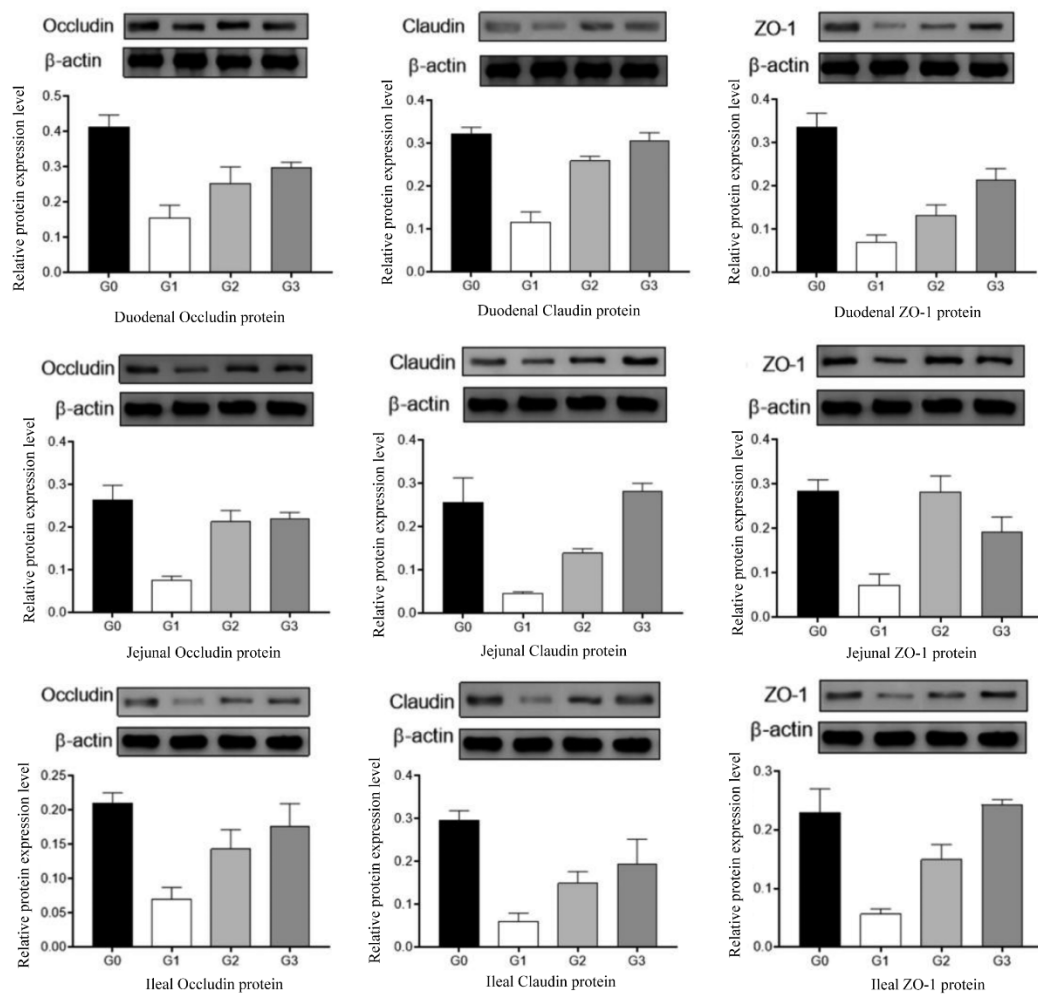


FIG. 1

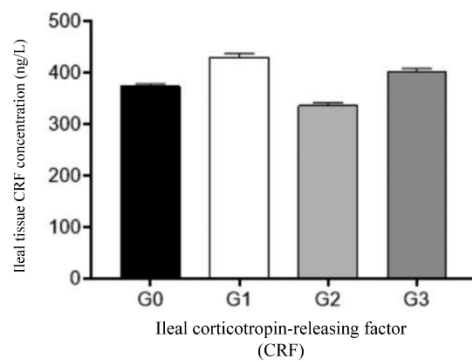

FIG. 2

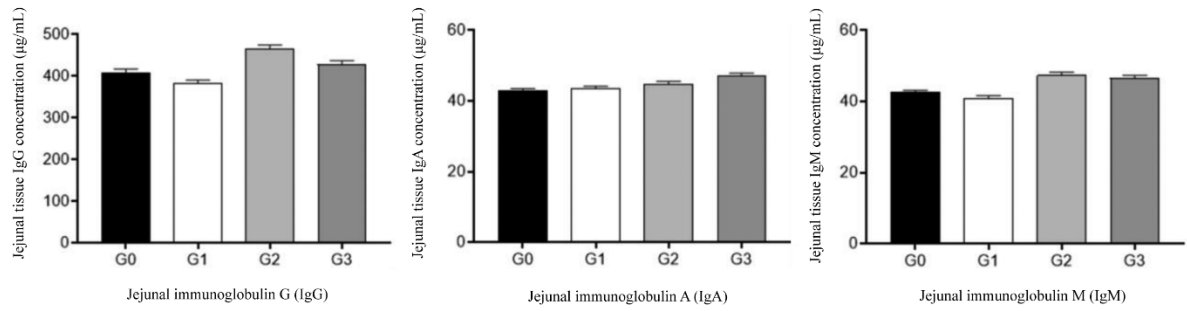

FIG. 3

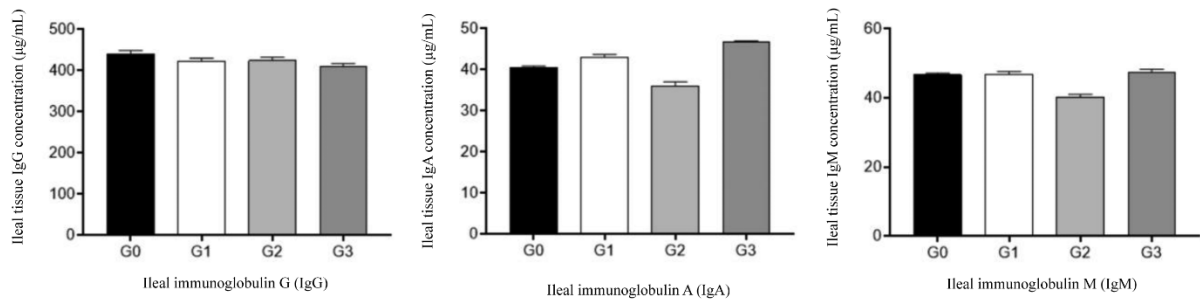

FIG. 4

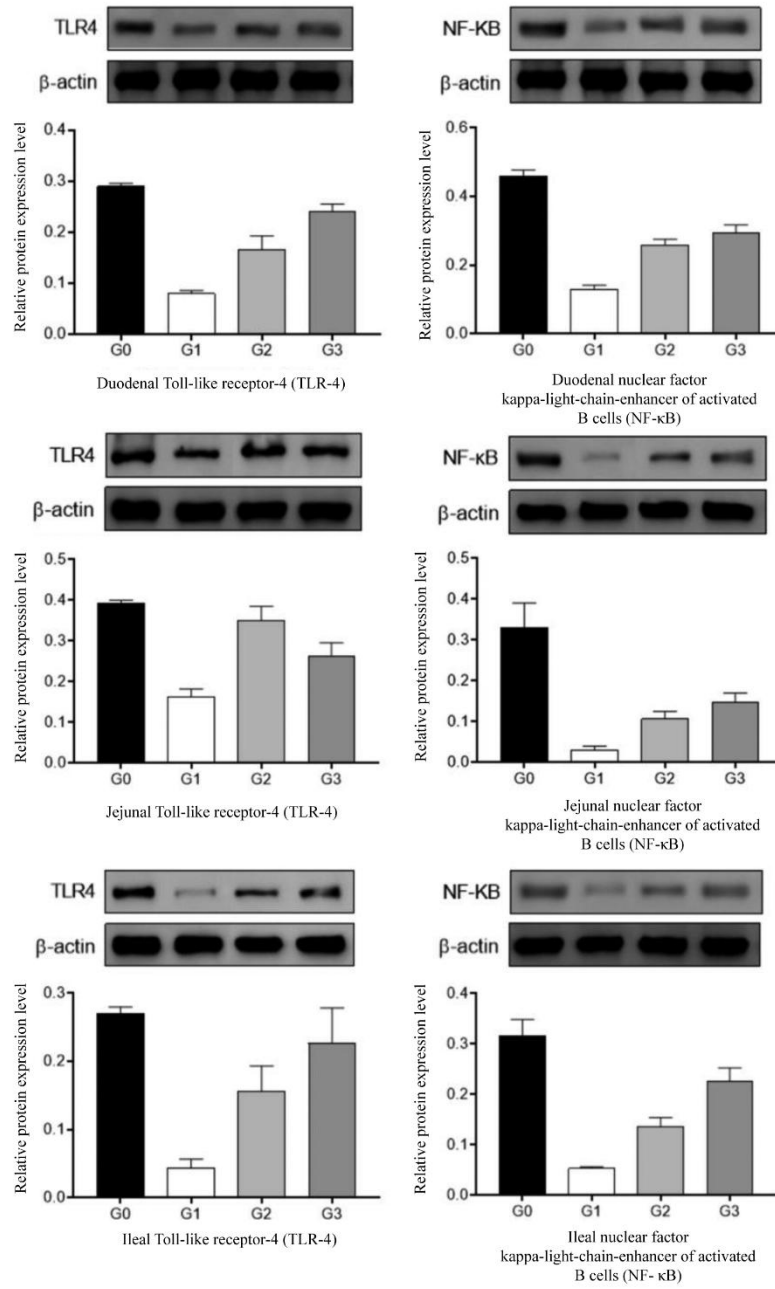

FIG. 5

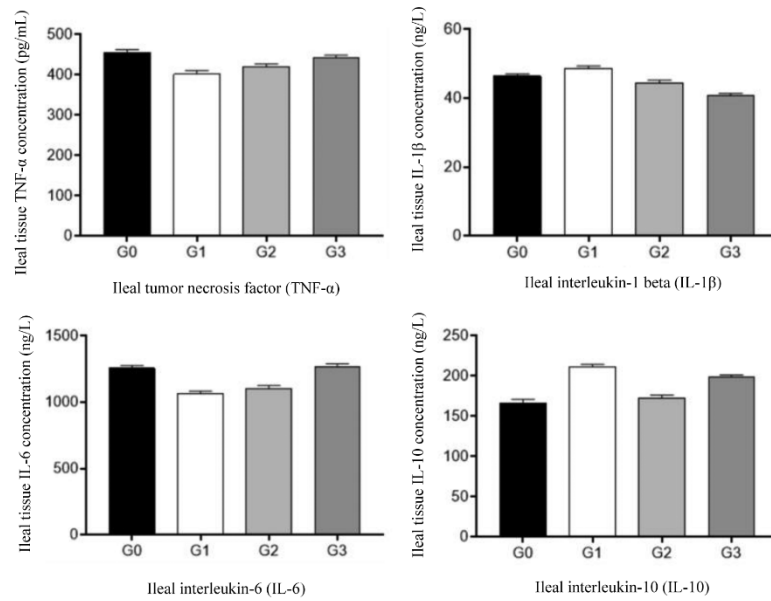

FIG. 6

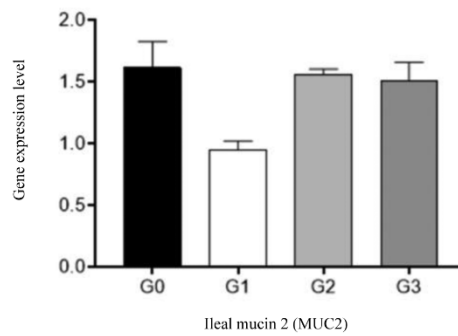

FIG. 7

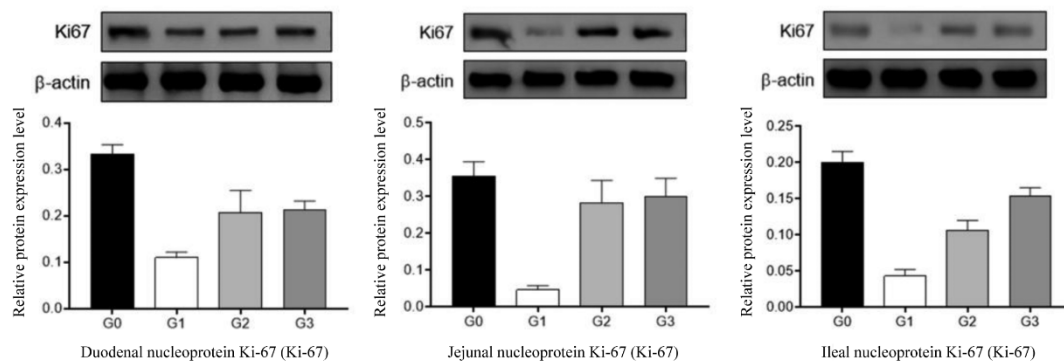

FIG. 8

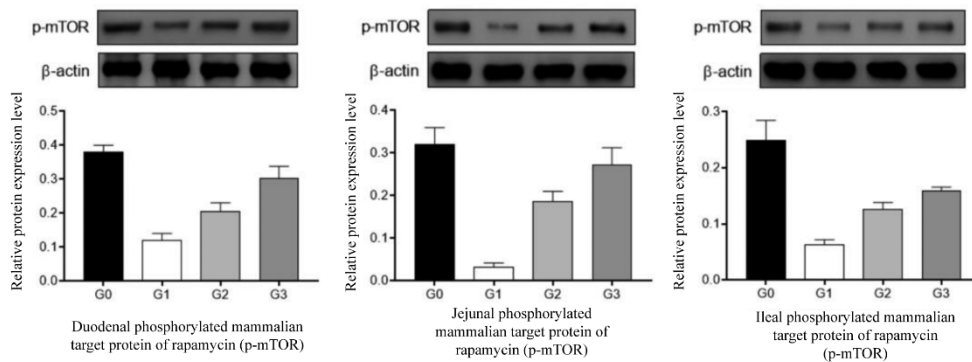

FIG. 9

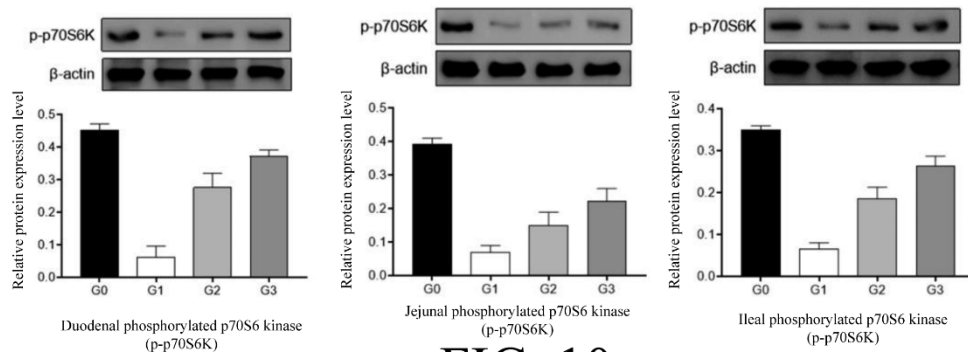

FIG. 10

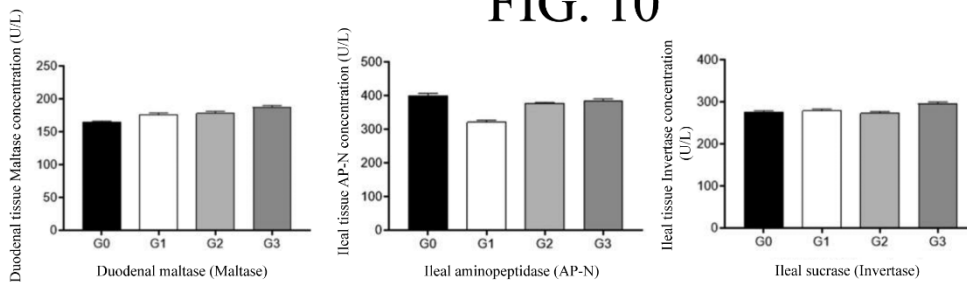

FIG. 11

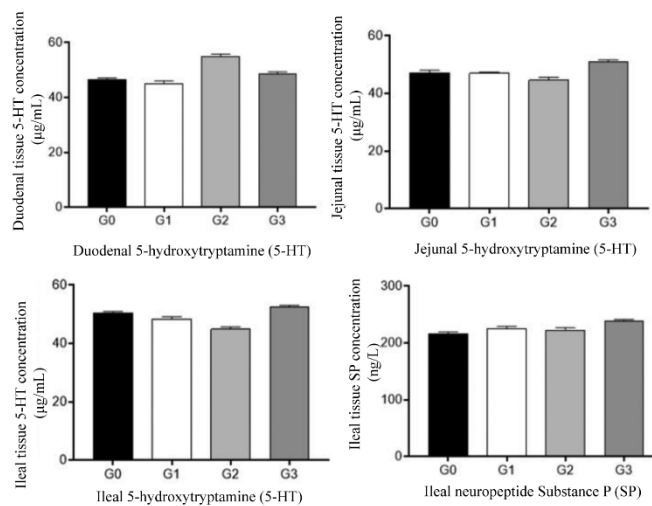

FIG. 12

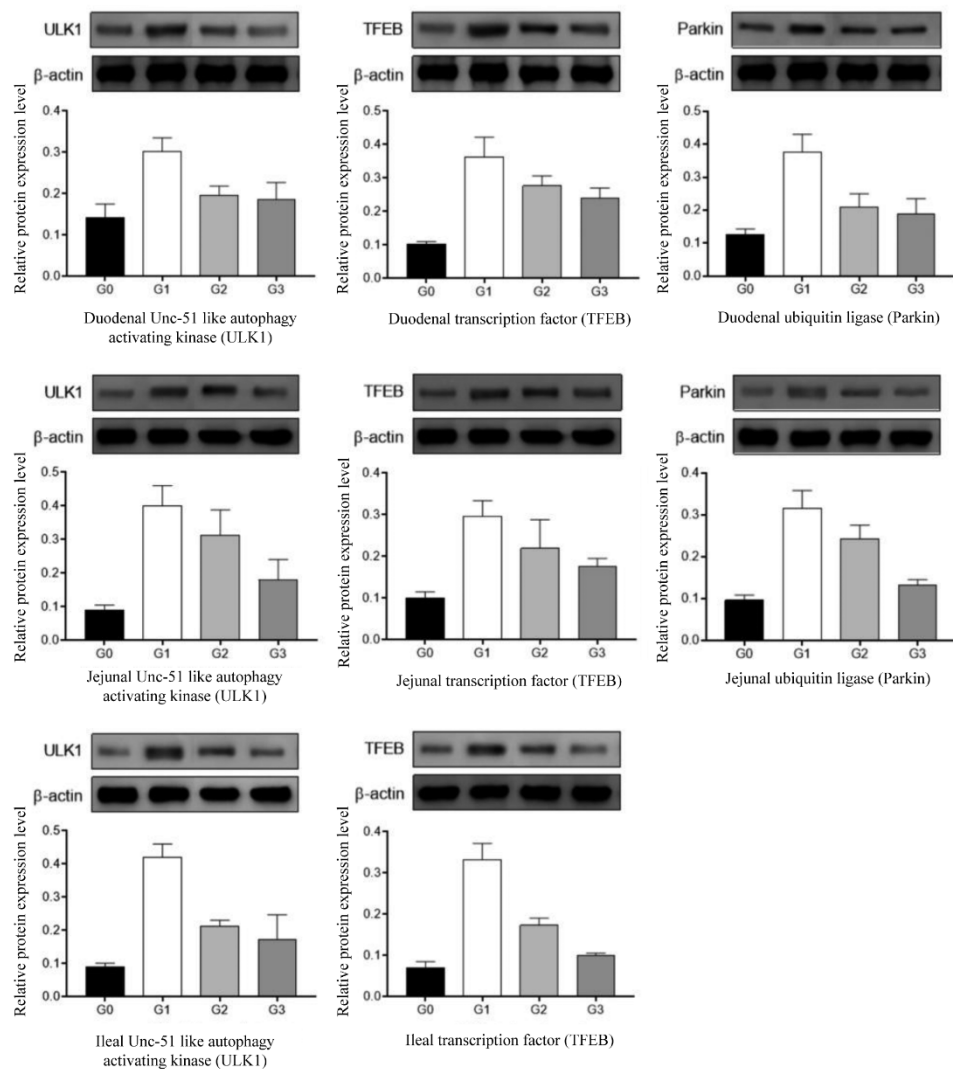

FIG. 13

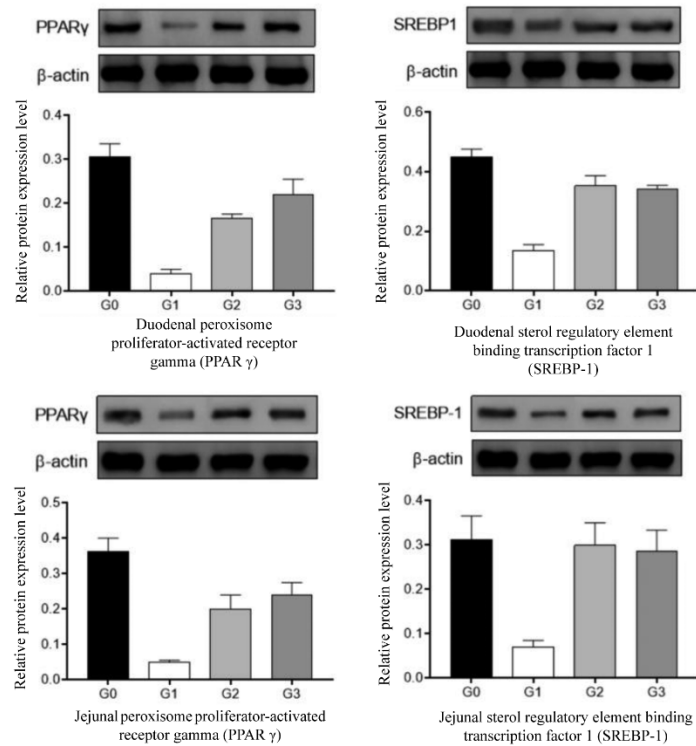

FIG. 14

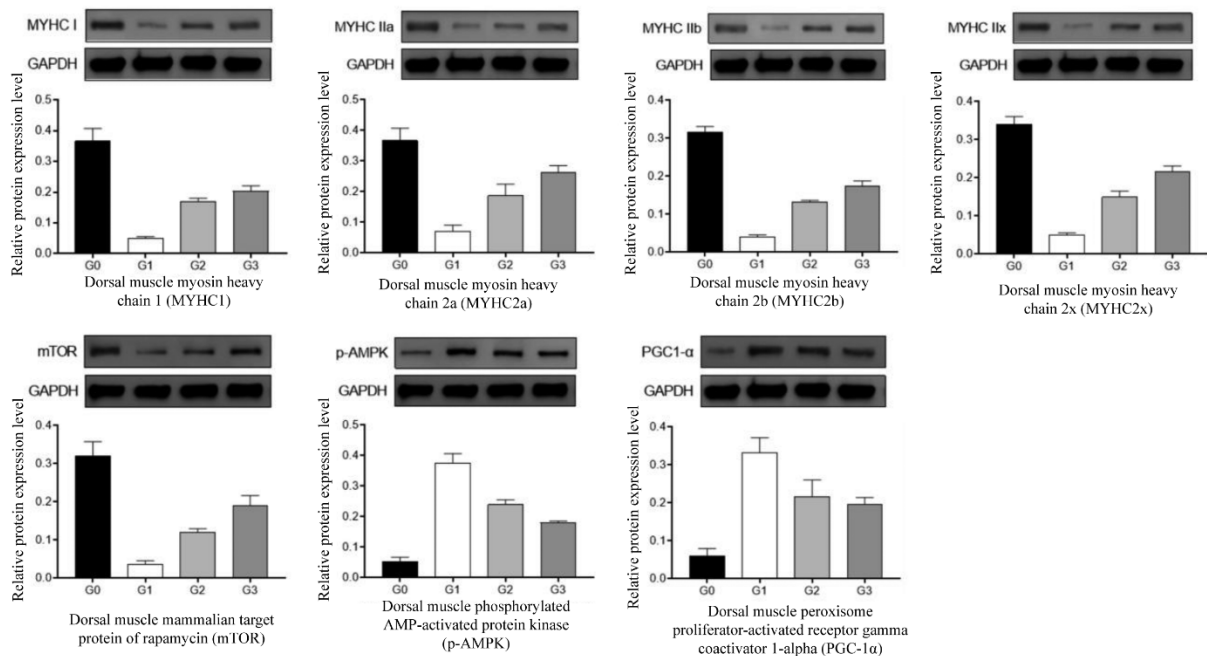

FIG. 15

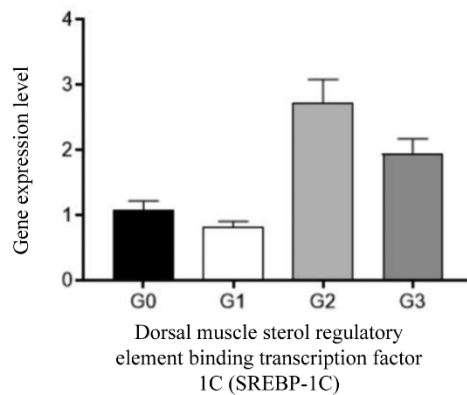

FIG. 16

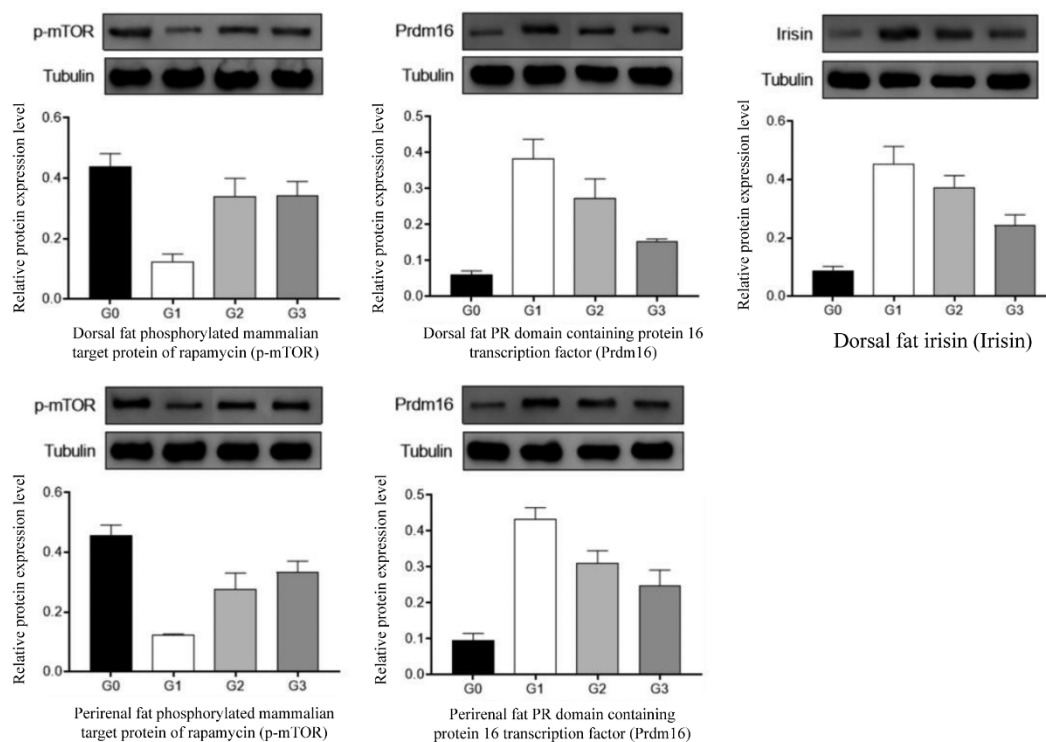

FIG. 17

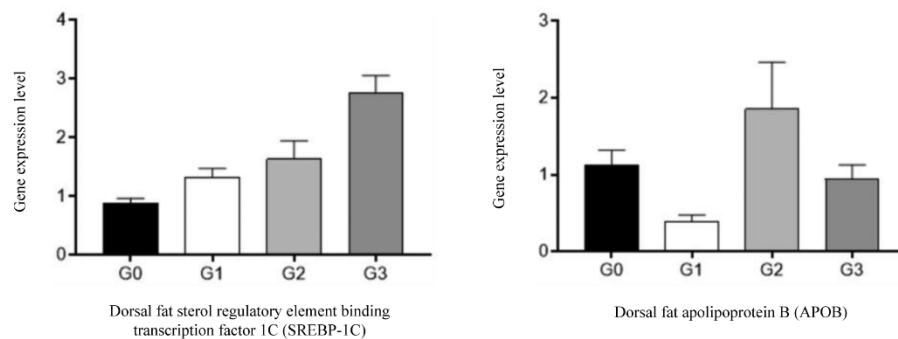

FIG. 18

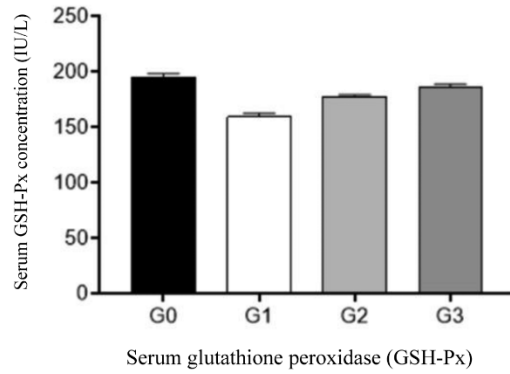

FIG. 19

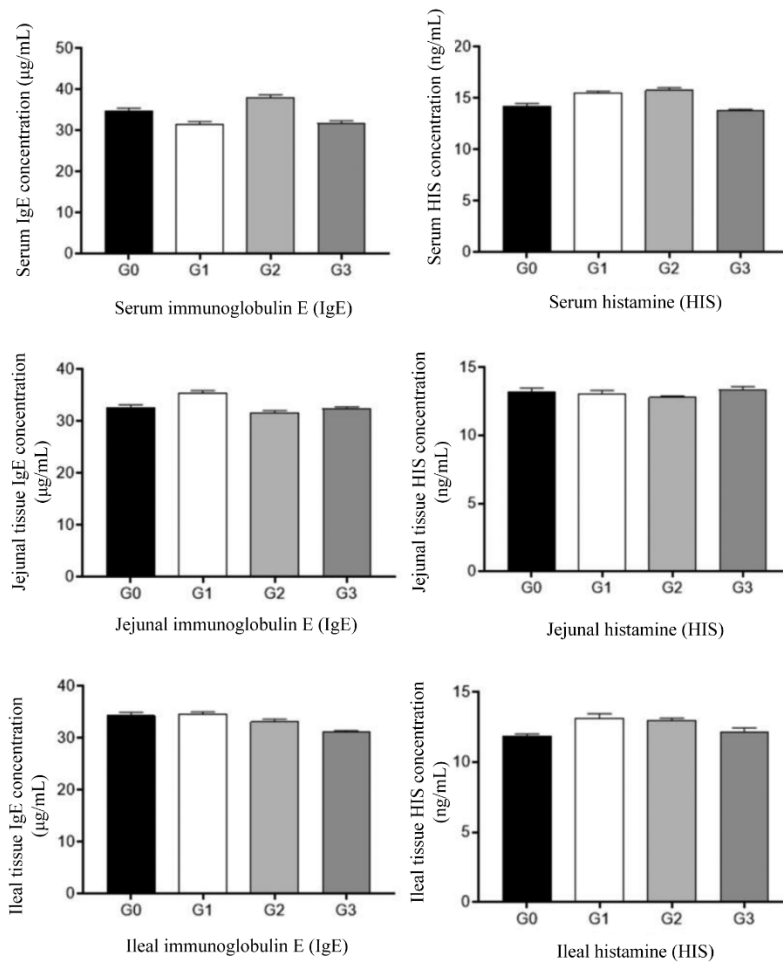

FIG. 20

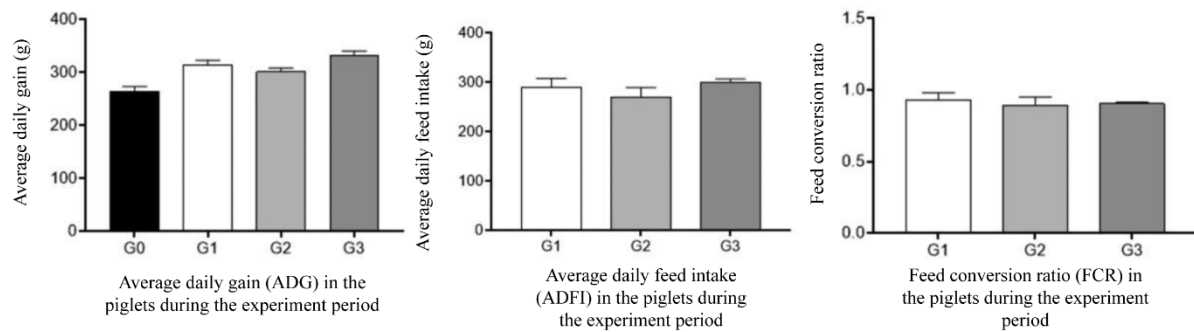

FIG. 21

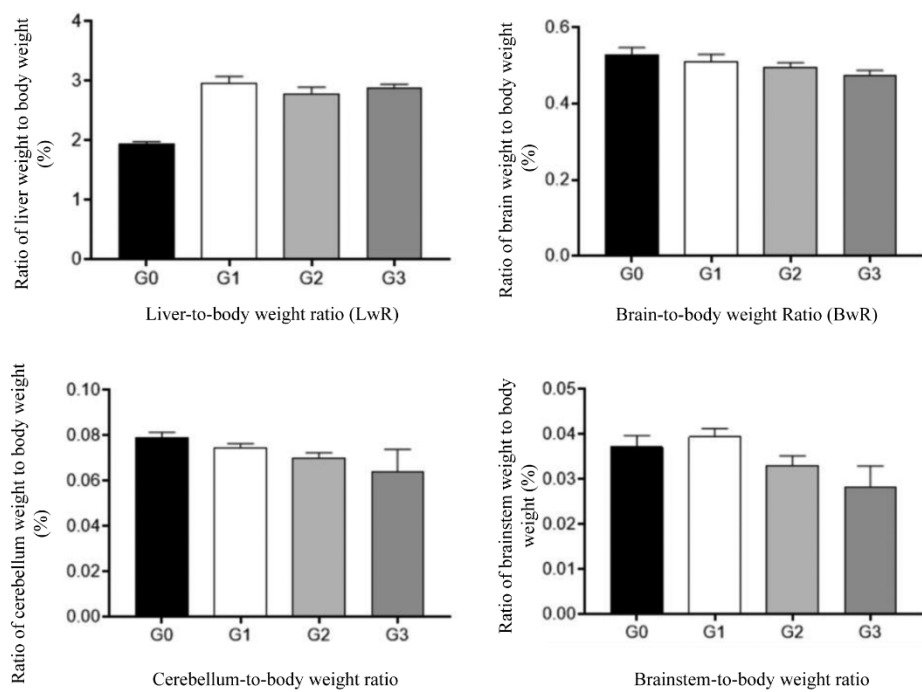

FIG. 22

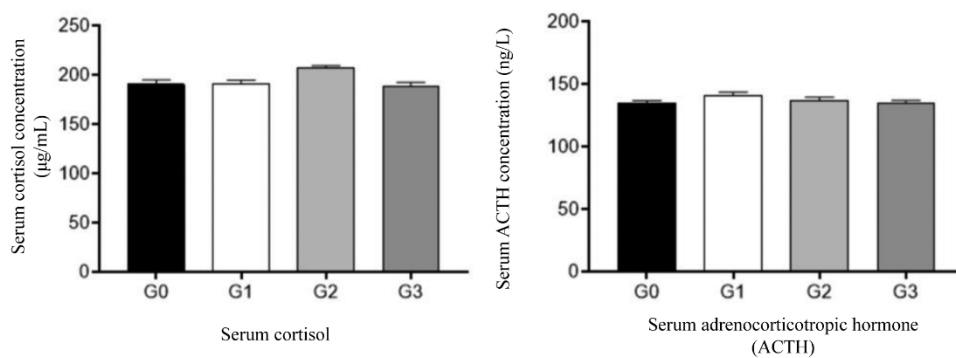

FIG. 23

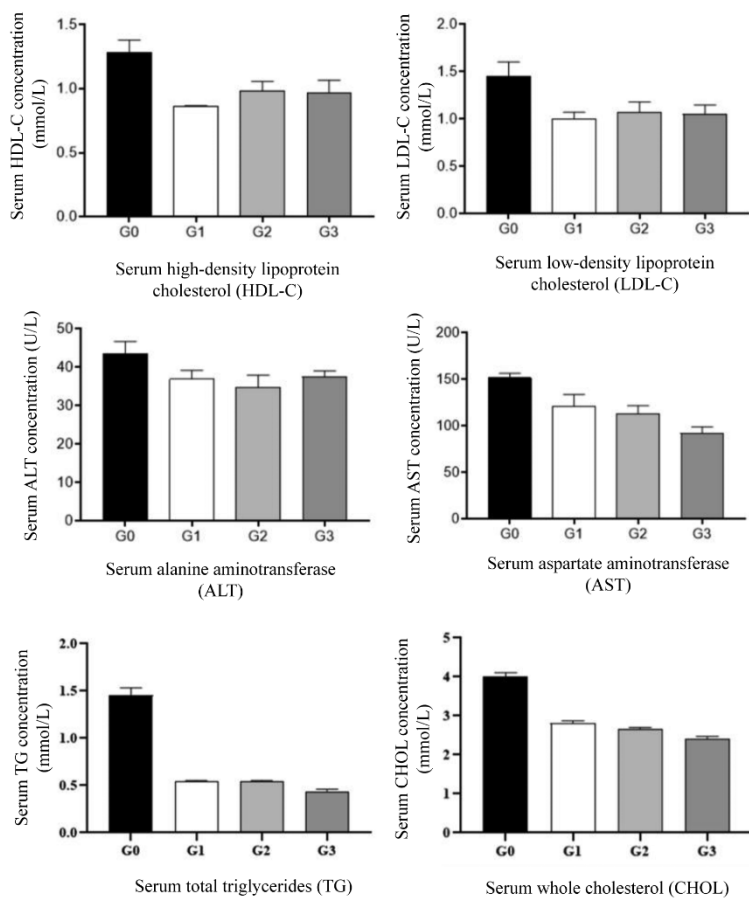

FIG. 24

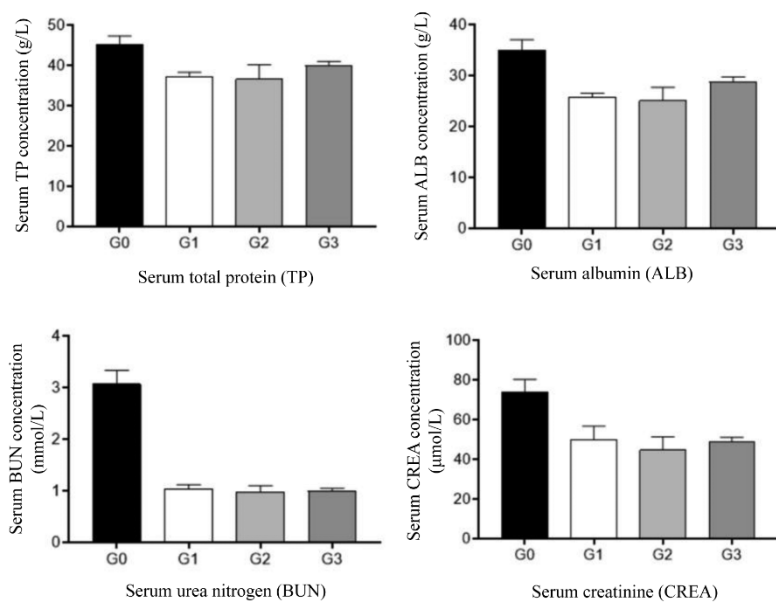

FIG. 25

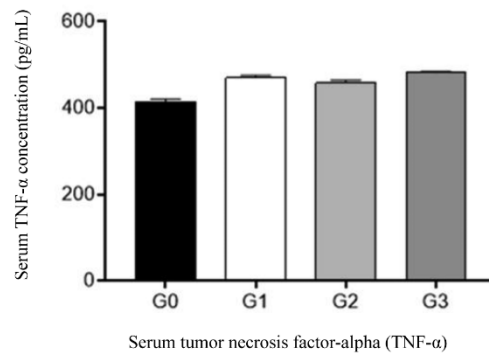

FIG. 26

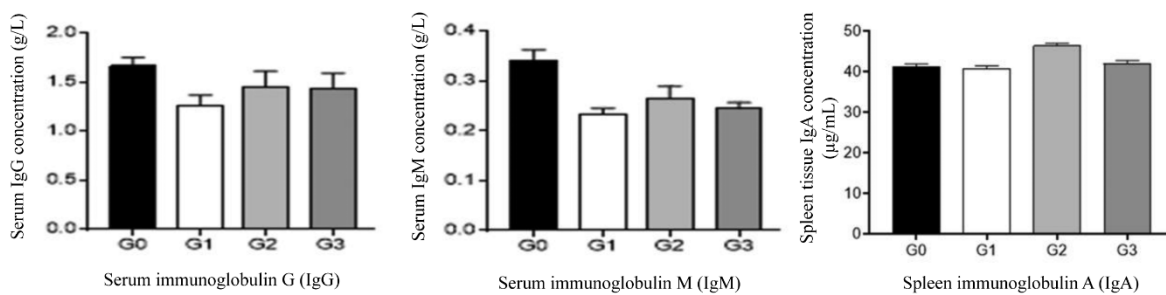

FIG. 27

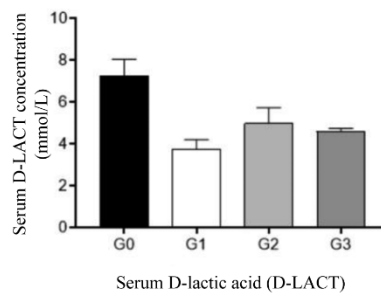

FIG. 28

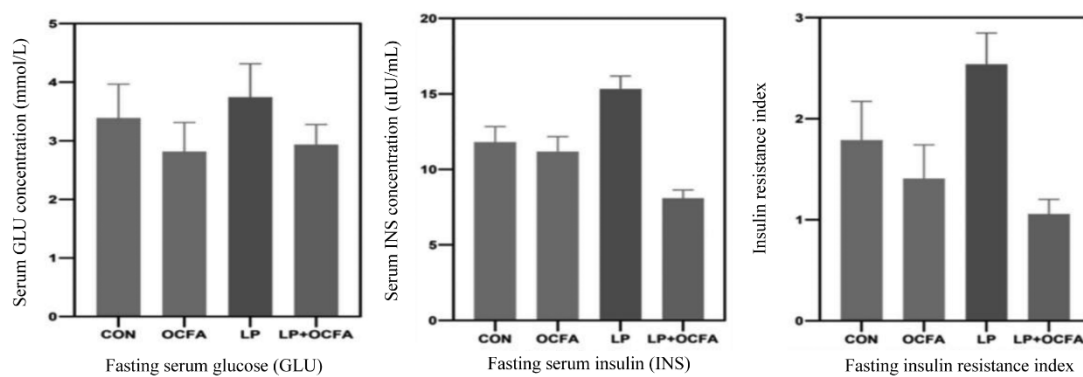

FIG. 29

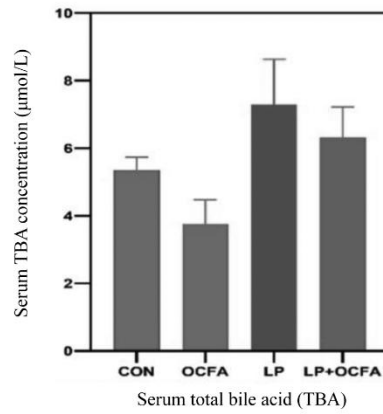

FIG. 30

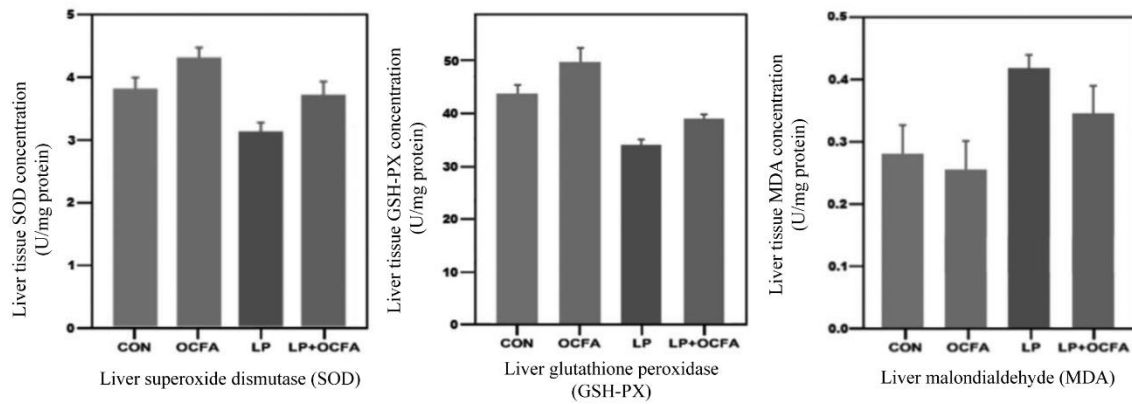

FIG. 31

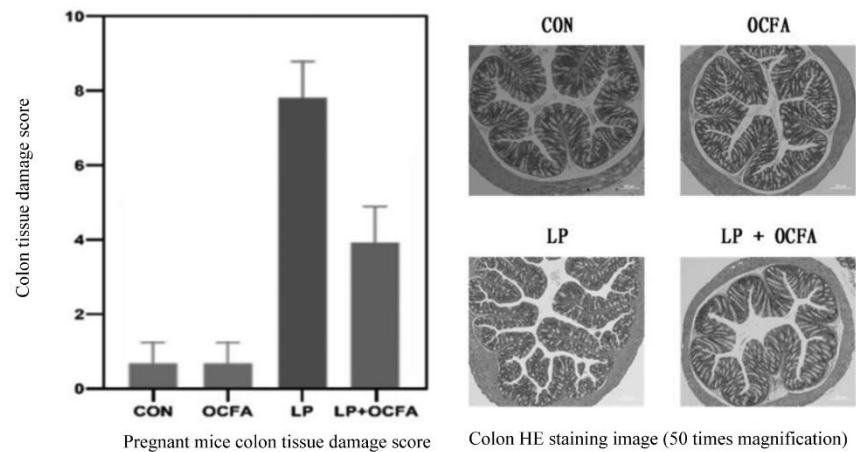

FIG. 32

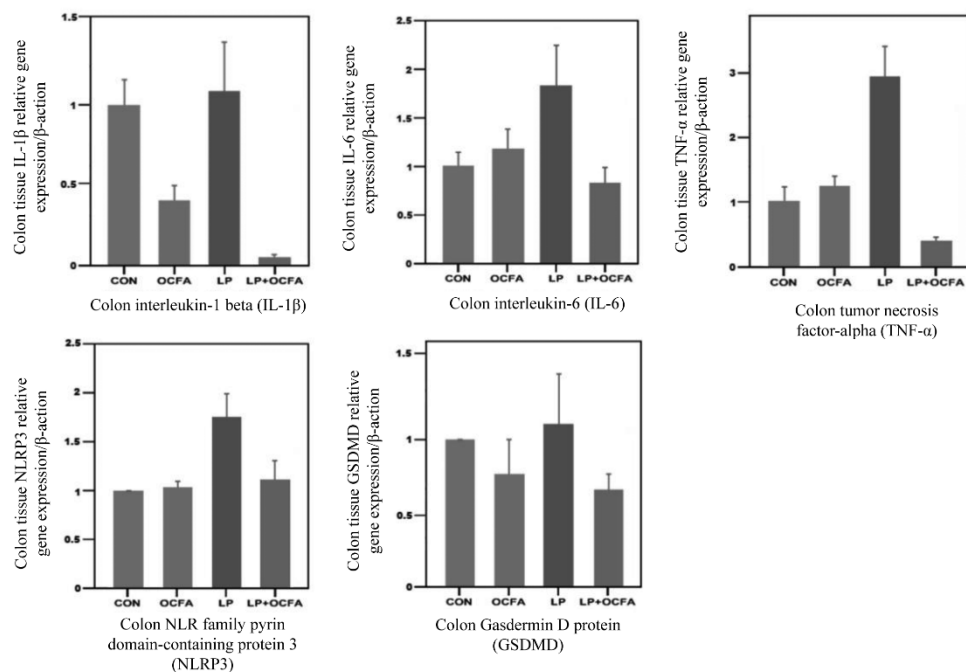

FIG. 33

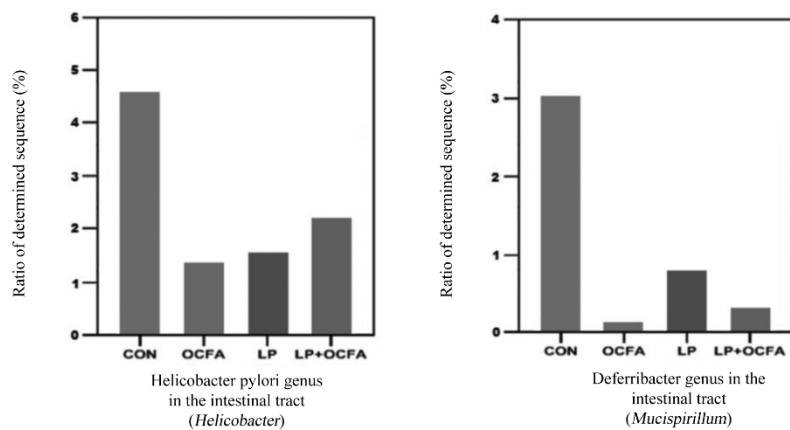

FIG. 34

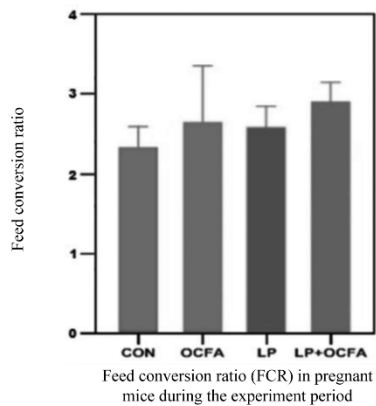

FIG. 35

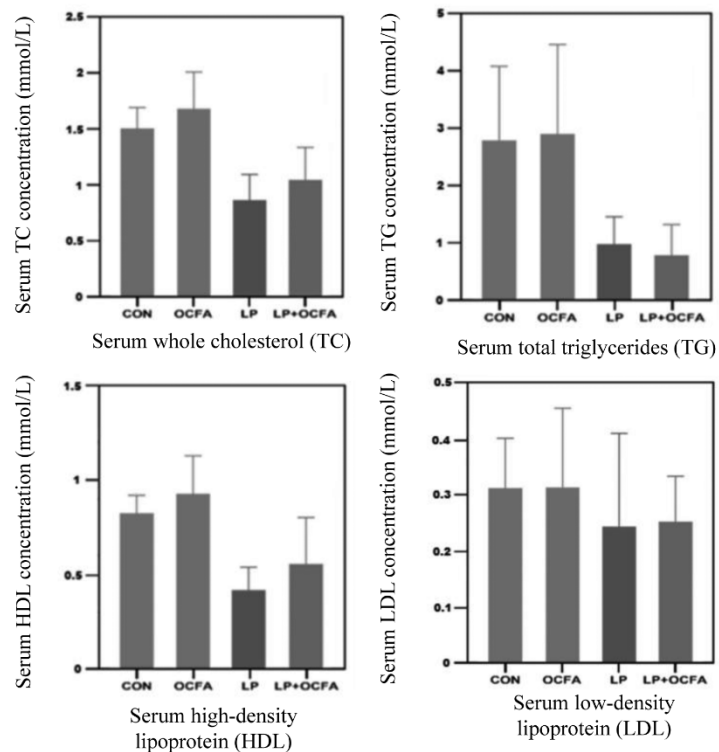

FIG. 36

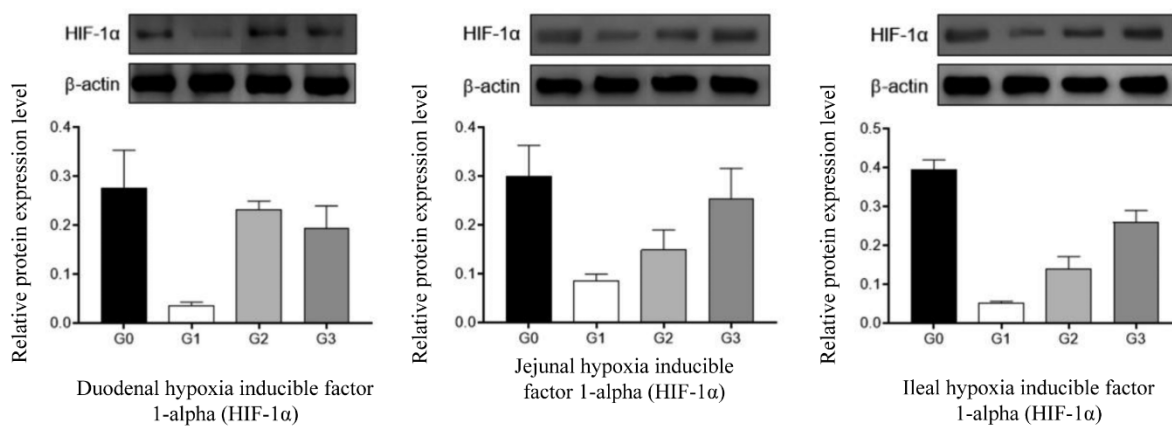

FIG. 37



Scanning electron micrograph of the duodenum

Scanning electron micrograph of the jejunum

Scanning electron micrograph of the ileum

FIG. 38



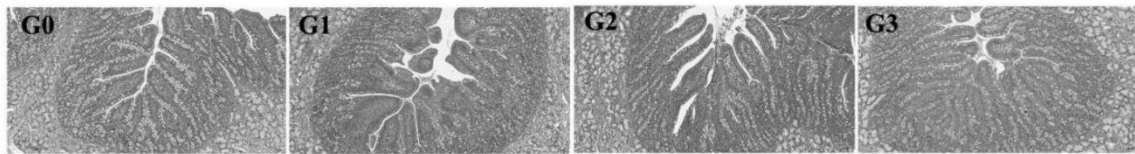

HE staining image of the duodenum



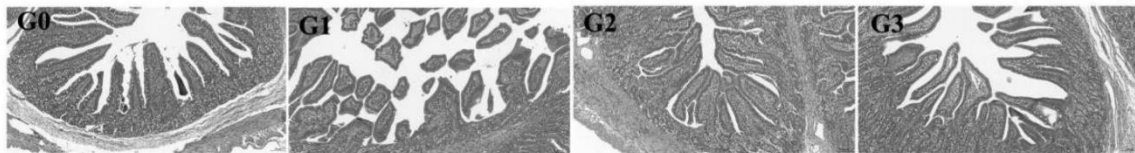

HE staining image of the jejunum



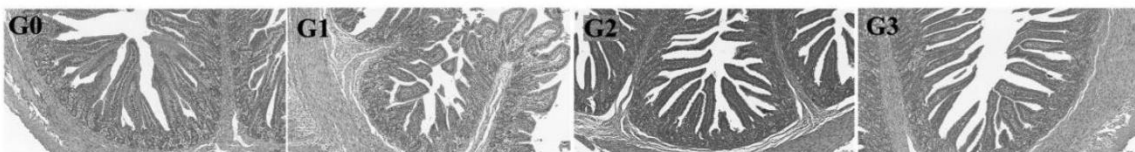

HE staining image of the ileum

FIG. 39

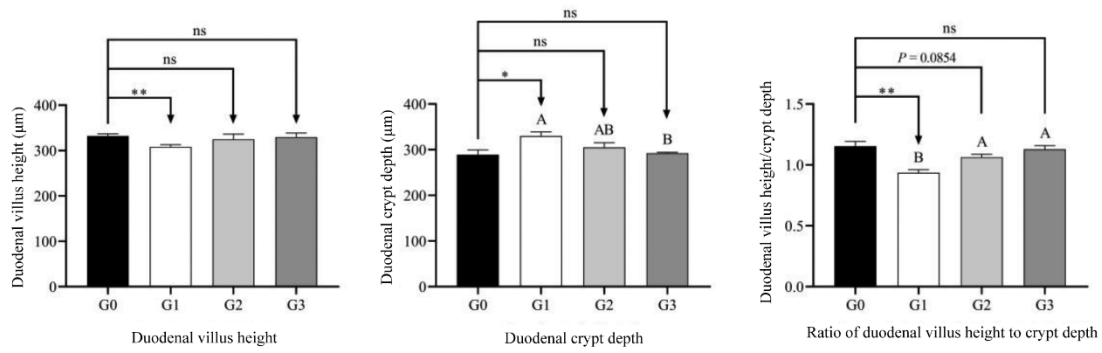

FIG. 40

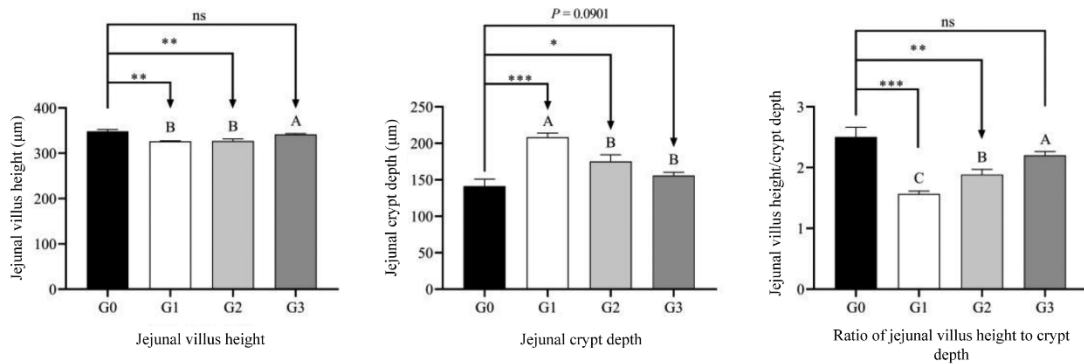

FIG. 41

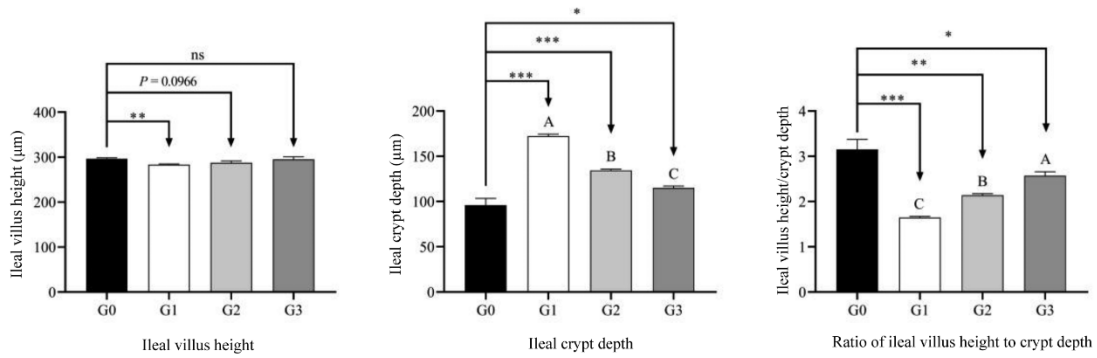

FIG. 42