

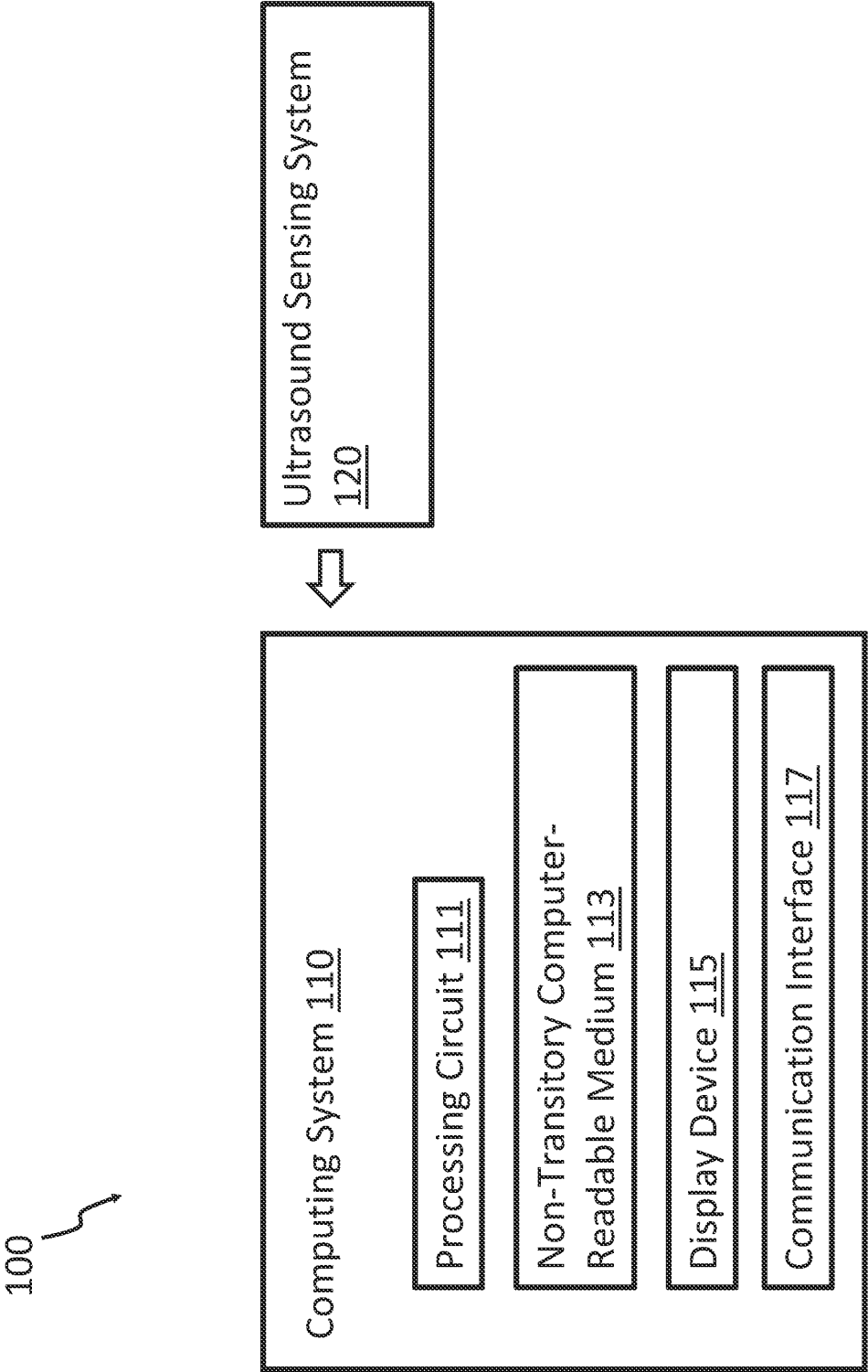


FIG. 1

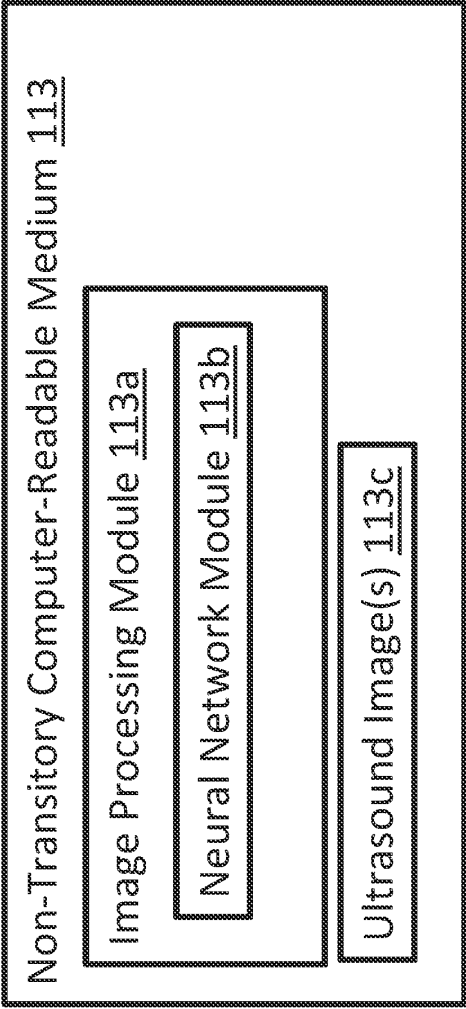

FIG. 2

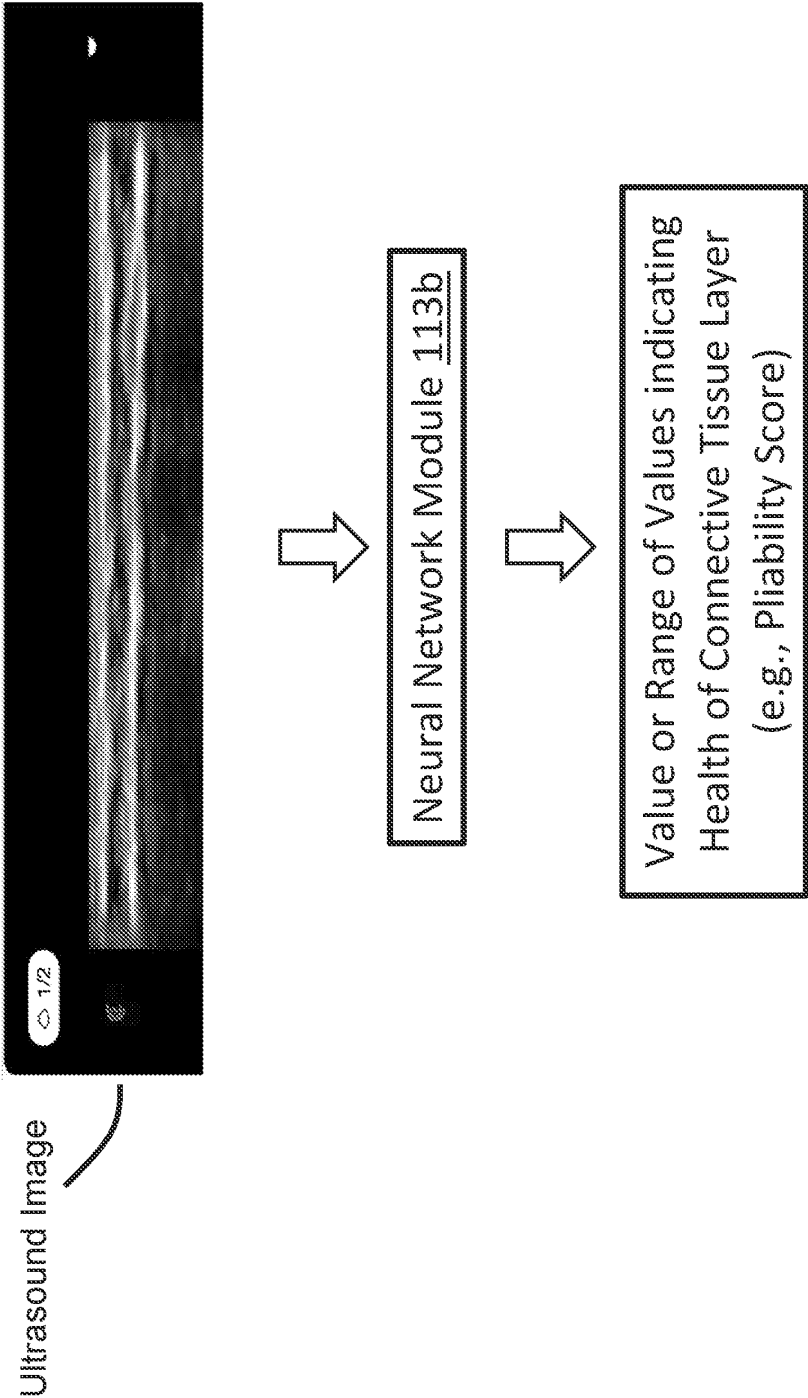

FIG. 3A

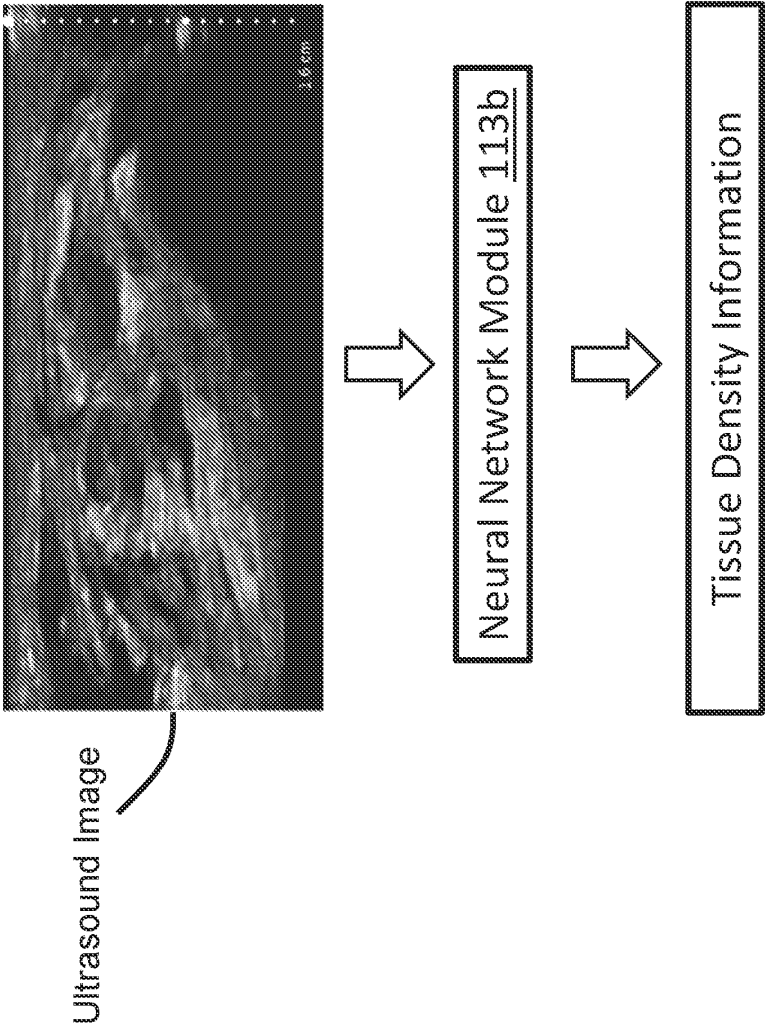

FIG. 3B

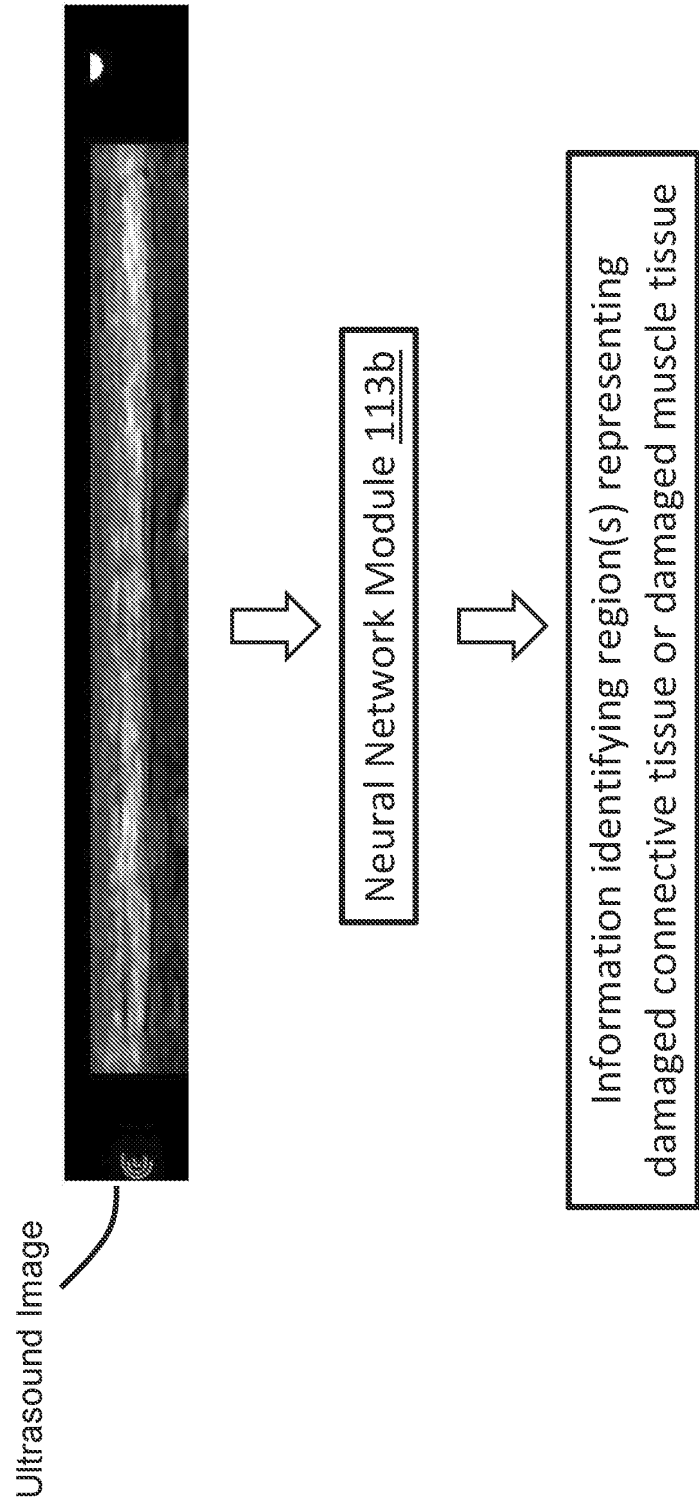

FIG. 3C

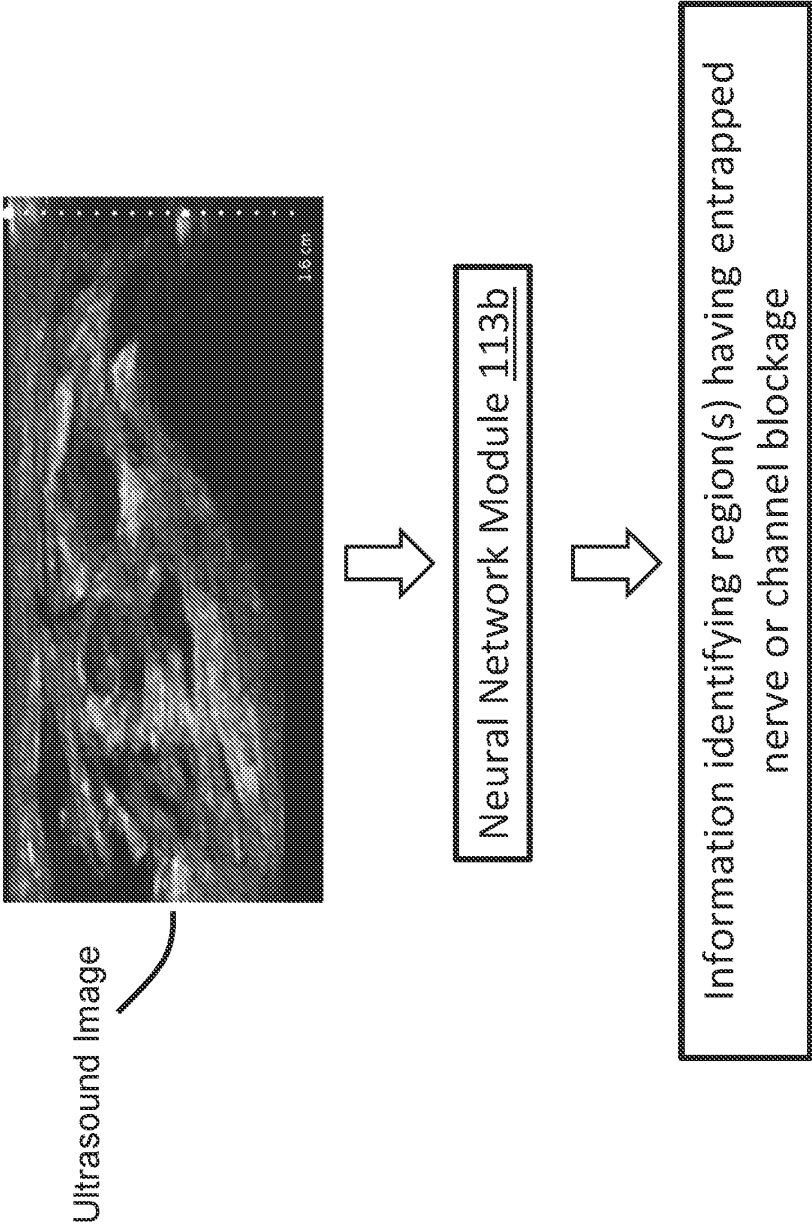

FIG. 3D

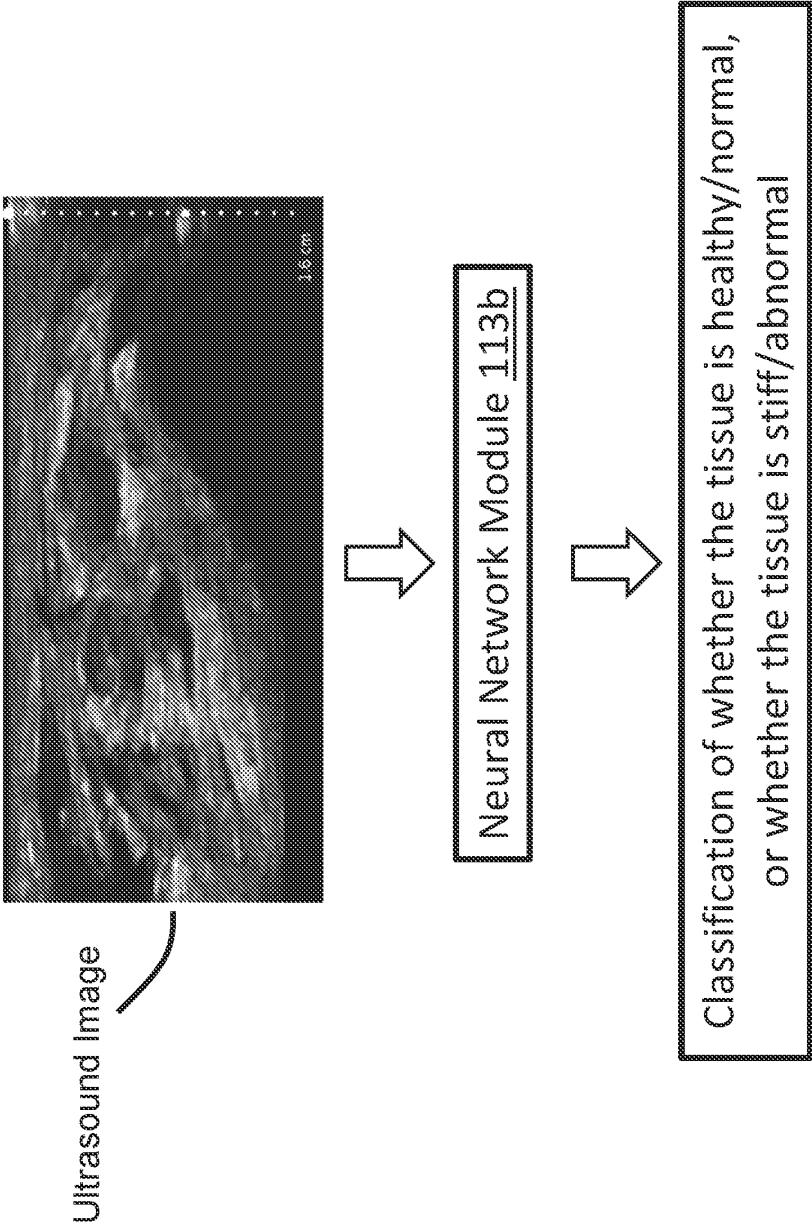

FIG. 3E

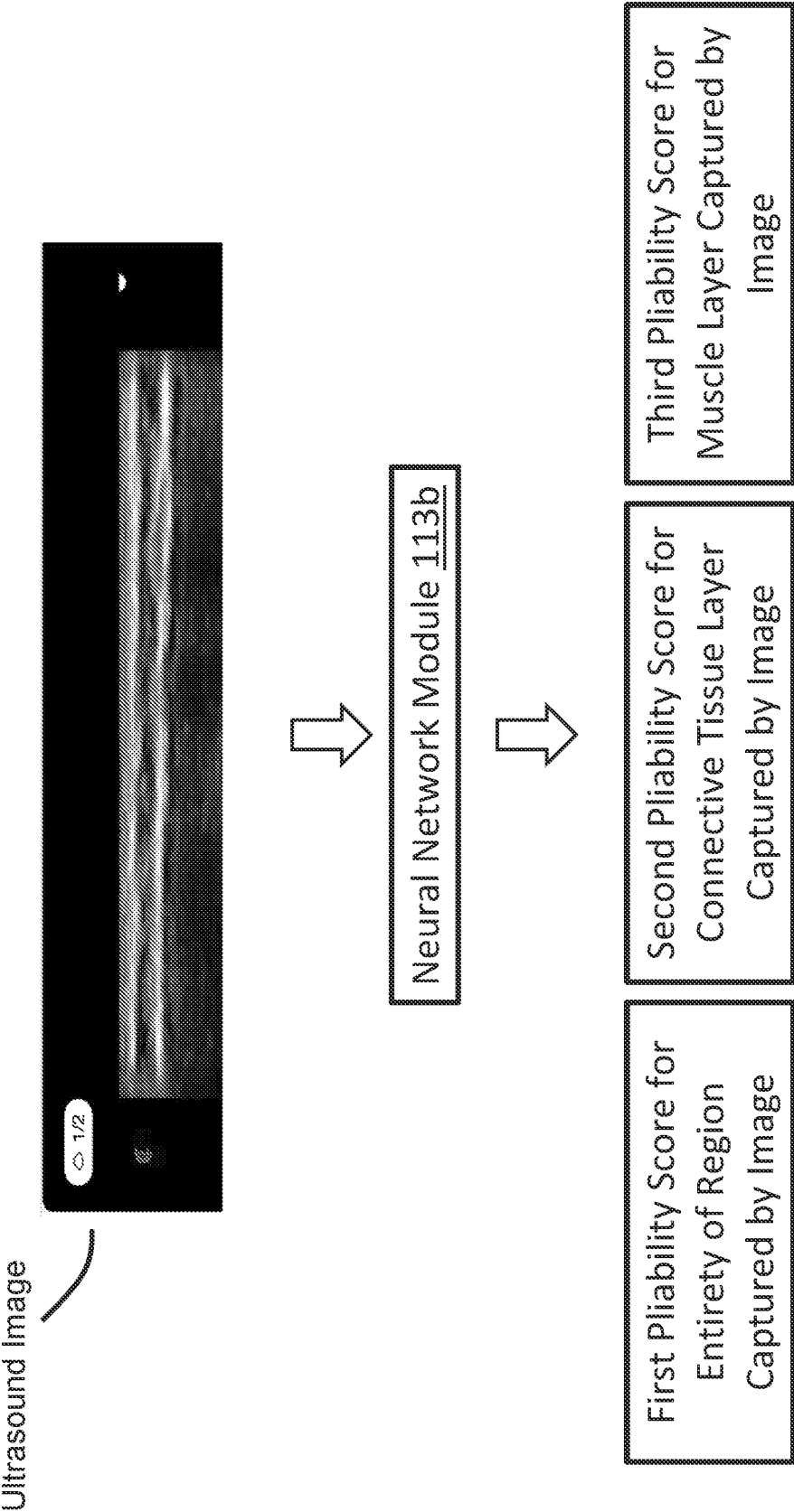

FIG. 3F

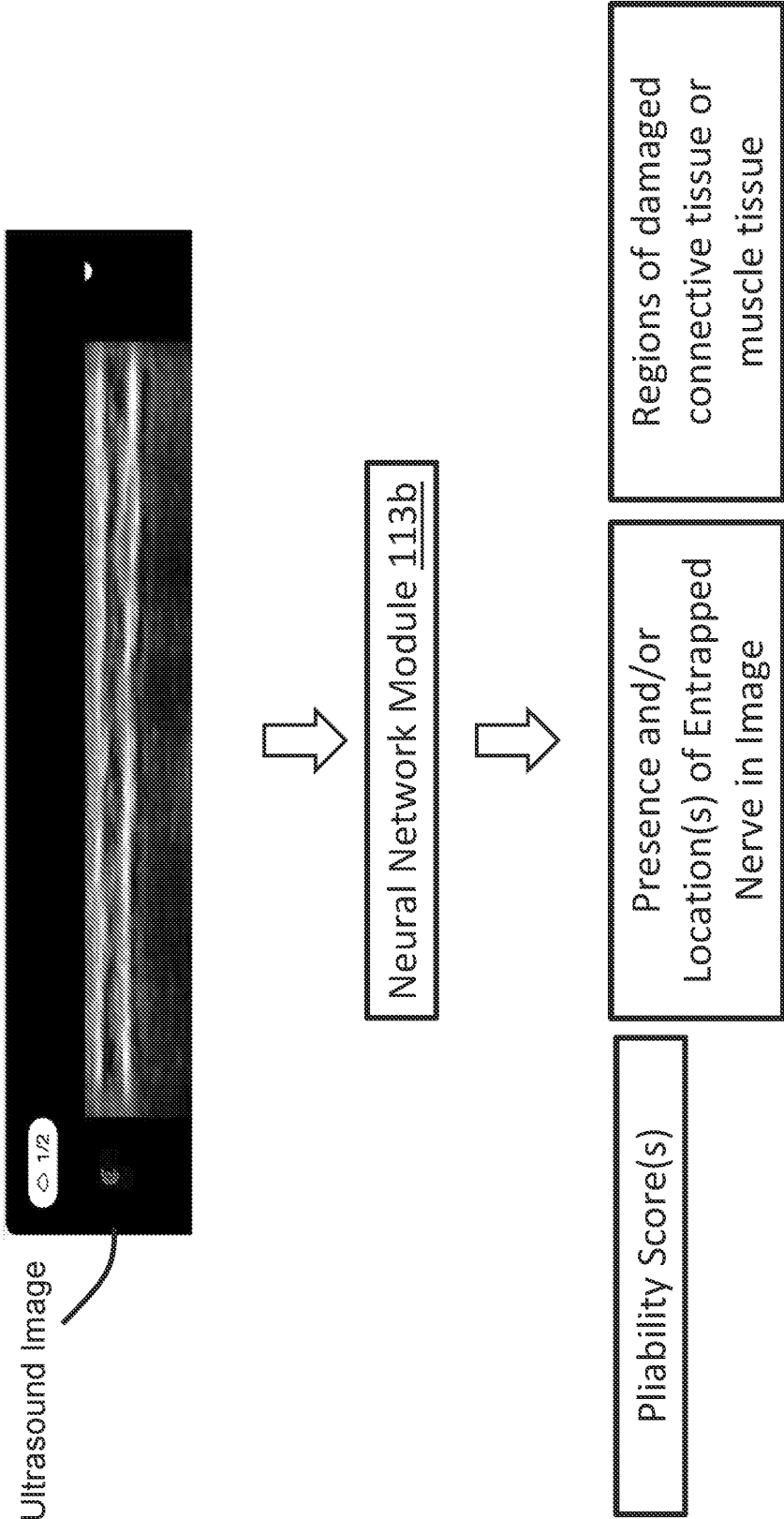

FIG. 3G

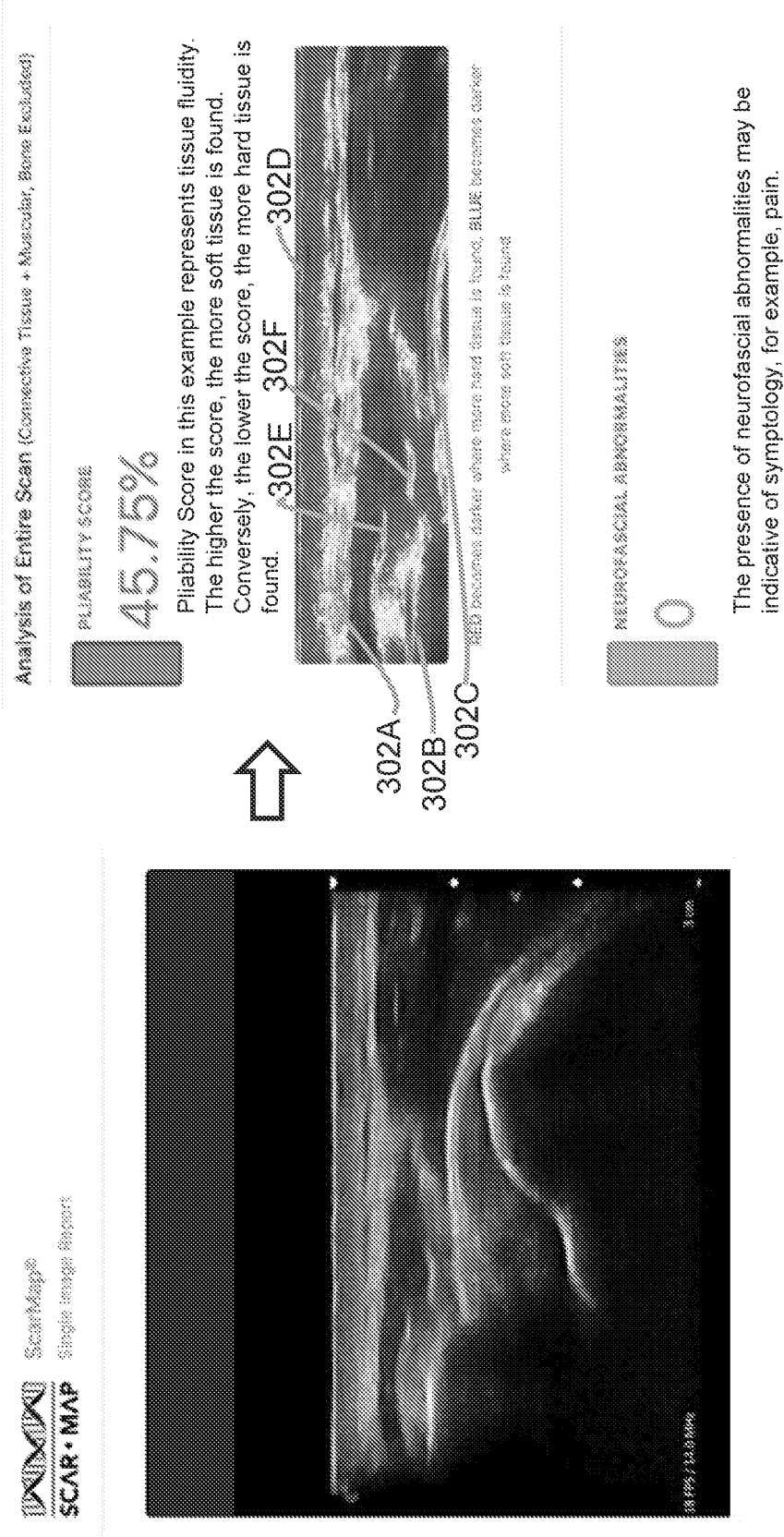

FIG. 3H



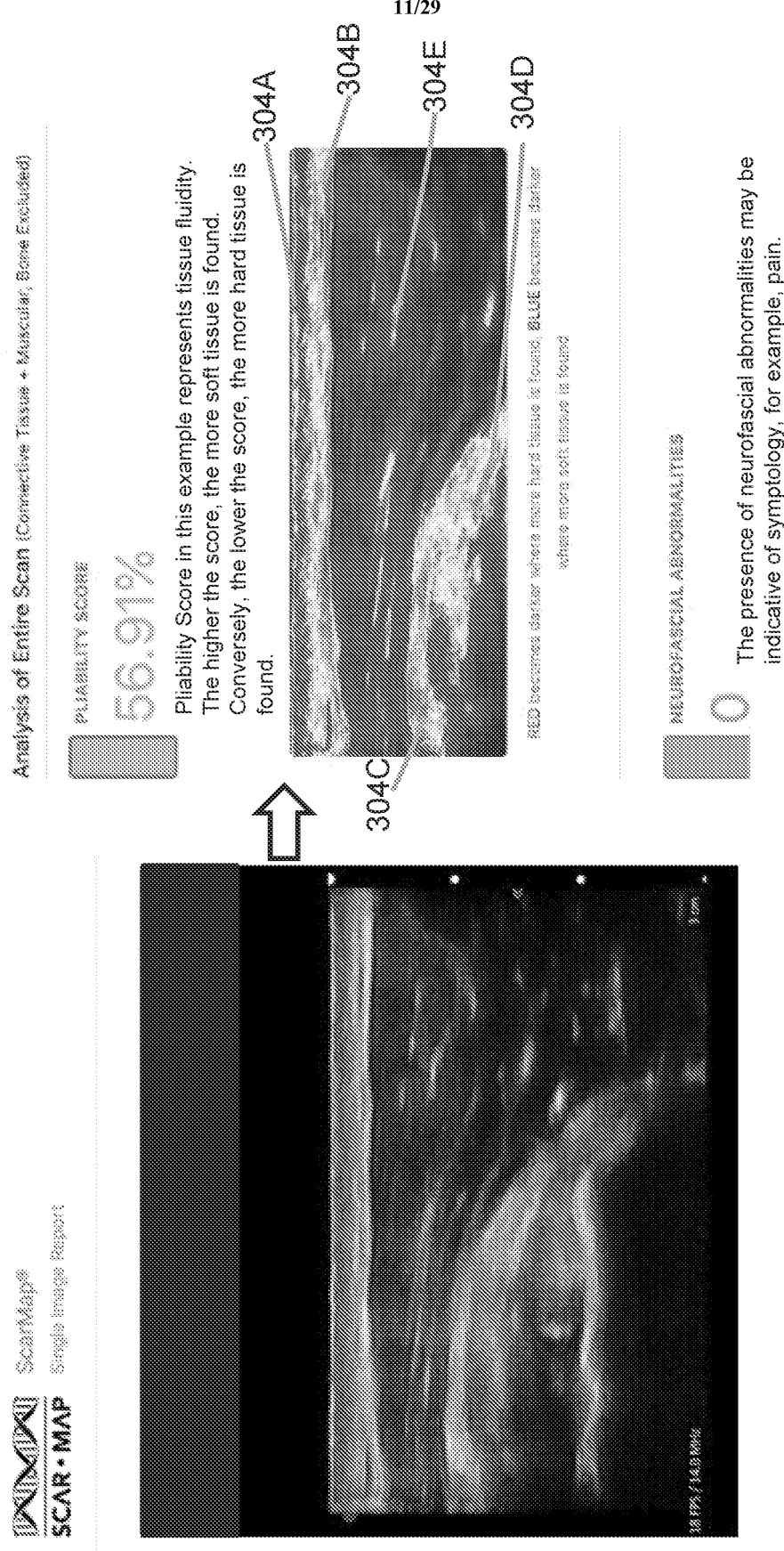

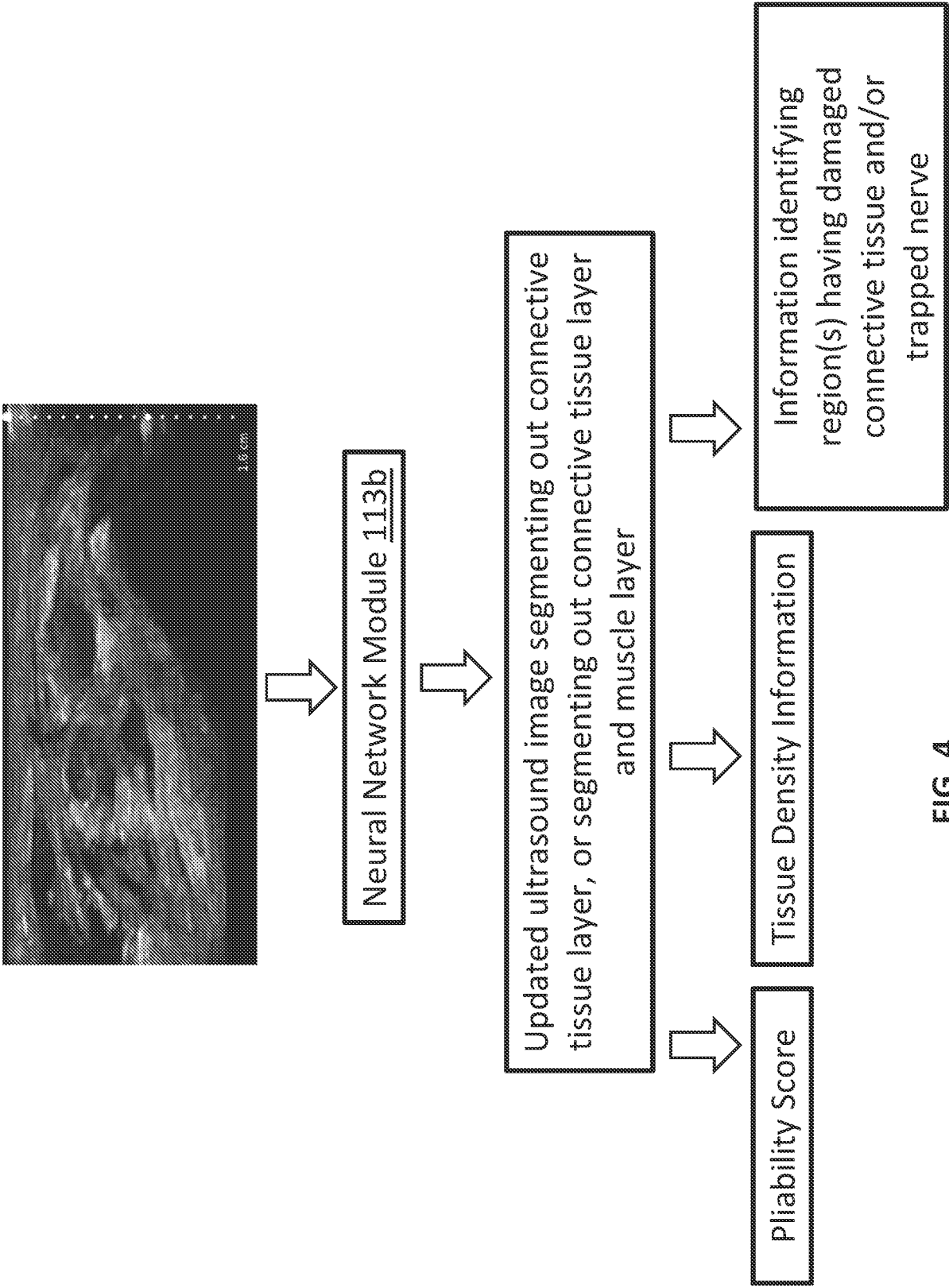

FIG. 4

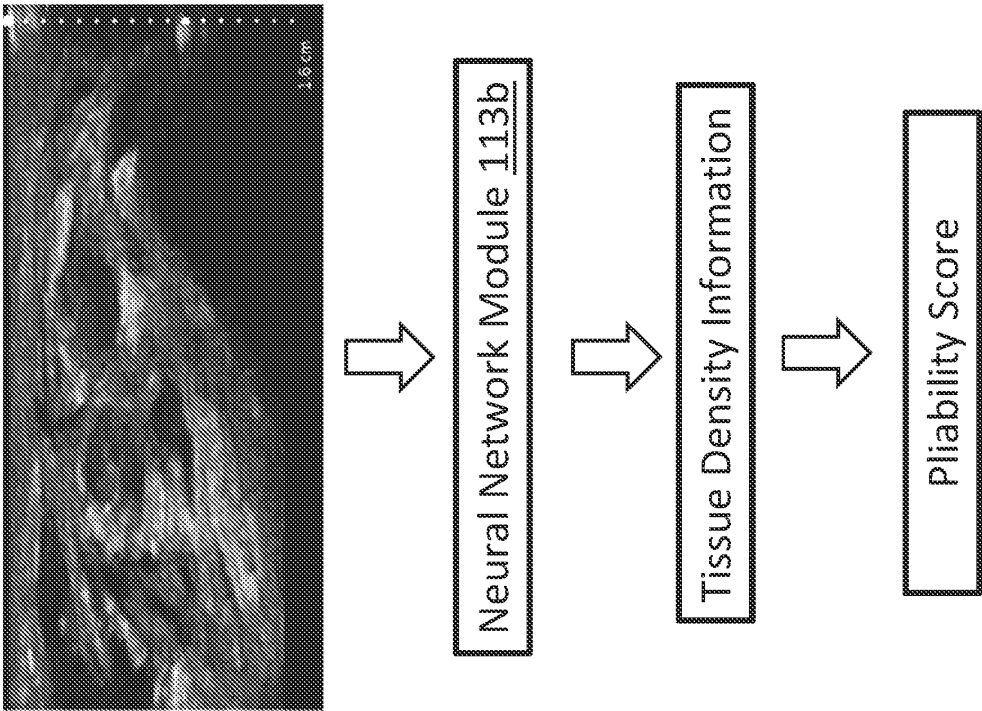

FIG. 5A

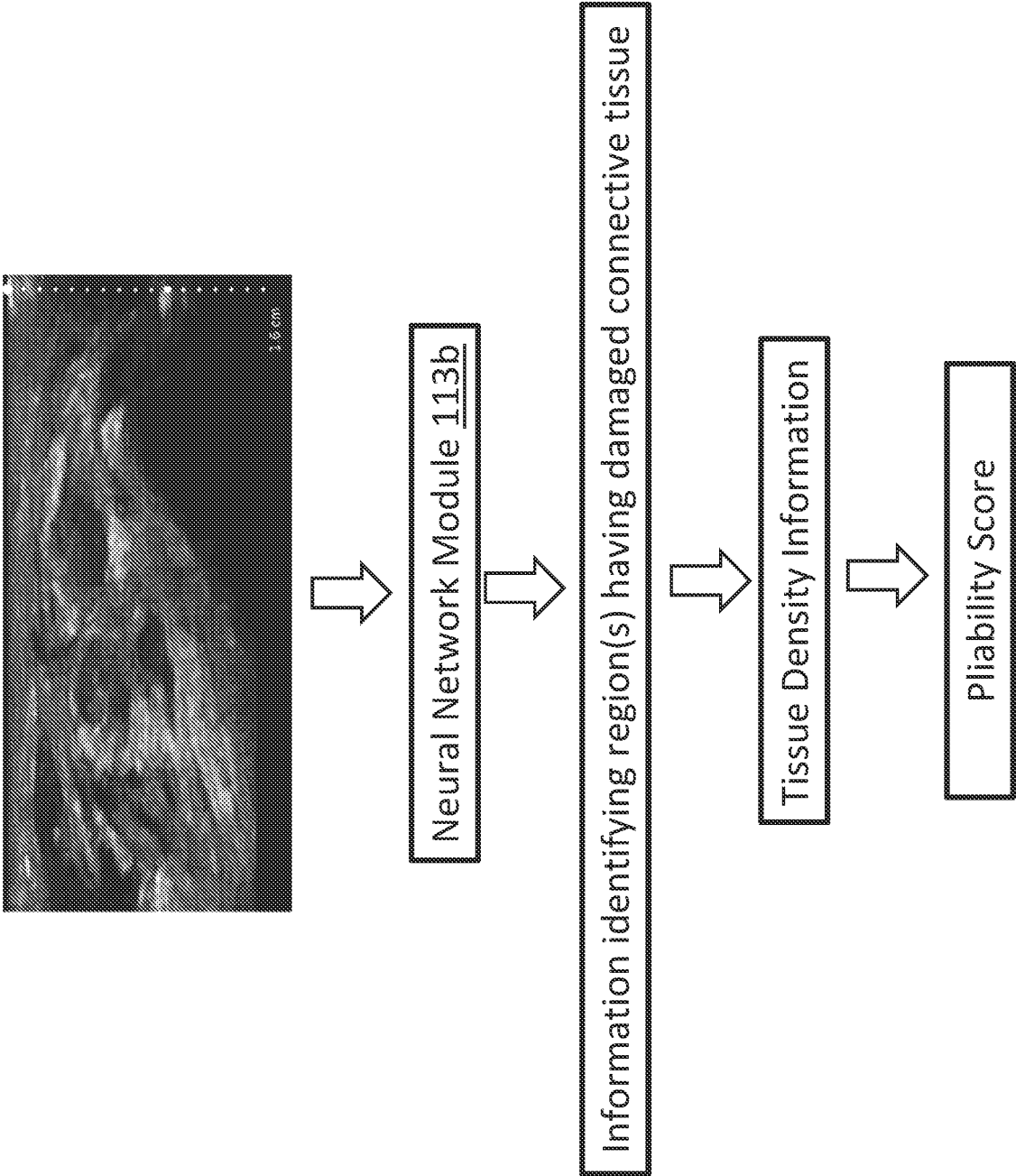

FIG. 5B

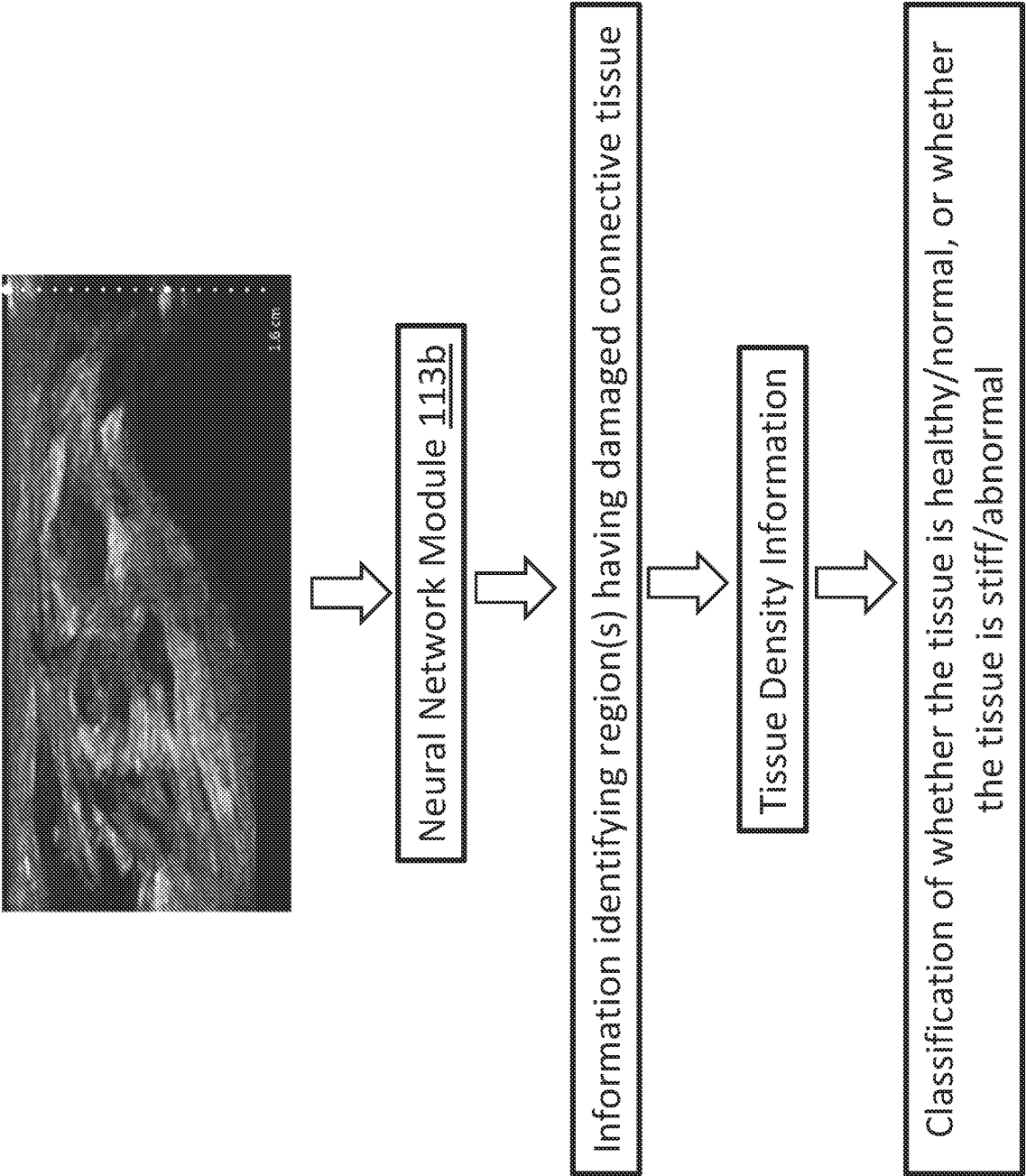

FIG. 5C

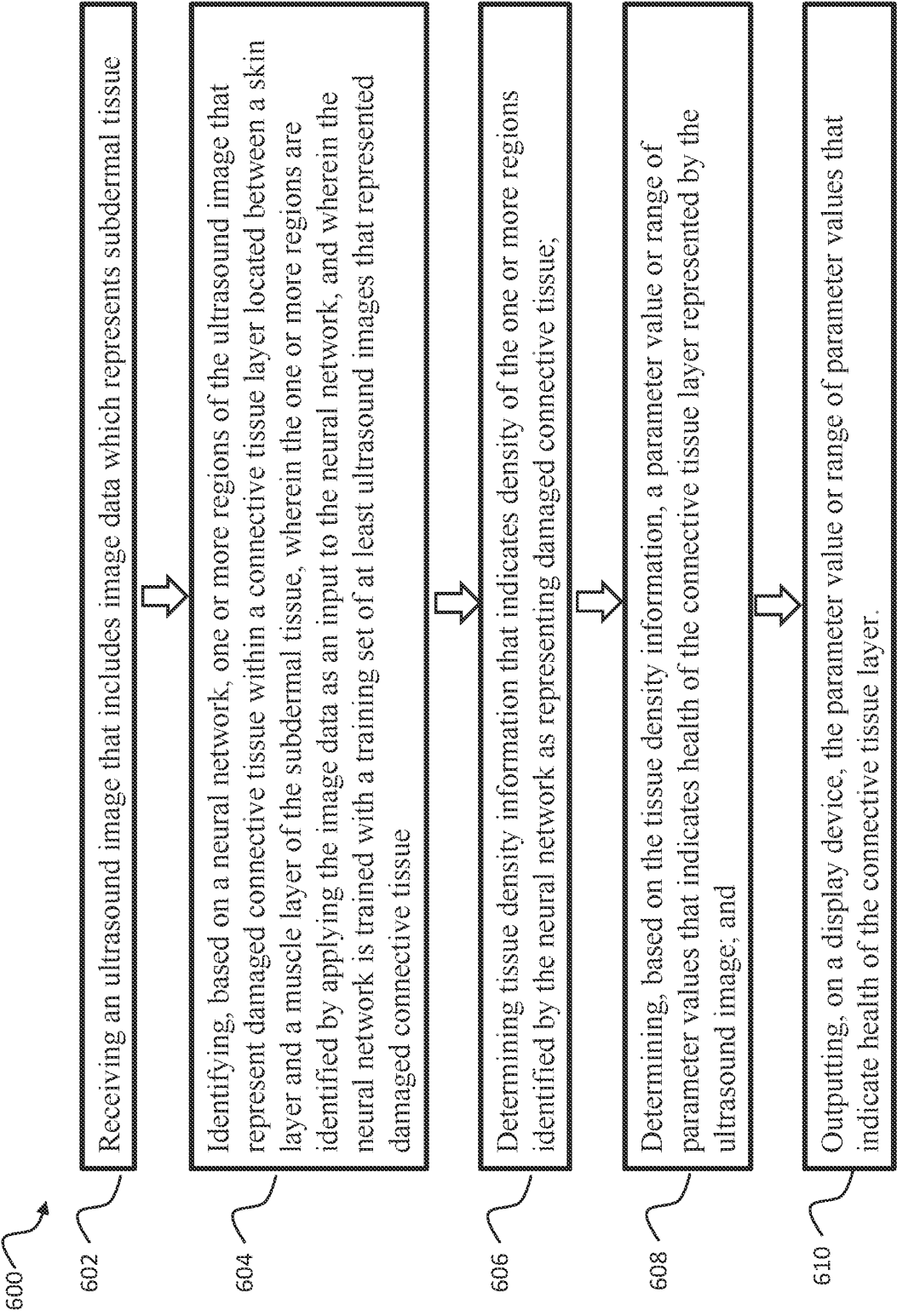

FIG. 6







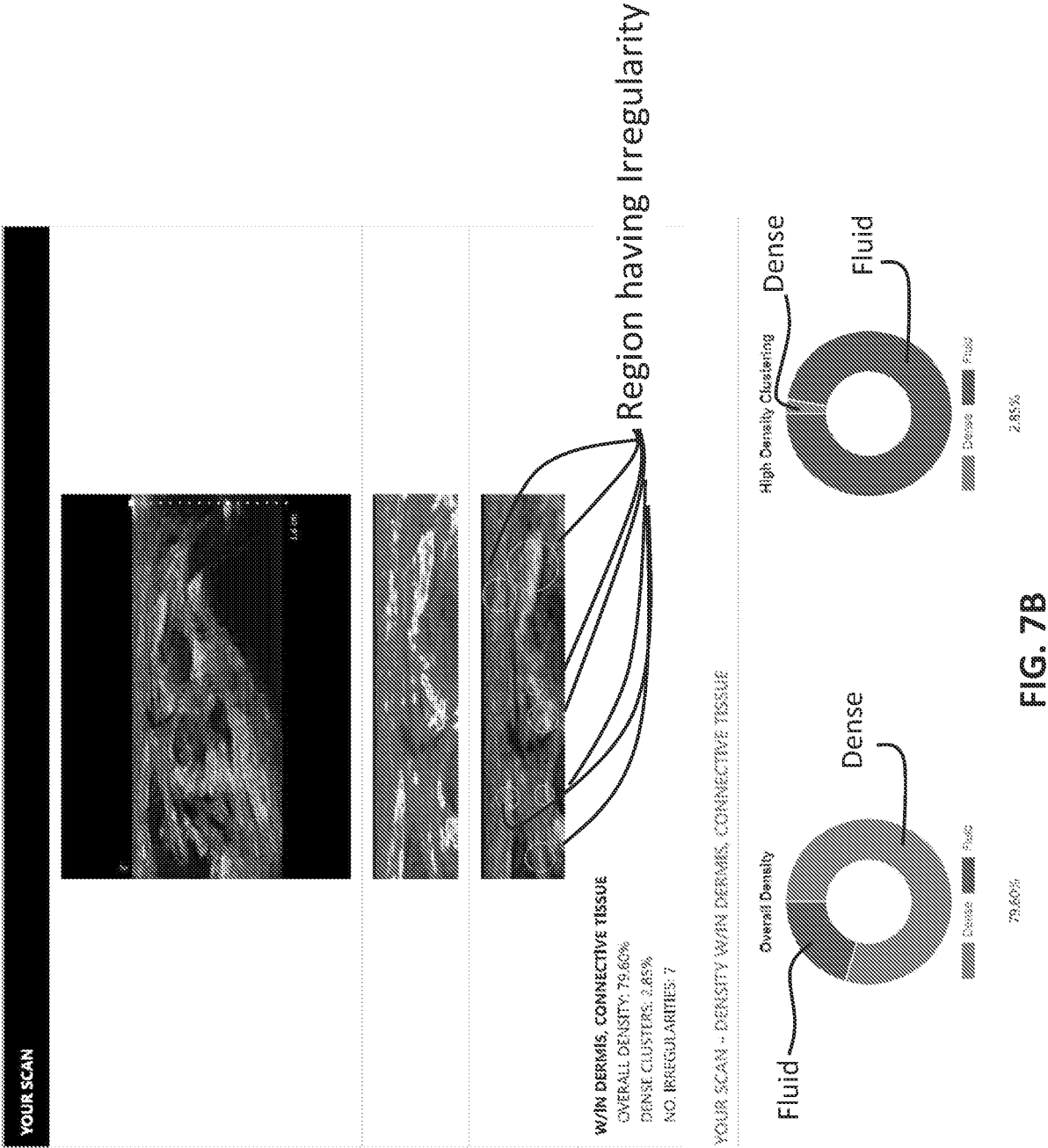

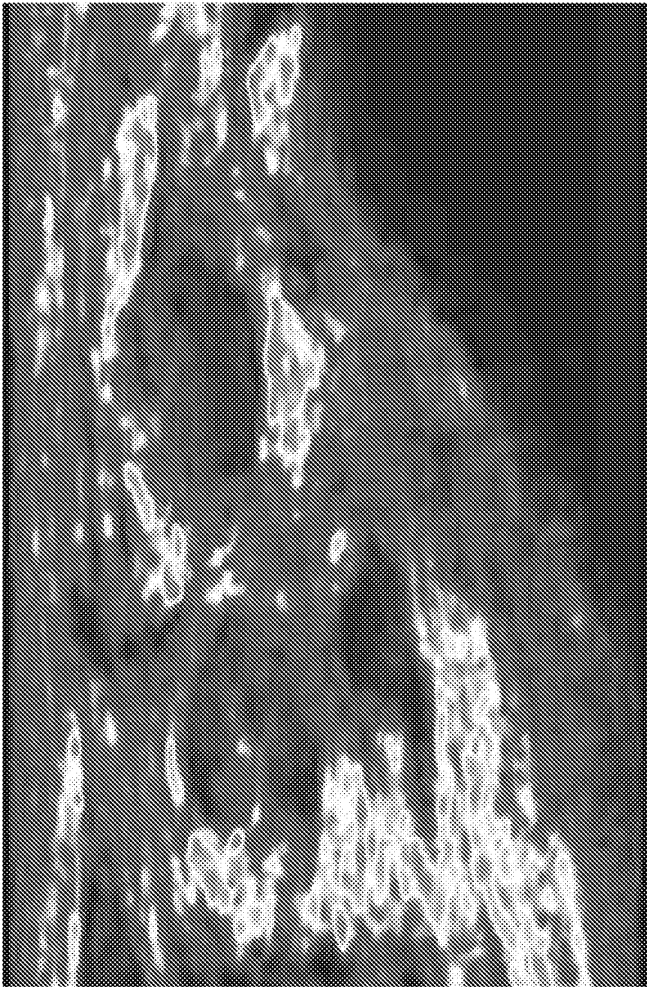

YOUR SCAN - DENSITY W/IN DERMIS, CONNECTIVE TISSUE



FIG. 8A

TEST NAME	RESULT
AVG. OVERALL DENSITY	60.20%
W/IN DERMIS, CONNECTIVE TISSUE	78.83%
W/IN MUSCULAR	50.93%
AVG. PRESENCE OF DENSE CLUSTERS	3.37%
W/IN DERMIS, CONNECTIVE TISSUE	2.96%
W/IN MUSCULAR	3.58%
RATIO OF CLUSTERED TO OVERALL	0.06
W/IN DERMIS, CONNECTIVE TISSUE	0.04
W/IN MUSCULAR	0.07
AVG. NO. OF IRREGULARITIES	18.9
W/IN DERMIS, CONNECTIVE TISSUE	7.6
W/IN MUSCULAR	9.5
<i>Irregularities may be calcifications or areas of distress between soft tissue layers</i>	

FIG. 8B

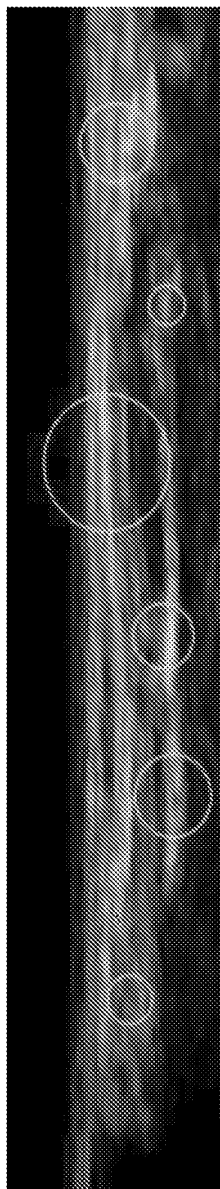

FIG. 9

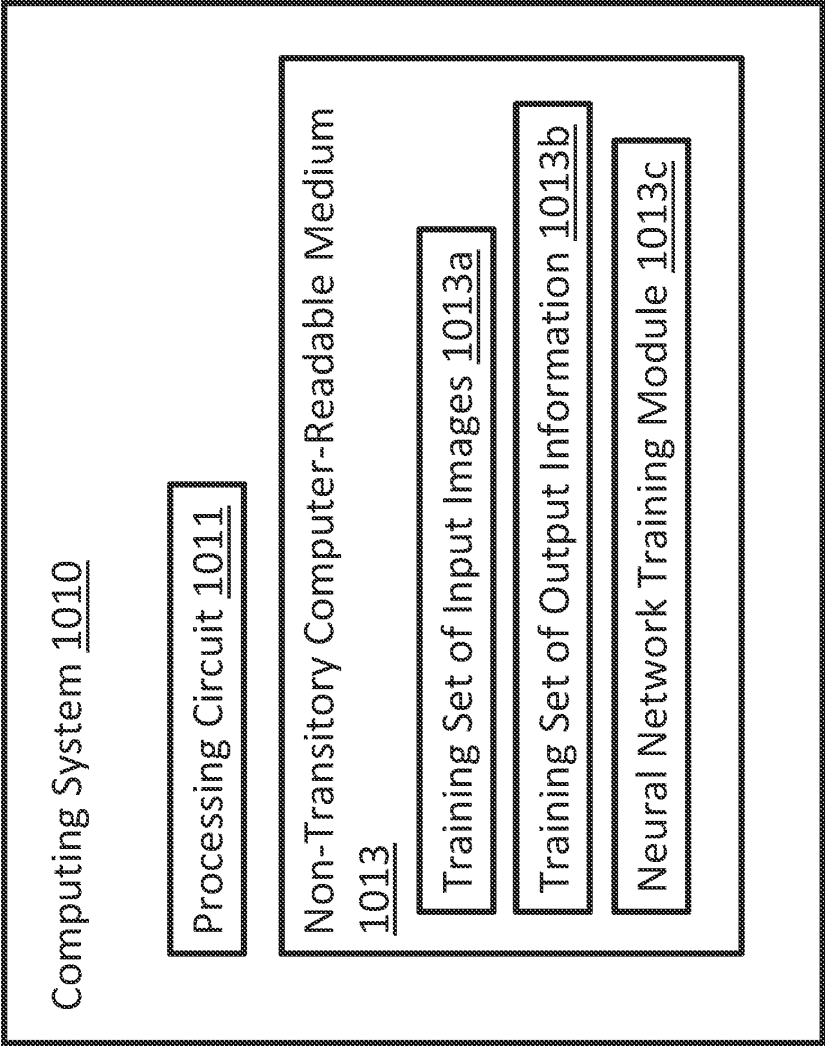

FIG. 10A

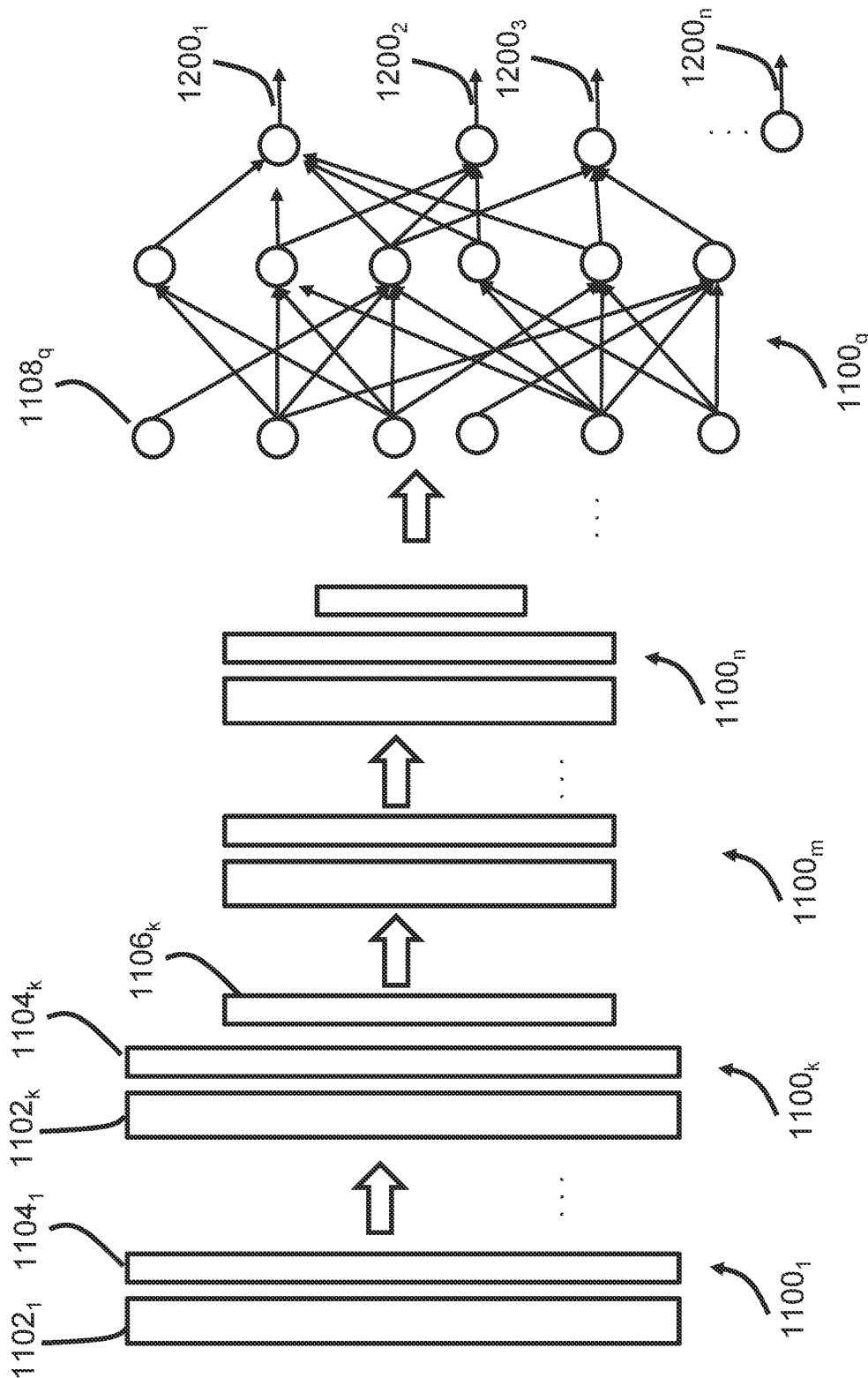

FIG. 10B

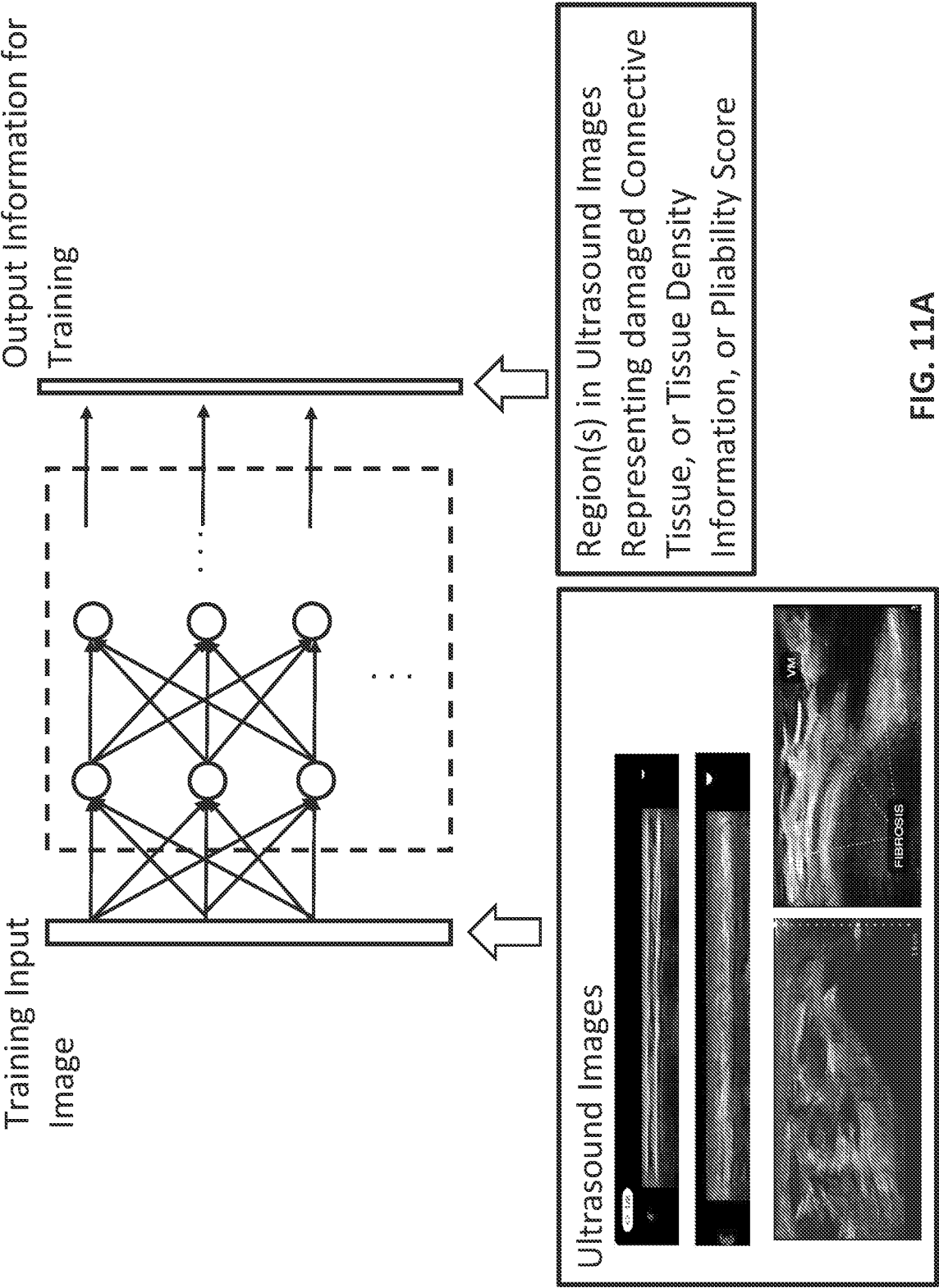

FIG. 11A

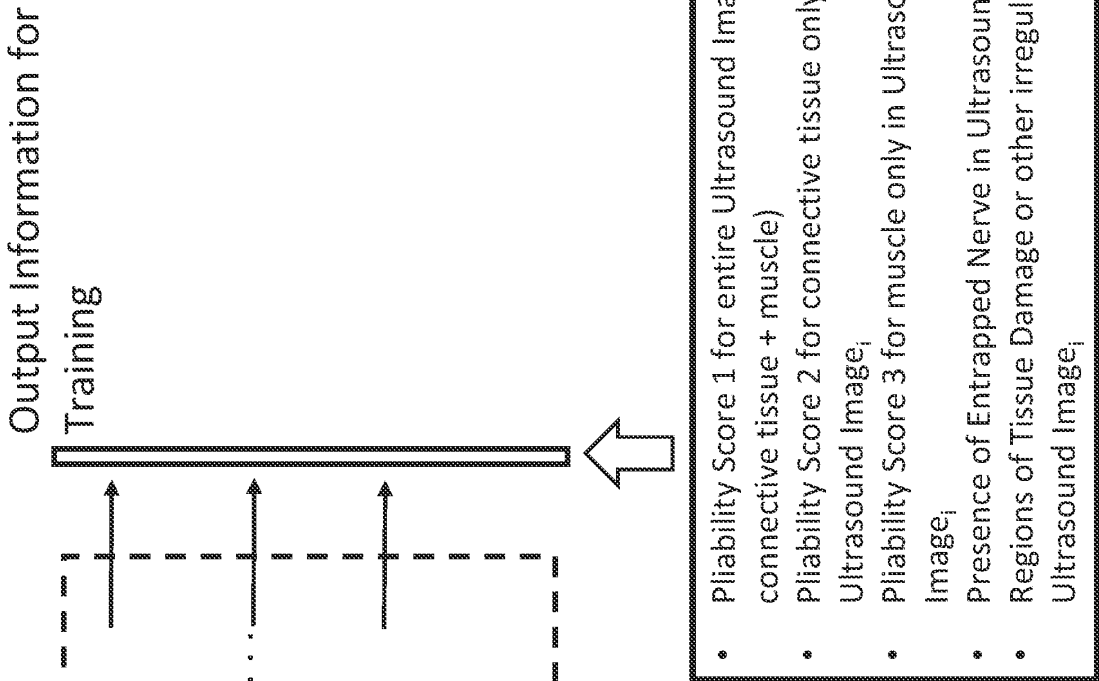

FIG. 11B



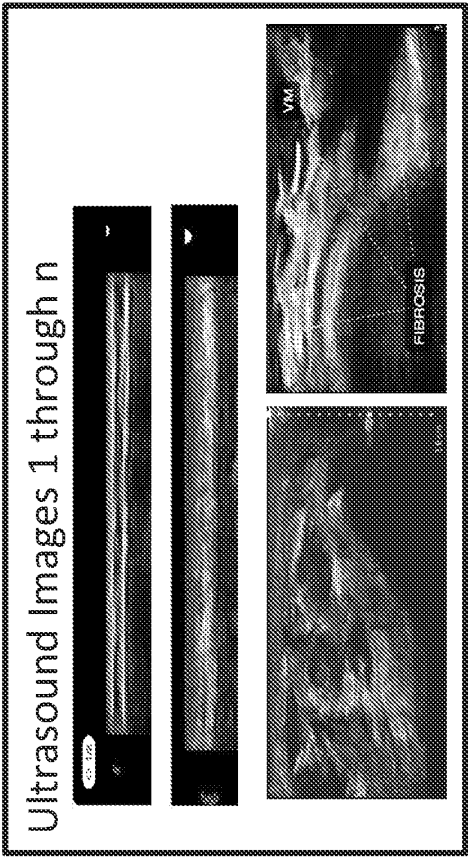

FIG. 12A

FIG. 12B

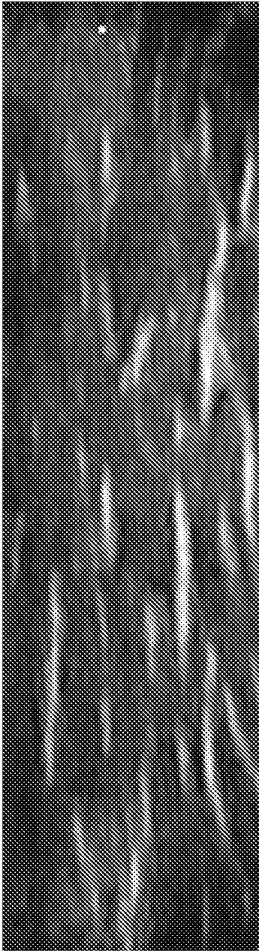

FIG. 13A

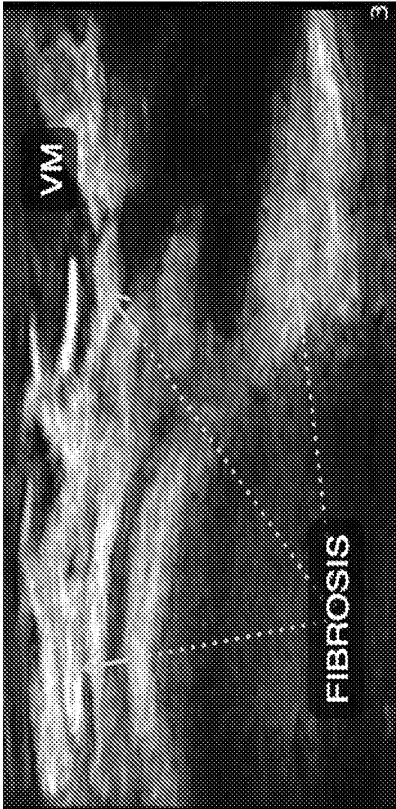

FIG. 13B



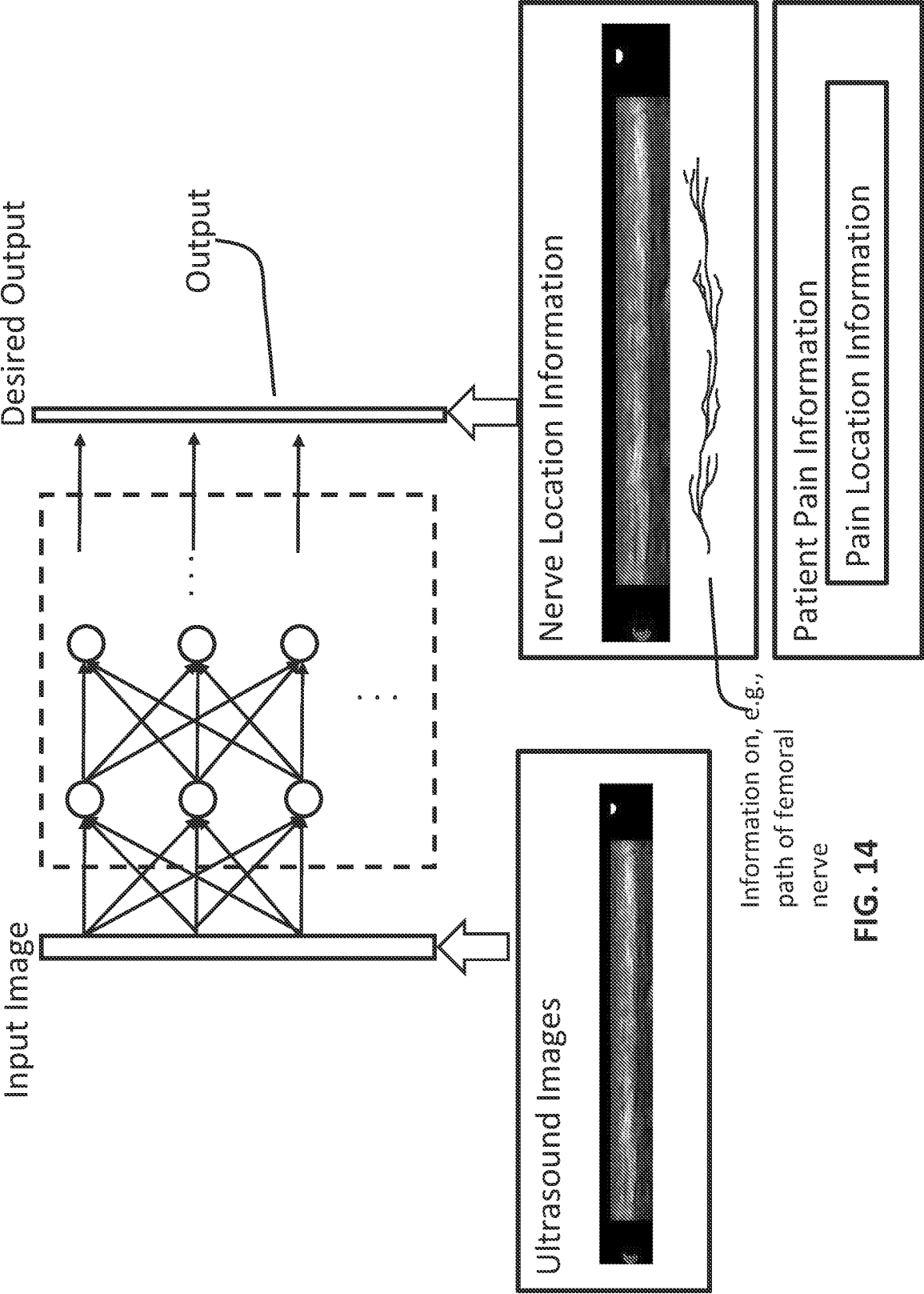

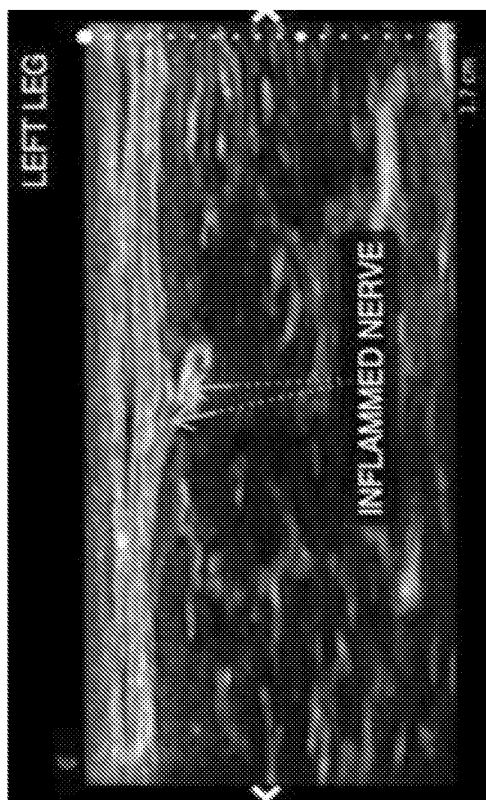

FIG. 15