

FIG. 1A

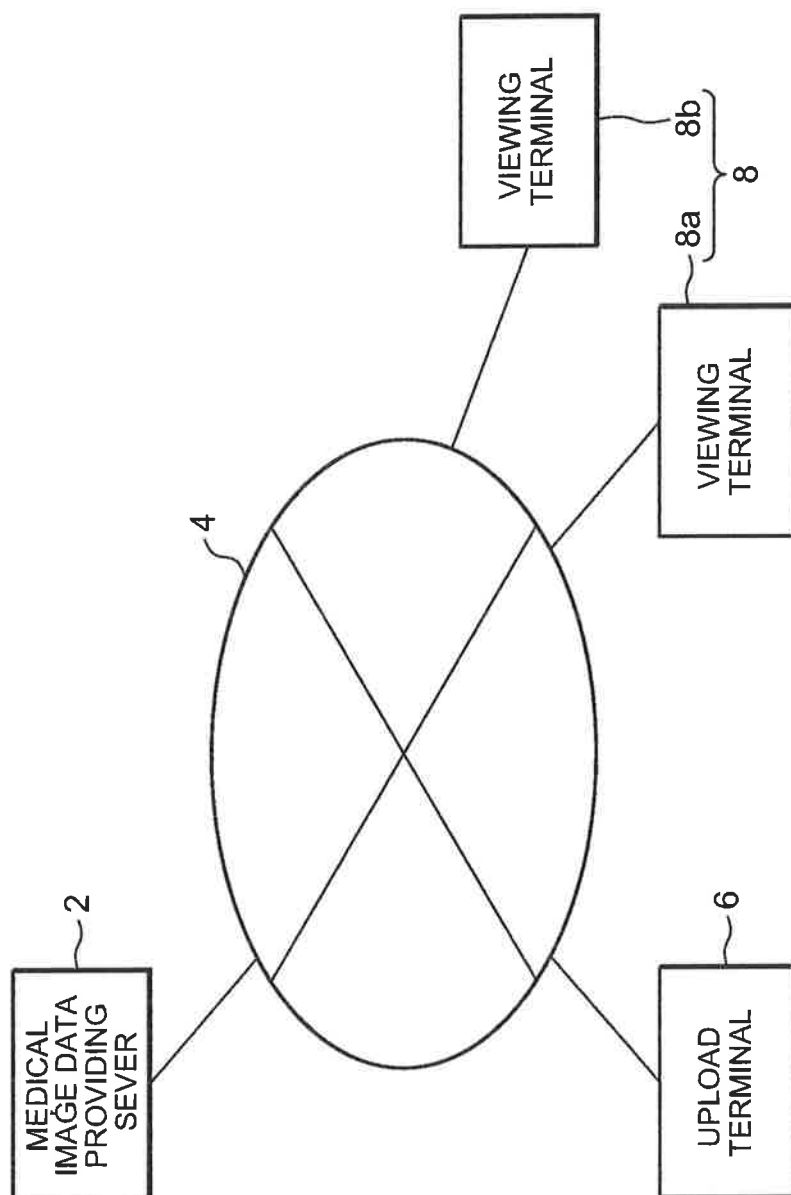

FIG.1B

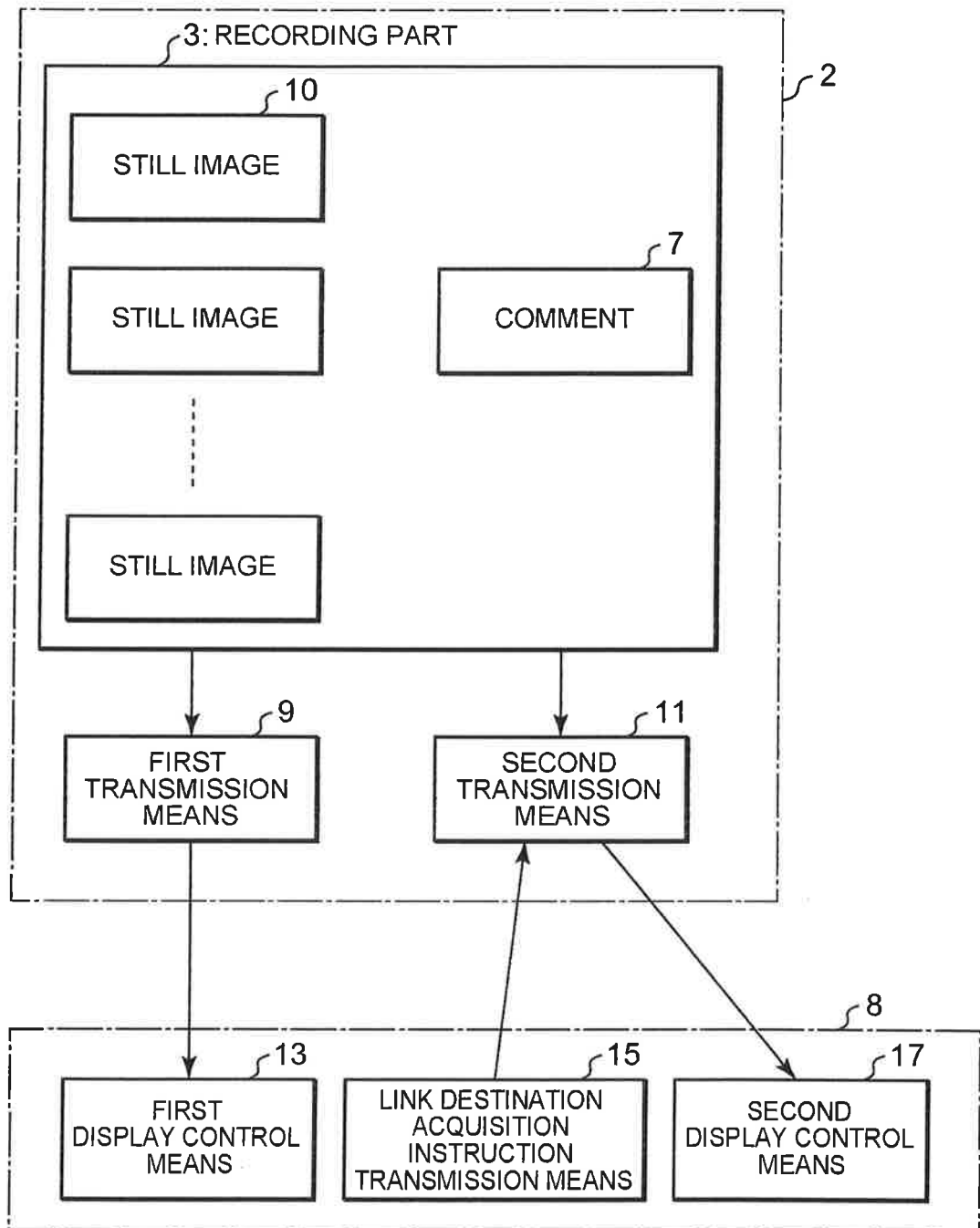

FIG. 2

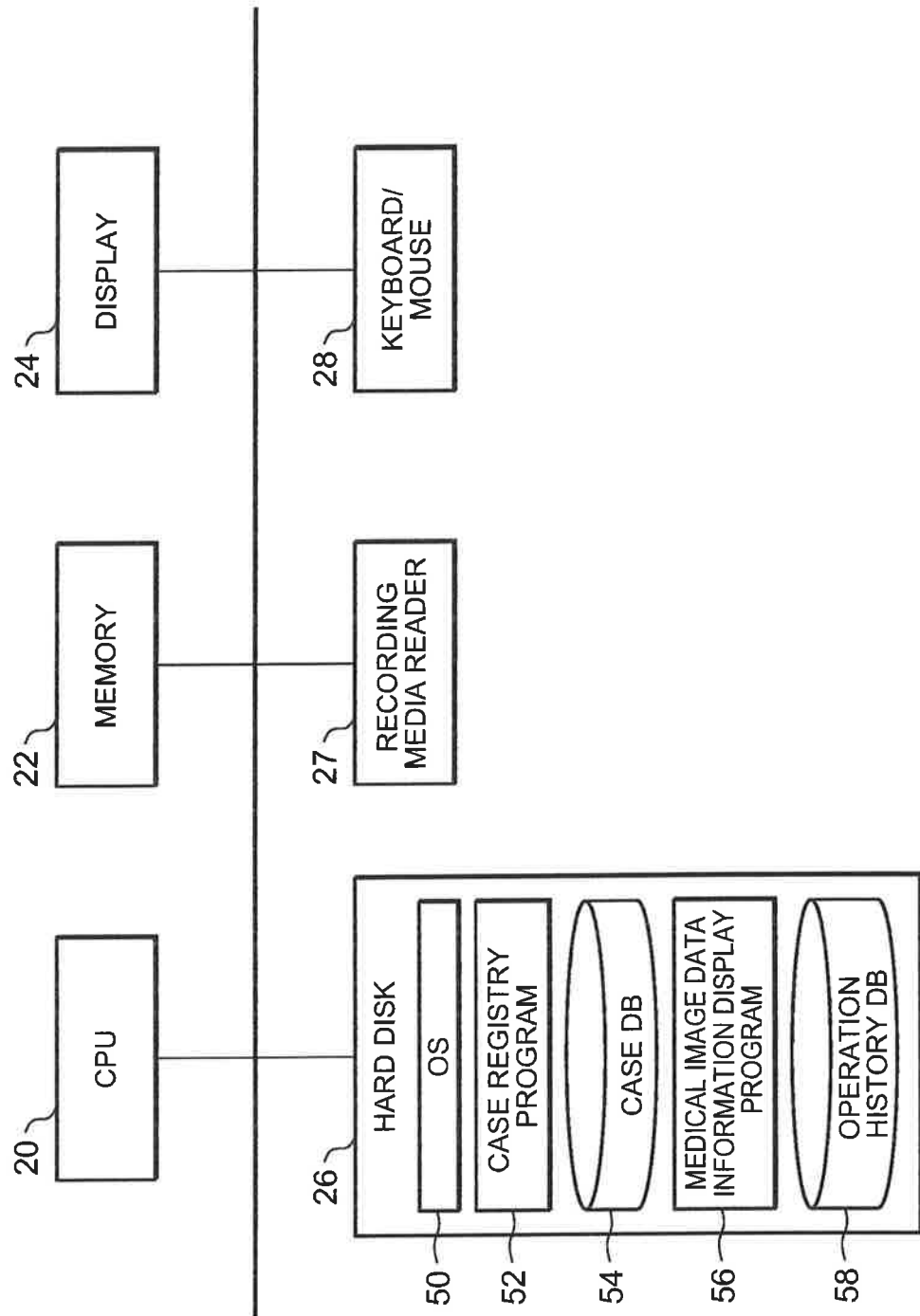

FIG.3A

SERIES ID=5

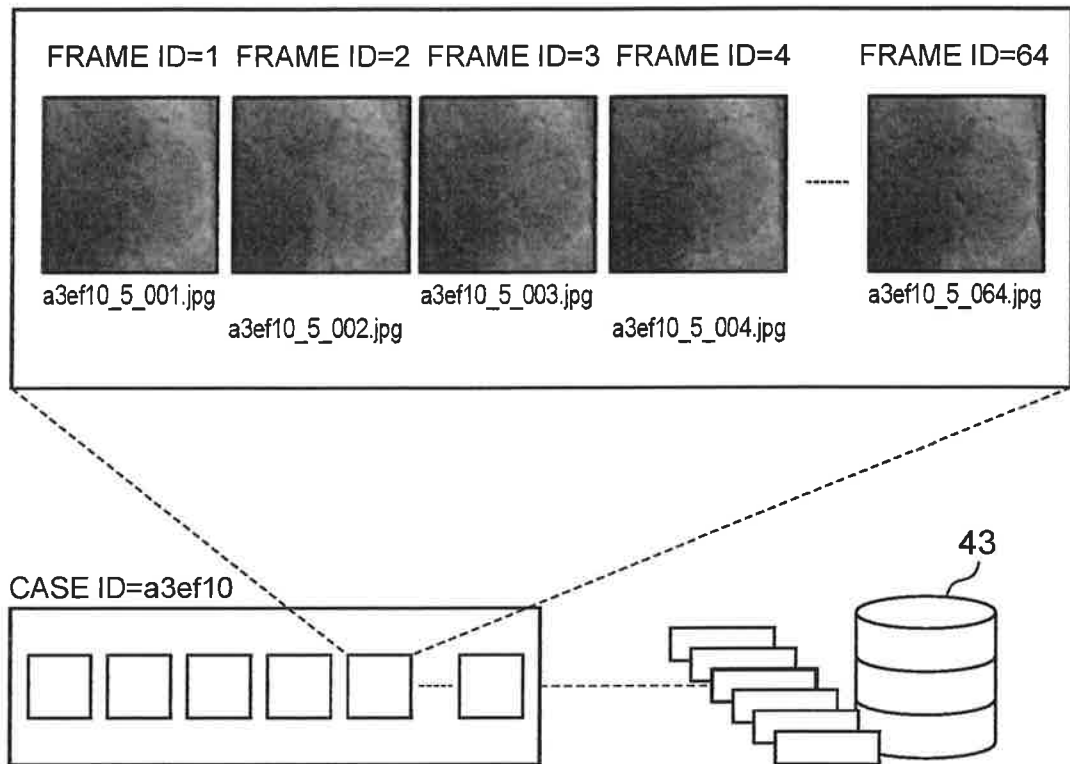

**FIG.3B**

(CASE ID=a3ef10)
SERIES ID=5
FRAME ID=1

IMAGE FILE NAME	ID
1abe324fc56d.jpg	a3ef10_5_001

FIG.4

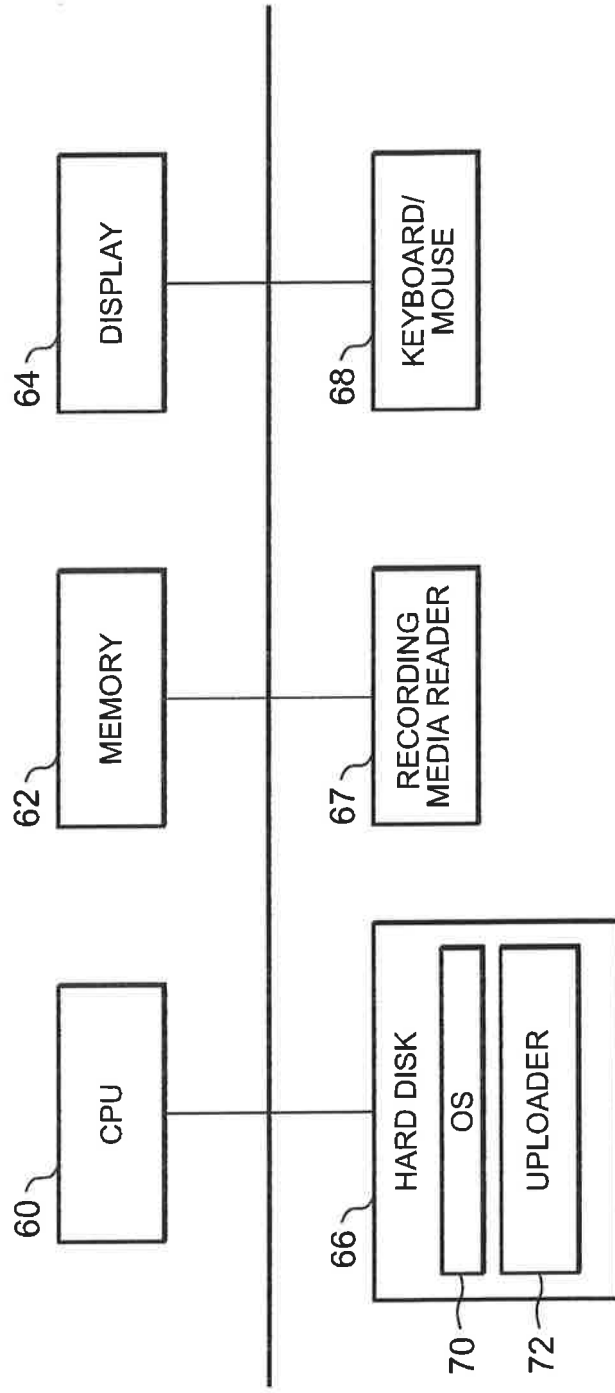

FIG. 5

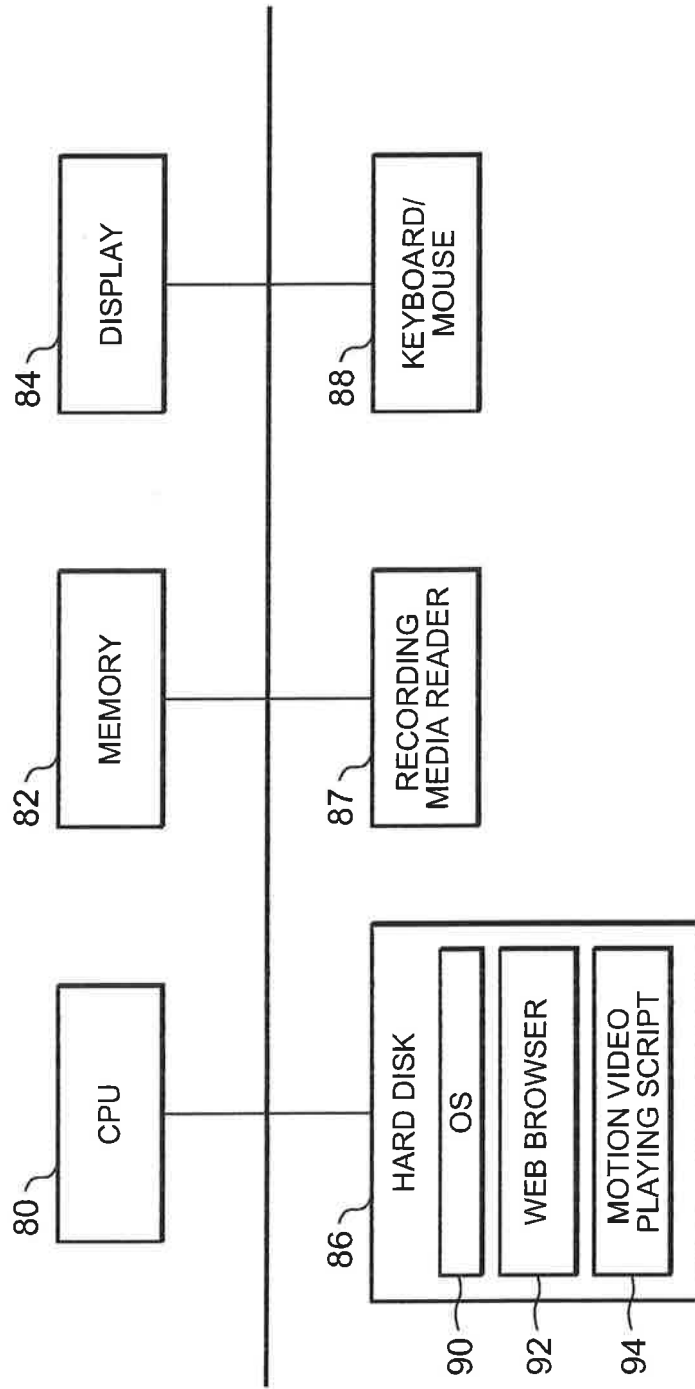

FIG.6

Please log in !

ID

Password

☐ Forgot password ?

Log In !

FIG.7

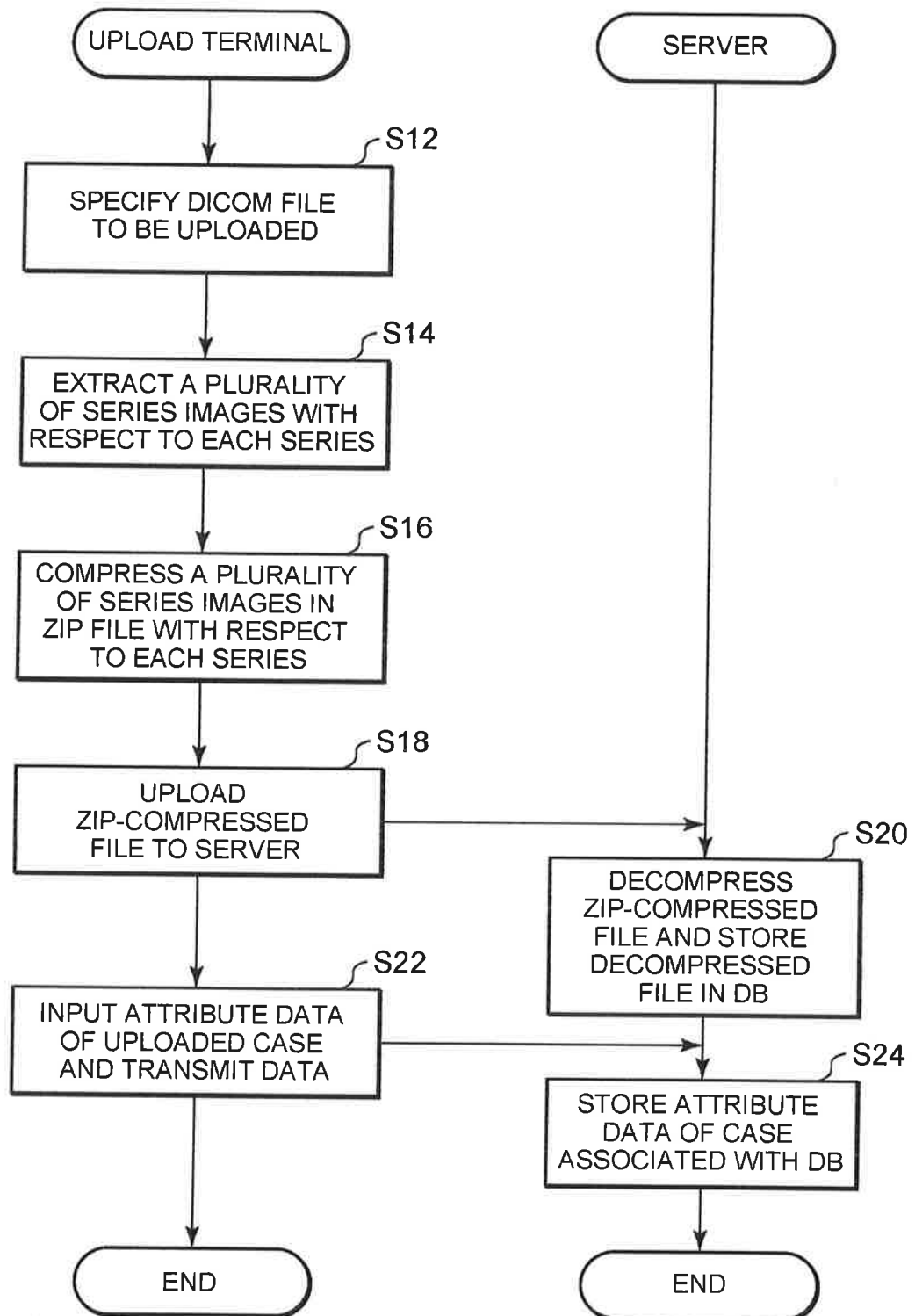

FIG.8

The 14th seminar of Angioplasty of Chronic Total Occlusions
CTO Club Meeting May 9-10,2013

operator	Key Word SELECTING IN PULL-DOWN MANNER -Coronary -CTO -LMT -Bifurcation -Long lesion -Ostial -In-stent Resetenosis -Other lesion subset -Imaging -Endovascular -Structural Heart Diseases -Adjunctive Pharmacorogy
Point of the case	
● clinical background Age SELECTING IN PULL-DOWN MANNER (OPTION: under 30s,31-35,36-40,41-45,70,71-75,76-80,over 80s)	
Sex SELECTING IN PULL-DOWN MANNER (OPTION: F/M)	
Risk Factor/Complication FREE DESCRIPTION	
● Procedure FREE DESCRIPTION	

REGISTRATION

B1

FIG.9

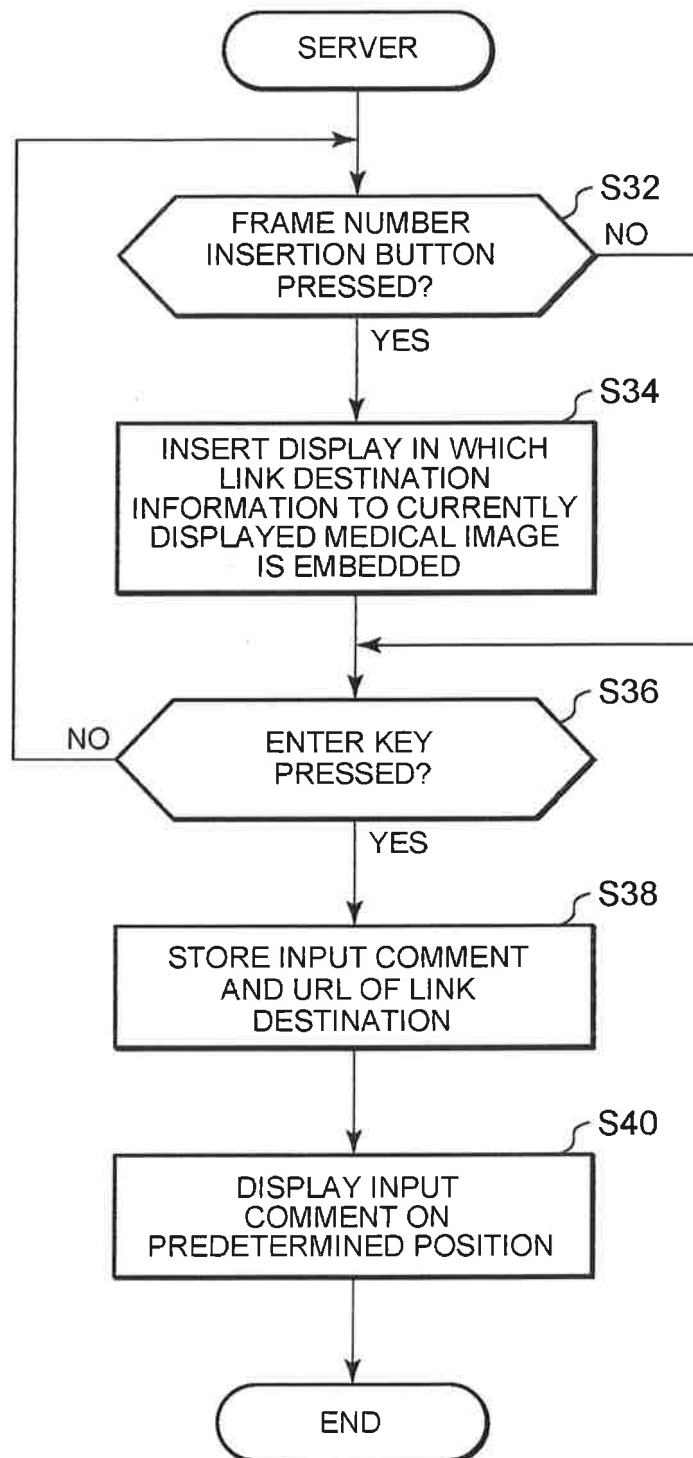

FIG.10A

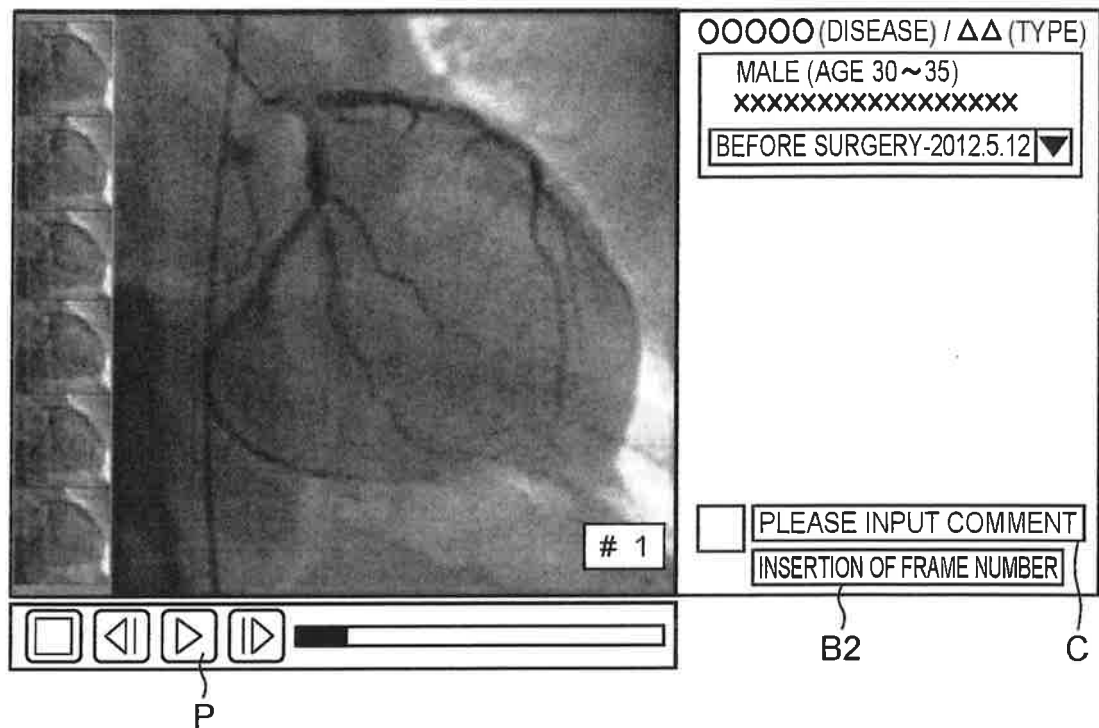

FIG.10B

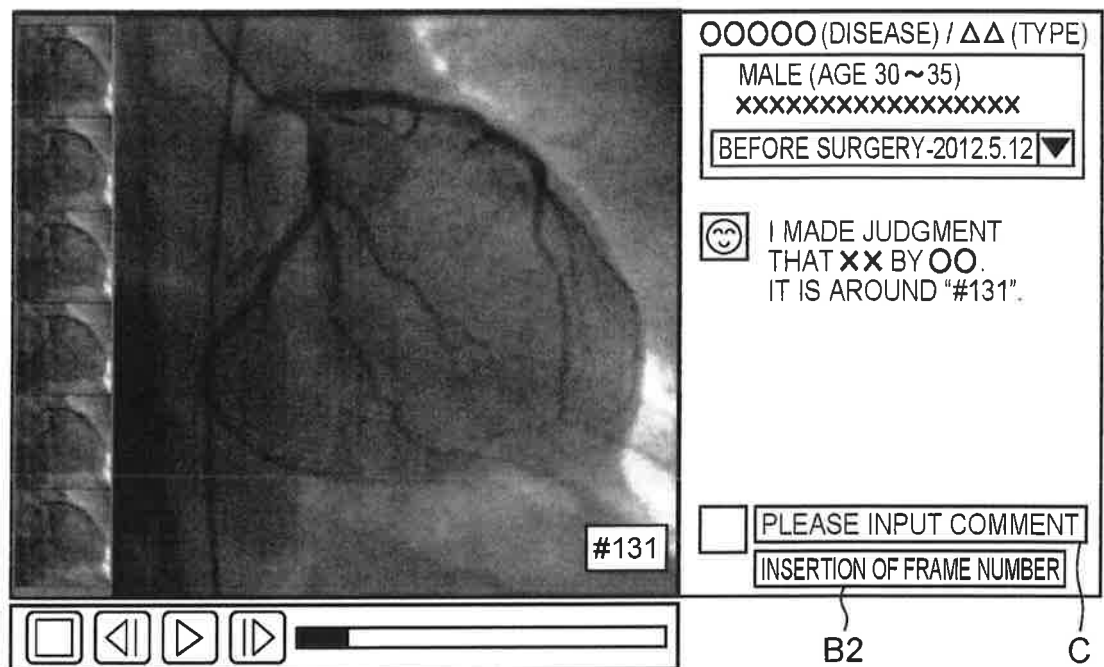

FIG.11

COMMENT HISTORY TABLE (CASE ID: Case 1)

INPUT TIME	CONTENT OF COMMENT	USER NAME
〇〇 : x x : □□	I . . . THAT x x BY 〇〇	USER A
〇〇 : x x : △△	I SEE. . . .	USER B

FIG.12

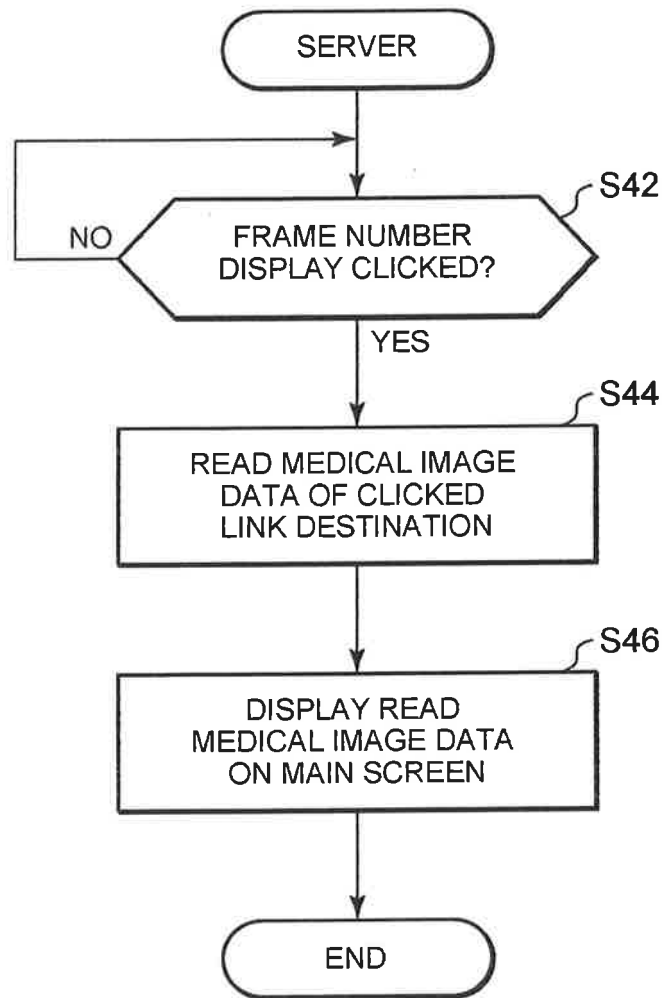

FIG.13

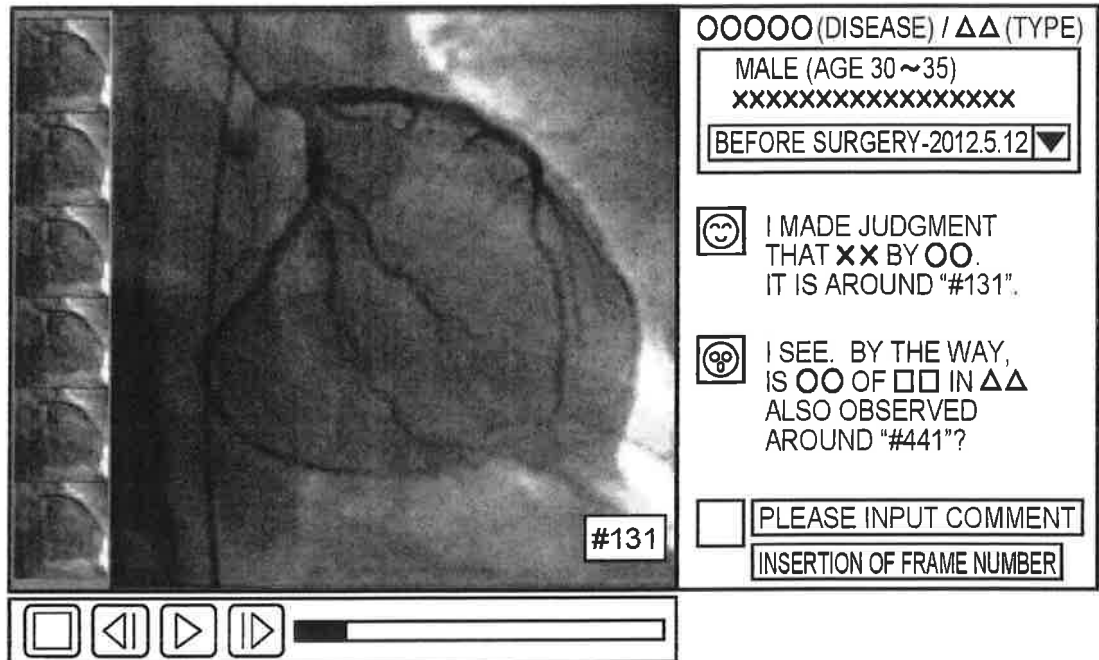

FIG.14

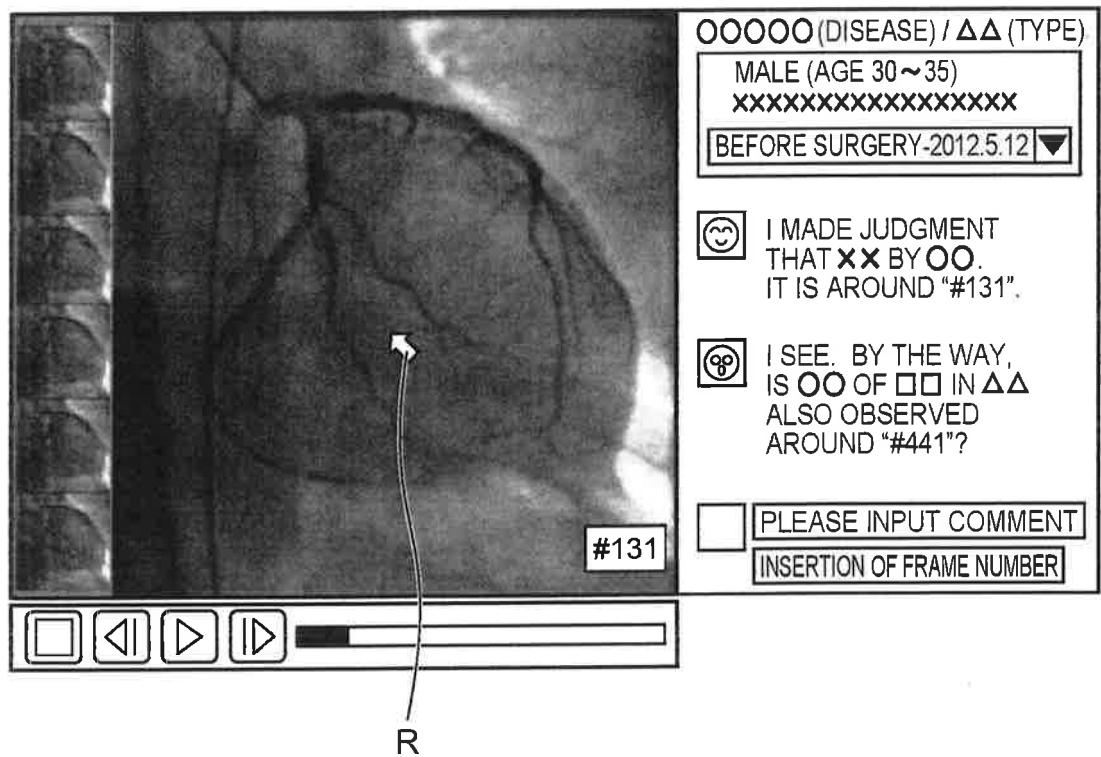

FIG.15

MARK INSERTION POSITION	DISPLAY FRAME	TYPE
(134, 136)	#430 ~ 452	ARROW

FIG.16

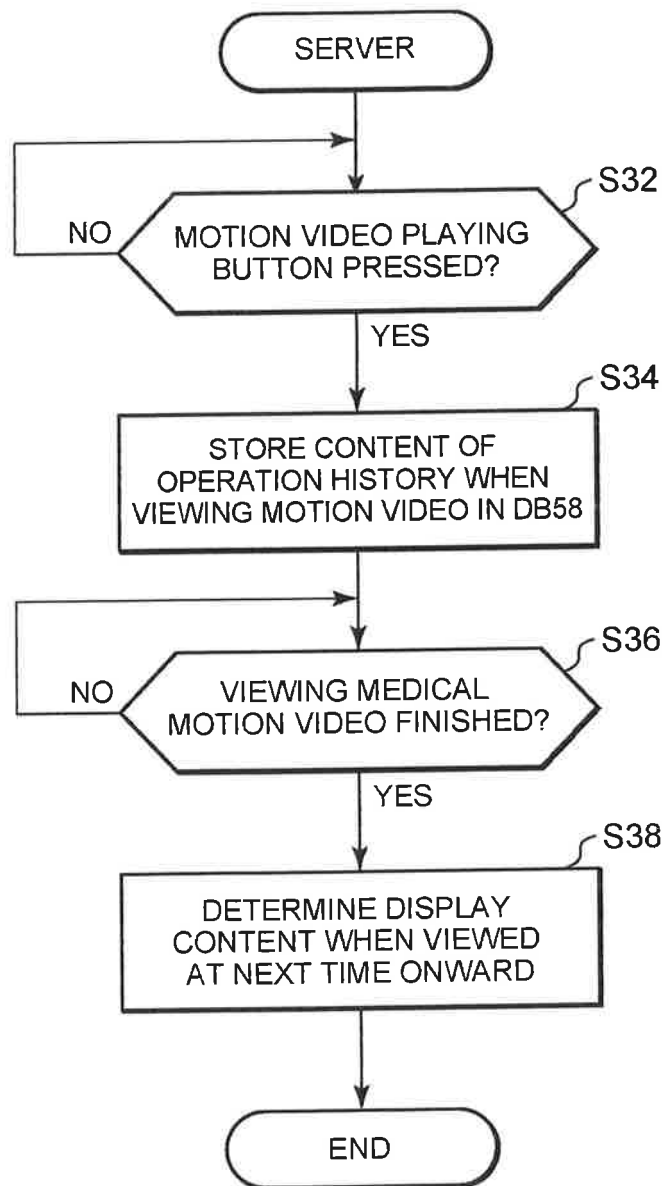

FIG.17

CONTENTS OF OPERATIONS	FRAME AT THE TIME OF OPERATION
PLAYING	#001
PAUSE	#034
FRAME ADVANCE	#035
FRAME ADVANCE	#036
PLAYING	#036

FIG.18

FRAME ID	DISPLAY FREQUENCY
#001	20
#002	20
#003	21
#004	23
#005	24
#006	25
#007	26
#008	26
#009	28

FIG.19A

DISPLAY FREQUENCY

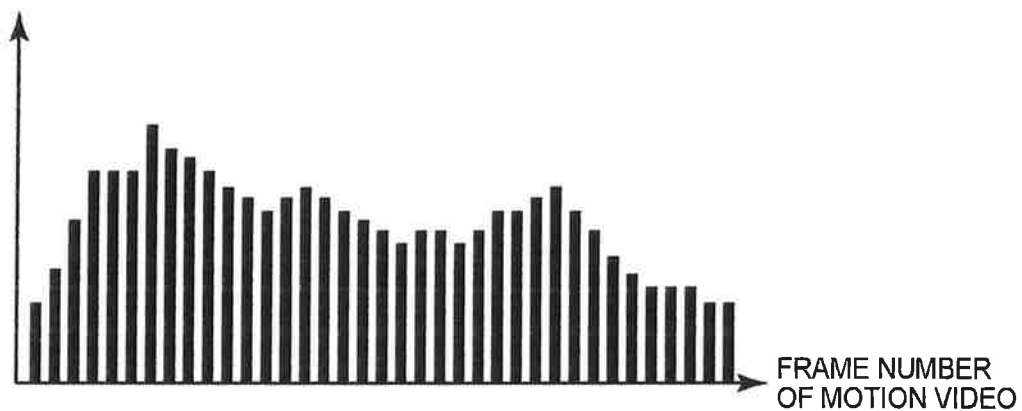

**FIG.19B**

NUMBER OF TIMES OF PAUSE

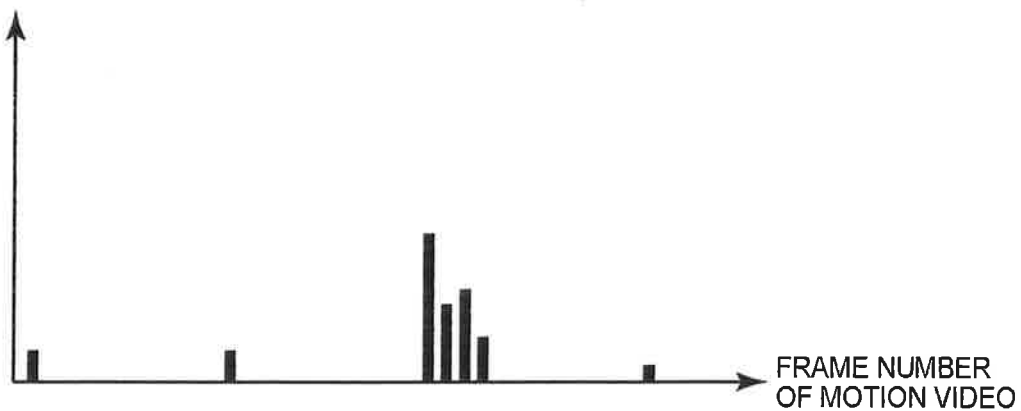

FIG.20

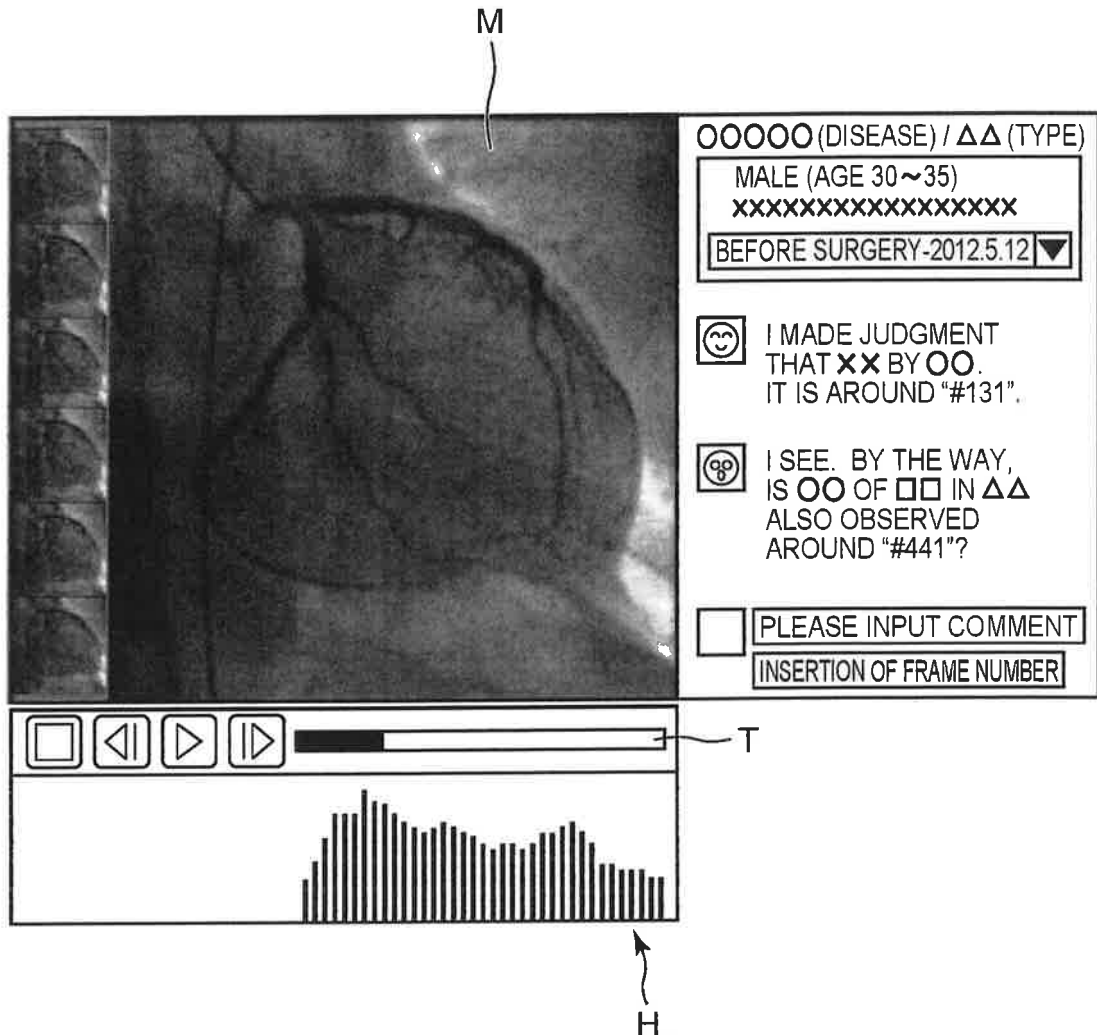

FIG.21

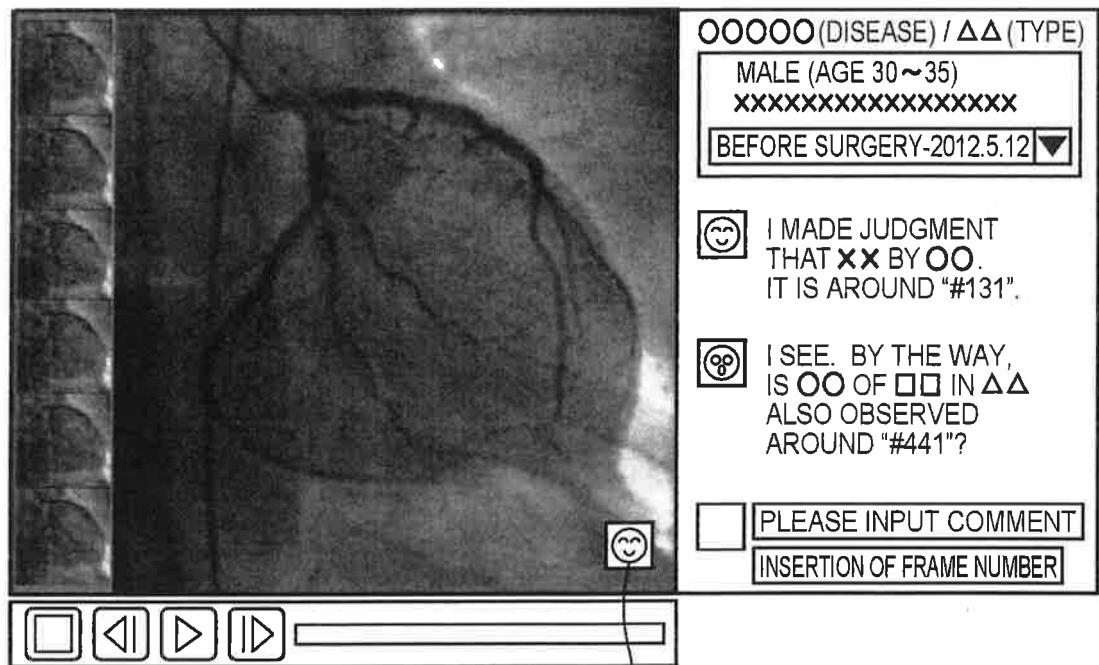

FIG.22

