Fig. 1

(a) Forestomach of rat of Group C (squamous epithelial cell)



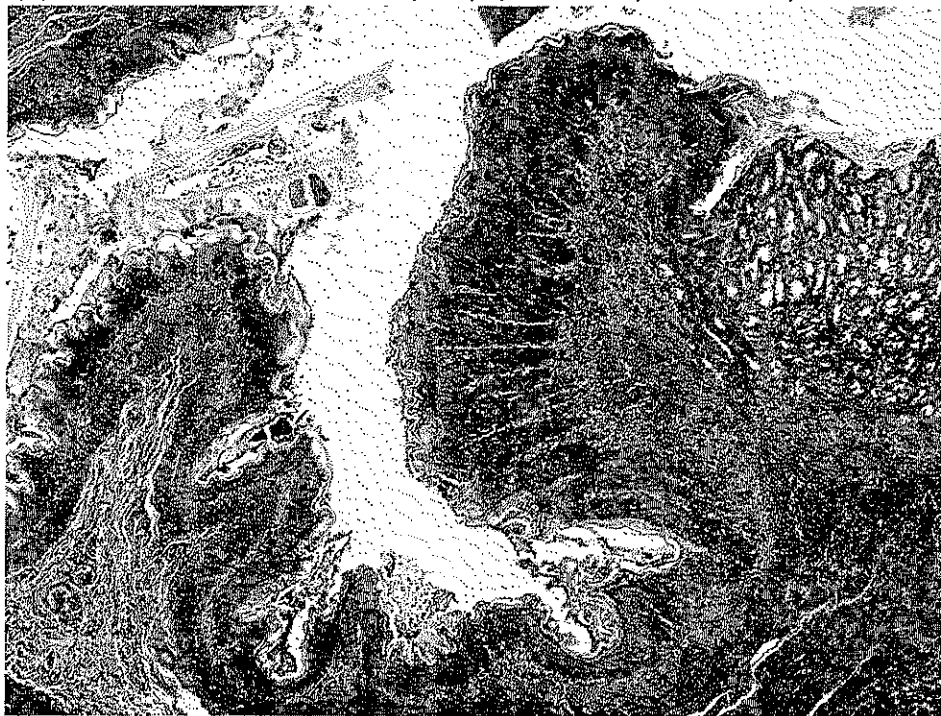

(b) Squamous hyperplasia in rat of group AC

Fig. 2



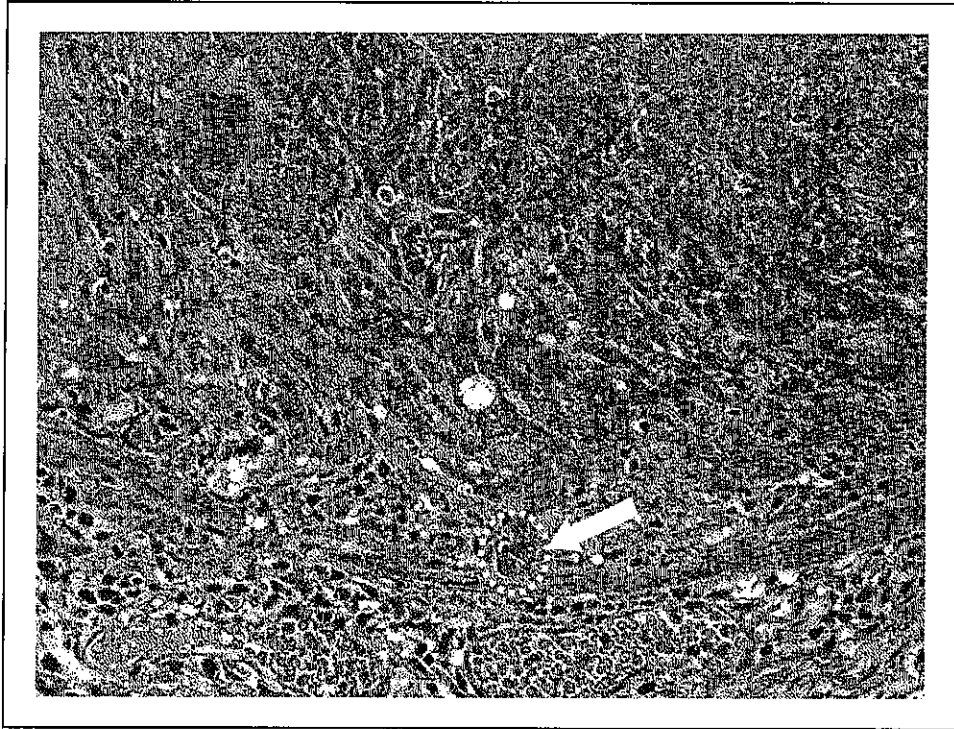

Fig. 3

(a) Greater curvature site of forestomach of rat of group DC (HE staining)



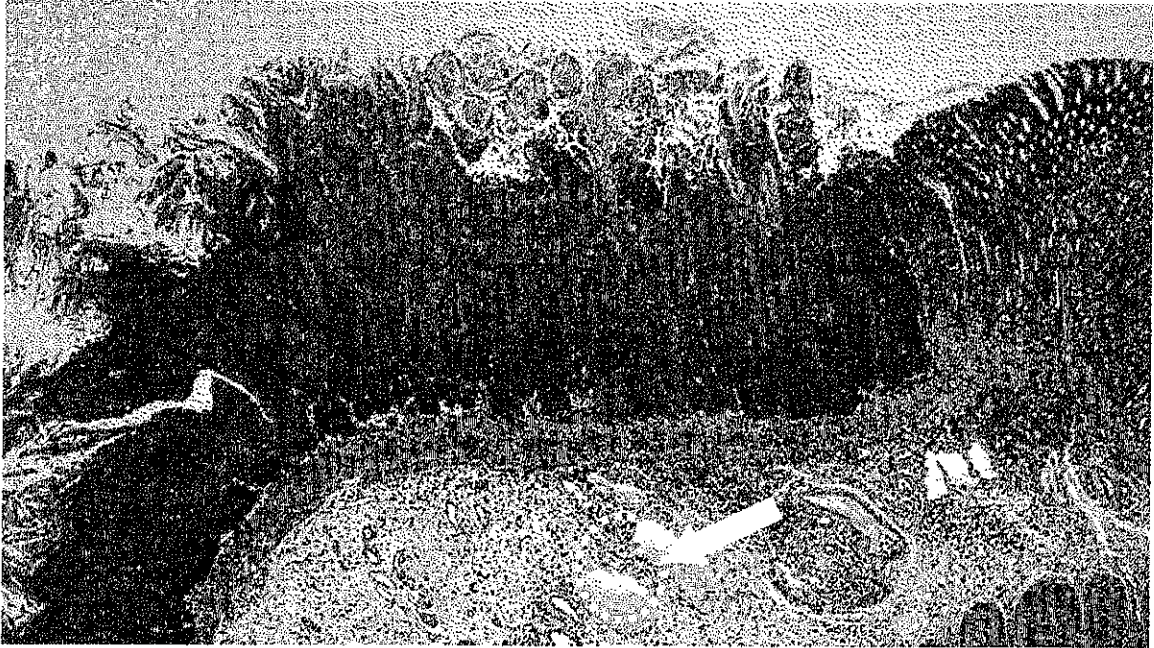

(b) Greater curvature site of forestomach of rat of group LG21+DC (HE staining)



Fig. 4

