

Asthma exacerbations

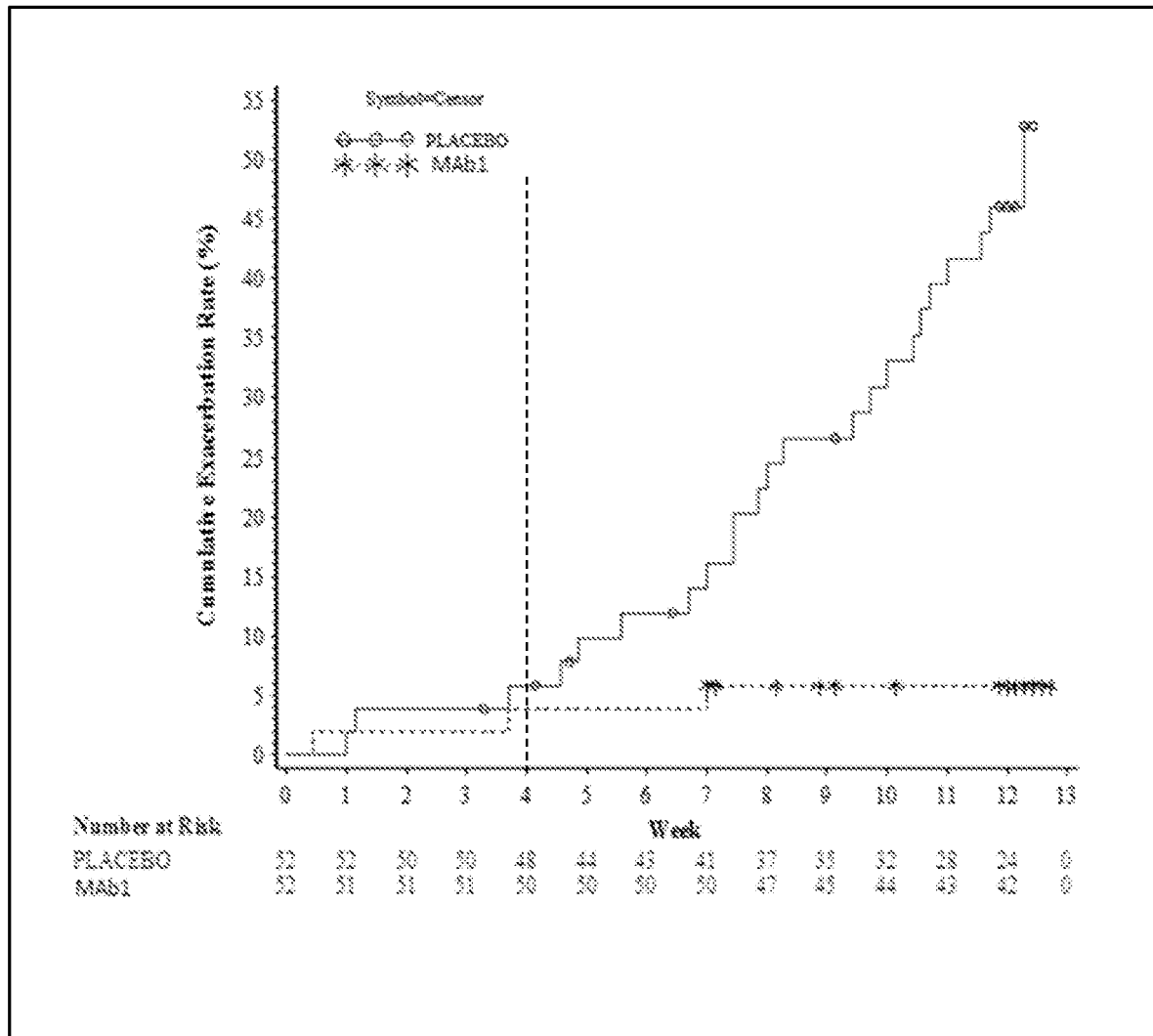

Figure 1

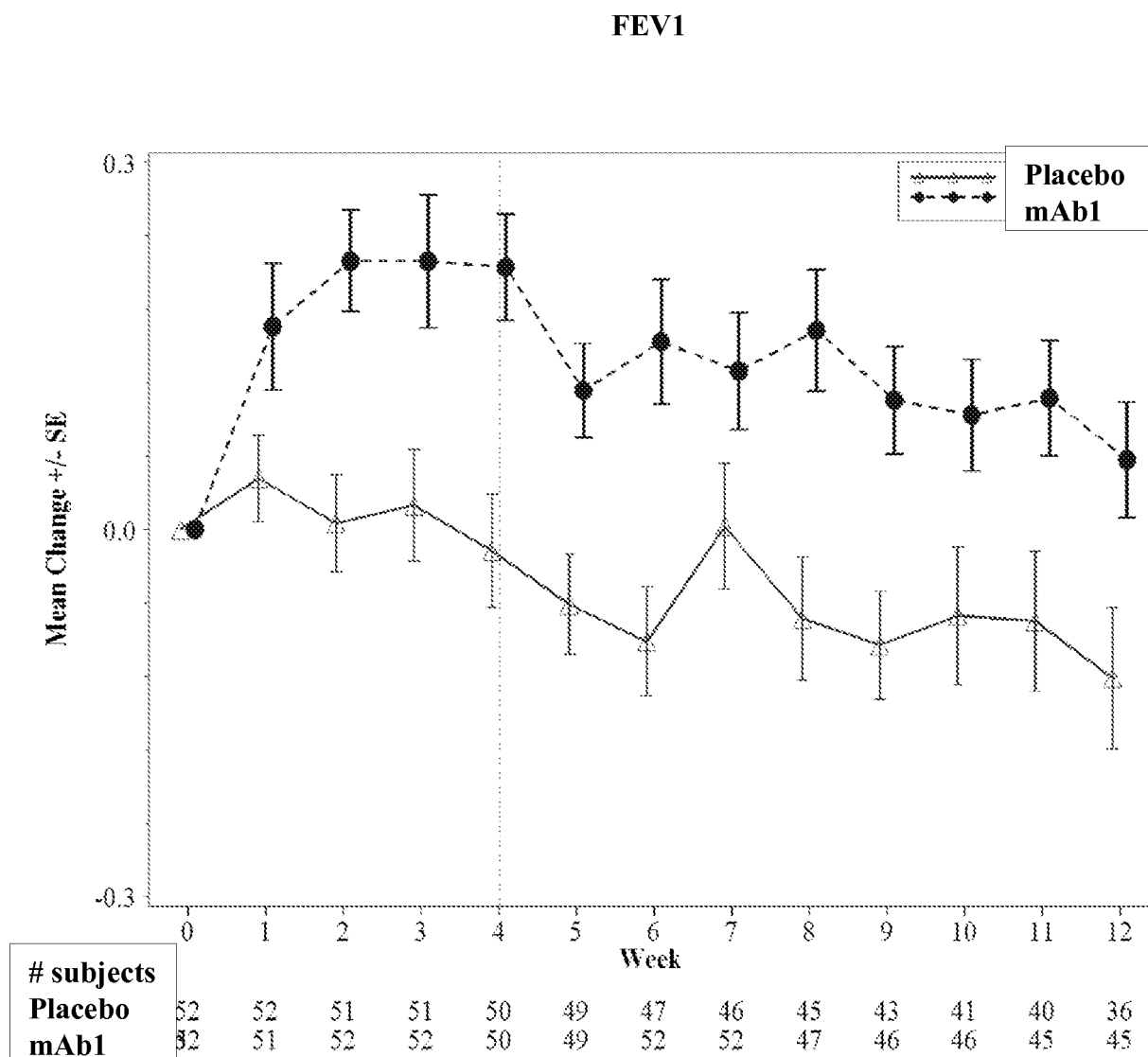

Figure 2

AM PEF

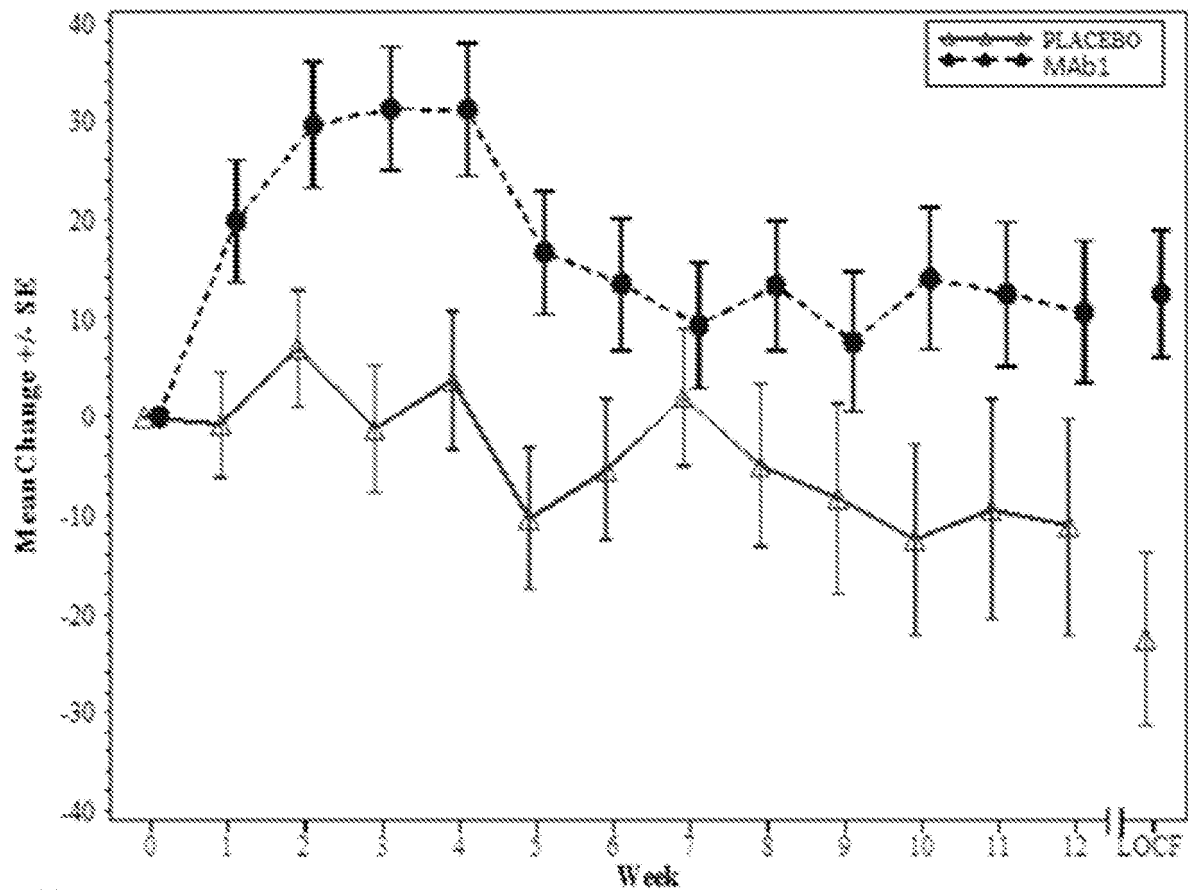

Figure 3

PM PEF

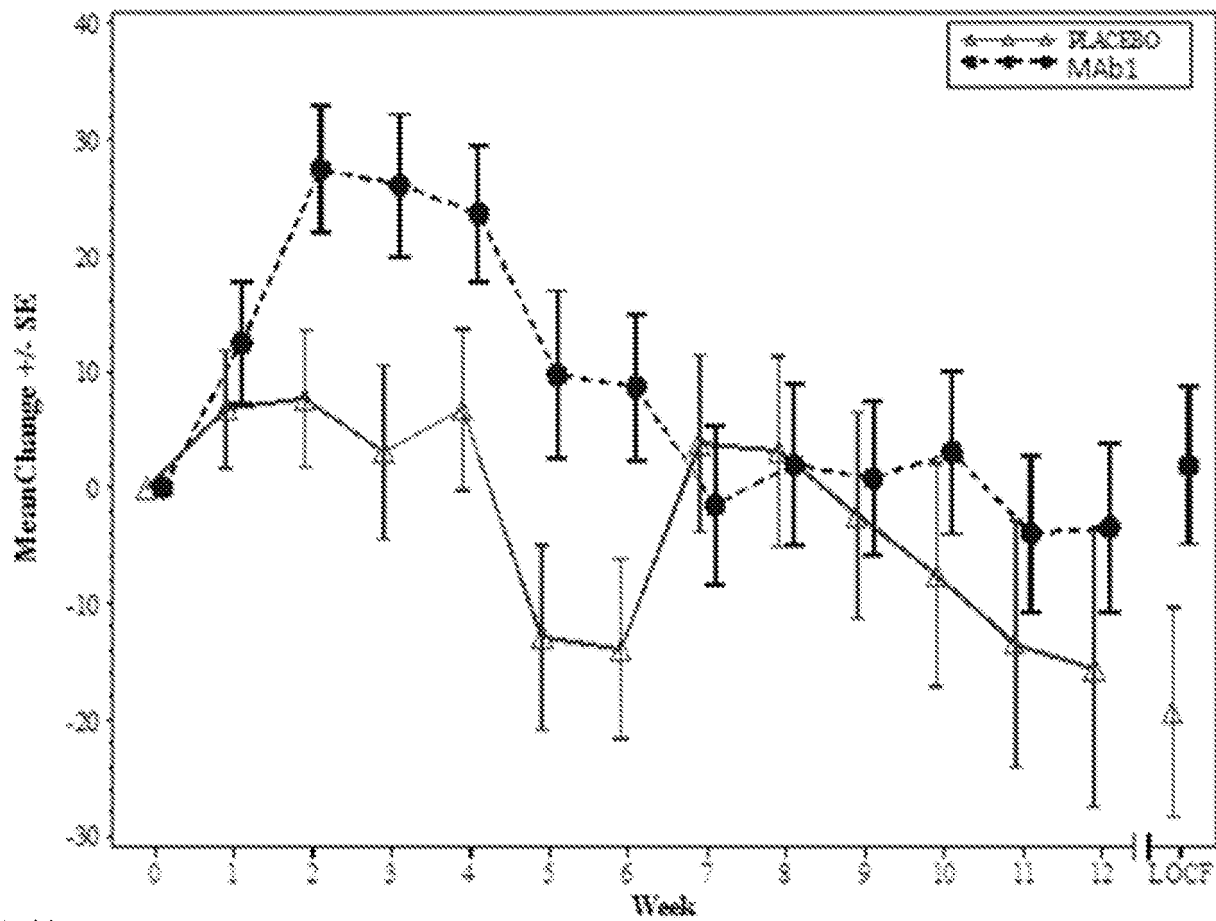

Figure 4

Albuterol use in inhalations/day

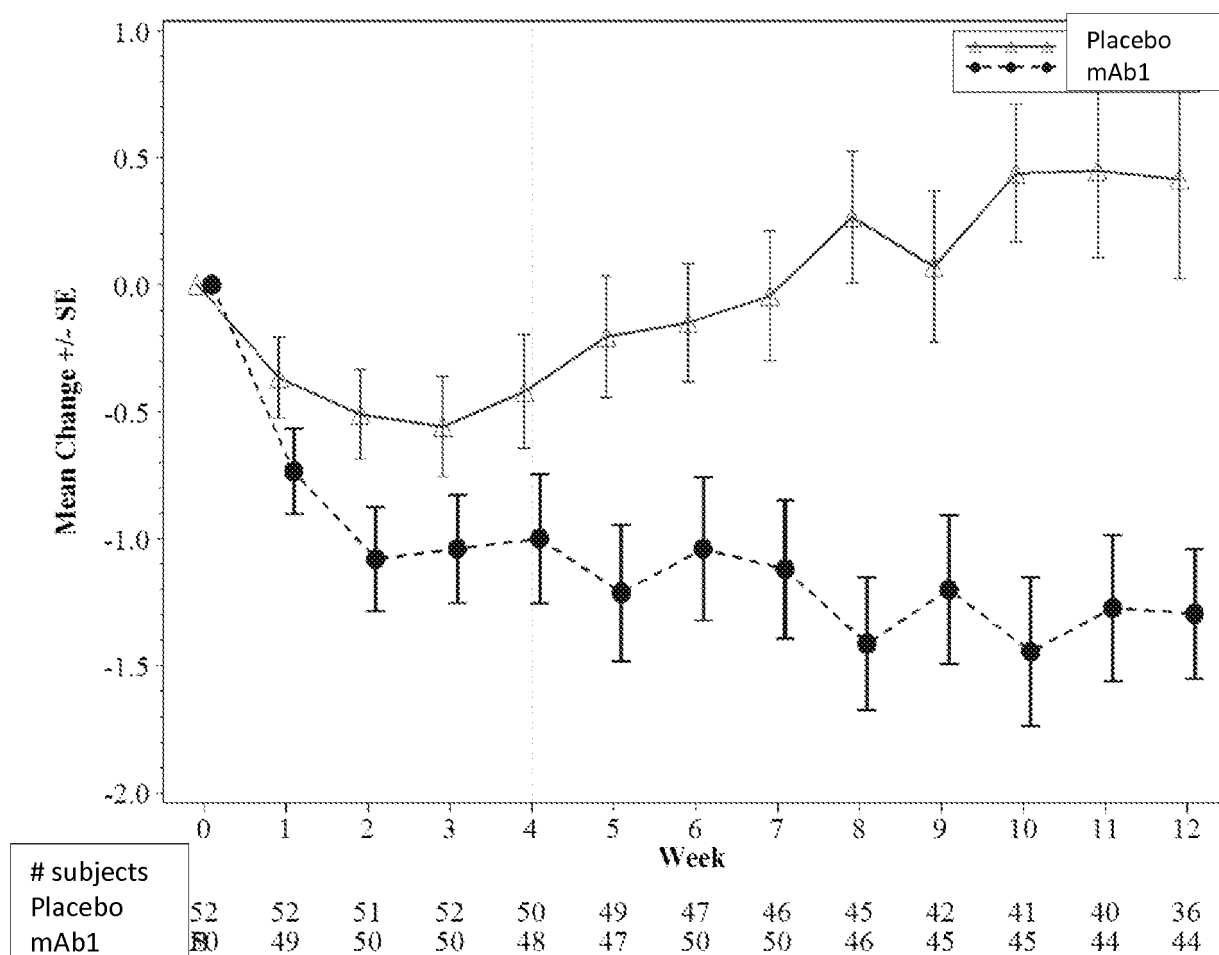

Figure 5

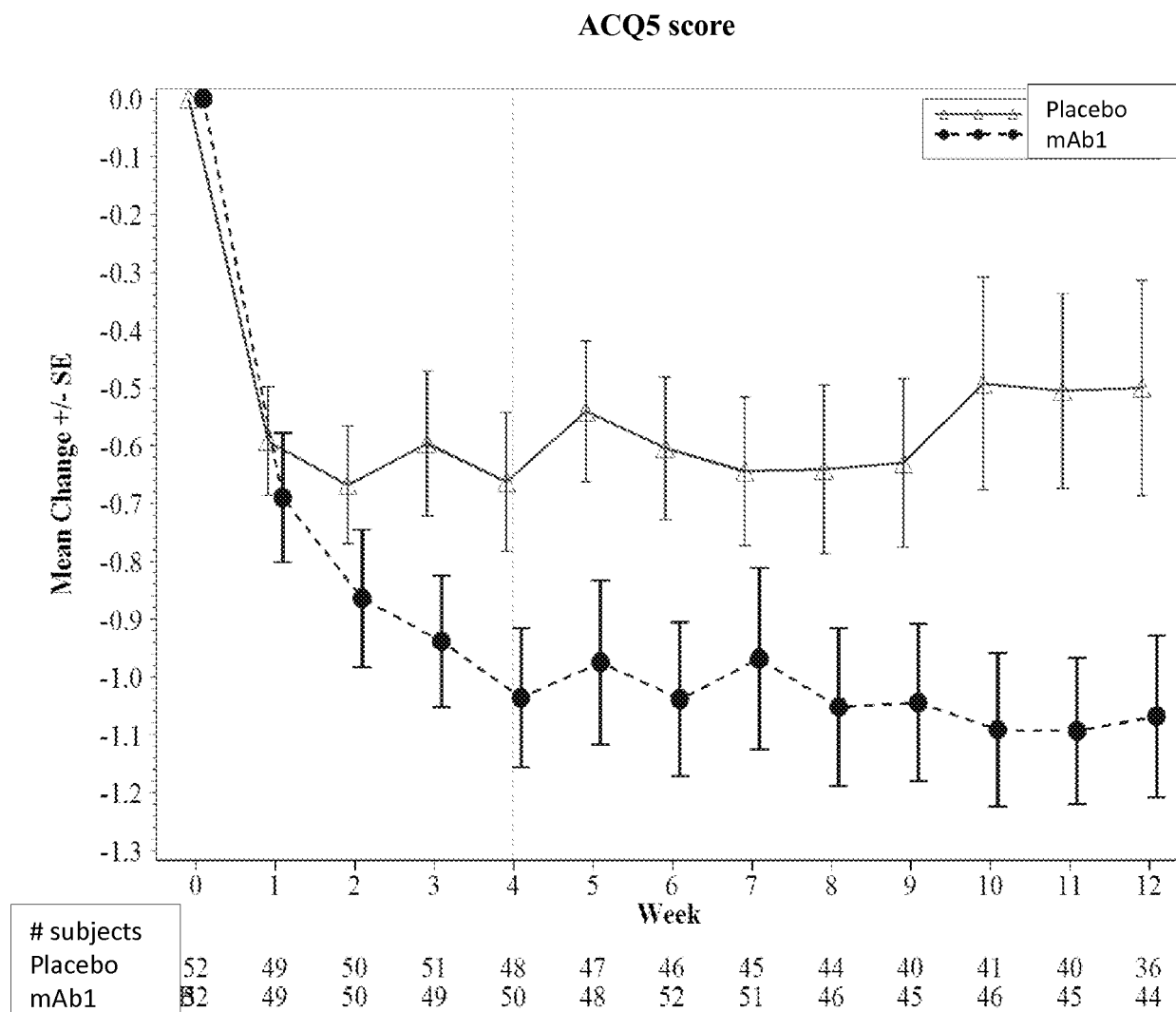

Figure 6

Nocturnal awakenings

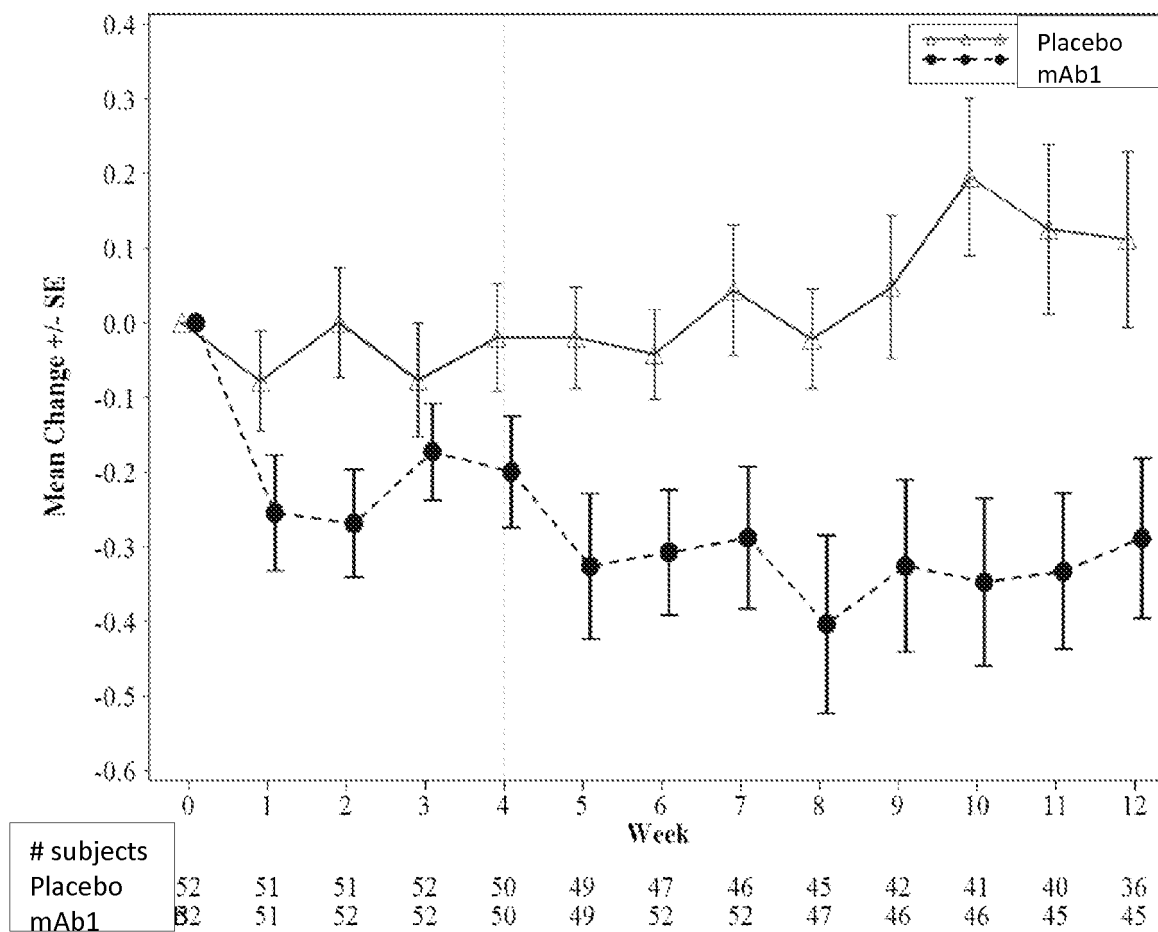

Figure 7

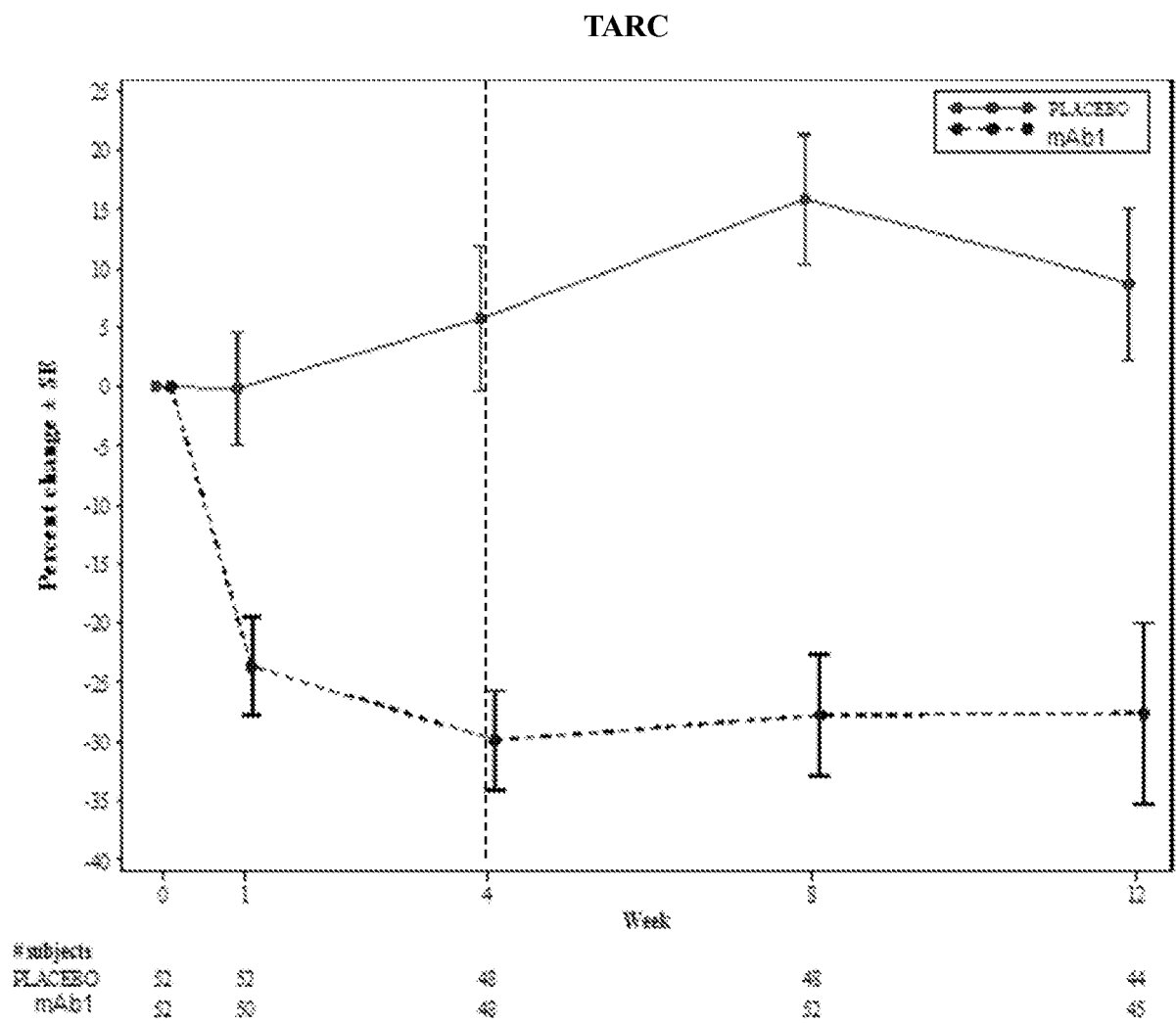

Figure 8

Eotaxin-3

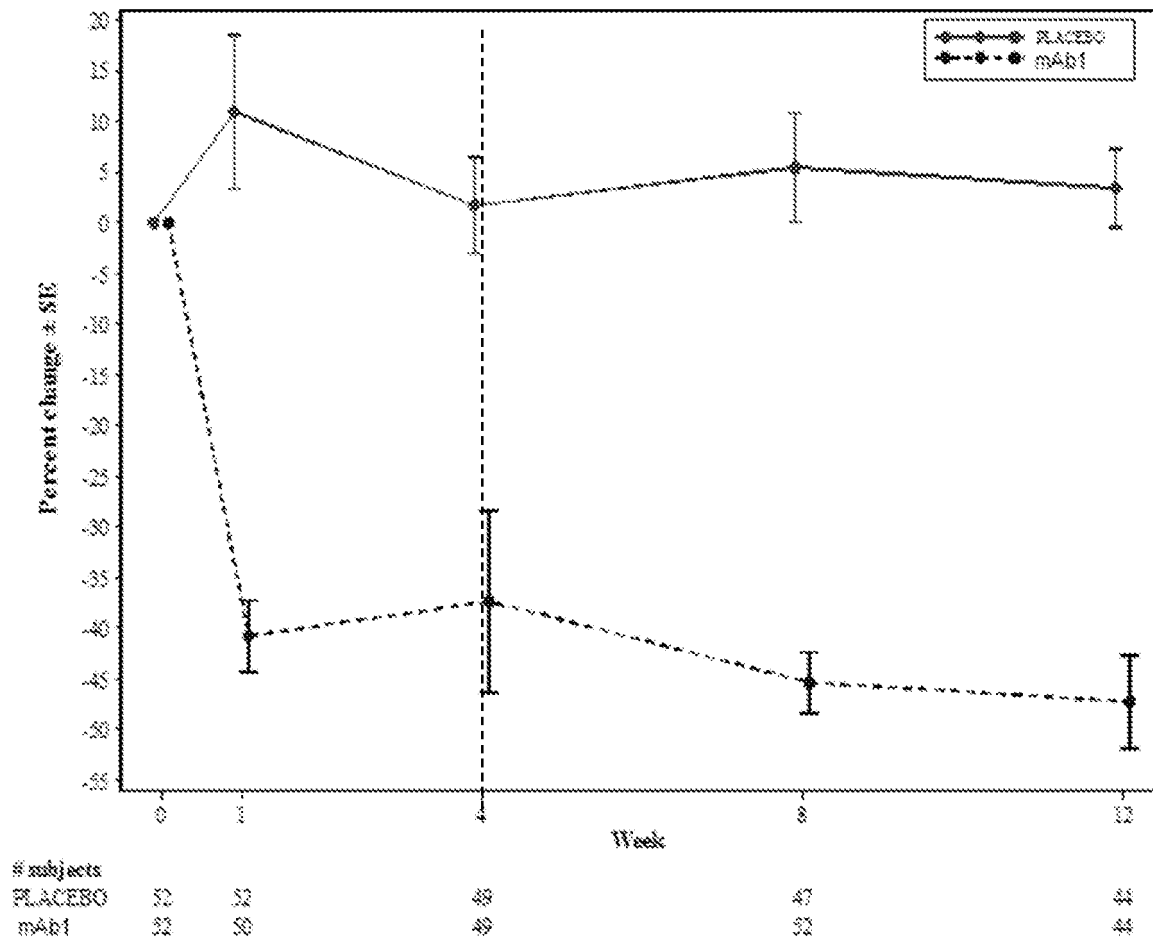

Figure 9

Total IgE

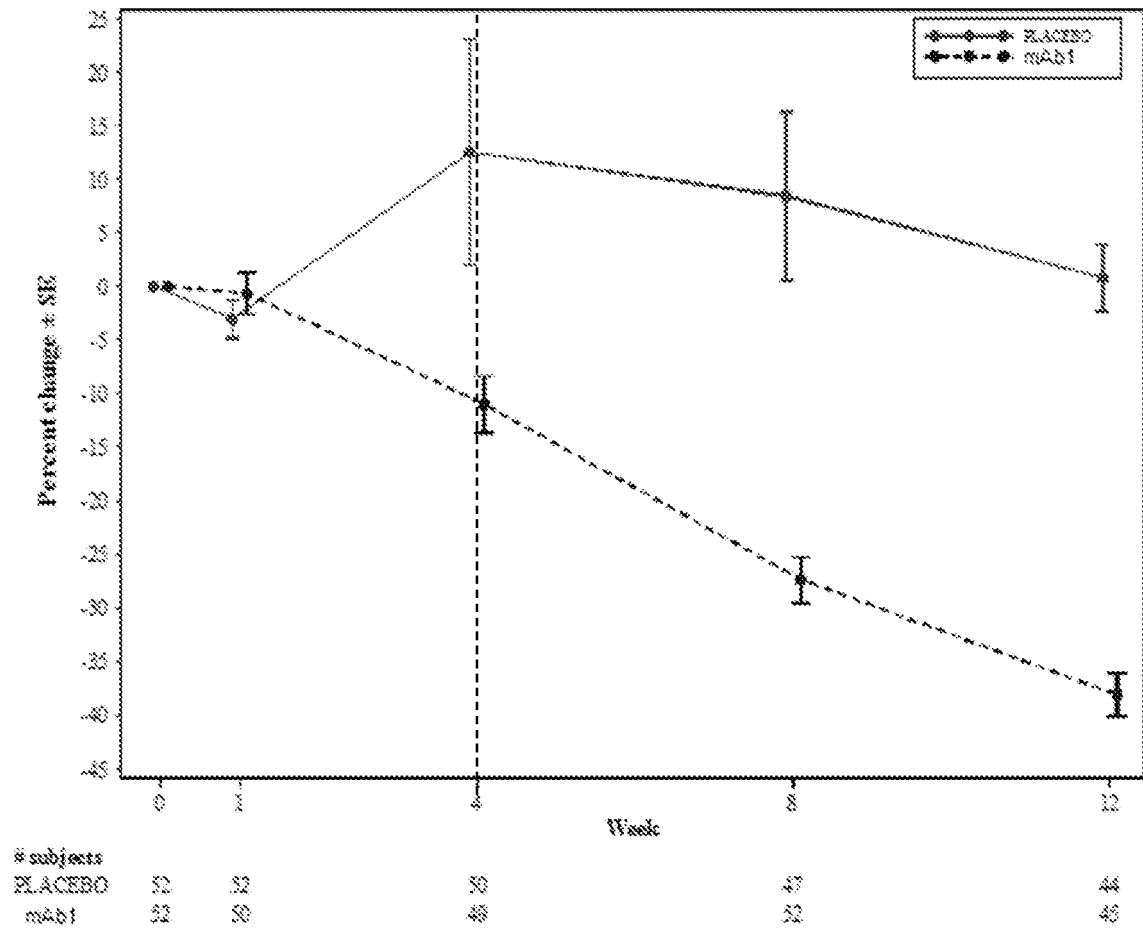

Figure 10

Periostin

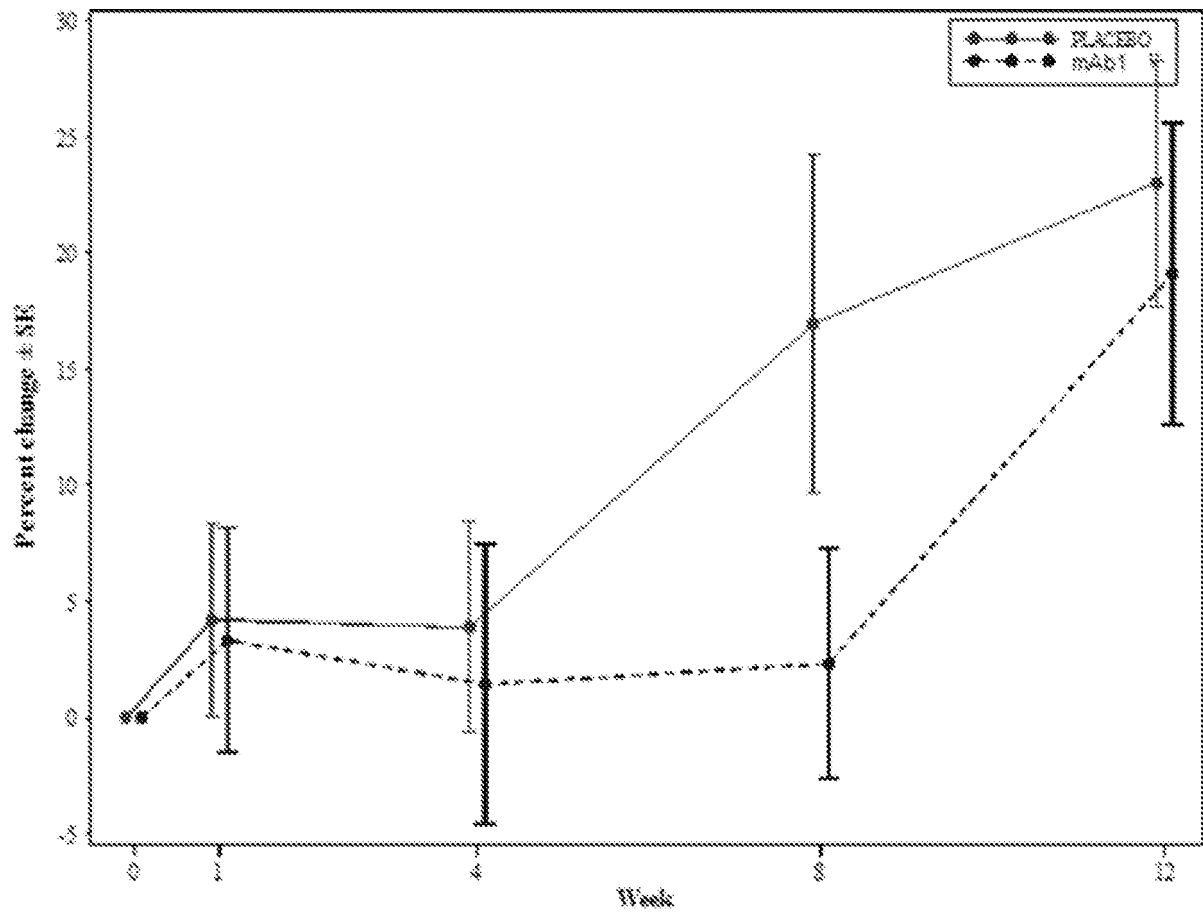

Figure 11

CEA

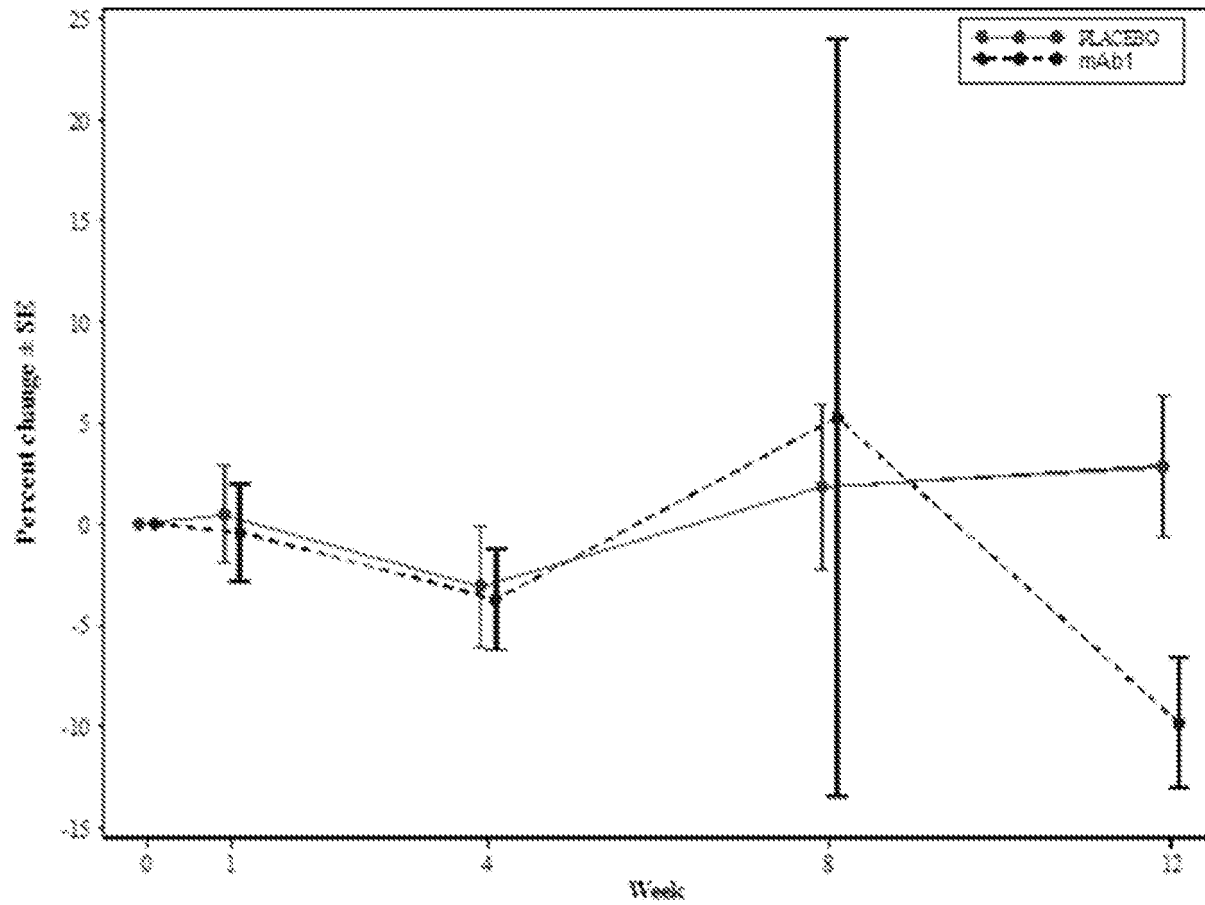

Figure 12

YKL-40

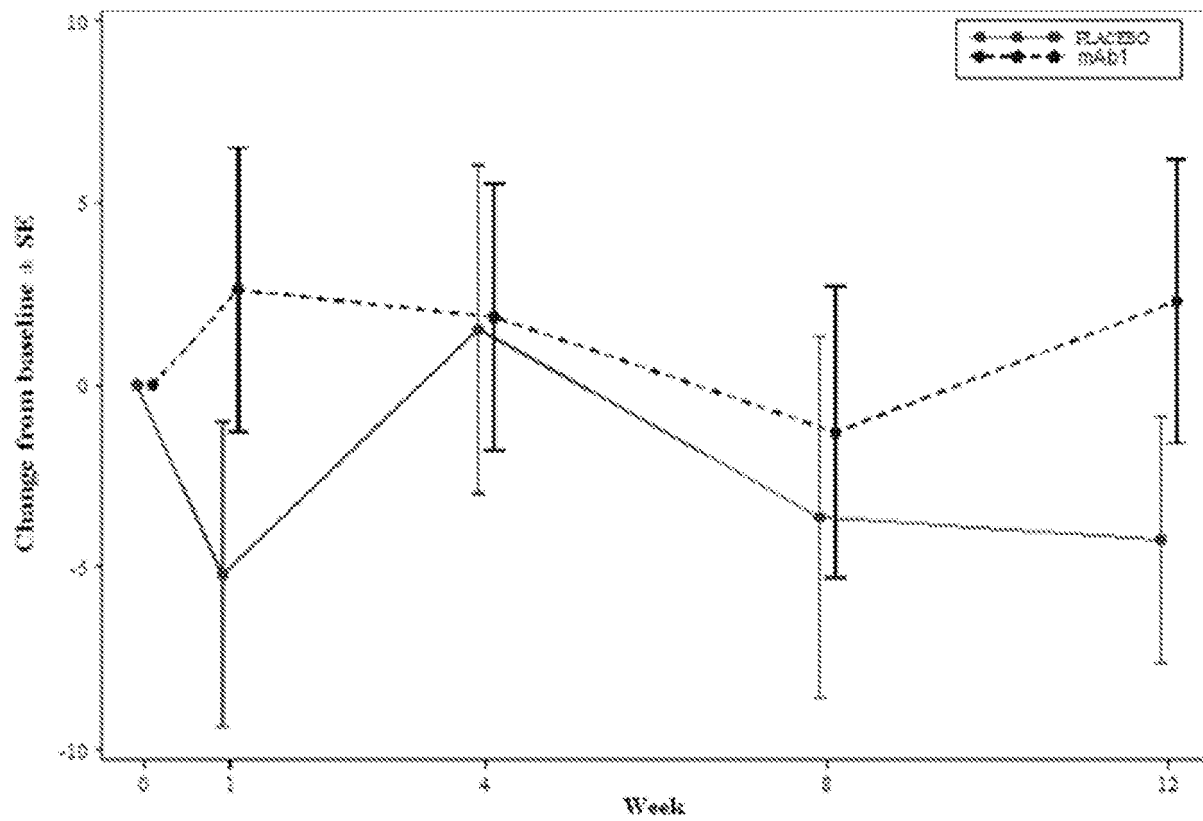

Figure 13

Blood Eosinophils

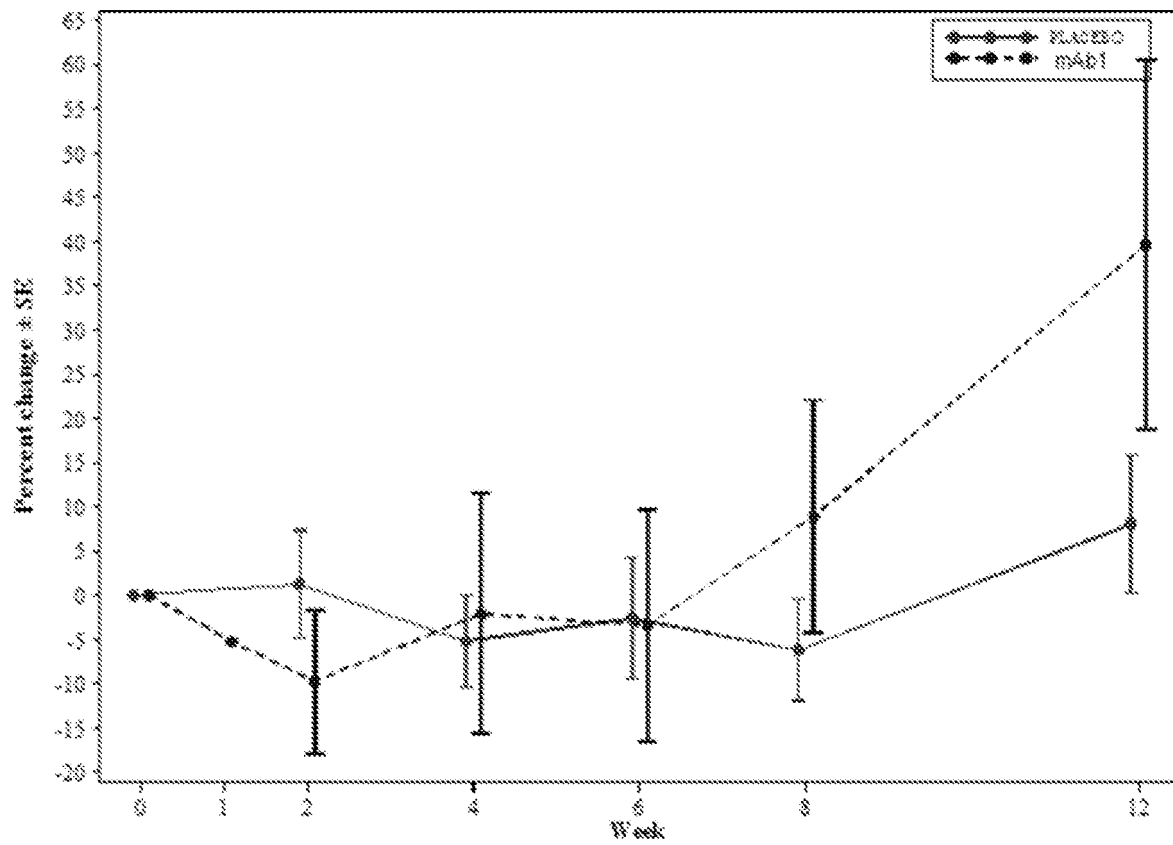

Figure 14

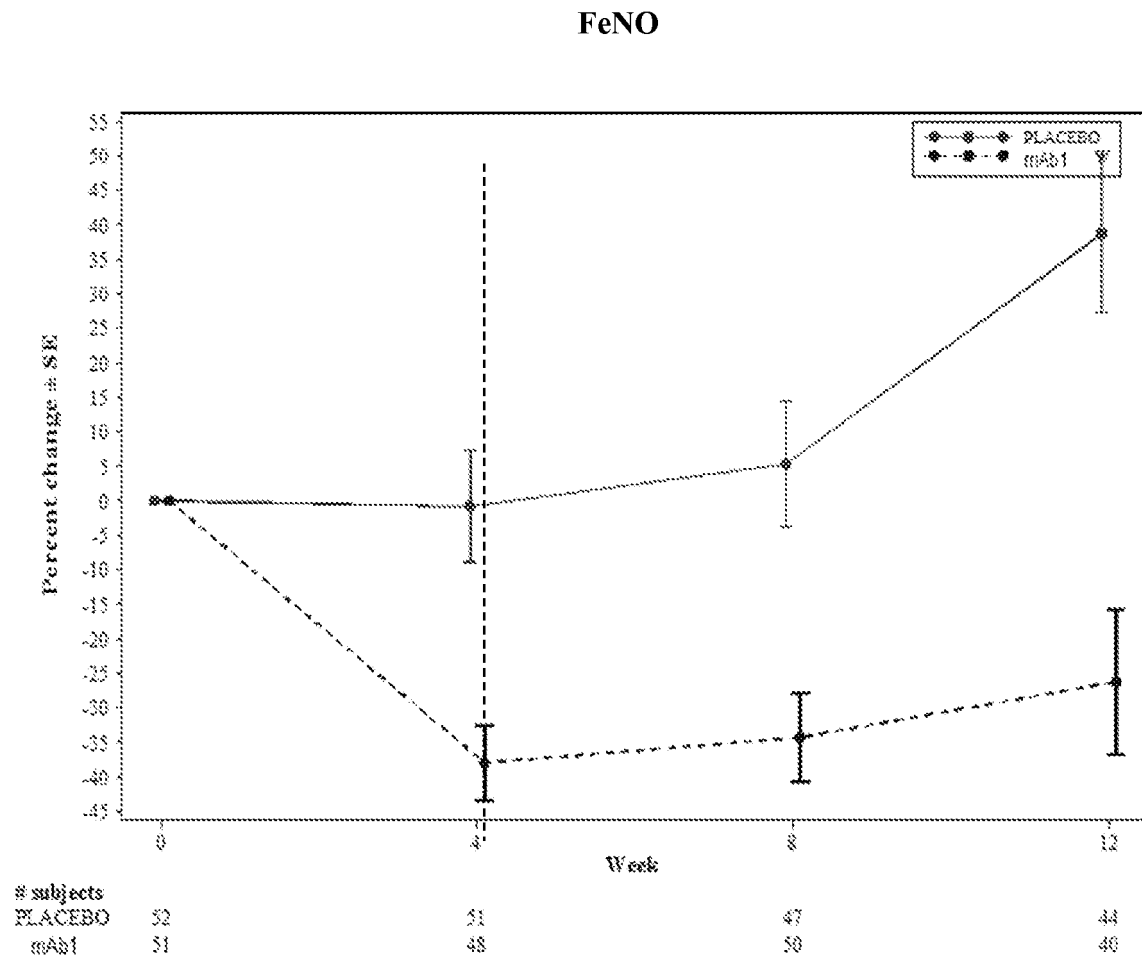

Figure 15

FEV1 vs. FeNO

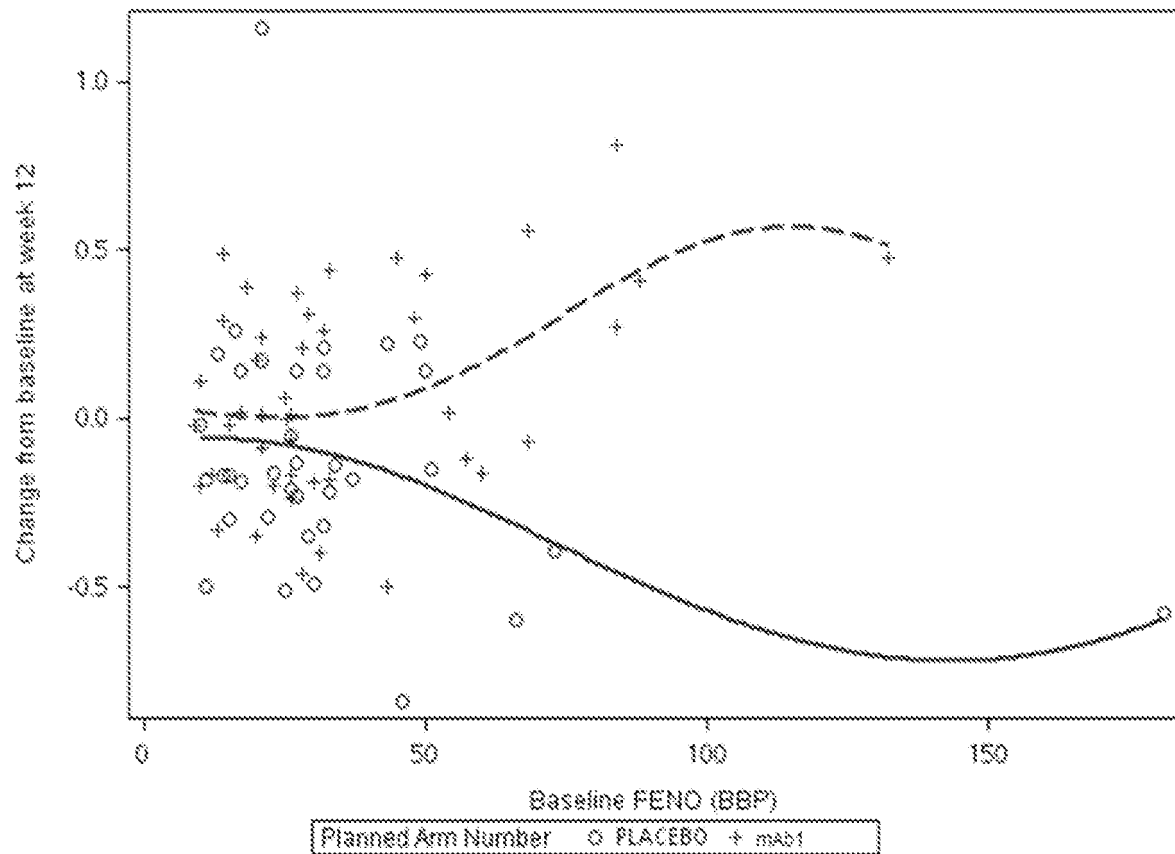

Figure 16

AM PEF vs. FeNO

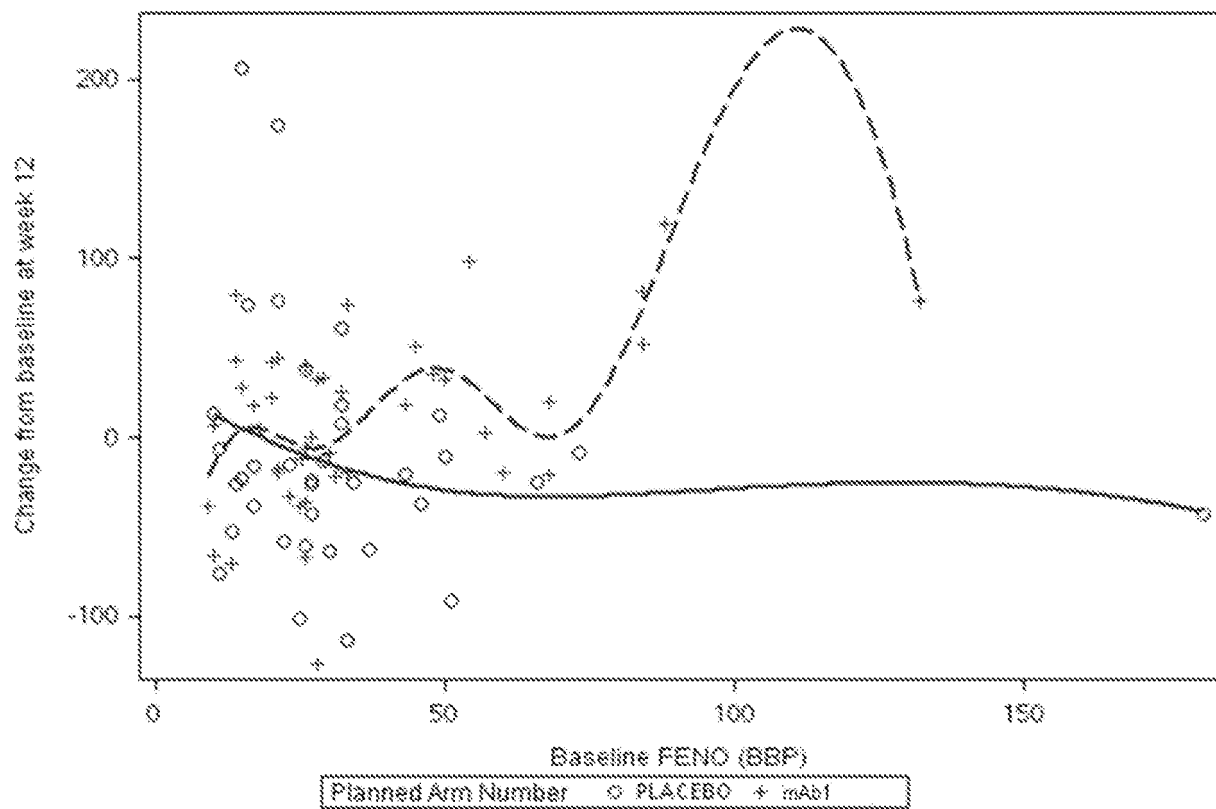

Figure 17

PM PEF vs. FeNO

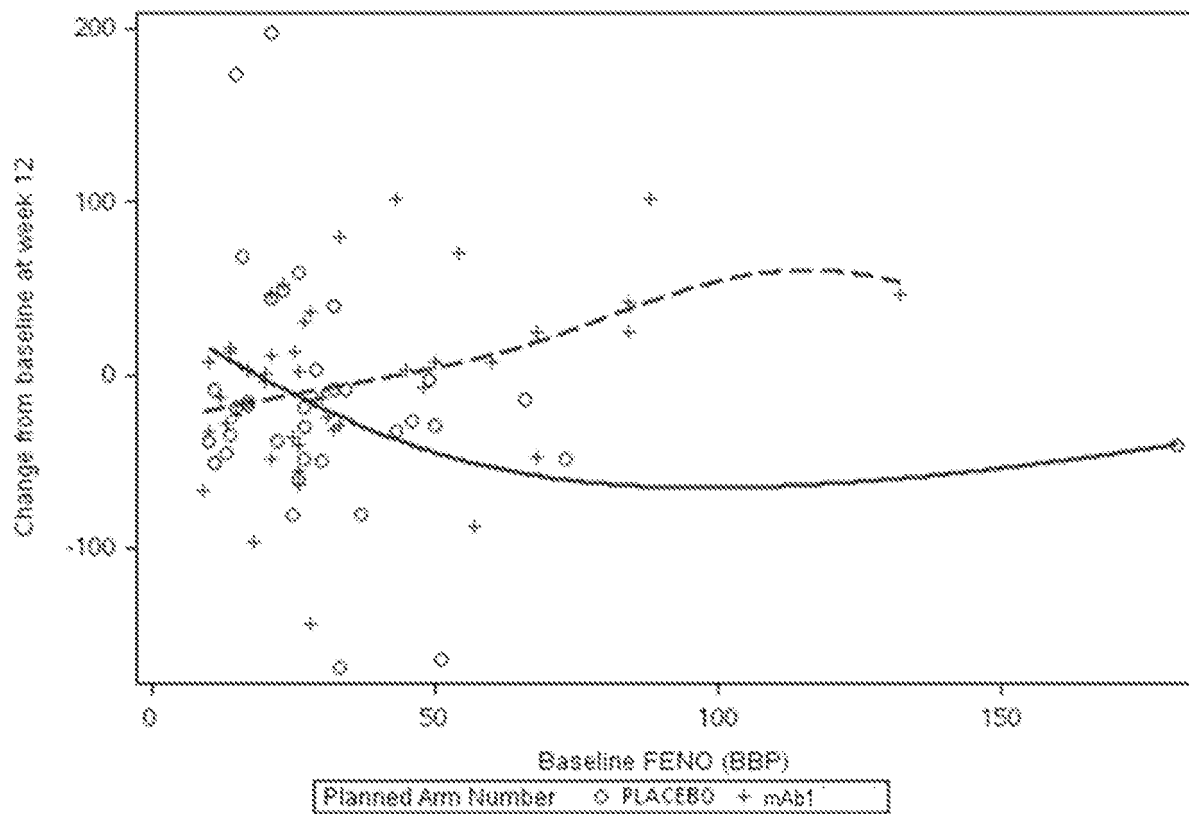

Figure 18

FEV1 vs. Blood Eosinophils

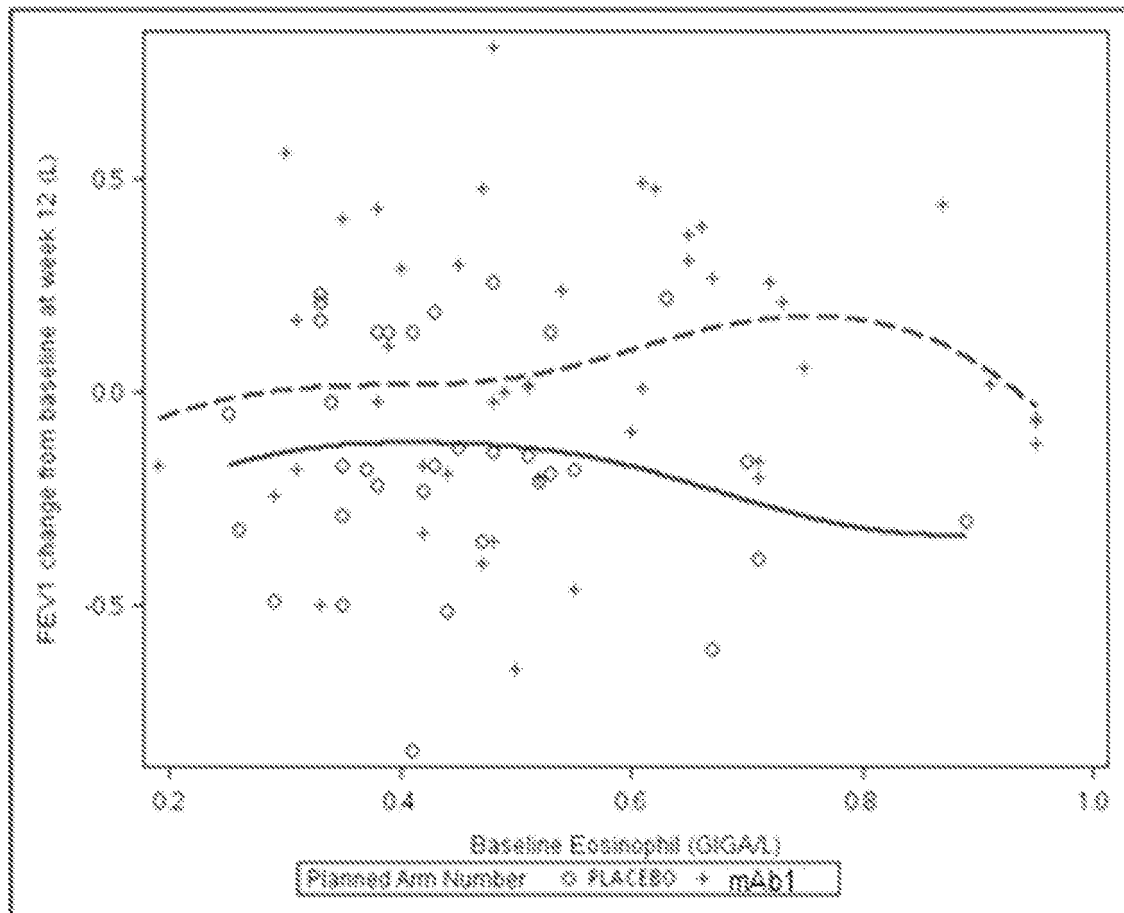

Figure 19

ACQ vs. Blood Eosinophils

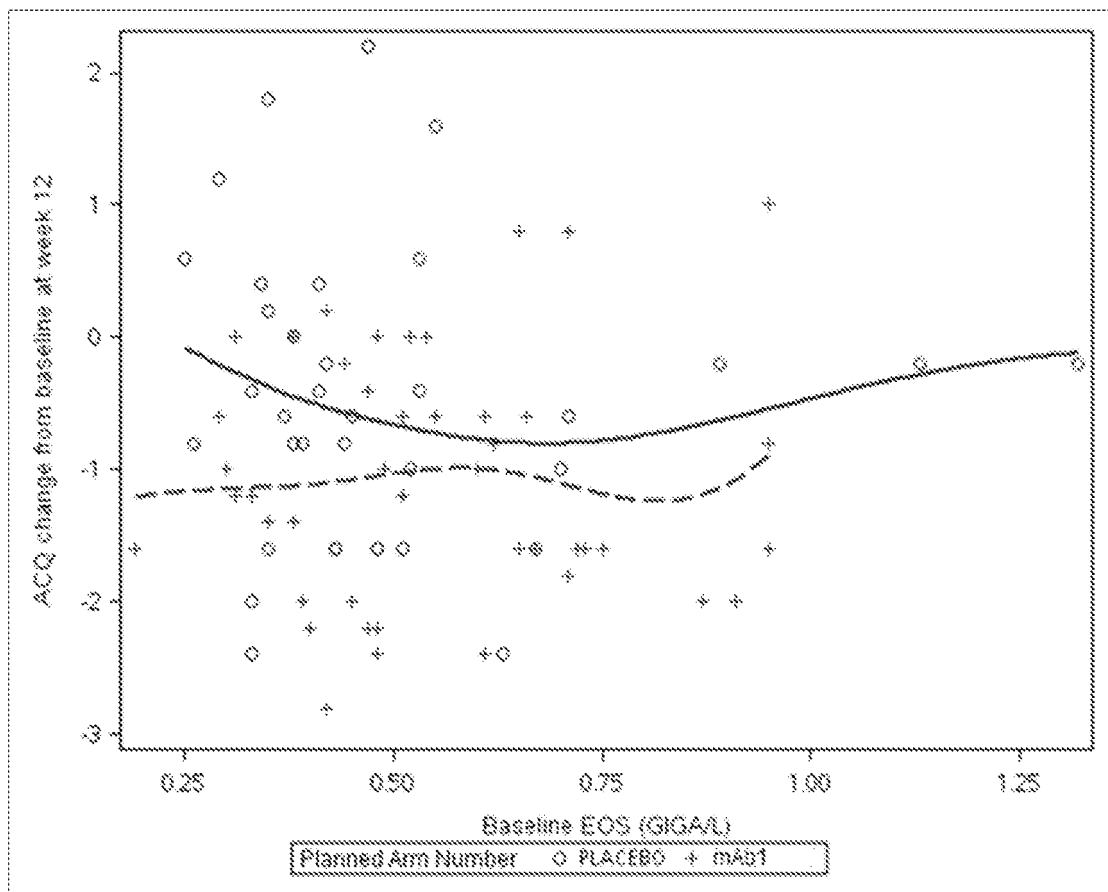

Figure 20

Albuterol use vs. Blood Eosinophils

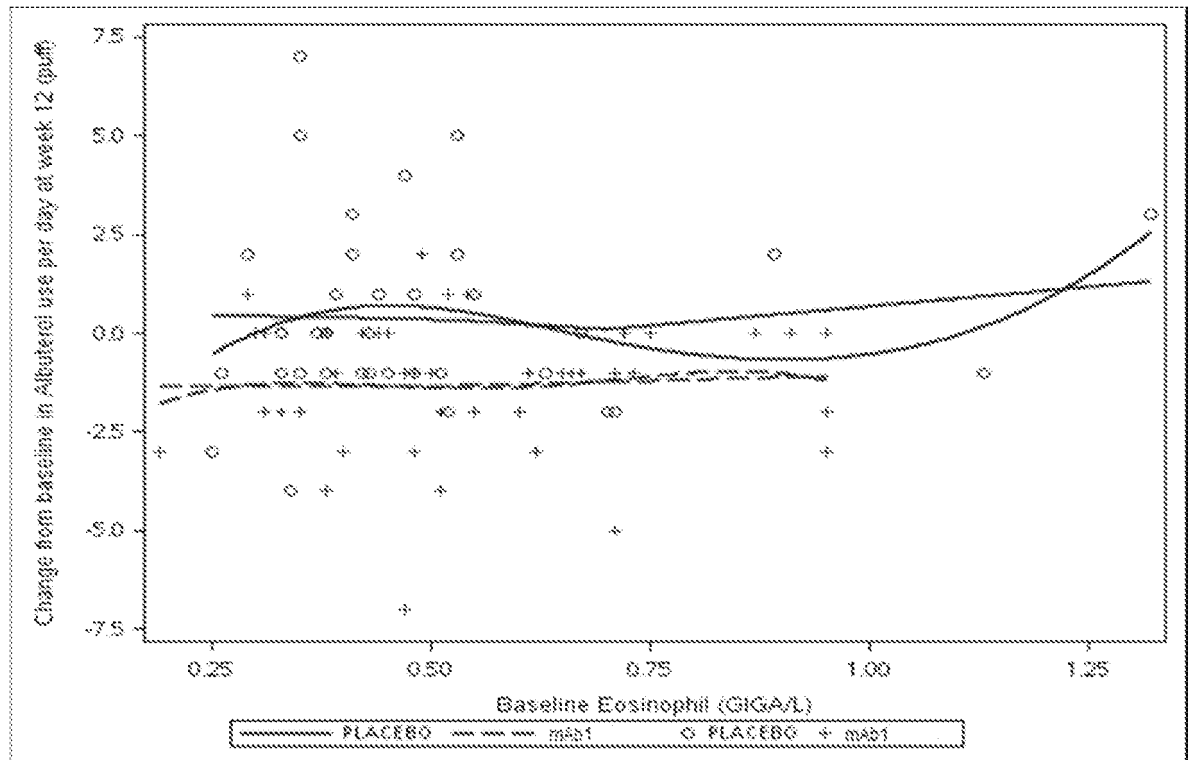

Figure 21

ACQ vs. periostin

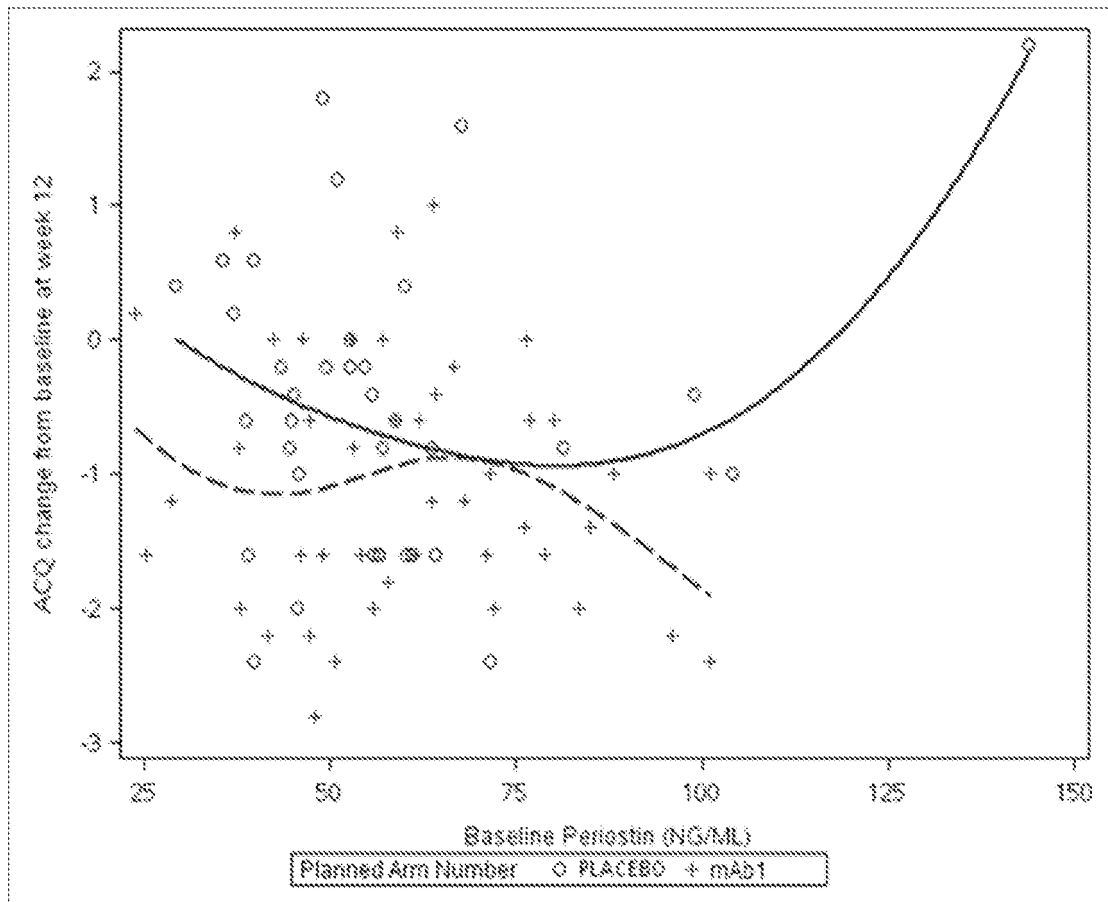

Figure 22

ACQ vs. YKL-40

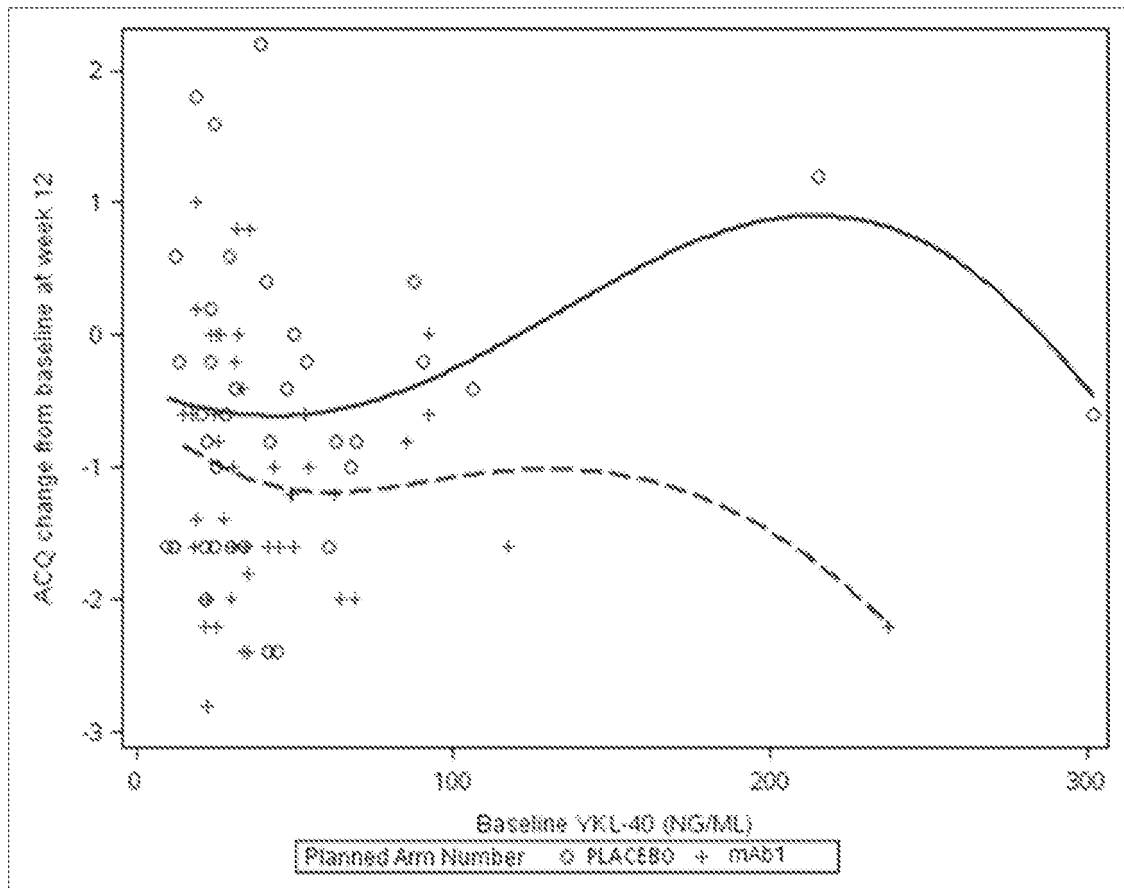

Figure 23

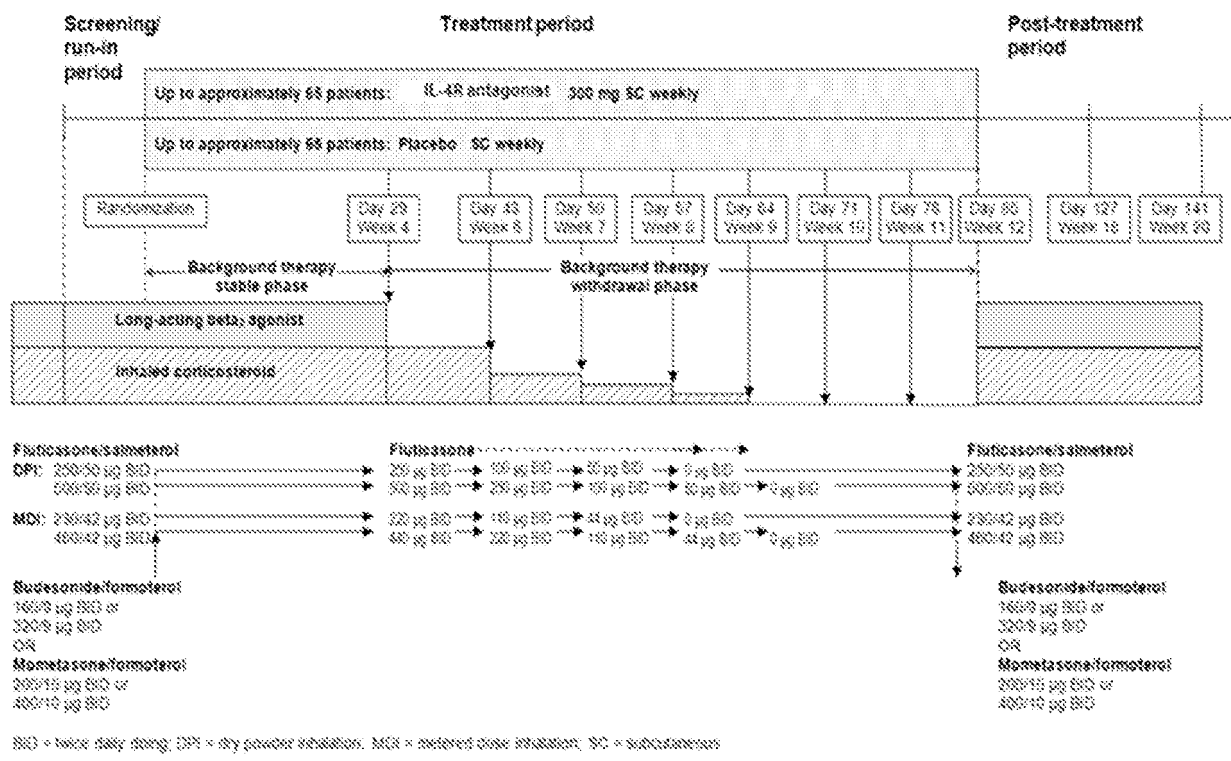

Figure 24

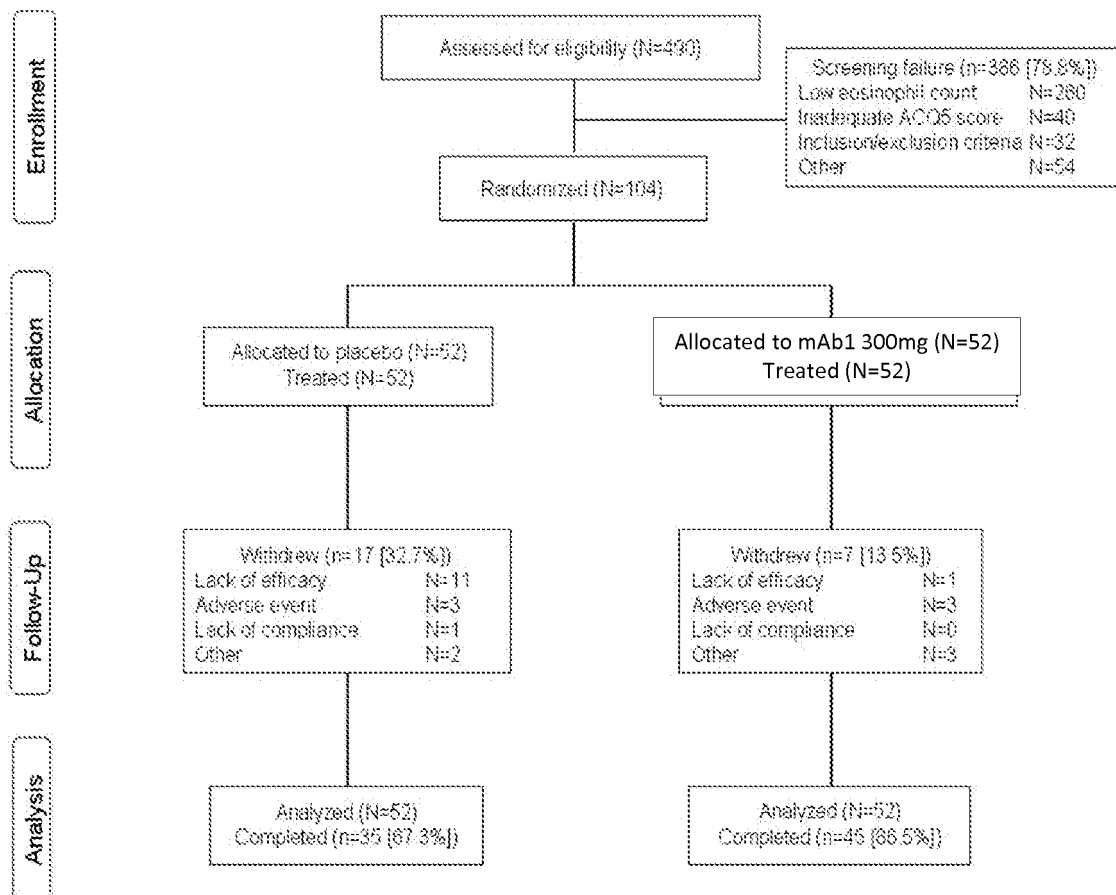

Figure 25

A) Morning Asthma Symptoms

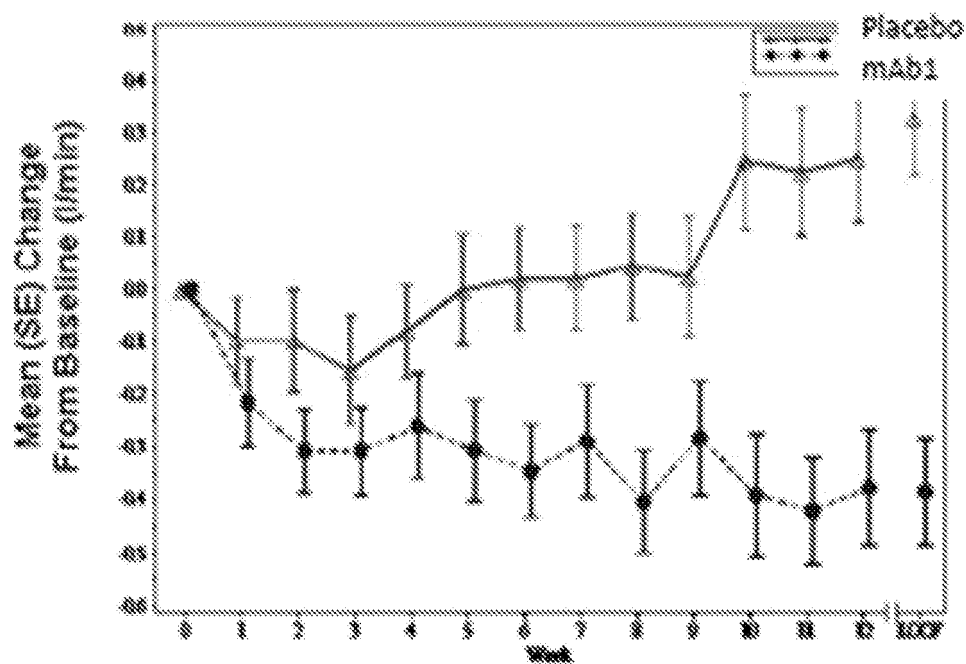

Figure 26A

B) Evening Asthma Symptoms

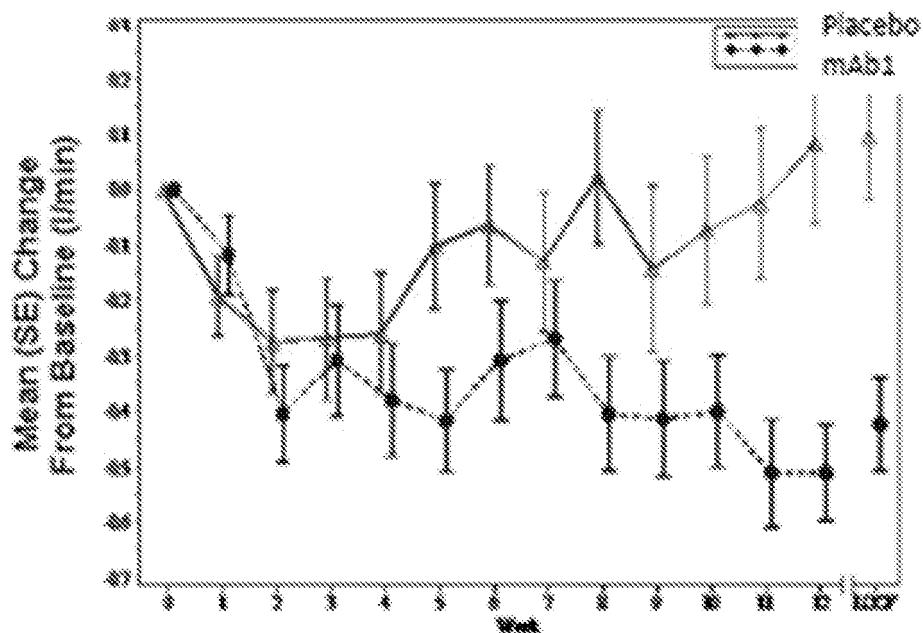

Figure 26B

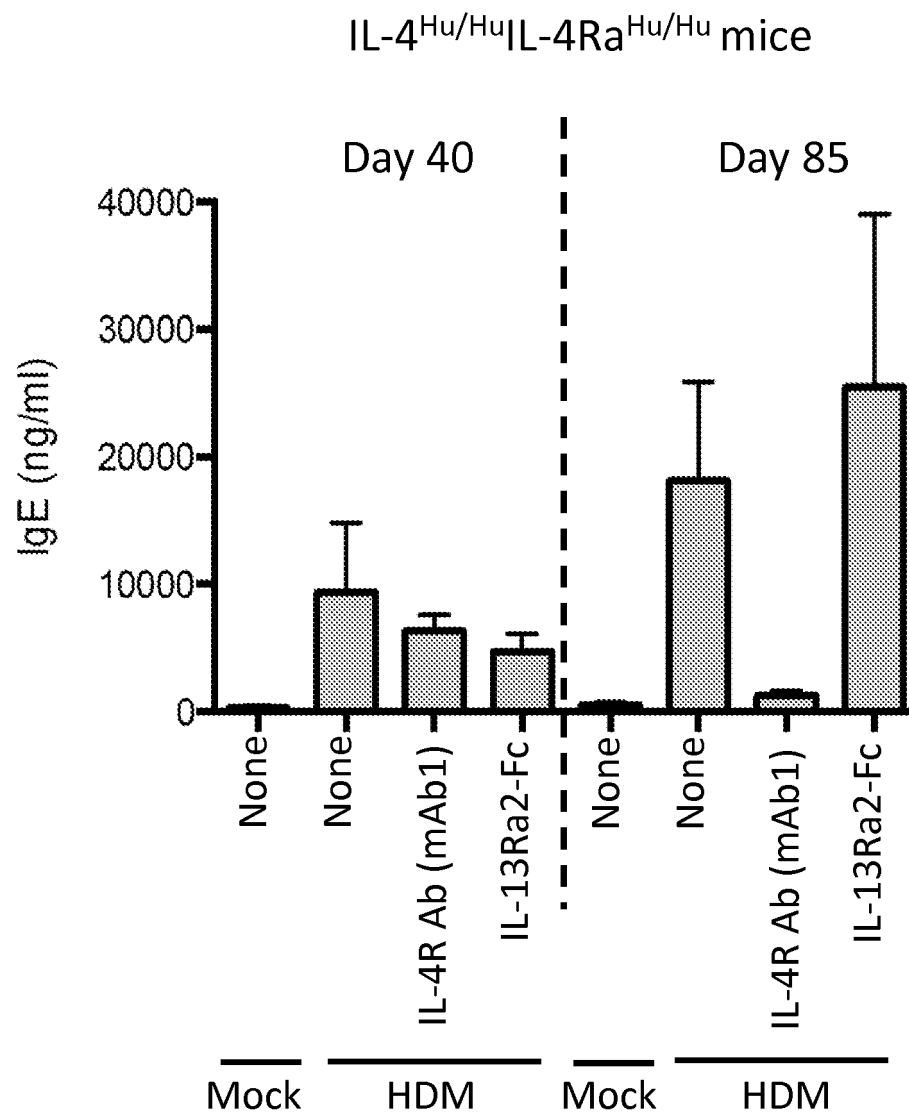

Figure 27

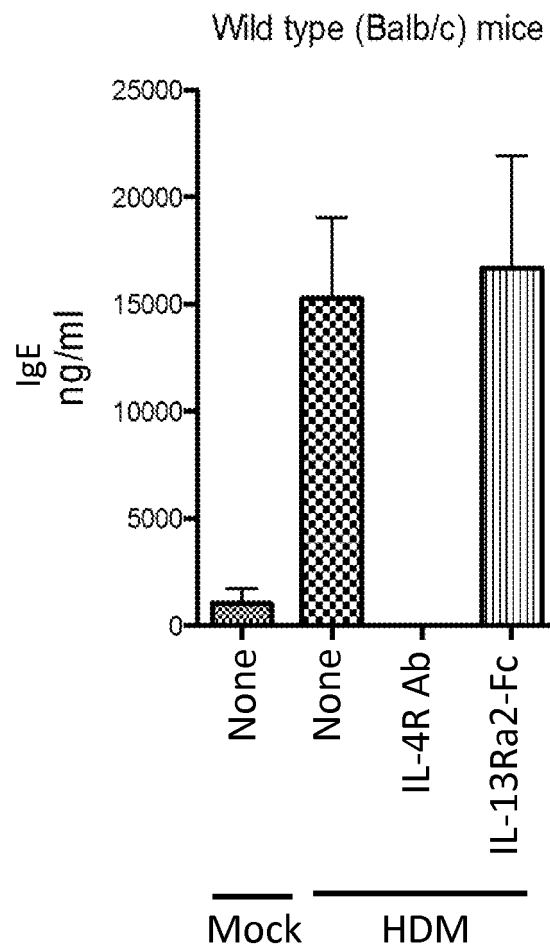

Figure 28

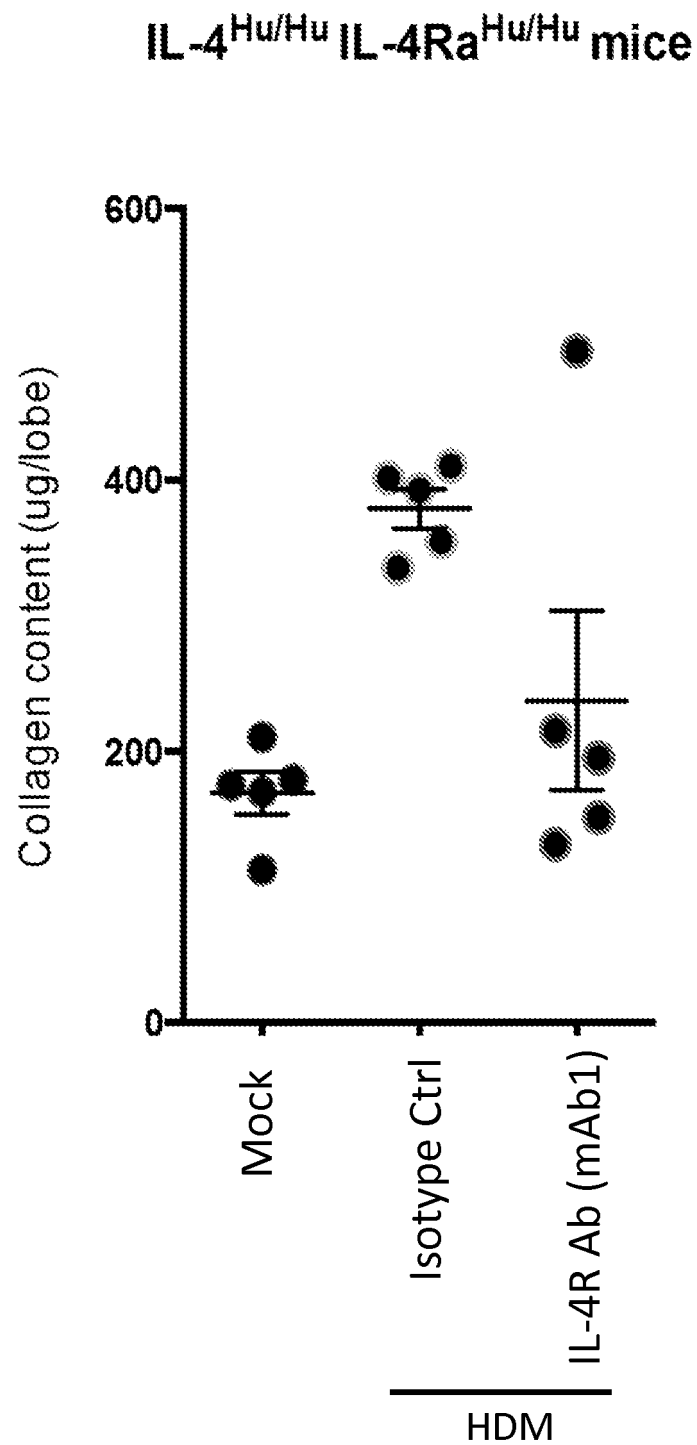

Figure 29

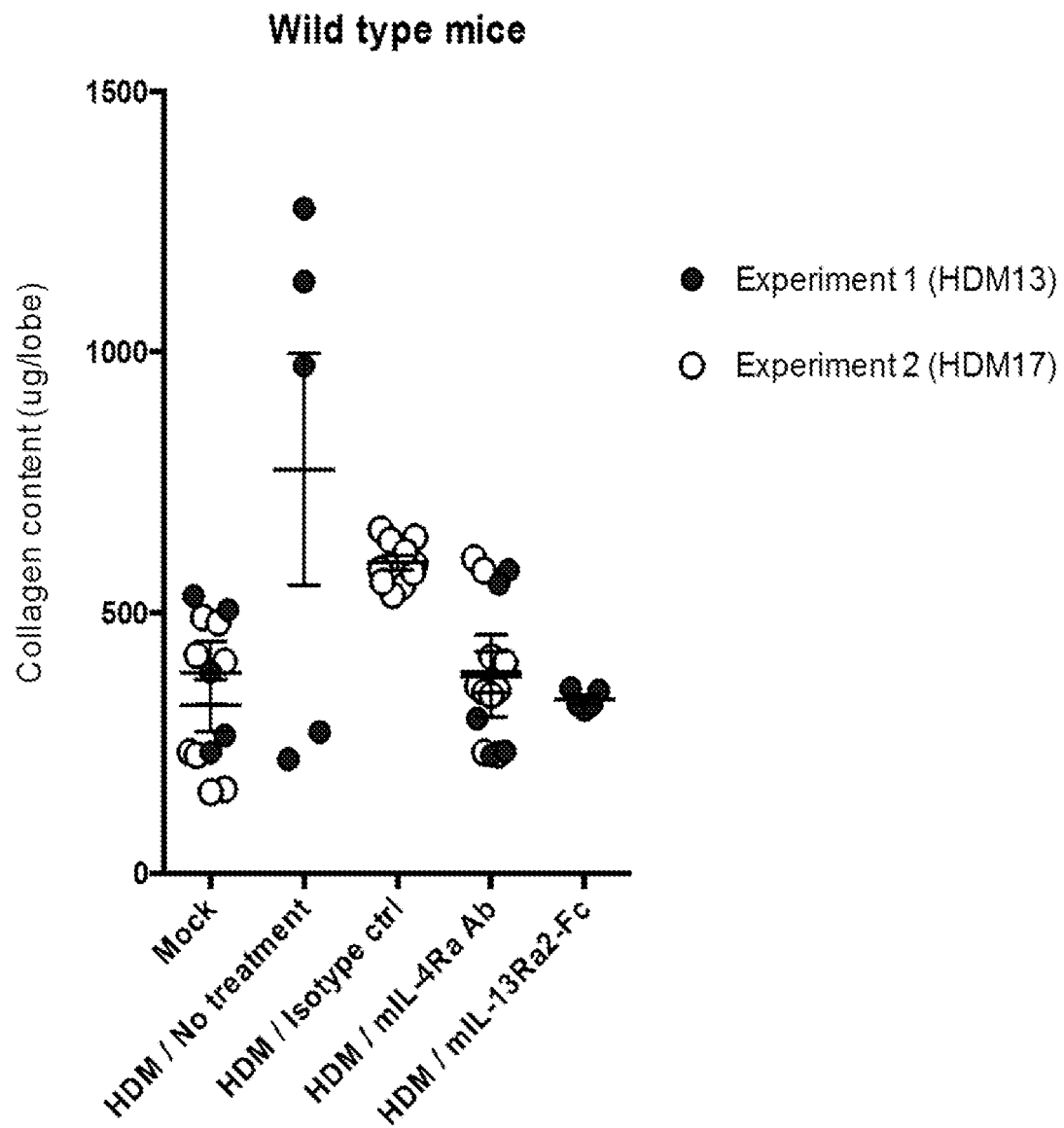

Figure 30

IL-4^{Hu/Hu} IL-4Ra^{Hu/Hu} mice

Figure 31A.

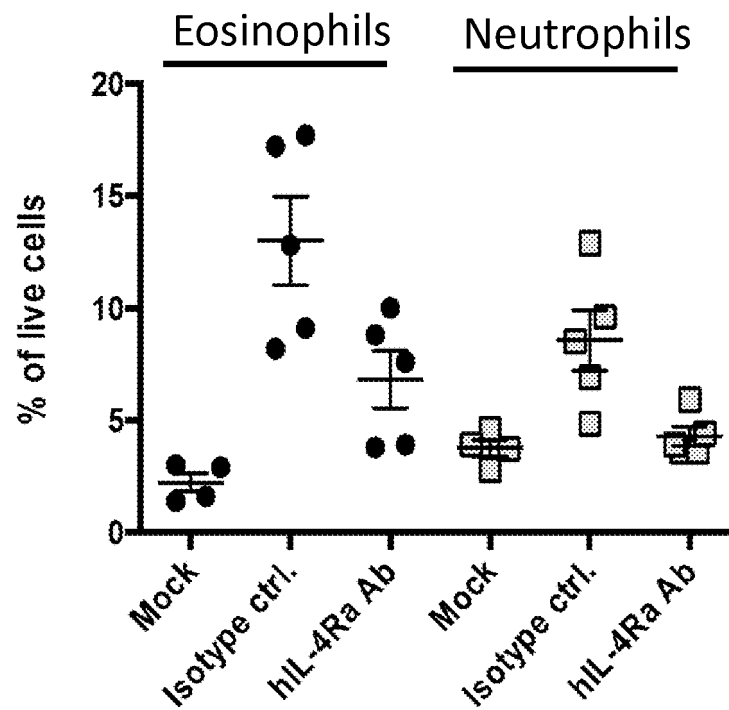

Figure 31B.

