

**BASE OF SKULL
MENINGIOMA**

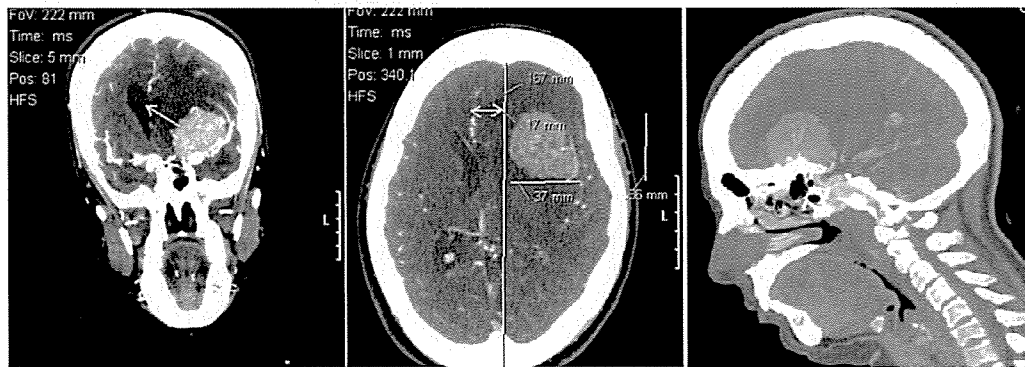

FIG. 1A

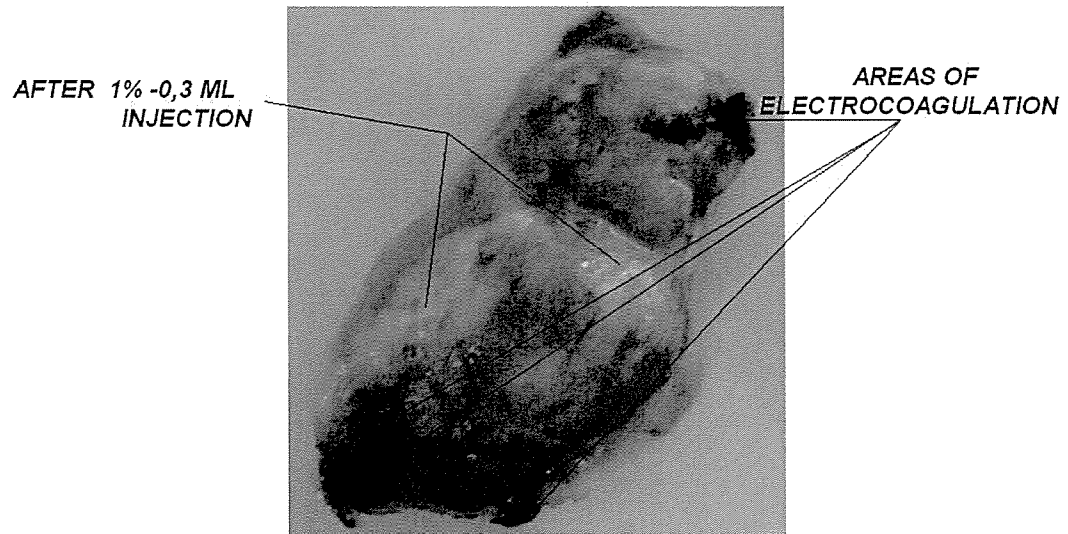

FIG. 1B

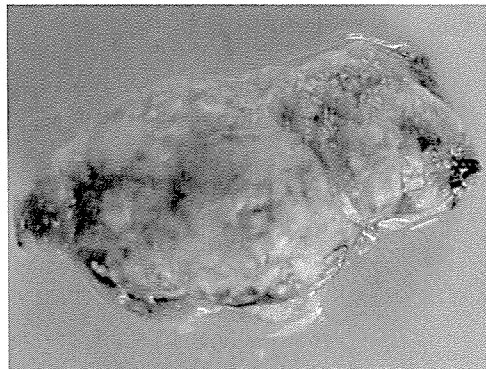

FIG. 1C

EXCISED MENINGIOMA



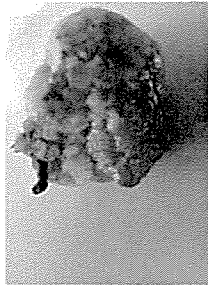

*MENINGIOMA AFTER
INJECTION*

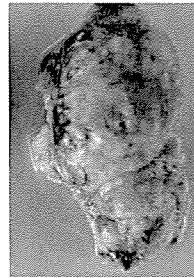

FIG. 1D