1/26

FIG. 1A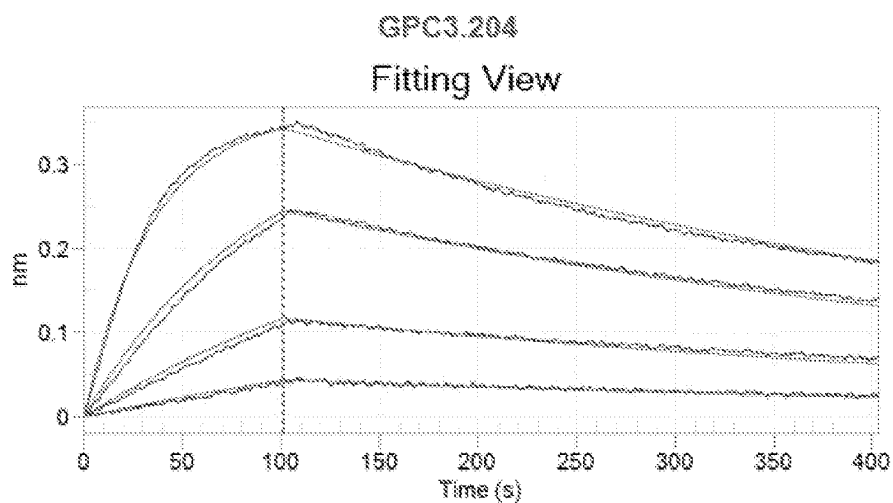 **FIG. 1B**

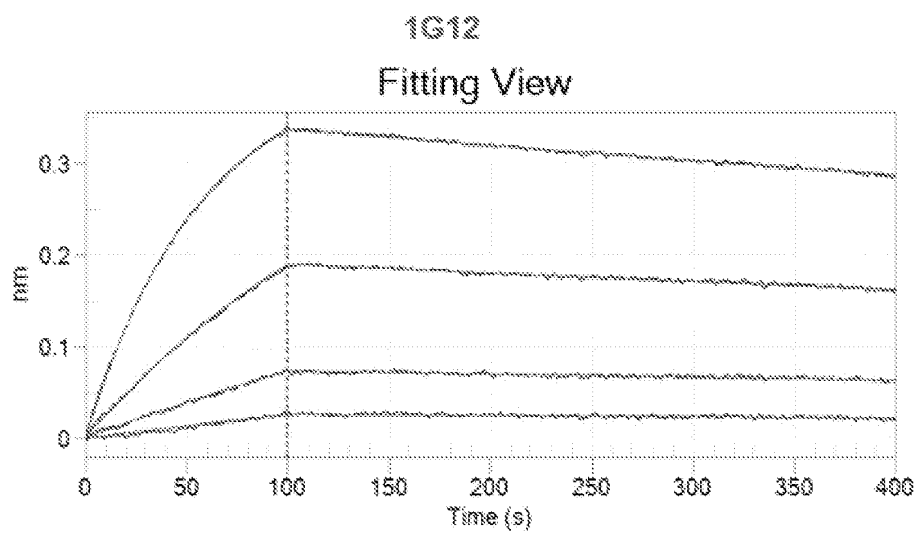

2/26

FIG. 1C

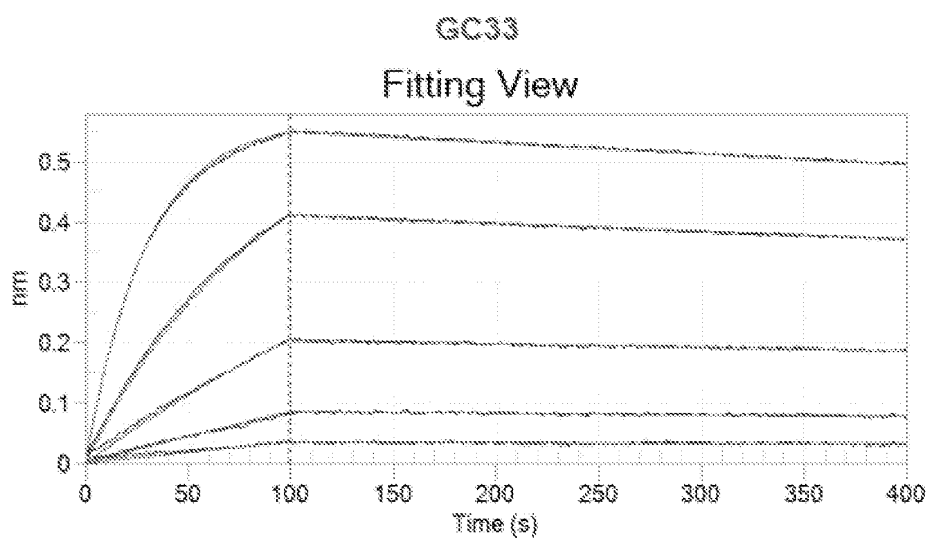

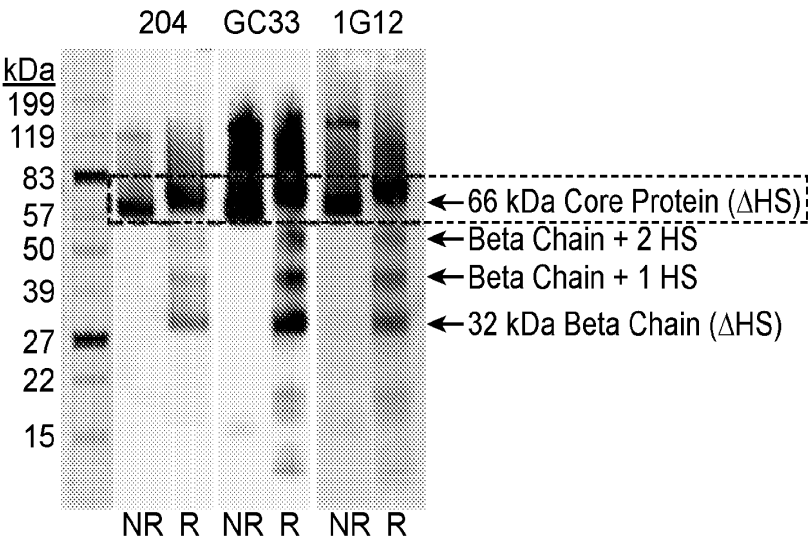

FIG. 2A

FIG. 2B



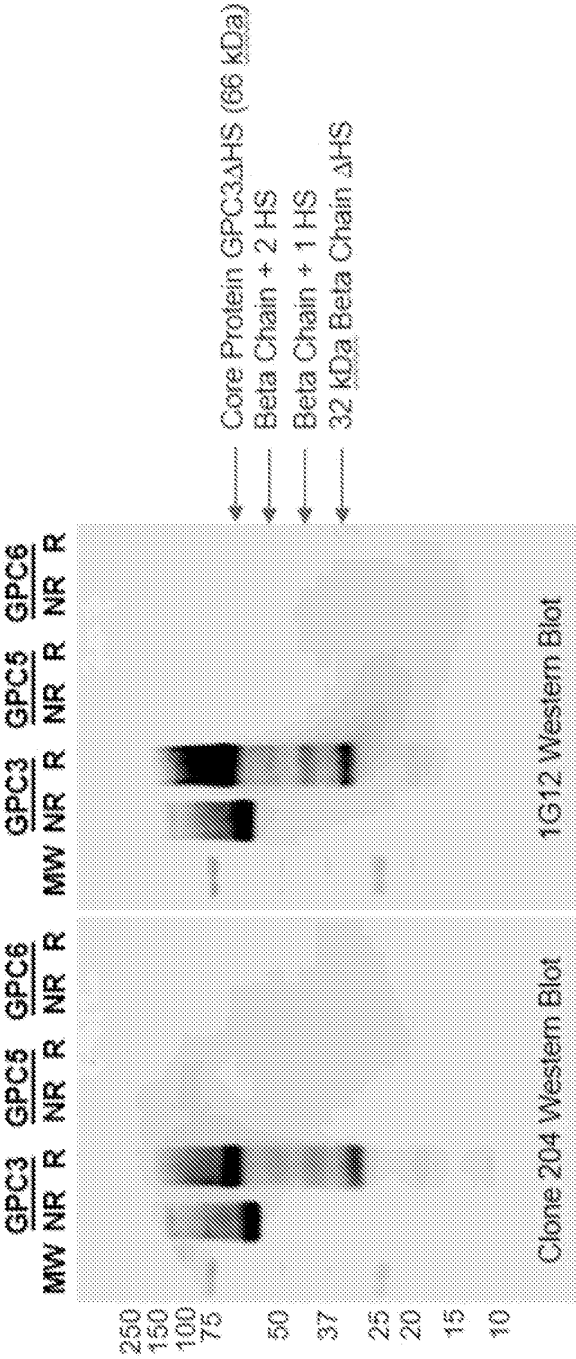

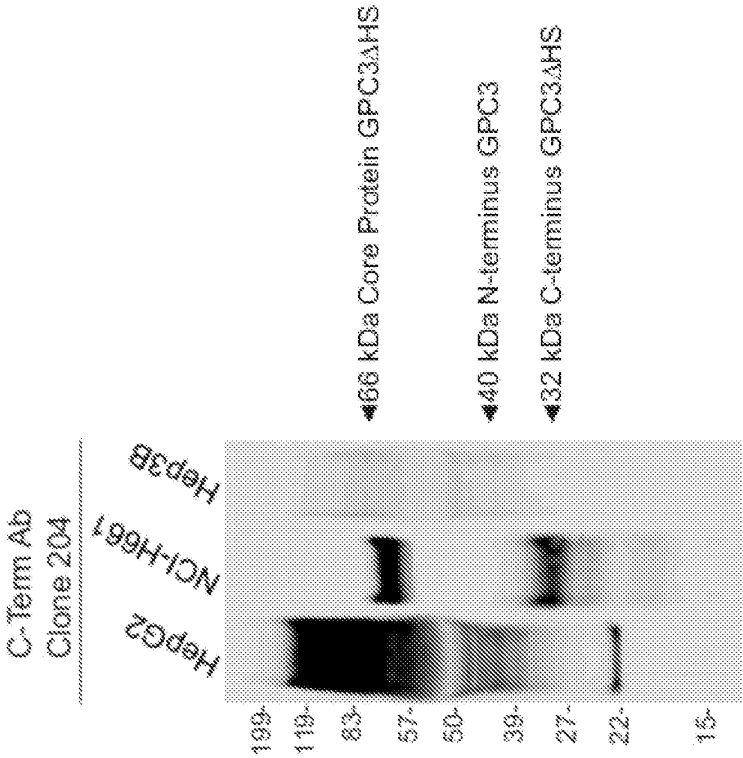

FIG. 3

FIG. 4

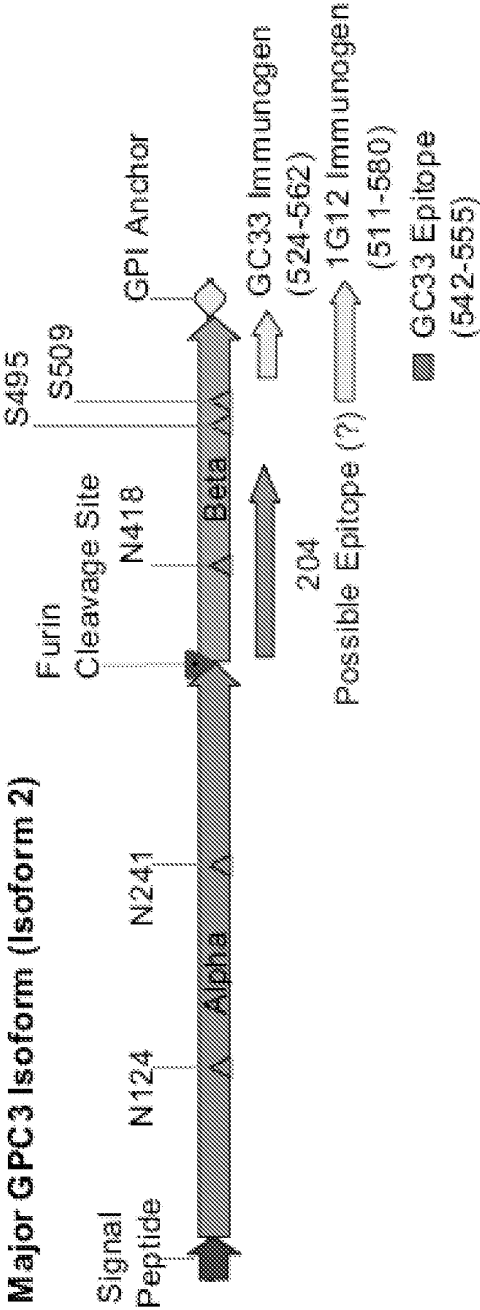

FIG. 5



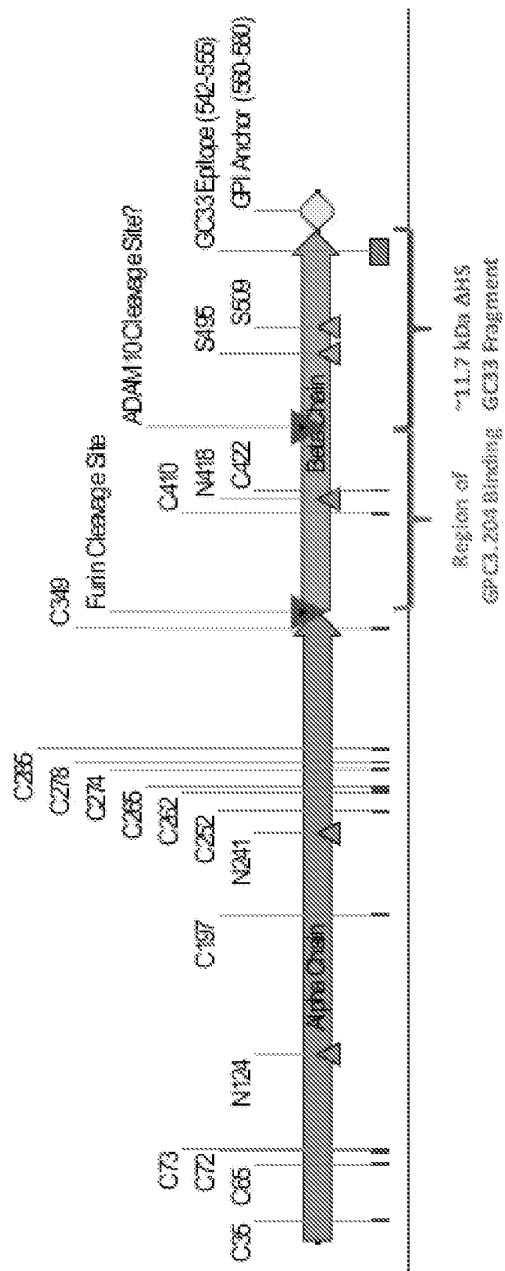

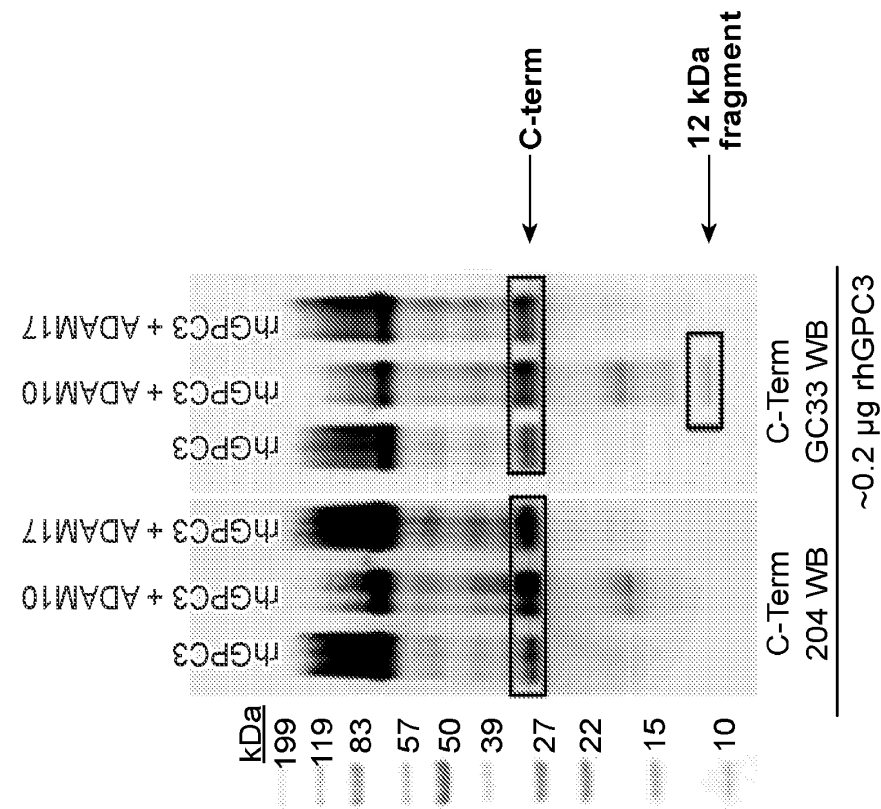

FIG. 6B

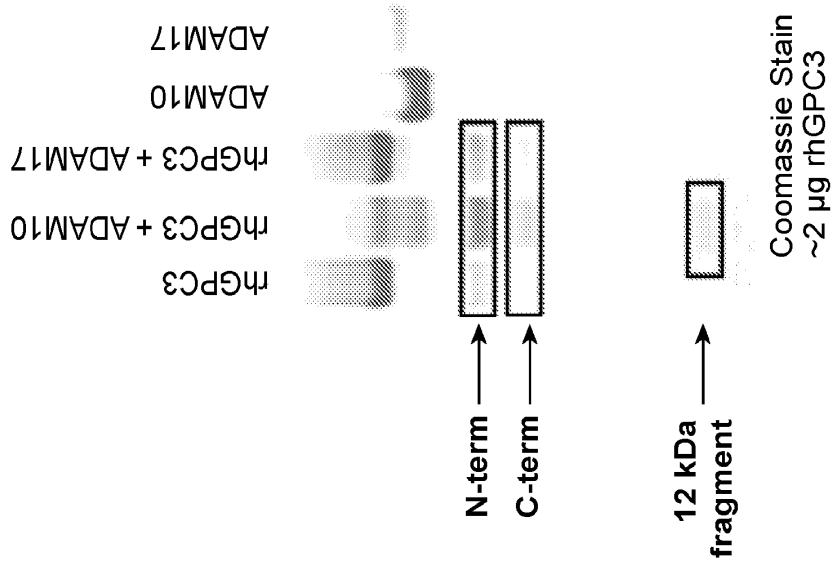

FIG. 6A

FIG. 7

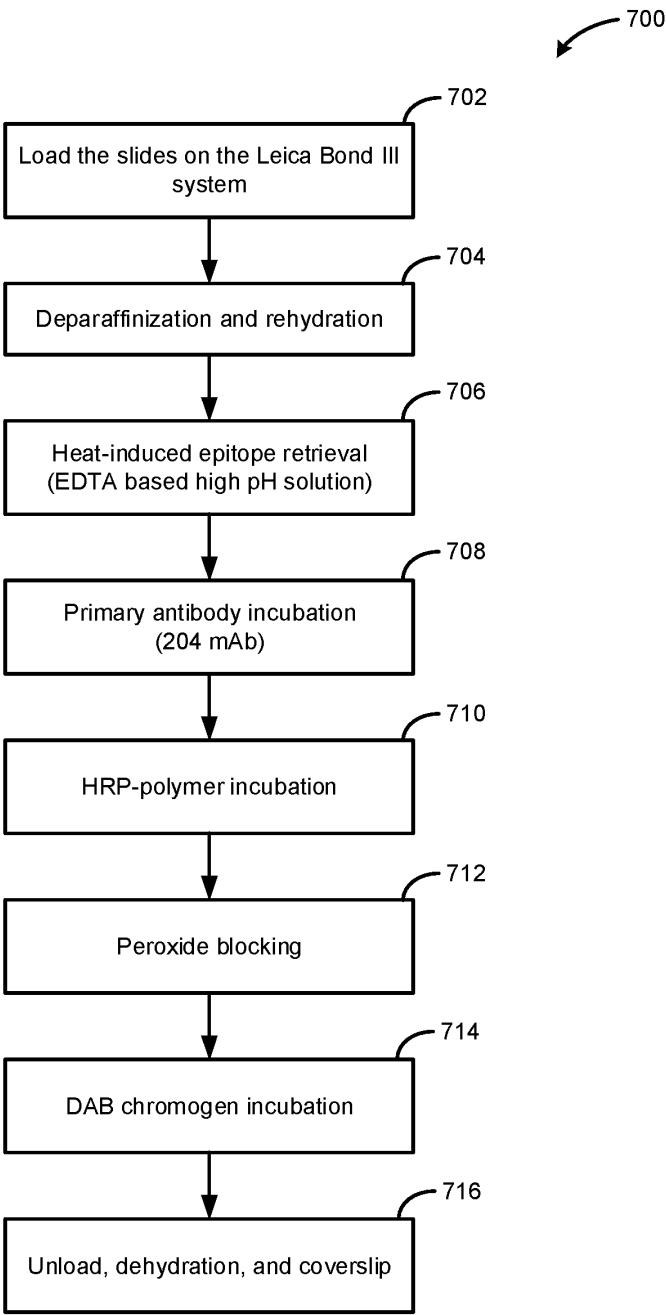

FIG. 8

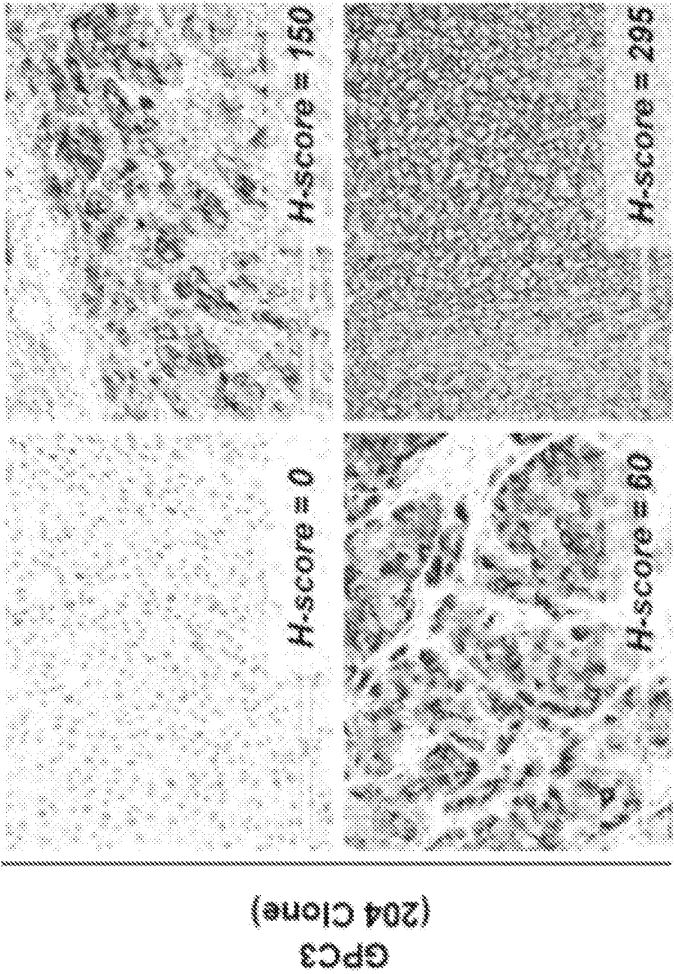

FIG. 9

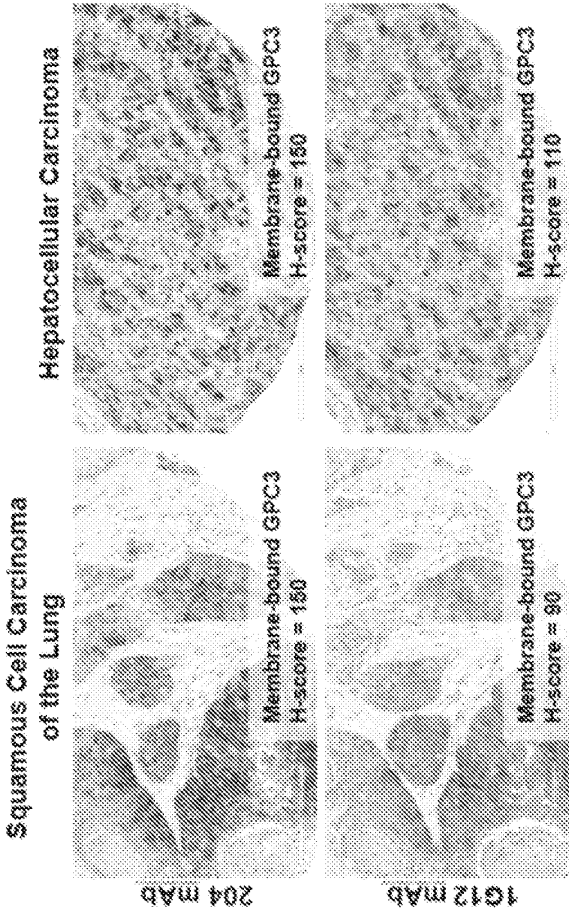

FIG. 10

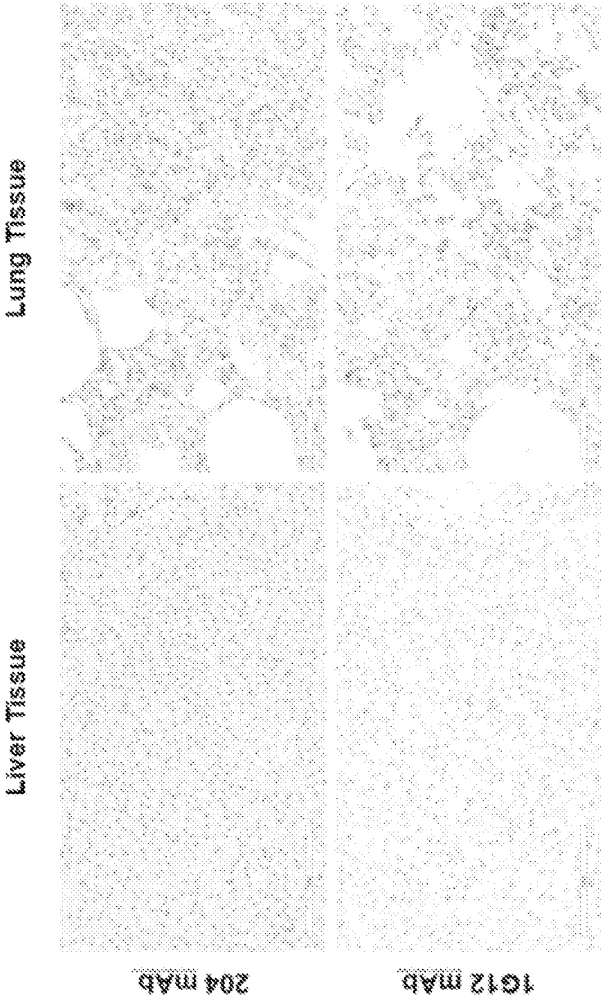

FIG. 11



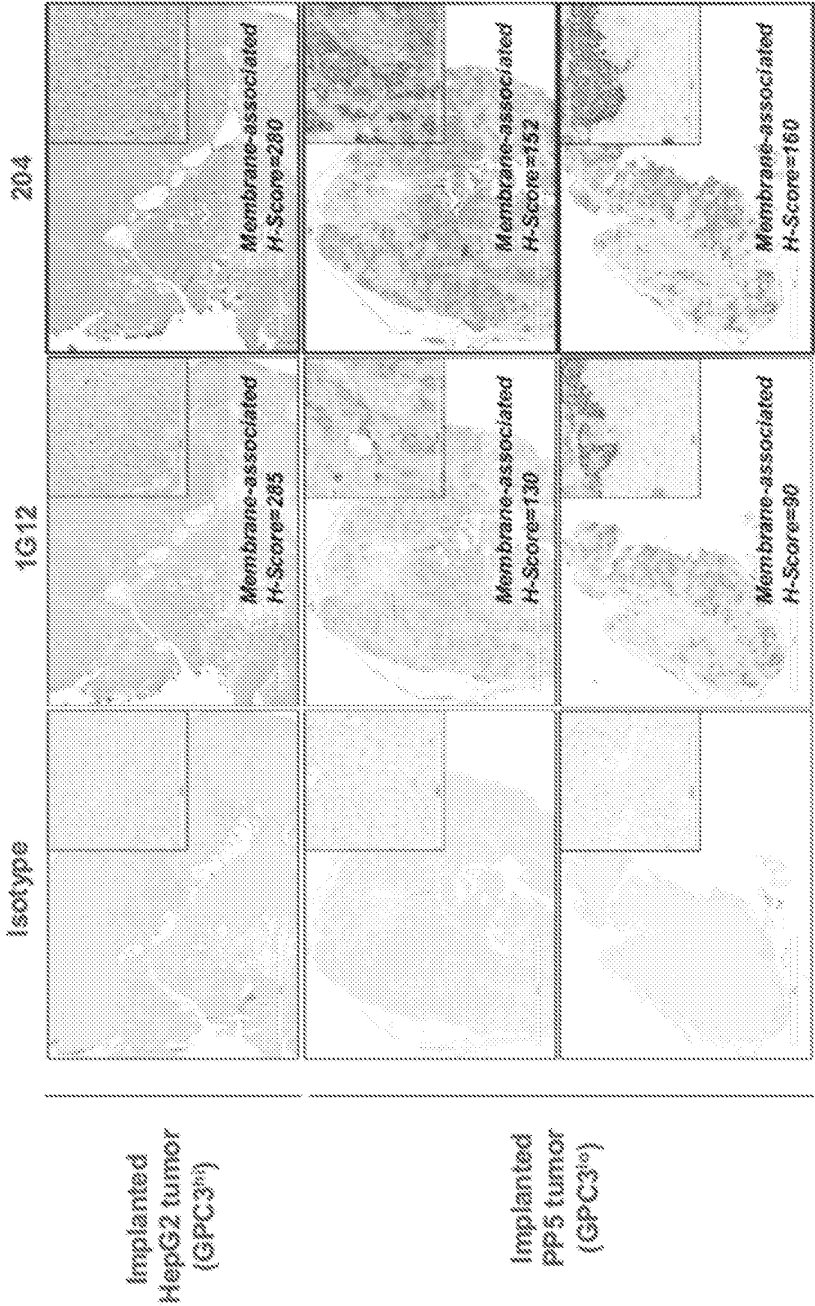

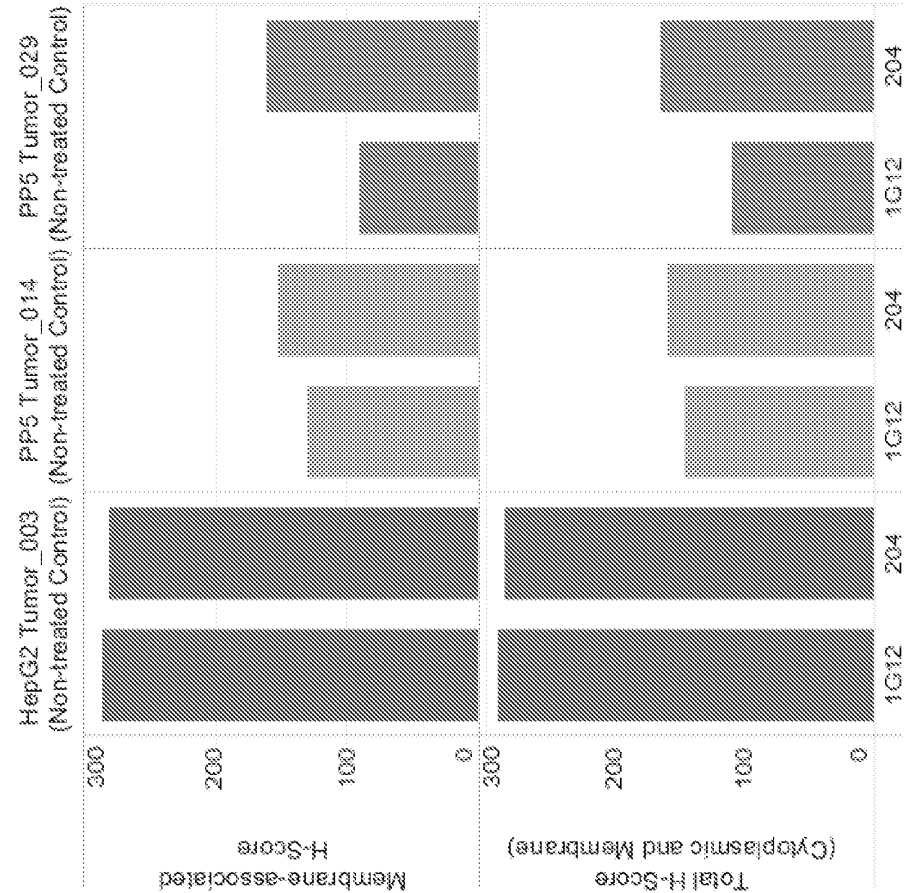

FIG. 13



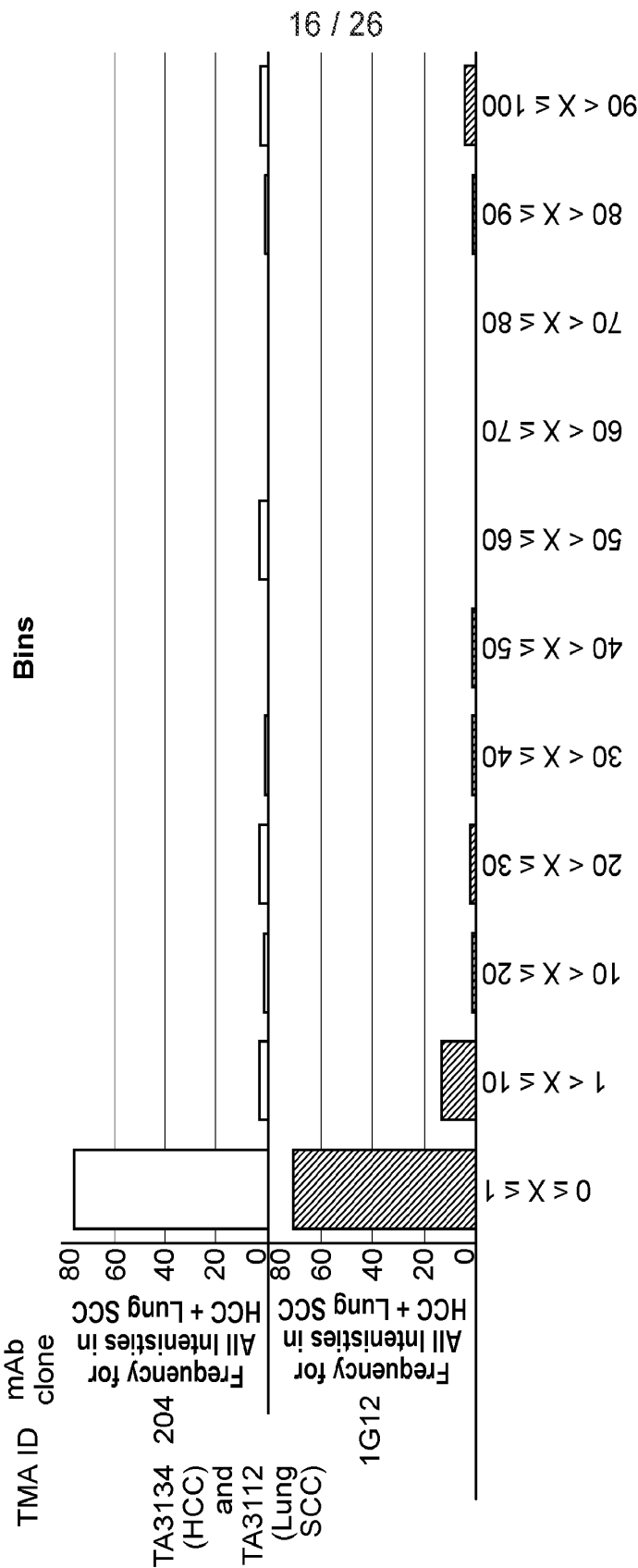

FIG. 14A

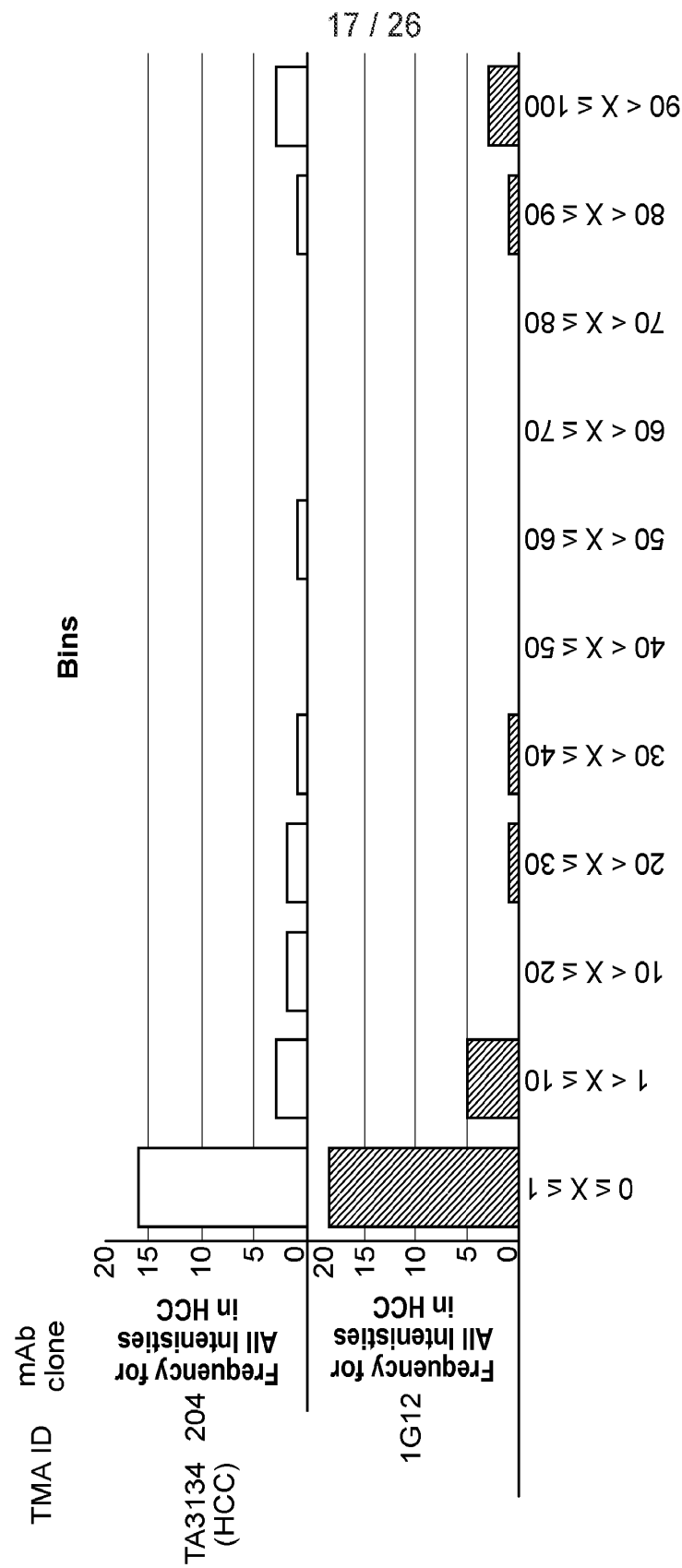

FIG. 14B

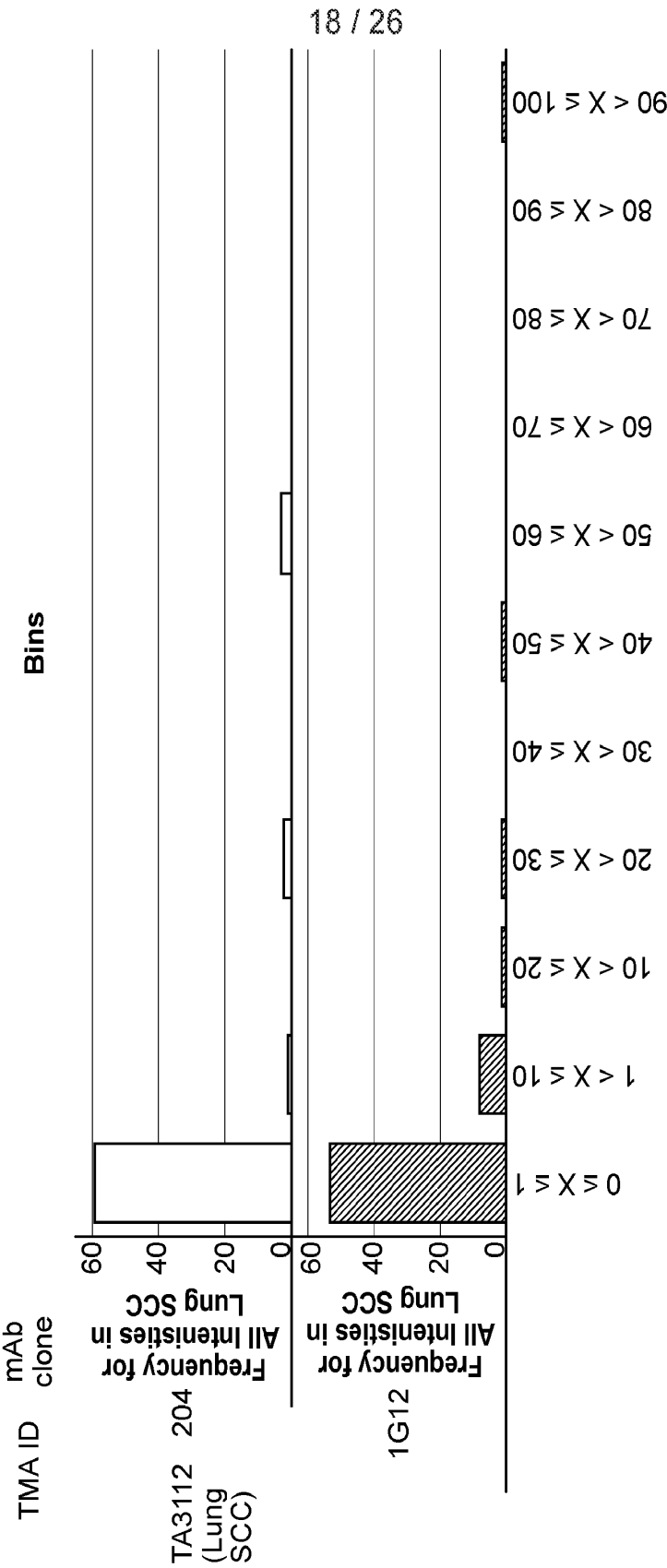

FIG. 14C

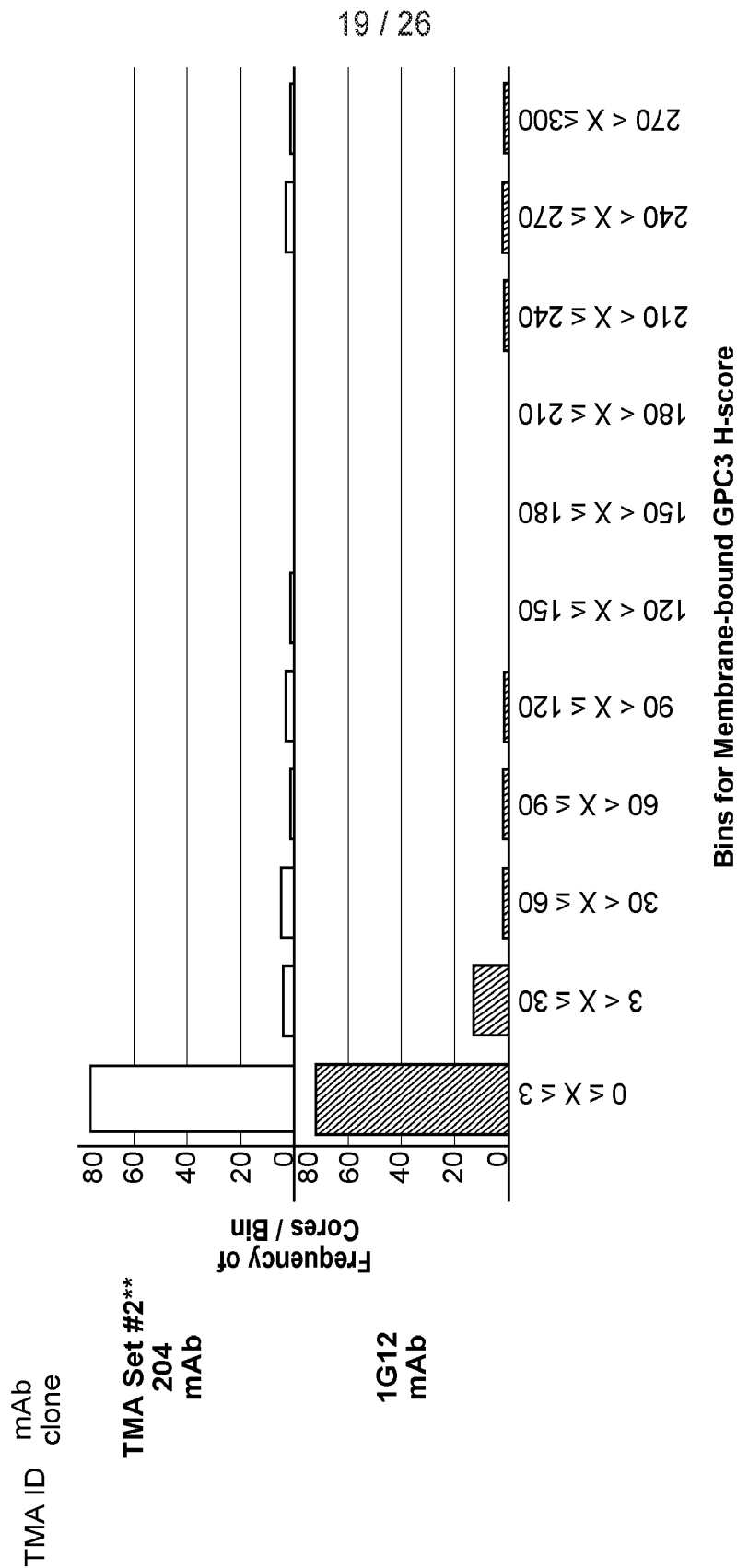

FIG. 14D

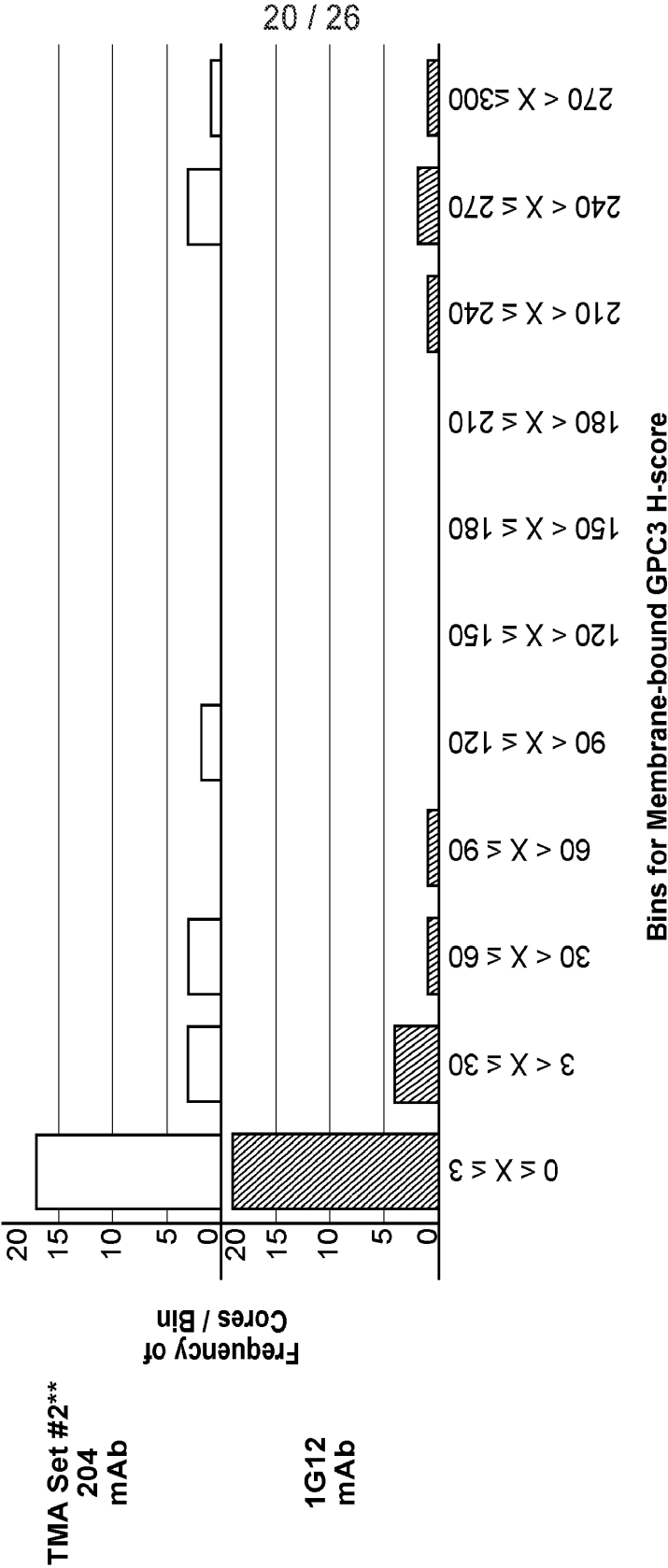

FIG. 14E

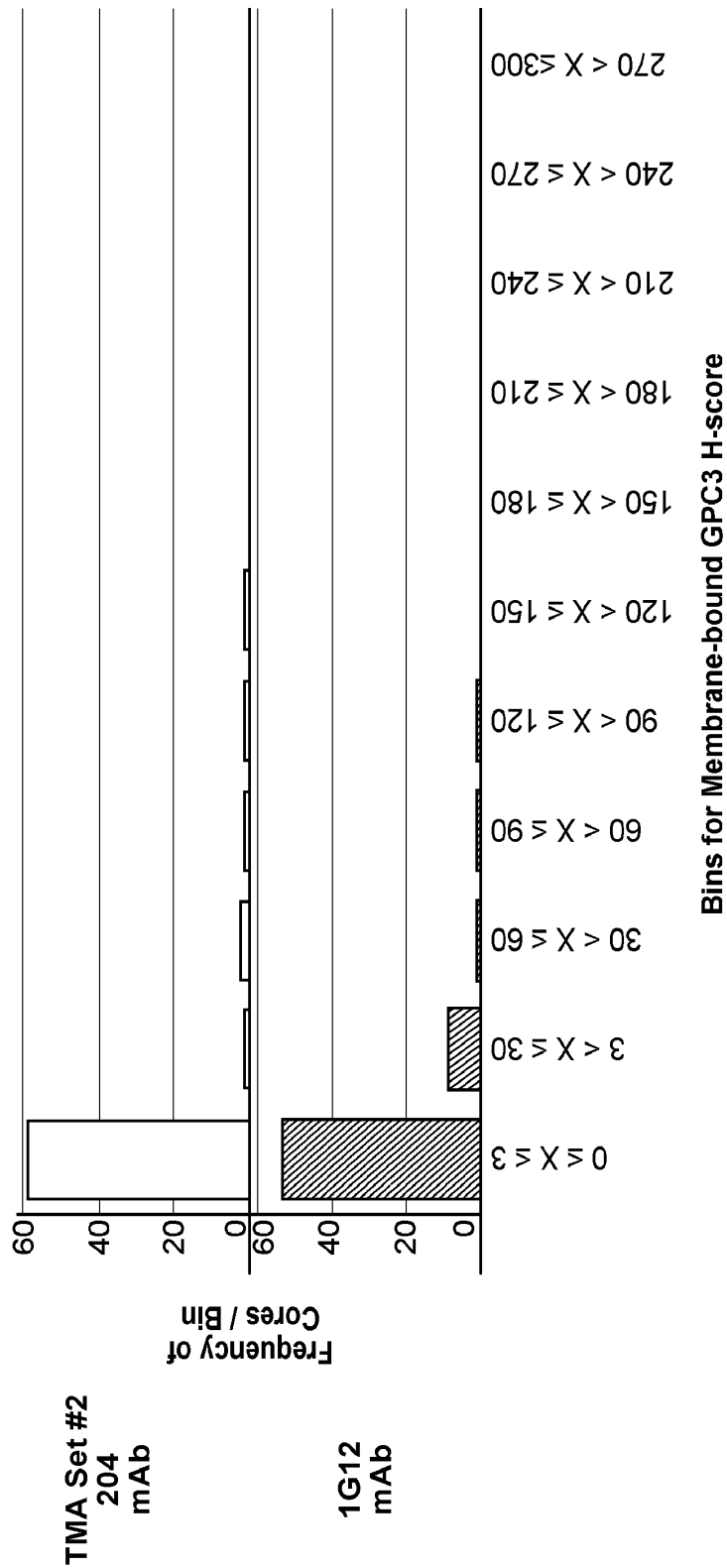

FIG. 14F

FIG. 15

FIG. 16A

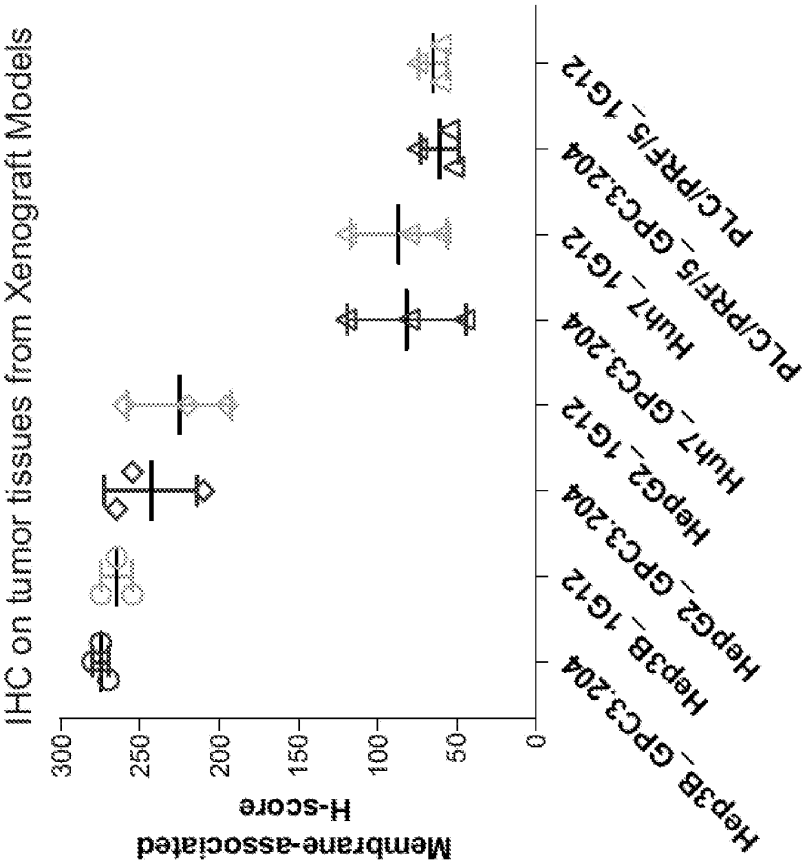

FIG. 16B

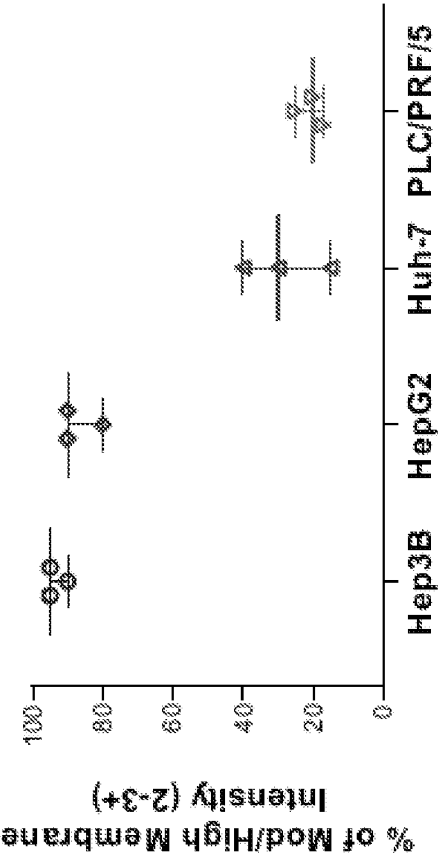

FIG. 17A

Tumor Cell Line	Adicet GPC3 (Clone 204)									
	% Tumor Cells Positive - Membranous Staining				If Cytoplasmic Staining is Present:					
	Isotype Control Intensity	0	1+	2+	3+	Mod/High Intensity (2/3+)	H-Score	Average Intensity	Is Staining Predominantly Cytoplasmic or Membranous?	
Hep3B	0	5	5	5	85	90	270	Focal 1+	Membranous	
Hep3B	0	0	5	10	85	95	280	Focal 1+	Membranous	
Hep3B	0	0	5	15	90	95	275	Few cells with 1+	Membranous	
HepG2	0	10	10	40	40	80	210	1+	Membranous	
HepG2	0	5	5	20	70	90	255	1+	Membranous	
HepG2	0	5	5	10	80	90	265	Focal 1+	Membranous	

Tumor Cell Line	Clinical GPC3 (Clone 1G12)								
	Isotype Control Intensity	% Tumor Cells Positive - Membranous Staining					If Cytoplasmic Staining is Present:		
		0	1+	2+	3+	Mod/High Intensity (2/3+)	H-Score	Average Intensity	Is Staining Predominantly Cytoplasmic or Membranous?
Hep3B	0	5	5	10	80	90	265	1+	Membranous
Hep3B	0	0	5	15	80	95	275	1+	Membranous
Hep3B	0	5	5	20	20	90	255	1+	Membranous
HepG2	0	5	20	50	25	75	195	2+	Membranous
HepG2	0	5	10	45	45	85	220	2 to focal 3+	Membranous
HepG2	0	5	10	5	80	85	260	2-3+	Membranous

FIG. 17B