[図1]

(a) C群の前胃（扁平上皮細胞）



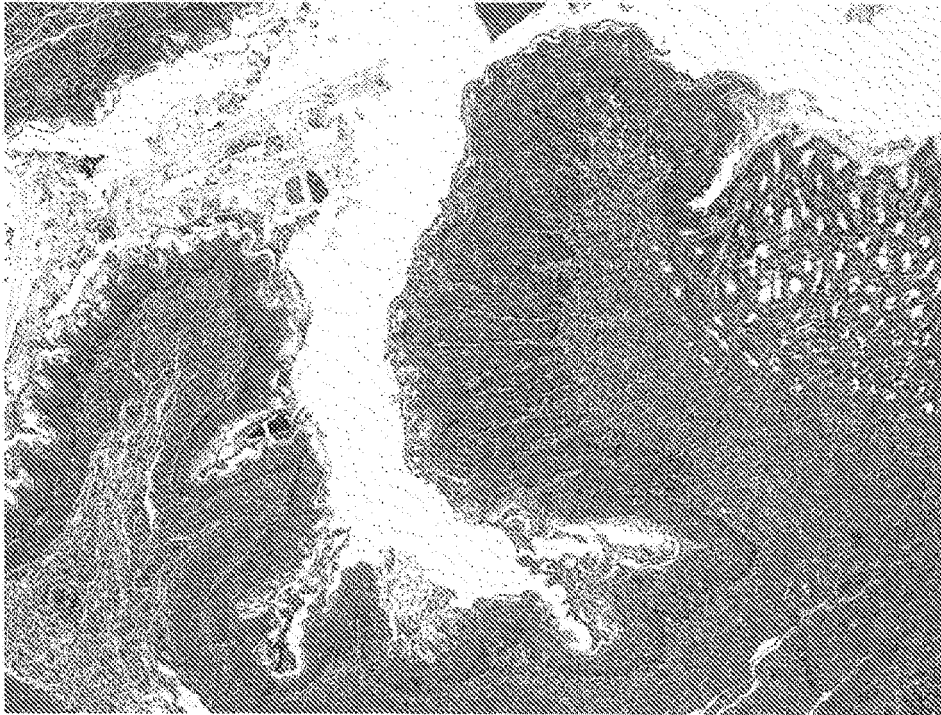

(b) AC群の扁平上皮過形成

[図2]

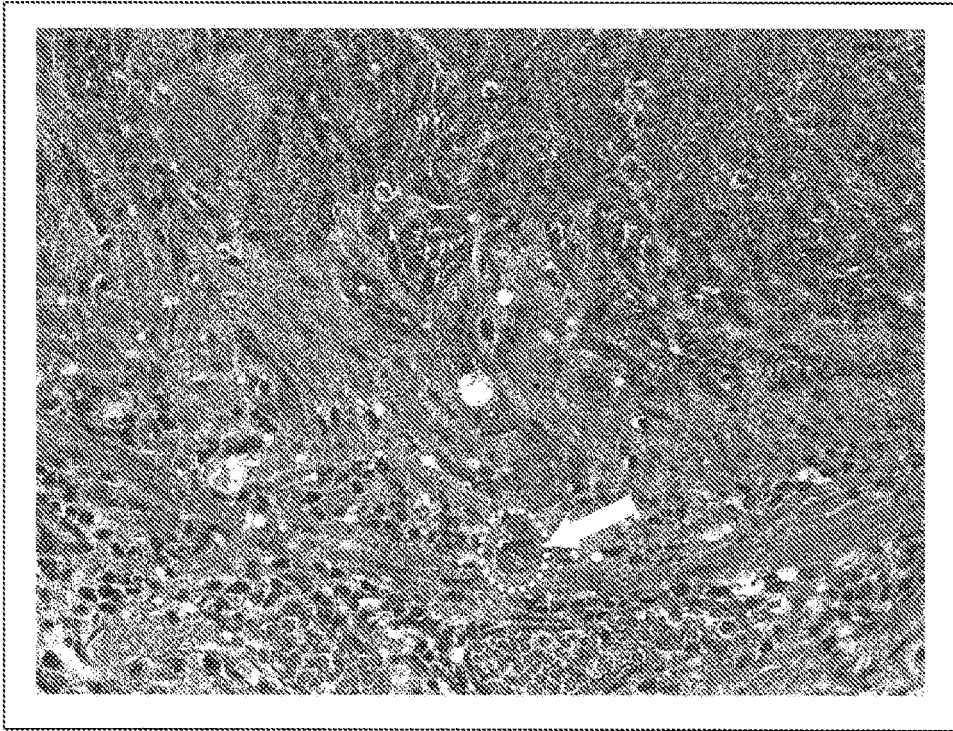

[図3]

(a) DC群の前胃大湾部位 (HE染色)



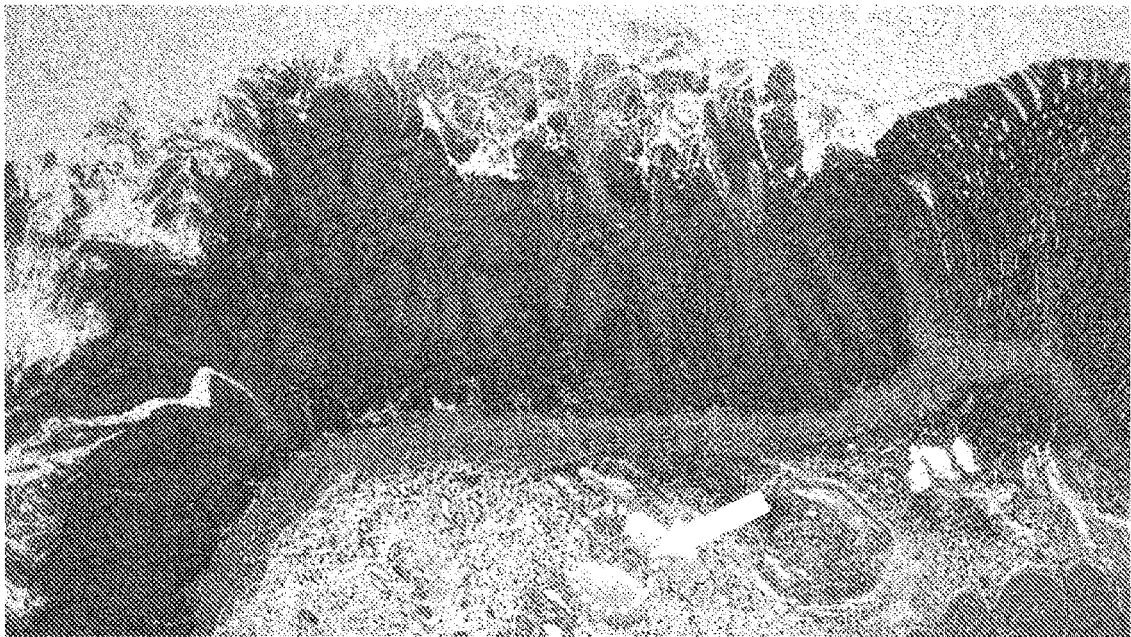

(b) LG21+DC群の前胃大湾部位 (HE染色)



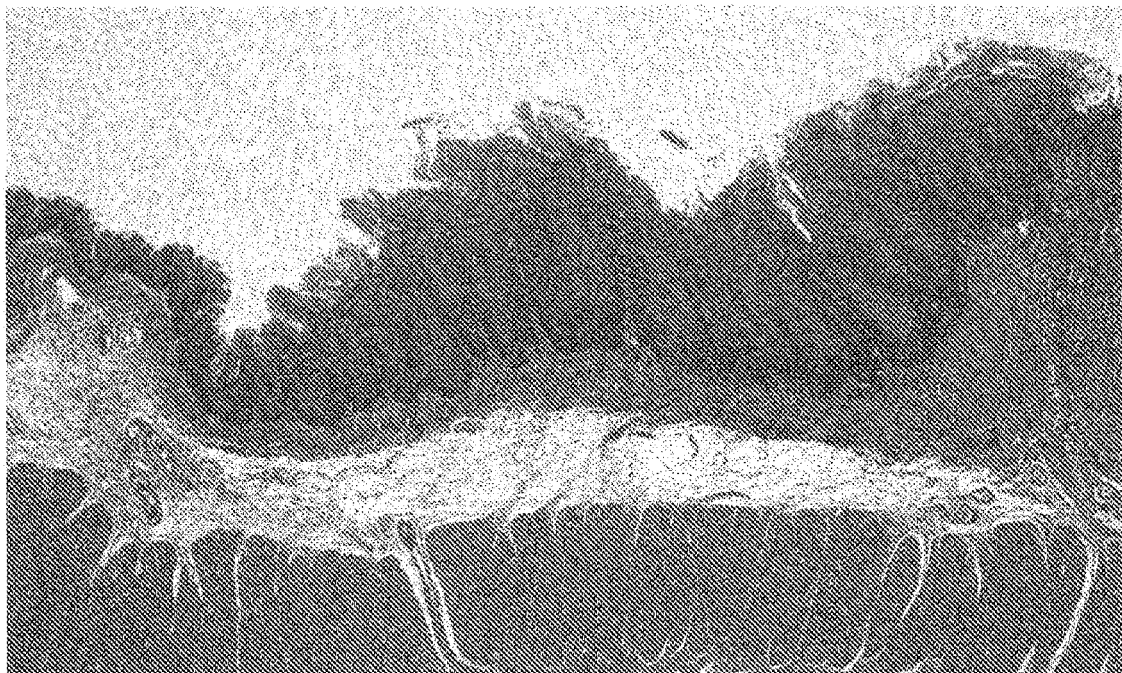

[図4]

